Age / Gender: 26/Male
Patient ID: IDUN0187842122
Patient Name: Mr.MUKUL GUPTA-PKG10000238

Date and Time: 11th Aug 21 11:35 AM



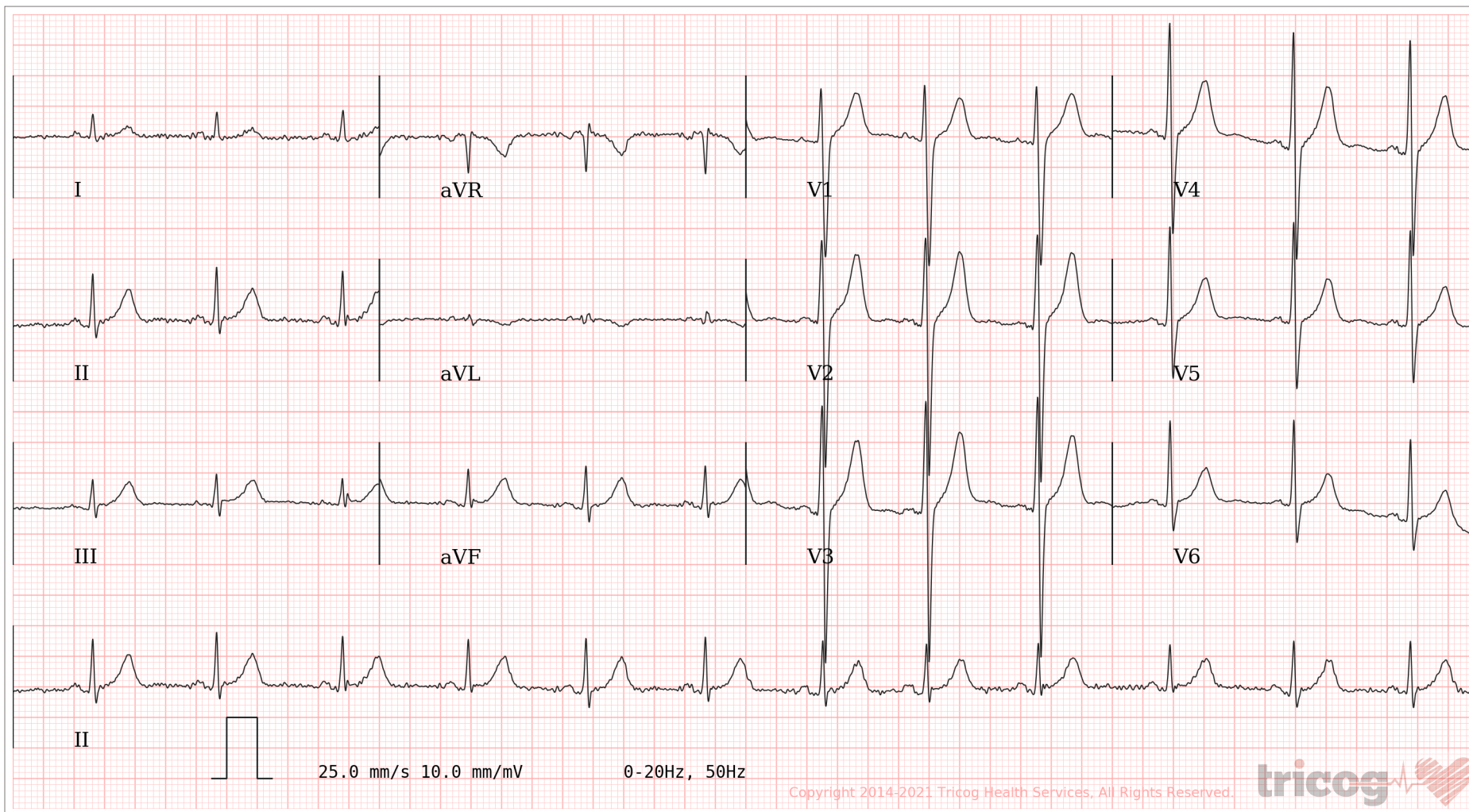

AR: 76 bpm VR: 76 bpm QRSD: 92 ms QT: 366 ms QTc: 411 ms PRI: 120 ms P-R-T: 43° 59° 75°

ECG Within Normal Limits: Sinus Rhythm, Normal Axis, with Sinus Arrhythmia. Please correlate clinically.

AUTHORIZED BY

Dr. Charit
MD, DM: Cardiology

REPORTED BY

Dr. Prashant Valecha