



भारत सरकार
GOVERNMENT OF INDIA

दिनेश
Dinesh

जन्म वर्ष / Year of Birth : 1985
पुरुष / Male



9366 4696 8443

आधार — आम आदमी का अधिकार

भारतीय विशिष्ट पहचान प्राधिकरण
UNIQUE IDENTIFICATION AUTHORITY OF INDIA

पता: S/O: कान सिंह, बीबासर, झुंझुन, नुआ, राजस्थान, 333041
Address: S/O: Kan Singh, Bibasar, Jhunjhun, Nua, Rajasthan, 333041

1947
1800 190 1947

help@uidai.gov.in

www.uidai.gov.in

P.O. Box No.1947, Bengaluru-560 001



RAJASTHANI DIAGNOSTIC & MRI CENTRE

FULLY COMPUTERISED PATHOLOGY LABORATORY

MRI CT SCAN TMT SONOGRAPHY X-RAY ECG MAMMOGRAPHY

NAME	DINESH	AGE-	SEX: M
REF/BY:	MEDI WHEEL HEALTH CHECK-UP	DATE	26-Mar-22

ULTRASONOGRAPHY WHOLE ABDOMEN

GASEOUS ABDOMEN

Liver: is normal in size, shape and mild bright echotexture. No IHBR dilatation is seen. No focal mass seen. Portal vein and hepatic veins are normal in diameter. Common bile duct is normal in diameter and lumen is clear.

Gall bladder: is normal in size shape, location with echo free lumen. Wall thickness is normal. No echogenic shadow suggestive of calculus is seen. No focal mass or lesion is seen.

Pancreas: is normal in size, shape and echotexture. No focal mass or lesion is detected. Pancreatic duct is not dilated.

Rt. Kidney: is normal in size, shape, position and echotexture. Corticomedullary differentiation is well maintained. No evidence of definite calculus/ hydronephrosis is seen.

Lt. Kidney: is normal in size, shape, position and echotexture. Corticomedullary differentiation is well maintained. No evidence of definite calculus/ hydronephrosis is seen.

Spleen: is normal in size, regular in shape and echo texture. No focal lesion is seen. Splenic vessels are seen normal.


Urinary Bladder: is well distended. Outline of bladder is regular. Wall thickness is normal. No focal mass is seen. No echogenic shadow suggestive of calculus is seen.

Prostate: is normal in size, regular in shape and outline. Capsule is intact. No evidence of ascites is seen. No significant Lymphadenopathy is seen. No obvious bowel pathology is seen. Retroperitoneum including aorta, IVC is unremarkable.

IMPRESSION:

❖ Fatty liver grade 1

Advised: clinicopathological correlation


DR. B S GUPTA
MD RADIODIAGNOSIS
Dr. B.S. Gupta
MD(Radiodiagnosis)
(RMC-22720)



आपताकालीन सेवाएं

THIS REPORT IS NOT VALID FOR MEDICO LEGAL PUROSE



B-110, Indra Nagar, Jhunjhunu (Raj.) Ph. No. 01592-294977

26.03.2022 13:29:36
RAJASTHANI DIAGNOSTICS CENTRE
JHUNJHUNU RAJ.

Location:
Order Number:
Visit:
Indication:
Medication 1:
Medication 2:
Medication 3:

Room:

87 bpm
--/-- mmHg

Technician:
Ordering Ph:
Referring Ph:
Attending Ph:

QRS : 80 ms
QT / QTcBaz : 364 / 438 ms
PR : 124 ms
P : 92 ms
RR / PP : 688 / 689 ms
P / QRS / T : 64 / 32 / 26 degrees

Normal sinus rhythm with sinus arrhythmia
Normal ECG



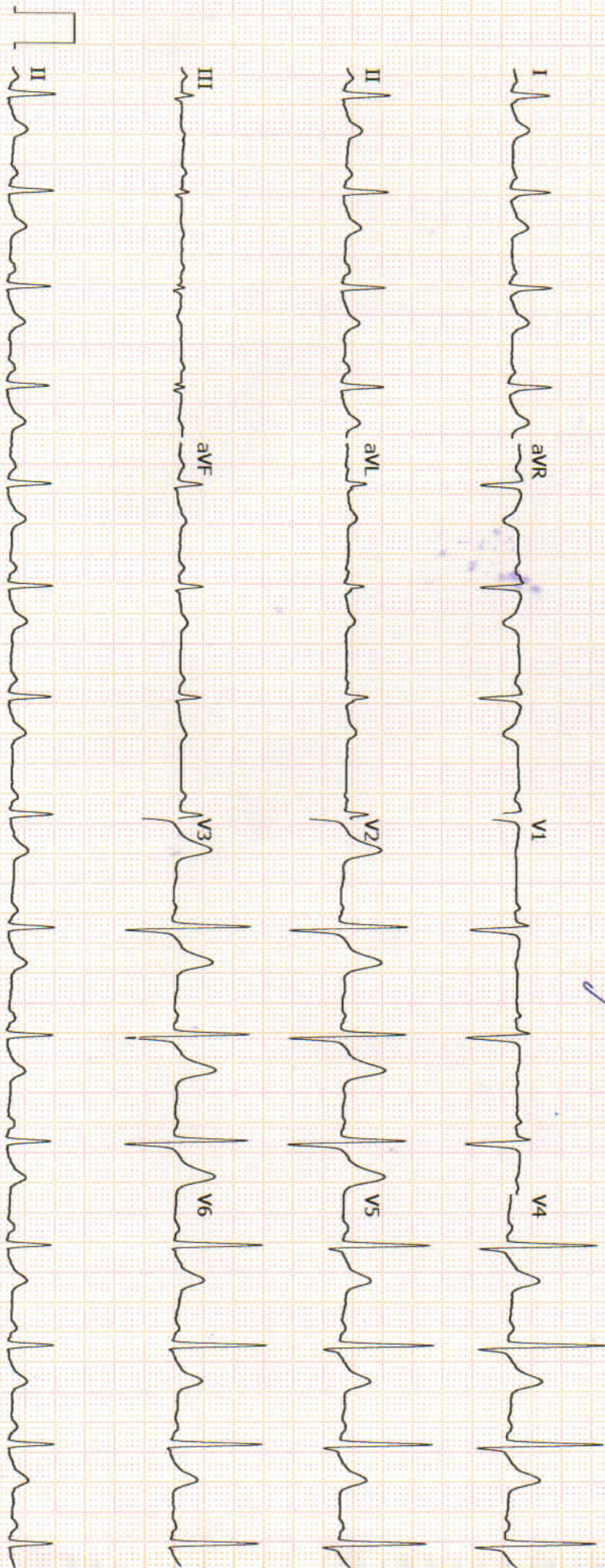

Reg. No. : 51/PNDT/CMHO/JJN/2020



Rajsthani Diagnostic & MRI Centre

FULLY COMPUTERISED PATHOLOGY LABORATORY

MRI | CT SCAN | TMT | SONOGRAPHY | X-RAY | ECG



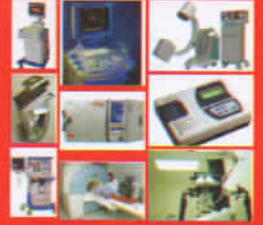

NAME : DINESH	AGE:/SEX : M
REF.BY : MEDIWHEEL HEALTH	DATE: 26.03.2022

X-RAY CHEST PA

- Both lung fields appear normal in under view
- No e/o consolidation or cavitations is seen.
- Both costo-phrenic angles appear clear.
- Cardiac size is within normal limits.
- Both domes of diaphragm appear normal.
- Bony thoracic cage & soft tissue shadow appear normal.

IMPRESSION :- NORMAL X-RAY CHEST (PA)

DR. B S GUPTA

MD RADIODIAGNOSIS

Note : **24 Hrs.** Service Available

Not for medico legal Purpose



B-110, Indra Nagar, Jhunjhunu (Raj.) Ph. No. : 01592 294977



RAJASTHANI DIAGNOSTIC & MRI CENTRE

FULLY COMPUTERISED PATHOLOGY LABORATORY

MRI CT SCAN TMT SONOGRAPHY X-RAY ECG MAMMOGRAPHY

Report date: 2022-03-26 12:15

Patient ID: 37902 Birth date: 0000-00-00
Name: DINESH Sex: Male

Measure type: Human Doctor: MEDI WHEEL HEAL
Sample ID: 37789 Date: 2022-03-26

Parameter:	Result:	Limit:
WBC:	7.63 $10^9/l$	[4.00 - 11.00]
LYM:	1.54 $10^9/l$	[1.30 - 4.00]
MID:	0.55 $10^9/l$	[0.15 - 0.70]
GRA:	5.54 $10^9/l$	[2.50 - 7.50]
LYM%:	20.20 %	[25.0 - 40.0]
MID%:	7.20 %	[3.0 - 7.0]
GRA%:	72.60 %	[50.0 - 75.0]



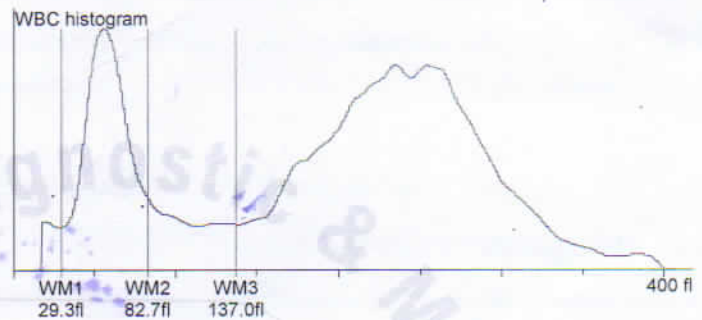

RBC:	4.95 $10^{12}/l$	[4.00 - 5.50]
HGB:	12.10 g/l	[11.5 - 16.5]
HCT:	43.53 %	[36.00 - 52.00]
MCV:	88.00 fl	[76 - 96]
MCH:	24.40 pg	[27 - 32]
MCHC:	27.80 g/l	[30 - 35]
RDWs:	54.70 fl	[20.0 - 42.0]
RDWcv:	16.50 %	[0.0 - 0.0]



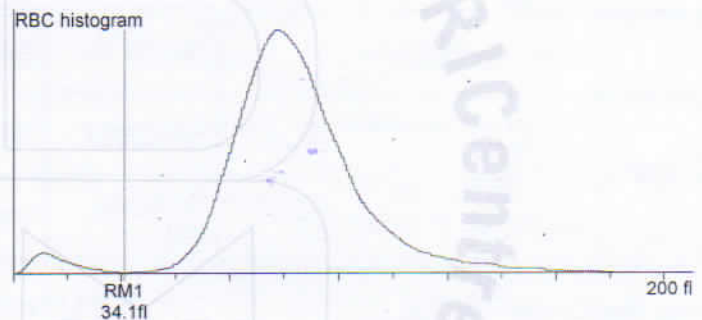

PLT:	166.00 $10^9/l$	[100 - 400]
PCT:	0.21 %	[0.00 - 0.00]
MPV:	12.80 fl	[8.0 - 15.0]
PDWs:	20.30 fl	[0.0 - 0.0]
PDWcv:	41.80 %	[0.0 - 0.0]



Nida
Dr. NIDA FAHMI
M.D. Pathology
No. 4-4043



आपताकालीन सेवाएं

THIS REPORT IS NOT VALID FOR MEDICO LEGAL PUPOSE



B-110, Indra Nagar, Jhunjhunu (Raj.) Ph. No. 01592 294977

RAJASTHANI DIAGNOSTIC & MRI CENTRE

FULLY COMPUTERISED PATHOLOGY LABORATORY

MRI CT SCAN TMT SONOGRAPHY X-RAY ECG MAMMOGRAPHY

Laboratory Report



Name : **DINESH**
Gender : **MALE**
Ref. By Dr : **MEDI-WHEEL HEALTH CHECKUP**

Sr. Number : **37902**
Invoice Date : **26-03-2022 12:28 PM**
Registration No.: **9391**
Print Date : **26-03-2022 03:57 PM**

BIO-CHEMISTRY

Test Name	Observed Values	Reference Intervals	Units
Gamma glutamyl transferase (GGT)	23.00	15.0-85.0	IU/L

Liver Function Test

Test Name	Observed Values	Reference Intervals	Units
SGOT/AST(Tech.:UV Kinetic)	31.00	5-40	U/L
SGPT/ALT(Tech.:UV Kinetic)	37.00	5-40	U/L
Bilirubin(Total)(Tech.:Jendrassik Gróf)	0.92	0.1-1.1	mg/dL
Bilirubin(Direct)	0.14	0-0.3	mg/dL
Bilirubin(Indirect)	0.78	0.1-1.0	mg/dL
Total Protein(Tech.:Biuret)	7.44	6-8	gm/dL
Albumin(Tech.:BCG)	4.24	3.5-5	gm/dL
Globulin(CALCULATION)	3.20	2.5-4.5	gm/dL
A/G Ratio(Tech.:Calculated)	1.32	1.2 - 2.5	
Alkaline Phosphatase(Tech.:Pnp Amp Kinetic)	99.00	30-128	U/L

RFT(WITHOUT ELECTROLYTE)

Test Name	Observed Values	Reference Intervals	Units
Creatinine(Tech.:Jaffes Kinetic)	0.64	0.6-1.30	mg/dL
BUN (Blood Urea Nitrogen)	10.00	7.0-18.0	mg/dL
Uric Acid(Tech.:Enzymatic)	3.96	2.4-7.2	mg/dL
BUN/CREATININE Ratio(Method:-Calculated)	15.62	9.00-23.00	Ratio

<<< END OF REPORT >>>

Aidy
Dr. NIDA FAHMI
M.D.S. Pathology
Reg. No. A-4048



Mamta Khuteta
Dr. Mamta Khuteta
M.D. (Path.)
BMC No. : 4720/16260

PATHOLOGIST



T&C: This Report is Not Valid For Medico Legal Purposes. * Identification and name of person is not our responsibility.

आपताक निमा सेवा: This report should be reproduced for any purpose. It is not result of considering Age, sex effect of drug and other relevant factor.

THIS REPORT IS NOT VALID FOR MEDICO LEGAL PUPOSE

B-110, Indra Nagar, Jhunjhunu (Raj.) Ph. No. 01592-294977



RAJASTHANI DIAGNOSTIC & MRI CENTRE

FULLY COMPUTERISED PATHOLOGY LABORATORY

MRI CT SCAN TMT SONOGRAPHY X-RAY ECG MAMMOGRAPHY

Laboratory Report



Name : **DINESH**
Gender : **MALE**
Ref. By Dr : **MEDI-WHEEL HEALTH CHECKUP**

Sr. Number : **37902**
Invoice Date : **26-03-2022 12:28 PM**
Registration No.: **9391**
Print Date : **26-03-2022 03:26 PM**

THYROID HORMONES T3,T4,TSH (THYROID PROFILE)

Test Name	Observed Values	Reference Intervals	Units
T3 (Total Triiodothyronine)	1.00	0.5 - 1.5 ng/mL	ng/ML
T4 (TotalThyroxine)	9.09	4.60-12.50 µg/dL	µg/dL
TSH (Thyroid Stimulating Hormone)	1.07	0.35 -- 5.50 µIU/mL	µIU/mL

Sample Type : **Serum**

Test Performed by:-

Fully Automated Chemi Luminescent Immuno Assay (**ARCHITECT- i1000 PLUS**) Abbott USA

Remarks :

Primary malfunction of the Thyroid gland may result in excessive (hyper) or Low (hypo) release of T3 or T4. In additional, as TSH directly affect thyroid function, malfunction of the pituitary or the hypothalamus influences the thyroid gland activity.

Disease in any portion of the thyroid-pituitary-hypothalamus system may influence the level of T3 and T4 in the blood, in Primary Hypothyroidism, TSH levels are significantly elevated, while in secondary and tertiary hypothyroidism, TSH levels may be low. In addition, in Euthyroid sick syndrome, multiple alterations in serum thyroid function test findings have been recognized.

Nida
Dr. NIDA FAHMI
M.D.S. Pathology
Reg. No. A-4048



Mamta Khutele
Dr. Mamta Khutele
M.D. (Path.)
BMC No. : 4720/15260

PATHOLOGIST



T&C : This Reports is Not Valid For Medico Legal Purposes. * Identification and name of person is not our responsibility.
आपताका नो पार्ट ऑफ़ इस रिपोर्ट शोल्ड बी कान्सिडरिंग एज, सेक्स इफेक्ट ऑफ़ ड्रग्स अंड अदर
relevant factor. **THIS REPORT IS NOT VALID FOR MEDICO LEGAL PURPOSE**

B-110, Indra Nagar, Jhunjhunu (Raj.) Ph. No. 01592 294977



RAJASTHANI DIAGNOSTIC & MRI CENTRE

FULLY COMPUTERISED PATHOLOGY LABORATORY

MRI CT SCAN TMT SONOGRAPHY X-RAY ECG MAMMOGRAPHY

Laboratory Report



Name : DINESH Sr. Number : 37902
 Gender : MALE Invoice Date : 26-03-2022 12:28 PM
 Ref. By Dr : MEDI-WHEEL HEALTH CHECKUP Registration No.: 9391
 Print Date : 26-03-2022 03:26 PM

BIO-CHEMISTRY

LIPID PROFILE

Test Name	Observed Values	Reference Intervals	Units
Cholesterol	228.00	140-260	mg/dL
HDL Cholesterol	53.00	35-65	mg/dL
Triglycerides	137.00	40-170	mg/dL
LDL Cholesterol	147.60	10-150	mg/dL
VLDL Cholesterol	27.40	0-40	mg/dL

Rajasthani Diagnostic & MRI Centre

JHUNJHUNU

Dr. NIDA FAHMI
 M.D.S. Pathology
 No. A-4048



Mamta Khuteta
 Dr. Mamta Khuteta
 M.D. [Path.]
 RMC No. : 4720/16260

PATHOLOGIST



T&C : This Reports is Not Valid For Medico Legal Purposes. * Identification and name of person is not our responsibility.
 आपताक नो पार्ट ऑफ़ इस रिपोर्ट शुड बी रीलिवेंट फॉर मेडिको लीगल पुरपोज़े. * आइडेंटिफिकेशन एंड नेम ऑफ पर्सन इज नोट ओअर रीस्पॉन्सिबिलिटी.
 relevant factor.

THIS REPORT IS NOT VALID FOR MEDICO LEGAL PURPOSE

B-110, Indra Nagar, Jhunjhunu (Raj.) Ph. No. 01592 294977



RAJASTHANI DIAGNOSTIC & MRI CENTRE

FULLY COMPUTERISED PATHOLOGY LABORATORY

MRI CT SCAN TMT SONOGRAPHY X-RAY ECG MAMMOGRAPHY

Laboratory Report



Name : DINESH
 Gender : MALE
 Ref. By Dr : MEDI-WHEEL HEALTH CHECKUP
 Sr. Number : 37902
 Invoice Date : 26-03-2022 12:28 PM
 Registration No.: 9391
 Print Date : 26-03-2022 03:26 PM

HAEMATOLOGY

HbA1c(Glycosylated hemoglobin)

Test Name	Observed Values	Reference Intervals	Units
HbA1c(Glycosylated hemoglobin)	5.10	< 6.50 Non-Diabetic 6.50 - 7.00 Very Good Control 7.10 - 8.00 Adeqate Control 8.10 - 9.00 Suboptimal Control 9.10 - 10.00 Diabetic Poor Control > 10.00 Very Poor Control	%
eAG (Estimated Average Glucose)	99.67		mg/dL

Method : Fluorescence Immunoassay Technology

Sample Type : EDTA Blood

Test Performed by:-
 Fully Automated (EM 200) ERBA MANNHEIM.

Remarks :

Glycosylated Hemoglobin Testing is Recommended for both (a) Checking Blood Sugar Control in People who might be Pre-Diabetic. (b) Monitoring Blood Sugar Control in patients in more elevated levels, termed Diabetes Mellitus. The American Diabetic Association suggests that the Glycosylated Hemoglobin Test be Performed atleast Two Times in Year in Patients with Diabetes that are meeting Treatment Goals (and That have stable glycemic Control) and Quarterly in Patients with Diabetes whos therapy has changed or that are not meeting Glycemic Goals.

Glycosylated Hemoglobin measurement is not appropriate where there has been change in diet or Treatment within 6 Weeks. Hence people with recent Blood Loss, Hemolytic Aneamia, or Genetic Differences in the Hemoglobin Molecule (Hemoglobinopathy) such as Sickle-cell Disease and other Conditions, as well as those that have donated Blood recently, are not suitable for this Test.

BIO-CHEMISTRY

Test Name	Observed Values	Reference Intervals	Units
Blood Sugar Fasting	93.00	60-110	mg/dL
Blood Sugar PP	109.00	60 - 140	mg/dL

Dr. NIDA FAHMI
 M.D.S. Pathology
 Reg. No. A-4048



Mamta Khuteta
 Dr. Mamta Khuteta
 M.D. (Path.)
 BMC No. : 4720/16260

PATHOLOGIST



T&C : This Reports is Not Valid For Medico Legal Purposes. * Identification and name of person is not our responsibility.
 आपताका नाम पर यह रिपोर्ट नहीं बननी चाहिए। * पहचान और नाम हमारी ज़िम्मेदारी नहीं है।
 THIS REPORT IS NOT VALID FOR MEDICO LEGAL PURPOSE
 Considering Age,sex effect of drug and other relevant factor.



RAJASTHANI DIAGNOSTIC & MRI CENTRE

FULLY COMPUTERISED PATHOLOGY LABORATORY

MRI CT SCAN TMT SONOGRAPHY X-RAY ECG MAMMOGRAPHY

Laboratory Report



Name : **DINESH**
 Gender : **MALE**
 Ref. By Dr : **MEDI-WHEEL HEALTH CHECKUP**

Sr. Number : **37902**
 Invoice Date : **26-03-2022 12:28 PM**
 Registration No.: **9391**
 Print Date : **26-03-2022 03:26 PM**

HAEMATOLOGY

Test Name	Observed Values	Reference Intervals	Units
ESR (Erythrocyte Sedimentation Rate)	08	20	mm/hr
BLOOD GROUPING (ABO & Rh)	O+ Positive		



Nida Fahmi
 Dr. NIDA FAHMI
 M.D.S. Pathology
 Reg. No. A-4048



Mamta Khutele
 Dr. Mamta Khutele
 M.D. (Path.)
 BMC No. : 4720/16260

PATHOLOGIST



T&C : This Reports is Not Valid For Medico Legal Purposes. * Identification and name of person is not our responsibility.
 आपताक निरूपण हेतु इस रिपोर्ट को भेजने पर आयु, लिंग, दवा के प्रभाव और अन्य प्रासंगिक कारकों को ध्यान में रखा जाना चाहिए।
 THIS REPORT IS NOT VALID FOR MEDICO LEGAL PURPOSE



RAJASTHANI DIAGNOSTIC & MRI CENTRE

FULLY COMPUTERISED PATHOLOGY LABORATORY

MRI CT SCAN TMT SONOGRAPHY X-RAY ECG MAMMOGRAPHY

Laboratory Report



Name : **DINESH** Sr. Number : **37902**
 Gender : **MALE** Invoice Date : **26-03-2022 12:28 PM**
 Ref. By Dr : **MEDI-WHEEL HEALTH CHECKUP** Registration No.: **9391**
 Print Date : **26-03-2022 04:46 PM**

IMMUNOLOGY

Test Name	Observed Values	Reference Intervals	Units
PSA (Prostate-Specific Antigen)	2.14	NORMAL 0 - 4.00 Borderline 4 - 10 High More than 10.00	ng/mL

Method : **Fluorescence Immunoassay Technology**

Sample Type : **Serum / Plasma / Whole Blood**

Test Performed by:-

Fully Automated Chemi Luminescent Immuno Assay (**ARCHITECT- i1000 PLUS**) **Abbott USA**

SUMMARY:-

PSA is localized in the cytoplasm of prostatic ductal epithellum and in secretions of the ductal lumina. Because PSA is a secretory protein of the prostate, it can be recovered and purified both from prostatic tissue and from seminal plasma. PSA has been found to be primarily associated with prostate tissue, and elevated serum PSA has been found in patients with prostate cancer, benign prostatic hypertrophy, and inflammatory conditions. Serum PSA alone is not suitable as a screen for prostate cancer because elevated PSA concentrations are also observed in patients with benign prostatic hypertrophy (BPH), nor is it recommended as a guide in disease staging. The combination of PSA measurement and rectal examination with ultrasonography in the event of abnormal findings may provide a better method of detecting prostate cancer than rectal examination alone. PSA determinations can be useful in detecting metastatic or persistent disease in patients following surgical or medical treatment of prostate cancer.

<<< END OF REPORT >>>

Dr. NIDA FAHMI
M.D.S. Pathology
Reg. No. A-4048

Manita Khuteja
Dr. Manita Khuteja
M.D. (Path.)
RMC No. : 4720/16260



PATHOLOGIST

T&C : This Reports is Not Valid For Medico Legal Purposes. * Identification and name of person is not our responsibility.
 अपतकालीन सेवा
 This report should be read in conjunction with the clinical history and physical examination of the patient.
 THIS REPORT IS NOT VALID FOR MEDICO LEGAL PURPOSES
 considering Age, sex effect of drug and other relevant factor.

B-110, Indra Nagar, Jhunjhunu (Raj.) Ph. No. 01592-294977

RAJASTHANI DIAGNOSTIC & MRI CENTRE

FULLY COMPUTERISED PATHOLOGY LABORATORY

MRI CT SCAN TMT SONOGRAPHY X-RAY ECG MAMMOGRAPHY

Laboratory Report



Name : **DINESH**
Gender : **MALE**
Ref. By Dr : **MEDI-WHEEL HEALTH CHECKUP**

Sr. Number : **37902**
Invoice Date : **26-03-2022 12:28 PM**
Registration No.: **9391**
Print Date : **26-03-2022 03:26 PM**

URINE EXAMINATION

URINE COMPLETE

Test Name	Observed Values	Reference Intervals	Units
PHYSICAL			
Quantity	15		ml
Colour	Pale Yellow		
Appearance / Transparency	Clear		
Specific Gravity	1.025		
PH	6.5	4.5--6.5	
CHEMICAL			
Reaction	Acidic		
Albumin	Trace		
Urine Sugar	Nil		
MICROSCOPIC			
Red Blood Cells	Nil		/h.p.f.
Pus Cells	6--8		/h.p.f.
Epithelial Cells	2--5		/h.p.f.
Crystals	Nil		/h.p.f.
Casts	Nil		/h.p.f.
Bacteria	Nil		/h.p.f.
Others	Nil		/h.p.f.
Test Name	Observed Values	Reference Intervals	Units
URINE SUGAR FASTING	Nil		
URINE SUGAR PP	Nil		

<<< END OF REPORT >>>

Signature
Dr. NIDA FAHMI
M.D.S. Pathology
Reg. No. A-4048



Signature
Dr. Mamta Khuteta
M.D. (Path.)
BMC No. : 4720/16260

PATHOLOGIST



T&C : This Reports is Not Valid For Medico Legal Purposes. * Identification and name of person is not our responsibility.
आपताकनोन संवय
No part of this report should be used for any purpose other than the one intended. **THIS REPORT IS NOT VALID FOR MEDICO LEGAL PURPOSE** considering Age,sex effect of drug and other relevant factor.

B-110, Indra Nagar, Jhunjhunu (Raj.) Ph. No. 01592 294977