



LETTER OF APPROVAL / RECOMMENDATION

To,

The Coordinator,  
Mediwheel (Arcofemi Healthcare Limited)  
Helpline number: 011- 41195959

Dear Sir / Madam,

**Sub: Annual Health Checkup for the employees of Bank of Baroda**

This is to inform you that the following employee wishes to avail the facility of Cashless Annual Health Checkup provided by you in terms of our agreement.

PARTICULARS	EMPLOYEE DETAILS
NAME	MR. ACHARY RAJENDRA
EC NO.	154673
DESIGNATION	SINGLE WINDOW OPERATOR A
PLACE OF WORK	BERHAMPUR, BRAJANAGAR
BIRTHDATE	15-10-1961
PROPOSED DATE OF HEALTH CHECKUP	26-07-2021
BOOKING REFERENCE NO.	21S154673100001368E

This letter of approval / recommendation is valid if submitted along with copy of the Bank of Baroda employee id card. This approval is valid from **21-07-2021** till **31-03-2022** The list of medical tests to be conducted is provided in the annexure to this letter. Please note that the said health checkup is a **cashless facility** as per our tie up arrangement. We request you to attend to the health checkup requirement of our employee and accord your top priority and best resources in this regard. The EC Number and the booking reference number as given in the above table shall be mentioned in the invoice, invariably.

We solicit your co-operation in this regard.

Yours faithfully,

Sd/-

**Chief General Manager  
HRM Department  
Bank of Baroda**

(Note: This is a computer generated letter. No Signature required. For any clarification, please contact Mediwheel (Arcofemi Healthcare Limited))

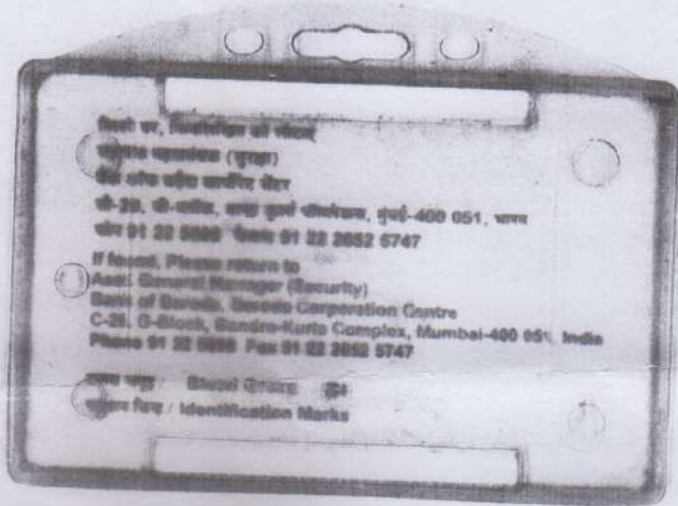



सत्यमेव जयते



आधार

ଭାରତ ସରକାର  
**Unique Identification Authority of India**  
**Government of India**

ନମାଙ୍କନ କ୍ରମ/Enrolment No.: 2189/76730/40802

Download Date: 25/07/2017

To  
 ରାଜେନ୍ଦ୍ର ଆଚାର୍ଯ୍ୟ  
 RAJENDRA ACHARY  
 C/O RAJENDRA ACHARY  
 KALUA NAGAR 2 ND LANE  
 LOCHAPADA  
 Lochapoda  
 Ganjam Orissa - 761001  
 9437616714

Generation Date: 05/07/2017

Signature valid



ଆପଣଙ୍କ ଆଧାର ସଂଖ୍ୟା / Your Aadhaar No. :

**8331 8451 1463**

ମୋ ଆଧାର, ମୋ ପରିଚୟ



ଭାରତ ସରକାର

Government of India



ରାଜେନ୍ଦ୍ର ଆଚାର୍ଯ୍ୟ  
 RAJENDRA ACHARY  
 ଜନ୍ମ ତାରିଖ / DOB: 15/10/1961  
 ପୁରୁଷ / MALE



8331 8451 1463

ମୋ ଆଧାର, ମୋ ପରିଚୟ



New  
**NEELACHALA HOSPITAL**

*A Promise for Life...*

(AN ISO 9001 : 2008 CERTIFIED HOSPITAL)

<b>NAME</b>	<b>RAJENDRA ACHARY</b>	<b>Age/Sex</b>	<b>59Yrs/M</b>
<b>Ref. By.</b>	<b>New Neelachala Hospital</b>	<b>EC No.</b>	<b>154673</b>
<b>Sample.Dt.</b>	<b>26-07-2021</b>	<b>Reporting Dt</b>	<b>28-07-2021</b>

**HAEMOGRAM REPORT**

<u>INVESTIGATION</u>	<u>RESULT</u>	<u>UNIT</u>	<u>NORMAL VALUE</u>
Hb%	13.4	gm%	(11.0 - 15.0 gm%)
TWBC	7900	Cumm	(4500-11000/ Cumm)
TRBC	4.5	Mill	(4.0- 5.5 Mill/ Cumm)
TPC	2.3	Lacs / Cumm	(1.5 - 4.0 Lacs / Cumm)
PCV	45	%	(35- 50%)
MCV	84	fl	(76 - 96 fl)
MCH	30.6	pg	(28 - 32 pg)
MCHC	34.5	%	(28 - 43%)
RDW (CV)	15.2	%	(13 - 16%)
MPV	9.3	fl	(8.0 - 10. 5 fl)
PDW	8.7	fl	(8.2 - 10.0 fl)

**DIFFERENTIAL COUNT**

<u>INVESTIGATION</u>	<u>RESULT</u>	<u>UNIT</u>	<u>NORMAL VALUE</u>
Neutrophil	62	%	40 - 70
Eosinophil	04	%	01 - 06
Basophil	00	%	00 - 01
Lymphocyte	30	%	15 - 40
Monocyte	04	%	02 - 10

<u>INVESTIGATION</u>	<u>RESULT</u>	<u>UNIT</u>	<u>NORMAL VALUE</u>
ESR	15	/mm in 1 <sup>st</sup> hour	05 - 20

**Grouping**

ABO Group & Rh Typing

"O" & Positive.

."O"+ve.)

  
Swamy Pradya Pradhan  
MD Pathologist  
Regd. No.9431

**N. B. : THIS REPORT IS NOT MEANT FOR MEDICO LEGAL PURPOSE**

KAMAPALI - GOILUNDI LINK ROAD, NEAR NANDIGHOSH APARTMENT, BERHAMPUR - 760 004 (ODISHA)  
CELL : 9438251721, 9337859729



New  
**NEELACHALA HOSPITAL**

*A Promise for Life...*

(AN ISO 9001 : 2008 CERTIFIED HOSPITAL)

<b>NAME</b>	<b>RAJENDRA ACHARY</b>	<b>Age/Sex</b>	<b>59Yrs/M</b>
<b>Ref. By.</b>	<b>New Neelachala Hospital</b>	<b>EC No.</b>	<b>154673</b>
<b>Sample.Dt.</b>	<b>26-07-2021</b>	<b>Reporting Dt</b>	<b>28-07-2021</b>

**STOOL ANALYSIS REPORT**

COLOUR	: -	Yellow
CONSISTENCY	: -	Pesty
REACTION	: -	Acidic
MUCUS	: -	Absent
BLOOD	: -	Absent
PARASITS	: -	Adequate
R.B.C.	: -	Not Seen
VEG. CELLS	: -	Present
STARCH	: -	Not Seen
MICROPHAGES	: -	Not Seen
FAT GLOBULES	: -	Not Seen
BACTERIAL FLORA	: -	Reduced.
YEAST/MOULDS	: -	Not Seen
SUGAR	: -	Not Seen
OVA/LARVA OF HELMINTUS	: -	Not Seen
CYST.VEG FORMS PROTOZOA	: -	Not Seen
OCCULT BLOOD	: -	Not Seen
PROTOZOA (Cysts/Trohozoites)	: -	Not Seen
HELMINTHES (Ova/Larva)	: -	Not Seen

  
Swayam Prava Pradhan  
MD Pathologist  
Regd. No.9431

**N. B. : THIS REPORT IS NOT MEANT FOR MEDICO LEGAL PURPOSE**

KAMAPALI - GOILUNDI LINK ROAD, NEAR NANDIGHOSH APARTMENT, BERHAMPUR - 760 004 (ODISHA)  
CELL : 943825 1721, 9337859729



New  
**NEELACHALA HOSPITAL**

*A Promise for Life...*

(AN ISO 9001 : 2008 CERTIFIED HOSPITAL)

<b>NAME</b>	<b>RAJENDRA ACHARY</b>	<b>Age/Sex</b>	<b>59Yrs/M</b>
<b>Ref. By.</b>	<b>New Neelachala Hospital</b>	<b>EC No.</b>	<b>154673</b>
<b>Sample.Dt.</b>	<b>26-07-2021</b>	<b>Reporting Dt</b>	<b>28-07-2021</b>

**URINE ANALYSIS REPORT**

**PHYSICAL EXAMINATION**


VOLUME : 10 ML.  
SPECIFIC GRAVITY : 1.018  
COLOUR : PALE YELLOW.  
APPEARANCE : CLEAR.  
TURBIDITY : ABSENT.  
SEDIMENT : ABSENT.  
REACTION : ACIDIC.

**CHEMICAL EXAMINATION**

ALBUMIN : ABSENT.  
SUGAR : NIL.  
PHOSPHATE : ABSENT.  
ACETONE : ABSENT.  
BILE SALT : ABSENT.  
BILE PIGMENT : NEGATIVE.  
UROBILINOGEN : ABSENT.  
CHYLE : ABSENT.  
HAEMATURIA : ABSENT.

**MICROSCOPIC EXAMINATION**

EPITHELIAL CELL : 0 - 3 / H.P.F  
PUS CELL : 2 - 4 / H.P.F  
R.B.C : NIL.  
CAST : NIL.  
CRYSTAL : NIL.  
YEAST : ABSENT.  
OTHERS : ABSENT

  
Swayam Prava Pradhan  
Signature  
MD Pathologist  
Regd. No.9431

**N. B. : THIS REPORT IS NOT MEANT FOR MEDICO LEGAL PURPOSE**

KAMAPALI - GOILUNDI LINK ROAD, NEAR NANDIGHOSH APARTMENT, BERHAMPUR - 760 004 (ODISHA)  
CELL : 9438251721, 9337859729



New  
**NEELACHALA HOSPITAL**

*A Promise for Life...*

(AN ISO 9001 : 2008 CERTIFIED HOSPITAL)

<b>NAME</b>	<b>RAJENDRA ACHARY</b>	<b>Age/Sex</b>	<b>59Yrs/M</b>
<b>Ref. By.</b>	<b>New Neelachala Hospital</b>	<b>EC No.</b>	<b>154673</b>
<b>Sample.Dt.</b>	<b>26-07-2021</b>	<b>Reporting Dt</b>	<b>28-07-2021</b>

**BIOCHEMICAL TEST**

<b><u>TEST</u></b>	<b><u>OBSERVED VALUE</u></b>	<b><u>UNIT</u></b>	<b><u>NORMAL VALUE</u></b>
Fasting Blood Sugar	89.6	mg/dl	70 - 110
Fasting Urine Sugar	0.2	mmol/L	0 - 0.8
2H PPBS	92	mg/dl	> 140
PP Urine Sugar	04	mg/dl	0 - 15
Serum Uric Acid	5.2	mg/dl	3.4 - 7.0
Serum Creatinine	0.8	mg/dl	0.0 - 1.2
Blood Urea Nitrogen	13.5	mg/dl	07 - 20
BUN Ratio	16.9		

**LIPID PROFILE**

<b><u>TEST</u></b>	<b><u>OBSERVED VALUE</u></b>	<b><u>UNIT</u></b>	<b><u>NORMAL VALUE</u></b>
Cholesterol	175	mg/dl	130 - 220
Triglycerides	145	mg/dl	50 - 160
HDL Cholesterol	56.6	mg/dl	35 - 70
LDL Cholesterol	89.4	mg/dl	60 - 130
VLDL	34	mg/dl	25 - 50
Cholesterol/HDL Ratio	3.09	mg/dl	< 4.5
LDL/HDL Ratio	1.58		

**Cancer Test**

<b><u>INVESTIGATION</u></b>	<b><u>RESULT</u></b>	<b><u>UNIT</u></b>	<b><u>NORMAL VALUE</u></b>
Prostate Specific Antigen Test (PSA)	0.2	ng/ml	0 - 3.5

  
Swayam Priya Pradhan  
MD Pathologist  
Regd. No.9431

**N. B. : THIS REPORT IS NOT MEANT FOR MEDICO LEGAL PURPOSE**

KAMAPALI - GOILUNDI LINK ROAD, NEAR NANDIGHOSH APARTMENT, BERHAMPUR - 760 004 (ODISHA)  
CELL : 9438251721, 9337859729



New  
**NEELACHALA HOSPITAL**

*A Promise for Life...*

(AN ISO 9001 : 2008 CERTIFIED HOSPITAL)

<b>NAME</b>	<b>RAJENDRA ACHARY</b>	<b>Age/Sex</b>	<b>59Yrs/M</b>
<b>Ref. By.</b>	<b>New Neelachala Hospital</b>	<b>EC No.</b>	<b>154673</b>
<b>Sample.Dt.</b>	<b>26-07-2021</b>	<b>Reporting Dt</b>	<b>28-07-2021</b>


**LIVER FUNCTION TEST (L.F.T)**

<b>TEST</b>	<b>OBSERVED VALUE</b>	<b>UNIT</b>	<b>NORMAL VALUE</b>
Total Protein	6.4	g/dl	5.5 - 8.0
Albumin	4.3	g/dl	3.5 - 5.0
Globulin	2.10	g/dl	2.0 - 3.0
A/G Ratio	2.05		
S.G.O.T	31	IU/L	5 - 40
S.G.P.T	33	IU/L	5 - 50
G.G.T.P	27	mg/dl	15 - 40
Serum Bilirubin (Total)	0.8	mg/dl	0.3 - 1.0
(Direct)	0.3	mg/dl	0.0 - 0.3
(Indirect)	0.5	mg/dl	0.2 - 0.8
Alkaline Phosphate	148	IU/ML	60 - 170

**Thyroid Test**

<b>TEST</b>	<b>OBSERVED VALUE</b>	<b>UNIT</b>	<b>NORMAL VALUE</b>
T3	0.98	ng/mL	0.6 - 1.81
T4	9.65	ug/dl	4.61 - 14.94
TSH	3.84	IU/ml	0.35 - 5.5

<b>TEST</b>	<b>OBSERVED VALUE</b>	<b>UNIT</b>	<b>NORMAL VALUE</b>
HBA1C	5.4	%	below 6.0%-Normal Value 6.0%-7.0%-Good control 7.0%-8.0%-Fair Control 8.0%-10%-Unsatisfactory Control Above 10%-Poor Control

  
**Swayan Prava Pradhan**  
signature  
MD Pathologist  
Regd. No.9431

**N. B. : THIS REPORT IS NOT MEANT FOR MEDICO LEGAL PURPOSE**

KAMAPALI - GOILUNDI LINK ROAD, NEAR NANDIGHOSH APARTMENT, BERHAMPUR - 760 004 (ODISHA)  
CELL : 9438251721, 9337859729



Resting ECG Report

Patient Name Mr. RAJENDRA ACHARY 59/M

July 28, 2021  
Time: 10:41:14

QT/QTc: 0.404 / 0.435 Sec  
P-QRS-T Axis (16)-(15)-(25) deg

PR Interval: 0.12 sec  
QRS Duration: 0.096 Sec

RR Interval: 0.86 sec

HR: 69 bpm  
BP: 0 / 0 mmHg

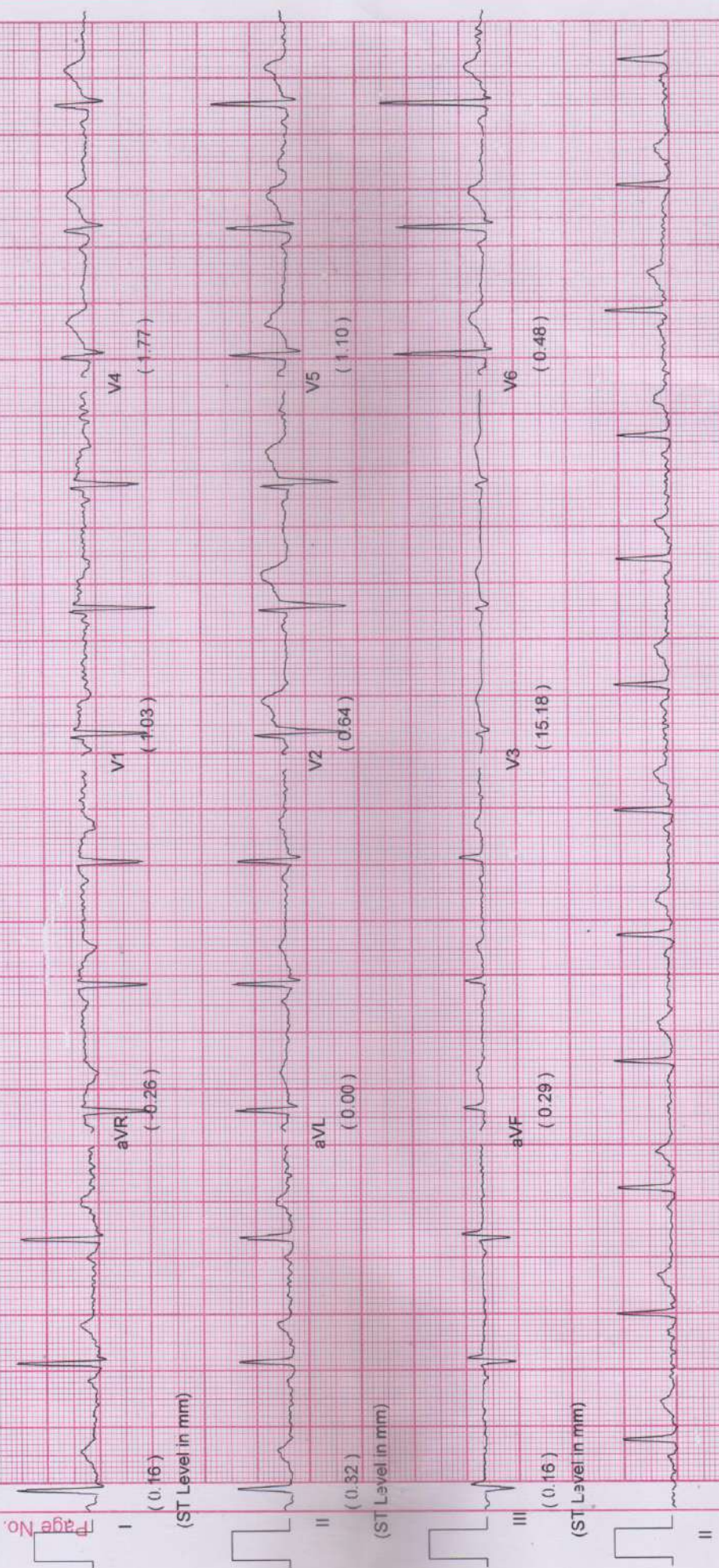

Comments :- PR is normal, normal QRS with normal QT interval, QRS Axis is normal  
Normal ECG

Dr. S. K. Saita (M.D.) D.M.  
Dr. M. C. G. (M.D.) D.M. Cardiology

Date:

**BHABANI DIAGNOSTIC CENTRE**

Goilundi-Kamapalli Road,  
Infront of Nandighos Apartment, Brahmapur  
Mob. : 9078214639, 7008833151

**PATIENTS NAME: RAJENDRA ACHARYA****AGE:59 YRS SEX:M****REFERRED BY : SELF****DATE:28-Jul-2021****X-RAY CHEST PA / VIEW**

- Tracheas is certral.
- Mediastium is central and normal.
- Both lung fields are clear.
- Pulmonary vasculatures are normal.
- Both hila are normal.
- Both cp angels are normal.
- Cardiac shape size are normal .
- Both domes of diaphragm are normal is position.
- Thoracic cage and soft tissue are normal.

**IMPRESSION :NORMAL STUDY.****PROF: S.N.SAHU****CONSULTANT RADIOLOGIST**

NB. : This report is not valid for medico legal purpose

**ULTRA SOUND, DIGITAL X-RAY, VIDEO ENDOSCOPY, ECG, ALL PATHOLOGICAL INVESTIGATION DONE HERE**

28-07-2021-05

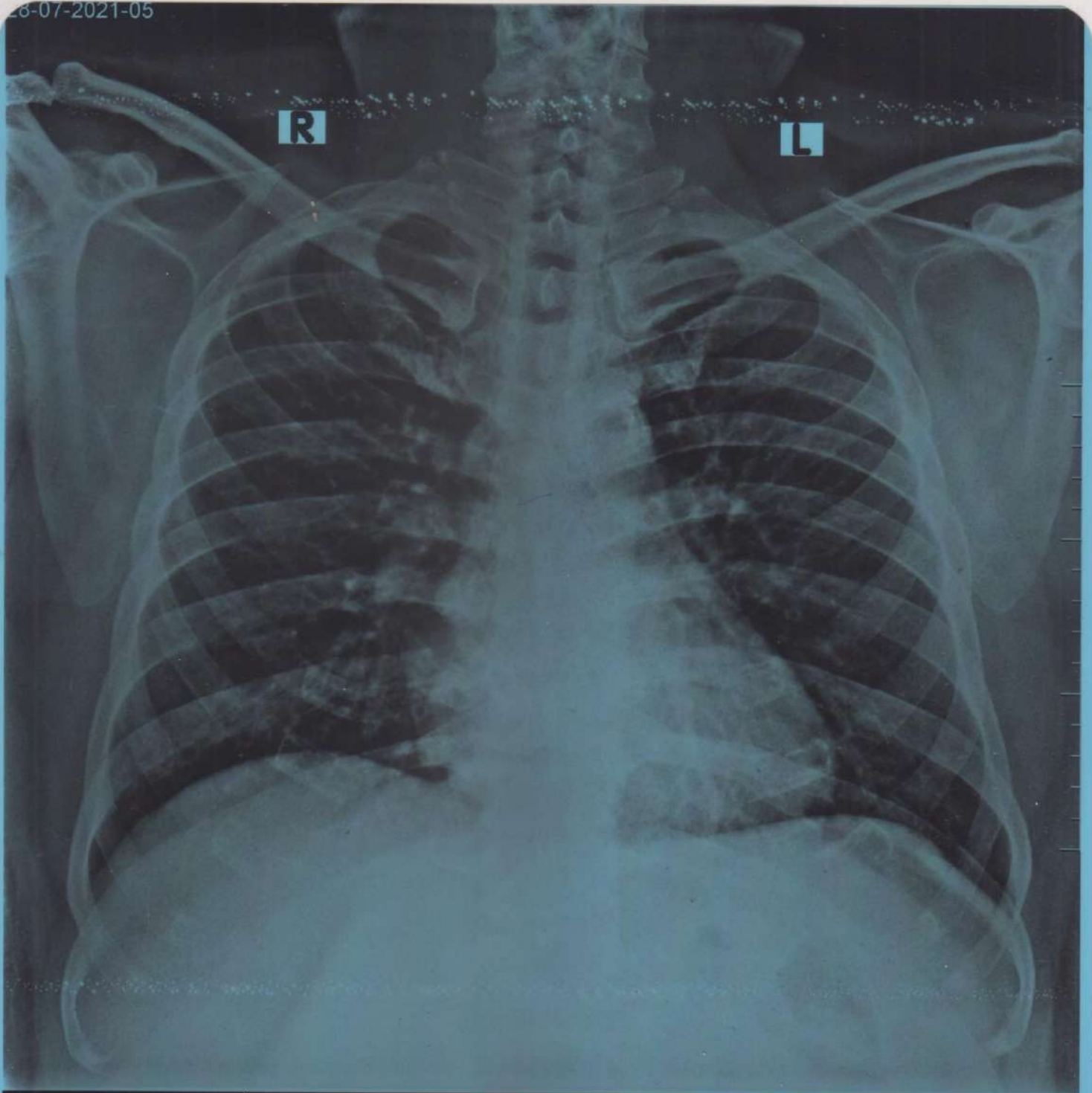

28-07-2021-05 RAJENDRA ACHARYA, (M) AGE-59 YRS (SELF)  
2021.JUL.28 X - RAY CHEST PA VIEW  
BHABANI DIAGNOSTIC CENTER, BERHAMPUR

SC: 57 %



# BHABANI DIAGNOSTIC CENTRE

Goilundi-Kamapalli Road,  
Infront of Nandighos Apartment, Brahmapur  
Mob. : 9078214639, 7008833151

PATIENT NAME : MR.RAJENDRA ACHARJYA

AGE :59 Yrs SEX: M

REFERRED BY :NEELANCHAL HOSPITAL

DATE: 29-Jul-21

## ULTRASOUND EXAMINATION OF WHOLE ABDOMEN

### LIVER:

**Enlarged in size. Measures 17.0 cm  
parenchymal echotexture is increased mildly.**

No focal lesion or IHBR Dilatation is seen. P.V—normal.

### GALL BLADDER:

Normal in shape and size with anechoic lumen.

Wall thickness is normal. CBD-normal.

### PANCREAS:

Normal in size & outline. Parenchymal echo is normal. Pancreatic duct is not dilated.

### KIDNEYS:

Rt. Kidney: Normal in shape and size-10.6 x5.1 cm.

Parenchymal echogenicity is normal. Cortical thickness is normal.

Cortico medullary differentiation is well maintained.

Collecting system appears normal.

No evidence of calculus or any pathological abnormalities is seen.

Lt. Kidney: Normal in shape and size-9.3x4.7cm..

Parenchymal echogenicity is normal. Cortical thickness is normal.

Cortico medullary differentiation is well maintained.

Collecting system appears normal.

No evidence of calculus or any pathological abnormalities is seen.

### SPLEEN:

Normal in size & measures 10.1 cm

Parenchymal echogenicity appears normal.

### URINARY BLADDER:

Normal in outline. Wall thickness is normal.

### PROSTATE:


Normal in size. Vol-14.0cc

Parenchymal echotexture is normal

No free fluid is seen in peritoneal cavity.

### IMPRESSION

- **HEPATOMEGALY WITH GRADE I FATTY INFILTRATION** .

  
DR. B. A. SUBUDHI, M.D  
RADIOLOGIST

Clinical correlation of this report is a must.

