

7389771166

Dr. Animesh Choudhary

MD (Internal Medicine), FCC, FAGE, PGDC, PGCDM, PGDDR
Ex Physician - AIIMS, New Delhi, Fortis Escorts Raipur
Reg. No. CGMC 3583/2011

• मधुमेह • वातरोग • गठियारोग • हृदयरोग • थायराइड • श्वसन रोग • दमा • मोटापा

BP - 130/90
P - 96/ut
H - 164 G.M
SA - 66/dg
BMI - 24.5

Mrs. Neha Choudhary
Age - 37 y/A

28/02/23

BC - 7.9 / 7.91 / 428 / 45
DBS - 93.0 / PP - 111.0
HBA1c - 5.5
FT - 28 / 24 / 86
lipid - 132 / 85 / 72.0
TSH - 4.08
T3 - 1.11
T4 - 7.29

8

--

J

USS - mild splenomegaly
2D Echo - No RWMA

Ad

- In from mykle
- In D12
- HPLC (Sickle cell ! Thalassemia)

Dr. Animesh Choudhary
MD Medicine
Reg. No. CGMC 3583/2011
Apollo Clinic, Raipur



28/02/2023

Mrs. Neha Chawda 37F

UMP = 28 Jan 2023

Bala⁺

Palmar

S. fassili⁻

Iron profile \rightarrow

Q/s - Cr - elongated
animal d/1.57W

Q/v - W-RV MPS \uparrow
2/4 for

Kegel exercises



(Handwritten signature)

25/2/23

S/B Dr. Kuntica Semani

Mr. Neha

Routine ENT examination.

ears }
nose } NAD
throat }



Dr. Sweety Lath

BDS (Cosmetic Dental Surgeon)



Dr. Vivek Lath

Chief Dental Consultant
BDS, MDS, Diplomate (WCOI, Japan)
Professor, MCDRC - Durg
Reg. No. CGDC/14/PG/45

- Consult for : Digital Dentistry • Fixed Teeth • RCT • Dental Implants • Gums Diseases • Dentures • Cosmetic Filling • Tooth Jewellery
- Digital OPG • Braces Treatment • Tooth Removal • Kids Dental Treatment • All Kind of Dental Surgeries

Mrs. Neha Chawla
37/F

25/2/23

C/C - Pt. ETO came for routine checkup.

O/E - Occlusal caries = $\frac{8}{8}$

Pit caries = $\frac{8}{8}$

Stain ++

Calculus +

Adv - Restoration = $\frac{8}{8}$ (8)

- Oral prophylaxis

epc



[Signature]

Apollo Clinic

LICENSEE : SAMRIDHI AROGYAM PVT. LTD.

Apollo Clinic @ Tiara Complex A.T. Classic Near Ashoka Ratan, VIP Estate, Raipur (C.G.)

Email : raipur1@apolloclinic.com

Online appointments: www.askapollo.com | Online reports: https://phr.apolloclinic.com

G2C-800



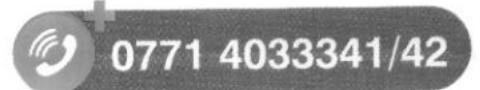

www.apolloclinic.com



Consult For : • UGI एंडोस्कोपी • Colonoscopy • ERCP • एंडोस्कोपी अल्ट्रासाउंड • Piles • दुरबीन द्वारा निगली गई चीजों को निकालना
• पित्त की थैली व नली के कैंसर की जाँच / पथरी का इलाज • पेट्टिक अल्सर • Ascites • H. Pylori Infection

28/2

Ⓢ.

— T. udziv 30mg 80 x 1month

Fibrosan 14/3/23



MRS NEHA
Female 37years

HR : 89 bpm
P : 96 ms
PR : 138 ms
QRS : 98 ms
QT/QTc : 358/436 ms
P/QRS/T : 55/52/-28 °
RV5/SV1 : 1.198/0.738 mV

Diagnosis Information:
Sinus rhythm
Widespread ST-T abnormality is borderline for age and gender
Borderline ECG

Report Confirmed by:

Dr. Animesh Choudhary
MD Medicine
Reg. No. CGMC 3583/2011
Apollo Clinic, Raipur



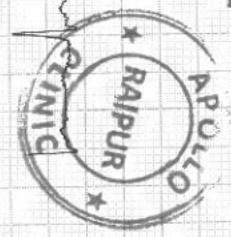

NAME OF PATIENT: MRS. NEHA CHAWDA

AGE 37YRS / FEMALE

REFERRED BY: BOB

DATE: 25/02/2023.

CHEST X - RAY PA VIEW

FINDINGS:

- Both the domes of diaphragm and CP angles are normal.
- Both the hila and mediastinum are normal.
- Both the lung fields are clear. No e/o focal parenchymal lesion.
- Cardio-thoracic ratio is normal.
- Soft tissues and bony cage are unremarkable.

IMPRESSION:

- **NO SIGNIFICANT ABNORMALITY SEEN.**

Advised: Clinical correlation and further evaluation if clinically indicated.



Dr. Zeeshan Ateeb Dani
MBBS, MD
DR. ZEESHAN ATEEB DANI
Reg. No. CGMC-2324/2009 (MD)
CONSULTANT RADIOLOGIST

This report is for perusal of the doctor only not the definitive diagnosis; findings have to be clinically correlated. This report is not for medico-legal purposes.

EXAMINATION OF EYES :- (BY OPHTHALMOLOGIST)

Patient Name Mrs. - Neha Chawda

Date 25/02/23

Sex/Age 37y/M

MR No

Employee Id

EXTERNAL EXAMINATION		NAD		
SQUINT		NO		
NYSTAGMUS		NO		
COLOUR VISION		NORMAL		
FUNDUS:(RE):-	<u>WNL</u>	(LE):-	<u>WNL</u>	
INDIVIDUAL COLOUR IDENTIFICATION		NORMAL		
DISTANT VISION:(RE):-	<u>6/6</u>	(LE):-	<u>6/6</u>	
NEAR VISION:(RE):-	<u>N6</u>	(LE):-	<u>N6</u>	
NIGHT BLINDNESS		NAD		
	SPH	CYL	AXIS	ADD
RIGHT	—————			
LEFT				
REMARKS :-				



Dr. Vikas Mishra
MBBS, MS (Ophthalmologist)
Reg. No. CGMC 621/2006

Patient Name : Mrs. NEHA CHAWDA
UHID/MR No. : FRAI.0000027108
Visit Date : 25-02-2023 15:57
Sample Collected on : 25-02-2023 16:27
Ref Doctor : Bank of Baroda
Emp/Auth/TPA ID : 456453
Sponsor Name : MEDIWHEEL PVT LTD

Age / Gender : 37Y/Female
OP Visit No : FRAIOPV49488
Reported on : 26-02-2023 13:58
Specimen : Whole Blood (Edta)
Pres Doctor: :

PATIENT NAME: MRS. NEHA CHAWDA
REF BY: BOB

AGE / SEX: 37YRS/F
DATE: 25 .02.2023

USG ABDOMEN

Liver: Liver is normal in size smooth in outline & echotexture. IHBR's are not dilated. CBD is not dilated. Portal vein and hepatic veins are normal.

Gall bladder: - Contracted.

Pancreas & Paraaortic Region: Normal.

Spleen: Is mildly in size measures 12.3 cm, and echotexture.

Kidneys	RIGHT	LEFT
SIZE	11X5Cm	12.2x5.4Cm
CORTICAL ECHOGENICITY	Normal	Normal
CORTICOMEDULLARY DIFFERENTIATION	Maintained	Maintained
PCS	Not Dilated	Not Dilated
Any other remarks	Nil	Nil

Urinary bladder: Distended & normal.

Uterus is normal in size (9.2 x 4.9 x 4.8 cm, Vol. – 112.976 cc) and echotexture. Endometrial thickness 5.9 mm.

Right Ovary: Normal in size (3.3 x 2.3 cm), shape and echotexture.

Left Ovary: Normal in size (3.6 x 1.9 cm), shape and echotexture.

No evidence of free fluid in abdomen or pelvis.

IMPRESSION:

- **MILD SPLENOMEGALY**

Advised clinical correlation/further evaluation if clinically indicated.

Patient Name : Mrs. NEHA CHAWDA
UHID/MR No. : FRAI.0000027108
Visit Date : 25-02-2023 15:57
Sample Collected on : 25-02-2023 16:27
Ref Doctor : Bank of Baroda
Emp/Auth/TPA ID : 456453
Sponsor Name : MEDIWHEEL PVT LTD

Age / Gender : 37Y/Female
OP Visit No : FRAIOPV49488
Reported on : 26-02-2023 13:58
Specimen : EDTA Blood
Pres Doctor: :

DEPARTMENT OF LABORATORY MEDICINE

TEST NAME	RESULT	BIOLOGICAL REFERENCE INTERVALS	UNITS
ERYTHROCYTE SEDIMENTATION RATE (ESR) ERYTHROCYTE SEDIMENTATION RATE (ESR) Method: Westergren	45*	00 - 29	mm/hr
BLOOD GROUP AND RH TYPE BLOOD GROUP Method: Slide Test	O	A, B, O, AB	
RH:	Positive	POSITIVE, NEGATIVE	
TEST NAME	RESULT	BIOLOGICAL REFERENCE INTERVALS	UNITS
GLUCOSE - (FASTING) GLUCOSE - (FASTING) Method: REAGENT GRADE WATER	93.0	60 - 120	mg/dl
GLUCOSE - (POST PRANDIAL) GLUCOSE - (POST PRANDIAL) Method: REAGENT GRADE WATER	111.0	70 - 140	mg/dl
KFT - RENAL PROFILE-SERUM BUN : Method: Spectrophotometric	09	7 - 20	mg/dL
Creatinine . Method: Jaffe	0.88	0.6 - 1.2	mg/dL
Uric Acid Method: Enzymatic	3.4	2.6 - 7.2	mg/dL
GLYCOSYLATED HEMOGLOBIN (HBA1C) GLYCOSYLATED HEMOGLOBIN (HBA1C) - WHOLE BLOOD.. Method: TURBIDOMETRY	5.5	Non-diabetic: <= 5.6 Pre-diabetic: 5.7 - 6.4 Diabetic: >= 6.5	%

End of the report

Results are to be correlated clinically

Lab Technician / Technologist
RITU JANGDE

*THIS PAPER IS USED FOR CLINICAL REPORTING PURPOSE ONLY

LICENSEE : SAMRIDHI AROGYAM PVT. LTD.

Apollo Clinic @ Tiara Complex A.T. Classic Near Ashoka Ratan, VIP Estate, Shankar Nagar, Raipur (C.G.)

Email : raipur1@apolloclinic.com | Website : www.apolloclinic.com

Online appointments: www.askapollo.com | Online reports: https://phr.apolloclinic.com



Dr. PRIYANKA R SAHAI
M.B.B.S., MD
1 96918 26363
PATHOLOGIST

0771 4033341/42

Patient Name : Mrs. NEHA CHAWDA
UHID/MR No. : FRAI.0000027108
Visit Date : 25-02-2023 15:57
Sample Collected on : 25-02-2023 16:27
Ref Doctor : Bank of Baroda
Emp/Auth/TPA ID : 456453
Sponsor Name : MEDIWHEEL PVT LTD

Age / Gender : 37Y/Female
OP Visit No : FRAIOPV49488
Reported on : 26-02-2023 13:58
Specimen : Serum
Pres Doctor: :

DEPARTMENT OF LABORATORY MEDICINE

TEST NAME	RESULT	BIOLOGICAL REFERENCE INTERVALS	UNITS
LFT WITH GGT			
TOTAL BILIRUBIN (DPD) Method: Enzymatic	0.7	0.1 - 1.2	mg/dl
DIRECT BILIRUBIN (DPD) Method: Spectrophotometric	0.2	0.05 - 0.3	mg/dl
INDIRECT BILLIRUBIN Method: Spectrophotometric	0.5	0.1 - 1	mg/dl
SGPT/ALT (IFCC) Method: Enzymatic	28	6 - 40	U/L
SGOT/AST (IFCC) Method: Enzymatic	24	6 - 32	U/L
S.ALKALINE PHOSPHATASE Method: Spectrophotometric	86	25 - 147	IU/L
GGT (IFCC) Method: Spectrophotometric	45	5 - 80	U/L
TOTAL PROTEIN (BIURET) Method: Spectrophotometric	6.4	6 - 8	g/dl
ALBUMIN (BCG) Method: Spectrophotometric	4.1	3.5 - 5.0	g/dl
S.GLOBULIN Method: Spectrophotometric	2.3	1.5 - 3.6	g/dl
S.A/G RATIO Method: Spectrophotometric	1.78		

End of the report

Results are to be correlated clinically

Lab Technician / Technologist
RITU_JANGDE


Dr. PRIYANKA R SAHAI
 M.B.B.S, MD
 PATHOLOGIST

Patient Name : Mrs. NEHA CHAWDA
UHID/MR No. : FRAI.0000027108
Visit Date : 25-02-2023 15:57
Sample Collected on : 25-02-2023 16:27
Ref Doctor : Bank of Baroda
Emp/Auth/TPA ID : 456453
Sponsor Name : MEDIWHEEL PVT LTD

Age / Gender : 37Y/Female
OP Visit No : FRAIOPV49488
Reported on : 26-02-2023 13:58
Specimen : Serum
Pres Doctor: :

DEPARTMENT OF LABORATORY MEDICINE

TEST NAME	RESULT	BIOLOGICAL REFERENCE INTERVALS	UNITS
LIPID PROFILE TEST (PACKAGE)			
Total Cholesterol Method: Spectrophotometric	132.0	00 - 200	mg/dl
Triglyceride Method: Spectrophotometric	85.0	60 - 150	mg/dl
HDL Method: Spectrophotometric	43.0	35 - 60	mg/dl
LDL Method: Spectrophotometric	72.0	60 - 130	mg/dl
VLDL Method: Spectrophotometric	17.0	10 - 50	mg/dl
Cholesterol/HDL Method: Spectrophotometric	3.06		

End of the report

Results are to be correlated clinically

Lab Technician / Technologist
RITU_JANGDE



Dr. PRIYANKA R SAHAI
M.B.B.S, MD
PATHOLOGIST

Patient Name : Mrs. NEHA CHAWDA
UHID/MR No. : FRAI.0000027108
Visit Date : 25-02-2023 15:57
Sample Collected on : 25-02-2023 16:27
Ref Doctor : Bank of Baroda
Emp/Auth/TPA ID : 456453
Sponsor Name : MEDIWHEEL PVT LTD

Age / Gender : 37Y/Female
OP Visit No : FRAIOPV49488
Reported on : 26-02-2023 13:58
Specimen : Urine
Pres Doctor: :

DEPARTMENT OF LABORATORY MEDICINE

URINE ROUTINE EXAMINATION

Test	Result	Bio. Ref. Interval
PHYSICAL EXAMINATION:		
Volume of urine	30 ml	
Colour	Pale Yellow	
Specific Gravity	1.010	1.001 - 1.030
Deposit	Absent	Absent
Appearance	Clear	Clear
pH	6.0	5.0 - 7.5
CHEMICAL EXAMINATION:		
Protein	Absent	Absent
Sugar	Absent	Absent
Ketone Bodies	Absent	Absent
Blood	Absent	Absent
Leukocytes	Absent	Absent
Urobilinogen	Absent	Absent
Bili Pigments	Absent	Absent
MICROSCOPIC EXAMINATION:		
Pus Cell	4 - 6	0 - 5 / hpf
Red Blood Cells	Not Seen	0 - 2 / hpf
Epithelial Cells	2 - 4	0 - 5 / hpf
Cast	Not Seen	Not seen
Crystals	Not Seen	Not seen

End of the report

Results are to be correlated clinically

Lab Technician / Technologist
RITU_JANGDE


Dr. PRIYANKA R SAHAI
 M.B.B.S, MD
 PATHOLOGIST



PATIENT DETAILS

NAME:	NEHA CHAWDA	REFERENCE NO:	RWDTFSH010436
D / S / W O:		Age: 37 Yr	Gender: FEMALE
Address:	RAIPUR	Contact No:	
Sample received on:	25/02/2023 @ 21:30	Reported on:	26/02/2023 @ 12:10
Repeat Sample, if any:	NA	Reported on:	NA
Referred by:	APOLLO CLINIC	Hospital / Lab ID:	APOLLO CLINIC

HORMONAL ASSAY

Test	Specimen	Result	Units	Reference Range
# Thyroid Panel, TFT, TOTAL:				
• Triiodothyronine, T3	Blood, Serum	1.11	ng / ml	0.87 – 1.78
• Thyroxine, T4	""	7.29	µg / dL	6.0 – 12.2
• Thyroid stimulating hormone, TSH	""	4.08	µIU / ml	0.4 – 5.0

Indicative Interpretation:

TSH	Free T4	Free or total T3	Probable Inference
High	Normal	Normal	Mild (subclinical) hypothyroidism
High	Low	Low or Normal	Hypothyroidism
Low	Normal	Normal	Mild (subclinical) hyperthyroidism
Low	High or normal	High or normal	Hyperthyroidism
Low	Low or normal	Low or normal	Non-thyroidal illness; pituitary (secondary) hypothyroidism
Normal	High	High	Thyroid hormone resistance syndrome

ECHOCARDIOGRAPHY REPORT

NAME : MRS. NEHA CHAWDA	Age/Sex: 37Yrs/Female	ECG : Sinus Rhythm
OPD/ IPD : OPD	STUDY DATE: 25/02/2023	REGN. NO. : FRAI.0000020604
Ref. By Dr : BOB		

M-Mode Measurements:-

	Patient Value (cm)	Normal Value (cm)		Patient Value (cm)	Normal Value (cm)
Aortic Root Diameter	2.8	2.0 – 3.7	IVS Thickness	ED = 1.0 ES = 1.4	0.6 – 1.1
Aortic Valve Opening	1.8	1.5 – 2.6	PW Thickness	ED = 1.0 ES = 1.4	0.6 – 1.1
LA Dimension	3.1	1.9 – 4.0	RA Dimension	---	2.6
LVID(D)	4.6	3.7 – 5.5	RV Dimension	---	2.6
LVID(s)	2.7	2.2 – 4.0	TAPSE	----	1.6 – 2.6
LV EJECTION FRACTION	> 60%		(NORMAL VALUE: 55 – 60%)		

2D Echo, Color Flow & Doppler Assessment.

- Left Ventricle : LV Size & contractility is Normal, NO RWMA, Calculated EF IS > 60%
- Left Atrium : LA Size Is Normal
- Right Ventricle : Normal
- Right Atrium : Normal
- IAS/IVS : Intact
- Pericardium : Normal, there is no Pericardial Effusion.
- Mitral Valve : E>A , Normal
- Tricuspid Valve : Normal
- Aortic Valve : Normal
- Pulmonary Valve : Pulmonary valve appears normal in morphology.
- Systemic venous : IVC normal in size with normal Inspiratory collapse.
- Diastolic Function : Normal.

FINAL IMPRESSION : NO RWMA AT REST.
 NORMAL LV SYSTOLIC FUNCTION.
 NORMAL CARDIAC CEMBER AND NORMAL VALVES.
 NO I/C CLOT VEGITATION OR PERICARDIAL EFFUSION.



DR. DEEPAN DAS
 MBBS, DIP. CARDIOLOGY
 CONSULTANT DEPT. OF NIC
 49 36310 26363



