भारत सरकार
Government of India



Delnaz Jamshed Elavia
DOB : 30/04/1968
Female



2886 5797 4814

मेरा आधार, मेरी पहचान

Handwritten signature



R
E
P
O
R
T

CID : 2226723276
Name : MRS. ELAVIA DELNAZ JAMSHED
Age / Gender : 54 Years / Female
Consulting Dr. : -
Reg. Location : Swargate, Pune (Main Centre)

Use a QR Code Scanner Application To Scan the Code
Collected : 24-Sep-2022 / 09:16
Reported : 24-Sep-2022 / 14:36

**MEDIWHEEL FULL BODY HEALTH CHECKUP FEMALE ABOVE 40/2D ECHO
CONSULTATION PHYSICIAN**

PARAMETER	RESULTS	BIOLOGICAL REF RANGE	METHOD
CONSULTATION PHYSICIAN	Height 149cm Wight 71kg		

Haematuria - ↑ cholesterol - ab. Beh-cho
- fatty liver
- x-ray - pending,

- Adv.
- Consult family physician
 - low fat diet
 - Repeat urine (R)
 - 2D Echo

Dr. I U BAMB

Dr. I. U. BAMB
F. B. S., M.D. (Medicine)
No. 39452

Name: Elavia Delnaz

Sex / Age: 54yrs / F

CID: 2226723276

Date: 24/9/22

EYE EXAMINATION

VISION

Distance Vision Without Glasses	Right Eye	Left Eye
Distance Vision With Glasses	Right Eye 6/6	Left Eye 6/6
Near Vision Without Glasses	Right Eye	Left Eye
Near Vision With Glasses	Right Eye N/G	Left Eye N/G

GENERAL EXAMINATION:

LIDS
CORNEA
CONJUNCTIVAE
EYE MOVEMENTS
COLOUR VISION



DR L.U. BAMB

M.B.B.S MD (Medicine)

Reg No 39452

SUBURBAN DIAGNOSTICS - SWARGATE, PUNE

Patient Name: ELAVIA DELNAZ JAMSHED
 Patient ID: 2226723276
 Date and Time: 24th Sep 22 10:43 AM



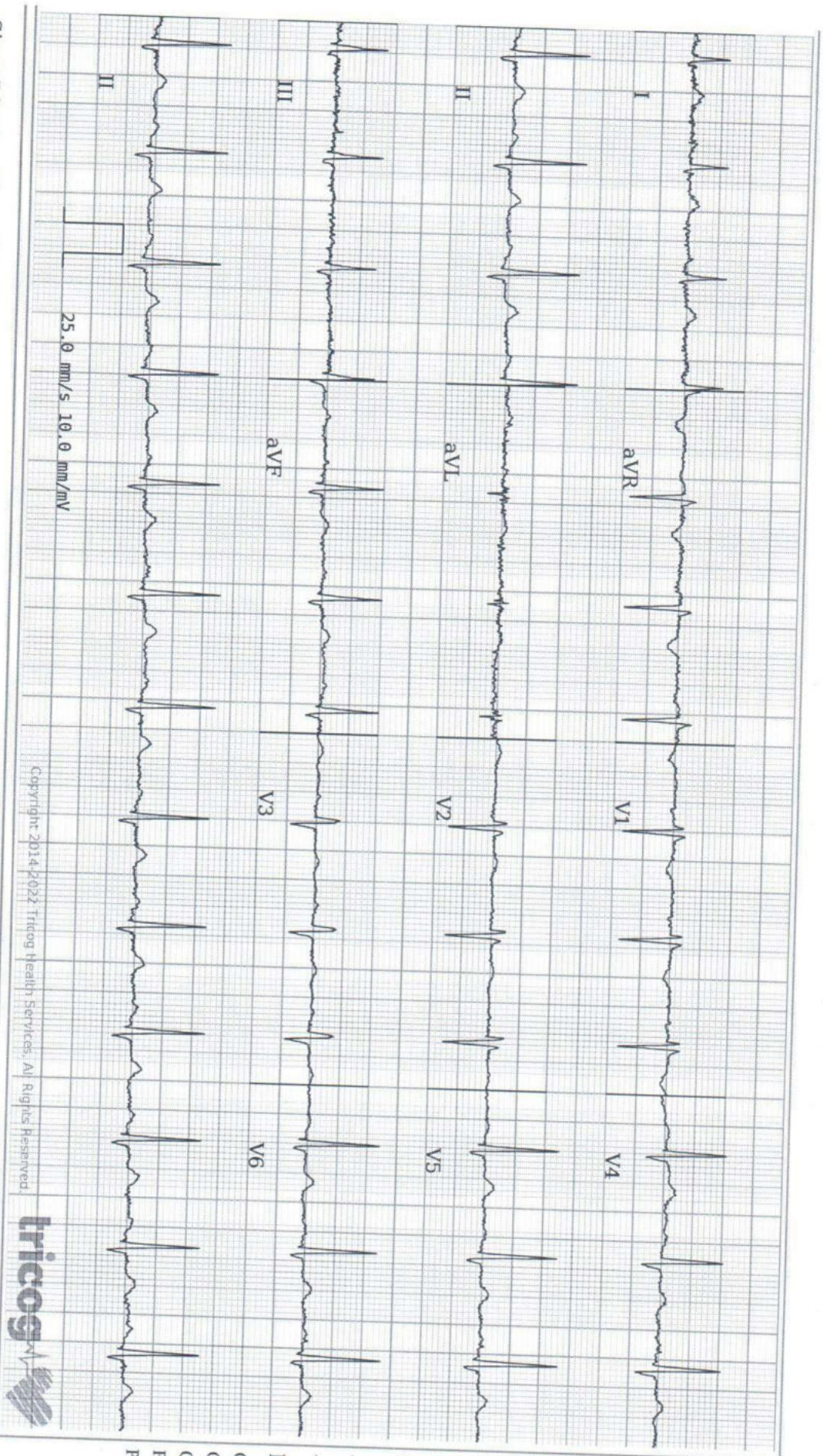

Sinus Rhythm, Normal Axis. RSR' in V1 V2 with ST T slightly depressed in III AVF V5. Please correlate clinically.

SUBURBAN DIAGNOSTICS PVT. LTD.

Shahu College Road, Pune-411 009.
 Tel: 020-41094509



REPORTED BY

Dr. I. U. BANERJEE
 M.B.B.S., M.R.S.H.VARIAL (BAMB)
 M.B.B.S MID (MEDICINE)
 Reg. No. cardiologist 39452

Age	54
Gender	Female
Heart Rate	81
Patient Vitals	
BP:	160/90
Weight:	71 kg
Height:	149 cm
Pulse:	NA
Spo2:	NA
Resp:	NA
Others:	NA
Measurements	
QRSD:	92ms
QT:	386ms
QTc:	448ms
PR:	158ms
P-R-T:	59° 62° 41°

Disclaimer: 1) Analysis in this report is based on ECG alone and should be used as an adjunct to clinical history, symptoms, and results of other invasive and non-invasive tests and must be interpreted by a qualified physician. 2) Patient vitals are as entered by the clinician and not derived from the ECG.

Preventive Health Check-up | Pathology | Digital X-Ray | Sonography | Colour Doppler | Mammography | BMD (DXA Scan) | OPG | ECG | 2D Echo
Stress Test/TMT | Spirometry | Eye Examination | Dental Examination | Diet Consultation | Audiometry | OT Sterility | Water Sterility | Clinical Research

CID	: 2226723276	SID	: 177805476688
Name	: MRS.ELAVIA DELNAZ JAMSHED	Registered	: 24-Sep-2022 / 09:14
Age / Gender	: 54 Years/Female	Collected	: 24-Sep-2022 / 09:14
Ref. Dr	: -	Reported	: 24-Sep-2022 / 12:20
Reg.Location	: Swargate, Pune (Main Centre)	Printed	: 24-Sep-2022 / 12:20

USG WHOLE ABDOMEN

LIVER: Normal in size (measures 13.8 cms) and **shows generalised increased echogenicity**. No IHBR dilatation. Hepatic veins appear normal.Portal vein and common bile duct show normal caliber.

GALL BLADDER: Partially distended. No evidence of any pericholecystic collection.

PANCREAS: Normal in size and echotexture. Pancreatic duct is normal.

SPLEEN: Normal in size and echopattern. No focal lesion. Splenic vein is normal.

RIGHT KIDNEY: Measures 9.1 x 4.0 cm. Normal in size and echogenicity. No calculus or hydronephrosis. Corticomedullary differentiation is maintained.

LEFT KIDNEY: Measures 9.1 x 4.3 cm. Normal in size and echogenicity. No calculus or hydronephrosis. Corticomedullary differentiation is maintained.

Retroperitonium and flanks obscured due to bowel gas.
Prominent bowel loops seen in the abdomen.

Paraaortic and paracaval region appears to be normal.
No evidence of lymphnodes noted.
No free fluid in abdomen.


URINARY BLADDER: Well distended. No calculi. Wall thickness is normal.

UTERUS: Not visualised -post operative status.

IMPRESSION: Normal size liver with grade I fatty changes.

Clinical correlation is indicated.

*** End Of Report ***


Dr.NIKHIL JOSHI
MBBS, DMRE
CONSULTANT RADIOLOGIST

Preventive Health Check-up | Pathology | Digital X-Ray | Sonography | Colour Doppler | Mammography | BMD (DXA Scan) | OPG | ECG | 2D Echo
Stress Test/TMT | Spirometry | Eye Examination | Dental Examination | Diet Consultation | Audiometry | OT Sterility | Water Sterility | Clinical Research

CID : 2226723276
Name : MRS.ELAVIA DELNAZ JAMSHED
Age / Gender : 54 Years/Female
Ref. Dr : -
Reg.Location : Swargate, Pune (Main Centre)

SID : 177805476688
Registered : 24-Sep-2022 / 09:14
Collected : 24-Sep-2022 / 09:14
Reported : 24-Sep-2022 / 17:42
Printed : 24-Sep-2022 / 17:42

R
E
P
O
R
T

X-RAY CHEST PA VIEW

Few thin fibrotic lesions are seen in left lower zone.
Other lung fields are clear with no parenchymal lesion.
The cardiothoracic ratio is maintained and the cardiac outline is normal
The domes of the diaphragm are normal.
The cardio and costophrenic angles are clear.
Bony thorax is normal.

IMPRESSION:

Few thin fibrotic lesions are seen in left lower zone.
No other significant abnormality detected.

*** End Of Report ***


Dr. ANURADHA KELKAR
M.D (Radiologist)

Dr. ANURADHA KELKAR
MD Radiologist
Reg. No. 42497

PRECISE TESTING - HEALTHIER LIVING
Preventive Health Check-up | Pathology | Digital X-Ray | Sonography | Colour Doppler | Mammography | BMD (DXA Scan) | OPG | ECG | 2D Echo
Stress Test/TMT | Spirometry | Eye Examination | Dental Examination | Diet Consultation | Audiometry | OT Sterility | Water Sterility | Clinical Research

CID : 2226723276
Name : MRS.ELAVIA DELNAZ JAMSHED
Age / Gender : 54 Years/Female
Ref. Dr : -
Reg.Location : Swargate, Pune (Main Centre)

SID : 177805476688
Registered : 24-Sep-2022 / 09:14
Collected : 24-Sep-2022 / 09:14
Reported : 24-Sep-2022 / 18:44
Printed : 24-Sep-2022 / 18:44

MAMMOGRAPHY

Both mammograms have been performed with cranio-caudal (CC) and medio-lateral oblique (MLO) views. Predominantly fatty pattern is noted in both breasts. Left breast upper outer quadrant shows scattered microcalcifications. As compared to previous mammograms dated 19-02-2021 and 17-12-2021, there is no change in these microcalcifications. No evidence of focal asymmetric density / spiculated high density mass lesion / retraction / new cluster of microcalcification is seen. No abnormal skin thickening is seen.

Sonomammography of both breasts show normal parenchymal echotexture. No obvious focal area of altered echoes seen on both sides. No evidence of enlarged axillary lymphnode was seen on either side.

IMPRESSION :

Microcalcifications detected in the previous mammograms dated 19-02-2021 and 17-12-2021 show no change on the present study. No new abnormality is seen on mammography and sonomammography of both breasts.
ACR BIRADS CATEGORY III.

SUGGEST :

Follow up mammography after one year is suggested.
Please bring all the films for comparison.

ACR BIRADS CATEGORY

- [American college of radiology breast imaging reporting and data system].
I Negative _____ IV Suspicious (Indeterminate).
II Benign finding _____ V Highly suggestive of malignancy.
III Probably benign finding.

Investigations have their limitations. They only help in diagnosing the disease in correlation to clinical symptoms and other related tests. Please interpret accordingly.

*** End Of Report ***



han
Dr. ANURADHA KELKAR
M.D (Radiologist)

Dr. ANURADHA KELKAR
MD Radiologist
Reg. No. 42137