

बैंक ऑफ बड़ोदा
Bank of Baroda

नाम
Name **स्मृति वर्मा**
Smriti Verma



इस कार्ड की ए. सी. संख्या
E C Number **163001**

प्रमाणित अधिकारी
Issuing Authority

धारक की हस्ताक्षर
Holder's Signature





Age / Gender: 34/Female
Patient ID: CALI0041682122
Patient Name: Miss. SMRITI VERMA

Date and Time: 21st Jul 21 10:51 AM



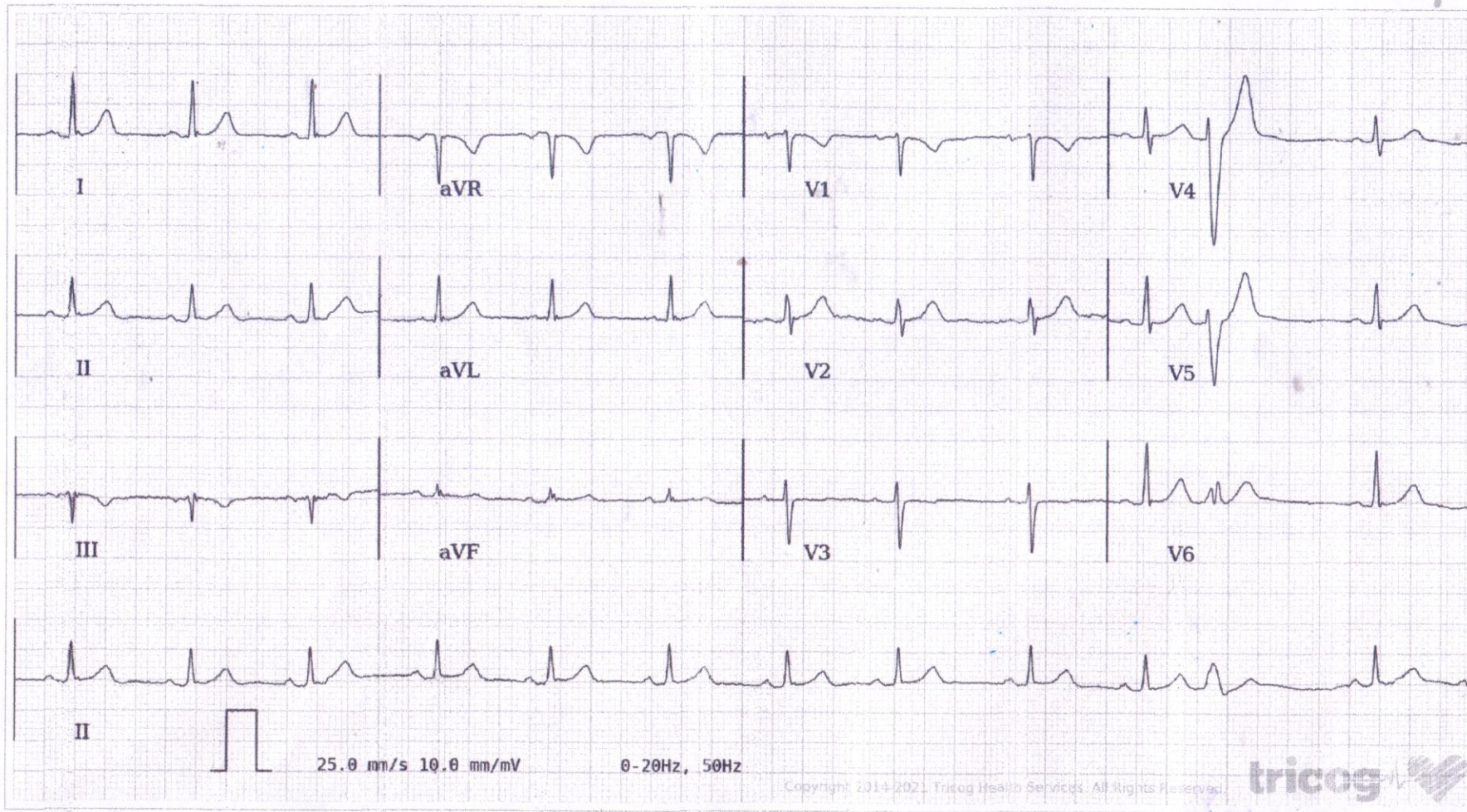

AR: 77 bpm VR: 77 bpm QRSD: 70 ms QT: 352 ms QTc: 398 ms PRI: 140 ms P-R-T: 35° 6° 12°

Sinus Rhythm, Normal Axis, with occasional, Premature Ventricular Complexes. Please correlate clinically.

AUTHORIZED BY

Dr. Charit
MD, DM: Cardiology

REPORTED BY

Dr Prathima S.K

Disclaimer: Analysis in this report is based on ECG alone and should only be used as an adjunct to clinical history, symptoms and results of other invasive and non-invasive tests and must be interpreted by a qualified physician.

63382