Name: _____
_____ yrs _____ cm _____ Kg BP _____

Uttareddy Suman Kumar

[Signature]
WNL



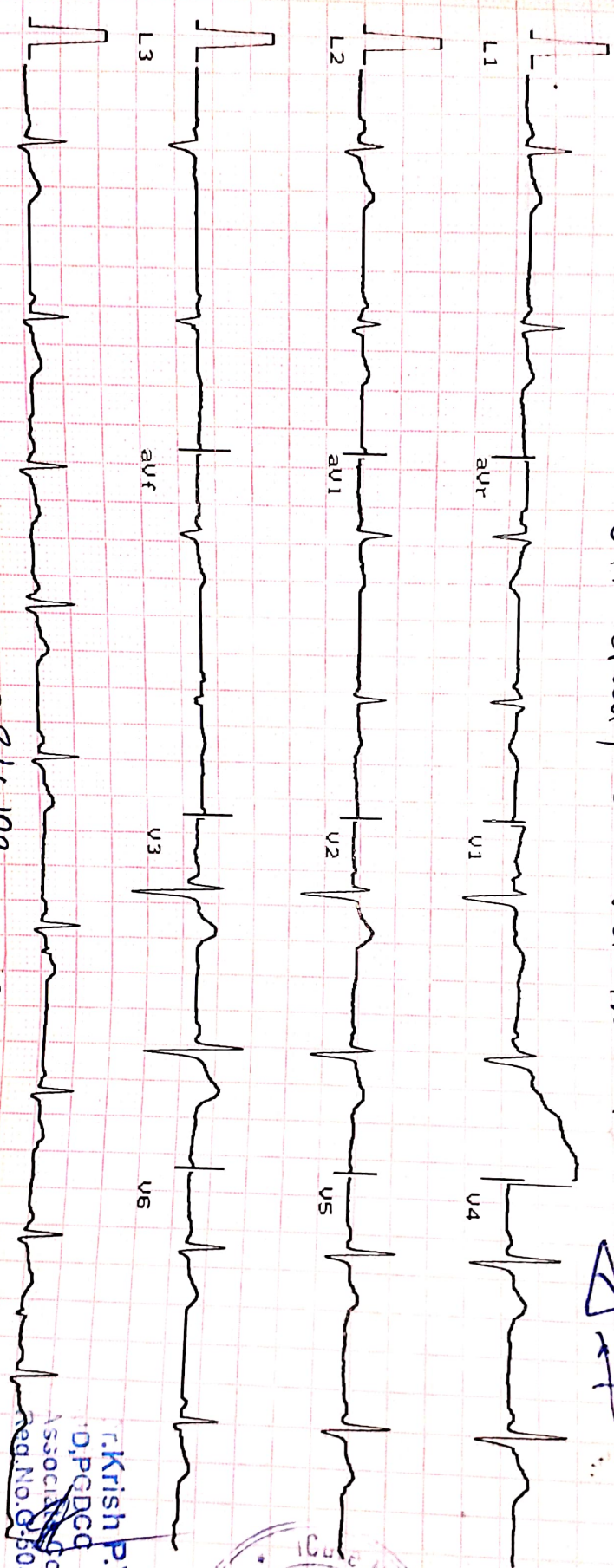

23/4/2022

Ver 1.9 10mm/mV 25mm/sec Time: _____ Date: _____

r. Krish P. Vaidya
D.P.G.D.C.C.
Associate Consultant-Cardiology
Reg. No. G-50510



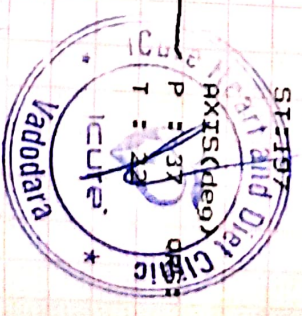

Heart Rate : 70 bpm

INTERVAL (ms)
PR: 102 QRS: 30
QT: 340 QTc: 371



Heart & General Clinic

iCure Heart & Diet Clinic, 402, Epsilon tower, opp Pasha bhai park, Race course, Vadodara

:: PERSONAL HEALTH REPORT ::

NAME Uttarpally Sumant Kumary

DATE 23/04/22.

SR. NO.
SEX. male
AGE 27 yrs
HEIGHT 160cm
WEIGHT 64kg

HISTORY

Present History : NO
Past Illness History : NO Diabetes/Hypertension/Tuberculosis/Asthma/Epilepsy
Past Occupational History : NO
Family History : mother is having diabetes
Personal History : NO
Addiction : NO Tobacco/Gutkha/Smoking/Alcohol

GENERAL EXAMINATION

T.P.R. : 70 b/m B.P. : 130/90 mm Hg :

Pallor/Icterus/Cyanosis/Varicosity/Lymph Nodes/Thyroid/Oedema/NVE/Other :

SYSTEMIC EXAMINATION

R.S. :
C.V.S. :
C.N.S. :
A.S. :
Musculo-skelet System : NAD

E.N.T. Ex. Dental Ex. Skin Ex. Psychic Ex.	ACUITY OF VISION		RT EYE	LT EYE
	Without Glass	DISTANT	6/ <u>7</u>	6/
		Near	6/	6/
	With Glass	DISTANT	6/ <u>6</u>	6/ <u>6</u>
Near		6/ <u>6</u>	6/ <u>6</u>	
COLOUR BLINDNESS				

REMARK

ADVICE

The Worker is FIT/UNFIT for the assigned job.



Dr. Krish P. Vaidya
MD, PGCC
Associate Consultant-Cardiology
Reg.No.G-50510

DR. KRISH VAIDYA

MD G-50510, CIH


बैंक ऑफ बड़ोदा
Bank of Baroda
India's International Bank

नाम
Name उत्तरपल्ली सुमन्त कुमार
UTTARPALLY SUMANTH KUMAR

कार्यकारी पत्र क्र.
E.C. No. 127889




अधिकारी प्राधिकारी
Issuing Authority


हस्ताक्षर के हस्ताक्षर
Signature Holder's

2




B"



INDIAN UNION DRIVING LICENCE
TELANGANA STATE

TS20720150005508

U SUMANTH KUMAR
SATHYANARAYANA
4-7-226/37/A/K
KAMALANAGAR
VIKARABAD
VIKARABAD
RANGA REDDY - 501101



Signature

Issued On: 05/10/2015

Licensing Authority

UNIT OFFICE PARGI



2D Echocardiography & Color Doppler Report

iCure Hear care, 402, Epsilon tower, opp Pasha bhai park, Race course, Vadodara

Patient Name: Mr Sumant kumar Uttarpally

Date: 23 / 04 / 2022

Age, Gender: male - 27 Years

M. Mode Study:

LA	30	IVS	08	PWD	09
AO	25	LVDs	27	LVDD	44

Doppler Study:

Mitral Valve	E: 1.72 A: 0.52
Aortic Valve	1.11
Tricuspid Valve	0.95
Pulmonary Valve	1.42



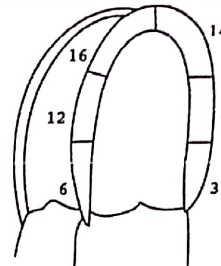

Apical
4 chamber view



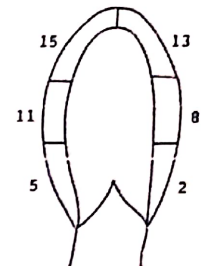

Apical
2 chamber view



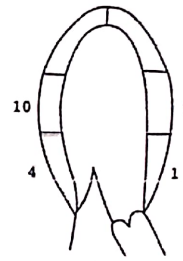

Apical
3 chamber view



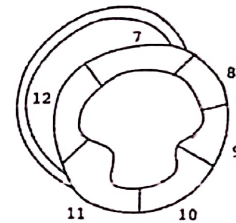

Parasternal short
axis view

Conclusion:

- Normal LV Systolic function
- LVEF: 60 % ,No RWMA
- Cardiac Chambers: Normal
- Diastolic function: Normal
- TR: No PAH: No , RVSP: 15 mmhg
- No MR/MS
- No AR , No AS
- ASD/VSD/PDA/Co-A : No
- No Clots or vegetations found
- IVC: Normal



Dr. Krish P. Vaidya
MD, PGDCC
Associate Consultant-Cardiology
Reg.No.G-50510

Note:

Normal 2D echo report does not rule out cardiac diseases
this report shall not be used for Medico legal purposes,
Clinical Correlation advisable.

Dr. Krish P Vaidya
Consultant Cardiologist, Diabetologist
& General Physician



JKV LABORATORY



Name : SUMANTKUMAR UTTARPALLY
Ref By : ICURE HEART & DIET CLINIC

Age/Sex : 27 Yrs./M
Date : 23/04/2022
Report ID. : 11

EXAMINATION OF URINE

<u>TEST</u>	<u>RESULT</u>	<u>UNIT</u>
Sample	: FASTING	
<u>PHYSICAL EXAMINATION</u>		
Quantity	: 10	mL
Colour	: PALE YELLOW	
Transparency	: CLEAR	
Specific Gravity	: 1.030	
Reaction	: ACIDIC	
Deposits	: ABSENT	
<u>CHEMICAL EXAMINATION</u>		
Albumin	: NIL	
Sugar	: NIL	
Acetone	: ABSENT	
Bile Salts	: ABSENT	
Bile Pigments	: ABSENT	
Urobilinogen	: NORMAL : ~ < 1.0 mg/dL	
Occult Blood	: ABSENT	
Nitrate	: ABSENT	
<u>MICROSCOPIC EXAMINATION</u>		
Pus Cells	: 0-1 / hpf	
RBC	: NIL	
Epithelial Cells	: NIL	
Crystals	: NIL	
Amorphous Phosphate	: NIL	
Cast	: NIL	

END OF REPORT

DR JIGAR SHAH (G23327)
M.D. Pathologist

Time : 7 a.m. to 9.00 p.m. ● Emergency 24 Hrs.

FF-5, Pancham Elite, Khodiyar Nagar, New V.I.P. Road, Vadodra-390 022

8320343731 / 9601969303 ✉ jkvlaboratory2021@gmail.com

Test Report are subject to technical limitations & should be clinically correlated. Laboratory may be contacted whenever required.



JKV LABORATORY



Name : SUMANTKUMAR UTTARPALLY
Ref By : ICURE HEART & DIET CLINIC

Age/Sex : 27 Yrs./M
Date : 23/04/2022
Report ID. : 11

HAEMOGRAM PROFILE

<u>TEST</u>	<u>RESULT</u>
Blood Group	: " B "
Rh Factor (Anti D.)	: " POSITIVE "

BIOCHEMISTRY

FASTING (FBS)


Blood Glucose : 94.0 mg/dL 70 - 110 mg/dL

POST-PRANDIAL

Blood Glucose : 123.0 mg/dL 80 - 140 mg/dL

Done By Fully Auto Analyzer MIURA, A-1004

END OF REPORT


DR JIGAR SHAH (G23327)
M.D. Pathologist

Time : 7 a.m. to 9.00 p.m. ● Emergency 24 Hrs.

FF-5, Pancham Elite, Khodiyar Nagar, New V.I.P. Road, Vadodara-390 022
☎ 8320343731 / 9601969303 ✉ jkvlaboratory2021@gmail.com

Test Report are subject to technical limitations & should be clinically correlated. Laboratory may be contacted whenever required.



JKV LABORATORY



Name : SUMANTKUMAR UTTARPALLY
Ref By : ICURE HEART & DIET CLINIC

Age/Sex : 27 Yrs./M
Date : 23/04/2022
Report ID. : 11

Hb A1C REPORT

TEST

RESULT

UNIT

REFERENCE INTERVAL

Hb A1C - Glycated Hb
Glycated Haemoglobin

: 5.1 %

Non Diabetic : 4.3 - 6.3 %
Good Control : 6.4 - 7.5 %
Moderate Control : 7.5 - 9.0 %
Poor Control : 9.0 % & Above

Avg. Blood Glucose Level

: 104 mg/dL

Estimated Average Glucose
eAG

: 100 mg%

END OF REPORT



DR JIGAR SHAH (G23327)
M.D. Pathologist

Time : 7 a.m. to 9.00 p.m. • Emergency 24 Hrs.

FF-5, Pancham Elite, Khodiyar Nagar, New V.I.P. Road, Vadodara-390 022

☎ 8320343731 / 9601969303 ✉ jkvlaboratory2021@gmail.com

Test Report are subject to technical limitations & should be clinically correlated. Laboratory may be contacted whenever required.

Free Home Service



JKV LABORATORY



FF-5, Pancham Elite, Khodiyar Nagar, New V.I.P. Road, Vadodara-390 022.
8320343731 / 9601969303M jkvlaboratory2021@gmail.com

Patient's Name : SUMANTKUMAR UTTARPALLY
Referred by : I Cure Heart & Diet Clinic
Date : 23/04/2022 22:00

Ref. No. : 1684
Age : 27 Years
Sex : Male

THYROID FUNCTION TEST

Test Name	Result	Units	Biological Reference Interval
Serum T3 :	1.26	ng/ml	[0.60 - 1.81]
Serum T4 :	5.66	µg/dl	[4.50 - 12.6]
Serum TSH : (CHEMILUMINESCENCE)	3.207	µIU/ml	[0.55 - 4.78]

Thyroid stimulating hormone (TSH) is synthesized and secreted by the anterior pituitary in response to a negative feedback mechanism involving concentrations of FT3 (free T3) and FT4 (free T4). Additionally, the hypothalamic tripeptide, thyrotropin-releasing hormone (TRH), directly stimulates TSH production. TSH stimulates thyroid cell production and hypertrophy, also stimulate the thyroid gland to synthesize and secrete T3 and T4.

Quantification of TSH is significant to differentiate primary (thyroid) from secondary (pituitary) and tertiary (hypothalamus) hypothyroidism. In primary hypothyroidism, TSH levels are significantly elevated, while in secondary and tertiary hypothyroidism, TSH levels are low.

TSH levels During Pregnancy :

- First Trimester : 0.1 to 2.5 µIU/mL
- Second Trimester : 0.2 to 3.0 µIU/mL
- Third trimester : 0.3 to 3.0 µIU/mL

Reference : Carl A.Burtis,Edward R.Ashwood,David E.Bruns. Tietz Textbook of Clinical Chemistry and Molecular Diagnostics. 5th Edition. Philadelphia: WB Saunders,2012:2170



DR K.K PATEL

MD (G-20476)

CONSULTANT PATHOLOGIST



JKV LABORATORY



FF-5, Pancham Elite, Khodiyar Nagar, New V.I.P. Road, Vadodara-390 022.
☎ 8320343731 / 9601969303M jkvlaboratory2021@gmail.com

Patient's Name : SUMANTKUMAR UTTARPALLY
Referred by : I Cure Heart & Diet Clinic
Date : 23/04/2022 22:00

Ref. No. : 1684
Age : 27 Years
Sex : Male

BIOCHEMICAL TESTS

Test Name	Result	Units	Biological Reference Interval
Blood Urea :	23.0	mg/dl	10 - 50
Creatinine :	1.06	mg/dl	0.4 - 1.5
Blood Urea Nitrogen :	10.7	mg/dl	0 - 18
Uric Acid :	5.80	mg/dl	3.4 - 7.0


DR K K PATEL
MD (G-20476)
CONSULTANT PATHOLOGIST
(Pathologist)



JKV LABORATORY



FF-5, Pancham Elite, Khodiyar Nagar, New V.I.P. Road, Vadodara-390 022.
8320343731 / 9601969303M jkvlaboratory2021@gmail.com

Patient's Name : SUMANTKUMAR UTTARPALLY
Referred by : I Cure Heart & Diet Clinic
Date : 23/04/2022 22:00

Ref. No. : 1684
Age : 27 Years
Sex : Male

LIVER FUNCTION TEST

Test Name	Result	Units	Biological Reference Interval
S.G.P.T. (ALT) :	33.6	U/L	30- 65
S.G.O.T. (AST) :	30.1	IU/L	[Female: 0 - 31] [Male: 0 - 35]
S. Alkaline Phosphatase :	91	IU/L	[upto 15 yrs Female 50-162] [>20 yrs Female 42 - 141] [>20 yrs Male 53 - 119]
S. Bilirubin (Total) :	0.87	mg/dl	[0.1 to 1.2]
S. Bilirubin (Direct) :	0.30	mg/dl	[0.0 to 0.3]
S. Bilirubin (Indirect) :	0.57	mg/dl	[0.0 to 0.9]
S. Proteins: (Total) :	6.97	gm/dl	[6.6 to 8.8]
S. Albumin :	3.88	gm/dl	[3.5 to 5.2]
S. Globulin :	3.09	gm/dl	[2.5 to 3.0]
A/G Ratio :	1.3		
G.G.T. : (Gamma-Glutamyl Transferase)	56.9	IU/L	[8 to 78]



DR. K. K. PATEL

MD (G-20476)

CONSULTANT PATHOLOGIST



JKV LABORATORY



FF-5, Pancham Elite, Khodiyar Nagar, New V.I.P. Road, Vadodara-390 022.
8320343731 / 9601969303M jkvlaboratory2021@gmail.com

Patient's Name : SUMANTKUMAR UTTARPALLY
Referred by : I Cure Heart & Diet Clinic
Date : 23/04/2022 22:00
Ref. No. : 1684
Age : 27 Years
Sex : Male

LIPID PROFILE

Test Name	Result	Units	Biological Reference Interval
Cholesterol :	164.5	mg/dl	Desirable level/low risk : < 200 Borderline level/moderate risk : 200-250 Elevated level/ high risk : > 250
Triglyceride :	120.1	mg/dl	Normal : <150 Borderline high :150-200 High : > 200
HDL Cholesterol :	51.2	mg/dl	Desirable level/low risk : >60 Borderline level/moderate risk : 35-60 Elevated level/ high risk : <35
LDL Cholesterol :	89.28	mg/dl	Desirable level/low risk : <130 Borderline level/moderate risk : 130-159 Elevated level/ high risk : >159
VLDL :	24.02	mg/dl	Upto 34
Chol./HDL Ratio :	3.2		
LDL/HDL Ratio :	1.7		Desirable level/low risk : 0.5-3.0 Borderline level/moderate risk : 3.0-6.0 Elevated level/ high risk : >6.0
Total Lipids :	649.1	mg/dl	400 - 1000


DR K K PATEL
MD (G-20476)
CONSULTANT PATHOLOGIST



JKV LABORATORY



FF-5, Pancham Elite, Khodiyar Nagar, New V.I.P. Road, Vadodara-390 022.
8320343731 / 9601969303M jkvlaboratory2021@gmail.com

Patient's Name : SUMANTKUMAR UTTARPALLY
Referred by : I Cure Heart & Diet Clinic
Date : 23/04/2022 22:00
Ref. No. : 1684
Age : 27 Years
Sex : Male

HEMOGRAM

Test Name	Result	Units	Biological Reference Interval
Hemoglobin :	16.8	g/dl	[13.0-18.0]
Total RBC Count :	5.28	mill/cmm	[4.7-6.0]
<u>Blood Indices</u>			
P.C.V :	48.2	%	[42-52]
M.C.V. :	91.29	femtolitre	[78-100]
M.C.H. :	31.82	pg	[27-31]
M.C.H.C. :	34.9	g/dl	[32-36]
R.D.W. :	13.0	%	[11.5-14.0]
Total WBC Count :	7320	/cmm	[4000-10000]
Platelet Count :	237000	/cmm	150000-450000
<u>Differential WBC Count</u>			
Polymorphs :	68	%	[60 - 70]
Lymphocytes :	22	%	[20 - 40]
Eosinophils :	04	%	[1 - 4]
Monocytes :	06	%	[2 - 6]
Basophils :	00	%	[0 - 1]
MPV :	8.9		
PDW-CV :	10.7		
PDW-SD :	15.1		
PCT :	0.21		
P-LCR :	19.7		
<u>Erythrocyte Sedimentation Rate</u> [Modified Westergren]			
After 1 hour :	04	mm	[M: 1 - 7 / F: 3 - 12]



DR K K PATEL

Reg. GMD (G-20476)

CONSULTANT PATHOLOGIST


Heart & General Clinic

iCure Heart & Diet Clinic, 402, Epsilon tower, opp Pasha bhai park, Race course, Vadodara

NAME : UTTARPALLY SUMANT KUMAR	AGE: 27 Y/M	DATE : 23/04/2022
--------------------------------	-------------	-------------------

ULTRASOUND WHOLE ABDOMEN
(Screening Only)

Liver is normal in size and shows normal parenchymal reflectivity. No focal lesion is seen. Hepatic veins appear normal. There is no evidence of any dilated intra hepatic biliary radicals.

Portal Vein appears normal in diameter. **Common Bile Duct** is of normal diameter.

Gallbladder is distended with normal wall thickness. There is no evidence of gallstones. No evidence of peri-cholecystic fluid or probe tenderness.

Pancreas is normal in size and shows homogenous reflectivity. There is no evidence of any calcification or ductal dilatation.

Spleen is normal size and shows a homogenous echotexture. There is no evidence of any focal lesion.

Both Kidneys are normal in position and size. They show normal cortical reflectivity and cortico-medullary distinction. Right kidney measures 90x41mm. Left kidney measures 99x48mm. There is no evidence of renal calculi, hydronephrosis or mass seen.

Bladder is well distended and shows normal wall thickness. No evidence of intra-luminal mass or calculi.

Prostate gland is normal in size. It has smooth outlines and normal reflectivity.

There is no evidence of ascites.

No evidence of any gross bowel mass seen.

No evidence of any aorto-caval or mesenteric root lymphadenopathy.

Appendix cannot be imaged. No mass or collection in right iliac fossa.

CONCLUSION: No sonographic abnormality is seen.



DR. MEHUL PRAJAPATI
CONSULTANT RADIOLOGIST




Heart & General Clinic

iCure Heart & Diet Clinic, 402, Epsilon tower, opp Pasha bhai park, Race course, Vadodara

NAME : UTTARPALLY SUMANT KUMAR	AGE : 27 Y/M	DATE : 23/04/2022
--------------------------------	--------------	-------------------

X RAY CHEST (PA)

OBSERVATIONS:

Both the lung fields and apices appear clear.

Both the hilar shadow appears normal.

Cardiac silhouette appears normal.

Both the costophrenic sinuses are clear.

Mediastinal and tracheal shadows are normal.

Both the domes of diaphragm are normal.

Visualized rib cage and clavicle are normal.

COMMENTS:

- **No significant abnormality is seen.**

Mehul Prajapati



**DR. MEHUL PRAJAPATI
CONSULTANT RADIOLOGIST**