



भारत सरकार
Government of India



Issue Date: 10/01/2016



கோபாலகிருஷ்ணன் மீ

Gopalakrishnan M

பிறந்த நாள் / DOB: 23/09/1971

ஆண் / MALE



7893 8591 2075

7893 8591 2075

मेरा **आधार**, मेरी पहचान



भारतीय विशिष्ट पहचान प्राधिकरण

Unique Identification Authority of India



முகவரி: தந்தை / தாய் பெயர்:
மீணாட்சிசுந்தரம், பிளாட் நோ 60 ஸ்ரீலயா
பிளாட், ஷாந்தினிகேட்டன் காலனி 1வது
மெயின் ரோட், மாடம்பாக்கம்,
காஞ்சிபுரம், தமிழ் நாடு, 600126

Print Date: 26/03/2021

Address: S/O: Meenakshisundaram, plot
no 60 srilaya fl, shanthiniketan colony 1st
main road, Madambakkam,
Kancheepuram, Tamil Nadu, 600126



7893 8591 2075



1947



help@uidai.gov.in



www.uidai.gov.in

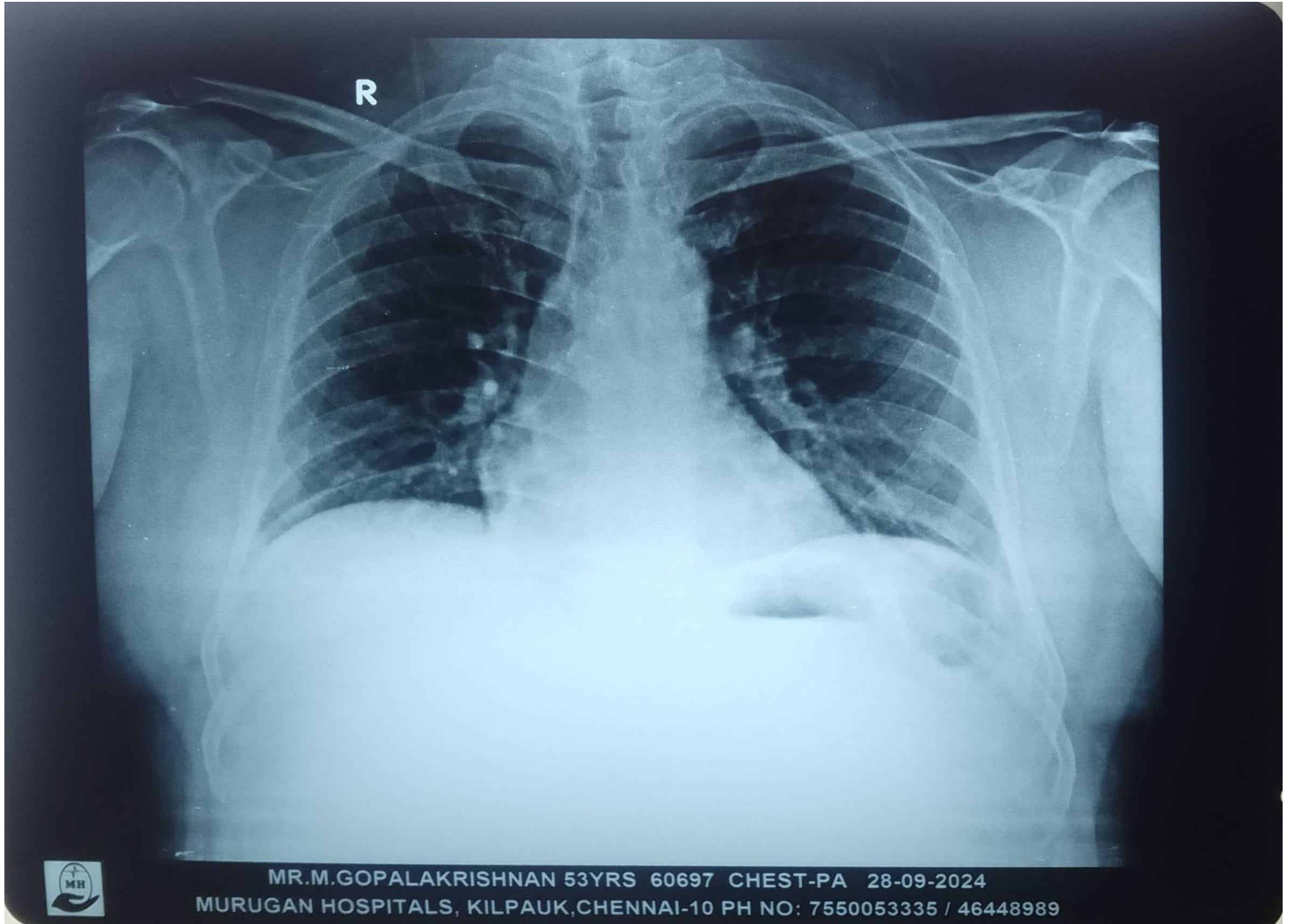

MR.M.GOPALAKRISHNAN 53YRS 60697 CHEST-PA 28-09-2024

MURUGAN HOSPITALS, KILPAUK, CHENNAI-10 PH NO: 7550053335 / 46448989



ID : 2409280003

Name :

Sex :

Divisions :

HR

P Dur / PR int 85 bpm

QRS Dur 97 142ms

QT/QTc int 88 ms

P-QRS-T axis 361/429 ms
44/32/69°

Date/Time: 2024-09-28 09:24

Age

Bp

Bed No.

RV5 SV1

RV5+SV1

RV6 SV2

mmHg

amp 0.840

amp 1.564mV

amp 0.651

Patient ID:

Height

Weight

Hospital No.:

Minnesota Code

4-5-0(avL)

cm

Hospital:

Diagnosis Info

800: Sinus Rhythm

Normal ECG

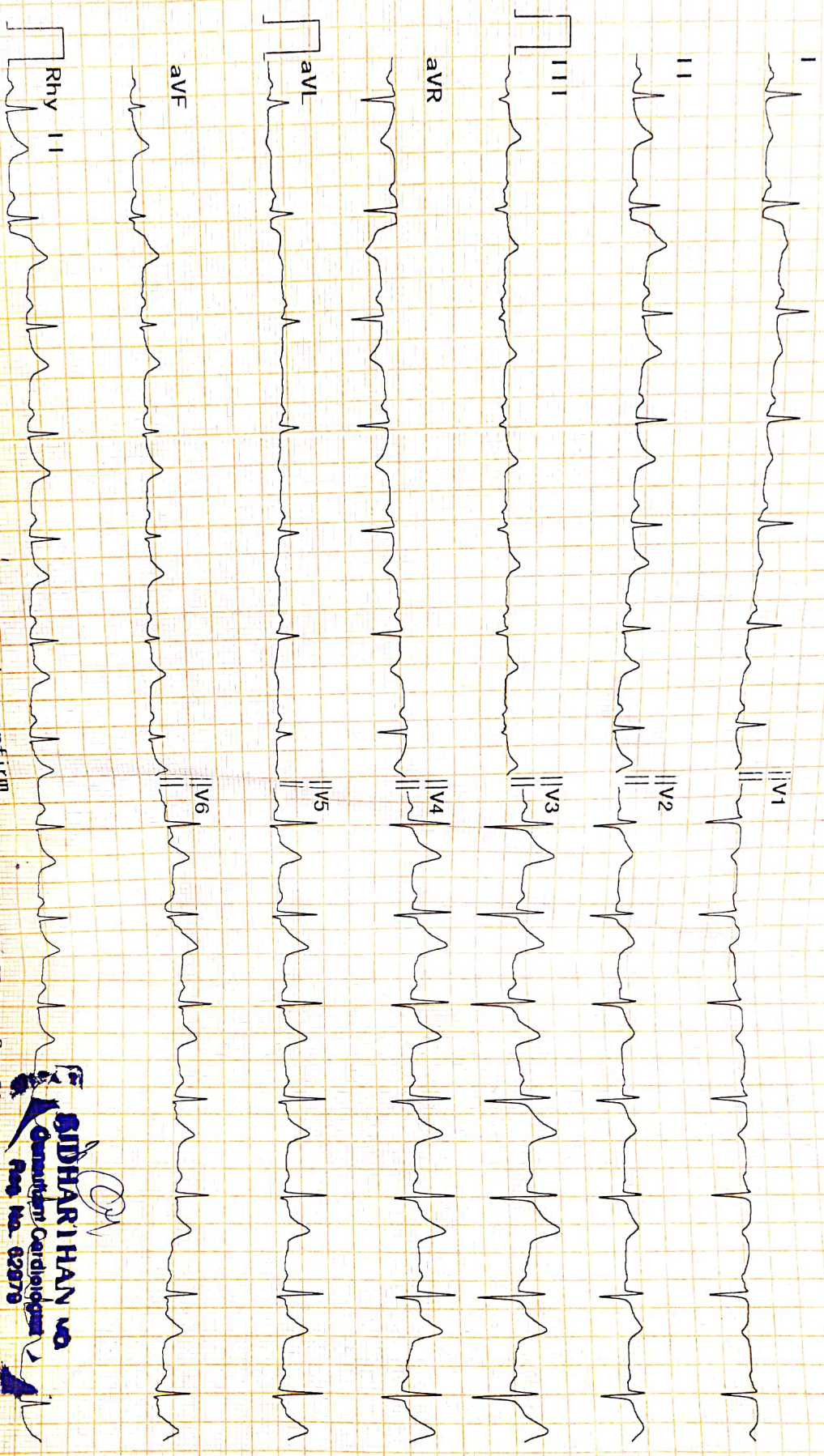

Diagnosis for reference,
AUTO-PRINT 6X2+1R-85bpm

ask your doctor to confirm
10 mm/mV 0.05Hz-25Hz AC-50Hz 25 mm/sec

Confirmed By:

SIDHARTHAN MD
 Cardiology
 Reg No. 02879

MIND MED SYSTEMS



SCAN REPORT

NAME	:MR.M.GOPALAKRISHNAN	PATIENT ID	:MH20240060697
AGE/SEX	:53-Years / Male	IP / OP NO	:OP21097781
CONSULTANT	:DR.ARUN PRAKASH	DATE	:28/09/2024

ULTRA SOUND SCAN OF ABDOMEN

LIVER: Enlarged in size and measures- 15.8 cm and increased in echotexture. No focal lesions are seen. No dilatation of intra-hepatic biliary radicals present. Hepatic veins and IVC appear normal. Portal vein is normal in caliber. Common bile duct is normal in caliber.

GALL BLADDER: Contracted

PANCREAS: Obscured by bowel gas.

PARA AORTIC AREAS: Aorta and IVC appear normal. No evidence of para aortic lymphadenopathy.

SPLEEN: Normal in size. Normal in echotexture. No evidence of focal lesions.

RIGHT KIDNEY: Measures 9.4 x 4.3 cm and is normal in size and echotexture. Cortico medullary differentiation is well maintained. There is no hydronephrosis or mass.

LEFT KIDNEY: Measures 10.3 x 4.4 cm and is normal in size and echotexture. Cortico medullary differentiation is well maintained. There is no calculus or hydronephrosis or mass.

Healing Hearts and Lives

264/125, Kilpauk Garden Road, Kilpauk, Chennai - 600 010. Phone : +91 44 4644 8989 / 75500 53335
Email : muruganhosp@gmail.com | Website : www.muruganhospitals.in

9/28/24, 10:45 AM

Preview

URINARY BLADDER: Minimally distended

PROSTATE: Could not be assessed

No ascites present. No retroperitoneal lymphadenopathy present.

IMPRESSION:

- Mild hepatomegaly with grade II fatty infiltration
- No other significant abnormality detected in the visualized abdominal organs.


CONSULTANT RADIOLOGIST,

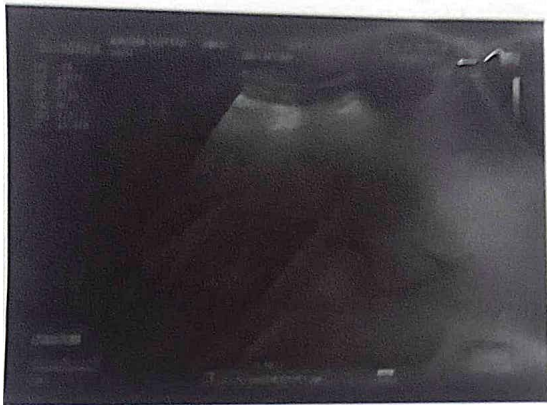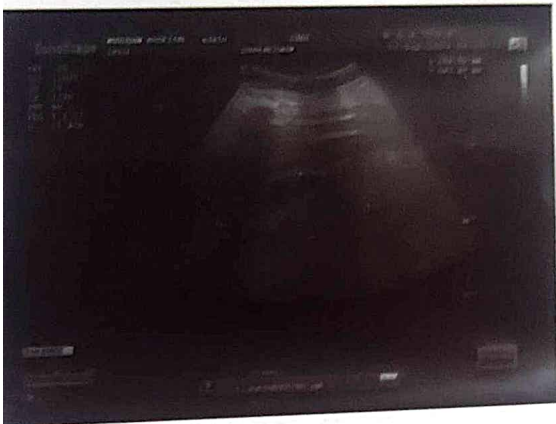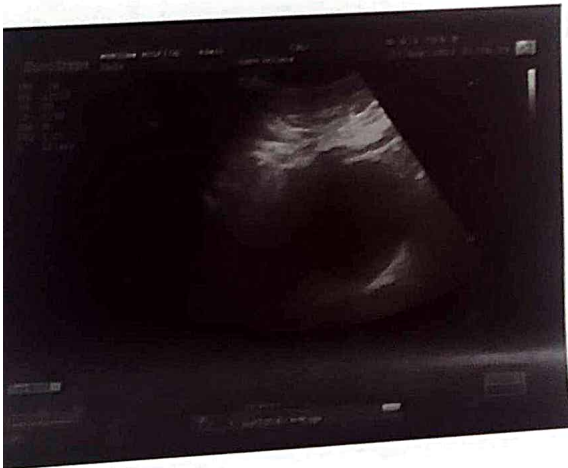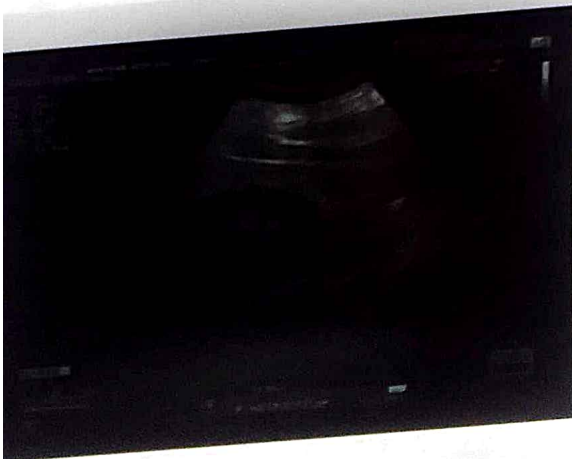



MURUGAN HOSPITALS

HEALING HANDS



ECHO CARDIOGRAM REPORT

NAME: MR.M. GOPALAKRISHNAN

UHIDNO:MH20240058714

AGE&SEX : 53-Years / Male

IP/OP : OUTPATIENT

CONSULTANT: DR. ARUN PRAKASH

DATE : 28/09/2024

2D PLAX (mm)

RV - 27 mm
AO - 23 mm
LA - 33 mm

COLOR DOPPLER

Normal

M-Mode (mm)

IVS - 08 mm
PW - 08 mm
LVD - 33 mm
LVS - 23 mm
EF - 60 %
FS - 31 %

DOPPLER (m/sec)

MITRAL E - 0.3 m/s
MITRAL A - 0.4 m/s
PULMONARY - 0.9 m/s
AORTIC - 1.0 m/s
TRICUSPID - 0.3 m/s

IMPRESSION:

No regional wall motion abnormality
Normal LV Systolic function
Grade I left ventricular diastolic dysfunction
Normal RV function
No pulmonary hypertension
No pericardial effusion
No obvious clot/ Vegetation.



Healing Hearts and Lives

264/125, Kilpauk Garden Road, Kilpauk, Chennai - 600 010.

Phone : +91 44 4644 8989 / 75500 53335 | Email : muruganhosp@gmail.com

Website : www.muruganhospitals.in







MURUGAN HOSPITALS

HEALING HANDS



LAB REPORT

Patient Name : Mr. M.GOPALAKRISHNAN
Age / Gender : 53-Years / Male
UHID ID : MH20240060697
Doctor Name : Dr. ARUN PRAKASH

OP Report No. : INVA2117283
Bill No. : INV2406788
Sample Date : 28/09/2024 - 10:30 AM
Report Date : 28/09/2024 - 03:05 PM

Test Name	Result	Units	Reference Interval
-----------	--------	-------	--------------------

HAEMATOLOGY

COMPLETE BLOOD CELL COUNT(CBC)

HAEMOGLOBIN	14.9	gms/dl	male :13.0 - 17.0 female :12.0 - 15.0
PACKED CELL VOLUME	46.2	%	male : 40 - 50 female : 36 - 46
RBC COUNT	5.09	millions cells/cu.mm	female: 3.8 - 4.8 male : 4.5 - 5.5
TOTAL WBC	8,970	Cells/Cumm	4,000 - 11,000
Differential Count			
NEUTROPHILS	<u>73.4</u>	%	40 - 65
LYMPHOCYTES	<u>20.9</u>	%	30-50
EOSINOPHILS	1.2	%	01-06
MONOCYTES	4.5	%	1-10
BASOPHILS	00	%	0-2
ESR 60 MTS	09	mm	5 - 20
PLATELET COUNT	3.45	Lakhs/cumm	1.5 - 4.5
MCV	90.9	fL	76 - 96
MCH	29.3	pg	27 - 32
MCHC	32.2	gms/dl	30 - 36
BLOOD GROUPING & RH TYPING	"B" POSITIVE		

Page 1 of 4

Healing Hearts and Lives

264/125, Kilpauk Garden Road, Kilpauk, Chennai - 600 010.
Phone : +91 44 4644 8989 / 75500 53335 | Email : muruganhosp@gmail.com
Website : www.muruganhospitals.in



MURUGAN HOSPITALS

HEALING HANDS



LAB REPORT

Patient Name : Mr. M.GOPALAKRISHNAN
Age / Gender : 53-Years / Male
UHID ID : MH20240060697
Doctor Name : Dr. ARUN PRAKASH

OP Report No. : INVA2117283
Bill No. : INV2406788
Sample Date : 28/09/2024 - 10:30 AM
Report Date : 28/09/2024 - 03:05 PM

Test Name	Result	Units	Reference Interval
BIO CHEMISTRY			
BLOOD SUGAR FASTING	98	mgs/dl	70-110
BLOOD SUGAR POST PRANDIAL	<u>198</u>	mgs/dl	80- 160
SERUM URIC ACID	6.3	mg/dl	male 3.1-7.0 , female 2.5-5.6
SERUM CREATININE	1.1	mg/dl	0.6-1.4
LIPID PROFILE			
TOTALCHOLESTEROL	163	mg/dl	< 200
TRIGLYCERIDE	82	mg/dl	< 150
HDL	40	mg/dl	35 - 80
VLDL	16	mg/dl	2 to 30
LDL	107	mg/dl	<130
CHOLESTEROL/ HDL RATIO	4.0	mg/dl	



MURUGAN HOSPITALS

HEALING HANDS



LAB REPORT

Patient Name : Mr. M.GOPALAKRISHNAN
 Age / Gender : 53-Years / Male
 UHID ID : MH20240060697
 Doctor Name : Dr. ARUN PRAKASH

OP Report No. : INVA2117283
 Bill No. : INV2406788
 Sample Date : 28/09/2024 - 10:30 AM
 Report Date : 28/09/2024 - 03:05 PM

Test Name	Result	Units	Reference Interval
LIVER FUNCTION TEST			
BILLIRUBIN(TOTAL)	0.6	mg/dl	0.0 -1.0
BILLIRUBIN(DIRECT)	0.2	mg/dl	0.1- 0.30
BILLIRUBIN(INDIRECT)	0.4	mg/dl	0.2-0.8
SGOT	38	IU/L	0-38
SGPT	<u>47</u>	IU/L	0.0-40
ALKALINE PHOSPHATASE	94	IU/L	40-140
			4-6Years 93-309
			13-15Years 74-390
TOTAL PROTEIN	8.0	gm/dl	6.6-8.7
ALBUMIN	4.2	gm/dl	3.5 - 5.5
GLOBULIN	<u>3.8</u>	gm/dl	2.0-3.5
AG RATIO	1.1		
GAMMA G T	46.0	U/L	< 55 U/ L
BLOOD UREA NITROGEN	17.2	mg/dl	7-21
HBA1C	6.9	%	normal: <6.0 good control: 6.1-7.0 fair control: 7.1- 8.0 poor control:8.1 -10.0 unsatisfactory: >10.0

Healing Hearts and Lives

264/125, Kilpauk Garden Road, Kilpauk, Chennai - 600 010.
 Phone : +91 44 4644 8989 / 75500 53335 | Email : muruganhosp@gmail.com
 Website : www.muruganhospitals.in



MURUGAN HOSPITALS

HEALING HANDS



LAB REPORT

Patient Name : Mr. M.GOPALAKRISHNAN

Age / Gender : 53-Years / Male

UHID ID : MH20240060697

Doctor Name : Dr. ARUN PRAKASH

OP Report No. : INVA2117283

Bill No. : INV2406788

Sample Date : 28/09/2024 - 10:30 AM

Report Date : 28/09/2024 - 03:05 PM

Test Name	Result	Units	Reference Interval
-----------	--------	-------	--------------------

CLINICAL PATHOLOGY

URINE SUGAR (F) NIL

URINE SUGAR (PP) (+)

URINE ROUTINE

COLOUR PALE YELLOW

APPEARANCE CLEAR

REACTION ACIDIC

ALBUMIN NIL

DEPOSITES

PUS CELLS 3 - 4 / HPF

EPI CELLS 1 - 2 / HPF

RBC COUNT NIL / HPF

CAST NIL

CRYSTALS NIL

OTHERS NIL

SHENBAGAVALLI

Verified by

*** End of Report ***



Healing Hearts and Lives

264/125, Kilpauk Garden Road, Kilpauk, Chennai - 600 010.

Phone : +91 44 4644 8989 / 75500 53335 | Email : muruganhosp@gmail.com

Website : www.muruganhospitals.in



MURUGAN HOSPITALS

HEALING HANDS



LAB REPORT

NAME : MR.GOPALAKRISHNANM
PIN :AND24380126316
AGE/GENDER :53Year(s)/Male
REFERRED BY :Dr.ARUNPRAKASH.
CLIENTNAME :MURUGAN HOSPITAL

SAMPLENO :3824102158
COLLECTEDON :28/09/202403:44PM
RECEIVED ON :28/09/202403:44PM
REPORTED ON :28/09/202405:27PM
REPRINTDATE :28/09/202405:28PM

Test	ObtainedValueUnits	Bio.Ref.Intervals
IMMUNOASSAY		
PSA(ProstateSpecificAntigen)-Total, Serum(SERUM,CLIA)	0.22 ng/mL	<=3.1

--EndofReport--

Page1/1


Dr C. Revathi PhD.,
Biochemist

Healing Hearts and Lives

264/125, Kilpauk Garden Road, Kilpauk, Chennai - 600 010.
Phone : +91 44 4644 8989 / 75500 53335 | Email : muruganhosp@gmail.com
Website : www.muruganhospitals.in



MURUGAN HOSPITALS

HEALING HANDS



LAB REPORT

Patient Name : Mr. M.GOPALAKRISHNAN
 Age / Gender : 53-Years / Male
 UHID ID : MH20240060697
 Doctor Name : Dr. ARUN PRAKASH

OP Report No : MHVA2117283
 Bill No. : MHV2406788
 Sample Date : 28/09/2024 - 10:30 AM
 Report Date : 28/09/2024 - 07:17 PM

Test Name	Result	Units	Reference Interval
-----------	--------	-------	--------------------

ENDOCRINOLOGY

T3	0.806	ng/ml	0.52-1.85
T4	8.535	ug/dl	5.0 -13.0 ug/dl
TSH	6.036	uIU/ml	0.39 - 4.76 uIU/ml

KAVIYARASAN

Verified by

*** End of Report ***

Authorized Signature



Healing Hearts and Lives

264/125, Kilpauk Garden Road, Kilpauk, Chennai - 600 010.
 Phone : +91 44 4644 8989 / 75500 53335 | Email : muruganhosp@gmail.com
 Website : www.muruganhospitals.in