

**OUT PATIENT BILL**

UHID	: WHN2.0000331492	Bill Date	: 10-Dec-2022 09:34 AM
Patient Name	: Mrs NIKITA GANGULY	Bill No.	: CCR30329
Age	: 30 Year(s)	Bill Type	: Credit Bill
Sex	: Female	GSTIN No.	: 27AAACW3342G1ZH
Doctor Name	: Dr. WOCKHARDT	SAC Code	: 999312
		Company	: MEDIWHEEL

Sl.No.	Services	Qty./Type	Amount(Rs.)
1	MEDIWHEEL FULL BODY HCU MALE AND FEMALE BELOW 40	1	2200.00
<b>Total Amount</b>			: 2200.00
<b>Net Amount</b>			: 2200.00

Payment to be made in favor of WOCKHARDT HOSPITAL LTD.

(VINAY ZADE)

\* Cancelled items.

**WOCKHARDT HOSPITALS, NAGPUR**

1643, North Ambazari Road, Nagpur - 440 010, Tel : (0712) 6624444, 6624100

Fax : (0712) 2261266 Website : www.wockhardthospitals.com

Registered Office Address :- Wockhardt Towers , BKC , Bandra (East) Mumbai 400051

CIN: U85100MH1991PLC063096

Consultation with Physio

Consult. PHYSIO/DIET/DENTAL

Ophthalm

\_\_\_\_ V \_\_\_\_  
\_\_\_\_

**Blood Pressure** : 130/80 mm of Hg

**Height** : 153 cm

**Weight** : 76 Kg

**Body Mass Index** : 32.47

**EMERGENCY**



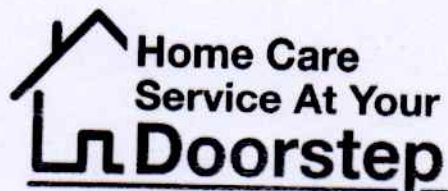

Medicine Delivery at Your Doorstep Call.:  
**07720965555**

**Dr. Dipti Shende**  
MS (Obstetrics & Gynecology)  
DNB (Obstetrics & Gynecology)  
Consultant - Obstetrics & Gynaecology  
Regd. No.: 2009031429

10/12/22

Nilita Ganguly.

Age: 29.

For pap smear.

~~P/S:~~

Advt

LMP: - 24/11/22.

T. AU 9

P/S: - Cx / (4)

1 - oo

X / mth

- weight sedr.
- No Rx, No pm
- HS min daily



**WOCKHARDT HOSPITALS, NAGPUR**

1643, North Ambazari Road, Nagpur - 440033. Tel : (0712) 6624444, 6624100

Fax : (0712) 2261266 Website : www.wockhardthospitals.com

Registered Office Address :- Wockhardt Towers , BKC , Bandra (East) Mumbai 400051

CIN: U85100MH1991PLC063096



7649044777

**Dr. Vaibhav Agrawal**

Consultant- Internal Medicine and Critical Care  
MD (Medicine), PGDC, PGDD & RD  
Regd. No. - 2008/09/3399

**WOCKHARDT**  
HOSPITALS

**LIFE**  
**WINS**

Date: Mrs. Anilata Ji Kumyulam

10/12/22

Name: 29yif

UHID:

Primary Diagnosis:

Acute gas rupture

Chief Complaints: hwnth CP

Rx FHO DM & HTN

Fatty liver

Muscle acid.

PP-161

- Tab Lempine D  
/ ————— o

- wt loss

- Regular Eumm

T-Afebrile / Febrile	___ OF
P-	___ / min
R-	___ / min
B.P.-	___ / ___ mmHg
Pain - Yes / No	_____
Fall Risk : Yes / No	_____

*[Signature]*  
FOLLOW-UP AFTER  
\_\_\_ DAYS



**WOCKHARDT HOSPITALS, NAGPUR**

1643, North Ambazari Road, Nagpur - 440 010. Tel : (0712) 6624444, 6624100

Fax : (0712) 2261266 Website : www.wockhardthospitals.com

Registered Office Address :- Wockhardt Towers , BKC , Bandra (East) Mumbai 400051

CIN: U85100MH1991PLC063096

**DEPARTMENT OF PATHOLOGY TEST REPORT**

UHID	: WHN2.0000331492	Age/Sex: 29(Y)08(M)26(D)/F	Order Date	: 10-Dec-2022
Name	: Mrs NIKITA GANGULY		Order No.	: OPD473115
Con.Doctor	: WOCKHARDT		Report Date	: 10-Dec-2022

**MEDIWHEEL FULL BODY HCU MALE AND FEMALE BELOW 40**

<u>Parameter</u>	<u>Result</u>	<u>Unit</u>	<u>Reference Range</u>
<b><u>COMPLETE BLOOD COUNT (WITH ESR)</u></b>			
Haemoglobin, SLS Method	11.1 *	g%	12-16
Haematocrit, Cumulative Pulse Height	34.9 *	%	37-47
MCV, Calculated	82.1	fl	76-96
MCH, Calculated	26.1 *	pg	27-32
MCHC, Calculated	31.8	%	30-35
RDW-CV, Calculated	13.7	%	12-15
RBC Count, Hydrodynamic Focusing DC	4.25	Million/ui	4-5
TLC Count, Fluorescence Flow Cytometry	9850	Cells/cumm	4000-11000
Neutrophil	63	%	40-70
Lymphocyte	28	%	20-40
Monocyte	07	%	2-8
Eosinophil	02	%	2-6
Basophil	00	%	0-2
Platelet Count, Hydrodynamic Focusing DC	302	Thou/Cumm	150-450
MPV, Calculated	11.4	fl	
Blood ESR, Westergren's Method	33 *	mm/hr	0-20

CBC done on 6-part Sysmex XN-550 haematology analyzer.

ESR done on ALIFAX Roller 20LC ESR analyzer.

\* Indicates test value is outside reference range defined. All such values are rechecked.

*CT*

**Dr. ALKA THOOL, MD-PATH**  
**SENIOR PATHOLOGIST**

92107 ALKA THOOL  
Performed by



**WOCKHARDT HOSPITALS, NAGPUR**

1643, North Ambazari Road, Nagpur - 440 010. Tel : (0712) 6624444, 6624100

Fax : (0712) 2261266 Website : www.wockhardthospitals.com

Registered Office Address :- Wockhardt Towers , BKC , Bandra (East) Mumbai 400051

CIN: U85100MH1991PLC063096



**DEPARTMENT OF PATHOLOGY TEST REPORT**

UHID : WHN2.0000331492	Age/Sex: 29(Y)08(M)26(D)/F	Order Date : 10-Dec-2022
Name : Mrs NIKITA GANGULY		Order No. : OPD473115
Con.Doctor : WOCKHARDT		Report Date : 10-Dec-2022

**MEDIWHEEL FULL BODY HCU MALE AND FEMALE BELOW 40**

<u>Parameter</u>	<u>Result</u>	<u>Unit</u>	<u>Reference Range</u>
Glycosylated Hemoglobin HbA1C, HPLC	5.8	%	Action required:7.0-8.0% Good control: 6.5-7.0% Normal control: 4.8-6.4% Poor control: >8.0%
Estimated Mean glucose	129.18	mg/dl	

Aberrant glycosylated haemoglobin values may be seen in patients with haemoglobinopathies, recent blood transfusion and severe anemias. In such cases, alternative methods of determination of blood glucose is recommended.



**Dr. ALKA THOOL, MD-PATH**  
**SENIOR PATHOLOGIST**

92107 ALKA THOOL  
Performed by



**WOCKHARDT HOSPITALS, NAGPUR**

1643, North Ambazari Road, Nagpur - 440 010.Tel : (0712) 6624444, 6624100

Fax : (0712) 2261266 Website : www.wockhardthospitals.com

Registered Office Address :- Wockhardt Towers , BKC , Bandra (East) Mumbai 400051

CIN: U85100MH1991PLC063096

**DEPARTMENT OF PATHOLOGY TEST REPORT**

UHID	: WHN2.0000331492	Age/Sex: 29(Y)08(M)26(D)/F	Order Date	: 10-Dec-2022
Name	: Mrs NIKITA GANGULY		Order No.	: OPD473115
Con.Doctor	: WOCKHARDT		Report Date	: 10-Dec-2022

**MEDIWHEEL FULL BODY HCU MALE AND FEMALE BELOW 40**

<u>Parameter</u>	<u>Result</u>	<u>Unit</u>	<u>Reference Range</u>
Fasting Blood Sugar, Hexokinase	105	mg/dl	70-115
Urine Sugar (fasting)	Not Detected		
Post Prandial Blood Sugar, Hexokinase	161 *	mg/dl	100-140
Urine Sugar (post Prandial)	NA		
<b><u>LIPID PROFILE</u></b>			
Serum Cholesterol, CHOD-PAP	181	mg/dl	1) Desirable Cholesterol Level: <201 2) Borderline Cholesterol: 200-240 3) High Cholesterol: >240
Serum Triglycerides, GPO-PAP	106	mg/dl	70-200
Serum HDL-Cholesterol, Direct Method	44 *	mg/dl	45-65
Serum VLDL Cholesterol, Calculated	21.20	mg/dl	10-35
Serum LDL Cholesterol, Calculated	115.80	mg/dl	80-130
Serum CHOL/HDL RATIO, Calculated	4.11		1) Low Risk 3.3-4.4 2) Average Risk 4.4-7.1 3) Moderate Risk 7.1-11.0 4) High Risk >11.0

\* Indicates test value is outside reference range defined. All such values are rechecked.

*Dr. Alka Thool*

**Dr. ALKA THOOL, MD-PATH  
SENIOR PATHOLOGIST**

Performed by



**WOCKHARDT HOSPITALS, NAGPUR**

1643, North Ambazari Road, Nagpur - 440 010. Tel : (0712) 6624444, 6624100

Fax : (0712) 2261266 Website : www.wockhardthospitals.com

Registered Office Address :- Wockhardt Towers, BKC, Bandra (East) Mumbai 400051

CIN: U85100MH1991PLC063096



**DEPARTMENT OF PATHOLOGY TEST REPORT**

UHID	: WHN2.0000331492	Age/Sex: 29(Y)08(M)26(D)/F	Order Date	: 10-Dec-2022
Name	: Mrs NIKITA GANGULY		Order No.	: OPD473115
Con.Doctor	: WOCKHARDT		Report Date	: 10-Dec-2022

**MEDIWHEEL FULL BODY HCU MALE AND FEMALE BELOW 40**

<u>Parameter</u>	<u>Result</u>	<u>Unit</u>	<u>Reference Range</u>
Blood Urea Nitrogen, Calculated	8.88	mg/dl	6-20
Serum Creatinine, Jaffe's Kinetic	0.56	mg/dl	0.5-0.9
Serum Uric Acid, Enzymatic	5.91 *	mg/dl	1-5.7
<b><u>LIVER PROFILE</u></b>			
Serum Alkaline Phosphatase, PNP AMP Kinetic	117 *	U/L	35-104
Serum SGOT, UV Kinetic (AST)	28	U/L	1-32
Serum SGPT, UV Kinetic (ALT)	33 *	U/L	1-31
Serum Total Protein, Biuret	7.38	g/dl	6.6-8.7
Serum Albumin, BCG	4.57	g/dl	3.4-4.8
Serum Globulin, Calculated	2.81	g/dl	2-4
Serum Albumin:Globulin Ratio, Calculated	1.63		1-2
Serum Total Bilirubin, Diazo	0.71	mg/dl	0-1.2
Serum Direct Bilirubin, Diazo	0.27	mg/dl	0-0.3
Serum Indirect Bilirubin, Calculated	0.44	mg/dl	0-0.8

\* Indicates test value is outside reference range defined. All such values are rechecked.

*CP*

**Dr. ALKA THOOL, MD-PATH**  
**SENIOR PATHOLOGIST**

Performed by



**WOCKHARDT HOSPITALS, NAGPUR**

1643, North Ambazari Road, Nagpur - 440 010. Tel : (0712) 6624444, 6624100

Fax : (0712) 2261266 Website : www.wockhardthospitals.com

Registered Office Address :- Wockhardt Towers, BKC, Bandra (East) Mumbai 400051

CIN: U85100MH1991PLC063096



**DEPARTMENT OF PATHOLOGY TEST REPORT**

UHID	: WHN2.0000331492	Age/Sex: 29(Y)08(M)26(D)/F	Order Date	: 10-Dec-2022
Name	: Mrs NIKITA GANGULY		Order No.	: OPD473115
Con.Doctor	: WOCKHARDT		Report Date	: 10-Dec-2022

**MEDIWHEEL FULL BODY HCU MALE AND FEMALE BELOW 40**

<u>Parameter</u>	<u>Result</u>	<u>Unit</u>	<u>Reference Range</u>
Serum Total T3, ECLIA	144.3	ng/dL	84.6-201.8
Serum Total T4, ECLIA	9.68	µg/dl	5.13-14.06
Serum TSH, ECLIA	3.49	µIU/mL	0.2-4.2

**Dr. ALKA THOOL , MD-PATH**  
**SENIOR PATHOLOGIST**

Performed by



**WOCKHARDT HOSPITALS, NAGPUR**

1643, North Ambazari Road, Nagpur -440 010, Tel : (0712) 6624444, 6624100  
Fax : (0712) 2261266 Website : www.wockhardthospitals.com  
Registered Office Address :- Wockhardt Towers , BKC , Bandra (East) Mumbai 400051  
CIN: U85100MH1991PLC063096

210  
Perf

**DEPARTMENT OF PATHOLOGY TEST REPORT**

UHID	: WHN2.0000331492	Age/Sex	: 29(Y)08(M)26(D)/F	Order Date	: 10-Dec-2022
Name	: Mrs NIKITA GANGULY	Order No.	: OPD473115	Report Date	: 10-Dec-2022
Con.Doctor	: WOCKHARDT				

**MEDIWHEEL FULL BODY HCU MALE AND FEMALE BELOW 40**

<u>Parameter</u>	<u>Result</u>	<u>Unit</u>
<b><u>URINE ROUTINE &amp; MICROSCOPY</u></b>		
<b><u>Physical Examination</u></b>		
Colour	Pale Yellow	
Appearance	Clear	
<b><u>Urinalysis(Roche UriSys1100)</u></b>		
Specific Gravity	1.010	
PH	6.5	
Leukocytes, microscopy	0.00	/hpf
Erythrocytes, microscopy	0.00	/hpf
Nitrite, urinalyser	Negative	
Protein, urinalyser	Negative	
Glucose, urinalyser	Normal	
Ketone, urinalyser	Negative	
Urobilinogen, urinalyser	Normal	
Bilirubin, urinalyser	Negative	

*Handwritten signature*

**Dr. ALKA THOOL , MD-PATH**  
SENIOR PATHOLOGIST



**WOCKHARDT HOSPITALS, NAGPUR**

1643, North Ambazari Road, Nagpur - 440 010. Tel : (0712) 6624444, 6624100  
 Fax : (0712) 2261266 Website : www.wockhardthospitals.com  
 Registered Office Address :- Wockhardt Towers , BKC , Bandra (East) Mumbai 400051  
 CIN: U85100MH1991PLC063096

921  
Pei



## DEPARTMENT OF PATHOLOGY TEST REPORT

UHID	: WHN2.0000331492	Age/Sex : 29(Y)08(M)26(D)/F	Order Date	: 10-Dec-2022
Name	: Mrs NIKITA GANGULY		Order No.	: OPD473115
Con.Doctor	: WOCKHARDT		Report Date	: 10-Dec-2022

**MEDIWHEEL FULL BODY HCU MALE AND FEMALE BELOW 40**

<u>Parameter</u>	<u>Result</u>
<b><u>STOOL ROUTINE AND MICROSCOPY</u></b>	
<b><u>Physical Examination</u></b>	
Colour	Brown
Consistency	Semisolid
Blood	Absent
Mucus	Absent
<b><u>Chemical Examination</u></b>	
Occult Blood, Modified Guaiac Method	Absent
<b><u>Microscopic Examination</u></b>	
Pus Cells	Occasional
Red Blood Cells	Absent
Cysts	Absent
Ova	Absent

C d

Dr. ALKA THOOL, MD-PATH  
SENIOR PATHOLOGIST **WOCKHARDT HOSPITALS, NAGPUR**

1643, North Ambazari Road, Nagpur - 440 010. Tel : (0712) 6624444, 6624100

Fax : (0712) 2261266 Website : www.wockhardthospitals.com

Registered Office Address :- Wockhardt Towers, BKC, Bandra (East) Mumbai 400051

CIN: U85100MH1991PLC063096

**DEPARTMENT OF RADIOLOGY**

UHID	: WHN2.0000331492	Age/Sex	: 30 Year(s)/F	Order Date	: 10-Dec-2022
Name	: Mrs NIKITA GANGULY	Order No.	: OPD473115	Report Date	: 10-Dec-2022
Con.Doctor	: WOCKHARDT				

**MEDIWHEEL FULL BODY HCU MALE AND FEMALE BELOW 40****USG ABDOMEN WITH PELVIS**

Real time sonography of the abdomen and pelvis was performed using the 3.5 MHz transducer.

The liver shows a bright echotexture suggesting fatty infiltration. No focal parenchymal lesion noted. Intrahepatic biliary tree and venous radicles are normal.

The portal vein and CBD appear normal in course and calibre.

The gall bladder is normal in size with a normal wall thickness and there are no calculi noted within.

The pancreas is normal in size and echotexture. No evidence of focal lesion or calcification or duct dilatation seen.

The spleen is normal in size and echotexture.

Both kidneys are normal in size, position and echogenicity.

Cortical thickness and corticomedullary differentiation are normal.

No hydronephrosis or calculi noted.

The bladder is normal in contour, capacity and wall thickness.

No vesical calculi noted.

The uterus is normal in size and anteverted in position.

Myometrial echotexture is homogenous. No focal lesions seen.

Endometrial echocomplex is central in position and 6 mm in thickness.

Both ovaries are normal in size and echogenicity.

No adnexal mass lesion seen.

There is no evidence of free fluid in pouch of Douglas.

There is no evidence of ascites.

Impression:-

Fatty infiltration of liver.

Dr. PREETI CHOUDHARY JAIN

M.B.B.S,DMRE  
RADIOLOGIST



**WOCKHARDT HOSPITALS, NAGPUR**

1643, North Ambazari Road, Nagpur - 440 010, Tel : (0712) 6624444, 6624100

Fax : (0712) 2261266 Website : [www.wockhardthospitals.com](http://www.wockhardthospitals.com)

Registered Office Address :- Wockhardt Towers , BKC , Bandra (East) Mumbai 400051

CIN: U85100MH1991PLC063096



**DEPARTMENT OF RADIOLOGY**

UHID	: WHN2.0000331492	Age/Sex	: 30 Year(s)/F	Order Date	: 10-Dec-2022
Name	: Mrs NIKITA GANGULY	Order No.	: OPD473115	Report Date	: 10-Dec-2022
Con.Doctor	: WOCKHARDT				

**MEDIWHEEL FULL BODY HCU MALE AND FEMALE BELOW 40**  
**XR CHEST PA**

Both lung fields are clear.

The costophrenic angles and domes of diaphragm appear normal.

No hilar or mediastinal lesion seen.

Cardiac silhouette is within normal limits.

Visualised bony thorax and soft tissues appear normal.

Impression:

Normal Chest X-Ray.

**Dr. PREETI CHOUDHARY JAIN**

**M.B.B.S,DMRE**  
**RADIOLOGIST**



WOCKHARDT HOSPITALS, NAGPUR

1643, North Ambazari Road, Nagpur - 440 010. Tel : (0712) 6624444, 6624100

Fax : (0712) 2261266 Website : www.wockhardthospitals.com

Registered Office Address :- Wockhardt Towers, BKC, Bandra (East) Mumbai 400051

CIN: U85100MH1991PLC063096

**2D ECHOCARDIOGRAPHY & DOPPLER REPORT**

Name : Miss. Nikita Ganguly      Age / Sex : 30 yrs / Female  
Done by : Dr. Dinesh Padole      Date : December 10, 2022  
UHID NO : 331492      OPD

**2D Echo :**

**CHAMBERS** → Normal in size  
**RWMA** → No RWMA  
**LVEF** → 62 %  
**VALVES** → Valves are normal structurally  
**SEPTAE** → Intact  
**PERICARDIUM** → No pericardial effusion  
**CLOTS/VEGETATIONS** → Absent  
**IVC** → Normal


**DOPPLER**

**E > A**  
**Flow across valves** → Normal

**CONCLUSION :**

Good LV systolic function  
LVEF – 62 %  
No regional wall motion abnormality is present  
No diastolic dysfunction  
No pulmonary hypertension

**Dr. Dinesh Padole**  
MBBS, MD (Gen. Med.), DNB (Cardiology)  
Consultant – Interventional Cardiologist



**WOCKHARDT HOSPITALS, NAGPUR**

1643, North Ambazari Road, Nagpur - 440 010, Tel : (0712) 6624444, 6624100

Fax : (0712) 2261266 Website : www.wockhardthospitals.com

Registered Office Address :- Wockhardt Towers , BKC , Bandra (East) Mumbai 400051

CIN: U85100MH1991PLC063096


Name : Nikita Ganguly  
Age : 30 Sex : F Date : 10/12/22

**Fundus Examination**

**(DIRECT OPHTHALMOSCOPY)**

	Right	Left
<b>Media</b>	clear	clear
<b><u>Optic Disc</u></b>		
Colour	WNL	WNL
Size	WNL	WNL
Shape	Round	Round :
Margin	well defined	well defined
NRR	0.3	0.3
C:D		
<b><u>Blood Vessels</u></b>		
A: V ratio	2:3	2:3
Abnormalities	-	-
<b><u>Macula</u></b>		
FR	+	+
Abnormalities	-	-
<b><u>Periphery</u></b>	(B9) WNL as far as seen	
<b><u>Impression</u></b>	(B9) fundus WNL	

  
**DR. SANYOGITA JOSHI**  
Consultant - Ophthalmology

9960993063





mrs nikita

10-Dec-22 11:10:12 AM

Wockhardt Hospital, Nagpur

Cathlab - Daycare

Rate 83 . Age not entered, assumed to be 50 years old for purpose of ECG interpretation  
 . Sinus rhythm.....normal P axis, V-rate 50-99  
 PR 143 . Minimal ST depression, inferior leads.....ST <-0.04mV, II III aVF  
 . Baseline wander in lead(s) V6  
 QRSD 100  
 QT 353  
 QTc 415

--AXIS--  
 P 47  
 QRS 62  
 T 14

12 Lead; Standard Placement

- OTHERWISE NORMAL ECG -

Unconfirmed Diagnosis

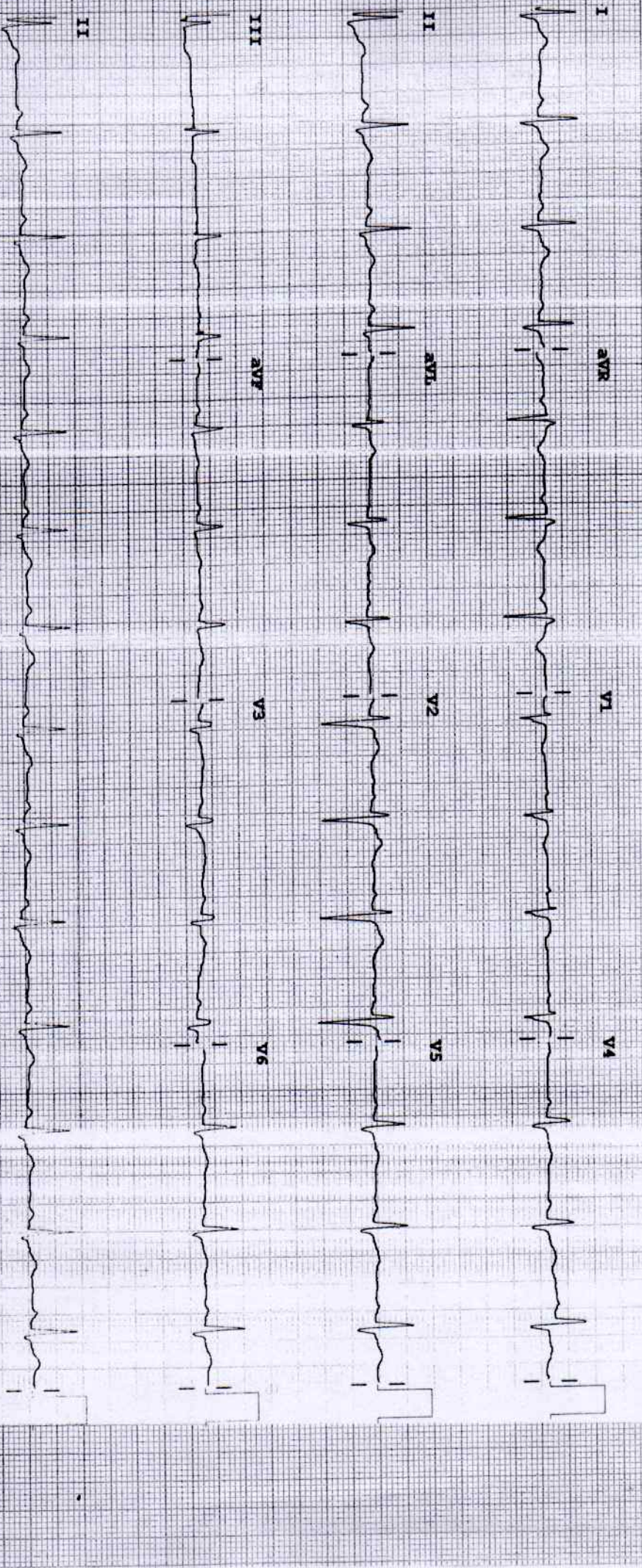

Device:

Speed: 25 mm/sec

Limb: 10 mm/mV

Chest: 10.0 mm/mV

F 50 ~ 0.50-100 Hz IV

PH100B CL

M 3708A

P?

62130