

**DEPARTMENT OF LABORATORY MEDICINE**

Final Report

Patient Name : Mr Mahendrakumar Parsottamdas Parmar MRN : 12510000234078 Gender/Age : MALE , 43y (23/08/1979)

Collected On : 17/03/2023 11:41 AM Received On : 17/03/2023 11:41 AM Reported On : 17/03/2023 12:15 PM

Barcode : 312303170114 Specimen : Plasma Consultant : Dr. Joozer Rangwala(GENERAL MEDICINE)

Sample adequacy : Satisfactory Visit No : OP-001 Patient Mobile No : 8460277532

**BIOCHEMISTRY**

Test	Result	Unit	Biological Reference Interval
Post Prandial Blood Sugar (PPBS) (Colorimetric)	174 H	mg/dL	70.0-140.0

--End of Report--

*Patel*

Dr. Himanshu Patel  
M.D(Path) Jr.Consultant  
Pathology

**Note**

- Abnormal results are highlighted.
- Results relate to the sample only.
- Kindly correlate clinically.



**DEPARTMENT OF LABORATORY MEDICINE**

Final Report

Patient Name : Mr Mahendrakumar Parsottamdas Parmar MRN : 12510000234078 Gender/Age : MALE , 43y (23/08/1979)

Collected On : 17/03/2023 09:17 AM Received On : 17/03/2023 09:21 AM Reported On : 17/03/2023 11:04 AM

Barcode : 342303170009 Specimen : Urine Consultant : Dr. Joozer Rangwala(GENERAL MEDICINE)

Sample adequacy : Satisfactory Visit No : OP-001 Patient Mobile No : 8460277532

**CLINICAL PATHOLOGY**

Test	Result	Unit	Biological Reference Interval
<b>URINE ROUTINE &amp; MICROSCOPY</b>			
<b>PHYSICAL EXAMINATION</b>			
Volume	20	ml	-
Colour	Colourless	-	-
Appearance	Clear	-	-
<b>CHEMICAL EXAMINATION</b>			
pH(Reaction)	6.5	-	5.0-9.0
Sp. Gravity	1.010	-	1.005-1.030
Protein	Negative	-	Negative
Urine Glucose	Negative	-	Negative
Ketone Bodies	Negative	-	Negative
Bile Salts	Negative	-	Negative
Bile Pigment (Bilirubin)	Negative	-	Negative
Urobilinogen	Normal	-	-
<b>MICROSCOPIC EXAMINATION</b>			
Pus Cells	Nil	/hpf	0-2
RBC	Nil	/hpf	0-3
Epithelial Cells	Nil	/hpf	0-5

Page 1 of 2

**Narayana Multispeciality Hospital**

(A unit of Narayana Hrudayalaya Limited) CIN: U85110KA2000PLC027497

Registered Office: 258/A, Bommasandra Industrial Area, Anekal Taluk, Bangalore 560099

Hospital Address: Opp. Police Station, Rakhial Cross Road, Ahmedabad, Gujarat 380023

Tel +91 079 71222 228 | Email: info.ahd@narayanahealth.org | www.narayanahealth.org



Appointments

**1800-309-0309**

Emergencies

**787-810-0900**

Patient Name : Mr Mahendrakumar Parsottamdas Parmar MRN : 12510000234078 Gender/Age : MALE , 43y (23/08/1979)

Crystals	Not Seen	-	-
Casts	Not Seen	-	-
Bacteria	Not Seen	-	-

--End of Report--



Dr. Patel Avinash  
M.D(Path)  
Consultant - Pathologist

**Note**

- Abnormal results are highlighted.
- Results relate to the sample only.
- Kindly correlate clinically.



DEPARTMENT OF LABORATORY MEDICINE

Final Report

Patient Name : Mr Mahendrakumar Parsottamdas Parmar MRN : 12510000234078 Gender/Age : MALE , 43y (23/08/1979)

Collected On : 17/03/2023 09:17 AM Received On : 17/03/2023 09:21 AM Reported On : 17/03/2023 11:03 AM

Barcode : 342303170009 Specimen : Urine Consultant : Dr. Joozer Rangwala(GENERAL MEDICINE)

Sample adequacy : Satisfactory Visit No : OP-001 Patient Mobile No : 8460277532

CLINICAL PATHOLOGY

Test

Result Unit

Urine For Sugar (Fasting)

NEGATIVE -

--End of Report--



Dr. Patel Avinash  
M.D(Path)  
Consultant - Pathologist

Note

- Abnormal results are highlighted.
- Results relate to the sample only.
- Kindly correlate clinically.



**DEPARTMENT OF LABORATORY MEDICINE**

Final Report

Patient Name : Mr Mahendrakumar Parsottamdas Parmar MRN : 12510000234078 Gender/Age : MALE , 43y (23/08/1979)

Collected On : 17/03/2023 09:17 AM Received On : 17/03/2023 09:21 AM Reported On : 17/03/2023 11:04 AM

Barcode : 322303170039 Specimen : Whole Blood Consultant : Dr. Joozer Rangwala(GENERAL MEDICINE)

Sample adequacy : Satisfactory Visit No : OP-001 Patient Mobile No : 8460277532

**HAEMATOLOGY**

Test	Result	Unit	Biological Reference Interval
<b>COMPLETE BLOOD COUNT (CBC)</b>			
Haemoglobin (Hb%) (Erythrocyte Lysis And Cyanide Free Determination-spectrophotometry)	15.8	gm/dL	13.5-17.5
Red Blood Cell Count (Electrical Impedance)	5.57	million/ $\mu$ L	4.5-5.9
PCV (Packed Cell Volume) / Hematocrit (Calculated)	46.1	%	37.0-53.0
MCV (Mean Corpuscular Volume) (Derived From RBC Histogram)	82.9	fL	80.0-100.0
MCH (Mean Corpuscular Haemoglobin) (Calculated)	28.5	pg	26.0-34.0
MCHC (Mean Corpuscular Haemoglobin Concentration) (Calculated)	34.3	g/L	32.0-36.0
Red Cell Distribution Width (RDW) (Derived From RBC Histogram)	<b>13.4 H</b>	%	11.5-13.1
Platelet Count (Electrical Impedance)	243	Thousand / $\mu$ L	150.0-450.0
Total Leucocyte Count(WBC) (Electrical Impedance)	6.0	Thousand / $\mu$ L	4.5-13.0
<b>DIFFERENTIAL COUNT (DC)</b>			
Neutrophils	49.5	%	35.0-66.0
Lymphocytes	39.7	%	24.0-44.0
Monocytes	<b>7.4 H</b>	%	3.0-6.0
Eosinophils	<b>3.1 H</b>	%	0.0-3.0

Page 1 of 2

**Narayana Multispeciality Hospital**

(A unit of Narayana Hrudayalaya Limited) CIN: U85110KA2000PLC027497

Registered Office: 258/A, Bommasandra Industrial Area, Anekal Taluk, Bangalore 560099

Hospital Address: Opp. Police Station, Rakhial Cross Road, Ahmedabad, Gujarat 380023

Tel +91 079 71222 228 | Email: info.ahd@narayanahealth.org | www.narayanahealth.org



Appointments

**1800-309-0309**

Emergencies

**787-810-0900**

Patient Name : Mr Mahendrakumar Parsottamdas Parmar MRN : 12510000234078 Gender/Age : MALE , 43y (23/08/1979)

Basophils	0.3	%	0.0-1.0
Absolute Neutrophil Count	2.97	10 <sup>3</sup> cells/cumm	1.8-8.0
Absolute Lymphocyte Count	2.39	10 <sup>3</sup> cells/cumm	1.0-4.8
Absolute Monocyte Count	0.45	10 <sup>3</sup> cells/cumm	0.2-0.8
Absolute Eosinophil Count	0.19	10 <sup>3</sup> cells/cumm	0.03-0.35
Absolute Basophil Count	0.02	10 <sup>3</sup> cells/cumm	0.0-0.3

*As per the recommendation of International Council for Standardization in Hematology, the differential counts are additionally being reported as absolute numbers.*

#### BLOOD GROUP & RH TYPING

Blood Group	A	-	-
RH Typing	Positive	-	-

--End of Report--



Dr. Patel Avinash  
M.D(Path)  
Consultant - Pathologist

#### Note

- Abnormal results are highlighted.
- Results relate to the sample only.
- Kindly correlate clinically.



**DEPARTMENT OF LABORATORY MEDICINE**

Final Report

Patient Name : Mr Mahendrakumar Parsottamdas Parmar MRN : 12510000234078 Gender/Age : MALE , 43y (23/08/1979)

Collected On : 17/03/2023 09:17 AM Received On : 17/03/2023 09:11 AM Reported On : 17/03/2023 11:04 AM

Barcode : 312303170055 Specimen : Serum Consultant : Dr. Joozer Rangwala(GENERAL MEDICINE)

Sample adequacy : Satisfactory Visit No : OP-001 Patient Mobile No : 8460277532

**BIOCHEMISTRY**

Test	Result	Unit	Biological Reference Interval
<b>SERUM CREATININE</b>			
Serum Creatinine (Two Point Rate - Creatinine Aminohydrolase)	0.76	mg/dL	0.66-1.25
eGFR (Two Point Rate - Creatinine Aminohydrolase)	112.0	mL/min/1.73m <sup>2</sup>	>60.0
<b>Blood Urea Nitrogen (BUN)</b> (Endpoint /Colorimetric - Urease)	<b>4 L</b>	mg/dL	9.0-20.0
<b>Serum Uric Acid</b> (Colorimetric - Uricase,Peroxidase)	6.59	mg/dL	3.5-8.5
<b>LIPID PROFILE (CHOL,TRIG,HDL,LDL,VLDL)</b>			
Cholesterol Total (Colorimetric - Cholesterol Oxidase)	190.9	mg/dL	Both: Desirable: < 200 Both: Borderline High: 200-239 Both: High: > 240
Triglycerides (Colorimetric - Lip/Glycerol Kinase)	<b>264.3 H</b>	mg/dL	Both: Normal: < 150 Both: Borderline: 150-199 Both: High: 200-499 Both: Very High: >= 500
HDL Cholesterol (HDLc) (Colorimetric:non Hdl Precipitation Method)	<b>35.4 L</b>	mg/dL	Both: Low: < 40.0 Both: High: >= 60.0 Both: Normal: 40-60
Non-HDL Cholesterol	155.5	-	-
LDL Cholesterol (Enzymatic (Two Step CHE/CHO /POD))	<b>116.16 H</b>	mg/dL	Both: Optimal: < 100 Both: Near to above optimal: 100-129 Both: Borderline High: 130-159 Both: High: 160-189 Both: Very High: > 190
VLDL Cholesterol	<b>52.86 H</b>	mg/dL	2.0-30.0
Cholesterol /HDL Ratio	<b>5.4 H</b>	-	<5.0



Patient Name : Mr Mahendrakumar Parsottamdas Parmar MRN : 12510000234078 Gender/Age : MALE , 43y (23/08/1979)

**Prostate Specific Antigen (PSA)** (Enhance Chemiluminescence-Immunometric) 0.572 ng/mL  
Both: Normal: < 4  
Both: Probable BPH: 4-10  
Both: Suggest Free PSA: > 10

**THYROID PROFILE (T3, T4, TSH)**

Tri Iodo Thyronine (T3) (Competitive Immunoassay) 1.56 ng/mL 0.97-1.69

Thyroxine (T4) (Competitive Immunoassay) 8.94 ug/dl 5.53-11.0

TSH (Thyroid Stimulating Hormone) (Enhance Chemiluminescence-Immunometric) 4.688 mIU/L  
Adults : 0.4001 - 4.049  
Infant (1 - 23 months) : 0.5885 - 6.880  
Children ( 2 -12 Yrs) : 0.7291 - 4.402  
Adolescents ( 13-21 Yrs) : 0.4557 - 4.160  
Pregnant women  
(1st trimester) : 0.1298 - 3.120  
(2nd trimester) : 0.2749 - 2.652  
(3rd trimester) : 0.3127 - 2.947

**LIVER FUNCTION TEST(LFT)**

Bilirubin Total (Colorimetric- Dual Wavelength- Reflectance Spectrophotometry) 0.8 mg/dL 0.2-1.3

Conjugated Bilirubin (Direct) (Dual Wavelength - Reflectance Spectrophotometry) 0.0 mg/dL Adult: 0.0-0.3  
Neonate: 0.0-0.6

Unconjugated Bilirubin (Indirect) (Dual Wavelength - Reflectance Spectrophotometry) 0.6 mg/dL Adult: 0.0-1.1  
Neonate: 0.6-10.5

Total Protein (Colorimetric - Biuret Method) 7.5 gm/dL 6.3-8.2

Serum Albumin (Colorimetric - Bromo-Cresol Green) 4.4 gm/dL 3.5-5.0

Serum Globulin 3.1 gm/dL 2.0-3.5

Albumin To Globulin (A/G)Ratio 1.4 - 1.1-2.5

SGOT (AST) (Multipoint-Rate With P-5-P (pyridoxal-5-phosphate)) 40 U/L Male : 17-59

SGPT (ALT) (Multipoint-Rate With P-5-P (pyridoxal-5-phosphate)) 52 H U/L <50.0

Alkaline Phosphatase (ALP) (Multipoint-Rate - P-nitro Phenyl Phosphate, AMP Buffer) 68.7 U/L 38.0-126.0



Patient Name : Mr Mahendrakumar Parsottamdas Parmar MRN : 12510000234078 Gender/Age : MALE , 43y (23/08/1979)

Gamma Glutamyl Transferase (GGT) (Multipoint 58.5  
Rate-L-glutamyl-p-nitroanilide)

U/L

Adult: 12-58  
Female:12-43  
Male:15-73

--End of Report--



Dr. Patel Avinash  
M.D(Path)  
Consultant - Pathologist

**Note**

- Abnormal results are highlighted.
- Results relate to the sample only.
- Kindly correlate clinically.



DEPARTMENT OF LABORATORY MEDICINE

Final Report

Patient Name : Mr Mahendrakumar Parsottamdas Parmar MRN : 12510000234078 Gender/Age : MALE , 43y (23/08/1979)

Collected On : 17/03/2023 09:17 AM Received On : 17/03/2023 09:21 AM Reported On : 17/03/2023 11:03 AM

Barcode : 312303170056 Specimen : Whole Blood Consultant : Dr. Joozer Rangwala(GENERAL MEDICINE)

Sample adequacy : Satisfactory Visit No : OP-001 Patient Mobile No : 8460277532

BIOCHEMISTRY

Test	Result	Unit	Biological Reference Interval
<b>HBA1C</b>			
HbA1c (Turbidimetric Inhibition Immunoassay)	5.28	%	Both: Non Diabetic : < 5.6 Both: Pre Diabetic: 5.7-6.4 Both: Diabetic: => 6.5
Estimated Average Glucose (Turbidimetric Inhibition Immunoassay)	104.84	-	-

**Interpretation:**

- HbA1C above 6.5% can be used to diagnose diabetes provided the patient has symptoms. If the patient does not have symptoms with HbA1C>6.5%, repeat measurement on further sample. If the repeat test result is <6.5%, consider as diabetes high risk and repeat measurement after 6 months.
- HbA1C measurement is not appropriate in diagnosing diabetes in children, suspicion of type 1 diabetes, symptoms of diabetes for less than 2 months, pregnancy, hemoglobinopathies, medications that may result sudden increase in glucose, anemia, renal failure, HIV infection, malignancies, severe chronic hepatic, and renal disease.
- Any sample with >15% should be suspected of having a haemoglobin variant.

--End of Report--



Dr. Patel Avinash  
M.D(Path)  
Consultant - Pathologist

**Note**

- Abnormal results are highlighted.
- Results relate to the sample only.
- Kindly correlate clinically.



MC-4217



Page 1 of 1

**Narayana Multispeciality Hospital**

(A unit of Narayana Hrudayalaya Limited) CIN: U8510KA2000PLC027497

Registered Office: 258/A, Bommasandra Industrial Area, Anekal Taluk, Bangalore 560099

Hospital Address: Opp. Police Station, Rakhial Cross Road, Ahmedabad, Gujarat 380023

Tel +91 079 71222 228 | Email: info.ahd@narayanahealth.org | www.narayanahealth.org



Appointments

**1800-309-0309**

Emergencies

**787-810-0900**

DEPARTMENT OF LABORATORY MEDICINE

Final Report

Patient Name : Mr Mahendrakumar Parsottamdas Parmar MRN : 12510000234078 Gender/Age : MALE , 43y (23/08/1979)

Collected On : 17/03/2023 09:17 AM Received On : 17/03/2023 09:21 AM Reported On : 17/03/2023 11:03 AM

Barcode : 312303170054 Specimen : Plasma Consultant : Dr. Joozer Rangwala(GENERAL MEDICINE)

Sample adequacy : Satisfactory Visit No : OP-001 Patient Mobile No : 8460277532

BIOCHEMISTRY

Test	Result	Unit	Biological Reference Interval
<b>Fasting Blood Sugar (FBS)</b> (Colorimetric - Glucose Oxidase Peroxidase)	98	mg/dL	74.0-106.0

--End of Report--



Dr. Patel Avinash  
M.D(Path)  
Consultant - Pathologist

Note

- Abnormal results are highlighted.
- Results relate to the sample only.
- Kindly correlate clinically.



**DEPARTMENT OF LABORATORY MEDICINE**

Final Report

Patient Name : Mr Mahendrakumar Parsottamdas Parmar MRN : 12510000234078 Gender/Age : MALE , 43y (23/08/1979)

Collected On : 17/03/2023 09:17 AM Received On : 17/03/2023 09:21 AM Reported On : 17/03/2023 11:03 AM

Barcode : 322303170038 Specimen : Whole Blood - ESR Consultant : Dr. Joozer Rangwala(GENERAL MEDICINE)

Sample adequacy : Satisfactory Visit No : OP-001 Patient Mobile No : 8460277532

**HAEMATOLOGY**

Test	Result	Unit	Biological Reference Interval
<b>Erythrocyte Sedimentation Rate (ESR)</b> (Westergren Method)	2	mm/hr	0.0-15.0

--End of Report--

Dr. Patel Avinash  
M.D(Path)  
Consultant - Pathologist

**Note**

- Abnormal results are highlighted.
- Results relate to the sample only.
- Kindly correlate clinically.



**DEPARTMENT OF LABORATORY MEDICINE**

Final Report

Patient Name : Mr Mahendrakumar Parsottamdas Parmar MRN : 12510000234078 Gender/Age : MALE , 43y (23/08/1979)

Collected On : 17/03/2023 09:17 AM Received On : 17/03/2023 09:21 AM Reported On : 17/03/2023 11:04 AM

Barcode : 342303170009 Specimen : Urine Consultant : Dr. Joozer Rangwala(GENERAL MEDICINE)

Sample adequacy : Satisfactory Visit No : OP-001 Patient Mobile No : 8460277532

Test	CLINICAL PATHOLOGY		
	Result	Unit	Biological Reference Interval
<b>URINE ROUTINE &amp; MICROSCOPY</b>			
<b>PHYSICAL EXAMINATION</b>			
Volume	20	ml	-
Colour	Colourless	-	-
Appearance	Clear	-	-
<b>CHEMICAL EXAMINATION</b>			
pH(Reaction)	6.5	-	5.0-9.0
Sp. Gravity	1.010	-	1.005-1.030
Protein	Negative	-	Negative
Urine Glucose	Negative	-	Negative
Ketone Bodies	Negative	-	Negative
Bile Salts	Negative	-	Negative
Bile Pigment (Bilirubin)	Negative	-	Negative
Urobilinogen	Normal	-	-
<b>MICROSCOPIC EXAMINATION</b>			
Pus Cells	Nil	/hpf	0-2
RBC	Nil	/hpf	0-3
Epithelial Cells	Nil	/hpf	0-5

Page 1 of 2

**Narayana Multispeciality Hospital**

(A unit of Narayana Hrudayalaya Limited) CIN: U85110KA2000PLC027497

Registered Office: 258/A, Bommasandra Industrial Area, Anekal Taluk, Bangalore 560099

Hospital Address: Opp. Police Station, Rakhial Cross Road, Ahmedabad, Gujarat 380023

Tel +91 079 71222 228 | Email: info.ahd@narayanahealth.org | [www.narayanahealth.org](http://www.narayanahealth.org)



Appointments  
**1800-309-0309**

Emergencies  
**787-810-0900**

Patient Name : Mr Mahendrakumar Parsottamdas Parmar MRN : 12510000234078 Gender/Age : MALE , 43y (23/08/1979)

Crystals	Not Seen	-	-
Casts	Not Seen	-	-
Bacteria	Not Seen	-	-

--End of Report--



Dr. Patel Avinash  
M.D(Path)  
Consultant - Pathologist

**Note**

- Abnormal results are highlighted.
- Results relate to the sample only.
- Kindly correlate clinically.



**DEPARTMENT OF LABORATORY MEDICINE**

Final Report

Patient Name : Mr Mahendrakumar Parsottamdas Parmar MRN : 12510000234078 Gender/Age : MALE , 43y (23/08/1979)

Collected On : 17/03/2023 09:17 AM Received On : 17/03/2023 09:21 AM Reported On : 17/03/2023 11:03 AM

Barcode : 342303170009 Specimen : Urine Consultant : Dr. Joozer Rangwala(GENERAL MEDICINE)

Sample adequacy : Satisfactory Visit No : OP-001 Patient Mobile No : 8460277532

**CLINICAL PATHOLOGY**

Test	Result	Unit
Urine For Sugar (Fasting)	NEGATIVE	-

--End of Report--



Dr. Patel Avinash  
M.D(Path)  
Consultant - Pathologist

**Note**

- Abnormal results are highlighted.
- Results relate to the sample only.
- Kindly correlate clinically.



ID: 12510000234078  
Name: mahendrakurmar, parmer  
Age: 43 Years  
Gender: Male

17-03-2023 10:10:52

Vent. Rate: 91 bpm  
PR Interval: 144 ms  
QRS Duration: 96 ms  
QT/QTc Interval: 346/400 ms  
P/QRS/T Axes: 69/2/45 deg  
QTc/QTc Interval: 346/400 ms  
P/QRS/T Axes: 69/2/45 deg

Sinus rhythm  
Normal ECG

Unconfirmed Diagnosis



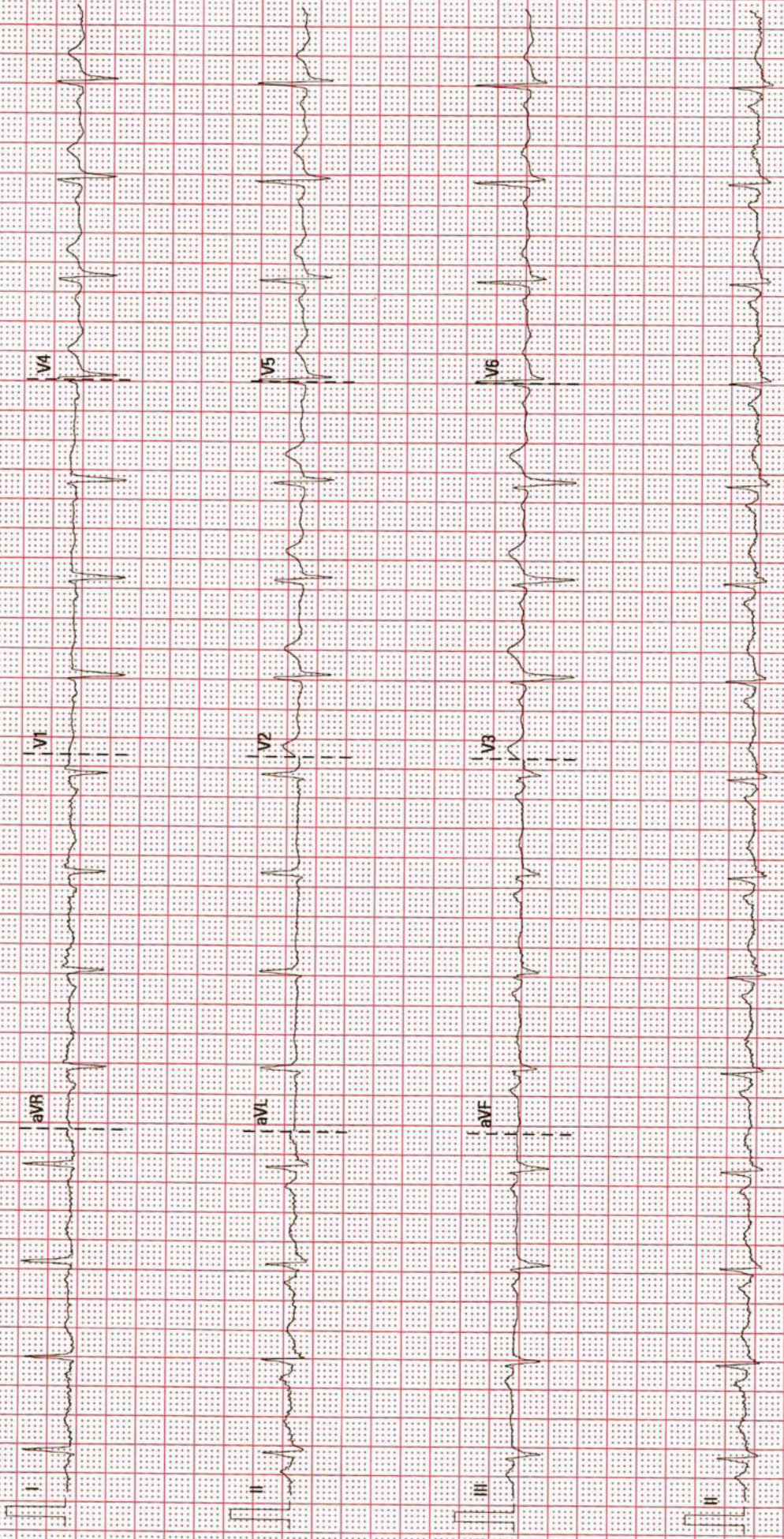

25 mm/s

10 mm/mV

50 Hz

BDR: 35 Hz

:02 ID:00/V28.4.1

SN:FN-21032327



# ADULT TRANS-THORACIC ECHO REPORT

**PATIENT NAME** : Mr Mahendrakumar Parsottamdas Parmar  
**GENDER/AGE** : Male, 43 Years  
**LOCATION** : OPD  
**PATIENT MRN** : 12510000234078  
**PROCEDURE DATE** : 17/03/2023 10:30 AM  
**REQUESTED BY** : Dr. Joozer Rangwala



## IMPRESSION

- NORMAL LV SYSTOLIC FUNCTION
- NORMAL LV SIZE
- NO RWMA AT REST.
- NO MR, NO AR
- TRIVIAL TR, NO PAH
- GRADE I DIASTOLIC DYSFUNCTION

## FINDINGS

### CHAMBERS

**LEFT ATRIUM** : NORMAL SIZED  
AP DIAMETER(MM): 34  
**RIGHT ATRIUM** : NORMAL SIZED  
**LEFT VENTRICLE** : LV SYSTOLIC FUNCTION : NORMAL, DIASTOLIC DYSFUNCTION : GRADE I,  
LVIDD(MM) : 45 IVSD(MM) : 10 EDV(ML) :  
LVIDS(MM) : 29 LVPWD(MM) : 10 ESV(ML) :  
E/A RATIO : E/E'(AVERAGE) : LVEF(%) : 60  
**RIGHT VENTRICLE** : NORMAL SIZE AND THICKNESS WITH NORMAL FUNCTION  
**LVOT/RVOT** : NORMAL  
**RWMA** : NO REGIONAL WALL MOTION ABNORMALITIES

### VALVES

**MITRAL** : NORMAL MOBILITY AND THICKNESS WITH NO CALCIFICATION. SUB VALVAR STRUCTURES ARE NORMAL  
**AORTIC** : NORMAL MOBILITY AND THICKNESS WITH NO CALCIFICATION  
**TRICUSPID** : NATIVE, NOT STENOSED, REGURGITATION, TRIVIAL  
**PULMONARY** : NORMAL MOBILITY AND THICKNESS WITH NO CALCIFICATION

### SEPTAE

**IAS** : INTACT  
**IVS** : INTACT

### ARTERIES AND VEINS

**AORTA** : NORMAL, LEFT AORTIC ARCH  
**PA** : NORMAL SIZE  
PA PRESSURE: NORMAL  
**IVC** : NORMAL SIZE & COLLAPSIBILITY  
**PERICARDIUM** : NORMAL PERICARDIAL THICKNESS. NO EFFUSION

Page 1 of 2

## Narayana Multispeciality Hospital

(A unit of Narayana Hrudayalaya Limited) CIN: U85110KA2000PLC027497

Registered Office: 258/A, Bommasandra Industrial Area, Anekal Taluk, Bangalore 560099

Hospital Address: Opp. Police Station, Rakhial Cross Road, Ahmedabad, Gujarat 380023

[info@narayanahealth.org](mailto:info@narayanahealth.org) | [www.narayanahealth.org](http://www.narayanahealth.org)

(A unit of Narayana Hrudayalaya Limited) CIN: U85110KA2000PLC027497

Registered Office: 258/A, Bommasandra Industrial Area, Anekal Taluk, Bangalore 560099

Hospital Address: Opp. Police Station, Rakhial Cross Road, Ahmedabad, Gujarat 380023

Tel +91 079 71222 228 | Email: [info.ahd@narayanahealth.org](mailto:info.ahd@narayanahealth.org) | [www.narayanahealth.org](http://www.narayanahealth.org)



Appointments

1800-309-0309

Emergencies

787-810-0900

1800-309-0309

Emergencies

787-810-0900



MR MAHENDRAKUMAR PARSOTTAMDAS PARMAR (12510000234078)

**INTRACARDIAC MASS : NO TUMOUR, THROMBUS OR VEGETATION SEEN**



DR. KORADIYA NIRAJKUMAR HARILAL  
M.B.D. CARDIO NON-INVASIVE CARDIOLOGIST

DR. MORI VYOMBHAI NAGINBHAI  
CONSULTANT

17/03/2023 10:30 AM

**PREPARED BY** : DUTT SNEHAL NARENDRA BHAI (353788)  
**GENERATED BY** : DUTT SNEHAL NARENDRA BHAI (353788)

**PREPARED ON** : 17/03/2023 10:34 AM  
**GENERATED ON** : 17/03/2023 10:34 AM



<b>Patient Name</b>	Mahendrakumar Parsottamdas Parmar	<b>Requested By</b>	
<b>MRN</b>	12510000234078	<b>Procedure Date Time</b>	17-03-2023 10:02:50
<b>Age/Sex</b>	43Y 6M/Male	<b>Hospital</b>	NH-AHMEDABAD

**CHEST RADIOGRAPH (PA VIEW)**

- Bilateral lung fields show prominent bronchovascular markings.
- The cardiac size is within normal limit.
- The costophrenic angles are clear. No evidence of pleural effusion or pneumothorax.
- The visualized bones and soft tissue structures appear normal.
- Both the diaphragmatic domes appear normal.

*V. Soni*

**Dr. Viral Soni**  
M.D. (Radio Diagnosis)

\* This is a digitally signed valid document. Reported Date/Time: 17-03-2023 11:51:33

Patient Name	Mahendrakumar Parmar	Requested By	Dr. Joozer Rangwala
MRN	12510000234078	Procedure DateTime	17-03-2023 11:20:35
Age/Sex	43Y 6M / Male	Hospital	NH-AHMEDABAD

**U.S.G OF ABDOMEN WITH PELVIS:**

**LIVER:** Appears normal in size and bright in echotexture.

No focal lesion seen. No dilated IHBR is seen. PV and CBD at porta appear normal.

**GALL BLADDER:** Distended and normal. No stone or cholecystitis is seen. Wall thickness is normal.

**PANCREAS:** Visualized head and proximal body of pancreas appears normal.

**SPLEEN:** Appears normal in size and echotexture.

**BOTH KIDNEYS:** Normal in size and echotexture.

No evidence of stone or hydronephrosis is seen in either kidney.

Cortical thickness appears normal on either kidney.

C-M differentiation is maintained in either kidney.

**URINARY BLADDER:** Distended and appears normal. No stone or mass is seen. Wall thickness appears normal.

**PROSTATE:** Appears normal in size and normal in echopattern.

No undue dilatation or thickening is noted in visualized bowel loops.

No e/o free fluid is seen in peritoneal cavity.

No significantly enlarged node is seen in mesentery or pre & paraaortic region.

**COMMENTS:**

- Grade I fatty changes in liver.

*V. Soni*

**Dr. Viral Soni**

M.D. (Radio Diagnosis)

This is a digitally signed valid document. Reported Date/Time: 17-03-2023 11:34:28

LETTER OF APPROVAL / RECOMMENDATION

To,

The Coordinator,  
Mediwheel (Arcofemi Healthcare Limited)  
Helpline number: 011- 41195959

Dear Sir / Madam,

**Sub: Annual Health Checkup for the employees of Bank of Baroda**

This is to inform you that the following employee wishes to avail the facility of Cashless Annual Health Checkup provided by you in terms of our agreement.

PARTICULARS	EMPLOYEE DETAILS
NAME	MR. PARMAR MAHENDRAKUMAR PARSOTTAMDAS
EC NO.	111334
DESIGNATION	SINGLE WINDOW OPERATOR A
PLACE OF WORK	VADTHAL
BIRTHDATE	23-08-1979
PROPOSED DATE OF HEALTH CHECKUP	17-03-2023
BOOKING REFERENCE NO.	22M111334100047816E

This letter of approval / recommendation is valid if submitted along with copy of the Bank of Baroda employee id card. This approval is valid from **10-03-2023** till **31-03-2023** The list of medical tests to be conducted is provided in the annexure to this letter. Please note that the said health checkup is a **cashless facility** as per our tie up arrangement. We request you to attend to the health checkup requirement of our employee and accord your top priority and best resources in this regard. The EC Number and the booking reference number as given in the above table shall be mentioned in the invoice, invariably.

We solicit your co-operation in this regard.

Yours faithfully,

Sd/-

**Chief General Manager**  
**HRM Department**  
**Bank of Baroda**

(Note: This is a computer generated letter. No Signature required. For any clarification, please contact Mediwheel (Arcofemi Healthcare Limited))

**SUGGESTIVE LIST OF MEDICAL TESTS**

<b>FOR MALE</b>	<b>FOR FEMALE</b>
CBC	CBC
ESR	ESR
Blood Group & RH Factor	Blood Group & RH Factor
Blood and Urine Sugar Fasting	Blood and Urine Sugar Fasting
Blood and Urine Sugar PP	Blood and Urine Sugar PP
Stool Routine	Stool Routine
<b>Lipid Profile</b>	<b>Lipid Profile</b>
Total Cholesterol	Total Cholesterol
HDL	HDL
LDL	LDL
VLDL	VLDL
Triglycerides	Triglycerides
HDL / LDL ratio	HDL / LDL ratio
<b>Liver Profile</b>	<b>Liver Profile</b>
AST	AST
ALT	ALT
GGT	GGT
Bilirubin (total, direct, indirect)	Bilirubin (total, direct, indirect)
ALP	ALP
Proteins (T, Albumin, Globulin)	Proteins (T, Albumin, Globulin)
<b>Kidney Profile</b>	<b>Kidney Profile</b>
Serum creatinine	Serum creatinine
Blood Urea Nitrogen	Blood Urea Nitrogen
Uric Acid	Uric Acid
HBA1C	HBA1C
Routine urine analysis	Routine urine analysis
USG Whole Abdomen	USG Whole Abdomen
<b>General Tests</b>	<b>General Tests</b>
X Ray Chest	X Ray Chest
ECG	ECG
2D/3D ECHO / TMT	2D/3D ECHO / TMT
Stress Test	Thyroid Profile (T3, T4, TSH)
PSA Male (above 40 years)	Mammography (above 40 years) and Pap Smear (above 30 years).
Thyroid Profile (T3, T4, TSH)	Dental Check-up consultation
Dental Check-up consultation	Physician Consultation
Physician Consultation	Eye Check-up consultation
Eye Check-up consultation	Skin/ENT consultation
Skin/ENT consultation	Gynaec Consultation

**NM**  
NARAYANA MULTISPECIALTY HOSPITAL  
MAHENDRAKUMAR PARMAR 43Y/M  
17-03-2023 09:49 AM

897 RC

R



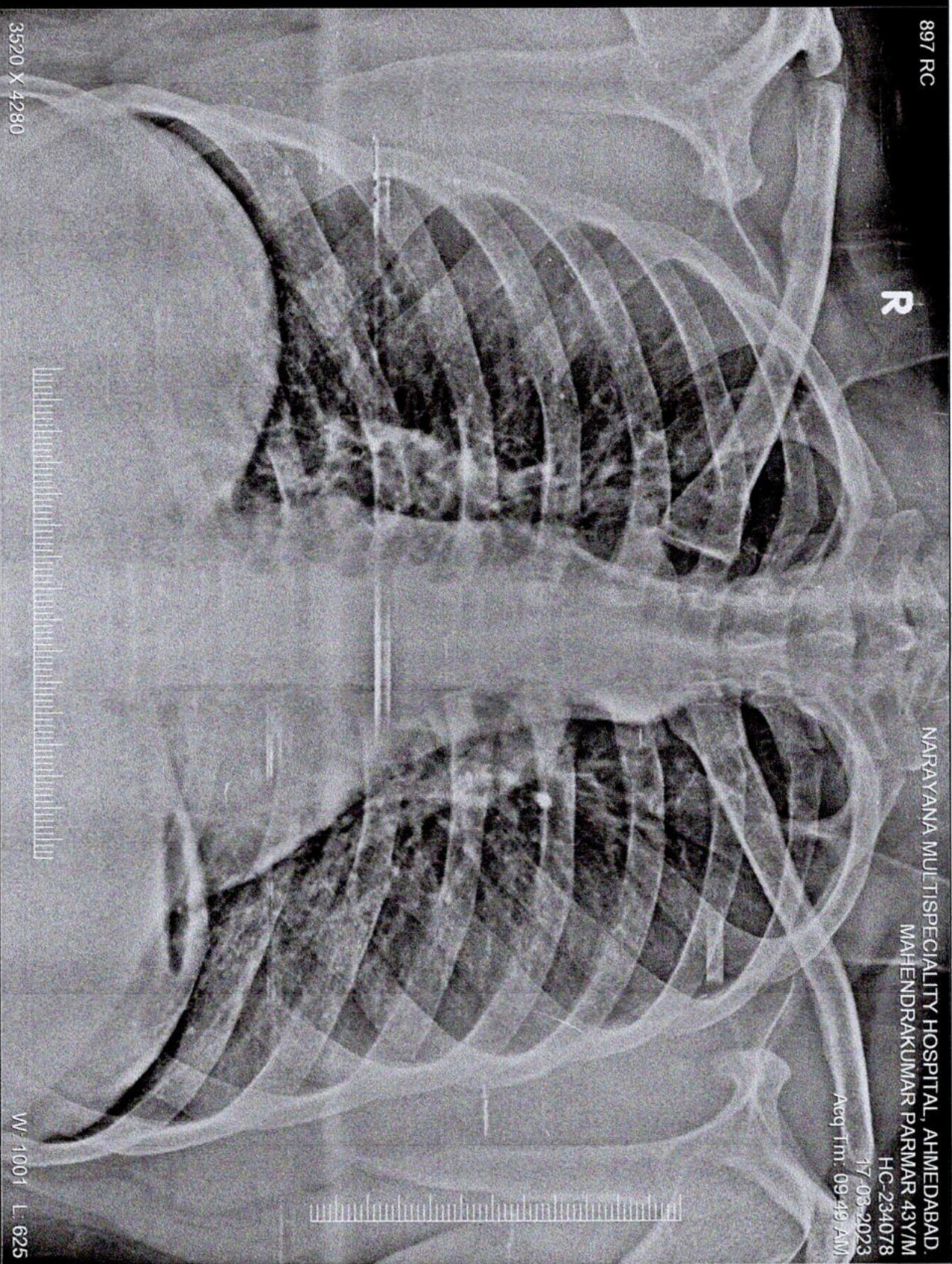

NARAYANA MULTISPECIALTY HOSPITAL, AHMEDABAD.  
MAHENDRAKUMAR PARMAR 43Y/M

HC-234078  
17-03-2023  
Acq Tm: 09:49 AM

3520 X 4280

W: 1001 L: 625

MAHENDRAKUMAR PARMAR 43Y/M HC-234078 897 RC 17-03-2023  
NARAYANA MULTISPECIALTY HOSPITAL, AHMEDABAD.