

CONSULTATION SUMMARY

Patient MRN : 12510000232724
Patient Name : Mr Pankajkumar
Gender/Age/Dob : Male , 47 Years , 26/01/76
Patient Phone No : 9955602055
Patient Address : ROAD NO 5 LANE NO 8
BALUAHI KHARKHURA , VILL
GAYA POST DELHA, Gaya, Gaya,
Bihar, India, -823002

Consultation Date: 25/02/2023 02:56 PM
Consultant : Dr. Manish Maheshwari
(GENERAL MEDICINE)
Consultation Type : OP , NEW VISIT



MEDICATION ORDER

DRUG NAME

PATIENT INSTRUCTION

1) TELMISARTAN-TABLET-20MG-TELMA

Patient Instruction: , Qty: 1 , Start Date: Feb 25, 2023

VITALS

Blood Pressure: 150/90 mmHg

Heart Rate: 80 bpm

Temperature: 98.6 F

Respiratory Rate: 21 /min

Conscious level: Alert

MEWS Score: 1

SPO2 : 99 % , Room air

Height: 175 cm

Weight: 99 kg

BMI: 32.33 kg/m2

BSA: 2.19 m2

Fall Score: Low

Pain Score: 0

ADVICE

- low salt intake

*Repeat CBC after
5 days*

PAST MEDICAL HISTORY

- No significant past medical history

Prof.

CONSULTANT DETAILS

Dr. Manish Maheshwari , CONSULTANT , GENERAL MEDICINE

Printed By: Dr. Manish Maheshwari | Printed On: 25.02.2023 15:00



DEPARTMENT OF LABORATORY MEDICINE

Final Report

Patient Name : Mr Pankajkumar MRN : 12510000232724 Gender/Age : MALE , 47y (26/01/1976)

Collected On : 25/02/2023 09:10 AM Received On : 25/02/2023 09:12 AM Reported On : 25/02/2023 10:38 AM

Barcode : 322302250048 Specimen : Whole Blood Consultant : Dr. Manish Maheshwari(GENERAL MEDICINE)

Sample adequacy : Satisfactory Visit No : OP-001 Patient Mobile No : 9955602055

HAEMATOLOGY

| Test | Result | Unit | Biological Reference Interval |
|--|--------|--------------------|-------------------------------|
| COMPLETE BLOOD COUNT (CBC) | | | |
| Haemoglobin (Hb%) (Erythrocyte Lysis And Cyanide Free Determination-spectrophotometry) | 14.6 | gm/dL | 13.5-17.5 |
| Red Blood Cell Count (Electrical Impedance) | 4.85 | million/ μ L | 4.5-5.9 |
| PCV (Packed Cell Volume) / Hematocrit (Calculated) | 43.5 | % | 37.0-53.0 |
| MCV (Mean Corpuscular Volume) (Derived From RBC Histogram) | 89.6 | fL | 80.0-100.0 |
| MCH (Mean Corpuscular Haemoglobin) (Calculated) | 30.1 | pg | 26.0-34.0 |
| MCHC (Mean Corpuscular Haemoglobin Concentration) (Calculated) | 33.6 | g/L | 32.0-36.0 |
| Red Cell Distribution Width (RDW) (Derived From RBC Histogram) | 13.0 | % | 11.5-13.1 |
| Platelet Count (Electrical Impedance) | 128.0 | Thousand / μ L | 150.0-450.0 |
| Total Leucocyte Count(WBC) (Electrical Impedance) | 5.6 | Thousand / μ L | 4.5-13.0 |
| DIFFERENTIAL COUNT (DC) | | | |
| Neutrophils | 56.5 | % | 35.0-66.0 |
| Lymphocytes | 33.2 | % | 24.0-44.0 |
| Monocytes | 8.2 H | % | 3.0-6.0 |
| Eosinophils | 1.6 | % | 0.0-3.0 |

Narayana Multispeciality Hospital

(A unit of Narayana Hrudayalayaya Limited) CIN: U85100KA2000PLC027497

Registered Office: 25B/A, Bommasandra Industrial Area, Anekal Taluk, Bangalore 560099

Hospital Address: Opp. Police Station, Rakhial Cross Road, Ahmedabad, Gujarat 380023

Tel +91 079 71222 228 | Email: info.ahd@narayanahealth.org | www.narayanahealth.org



1800-309

787-810

Patient Name : Mr Pankajkumar MRN : 12510000232724 Gender/Age : MALE , 47y (26/01/1976)

| | | | |
|---------------------------|------|----------------------------|-----------|
| Basophils | 0.5 | % | 0.0-1.0 |
| Absolute Neutrophil Count | 3.17 | 10 ³ cells/cumm | 1.8-8.0 |
| Absolute Lymphocyte Count | 1.86 | 10 ³ cells/cumm | 1.0-4.8 |
| Absolute Monocyte Count | 0.46 | 10 ³ cells/cumm | 0.2-0.8 |
| Absolute Eosinophil Count | 0.09 | 10 ³ cells/cumm | 0.03-0.35 |
| Absolute Basophil Count | 0.03 | 10 ³ cells/cumm | 0.0-0.3 |

As per the recommendation of International Council for Standardization in Hematology, the differential counts are additionally being reported as absolute numbers.

BLOOD GROUP & RH TYPING

| | | | |
|-------------|----------|---|---|
| Blood Group | B | - | - |
| RH Typing | Positive | - | - |

--End of Report--



Dr. Patel Avinash
 M.D(Path)
 Consultant - Pathologist

Note

- Abnormal results are highlighted.
- Results relate to the sample only.
- Kindly correlate clinically.



DEPARTMENT OF LABORATORY MEDICINE

Final Report

Patient Name : Mr Pankajkumar MRN : 12510000232724 Gender/Age : MALE , 47y (26/01/1976)

Collected On : 25/02/2023 09:10 AM Received On : 25/02/2023 09:12 AM Reported On : 25/02/2023 10:37 AM

Barcode : 322302250047 Specimen : Whole Blood - ESR Consultant : Dr. Manish Maheshwari(GENERAL MEDICINE)

Sample adequacy : Satisfactory Visit No : OP-001 Patient Mobile No : 9955602055

HAEMATOLOGY

| Test | Result | Unit | Biological Reference Interval |
|--|--------|-------|-------------------------------|
| Erythrocyte Sedimentation Rate (ESR) (Westergren Method) | 02 | mm/hr | 0.0-15.0 |

--End of Report--



Dr. Patel Avinash
M.D(Path)
Consultant - Pathologist

Note

- Abnormal results are highlighted.
- Results relate to the sample only.
- Kindly correlate clinically.



DEPARTMENT OF LABORATORY MEDICINE

Final Report

Patient Name : Mr Pankajkumar MRN : 12510000232724 Gender/Age : MALE , 47y (26/01/1976)
Collected On : 25/02/2023 09:10 AM Received On : 25/02/2023 09:12 AM Reported On : 25/02/2023 10:37 AM
Barcode : 342302250012 Specimen : Urine Consultant : Dr. Manish Maheshwari(GENERAL MEDICINE)
Sample adequacy : Satisfactory Visit No : OP-001 Patient Mobile No : 9955602055

CLINICAL PATHOLOGY

| Test | Result | Unit | Biological Reference Interval |
|---------------------------------------|-------------|------|-------------------------------|
| URINE ROUTINE & MICROSCOPY | | | |
| PHYSICAL EXAMINATION | | | |
| Volume | 20 | ml | - |
| Colour | Pale Yellow | - | - |
| Appearance | Clear | - | - |
| CHEMICAL EXAMINATION | | | |
| pH(Reaction) | 6.0 | - | 5.0-9.0 |
| Sp. Gravity | 1.025 | - | 1.005-1.030 |
| Protein | Negative | - | Negative |
| Urine Glucose | Negative | - | Negative |
| Ketone Bodies | Negative | - | Negative |
| Bile Salts | Negative | - | Negative |
| Bile Pigment (Bilirubin) | Negative | - | Negative |
| Urobilinogen | Normal | - | - |
| MICROSCOPIC EXAMINATION | | | |
| Pus Cells | Nil | /hpf | 0-2 |
| RBC | Nil | /hpf | 0-3 |
| Epithelial Cells | Nil | /hpf | 0-5 |

Page 1 of 2

Narayana Multispeciality Hospital

(A unit of Narayana Hrudayalaya Limited) CIN: U8510KA2000PLC027497

Registered Office: 258/A, Bommasandra Industrial Area, Anekal Taluk, Bangalore 560099

Hospital Address: Opp. Police Station, Rakhial Cross Road, Ahmedabad, Gujarat 380023

Tel +91 079 71222 228 | Email: info.ahd@narayanahealth.org | www.narayanahealth.org



Appointments
1800-309-0309

Emergencies
787-810-0900

Patient Name : Mr Pankajkumar MRN : 12510000232724 Gender/Age : MALE , 47y (26/01/1976)

| | | | |
|----------|----------|---|---|
| Crystals | Not Seen | - | - |
| Casts | Not Seen | - | - |
| Bacteria | Not Seen | - | - |

--End of Report--



Dr. Patel Avinash
M.D(Path)
Consultant - Pathologist

Note

- Abnormal results are highlighted.
- Results relate to the sample only.
- Kindly correlate clinically.



DEPARTMENT OF LABORATORY MEDICINE


Final Report

Patient Name : Mr Pankajkumar MRN : 12510000232724 Gender/Age : MALE , 47y (26/01/1976)
Collected On : 25/02/2023 09:10 AM Received On : 25/02/2023 09:12 AM Reported On : 25/02/2023 10:37 AM
Barcode : 342302250012 Specimen : Urine Consultant : Dr. Manish Maheshwari(GENERAL MEDICINE)
Sample adequacy : Satisfactory Visit No : OP-001 Patient Mobile No : 9955602055

CLINICAL PATHOLOGY

| Test | Result | Unit |
|---------------------------|--------|------|
| Urine For Sugar (Fasting) | NIL | - |

--End of Report--



Dr. Patel Avinash
M.D(Path)
Consultant - Pathologist

Note

- Abnormal results are highlighted.
- Results relate to the sample only.
- Kindly correlate clinically.



DEPARTMENT OF LABORATORY MEDICINE

Final Report

Patient Name : Mr Pankajkumar MRN : 12510000232724 Gender/Age : MALE , 47y (26/01/1976)

Collected On : 25/02/2023 09:10 AM Received On : 25/02/2023 09:12 AM Reported On : 25/02/2023 10:04 AM

Barcode : 312302250063 Specimen : Whole Blood Consultant : Dr. Manish Maheshwari(GENERAL MEDICINE)

Sample adequacy : Satisfactory Visit No : OP-001 Patient Mobile No : 9955602055

BIOCHEMISTRY

| Test | Result | Unit | Biological Reference Interval |
|--|--------|------|---|
| HbA1C | | | |
| HbA1c (Turbidimetric Inhibition Immunoassay) | 5.36 | % | Both: Non Diabetic : < 5.6 Both: Pre Diabetic: 5.7-6.4 Both: Diabetic: => 6.5 |
| Estimated Average Glucose (Turbidimetric Inhibition Immunoassay) | 107.14 | - | - |

Interpretation:

- HbA1C above 6.5% can be used to diagnose diabetes provided the patient has symptoms. If the patient does not have symptoms with HbA1C>6.5%, repeat measurement on further sample. If the repeat test result is <6.5%, consider as diabetes high risk and repeat measurement after 6 months.
- HbA1C measurement is not appropriate in diagnosing diabetes in children, suspicion of type 1 diabetes, symptoms of diabetes for less than 2 months, pregnancy, hemoglobinopathies, medications that may result sudden increase in glucose, anemia, renal failure, HIV infection, malignancies, severe chronic hepatic, and renal disease.
- Any sample with >15% should be suspected of having a haemoglobin variant.

--End of Report--



Dr. Patel Avinash
M.D(Path)
Consultant - Pathologist

Note

- Abnormal results are highlighted.
- Results relate to the sample only.
- Kindly correlate clinically.



Page 1 of 1

Narayana Multispeciality Hospital

(A unit of Narayana Hrudayatoya Limited) CIN: U85110KA2000PLC027497

Registered Office: 258/A, Bommasandra Industrial Area, Anekal Taluk, Bangalore 560099

Hospital Address: Opp. Police Station, Rakhial Cross Road, Ahmedabad, Gujarat 380023

Tel +91 079 71222 228 | Email: info.ahd@narayanahealth.org | www.narayanahealth.org



Appointments
1800-309-0309

Emergencies
787-810-0900

DEPARTMENT OF LABORATORY MEDICINE

Final Report

Patient Name : Mr Pankajkumar MRN : 12510000232724 Gender/Age : MALE , 47y (26/01/1976)

Collected On : 25/02/2023 12:36 PM Received On : 25/02/2023 12:37 PM Reported On : 25/02/2023 01:19 PM

Barcode : 312302250161 Specimen : Plasma Consultant : Dr. Manish Maheshwari(GENERAL MEDICINE)

Sample adequacy : Satisfactory Visit No : OP-001 Patient Mobile No : 9955602055

BIOCHEMISTRY

| Test | Result | Unit | Biological Reference Interval |
|---|--------|-------|-------------------------------|
| Post Prandial Blood Sugar (PPBS) (Colorimetric) | 103 | mg/dL | 70.0-140.0 |

--End of Report--

Patel

Dr. Himanshu Patel
M.D(Path) Jr.Consultant
Pathology

Note

- Abnormal results are highlighted.
- Results relate to the sample only.
- Kindly correlate clinically.



DEPARTMENT OF LABORATORY MEDICINE

Final Report

Patient Name : Mr Pankajkumar MRN : 12510000232724 Gender/Age : MALE , 47y (26/01/1976)
Collected On : 25/02/2023 12:36 PM Received On : 25/02/2023 12:37 PM Reported On : 25/02/2023 01:19 PM
Barcode : 342302250036 Specimen : Urine Consultant : Dr. Manish Maheshwari(GENERAL MEDICINE)
Sample adequacy : Satisfactory Visit No : OP-001 Patient Mobile No : 9955602055

CLINICAL PATHOLOGY

| Test | Result | Unit |
|---------------------------------|----------|------|
| Urine For Sugar (Post Prandial) | Negative | - |

--End of Report--



Dr. Himanshu Patel
M.D(Path) Jr.Consultant
Pathology

Note

- Abnormal results are highlighted.
- Results relate to the sample only.
- Kindly correlate clinically.



DEPARTMENT OF LABORATORY MEDICINE

Final Report

Patient Name : Mr Pankajkumar MRN : 12510000232724 Gender/Age : MALE , 47y (26/01/1976)

Collected On : 25/02/2023 09:10 AM Received On : 25/02/2023 09:12 AM Reported On : 25/02/2023 10:04 AM

Barcode : 312302250061 Specimen : Plasma Consultant : Dr. Manish Maheshwari(GENERAL MEDICINE)

Sample adequacy : Satisfactory Visit No : OP-001 Patient Mobile No : 9955602055

BIOCHEMISTRY

| Test | Result | Unit | Biological Reference Interval |
|---|--------|-------|-------------------------------|
| Fasting Blood Sugar (FBS) (Colorimetric - Glucose Oxidase Peroxidase) | 101 | mg/dL | 74.0-106.0 |

--End of Report--

Dr. Patel Avinash
M.D(Path)
Consultant - Pathologist

Note

- Abnormal results are highlighted.
- Results relate to the sample only.
- Kindly correlate clinically.



ECG REPORT

ID : 230225-1013

Name : *Pankaj Kumar*

Age : 47 yr

Sex : Male

BP : mmHg

Height : cm

Weight : kg

Minnesota Code:

Diagnosis Information:

800: Sinus Rhythm

Normal ECG

HR : 66 bpm
 P Dur : 123 ms
 PR int : 178 ms
 QRS Dur : 84 ms
 QT/QTc int : 348/366 ms
 P/QRS/T axis : 60/12/18 °
 RV5/SV1 amp : 0.754/0.804 mV
 RV5+SV1 amp : 1.558 mV
 RV6/SV2 amp : 0.785/0.785 mV

Report Confirmed By:



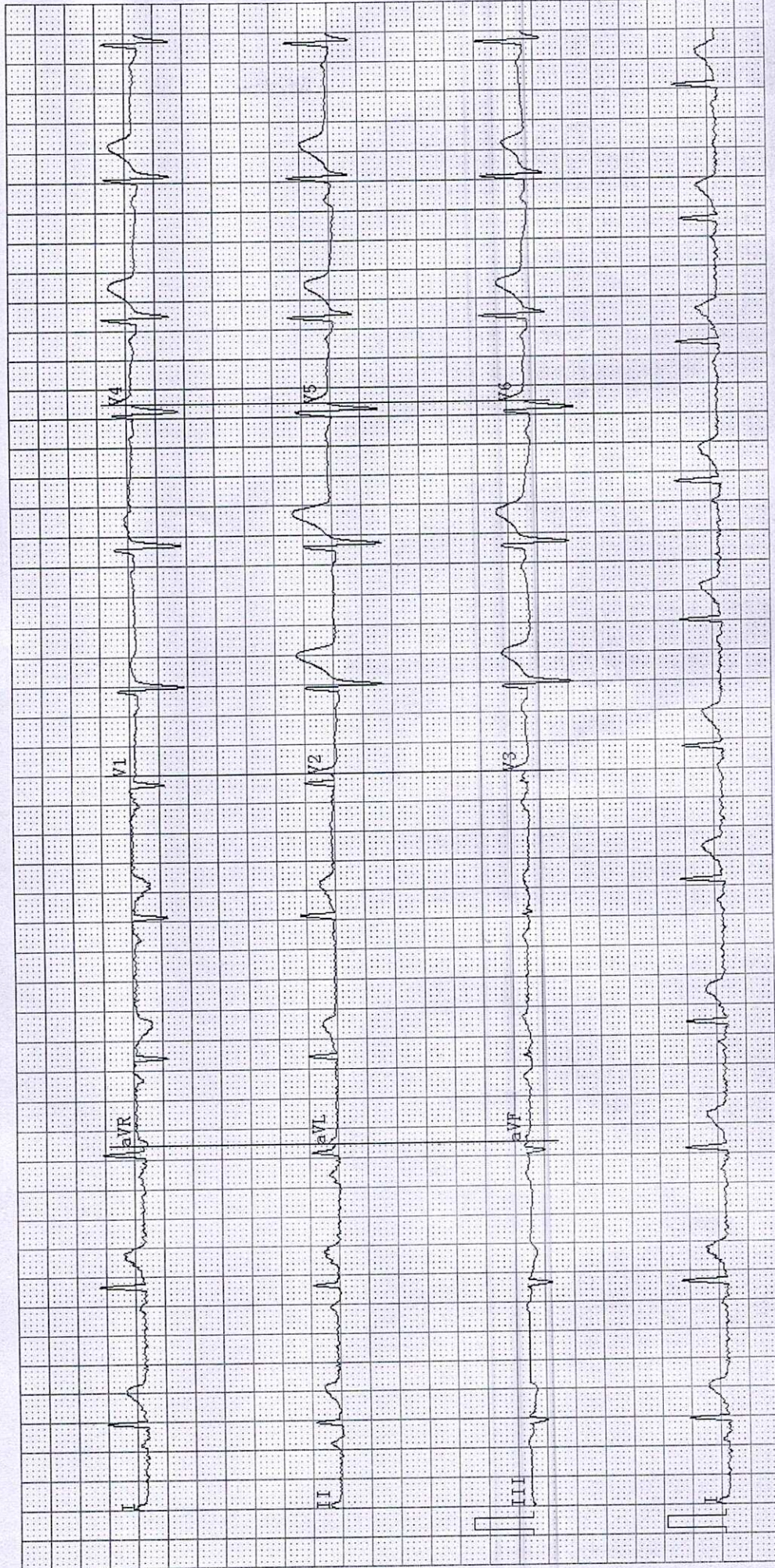

ADULT TRANS-THORACIC ECHO REPORT

PATIENT NAME : Mr Pankajkumar
GENDER/AGE : Male, 47 Years
LOCATION : OPD

PATIENT MRN : 12510000232724
PROCEDURE DATE : 25/02/2023 10:37 AM
REQUESTED BY : Dr. Manish Maheshwari



IMPRESSION

- NORMAL LV SYSTOLIC FUNCTION
- NORMAL LV SIZE
- NO RWMA AT REST.
- NO MR, NO AR
- TRIVIAL TR, NO PAH
- NORMAL LV COMPLAINE.

FINDINGS

CHAMBERS

LEFT ATRIUM : NORMAL SIZED
AP DIAMETER(MM): 33

RIGHT ATRIUM : NORMAL SIZED

LEFT VENTRICLE : NORMAL SIZE AND THICKNESS WITH NORMAL FUNCTION

| | | | | | |
|-----------|------|---------------|------|---------|------|
| LVIDD(MM) | : 44 | IVSD(MM) | : 10 | EDV(ML) | : |
| LVIDS(MM) | : 28 | LVPWD(MM) | : 10 | ESV(ML) | : |
| E/A RATIO | : | E/E'(AVERAGE) | : | LVEF(%) | : 60 |

RIGHT VENTRICLE : NORMAL SIZE AND THICKNESS WITH NORMAL FUNCTION

LVOT/RVOT : NORMAL

RWMA : NO REGIONAL WALL MOTION ABNORMALITIES

VALVES

MITRAL : NORMAL MOBILITY AND THICKNESS WITH NO CALCIFICATION. SUB VALVAR STRUCTURES ARE NORMAL

AORTIC : NORMAL MOBILITY AND THICKNESS WITH NO CALCIFICATION

TRICUSPID : NATIVE, NOT STENOSED, REGURGITATION, TRIVIAL

PULMONARY : NORMAL MOBILITY AND THICKNESS WITH NO CALCIFICATION

SEPTAE

IAS : INTACT

IVS : INTACT

ARTERIES AND VEINS

AORTA : NORMAL, LEFT AORTIC ARCH

PA : NORMAL SIZE
PA PRESSURE: NORMAL

IVC : NORMAL SIZE & COLLAPSIBILITY

PERICARDIUM : NORMAL PERICARDIAL THICKNESS. NO EFFUSION

Narayana Multispeciality Hospital

(A unit of Narayana Hrudayalaya Limited) CIN: U85110KA2000PLC027497

Registered Office: 258/A, Bommasandra Industrial Area, Anekal Taluk, Bangalore 560099

Hospital Address: Opp. Police Station, Rakhial Cross Road, Ahmedabad, Gujarat 380023

Tel +91 079 71222 228 | Email: info.ahd@narayanahealth.org | www.narayanahealth.org

Narayana Multispeciality Hospital

(A unit of Narayana Hrudayalaya Limited) CIN: U85110KA2000PLC027497

Registered Office: 258/A, Bommasandra Industrial Area, Anekal Taluk, Bangalore 560099

Hospital Address: Opp. Police Station, Rakhial Cross Road, Ahmedabad, Gujarat 380023

Tel +91 079 71222 228 | Email: info.ahd@narayanahealth.org | www.narayanahealth.org



Appointments

1800-309-0309

Emergencies

787-810-0900

Appointments

1800-309-0309

Emergencies

787-810-0900



MR PANKAJKUMAR (12510000232724)

INTRACARDIAC MASS : NO TUMOUR, THROMBUS OR VEGETATION SEEN



DR. KORADIYA NIRAJKUMAR HARILAL
M.B.D. CARDIO NON-INVASIVE CARDIOLOGIST

DR. MANIK CHOPRA
M.D., D.M. (CARDIOLOGY): FELLOWSHIP IN
STRUCTURAL HEART DISEASE
INTERVENTIONS, INTERVENTIONAL
CARDIOLOGIST; CLINICAL LEAD -
STRUCTURAL HEART DISEASE
INTERVENTIONS (TAVR)

25/02/2023 10:37 AM

| | | | |
|---------------------|---|---------------------|-----------------------|
| PREPARED BY | : DUTT SNEHAL NARENDRA BHAI (353788) | PREPARED ON | : 25/02/2023 10:38 AM |
| GENERATED BY | : DUTT SNEHAL NARENDRA BHAI (353788) | GENERATED ON | : 25/02/2023 10:38 AM |



| | | | |
|--------------|----------------|---------------------|---------------------|
| Patient Name | Pankajkumar | Requested By | |
| MRN | 12510000232724 | Procedure Date Time | 25-02-2023 09:49:38 |
| Age/Sex | 47Y/Male | Hospital | NH-AHMEDABAD |

CHEST RADIOGRAPH (PA VIEW)

- Bilateral lung fields show prominent bronchovascular markings.
- The cardiac size is within normal limit.
- The costophrenic angles are clear. No evidence of pleural effusion or pneumothorax.
- The visualized bones and soft tissue structures appear normal.
- Both the diaphragmatic domes appear normal.

V. Soni

Dr. Viral Soni
M.D. (Radio Diagnosis)

* This is a digitally signed valid document. Reported Date/Time: 25-02-2023 11:03:30



| | | | |
|---------------------|----------------|---------------------------|-----------------------|
| Patient Name | Pankajkumar | Requested By | Dr. Manish Maheshwari |
| MRN | 12510000232724 | Procedure DateTime | 25-02-2023 10:52:54 |
| Age/Sex | 47Y / Male | Hospital | NH-AHMEDABAD |

U.S.G OF ABDOMEN WITH PELVIS:

LIVER: Appears normal in size and normal in echotexture.No focal lesion seen. No dilated IHBR is seen. PV and CBD at porta appear normal.

GALL BLADDER: Distended and normal. No stone or cholecystitis is seen. Wall thickness is normal.

PANCREAS: Visualized head and proximal body of pancreas appears normal.

SPLEEN: Appears normal in size and echotexture.

BOTH KIDNEYS: Normal in size and echotexture.

20 x 21 mm size renal cortical cyst is seen in mid pole of left kidney

No evidence of stone or hydronephrosis is seen in either kidney.

Cortical thickness appears normal on either kidney.

C-M differentiation is maintained in either kidney.

URINARY BLADDER: Distended and appears normal. No stone or mass is seen. Wall thickness appears normal.

PROSTATE: Appears normal in size and normal in echopattern.

No undue dilatation or thickening is noted in visualized bowel loops.

No e/o free fluid is seen in peritoneal cavity.

No significantly enlarged node is seen in mesentery or pre & paraaortic region.

COMMENTS:

- **No significant abnormality detected.**

V.Soni

Dr. Viral Soni
M.D. (Radio Diagnosis)

This is a digitally signed valid document. Reported Date/Time: 25-02-2023 10:56:40

NM
NARAYANA MULTISPECIALTY HOSPITAL
1345 RC, Narayana Multispecialty Hospital, Ahmedabad-380015
Gandhinagar, Ahmedabad

1345 RC

R



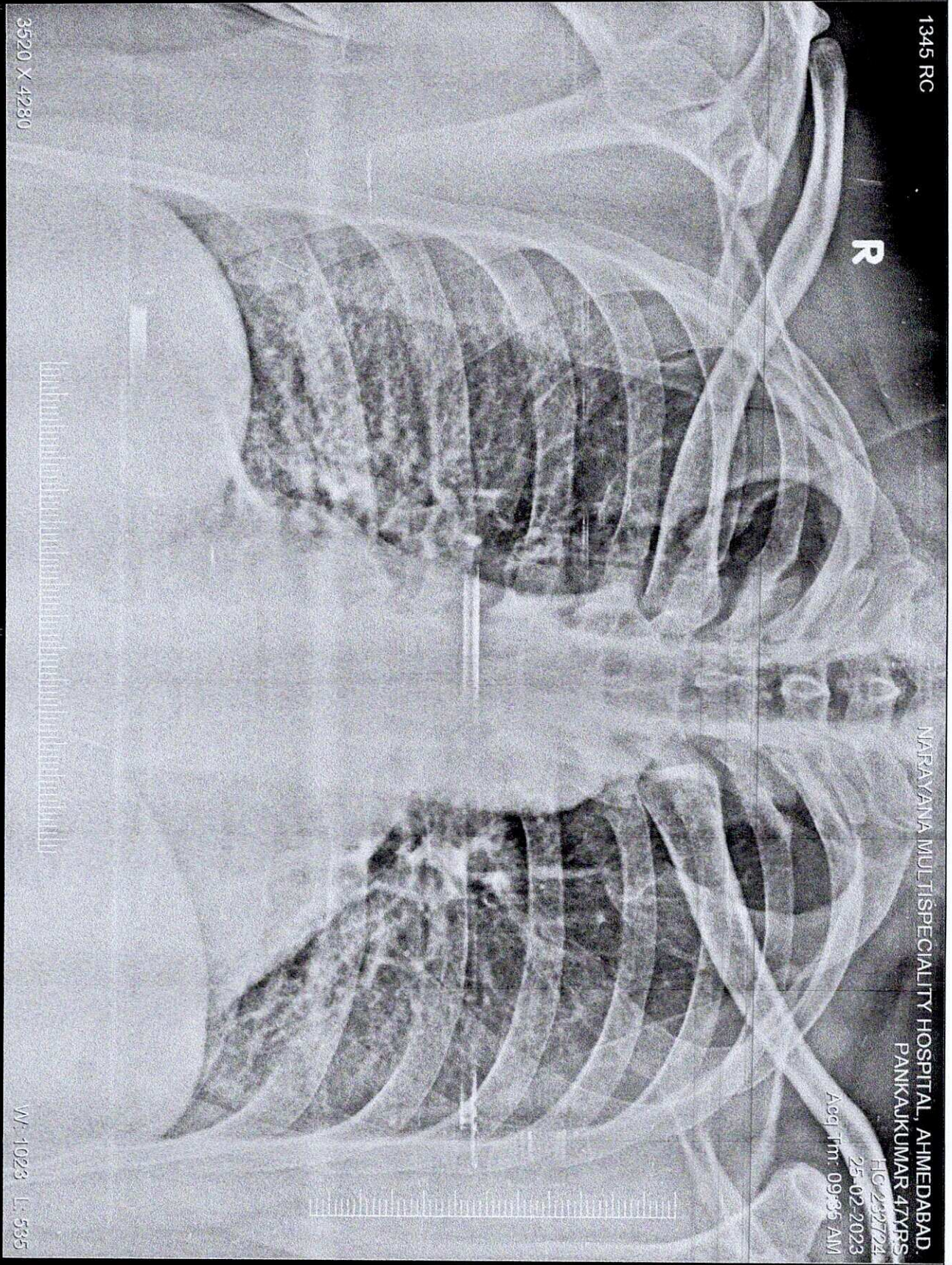

NARAYANA MULTISPECIALTY HOSPITAL, AHMEDABAD.
PANKAJKUMAR 47YRS

HC 232724
25-02-2023
Acq. Tm: 09:35 AM

3520 X 4280

W: 1023 L: 535

PANKAJKUMAR 47YRS HC 232724 1345 RC 25-02-2023
NARAYANA MULTISPECIALTY HOSPITAL, AHMEDABAD.