

**DAKSH HOSPITAL**

396 - 397, Gandhi Nagar, Scheme No. 8, ALWAR - 301001

Ref. No.

Date.....

MEDICAL EXAMINATION REPORT

Mediwheel (BOB)

Name: Mrs. Omlata Choudhary

Age: 43 yrs

Sex: Female

Date: 09/03/2024

General Physical Examination

Height : 156cm  
Pulse : 76 /mt  
Respiration : 18 /mt

Weight : 71 Kg  
BP : 150/90 mm/hg  
BMI : 29.2 kg/m<sup>2</sup>

Systemic Exam:- NORMALDental Check up :- NORMALEye check-up :- NORMALSkin Check up:- NORMALENT Check up:- NORMAL

Gynae Check up:- Mn-3/30<sup>dar</sup> 10-18<sup>yr</sup> Plm MAR  
LMP 7 Feb Papsmear later

Impression:- PK hypertension on 100 mg.Recommendation:- life style modification

Dr. Mukesh Kumar Gupta  
MD Gen. Medicine  
Reg. No 5423/16262

डॉ० मुकेश गुप्ता  
M.D.F.C.C.S.  
फिजिशियन एवं मधुमेह रोग विशेषज्ञ  
दक्ष हॉस्पिटल, अलवर  
रजि० नं०-5423/16262

## Results

Run Date 09/03/2024 10:35:37 AM

Operator DAKSH

Last Name

Sample ID 4

First Name MRS OM LATA

Department

Gender Female Age

Physician DR. MUKESH GUPTA M.D

Patient ID AUTO\_PID20063

Type Woman

Date of birth

Sample comments

|        |      |                     | Range       |
|--------|------|---------------------|-------------|
| RBC    | 4.52 | 10 <sup>6</sup> /μL | 3.80 - 5.50 |
| HGB    | 13.6 | g/dL                | 11.5 - 15.2 |
| HCT    | 41.3 | %                   | 35.0 - 46.0 |
| MCV    | 91.3 | μm <sup>3</sup>     | 77.0 - 97.0 |
| MCH    | 30.0 | pg                  | 26.0 - 34.0 |
| MCHC   | 32.9 | g/dL                | 32.0 - 35.0 |
| RDW-CV | 15.6 | %                   | 11.0 - 17.0 |
| RDW-SD | 56.2 | μm <sup>3</sup>     | 37.0 - 49.0 |

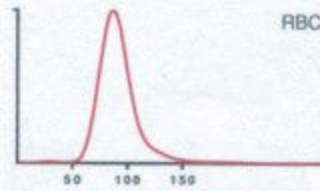

|       |      |                     | Range       |
|-------|------|---------------------|-------------|
| PLT   | 284  | 10 <sup>3</sup> /μL | 150 - 450   |
| PCT   | 0.29 | %                   | 0.15 - 0.40 |
| MPV   | 10.1 | μm <sup>3</sup>     | 8.0 - 11.0  |
| PDW   | 15.2 | μm <sup>3</sup>     | 11.0 - 22.0 |
| P-LCC | 90   | 10 <sup>3</sup> /μL | 44 - 140    |
| P-LCR | 31.7 | %                   | 18.0 - 50.0 |



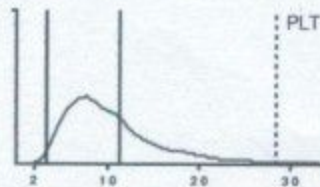

|     |      |                     | Range        |
|-----|------|---------------------|--------------|
| WBC | 5.57 | 10 <sup>3</sup> /μL | 3.50 - 10.00 |

|     | #    | Range       | %    | Range       |
|-----|------|-------------|------|-------------|
| NEU | 3.01 | 1.60 - 7.00 | 54.1 | 40.0 - 75.0 |
| LYM | 2.22 | 1.00 - 3.00 | 40.0 | 20.0 - 45.0 |
| MON | 0.16 | 0.20 - 0.80 | 2.9  | 2.0 - 10.0  |
| EOS | 0.09 | 0.00 - 0.50 | 1.6  | 1.0 - 6.0   |
| BAS | 0.08 | 0.00 - 0.15 | 1.4  | 0.0 - 1.0   |
| LIC | 0.01 | 0.00 - 0.10 | 0.2  | 0.0 - 1.0   |



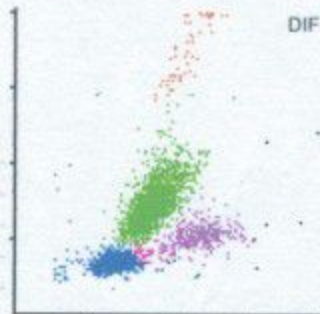

*Dr. R.S. Gupta*  
**Dr. R.S. GUPTA**  
 MD (Pathology) (MAHE)  
 RMC No. 7924/19778

Date :-09/03/2024

Name :- MRS. OMLATA CHOUDHARY

Age & Sex :- 42 Yrs/Female

Refd. :- Dr Mukesh Gupta M.D.

|                                      | TEST NAME                    | RESULT       | REFERENCE RANGE                 |        |
|--------------------------------------|------------------------------|--------------|---------------------------------|--------|
|                                      | ESR                          | 15           | 00 -20 mm/hrs                   |        |
|                                      | Blood Group & Rh Factor      | O * POSITIVE |                                 |        |
|                                      | HbA1C                        | 4.2          | 4 - 5.6%                        |        |
|                                      | Blood Sugar (R)              | 84.1         | < 150 mg/dl                     |        |
|                                      | Blood Sugar (PP)             | -            | < 140 mg/dl                     |        |
|                                      | Urine Sugar (F)              | NIL          | -                               |        |
|                                      | Urine Sugar (PP)             | NIL          | -                               |        |
| <b>LIVER</b>                         | S.Bilirubin Total            | 0.98         | 0.30 - 1.20 mg/dl               |        |
|                                      | S.Bilirubin Direct           | 0.28         | 0.10 - 0.30 mg/dl               |        |
|                                      | S.Bilirubin Indirect         | 0.70         | 0.30 - 0.90 mg/dl               |        |
|                                      | S.G.O.T.                     | 38           | > 37 u/l                        |        |
|                                      | S.G.P.T.                     | 47           | > 40 u/l                        |        |
|                                      | S.Alk. Phosp.                | 165          | 80 - 306 u/l                    |        |
|                                      | G.G.T.                       | 26.1         | 5 -40 u/l                       |        |
|                                      | Total Protein                | 6.8          | 6.5 - 8.5 gm/dl                 |        |
|                                      | Albumin                      | 3.6          | 3.8 - 5.4 gm/dl                 |        |
|                                      | Globulin                     | 3.2          | 2.3 - 3.5 gm/dl                 |        |
|                                      | A/G Ratio                    | 1.1          | -                               |        |
|                                      | AST/ALT Ratio                | 0.8          | -                               |        |
| <b>KIDNEY</b>                        | Blood Urea                   | 29.6         | 15 -45 mg/dl                    |        |
|                                      | S.Creatinine                 | 0.94         | 0.60 - 1.30 mg/dl               |        |
|                                      | BUN                          | 18.0         | 6 -24 mg/dl                     |        |
|                                      | S.Uric Acid                  | 5.6          | M 3.1 - 7.0, F 2.5 - 5.6 mg/dl  |        |
|                                      | BUN/Creatinine Ratio         | 19.1         | -                               |        |
| <b>LIPID PROFILE</b>                 | Total Cholesterol            | 148.1        | Up to 200 mg/dl                 |        |
|                                      | S.HDL                        | 44.1         | 30 - 70 mg/dl                   |        |
|                                      | S.LDL                        | 70.1         | Up to 170 mg/dl                 |        |
|                                      | S.VLDL                       | 34.1         | 5.0 - 40 mg/dl                  |        |
|                                      | S. Triglycerides             | 152.1        | Up to 170 mg/dl                 |        |
|                                      | LDL/HDL Ratio                | 1.5          | -                               |        |
|                                      | Total Cholesterol/ HDL Ratio | 3.2          | -                               |        |
| <b>THYROID</b>                       | T3                           | 101.1        | 40 - 181 ng/dl                  |        |
|                                      | T4                           | 6.8          | 4.6 - 10.5 µg/dl                |        |
|                                      | TSH                          | 1.02         | 0.30 - 5.0 mIU/l                |        |
| <b>URINE EXAMINATION</b>             |                              |              | <i>Microscopic Examination:</i> |        |
| <b>General/Chemical Examination:</b> | Colour                       | Pale Yellow  | RBC                             | Absent |
|                                      | Reaction                     | Acidic       | WBC                             | 2 -3   |
|                                      | Specific Gravity             | QNS          | Epithelial Cells                | 1 -2   |
|                                      | Appearance                   | Clear        | Cast                            | Absent |
|                                      | Albumin                      | Nil          | Crystal                         | Absent |
|                                      | Sugar                        | Nil          | Spermatozoa                     | Absent |
|                                      |                              |              | Amorphous Sediments             | Absent |
|                                      |                              | Other        | Absent                          |        |
| <b>X-RAY CHEST</b>                   | NORMAL STUDY                 |              |                                 |        |
| <b>STOOL EXAMINATION</b>             |                              |              | <i>Microscopic Examination:</i> |        |
| <b>General/Chemical Examination:</b> | Colour                       | -            | RBC                             | -      |
|                                      | Consistency                  | -            | WBC                             | -      |
|                                      |                              |              | Ova & Parasites                 | -      |

*Dr. R.S. Gupta*  
**Dr. R.S. GUPTA**  
 MD (Pathology) (MAHE)  
 Doctor. 792419778

**TECHNOLOGIST**

Date :- 09/03/2024

Name :- Mrs. Omlata Choudhary

Refd. :- Dr Mukesh Gupta MD

Age & Sex :- 43Yrs/ Female

## CYTO-PATHOLOGY

### PAP SMEAR

|                        |   |
|------------------------|---|
| 1. Specimen type       | Received two conventional smears.   |
| 2. Specimen adequacy   | Smears are satisfactory for evaluation.   |
| 3. Microscopic finding | Smears are moderately cellular comprises of predominantly intermediate with mature superficial squamous epithelial cells arranged in clusters & scattered singly. |
| 4. Inflammation        | Not seen  |
| 5. Bacilli             | Not seen  |
| 6. Endocervical cells  | Not seen  |
| 7. Koilocytic changes  | Not seen  |
| 8. Trichomonas         | Not seen  |
| 9. Dysplasia           | Nil   |
| 10. Neoplasia          | Nil   |
| 11. Endometrial cells  | Nil   |

**Impression:-** Negative for intraepithelial lesion or malignancy

  
Dr. R.S. GUPTA  
MD (Pathology) (MAHE)  
RMC No. 7924/19778  
Doctor

  
TECHNOLOGIST

All investigation have their own limitations regarding the sensitivity & specificity of individual assay procedures, isolated laboratory investigations never confirm the final diagnosis of the disease. They only help in arriving at a diagnosis in conjunction with clinical presentation and other related investigations. Report is not valid for medico-legal purpose subject to ALWAR jurisdiction only.



# दक्ष हॉस्पिटल

396, गाँधी नगर स्कीम नं.8, अलवर ( राज० ) ☎ 0144-2703340

## Sonography / 2D Echo Cardiography / Doppler Report

### 2D/ ECHO REPORT

Name: - Mrs. Omlata Choudhary

Age: - 42 Yrs

Date: - 9-Mar-24

Reg. No.: - Alw/2009/04

BOB health checkup

PROCEDURES:

M-MODE/2D/DOPPLER/COLOR/CONTRAST B.A.S. M<sup>2</sup>

| MEASUREMENT:         |      | NORMAL     |  | DOPPLER:            |     |            |     |        |
|----------------------|------|------------|--|---------------------|-----|------------|-----|--------|
| AOD                  | 20   | (20- 37mm) |  | MV                  | 0.6 | (0.8- 1.3) | MR  | No     |
| LA                   | 22   | (19- 40mm) |  | AV                  | 1.2 | (1.2- 1.8) | AR  | No     |
| AVO                  | 16   | (12- 25mm) |  | TV                  | 0.6 | (0.3- 0.8) | TR  | No     |
| RVDd.                | 12   | (03- 09mm) |  | PV                  | 0.8 | (0.7- 1.1) | PR  | No     |
| LVDd                 | 46   | (37- 56mm) |  | MITRAL VALVE-       |     |            |     |        |
| LVDs                 | 23.9 | (22- 40mm) |  |                     |     |            | AML | Normal |
| IVS d                | 7    | (06- 12mm) |  |                     |     |            | PML | Normal |
| IVS s                | 12   |            |  | AORTIC VALVE        |     |            |     |        |
| PWd                  | 4.5  | (05- 10mm) |  |                     |     |            |     | Normal |
| LV FUNCTION          |      |            |  | TV & PV are normal. |     |            |     |        |
| M- E- S Separation   |      | <0.9cm     |  |                     |     |            |     |        |
| Minor                |      | 24.42%     |  |                     |     |            |     |        |
| LV Ejection Fraction | 79%  | 65 +/- 12% |  |                     |     |            |     |        |

MITRAL A>E

LV WALL MOTION: NO RWMA

ALL CARDIAC CHAMBERS ARE NORMAL

ALL VALVES ARE NORMAL

NO CLOT, VEGETATION, PERICARDIAL EFFUSION

Adv: - Follow up/ review at higher center for confirmation

Note:- Please Correlate clinically. Due to technical limitations as well as inaccuracies inherent in the laboratory and statistical analysis of biological process. Diagnostic accuracy of ECHO is up to 95% only.  
Report is not valid for medico-legal purpose.

  
Dr. Rakesh Kumar Gupta  
PHYSICIAN  
Physician & Sonologist  
RM 5423/16282



"भ्रूण लिंग परीक्षण की शिकायत  
104 टोल फ्री सेवा पर भी की  
जा सकती है"

भ्रूण लिंग परीक्षण की शिकायत 104 टोल फ्री सेवा पर भी की जा सकती है।



# दक्ष हॉस्पिटल

396, गाँधी नगर स्कीम नं.8, अलवर (राज०) ☎ 0144-2703340

## Sonography / 2D Echo Cardiography / Doppler Report

NAME :- MRS OMLATA CHOUDHARY/F/42 YRS

9-Mar-24

BOB HEALTH CHECKUP

### U.S.G. OF ABDOMEN & PELVIS

#### LIVER

**Liver is 13.3cm mild increase** in size shape with normal echo-texture. Intra hepatic biliary radicals Are not dilated. No evidence of focal or diffuse lesion.

#### GALL BLADDER

Gall bladder is normally distended, lumen visualized appears clear,

#### PANCREAS

Pancreas is normal in size, shape & echo-texture. No evidence of focal or diffuse lesion. MPD not dilated.

#### SPLEEN

Spleen 8.0cm in size with normal shape & echo- texture. Spleen vein is normal. No evidence of focal or diffuse lesion

#### KIDNEY

Both kidneys are normal.

#### URINARY BLADDER

UB is normal.

#### UTERUS:

Uterus is **mild enlarge** in size (10.7x4.4x5.3cm) with homogenous echo-texture. Endometrial 11mm in thickness & echo genicity

#### OVARIES:

Both ovaries are normal.

Advice- follow up/ hormonal study review at higher center for confirmation

Please correlate clinically. USG accuracy is 95 % due to technical limitations as well as inaccuracies inherent in the laboratory and statistical analysis biological process.  
This report is not valid for medico-legal cases

  
**Dr. Mukesh Kumar Gupta**  
DR. MUKESH GUPTA  
Physician & Sonologist  
RM 5423/16202



"भ्रूण लिंग परीक्षण की शिकायत  
104 टोल फ्री सेवा पर भी की  
जा सकती है"

भ्रूण लिंग परीक्षण की शिकायत 104 टोल फ्री सेवा पर भी की जा सकती है।



# दक्ष हॉस्पिटल

396, गाँधी नगर स्कीम नं.8, अलवर ( राज० ) ☎ 0144-2703340

## Sonography / 2D Echo Cardiography / Doppler Report

NAME :- MRS OMLATA/F/42 YRS

10-Mar-24

BOB HEALTH CHECKUP

### U.S.G. OF BREAST

PROCEDURES: B-MODE SCAN DONE WITH LINEAR ARRAY TRANSDUCER

Left side:- In left breast all the quadrants and axillary area examined.  
Subcutaneous plane, muscular plane, glandular and retro mammary fat planes appear normal.  
No focal or diffuse lesion seen.

Right side:- In Right breast all the quadrants and axillary area examined.  
Subcutaneous plane, muscular plane, glandular and retro mammary fat planes appear normal.  
No focal or diffuse lesion seen.

No evidence of lymph node enlargement seen in both axillary areas.

Impression:- Normal USG breasts.

Please correlate clinically. USG accuracy is 95 % due to technical limitations as well as inaccuracies inherent in the laboratory and statistical analysis biological process.  
This report is not valid for medico-legal cases

DR. MUKESH GUPTA  
SONOLOGIST

Dr. Mukesh Kumar Gupta  
Physician & Sonologist  
RM 5423/16262



"भ्रूण लिंग परीक्षण की शिकायत  
104 टोल फ्री सेवा पर भी की  
सकती है"

भ्रूण लिंग परीक्षण की शिकायत 104 टोल फ्री सेवा पर भी की जा सकती है।

Female      Years

HR : 73 bpm  
 P : 96 ms  
 PR : 150 ms  
 QRS : 77 ms  
 QT/QTc : 355/393 ms  
 P/QRS/T : 42/58/37 °  
 RV5/SV1 : 0.750/0.572 mV

Diagnosis Information:  
 Sinus Rhythm  
 \*\*\*Normal ECG\*\*\*

Report Confirmed by:



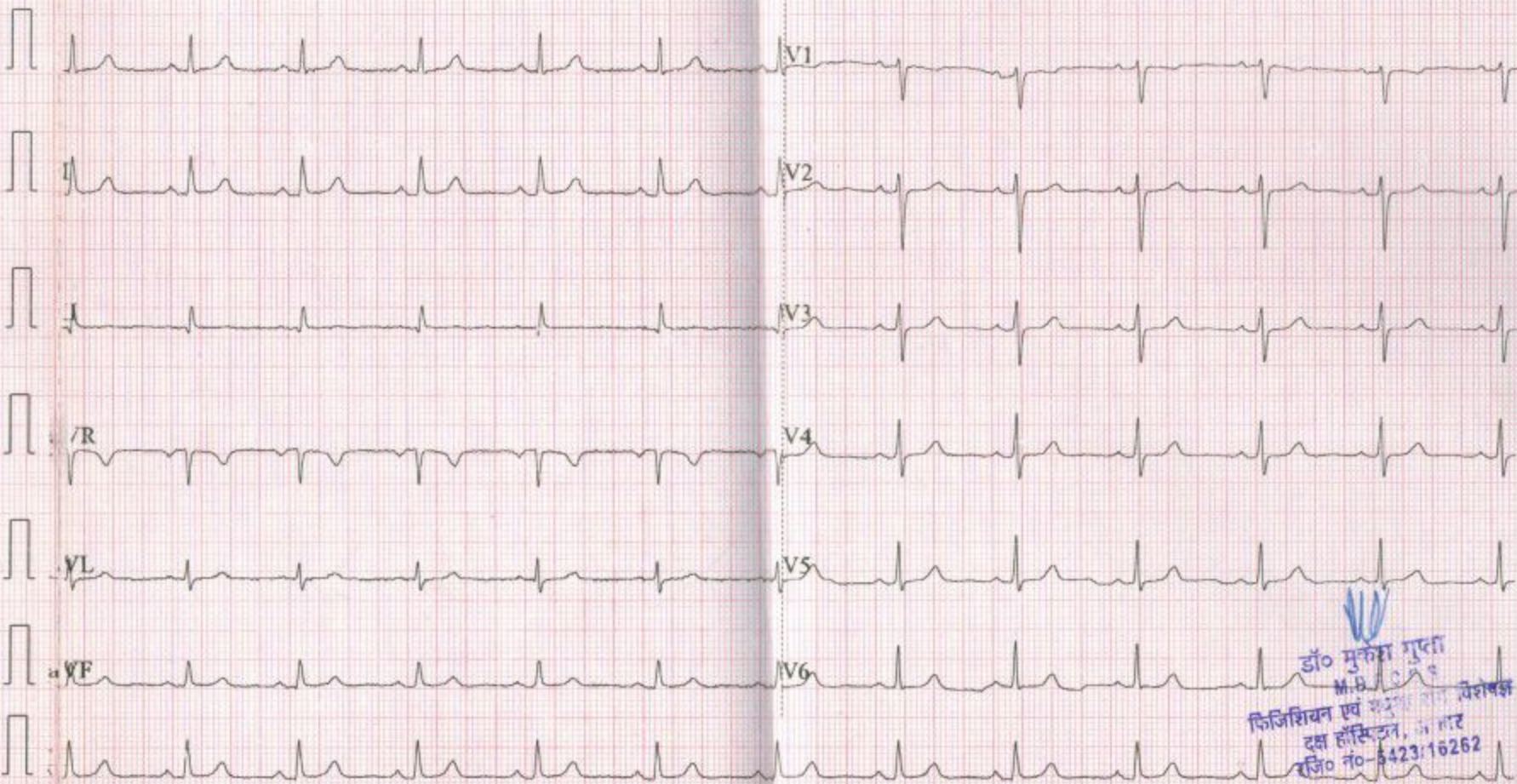

डॉ० मुकेश गुप्ता  
 M.B.B.S  
 किजिशियन एवं शल्य रोग विशेषज्ञ  
 दस हॉस्पिटल, नगर  
 फ़ोन नं०-542316262



R

