

Name : Chirag Jagdishbhai Shukla

20-09-24

Age : 47 years / male

Height : 169 cm
Weight : 72.65 kg
BMI = 25.4

came for fitness

Blood 2 - all

ECG: normal

chest XPA: normal



Patient Name	Mr Chirag Jagdishbhai Shukl	Age/Gen	47 Y,5 M,30 D/Male
UHID	OS2024022105	Ordering Doctor	Dr Hospital
Refer By		Sample Request	20-09-2024
Mob	9898876733	Sample Collected	20-09-2024 09:48 AM
Doctor	Dr Hospital	Specialty	Internal Medicine
Report Date	20-09-2024 01:26 PM	Specimen	Blood

Haematology

Service Name	Result	Unit	Reference Range
BGRh			
ABO	B		
Rh FACTOR	Positive		
CBC			
Hemoglobin(Hb)	14.5	g/dL	14-18
RBC COUNT	4.73	10*6/uL	4.2-5.4
Hematocrit(PCV)	43.8	%	42-52
MCV (Mean Cell Volume)	92.7	fL	76-96
MCH (Mean Corpuscular Hemoglobin)	30.7	pg	27-32
MCHC (Mean Corpuscular Hemoglobin Concentration)	33.1	g/dL	32-36
RDW (Red Cell Distribution Width)	14.9	%	11-16
WBC count - Total(TC)	6900	/cu.mm	4500-11000
Neutrophils	50	%	40-70
Lymphocyte.	39	%	20-40
Eosinophils.	4	%	2-10
Monocytes.	7 H	%	1-6
Basophils.	0	%	0-2
Platelet Count	265000	/cu.mm	150000-400000
ESR	16	mm/1hr	0-20



-----End of the Report-----

Patient Name	Mr Chirag Jagdishbhai Shukl	Age/Gen	47 Y,5 M,30 D/Male
UHID	OS2024022105	Ordering Doctor	Dr Hospital
Refer By		Sample Request	20-09-2024
Mob	9898876733	Sample Collected	20-09-2024 09:48 AM
Doctor	Dr Hospital	Specialty	Internal Medicine
Report Date	20-09-2024 01:26 PM	Specimen	Serum

Clinical Biochemistry

Service Name	Result	Unit	Reference Range
FBS	111 H	mg/dL	60-110
PP2BS	117	mg/dL	80-140
Serum Creatinine	1.21	mg/dL	0.74-1.35
S Billirubin			
Billirubin Total	0.73	mg/dL	0.2-2.0
Billirubin Direct	0.27 H	mg/dL	0.0-0.2
Billirubin Indirect	0.46	mg/dL	0.2-0.7
SGPT	19.0	U/L	5-42




-----End of the Report-----

Patient Name	Mr Chirag Jagdishbhai Shukl	Age/Gen	47 Y,5 M,30 D/Male
UHID	OS2024022105	Ordering Doctor	Dr Hospital
Refer By		Sample Request	20-09-2024
Mob	9898876733	Sample Collected	20-09-2024 09:48 AM
Doctor	Dr Hospital	Specialty	Internal Medicine
Report Date	20-09-2024 01:26 PM	Specimen	Urine

Clinical Pathology

Service Name	Result	Unit	Reference Range
URINE R/M			
Volume	20	ml	
Colour	Pale Yellow		
Appearance	Clear		
Specific Gravity	1.010		1.003-1.03
pH	6.0		4.6-8.0
Chemical Examination			
Protein.	Absent		
Glucose	Absent		
Ketones	Absent		
Bile pigments	Absent		
Bile salts	Absent		
Blood	Absent		
Nitrite	Absent		
Microscopic Examination			
Pus cells.	Occasional	/ hpf	
RBCs.	Absent		
Epithelial cells	Occasional		0-2
Cast	Absent		
Crystals	Absent		
Amorphous Deposit	Absent		
Bacteria	Absent		
Yeast	Absent		



Dr. Jignasha Mungra
Pathology
MD

-----End of the Report-----

NAME:	CHIRAG JAGDISHBHAI SHUKL
SEX/AGE:	47 Y,5 M,30 D MALE
PATIENT ID:	OS2024022105
REF. DR.:	DR. HOSPITAL ADMIN
DATE:	20-09-2024 12:02

CHEST X RAY

(PA VIEW)

- Both lung fields appear clear.
- Cardiac size appears within normal limits.
- Both domes of diaphragm appear normal.
- Both CP angles appear clear.
- Bony thoracic cage appears normal.
- No evidence of pneumothorax or pleural effusion is noted bilaterally.

Comment:

No significant abnormality is detected.

Clinical correlation and further investigation suggested. Thanks for reference.

Artefact +.



DR. GAURAV PARMAR
M.D. (CONSULTANT RADIOLOGIST)

47 Years

chirag shukl
Male

20-Sep-24 9:53:03 AM

oswal ayush hospital

Rate 63 . Sinus rhythm.....normal P axis, V-rate 50- 99

FR 120
QRSD 81
QT 359
QTc 368

--AXIS--
P 79
QRS 65
T 35

12 Lead: Standard Placement

- NORMAL ECG -

Unconfirmed Diagnosis



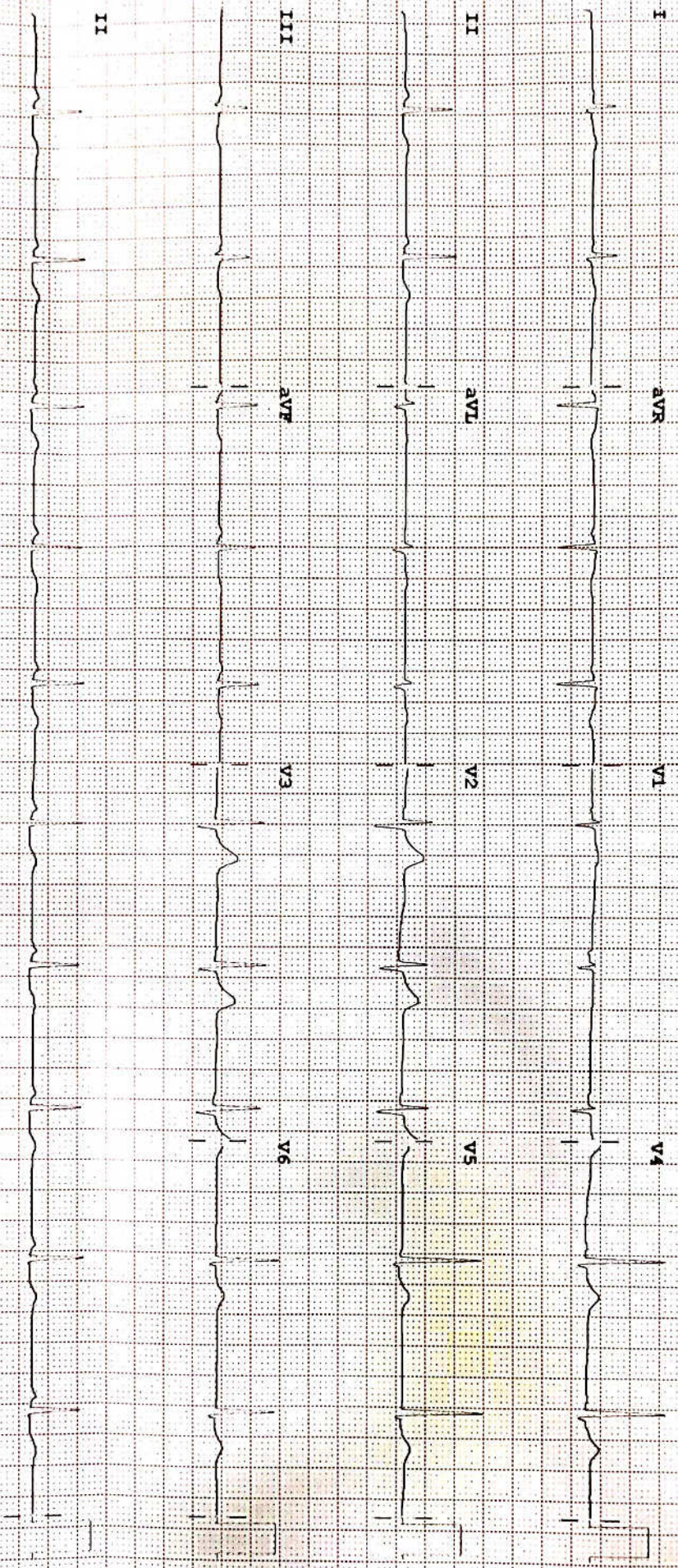

Device:

Speed: 25 mm/sec

Limb: 10 mm/mV

Chest: 10.0 mm/mV

F 50 - 0.50 - 40 Hz W

100B CL

P?

or PHILIPS

REORDER M22428