



V Palan



MURUGAN HOSPITALS

HEALING HANDS



LAB REPORT

Patient Name : Mrs. PADMINI.V
Age / Gender : 52-Years / Female
UHID ID : MH20210031318
Doctor Name : Dr. ARUN PRAKASH

OP Report No. : INVA2102549
Bill No. : INV2104150
Sample Date : 29/09/2021 - 11:31 AM
Report Date : 29/09/2021 - 02:21 PM

Test Name	Result	Units	Reference Interval
HAEMATOLOGY			
Complete Blood Cell Count(CBC)			
HAEMOGLOBIN	15.0	gms/dl	male :13.0 - 17.0 female :12.0 - 15.0
PACKED CELL VOLUME	<u>47.0</u>	%	male : 40 - 50 female : 36 - 46
RBC COUNT	<u>5.46</u>	millions cells/cu.mm	female: 3.8 - 4.8 male : 4.5 - 5.5
TOTAL WBC	7,900	Cells/Cumm	4,000 - 11,000
Differential Count			
NEUTROPHILS	53	%	40 - 65
LYMPHOCYTES	41	%	30-50
EOSINOPHILS	04	%	01-06
MONOCYTES	02	%	1-10
BASOPHILS	00	%	0-2
ESR 60 MTS	<u>03</u>	mm	5 - 20
PLATELET COUNT	3.24	Lakhs/cumm	1.5 - 4.5
MCV	86.1	fL	76 - 96
MCH	27.4	pg	27 - 32
MCHC	31.9	gms/dl	30 - 36

INTERPRETATION: Test done on automated three part cell counter, all abnormal results are reviewed and confirmed microscopically.

BLOOD GROUPING & RH TYPING " B " POSITIVE

Healing Hearts and Lives

264/125, Kilpauk Garden Road, Kilpauk, Chennai - 600 010.
Phone : +91 44 4644 8989 / 75500 53335 | Email : muruganhosp@gmail.com
Website : www.muruganhospitals.in



MURUGAN HOSPITALS

HEALING HANDS



LAB REPORT

Patient Name : Mrs. PADMINI.V
Age / Gender : 52-Years / Female
UHID ID : MH20210031318
Doctor Name : Dr. ARUN PRAKASH

OP Report No. : INVA2102549
Bill No. : INV2104150
Sample Date : 29/09/2021 - 11:31 AM
Report Date : 29/09/2021 - 02:21 PM

Test Name	Result	Units	Reference Interval
-----------	--------	-------	--------------------

BIO CHEMISTRY

BLOOD SUGAR FASTING	117	mgs/dl	70-110
BLOOD SUGAR POST PRANDIAL	<u>228</u>	mgs/dl	80- 160
SERUM URIC ACID	4.7	mg/dl	male 3.1-7.0 , female 2.5-5.6
LIPID PROFILE			
TOTALCHOLESTEROL	213	mg/dl	< 200
TRIGLYCERIDE	309	mg/dl	< 150
HDL	64	mg/dl	35 - 80
VLDL	62	mg/dl	2 to 30
LDL	87	mg/dl	<130
CHOLESTEROL/ HDL RATIO	3.3	mg/dl	

Healing Hearts and Lives

264/125, Kilpauk Garden Road, Kilpauk, Chennai - 600 010.
Phone : +91 44 4644 8989 / 75500 53335 | Email : muruganhosp@gmail.com
Website : www.muruganhospitals.in



MURUGAN HOSPITALS

HEALING HANDS



LAB REPORT

Patient Name : Mrs. PADMINLV
Age / Gender : 52-Years / Female
UHID ID : MH20210031318
Doctor Name : Dr. ARUN PRAKASH

OP Report No. : INVA2102549
Bill No. : INV2104150
Sample Date : 29/09/2021 - 11:31 AM
Report Date : 29/09/2021 - 02:21 PM

Test Name	Result	Units	Reference Interval
LIVER FUNCTION TEST			
BILLIRUBIN(TOTAL)	0.6	mg/dl	0.0 -1.0
BILLIRUBIN(DIRECT)	0.2	mg/dl	0.1- 0.30
BILLIRUBIN(INDIRECT)	0.4	mg/dl	0.2-0.8
SGOT	24	IU/L	0-38
SGPT	28	IU/L	0.0-40
ALKALINE PHOSPHATASE	80	IU/L	40-140 4-6Years 93-309 13-15Years 74-390
TOTAL PROTEIN	8.0	gm/dl	6.6-8.7
ALBUMIN	4.9	gm/dl	3.5 - 5.5
GLOBULIN	3.1	gm/dl	2.0-3.5
A/G RATIO	1.5		
HBA1C	6.5	%	normal: <6.0 good control: 6.1-7.0 fair control: 7.1- 8.0 poor control:8.1 -10.0 unsatisfactory: >10.0

Healing Hearts and Lives

264/125, Kilpauk Garden Road, Kilpauk, Chennai - 600 010.
Phone : +91 44 4644 8989 / 75500 53335 | Email : muruganhosp@gmail.com
Website : www.muruganhospitals.in



MURUGAN HOSPITALS

HEALING HANDS



LAB REPORT

Patient Name : Mrs. PADMINI.V
Age / Gender : 52-Years / Female
UHID ID : MH20210031318
Doctor Name : Dr. ARUN PRAKASH

OP Report No. : INVA2102549
Bill No. : INV2104150
Sample Date : 29/09/2021 - 11:31 AM
Report Date : 29/09/2021 - 02:21 PM

Test Name	Result	Units	Reference Interval
<u>CLINICAL PATHOLOGY</u>			
URINE SUGAR (PP)	TRACE		
URINE ROUTINE			
COLOUR	PALE YELLOW		
APPEARANCE	CLEAR		
REACTION	ACIDIC		
SUGAR	NIL		
ALBUMIN	NIL		
DEPOSITES			
PUS CELLS	2 - 3	/ HPF	
EPI CELLS	2 - 3	/ HPF	
RBC COUNT	NIL	/ HPF	
CAST	NIL		
CRYSTALS	NIL		
OTHERS	NIL		

NITHYALAB

Verified by

*** End of Report ***

Authorized Signature

Healing Hearts and Lives

264/125, Kilpauk Garden Road, Kilpauk, Chennai - 600 010.
Phone : +91 44 4644 8989 / 75500 53335 | Email : muruganhosp@gmail.com
Website : www.muruganhospitals.in



MURUGAN HOSPITALS

HEALING HANDS



LAB REPORT

Reg.ID : I - 29719
Patient Name : MRS. PADMINI
Contact No : -
Age : 55 (Female)
Referral : DR. ARUN PRAKASH S.
Source : MURUGAN HOSPITALS
Report ID : 41527

Reg. Date : Sep 29, 2021, 03:28 p.m.
Sample Date : Sep 29, 2021, 04:15 p.m.
Report Date : Sep 29, 2021, 10:09 p.m.
Print Date : Sep 29, 2021, 11:36 p.m.
Sample ID : 
1921091015

Test Description	Value(s)	Reference Range
------------------	----------	-----------------

TEST REPORT

CYTOLOGY

LAB ID: PAP - 106/2021

SPECIMEN: Liquid based cytology.

SPECIMEN ADEQUACY: Satisfactory for evaluation without endocervical cells.

INTERPRETATION / RESULT:

- **NEGATIVE FOR INTRAEPITHELIAL LESION OR MALIGNANCY, WITH REACTIVE CELLULAR CHANGES ASSOCIATED WITH ATROPHY.**

END OF REPORT


Dr. P. Preetha D.C.P., D.N.B(Path)
Consultant Pathologist

Note: All Lab test values are subjective and may have variation in context to age, gender and clinical status. The reference values given are a guidance, all variations in test values are to be interpreted with clinical correlation by the physician. **Healing Hearts and Lives**

Verified By / Date Time : / Sep 29, 2021, 11:36 p.m.

264/125, Kilpauk Garden Road, Kilpauk, Chennai - 600 010.
Phone : +91 44 4644 8989 / 75500 53335 | Email : muruganhosp@gmail.com
Website : www.muruganhospitals.in



MURUGAN HOSPITALS

HEALING HANDS



LAB REPORT

Reg.ID : I - 29719
 Patient Name : MRS. PADMINI
 Contact No : -
 Age : 55 (Female)
 Referral : DR. ARUN PRAKASH S.
 Source : MURUGAN HOSPITALS
 Report ID : 41528

Reg. Date : Sep 29, 2021, 03:28 p.m.
 Sample Date : Sep 29, 2021, 04:15 p.m.
 Report Date : Sep 29, 2021, 07:10 p.m.
 Print Date : Sep 29, 2021, 11:36 p.m.
 Sample ID : 
 1921091015

Test Description	Value(s)	Reference Range
------------------	----------	-----------------

TEST REPORT

CLINICAL PATHOLOGY

STOOL ANALYSIS

MACROSCOPIC EXAMINATION

Colour : Brownish
 Consistency : Solid
 Reaction (pH) : Alkaline
 Mucus : Absent
 Blood : Absent

MICROSCOPIC EXAMINATION

Pus cells : 3-4/hpf
 Epithelial cells : 2-3/hpf
 Rbc : Nil
 Ova : Nil
 Cyst : Nil
 Trophozoites : Nil
 Others : Bacteria Present

END OF REPORT



Dr. Hema Vaneeswari. C., MD
 CONSULTANT PATHOLOGIST

Note: All Lab test values are subjective and may have variation in context to age, gender and clinical status. The reference values given are a guidance, all variations in test values are to be interpreted with clinical correlation. **Healing Hearts and Lives**

Verified By / Date Time : / Sep 29, 2021, 11:36 p.m.

264/125, Kilpauk Garden Road, Kilpauk, Chennai - 600 010.
 Phone : +91 44 4644 8989 / 75500 53335 | Email : muruganhosp@gmail.com
 Website : www.muruganhospitals.in



MURUGAN HOSPITALS

HEALING HANDS



LAB REPORT

Patient Name : Mrs. PADMINI.V
 Age / Gender : 52-Years / Female
 UHID ID : MH20210031318
 Doctor Name : Dr. ARUN PRAKASH

OP Report No. : INVA2102549
 Bill No. : INV2104150
 Sample Date : 29/09/2021 - 11:31 AM
 Report Date : 30/09/2021 - 02:33 PM

Test Name	Result	Units	Reference Interval
ENDOCRINOLOGY			
T3	0.938	ng/ml	0.52-1.85
T4	9.253	ug/dl	5.0 -13.0 ug/dl
TSH	2.316	uIU/ml	0.39 - 6.16 uiu/ml

MALATHI
 Verified by

*** End of Report ***



Pass
DR. PAVITHRA, MD.
 Pathologist
 Reg. No.: 78256

Healing Hearts and Lives

264/125, Kilpauk Garden Road, Kilpauk, Chennai - 600 010.
 Phone : +91 44 4644 8989 / 75500 53335 | Email : muruganhosp@gmail.com
 Website : www.muruganhospitals.in



MURUGAN HOSPITALS

HEALING HANDS



LAB REPORT

Reg.ID : I - 29719
 Patient Name : MRS. PADMINI
 Contact No : -
 Age : 52 (Female)
 Referral : DR. ARUN PRAKASH S.
 Source : MURUGAN HOSPITALS
 Report ID : 41527

Reg. Date : Sep 29, 2021, 03:28 p.m.
 Sample Date : Sep 29, 2021, 04:15 p.m.
 Report Date : Sep 29, 2021, 10:09 p.m.
 Print Date : Sep 29, 2021, 11:36 p.m.
 Sample ID : 
 1921091015

Test Description	Value(s)	Reference Range
------------------	----------	-----------------

TEST REPORT

CYTOLOGY

LAB ID: PAP - 106/2021


SPECIMEN: Liquid based cytology.

SPECIMEN ADEQUACY: Satisfactory for evaluation without endocervical cells.

INTERPRETATION / RESULT:

- **NEGATIVE FOR INTRAEPITHELIAL LESION OR MALIGNANCY, WITH REACTIVE CELLULAR CHANGES ASSOCIATED WITH ATROPHY.**

END OF REPORT


 Dr. P. Preetha D.C.P., D.N.B (Path)
 Consultant Pathologist

Note: All Lab test values are subjective and may have variation in context to age, gender and clinical status. The reference values given are a guidance, all variations in test values are to be interpreted with clinical correlation and physician's judgment.

Healing Hearts and Lives
 264/125, Kilpauk Garden Road, Kilpauk, Chennai - 600 010.
 Phone : +91 44 4644 8989 / 75500 53335 | Email : muruganhosp@gmail.com
 Website : www.muruganhospitals.in



MURUGAN HOSPITALS

HEALING HANDS



LAB REPORT

Reg.ID : I - 29719
 Patient Name : MRS. PADMINI
 Contact No : -
 Age : 55 (Female)
 Referral : DR. ARUN PRAKASH S.
 Source : MURUGAN HOSPITALS
 Report ID : 41528

Reg. Date : Sep 29, 2021, 03:28 p.m.
 Sample Date : Sep 29, 2021, 04:15 p.m.
 Report Date : Sep 29, 2021, 07:10 p.m.
 Print Date : Sep 29, 2021, 11:36 p.m.
 Sample ID : 
 1921091015

Test Description	Value(s)	Reference Range
------------------	----------	-----------------

TEST REPORT

CLINICAL PATHOLOGY

STOOL ANALYSIS

MACROSCOPIC EXAMINATION

Colour : Brownish
 Consistency : Solid
 Reaction (pH) : Alkaline
 Mucus : Absent
 Blood : Absent

MICROSCOPIC EXAMINATION

Pus cells : 3-4/hpf
 Epithelial cells : 2-3/hpf
 Rbc : Nil
 Ova : Nil
 Cyst : Nil
 Trophozoites : Nil
 Others : Bacteria Present

END OF REPORT



Dr. Nema Vaneeswari. C., MD
 CONSULTANT PATHOLOGIST

Note: All Lab test values are subjective and may have variation in context to age, gender and clinical status. The reference values given are a guidance, all variations in test values are to be interpreted with clinical correlation. **Healing Hearts and Lives**

Verified By / Date Time : / Sep 29, 2021, 11:36 p.m.

264/125, Kilpauk Garden Road, Kilpauk, Chennai - 600 010.
 Phone : +91 44 4644 8989 / 75500 53335 | Email : muruganhosp@gmail.com
 Website : www.muruganhospitals.in



MURUGAN HOSPITALS

HEALING HANDS



LAB REPORT

Patient Name : Mrs. PADMINI.V
 Age / Gender : 52-Years / Female
 PHID ID : MH20210031318
 Doctor Name : Dr. ARUN PRAKASH

OP Report No. : INVA2102549
 Bill No. : INV2104150
 Sample Date : 29/09/2021 - 11:31 AM
 Report Date : 30/09/2021 - 02:33 PM

Test Name	Result	Units	Reference Interval
ENDOCRINOLOGY			
T3	0.938	ng/ml	0.52-1.85
T4	9.253	ug/dl	5.0 -13.0 ug/dl
TSH	2.316	uIU/ml	0.39 - 6.16 uiu/ml

MALATHI

Verified by

*** End of Report ***



Pass
DR. PAVITHRA, MD.
 Pathologist
 Reg. No.: 78256

Healing Hearts and Lives

264/125, Kilpauk Garden Road, Kilpauk, Chennai - 600 010.
 Phone : +91 44 4644 8989 / 75500 53335 | Email : muruganhosp@gmail.com
 Website : www.muruganhospitals.in



MURUGAN HOSPITALS
HEALING HANDS

Date: 29/09/2021

NAME OF PATIENT: MRS. V. PADMINI

AGE : 52 YEARS/ FEMALE

O/E

V/A

OD : 6/6 N6

OS : 6/6 N6

Within normal limits in both eyes.

IMPRESSION:

- Nil ophthalmic problem



264/125, Kilpauk Garden Road, Kilpauk, Chennai - 600 010.
☎ : +91 44 4644 8989 / 75500 53335 email : muruganhosp@gmail.com
Website : www.muruganhospitals.in

ID : 2109290010
Name : MRS PADMINI
Sex : Female
Divisions :

Data Time : 2021-09-29 11:52
Age : 52 years
BP : 120/80 mmHg
Bed No. :

Hospital : MURUGAN HOSPITALS
Height : 154 cm
Weight : 65 kg
Hospital No. :

Minnesota Code

HR 70 bpm
P Dur/PR int 111/151ms
QRS Dur 94 ms
QT/QTc int 375/405 ms
P/QRS/T axis 35/7/21 °

RV5/SV1 amp 1.313/0.763mV
RV5+SV1 amp 2.076mV
RV6/SV2 amp 1.114/0.180mV

Diagnosis Info
800: Sinus Rhythm
Normal ECG

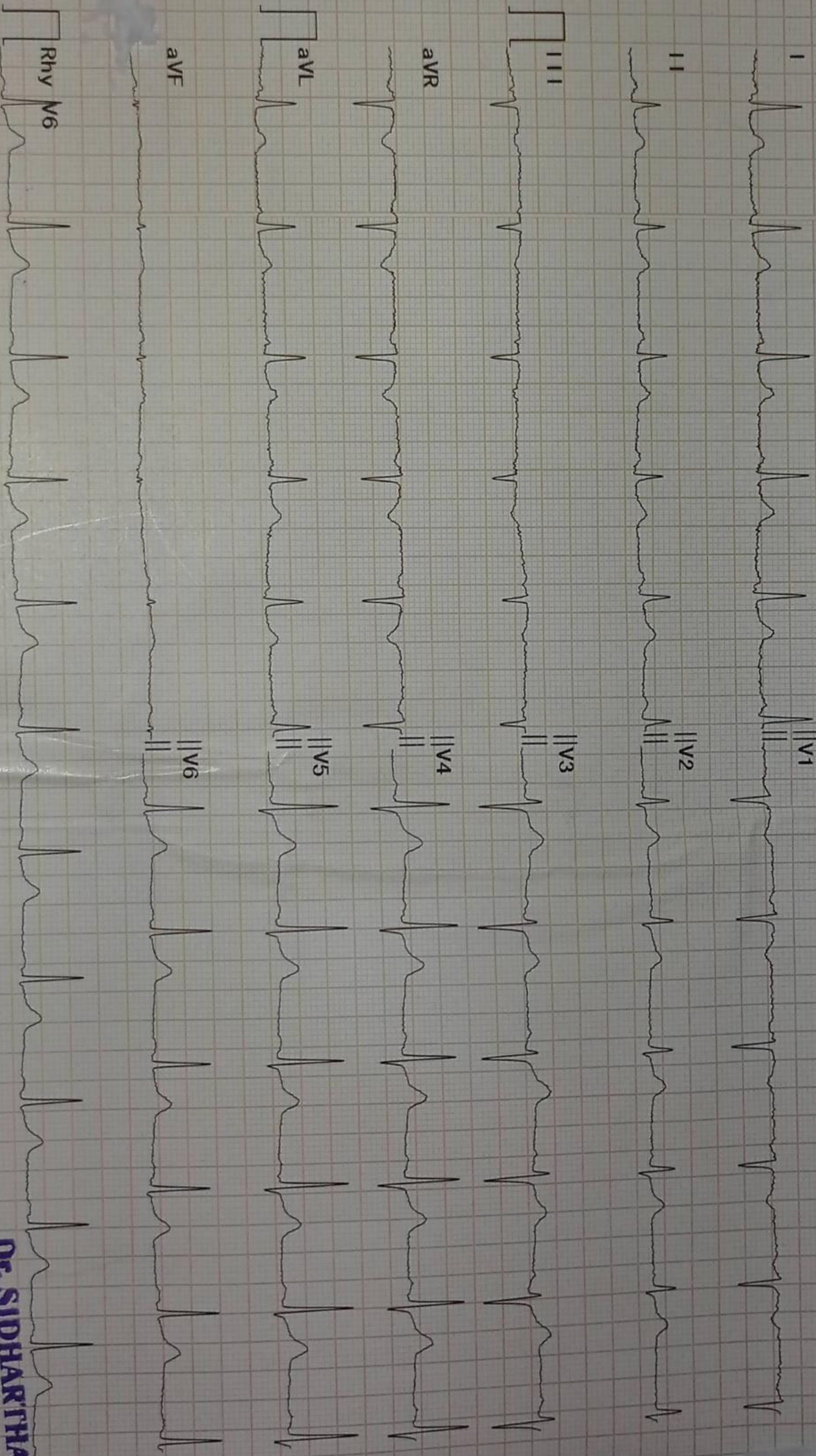

Diagnosis for reference, ask your doctor to confirm
AUTO PRINT 6X2+1R 70bpm

10 mm/mV 0.50Hz-45Hz AC 50Hz

25 mm/sec

Confirmed By :

Dr. SIDHARTHAN, MD., DM.,
Consultant Cardiologist
Reg. No. 62979

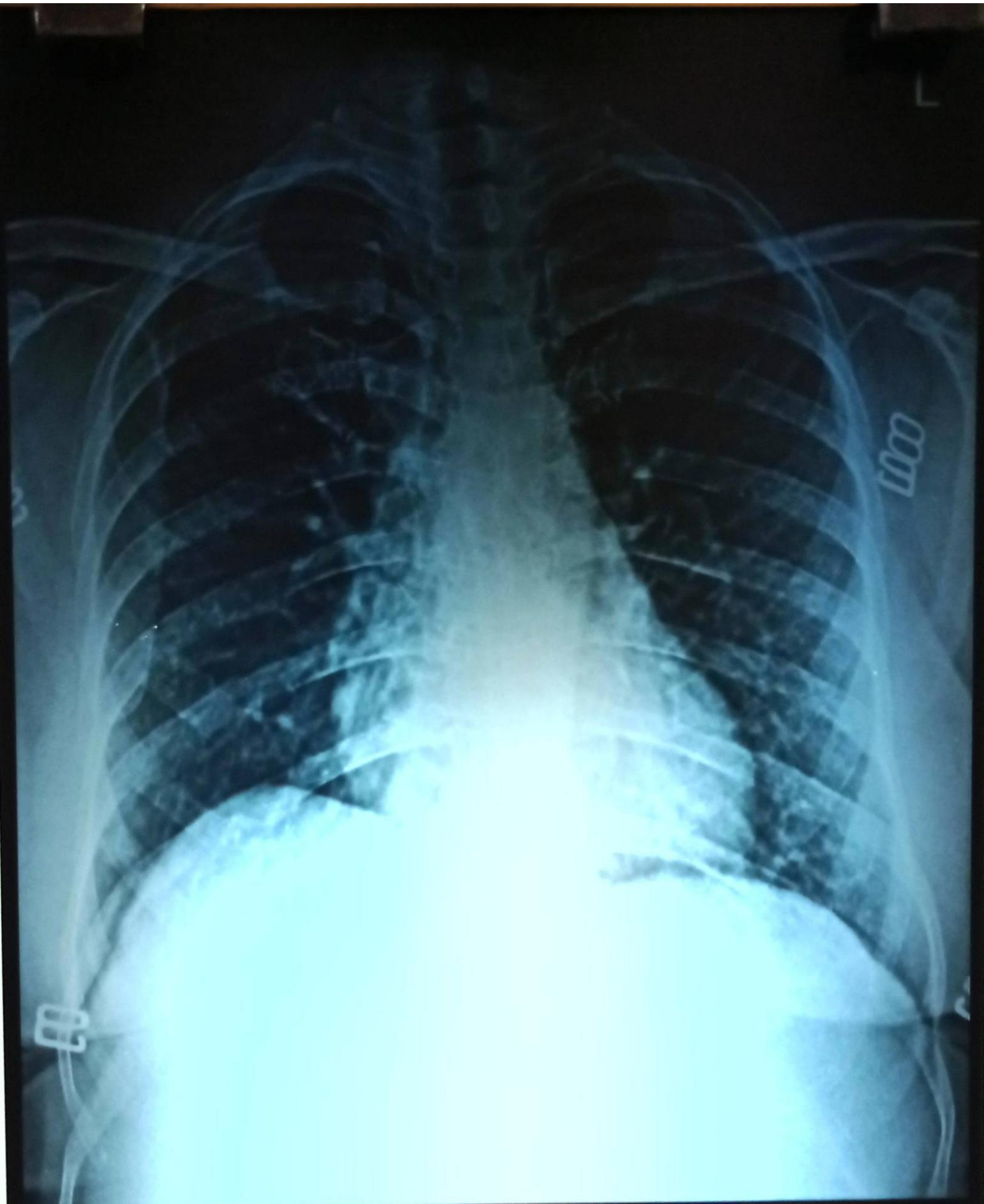

MRS.V.PADMINI 51YRS 31318 CHEST-PA 29-09-2021

MURUGAN HOSPITALS, KILPAUK, CHENNAI-10 PH NO: 7550053335/ 46448989





MURUGAN HOSPITALS
HEALING HANDS

29/09/2024

Mrs. Padmini

ENT

Tonsils ⊕ mild enlarged

No Ear pain / discharge ⊕.

No deviated Nasal Septum



264/125, Kilpauk Garden Road, Kilpauk, Chennai - 600 010.

☎ : +91 44 4644 8989 / 75500 53335 email : muruganhosp@gmail.com

Website : www.muruganhospitals.in



MURUGAN HOSPITALS
HEALING HANDS

29/09/2024

Mrs. Padmini

51/F

No dental cameras (T)
no disbursement



264/125, Kilpauk Garden Road, Kilpauk, Chennai - 600 010.

☎ : +91 44 4644 8989 / 75500 53335 email : muruganhosp@gmail.com

Website : www.muruganhospitals.in



MURUGAN HOSPITALS

HEALING HANDS



SCAN REPORT

NAME : MRS. V.PADMINI

AGE / SEX: 52 YEARS / FEMALE

CONSULTANT: DR. ARUN PRAKASH

UHID NO: MH20210031318

DATE : 29 - 09 - 2021

OP/IP : OUT PATIENT

CHEST XRAY PA VIEW

- Trachea is in midline.
- Hila appear Normal.
- Mediastinal shadow appears normal.
- Costophrenic&Cardiophrenic angles appear free.
- Cardiothoracic ratio is within normal limits.
- Lungs fields appear clear
- Bony thorax and soft tissue appear normal

IMPRESSION:

- No significant abnormality noted.



CONSULTANT RADIOLOGIST

Healing Hearts and Lives

264/125, Kilpauk Garden Road, Kilpauk, Chennai - 600 010. Phone : +91 44 2644 8989 / 26440519

Email : admin@muruganhospitals.in | Website : www.muruganhospitals.in



SCAN REPORT

NAME : MRS.PADMINI
AGE / SEX : 52Y/FEMALE
CONSULTANT: DR. ARUN PRAKASH

UHID NO :MH20210031318
IP / OP NO:OUTPATIENT
DATE :29.09.2021

ULTRASOUND SCAN OF ABDOMEN

LIVER: Normal in size and **increased in echotexture**. No focal lesions are seen. No dilatation of intra-hepatic biliary radicals present. Hepatic veins and IVC appear normal. Portal vein is normal in caliber. Common bile duct is normal in caliber.

GALL BLADDER: Normal in size and wall thickness. No evidence of any calculus or mass present. No evidence of pericholecystic collections.

PANCREAS: Normal in size and echotexture. No focal lesions are seen. No evidence of calculi or calcifications. No evidence of pancreatic duct dilation.

PARA AORTIC AREAS: Aorta and IVC appear normal. No evidence of para aortic lymphadenopathy.

SPLEEN: Normal in size and measures- 8.0 cm . Normal in echotexture. No evidence of focal lesions.

RIGHT KIDNEY: Measures 10.0 x 3.8 cm and is normal in size and echotexture. Cortico medullary differentiation is well maintained. There is no calculus hydronephrosis or mass.

LEFT KIDNEY: Measures 10.0 x 3.6 cm and is normal in size and echotexture. Cortico medullary differentiation is well maintained. There is no calculus hydronephrosis or mass.

Healing Hearts and Lives

264/125, Kilpauk Garden Road, Kilpauk, Chennai - 600 010. Phone : +91 44 2644 8989 / 26440519

Email : admin@muruganhospitals.in | Website : www.muruganhospitals.in

URINARY BLADDER: Normal in size, contour and wall thickness. There is no evidence of calculus or mass. No vesical diverticulum present.

UTERUS AND OVARIES: Post hysterectomy status.

No ascites / pleural fluid at present.

IMPRESSION:

- *Grade I fatty liver.*
- *Post hysterectomy status.*
- *No other significant abnormality detected.*


Dr. SAKTHI MDRD.,
Consultant Radiologist.



MURUGAN HOSPITALS

HEALING HANDS



ECHO CARDIOGRAM REPORT

NAME : MRS. PADMINI

UHID NO: MH20210031318

AGE&SEX : 52Y /FEMALE

IP/OP :OUT PATIENT

CONSULTANT: DR. ARUN PRAKASH

DATE : 29-09-2021

2D PLAX (mm)

RV - 38 mm
AO - 33 mm
LA - 36 mm

COLOR DOPPLER

Normal

M-Mode (mm)

IVS - 12 mm
PW - 10 mm
LVD - 38 mm
LVS - 25 mm
EF - 74 %
FS - 43 %

DOPPLER (m/sec)

MITRAL E - 0.3 m/s
MITRAL A - 0.8 m/s
PULMONARY - 1.1 m/s
AORTIC - 1.3 m/s
TRICUSPID - 0.5 m/s

IMPRESSION:

No RWMA
Normal biventricular function
No pulmonary hypertension
No pericardial effusion
No clot/ Vegetation.

Dr. SIDHARTHAN, MD.,DM.
Consultant Cardiologist
DR. SIDHARTHAN MD.,DM.,
CONSULTANT CARDIOLOGIST

Healing Hearts and Lives

264/125, Kilpauk Garden Road, Kilpauk, Chennai - 600 010.
Phone : +91 44 4644 8989 / 75500 53335 | Email : muruganhosp@gmail.com

Website : www.muruganhospitals.in