



Dr. MEHTA .Y
MBBS, DNB (Family Medicine)
Senior Consultant
Reg. No. : ANP20010000845KTK

AGHL - 1632165
Place Label Here
MR. MONOJIT GHOSH
Age - 34
If label not available, write Pt. Name, UHID No.,
Age, Sex, Date, Name of Treating Physician

Allergies : <u>NIL</u>	Fall Risk Assessment		Wt: <u>62.4</u> Ht: <u>164</u> T: _____ P: <u>89</u> BP: <u>173/74</u>
	H/o fall (within 1 year) Yes <input checked="" type="checkbox"/> No <input type="checkbox"/>	Mobility Aid Yes <input checked="" type="checkbox"/> No <input type="checkbox"/>	Dep. Inesp. Pain <u>0</u> /10

- ① Diabetes Mellitus - since Aug 2019
- on OHAs (not taken today). - FBS - 183
- HbA1c - 9.1%
- PPBS - 379
- ② HTN - since Aug 2019.
- on T. Cardace 2.5 mg 0-0-1.
- ③ Thrombocytopenia - ?Ethnic.
- ④ Dyslipidemia - LDL-C - 158 mg/dl.

R **Medicine Reconciliation Dose & Frequency Advice & Plan**

- Smoker cessation
- Diabetic, low fat, High fiber diet
- Regular walking

- R
1. ~~Tab. JARDIANCE 25. 1-0-0 after food to continue~~
 2. ~~Tab. OXRAMET-S XR-1000 after food to continue~~
 3. Tab. GPI 1-0-0 Before food to continue
 3. Tab. CARDACE 2.5 mg 1-0-0 to continue
 4. Tab. ROSEDAY 10 mg 0-0-1 after dinner to continue
 5. Cap. NURONZ-D 1-0-0 (AP) x 2 months


Kindly get this document scanned at the counter for the record purpose

Signature and Date

DEPT. OF APOLLO HEALTH CHECK



CASE RECORD

Name :	AGHL 0001832185 MR. MONOJIT GHOSH Age: 32 Year(s) Year(s)/Male 8 Feb 2023 9:01:46 AM	Age :	Sex : M/F
Age :		UHD :	

Physical Examination

General : Build Height **164 cm** Weight **62.4 kg** BMI :

Anaemia Icterus Cyanosis - Clubbing

Oedema Glands

HEAD & NECK :

ENT :

CVS : Heart Rate & Rhythm **89 bpm** **SPO2 99 %**

B.P. : Supine **113/74** Sitting Standing

Chest shape

Heart Sounds

Murmurs

Thrills

RS : Rate & Type

Breath Sounds

mm/kg.

Late S3

Normal Study

Normal

A = sil

abdo: - 9/5

YOUR CLINICAL TEST RESULTS

Mr. MONOJIT GHOSH

MALE / 32 Yrs / AGHL.0001632165 / AHBHC117097

2022 MEDIWHEEL FULL BODY HEALTH CHECK UP MALE BELOW 40 YEARS

Date : 06/02/2023

HEMOGRAM

Test Name	Result	Unit	Level	Range
Hemoglobin :Oxyhemoglobin method(Photometric measurement)	14.3	g/dL	●	13-17
RBC Count (Impedance)	4.81	x(10) ¹² /l	●	4.5 - 5.5
Packed cell volume (Calculated)	44	%	●	40 - 50
MCV (Derived from RBC histogram)	92	fL	●	83 - 101
MCH (Calculated)	30	pg	●	27 - 32
MCHC (Calculated)	33	g/dl	●	31.5 - 34.5
RDW (Calculated)	14.1 *	%	●	11.60-14.00
Platelet Count (Impedance)	113 *	x(10) ⁹ /l	●	150 - 450
WBC Count (Impedance)	8.88	x(10) ⁹ /l	●	4 - 11
Neutrophils	70	%	●	40 - 80
Lymphocytes	21	%	●	8.6 -23.8
Monocytes	7	%	●	2 - 10
Eosinophils	2	%	●	1 - 6
Basophils	0	%	●	0 - 2
ERYTHROCYTE SEDIMENTATION RATE (ESR) (Teflon Capillary Photometry)	35 *	mm/1st hr	●	Adult Male- 0 - 10

RINE ROUTINE (CUE)

Test Name	Result	Unit	Level	Range
Color :	Yellow			Yellow
Appearance	Clear			Clear
Volume :	30	ml		
Specific Gravity	6.0			
Specific Gravity	1.025 *		●	1.016 - 1.022

● Within Normal Range ● Boderline High/Low ● Outside Range

Page 6 of 6 Printed on : 06-Feb-2023 1:23:42PM

YOUR CLINICAL TEST RESULTS

Mr. MONOJIT GHOSH

MALE / 32 Yrs / AGHL.0001632165 / AHBHC117097

2022 MEDIWHEEL FULL BODY HEALTH CHECK UP MALE BELOW 40 YEARS

Date : 06/02/2023

Protein :	NEGATIVE		NEGATIVE
Glucose:	2+		NEGATIVE
Ketone	NEGATIVE		NEGATIVE
Bile Salts :	NEGATIVE		NEGATIVE
Bile Pigments:	NEGATIVE		NEGATIVE
Bilirubinogen	0.2	E.U./dL ●	0.2 - 1.0
Blood :	NEGATIVE		NEGATIVE
Nitrate:	NEGATIVE		NEGATIVE
Leucocyte Esterases	NEGATIVE		NEGATIVE
RBC	Nil	Cells/hpf	0 - 2
Pus Cells	1-2 /h.p.f	/HPF	0 - 5
Epithelial Cells	Occasional		Occasional - Few

BLOOD GROUPING AND TYPING (ABO and Rh)

Test Name	Result	Unit	Level	Range
Blood Group:	B			
Rh (D) Type:	POSITIVE			
Method:	COLUMN AGGLUTINATION			

LIVER FUNCTION TEST (PACKAGE)

Test Name	Result	Unit	Level	Range
ALT(SGPT) - SERUM	29	U/L	●	<= 50
GLOBULIN - SERUM - CALCULATED	2.8	g/dL	●	Adult 2.0 - 4.0
ALBUMIN:GLOBULIN (RATIO) - CALCULATED	1.6		●	0.8 - 2.0
ALBUMIN - SERUM	4.4	g/dL	●	Adult- 3.5-5.2
ALKALINE PHOSPHATASE - SERUM	95	U/L	●	Adult: 30 - 120
AST (SGOT) - SERUM	20	U/L	●	<= 50

Within Normal Range
 Borderline High/Low
 Outside Range

YOUR CLINICAL TEST RESULTS

Mr. MONOJIT GHOSH

MALE / 32 Yrs / AGHL.0001632165 / AHBHC117097

2022 MEDIWHEEL FULL BODY HEALTH CHECK UP MALE BELOW 40 YEARS

Date: 06/02/2023

BILIRUBIN, TOTAL - SERUM	0.61	mg/dL	●	0.30-1.20
--------------------------	------	-------	---	-----------

NEPHROLOGY RENAL PROFILE (RANDOM)

Test Name	Result	Unit	Level	Range
CHLORIDE - SERUM	104	mmol/L	●	98 - 107

LIPID PROFILE TEST (PACKAGE)

Test Name	Result	Unit	Level	Range
Total Cholesterol	239 *	mg/dL	●	"Desirable : <200 Borderline : 200 – 239 High Risk : >239 "

NEPHROLOGY RENAL PROFILE (RANDOM)

Test Name	Result	Unit	Level	Range
CREATININE - SERUM	0.89	mg/dL	●	Male : 0.9 -1.3

LIVER FUNCTION TEST (PACKAGE)

Test Name	Result	Unit	Level	Range
GGTP: GAMMA GLUTAMYL TRANSPEPTIDASE - SERUM	32	U/L	●	<= 55

GLUCOSE - SERUM / PLASMA (FASTING)

Test Name	Result	Unit	Level	Range
Glucose - Plasma (Fasting)	183 *	mg/dL	●	"Non-Diabetic :<= 100 Impaired Fasting Glucose:100-125 Diabetic :>= 126 "

GLYCATED HEMOGLOBIN (HBA1C) - WHOLE BLOOD

Test Name	Result	Unit	Level	Range
Glycosylated Hemoglobin (HbA1c)	9.1 *	%	●	"NON-DIABETICS<=5.6 PRE-DIABETIC: 5.7-6.4 DIABETIC>=6.5"

LIPID PROFILE TEST (PACKAGE)

Test Name	Result	Unit	Level	Range
HDL CHOLESTEROL - SERUM	66 *	mg/dL	●	"Low : <40 High: >59"

● Within Normal Range ● Borderline High/Low ● Outside Range

YOUR CLINICAL TEST RESULTS

Mr. MONOJIT GHOSH

MALE / 32 Yrs / AGHL.0001632165 / AHBHC117097

2022 MEDIWHEEL FULL BODY HEALTH CHECK UP MALE BELOW 40 YEARS

Date : 06/02/2023

LDL Cholesterol (Direct LDL)	158 *	mg/dL	●	"Optimal : <100Near/Above Optimal: 100 – 129Borderline High: 130 – 159High: 160 – 189Very High: > 189"
------------------------------	-------	-------	---	--

NEPHROLOGY RENAL PROFILE (RANDOM)

Test Name	Result	Unit	Level	Range
POTASSIUM - SERUM	4.2	mmol/L	●	3.5-5.1

LIVER FUNCTION TEST (PACKAGE)

Test Name	Result	Unit	Level	Range
PROTEIN TOTAL - SERUM	7.2	g/dL	●	ADULT: 6.0 - 8.5

NEPHROLOGY RENAL PROFILE (RANDOM)

Test Name	Result	Unit	Level	Range
SODIUM - SERUM	140	mmol/L	●	135 - 145

THYROID PROFILE - I(T3,T4 AND TSH)

Test Name	Result	Unit	Level	Range
TOTAL T3: TRI IODOTHYRONINE - SERUM	120.38	ng/dL	●	Adults: 87 - 178
TOTAL T4: THYROXINE - SERUM	10.3	µg/dL	●	5.93 - 13.29

LIPID PROFILE TEST (PACKAGE)

Test Name	Result	Unit	Level	Range
Triglycerides - Serum	172 *	mg/dL	●	"Normal: < 150Borderline High: 150 – 199High: 200 – 499Very High: > 499"
TOTAL CHOLESTEROL/HDL CHOLESTEROL RATIO(Calculated)	3.6		●	< 5.0

THYROID PROFILE - I(T3,T4 AND TSH)

Test Name	Result	Unit	Level	Range
THYROID STIMULATING HORMONE [TSH]	2.78	µIU/mL	●	0.34 - 5.6

NEPHROLOGY RENAL PROFILE (RANDOM)

● Within Normal Range ● Boderline High/Low ● Outside Range

YOUR CLINICAL TEST RESULTS

Mr. MONOJIT GHOSH

MALE / 32 Yrs / AGHL.0001632165 / AHBHC117097

2022 MEDIWHEEL FULL BODY HEALTH CHECK UP MALE BELOW 40 YEARS

Date : 06/02/2023

Test Name	Result	Unit	Level	Range
UREA - SERUM	30	mg/dL	●	15 - 45
URIC ACID - SERUM	4.2	mg/dL	●	Adult Male: 3.0 - 7.0

LIPID PROFILE TEST (PACKAGE)

Test Name	Result	Unit	Level	Range
/LDL CHOLESTEROL - SERUM	34	mg/dl	●	Desirable: <30

LIVER FUNCTION TEST (PACKAGE)

Test Name	Result	Unit	Level	Range
BILIRUBIN DIRECT - SERUM	0.09	mg/dL	●	upto 0.4
BILIRUBIN INDIRECT - SERUM - CALCULATED	0.52	mg/dL	●	0.1 - 1.0

NEPHROLOGY RENAL PROFILE (RANDOM)

Test Name	Result	Unit	Level	Range
BICARBONATE (HCO3) - SERUM	27		●	Healthy Adults: 22 - 29

● Within Normal Range ● Borderline High/Low ● Outside Range

YOUR CLINICAL TEST RESULTS

Mr. MONOJIT GHOSH

MALE / 32 Yrs / AGHL.0001632165 / AHBHC117097

2022 MEDIWHEEL FULL BODY HEALTH CHECK UP MALE BELOW 40 YEARS

Date : 06/02/2023

**INVESTIGATIONS NOT DONE / NOT YET REPORTED / NOT PART OF PACKAGE(LAB,RADIOLOGY
& CARDIOLOGY)**

Haematology

STOOL ROUTINE

Biochemistry

GLUCOSE - SERUM / PLASMA (RANDOM)

GLUCOSE - SERUM / PLASMA (POST PRANDIAL)

CARDIOLOGY

ECHO/TMT - OPTIONAL

Ultrasound Radiology

ULTRASOUND - WHOLE ABDOMEN

CARDIOLOGY

ECG

X Ray

X-RAY CHEST PA

● Within Normal Range ● Boderline High/Low ● Outside Range



DEPARTMENT OF BIOCHEMISTRY

Name : Mr. MONOJIT GHOSH Age : 32Yr 0Mth 0Days Gender : Male
 UHID : AGHL.0001632165 / AHBHC117097 W/BNo/RefNo : AHC
 SIN \ LRN : 8474532 \ 3702109
 Specimen : Plasma
 Ref Doctor : Dr. MHC



Collected on : 06-FEB-2023 12:03:10 PM Received on : 06-FEB-2023 01:10:19 PM Reported on : 06-FEB-2023 01:32:21 PM

2022 MEDIWHEEL FULL BODY HEALTH CHECK UP MALE BELOW 40 YEARS

<u>TEST NAME</u>	<u>RESULT</u>	<u>BIOLOGICAL REFERENCE INTERVALS</u>	<u>UNITS</u>
GLUCOSE - SERUM / PLASMA (POST PRANDIAL) (HEXO KINASE)			
GLUCOSE - PLASMA (POST PRANDIAL)	379 *	Non-Diabetic : <=140 Impaired Glucose Tolerance : 140-199 Diabetic : >=200	mg/dL

Report Status:Final

* - Abnormal Value

*** END OF REPORT ***


CHECKED BY 138762
723076

Printed On : 06-FEB-2023 02:31:52 PM

Govindaraju N L
GOVINDARAJU N L Dr.SABHARI PRIYA S
Clinical Biochemist Registrar

AH-QF-RD-04

DEPARTMENT OF RADIOLOGY

Patient's Details	AGHL0001632185		
UHID	MR. MONOJIT GHOSH	/Bed No.	:
I.P.No./Bill No.	Age: 32Year(s) Year(s)/Male	ed on	:
Accession Number	6 Feb 2023 9:01:46 AM	ted On	: 06-Feb-2023 11:24:14
Referring Doctor			

X-RAY CHEST PA VIEW

Lung fields appear clear bilaterally with normal bronchovascular markings.
 Cardiac silhouette and cardiothoracic ratio appear normal.
 Costophrenic angles appear normal on both sides.
 Domes of the diaphragm appear normal.
 Underlying bony and soft tissue shadows appear normal.

IMPRESSION:

No definite abnormality noted on the chest radiograph.



DR. MEDIPALLY MADHUKAR
 REGISTRAR

---END OF THE REPORT---

N.B. : This is only a professional opinion and not the final diagnosis. Radiological investigations are subject to variations due to technical limitations. Hence, correlation with clinical findings and other investigations should be carried out to know true nature of illness.

DEPARTMENT OF RADIOLOGY

Patient's Details	: Mr. MONOJIT GHOSH		M 032Y
UHID	: AGHL.0001632165	Ward/Bed No.	: AHC / AHC
I.P.No./Bill No.	: AHBHC117097	Scanned on	: 06-Feb-2023 12:11
Accession Number	: 10601.223011579	Reported On	:
Referring Doctor	: null		

ULTRASOUND WHOLE ABDOMEN

Clinical Information: - General health checkup.

Liver appears normal in size, shape and echopattern. No focal parenchymal lesions identified. No evidence of intra/extrahepatic biliary tree dilatation noted. Portal vein appears to be of normal size.

Gall bladder moderately distended. No definite calculi identified. No evidence of abnormal wall thickening noted.

Spleen appears normal in size, shape and echopattern. No focal parenchymal lesions identified.

Pancreas head appears normal. Rest obscured by bowel gases.

Both kidneys appear normal in size, shape and echopattern. Corticomedullary differentiation appears maintained. No evidence of calculi or hydronephrosis seen on either side.

Urinary bladder is distended and appears normal. No evidence of abnormal wall thickening noted.

Prostate appears normal in size. Normal echopattern noted within the gland.

No evidence of ascites or pleural effusion seen.

IMPRESSION:

USG study of the abdomen shows no significant abnormality.

- *Suggested clinical correlation.*

(Enclosed report) MI

DR. ANJITHA S
RESIDENT

DR. SHANTHALA Y.
DMRD, DNB
CONSULTANT RADIOLOGIST

N.B. : This is only a professional opinion and not the final diagnosis. Radiological investigations are subject to variations due to technical limitations. Hence, correlation with clinical findings and other investigations should be carried out to know true nature of illness.

MONOJIT GHOSH
Male

AGHL.0001632165
32 Years

Rate 77

PR 139
QRS 83
QTc 346
QTc 392

--AXIS--
P 70
QRS 4
T 33

12 Lead; Standard Placement

AGHL0001632165
MR. MONOJIT GHOSH
Age: 32 Year(s) Year(s)/Mo(s)
6 Feb 2023 8:01:45 AM



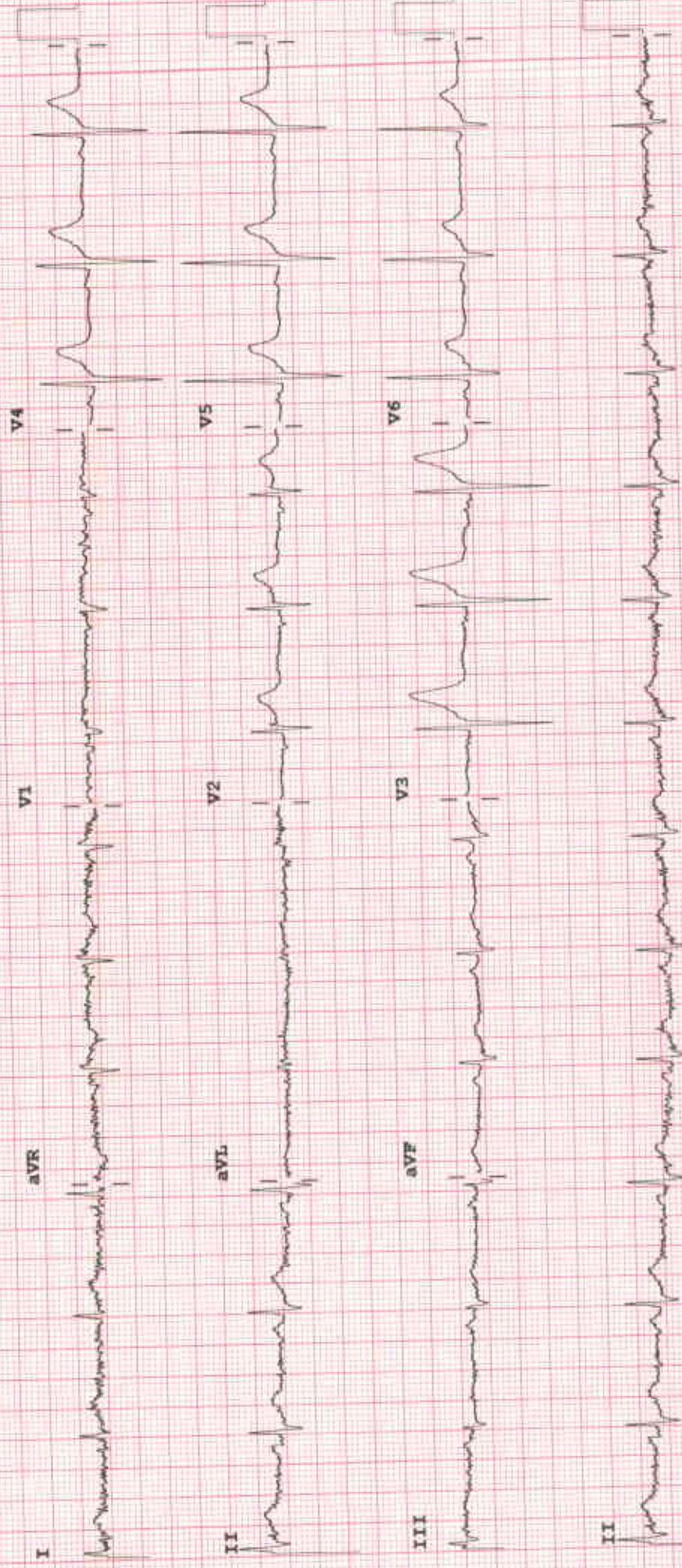

F 50~ 0.15-100 Hz 100B CL P?

Speed: 25 mm/sec Limb: 10 mm/mV Chest: 10.0 mm/mV

Device:

APOLLO HOSPITALS

Patient Details

Name: MONOJIT GHOSH ID: AGHL1632165
 Date: 06-Feb-23
 Age: 32 y Sex: M

Time: 13:01:19

Height: 164 cms

Weight: 62 Kgs



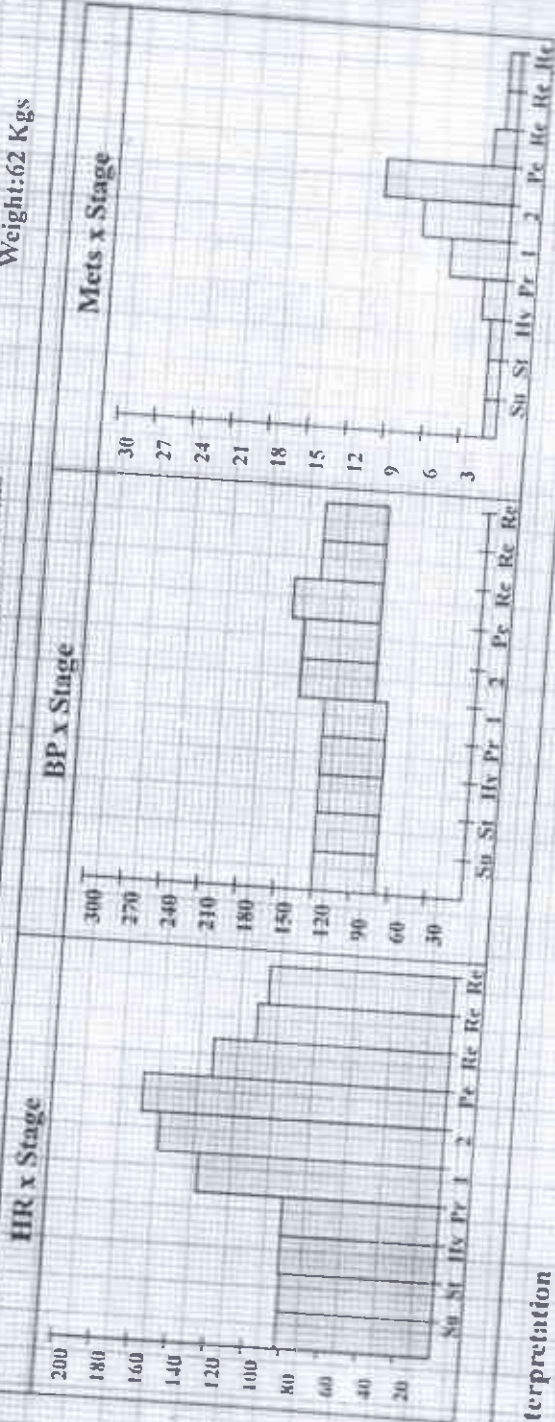

Interpretation

GOOD EFFORT TOLERANCE
 NORMAL HR AND BP RESPONSE
 NO ANGINA OR ARRHYTHMIAS
 NO SIGNIFICANT ST-T CHANGES NOTED
 IMP:- STRESS TEST NEGATIVE FOR INDUCIBLE ISCHAEMIA.

Ref. Doctor: AHC

(Summary Report edited by user.)

[Handwritten Signature]

Doctor: DR K M NAIR

Scholar CS-20119

[Handwritten Signature]