



## **APOLLO CLINIC @ OM TOWER**Opp. of Rabindra Bharati University

#### DR. SOURADEEP RAY

MBBS, MS (ENT) ASSOCIATE PROFESSOR R.G. KAR MEDICAL, KOLKATA. REGD.NO. 63999 (WBMC)

#### TO WHOM IT MAY CONCERN

THIS IS TO CERTIFY THAT MR. ANIRBAN BANDYOPADHYAY 32Y/ MALE, HAS NO PROBLEM IN HIS EAR, NOSE AND THROAT.

HIS EAR IS CLEAN, NO HEARING PROBLEM.
HIS NASAL PASAGE IS CLEAR, WITH PROPER SMELLING CAPACITY.
HIS THROAT IS CLEAR, NO INFECTION FOUND IN TONSILS.

DATE: 30.08.21

SIGNATURE DC STAMP

APOLLO CLINIC OM TOWER 36C, B.T ROAD OPP "RBU". KOL 700002 Ph 033 25565555 033 25563333

APOLLO CLINIC @ OM TOWER

Opp. of Rabindra Bharati University Licensee: Satyam Credit Pvt. Ltd.

36C, B. T. Road, Kolkata - 700 002

E-mail:sinthimor@theapolloclinic.com













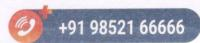

APOLLO CLINIC @ OM TOWER Opp. of Rabindra Bharati University

#### DR. BOUDHAYAN BHATTACHARJEE

MBBS. (MEDICAL COLLEGE, KOLKATA) MD (TROPICAL MEDICINE) CONSULTANT PHYSICIAN & INTENSIVIST REGN. NO. 65631WBMC

#### TO WHOM IT MAY CONCERN

THIS IS TO CERTIFY THAT, MR. ANIRBAN BANDYOPADHYAY 32Y/ MALE, IS PHYSICALLY FIT.

HIS ALL REPORTS ARE IN NORMAL RANGE.

DATE: 30.08.21

Dr. BOUDHAYAN BHATTACHARJEE MBBS, MD (TROPICAL MEDICINE) 65631 of WBMC

SIGNATURE
STAMP

APOLLO CLINIC OM TOWER 36C, B.T ROAD OPP "RBU" KOL 700002 Ph 033 25565555 033 25563333

APOLLO CLINIC @ OM TOWER
Opp. of Rabindra Bharati University
Licensee: Satyam Credit Pvt. Ltd.

36C, B. T. Road, Kolkata - 700 002

E-mail: sinthimor@theapolloclinic.com satyamcreditpvtltd@gmail.com











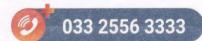

# Apollo Clinic Expertise. Closer to you.

**APOLLO CLINIC @ OM TOWER**Opp. of Rabindra Bharati University

#### DR. ABHIRUP MUKHERJEE

BDS (WBUHS) Oral & Dental Surgeon Regn.No. 3726 Part A (Wbdc)

### TO WHOM IT MAY CONCERN

THIS IS TO CERTIFY THAT MR. ANIRBAN BANDYOPADHYAY 32Y/ MALE, HAS NO ORAL PROBLEM.

THERE IS NO CAVITY AND BAD SMELL OBSRVED IN HIS MOUTH.

DATE: 30 /08 /21

Dr. BOUDHAYAN BHATTACHARJEE MBBS, MD (TROPICAL MEDICINE) 65631 of WBMC

A. Mukhergee

SIGNATURE DC STAMP

APOLLO CLINIC OM TOWER 36C, B.T ROAD OPP "RBU" KOL 700002 Ph 033 25565555 033 25563333

APOLLO CLINIC @ OM TOWER
Opp. of Rabindra Bharati University
Licensee: Satyam Credit Pvt. Ltd.

36C, B.T. Road, Kolkata - 700 002

E-mail: sinthimor@theapolloclinic.com satyamcreditpvtltd@gmail.com

