

Patient Name	MR.LAKKANNA	Requested By	EHP
MRN	20110000012694	Procedure DateTime	04-06-2022 10:17
Age/Sex	56Y/Male	Hospital	NH-JAYANAGAR

CHEST RADIOGRAPH (PA VIEW)

CLINICAL DETAILS: For health checkup.

FINDINGS:

- The lung fields and bronchovascular markings appear normal.
- The cardiac size is within normal limits.
- Mediastinum and great vessels are within normal limits.
- Trachea is normal and is central. The hilar shadows are unremarkable.
- The costo-phrenic angles are clear. No evidence of pleural effusion or pneumothorax.
- The visualized bones and soft tissue structures appear normal.
- Both the diaphragmatic domes appear normal.

IMPRESSION:

- No significant abnormality detected.



Dr. Sri Ranjini, DMRD, DNB
Consultant Radiologist

This report has been generated from NH Teleradiology 24/7, a service of Narayana Health

-- End of Report --

Page 1 of 1



Narayana Multispeciality Clinic

17/1, 30th Cross, 8th 'B' Main Road, 4th Block, Jayanagar, Bangalore - 560 011

Clinic No. : 8884000991, 9513919615, Pharmacy No. : 9513919615

E-mail: info.jayanagar@narayanahealth.org, web : www.narayanahealth.org

ID: 2011-12694
Name: MR LAKKANNA
Age: 56 Years
Gender: Male

04-06-2022 11:11:58 AM

Heart Rate	68 bpm
PR Interval	146 ms
QRS Duration	94 ms
QT/QTc Interval	392/406 ms
P/QRS/T Axes	63/-7/-17 deg
Dr: Hodges	



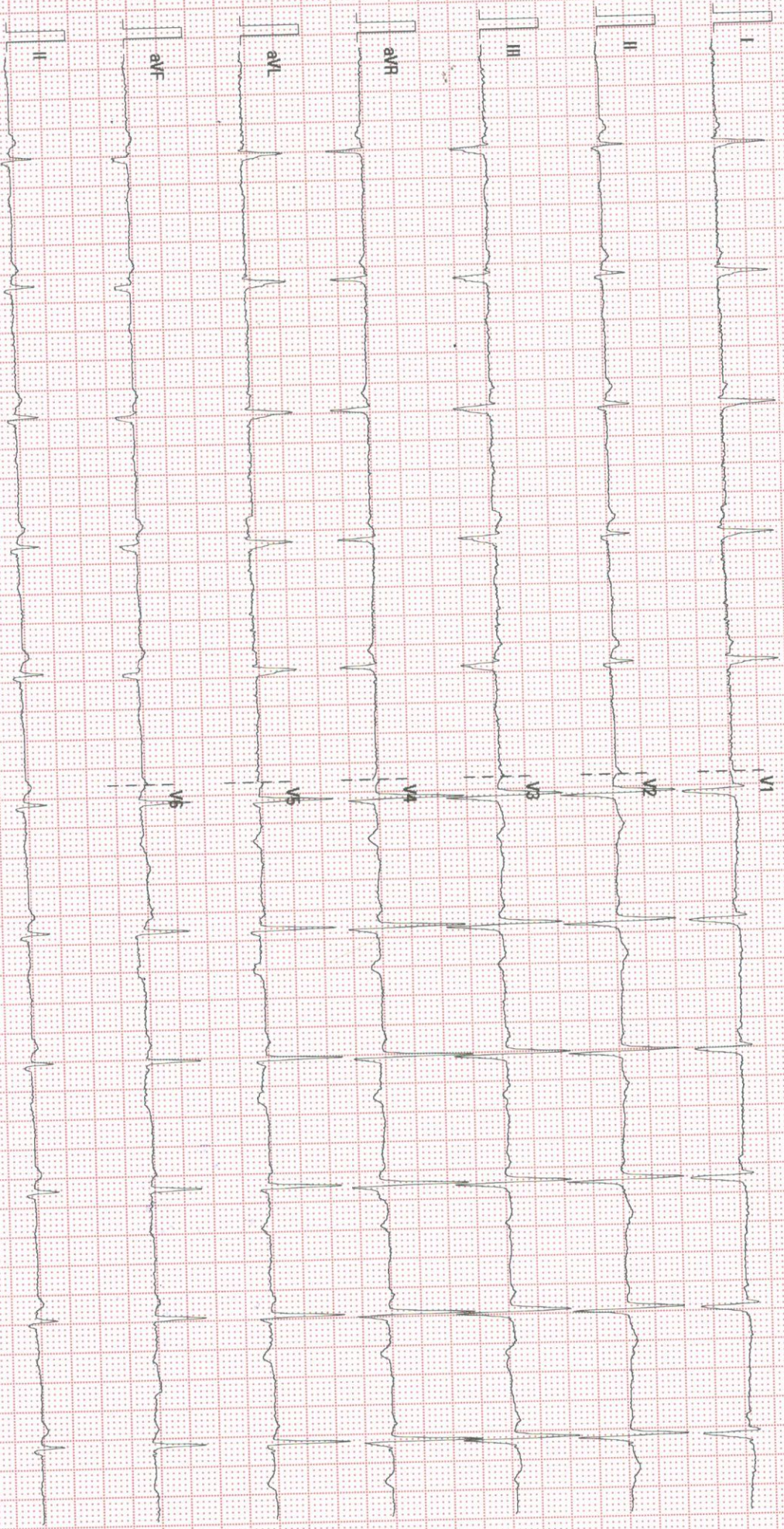

25 mm/s
10 mm/mV
50 Hz
BDR 35 Hz

NARAYANA HEALTH, JAYANAGAR

02.06.00.V28.4.1

SN:FN-73007176

ADULT TRANS-THORACIC ECHO REPORT

NAME : MR.LAKKANNA

AGE/SEX : 56YRS/MALE

MRN NO : 20110000012694

DATE : 04.06.2022

FINAL DIAGNOSIS:

- NORMAL CHAMBER DIMENSIONS
- NO RWMA
- MR-MILD
- AR-MILD/SCLEROTIC AV
- NORMAL PA PRESSURE
- NORMAL RV/LV FUNCTION
- LVEF- 60 %

MEASUREMENTS

AO: 26 mm

LVID(d) : 43 mm

IVS (d) : 12 mm

RA : 30 MM

LA: 36 mm

LVID(s) : 26 mm

PW (d) : 11 mm

RV : 27 MM

EF: 60 %

VALVES

MITRAL VALVE : NORMAL

AORTIC VALVE : SCLEROTIC WITH NORMAL LEAFLET MOBILITY

TRICUSPID VALVE : NORMAL

PULMONARY VALVE : NORMAL

CHAMBERS

LEFT ATRIUM : NORMAL

RIGHT ATRIUM : NORMAL

LEFT VENTRICLE : NORMAL, MILD CONCENTRIC LVH, NORMAL LV FUNCTION

RIGHT VENTRICLE : NORMAL, TAPSE-20 MM, NORMAL RV FUNCTION

RVOT/LVOT : NORMAL



SEPTAE

IVS : INTACT

IAS : INTACT

GREAT ARTERIES

AORTA : NORMAL, AORTIC ANNULUS-20 MM, LEFT ARCH

PULMONARY ARTERY : NORMAL

DOPPLER DATA

MITRAL VALVE : E/A – 0.6 /0.9 M/S, MILD LVDD, MR-MILD

AORTIC VALVE : PG- 7 MMHG, AR-MILD

TRICUSPID VALVE : TR- TRIVIAL, PASP- 23 MMHG

PULMONARY VALVE : PG- 3 MMHG

WALL MOTION ABNORMALITIES: NO RWMA

PERICARDIUM : NORMAL

VEGETATION/THROMBUS: ABSENT

OTHER FINDINGS

IVC- 14 MM NORMAL SIZED, COLLAPSIBILITY >50%, RAP -3 MM

SINUS RHYTHM/ HR – 68 BPM

DR.SURESH P V
CONSULTANT CARDIOLOGIST


VISHALAKSHI H R
CARDIAC SONOGRAPHER

Patient Name : Mr. Lakkanna

Patient ID : 20110000012694

Age : 56Years

Sex : Male

Referring Doctor : EHP

Date : 04.06.2022

ULTRASOUND ABDOMEN AND PELVIS

FINDINGS:

Liver is normal in size and shows **diffuse increased** echopattern. No intra or extra hepatic biliary duct dilatation. No focal lesions.

Portal vein is normal in size, course and caliber. **CBD** is not dilated.

Gall bladder is normal without evidence of calculi, No wall thickening or pericholecystic fluid.

Pancreas to the extent visualized, appears normal in size, contour and echogenicity.

Spleen is normal in size, shape, contour and echogenicity. No evidence of mass or focal lesions.

Right Kidney is normal in size (measures 9.9cm in length & 1.4cm in parenchymal thickness), position, shape and echopattern. Corticomedullary differentiation is maintained. No evidence of calculi or hydronephrosis. **Shows a simple Cyst in the lower pole, measuring 1.1x0.9cm.**

Left Kidney is normal in size (measures 9.8cm in length & 1.3cm in parenchymal thickness), position, shape and echopattern. Corticomedullary differentiation is maintained. No evidence of calculi or hydronephrosis. **Shows few simple Cysts, largest in the mid pole, largest measuring 1.2x1.0cm.**

Retroperitoneum – Obscured by bowel gas.

Urinary Bladder is well distended. Wall thickness is normal. No evidence of calculi, mass or mural lesion.

Pre void – 294cc Post void - 53cc

Prostate is normal in echopattern and **moderately enlarged** in size, measures 4.2x4.4x4.3cm, Volume - 42cc.

Fluid - There is no ascites or pleural effusion.

IMPRESSION:

- **Grade I fatty liver.**
- **Bilateral simple renal cysts.**
- **Grade II prostatomegaly.**



Dr B S Ramkumar 35772
Consultant Radiologist

Disclaimer:

Note: Investigations have their limitations. Solitary pathological/Radiological and other investigations never confirm the final diagnosis. They only help in diagnosing the disease in correlation to clinical symptoms and other related tests. Please interpret accordingly. This Report is not for Medico - Legal Purposes.

