



Medicover Hospitals
VENKOJIPALAM VISAKHAPATNAM - 530017
ANDHRA PRADESH - INDIA
PHONE NO : 0891-6829999



Dr. RAKESH P
MD
GENERAL PHYSICIAN

NAME : purusottam T AGE 41/M

WT: 75.3 kg's

HT: 166 cm's

BP: 150/110 mmHg

PR 90% min

Medicover Unit - I
18-1-3, KGH Down, Maharani-peta,
Jagadamba Junction, Visakhapatnam
Andhrapradesh - 530 002.
Ph: +91 96526 69351

Medicover Unit - III
Sry. No.27, Plot No.05, BRTS Road,
Health City, Arilova, Chinnagadhili Mandal,
Visakhapatnam, Andhrapradesh - 530 040.
Ph: +91 0891 6677888

Medicover - MVP
1-1-83, Sector-6, Venkojipalem,
MVP Colony, Visakhapatnam,
Andhrapradesh-530017.
Ph: +91 8886655677



MEDICOVER
HOSPITALS

A UNIT OF SAHRUDAYA HEALTHCARE PVT LTD.

Medicover Hospitals

VENKOJIPALAM VISKHAPATNAM -530017

ANDHRA PRADESH -INDIA

PHONO NO : 0891-6829999

OPHTHALMOLOGIST CONSULTATION

NAME: _____

AGE: 41

DATE : _____

mk 6/6
6/6

no thro on, itn

Add +1.00 sph *(myopia)*

ALSWNL

lens 0.3u
0.3u / h

Am
you're

(signature)

Medicover Unit - I

18-1-3, KGH Down, Maharani-peta,
Jagadamba Junction, Visakapantam,
Andhrapradesh - 530 002.
Ph: +91 96526 69351

Medicover Unit - III

Sry. No. 27, Plot No. 05, BRTS Road,
Health City, Arilova, Chinnagadalu Mandal,
Visakhapatnam, Andhrapradesh - 530 040.
Ph: +91 08916677888

Medicover - MVP

1-1-83, Sector -6, Venkojipalem,
MVP Colony, Visakapatnam,
Andhrapradesh-530017.
Ph: +91 8886655677



**MEDICOVER
HOSPITALS**

A UNIT OF SAHRUDAYA HEALTHCARE PVT LTD.

MEDICOVER HOSPITALS

VENKOJIPALEM VISAKHAPATNAM -530017
ANDHRA PRADESH -INDIA
PHOpppNE NO ; 0891-6829999

Dr. DENTAL CONSULTATION CONSULTANT DENTAL

NAME :

AGE :

Pt c/o general check up

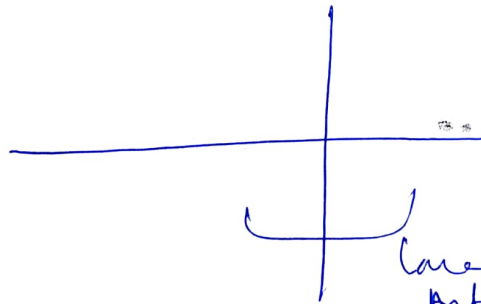

Lower
Anterior
deposits

Adv

Scaling

stains +
calcs +

No Medical
history

Law

Medicover Unit - I
18-1-3, KGH Down, Maharanipeta,
Jagadamba Junction, Visakhapatnam,
Andhrapradesh - 530 002.
Ph: +91 96526 69351

Medicover Unit - III
Sry. No. 27, Plot No. 05, BRTS Road,
Health City, Arilova, Chinnagadiii Mandal,
Visakhapatnam, Andhrapradesh - 530 040.
Ph: +91 0891-6677888

Medicover - MVP
1-1-83, Sector-6, Venkojipalem,
MVP Colony, Visakhapatnam,
Andhrapradesh-530017.
Ph: +91 8886655677



Medicover Hospitals

VENKOJIPALAM VISAKHAPATNAM - 530017
ANDHRA PRADESH - INDIA



MEDICOVER HOSPITALS

A UNIT OF SAHRUDAYA HEALTHCARE PVT LTD.

Lab Report

Patient Name	: Mr. PURUSHOTTAM TADDI	Age /Gender	: 41 Y(s)/Male
Bill No/ UMR No	: V4BC224195/V4U180790	Referred By	: Dr. CMO
Received Dt	: 13-Apr-24 08:21 am	Report Date	: 13-Apr-24 09:58 am
Lab No	: 120000603326		

Parameter	Result Values	Biological Reference
CBC(COMPLETE BLOOD COUNT)		
RBC		
HAEMOGLOBIN	14.1	13.0 - 17.0 g/dl
R B C COUNT	5.0	4.5 - 5.5 10 ⁶ /μL
PCV/HCT	41	40 - 50 %
MCV	* 81	83 - 101 fl
MCH	28	27 - 32 pg
MCHC	* 35	31.5 - 34.5 g/dL
RDW(cv)	* 14.5	11.6 - 14.0 %
WBC		
TC (TOTAL LEUCOCYTE COUNT)	7200	4000 - 11000 cells/cumm
DIFFERENTIAL COUNT		
NEUTROPHILS	65	40 - 80 %
LYMPHOCYTES	27	20 - 40 %
MONOCYTES	05	02 - 10 %
EOSINOPHILS	03	00 - 06 %
BASOPHILS	00	00 - 01 %
PLATELET COUNT		
PLATELET COUNT	3.37	1.50 - 4.50 Lakhs/cumm
BLOOD GROUPING AND RH		
BLOOD GROUP	" A "	
RH TYPE	POSITIVE	
ESR	15	0 - 10 mm/1st hour

*** End Of Report ***

Doctor Incharge

Dr.MUDUGANTI SRINIVAS
MBBS, MD
CONSULTANT PATHOLOGIST

Dr.SRUJANA
MBBS, MD PATHOLOGY
CONSULTANT PATHOLOGIST

Dr.MOHAMMAD SIMI IQBAL
M.B.B.S, M.D
CONSULTANT BIOCHEMIST

Medicover Unit - I
18-1-3, KGH Down, Maharanipeta,
Jagadamba Junction, Visakapatnam,
Andhrapradesh - 530 002.
Ph: +91 96526 69351

Medicover Unit - III
Sry.No. 27, Plot No. 95, 4th 6th Road,
Health City, Arilova, Chinnagadalu Mandal,
Visakhapatnam, Andhrapradesh - 530 040.
Ph: +91 08916677888

Medicover - MVP
1-1-83, Sector -6, Venkojipalem,
MVP Colony, Visakapatnam,
Andhrapradesh-530017.
Ph: +91 8886655677



Medicover Hospitals

VENKOJIPALAM VISAKHAPATNAM - 530017
ANDHRA PRADESH - INDIA



MEDICOVER HOSPITALS

A UNIT OF SAHRUDAYA HEALTHCARE PVT LTD.

Lab Report

Patient Name	: Mr. PURUSHOTTAM TADDI	Age /Gender	: 41 Y(s)/Male
Bill No/ UMR No	: V4BC224195/V4U180790	Referred By	: Dr. CMO
Received Dt	: 13-Apr-24 08:21 am	Report Date	: 13-Apr-24 10:23 am
Lab No	: 120000603324		

Parameters

Result

Biological Reference Intervals

HBA1C (GLYCOSYLATED HAEMOGLOBIN)

HBA1C

* 5.7

Non -Diabetic : <= 5.6 %
Pre Diabetic : 5.7 - 6.4 %
Diabetic : >= 6.5 %

LIPID PROFILE

TOTAL CHOLESTEROL

172

No risk : < 200 mg/dL
Moderate risk : 200 - 239
High risk : > 240

HDL CHOLESTEROL

35

<40 Low
>60 High

LDL CHOLESTEROL

114

Border line : 100 - 130 mg/dL

VLDL

23

SERUM TRYGLYCERIDES

113

High : > 130 mg/dL
Desirable : < 100 mg/dL
100 - 130 mg/dL

CHO/HDL RATIO

4.91

Very High : > 500 mg/dL
High : >= 200 - 499 mg/dL
Border line High : >= 150 - 199 mg/dL
Normal : < 150 mg/dL
Normal : < 4.0
Low risk : 4.0 - 6.0
High risk : > 6.0

LDL/HDL RATIO

3.26

FBS (FASTING BLOOD GLUCOSE)

FASTING BLOOD GLUCOSE

93

Normal : 70-99 mg/dL
Impaired : 100-125 mg/dL
Diabetic : >= 126 mg/dL
0.9 - 1.3 mg/dL

CREATININE

1.0

GAMMA GT

GAMMA GLUTAMYL TRANSFERASE(GGT)

18

10 - 71 U/L

LFT(LIVER FUNCTION TEST)

TOTAL BILIRUBIN

0.7

< 1.2 mg/dL

DIRECT BILIRUBIN

0.2

<= 0.20 mg/dL

INDIRECT BILIRUBIN

0.5

<= 1.0 mg/dL

SGPT (ALT)

18

<= 41 U/L

SGOT (AST)

14

<= 40 U/L

ALKALINE PHOSPHATASE (ALP)

80

40 - 129 U/L

TOTAL PROTEINS

7.3

1-2 years : 5.6-7.5 g/dL

> 3 years : 6.0-8.0 g/dL

Adults : 6.4-8.3 g/dL

Medicover Unit - I

18-1-3, KGH Down, Maharanipeta,
Jagadamba Junction, Visakapatnam,
Andhrapradesh - 530 002.
Ph: +91 96526 69351

Medicover Unit - III

Sry. No. 27, Plot No. 05, BRTS Road,
Health City, Arilova, Chinnagadalu Mandal,
Visakhapatnam, Andhrapradesh - 530 040.
Ph: +91 08916677888

Medicover - MVP

1-1-83, Sector -6, Venkojipalem,
MVP Colony, Visakapatnam,
Andhrapradesh-530017.
Ph: +91 8886655677



Lab Report

Patient Name	: Mr. PURUSHOTTAM TADDI	Age /Gender	: 41 Y(s)/Male
Bill No/ UMR No	: V4BC224195/V4U180790	Referred By	: Dr. CMO
Received Dt	: 13-Apr-24 08:21 am	Report Date	: 13-Apr-24 10:23 am
Lab No	: 120000603327		

<u>Parameters</u>	<u>Result</u>	<u>Biological Reference In Method</u>
SERUM ALBUMIN	4.4	NewBorn: 0-4 days : 2.8 - 4.4 g/dL Children: 4 days - 14 years : 3.8 - 5.4 g/dL 14-18 years : 3.2 - 4.5 g/dL Adults : 3.5- 5.2 g/dL
GLOBULINS	2.9	2.5 - 3.5 g/dL
A/G RATIO	1.52	1.2 - 2.5
T3,T4 AND TSH		
T3	1.18	0.8 - 2.0 ng/mL
T4	8.27	5.1 - 14.1 ug/dL
TSH(THYROID STIMULATING HORMONE)	0.37	0.270 - 4.20 uIU/mL
PSA (PROSTATE SPECIFIC ANTIGEN).		
PROSTATE SPECIFIC ANTIGEN	1.97	0.21 - 6.77 ng/mL
TOTAL (TPSA)		
BUN(BLOOD UREA NITROGEN)	12.14	7.0 - 21.0 mg/dL
BUN(BLOOD UREA NITROGEN)	12.14	
PLBS (POST LUNCH BLOOD GLUCOSE)		
PLBS (POST LUNCH BLOOD GLUCOSE)	112	Normal : 70- 139 mg/dL Impaired : 140 - 199 mg/dL Diabetic : >= 200 mg/dL


*** End Of Report ***

Suggested Clinical Correlation * If necessary, Please discuss

Verified By : : 14561

Test results related only to the item tested.

No part of the report can be reproduced without written permission of the laboratory.



Dr. MOHAMMAD SIMI IQBAL M.B.B.S, M.D

Dr.MUDUGANTI SRINIVAS
MBBS, MD
CONSULTANT PATHOLOGIST

Dr.SRUJANA
MBBS, MD PATHOLOGY
CONSULTANT PATHOLOGIST

Dr.MOHAMMAD SIMI IQBAL
M.B.B.S, M.D
CONSULTANT BIOCHEMIST



Medicover Hospitals

VENKOJIPALAM VISAKHAPATNAM - 530017
ANDHRA PRADESH - INDIA



MEDICOVER HOSPITALS

A UNIT OF SAHRUDAYA HEALTHCARE PVT.LTD.

Lab Report

Patient Name : **Mr. PURUSHOTTAM TADDI** Age /Gender : **41 Y(s)/Male**
Bill No/ UMR No : **V4BC224195/V4U180790** Referred By : **Dr. CMO**
Received Dt : **13-Apr-24 08:21 am** Report Date : **13-Apr-24 10:33 am**
Lab No : **240401933**

<u>Parameter</u>	<u>Result Values</u>	<u>Biological Reference</u>
------------------	----------------------	-----------------------------

URINE ROUTINE

CHEMICAL EXAMINATION

ALBUMIN	NIL	Negative
SUGAR	NIL	Negative
BLOOD	NIL	Absent

MICROSCOPIC EXAMINATION

PUS CELLS	2-4	/HPF
RBC	NIL	/HPF
EPITHELIAL CELLS	1-2	/HPF
CRYSTALS	NIL	
CASTS	NIL	
OTHERS	NIL	

*** End Of Report ***

Doctor Incharge

Dr.MUDUGANTI SRINIVAS
MBBS, MD
CONSULTANT PATHOLOGIST

Dr.SRUJANA
MBBS, MD PATHOLOGY
CONSULTANT PATHOLOGIST

Dr.MOHAMMAD SIMI IQBAL
M.B.B.S, M.D
CONSULTANT BIOCHEMIST

Medicover Unit - I

18-1-3, KGH Down, Maharanipecta,
Jagadamba Junction, Visakapatnam,
Andhrapradesh - 530 002.
Ph: +91 96526 69351

Medicover Unit - III

Sry. No. 27, Plot No. 05, BBT 5th Road,
Health City, Arilova, Chinnagadalu Mandal,
Visakhapatnam, Andhrapradesh - 530 040.
Ph: +91 08916677888

Medicover - MVP

1-1-83, Sector -6, Venkojipalem,
MVP Colony, Visakapatnam,
Andhrapradesh-530017.
Ph: +91 8886655677



Medicover Hospitals

VENKOJIPALAM VISAKHAPATNAM - 530017
ANDHRA PRADESH - INDIA



MEDICOVER
HOSPITALS

A UNIT OF SAHRUDAYA HEALTHCARE PVT.LTD.

DEPARTMENT OF RADIOLOGY

Patient Name : Mr. PURUSHOTTAM TADDI	Age /Gender : 41 Y(s)/Male
Bill No/ UMR No : V4BC224195/V4U180790	Referred By : Dr. CMO
Received Dt : 13-Apr-24 08:13 am	Report Date : 13-Apr-24 11:41 am

X-RAY CHEST PA VIEW

FINDINGS

The cardiac size & configuration appear normal.
The Aorta and pulmonary vasculature appear normal.
There is no evidence of mediastinal widening.
Both the lungs and CP angles are clear.
The soft tissues and the bones of the rib cage displayed no abnormality.

IMPRESSION

* Normal study.
- Kindly correlate clinically.

*** End Of Report ***

Dr. DEVARA ANIL K V, MD,DNB,DMRE
CONSULTANT INTERVENTIONAL
RADIOLOGIST

Medicover - MVP
1-1-83, Sector -6, Venkojipalem,
MVP Colony, Visakapatnam,
Andhrapradesh-530017.
Ph: +91 8886655677

Medicover - MVP
1-1-83, Sector -6, Venkojipalem,
MVP Colony, Visakapatnam,
Andhrapradesh-530017.
Ph: +91 8886655677

Medicover Unit - III

Sry. No. 27, Plot No. 05, BRTS Road,
Health City, Arilova, Chinnagadalu Mandal,
Visakhapatnam, Andhrapradesh - 530 040.
Ph: +91 08916677888

Medicover - MVP
1-1-83, Sector -6, Venkojipalem,
MVP Colony, Visakapatnam,
Andhrapradesh-530017.
Ph: +91 8886655677

Medicover - MVP
1-1-83, Sector -6, Venkojipalem,
MVP Colony, Visakapatnam,
Andhrapradesh-530017.
Ph: +91 8886655677



Medicover Hospitals

VENKOJIPALAM VISAKHAPATNAM - 530017
ANDHRA PRADESH - INDIA



MEDICOVER
HOSPITALS

A UNIT OF SAHRUDAYA HEALTHCARE PVT LTD.

DEPARTMENT OF RADIOLOGY

Patient Name : Mr. PURUSHOTTAM TADDI	Age / Gender : 41 Y(s)/Male
Bill No/ UMR No : V4BC224195/V4U180790	Referred By : Dr. CMO
Received Dt : 13-Apr-24 08:13 am	Report Date : 13-Apr-24 11:46 am

USG WHOLE ABDOMEN (MALE)

LIVER

Measuring 12.8cm. Normal in size with normal homogeneous echotexture. There is no evidence of IHBR/EHBR dilatation seen.

The portal, hepatic vessels are normal.

- Few cysts with largest size of 14 x 10mm seen in the both lobes of liver.

GALL BLADDER

Normal in volume and wall thickness.

No evidence of intraluminal calculi/ masses seen.

C.B.D appears normal with no intraluminal mass/ calculi.

PANCREAS

Head, Body & Tail are identified with normal echopattern & smooth outlines. The pancreatic duct system appears normal. The peri pancreatic fat planes are well preserved.

SPLEEN

Measuring 9.0 cm in cranio caudal directions with normal homogenous echotexture.

RIGHT KIDNEY

Measuring 9.4cm. Normal in location, size with echopattern

Cortico Medullary differentiation is normal

No evidence of mass / calculi / hydroureteronephrosis seen.

LEFT KIDNEY

Measuring 10.3cm. Normal in location, size, echopattern.

Cortico Medullary differentiation is normal

No evidence of mass / calculi / hydroureteronephrosis seen.

No evidence of suprarenal / retroperitoneal mass noted.

URINARY BLADDER

Normal in volume and wall thickness.

No intraluminal mass / calculi noted.

PROSTATE

Normal in size and echopattern.

No evidence of ascites/ pleural effusion seen.

No detectable bowel pathology seen.

Medicover Unit - I

18-1-3, KGH Down, Maharani-peta,
Jagadamba Junction, Visakapatnam,
Andhrapradesh - 530 002.
Ph: +91 96526 69351

Medicover Unit - III

Sry. No. 27, Plot No. 05, BRTS Road,
Health City, Arilova, Pasa-pati-2 Mandal,
Visakhapatnam, Andhrapradesh - 530 040.
Ph: +91 08916677888

Medicover - MVP

1-1-83, Sector -6, Venkojipalem,
MVP Colony, Visakapatnam,
Andhrapradesh-530017.
Ph: +91 8886655677



Medicover Hospitals

VENKOJIPALAM VISAKHAPATNAM - 530017
ANDHRA PRADESH - INDIA



MEDICOVER HOSPITALS

A UNIT OF SAHRUDAYA HEALTHCARE PVT LTD.

DEPARTMENT OF RADIOLOGY

Patient Name : Mr. PURUSHOTTAM TADDI	Age /Gender : 41 Y(s)/Male
Bill No/ UMR No : V4BC224195/V4U180790	Referred By : Dr. CMO
Received Dt : 13-Apr-24 08:13 am	Report Date : 13-Apr-24 11:12 am

IMPRESSION

* Small hepatic cysts.

*** End Of Report ***


Dr. VENKATA SUMAN KUNA, MBBS, M.D,
PDCC(MSK)
CONSULTANT RADIOLOGIST

1. This report is not valid for medico-legal purpose.

2. In case of any discrepancy due to machine error or typing error, please get it rectified immediately.
Medicover Unit -
18-1-3, KGH Down, Maharaniapeta,
Jagadamba Junction, Visakapatnam,
Andhrapradesh - 530 002.
Ph: +91 96526 69351

Medicover Unit -
Sry. No. 27, Plot No. 05, BRTS Road,
Health City, Arilova, Chinnagadalu Mandal,
Visakhapatnam, Andhrapradesh - 530 040.
Ph: +91 08916677888

Page 2 of 2

Medicover - MVP
1-1-83, Sector -6, Venkojipalem,
MVP Colony, Visakapatnam,
Andhrapradesh-530017.
Ph: +91 8886655677



Lab Report

Patient Name	: Mr. PURUSHOTTAM TADDI	Age /Gender	: 41 Y(s)/Male
Bill No/ UMR No	: V4BC224195/V4U180790	Referred By	: Dr. CMO
Received Dt	: 13-Apr-24 08:13 am	Report Date	: 13-Apr-24 11:59 am
Lab No	: 0		

2D ECHO WITH COLOUR DOPPLER

MEASUREMENTS

LVID(D)	4.1 Cms
LVID(s)	2.5 Cms
LVEF	67 %
IVS (d)	1.0 Cms
PWD (d)	1.0 Cms

VALVES

MITRAL VALVE	NORMAL
AORTIC VALVE	NORMAL
TRICUSPID VALVE	NORMAL
PULMONARY VALVE	NORMAL

CHAMBER

RIGHT ATRIUM	NORMAL
RIGHT VENTRICLE	NORMAL
LEFT ATRIUM	2.9 Cms
LEFT VENTRICLE	NORMAL
RWMA	NO
SYSTOLIC FUNCTION	GOOD
DIASTOLIC DYSFUNCTION	NO
CLOT	NO

SEPTAE

INTER ATRIAL SEPTUM	INTACT
INTER VENTRICULAR SEPTUM	INTACT

GREAT ARTERY AND OTHERS

AORTA	2.7 Cms
PULMONARY ARTERY	NORMAL
PERICARDIUM	NORMAL
IVC/SVC/CS	NORMAL

DOPPLER STUDY

MITRAL FLOW	E > A
AORTIC FLOW	1.3 M/sec
PULMONARY FLOW	1.1 M/sec
TRICUSPID FLOW	NORMAL
OTHER FLOWS	NIL

COLOUR DOPPLER

MR	NO
AR	NO
TR	NO
PR	NO

FINAL IMPRESSION



Medicover Hospitals
VENKOJIPALAM VISAKHAPATNAM - 530017
ANDHRA PRADESH - INDIA



Lab Report

Patient Name	: Mr. PURUSHOTTAM TADDI	Age /Gender	: 41 Y(s)/Male
Bill No/ UMR No	: V4BC224195/V4U180790	Referred By	: Dr. CMO
Received Dt	: 13-Apr-24 08:13 am	Report Date	: 13-Apr-24 11:59 am
Lab No	: 0		

- * NO RWMA OF LV
- * GOOD LV SYSTOLIC FUNCTION (EF : 67 %)
- * NO MR / AR / TR/ PAH

*** End Of Report ***

Doctor Incharge

Dr.ARCHANA BEHRA
MD.,DNB(CARDIOLOGY)
CONSULTANT CARDIOLOGIST

Dr.BODEPUDI SRIKANTH
MD DM
CONSULTANT CARDIOLOGIST

Dr.K P RANGANAYAKULU
MD., DM.
INTERVENTIONAL CARDIOLOGIST

Dr.S.SRIKARA SAMIR NANDAN
MD., DM.
INTERVENTIONAL CARDIOLOGIST

Dr.RAVIKUMAR GURUGUBELLI
MD, DM
CONSULTANT CARDIOLOGIST

Dr.A.SURESH
MBBS,MD(GM),DM-CARDIOLOGY,
SENIOR CONSULTANT

Medicover Unit - I
18-1-3, KGH Down, Maharanieta,
Jagadamba Junction, Visakapatnam,
Andhrapradesh - 530 002.
Ph: +91 96526 69351

Medicover Unit - III
Sry.No. 27, Plot No. 05, BRTS Road,
Health City, Arilova, Chinnagadalu Mandal,
Visakhapatnam, Andhrapradesh - 530 040.
Ph: +91 08916677888

Medicover - MVP
1-1-83, Sector -6, Venkojipalem,
MVP Colony, Visakapatnam,
Andhrapradesh-530017.
Ph: +91 8886655677

T PURUSHOTTAM
Male

13/04/2024 08:22:49
MEDICOVER HOSPITALS MVP VIZAG
WELLNESS

41 Years

Rate 92 . SINUS RHYTHM.....normal P axis, V-rate 50- 99

PR 136
QRS 84
QT 344
QTc 426

--AXIS--
P 24
QRS 43
T 9

12 Lead; Standard Placement

- NORMAL ECG -

Unconfirmed Diagnosis

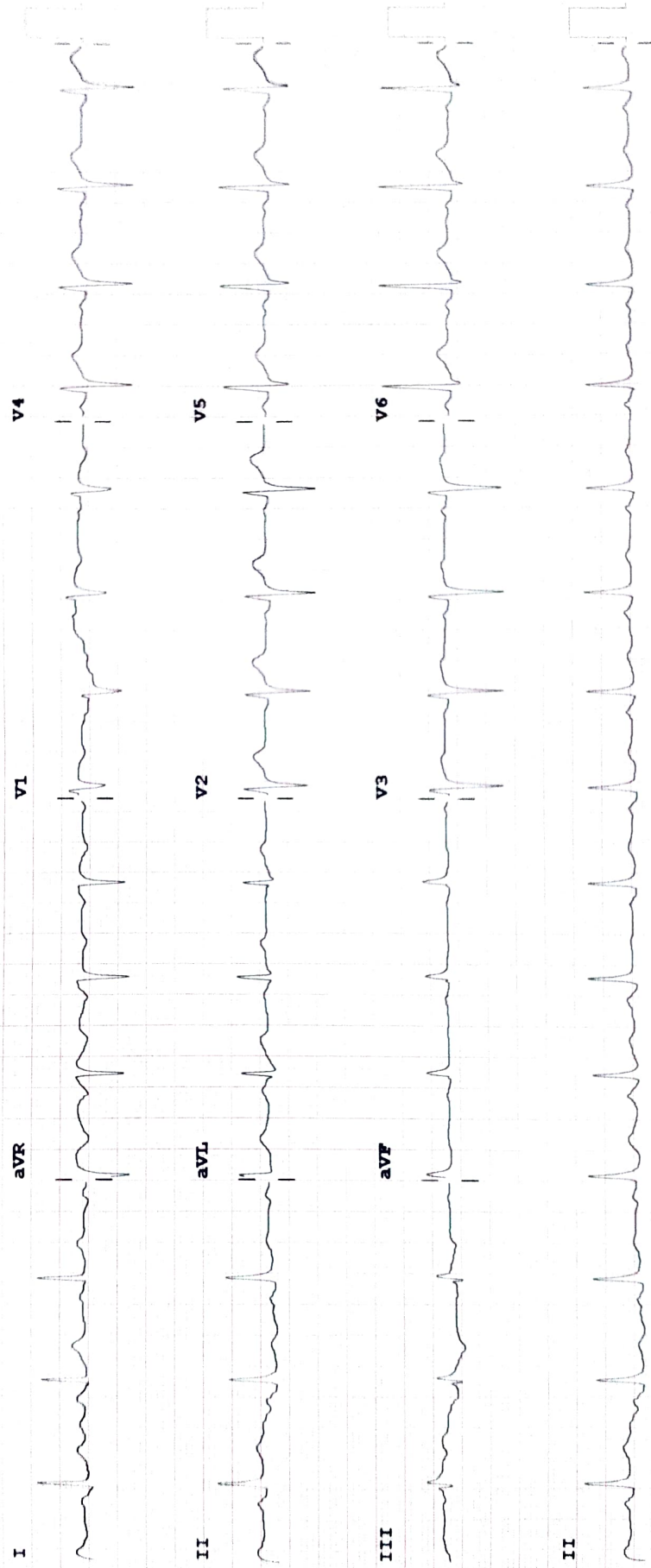

Device:

Speed: 25 mm/sec

Limb: 10 mm/mV

Chest: 10.0 mm/mV

F 50- 0.50- 40 Hz W

PH090A CL?