



भारत सरकार
GOVERNMENT OF INDIA



தேன்மொழி. க
Thenmozhi. M

பிறந்த நாள்/DOB: 12/06/1967
பெண்/ FEMALE

Mobile No: 9940389858

2516 1116 5661

VID : 9106 8125 5592 8349



எனது **ஆதார்**, எனது அடையாளம்



भारतीय विशिष्ट पहचान प्राधिकरण

UNIQUE IDENTIFICATION AUTHORITY OF INDIA

முகவரி:

W/O: முனுசாமி, 14/34, தாஸ் நகர் முதல்
முதல் தெரு, கன்னிகாபுரம், பெரம்பூர்
பேரகல், சென்னை,
தமிழ் நாடு - 600012

Address :

W/O: Munnusamy, 14/34,
DASS NAGAR FIRST
STREET, KANNIGAPURAM,
Perambur Barracks,
Chennai,
Tamil Nadu - 600012

2516 1116 5661



1947



help@uidai.gov.in



www.uidai.gov.in



P.O. Box No. 1947,
Bengaluru-560 001

ID : 2405240001

Name :
Sex :
Divisions:

HR 87 bpm
P Dur / PR int 88 / 127ms
QRS Dur 91 ms
QT / QTc int 365 / 440 ms
P / QRS / T axis 46 / 61 / 15 °

Date Time : 2024-05-24 09:42
Age :
BP : mmHg
Bed No. :

RV5-SV1 amp 1.195 / 1.064mV
RV5+SV1 amp 2.259mV
RV6-SV2 amp 1.101 / 1.340mV

Patient ID:
Height : cm
Weight : kg
Hospital No. :

Minnesota Code
8-9-1
5-5-0 (II)
9-4-2 (V4)

Hospital:

Diagnosis Info
821: Sinus Arrhythmia
Normal ECG

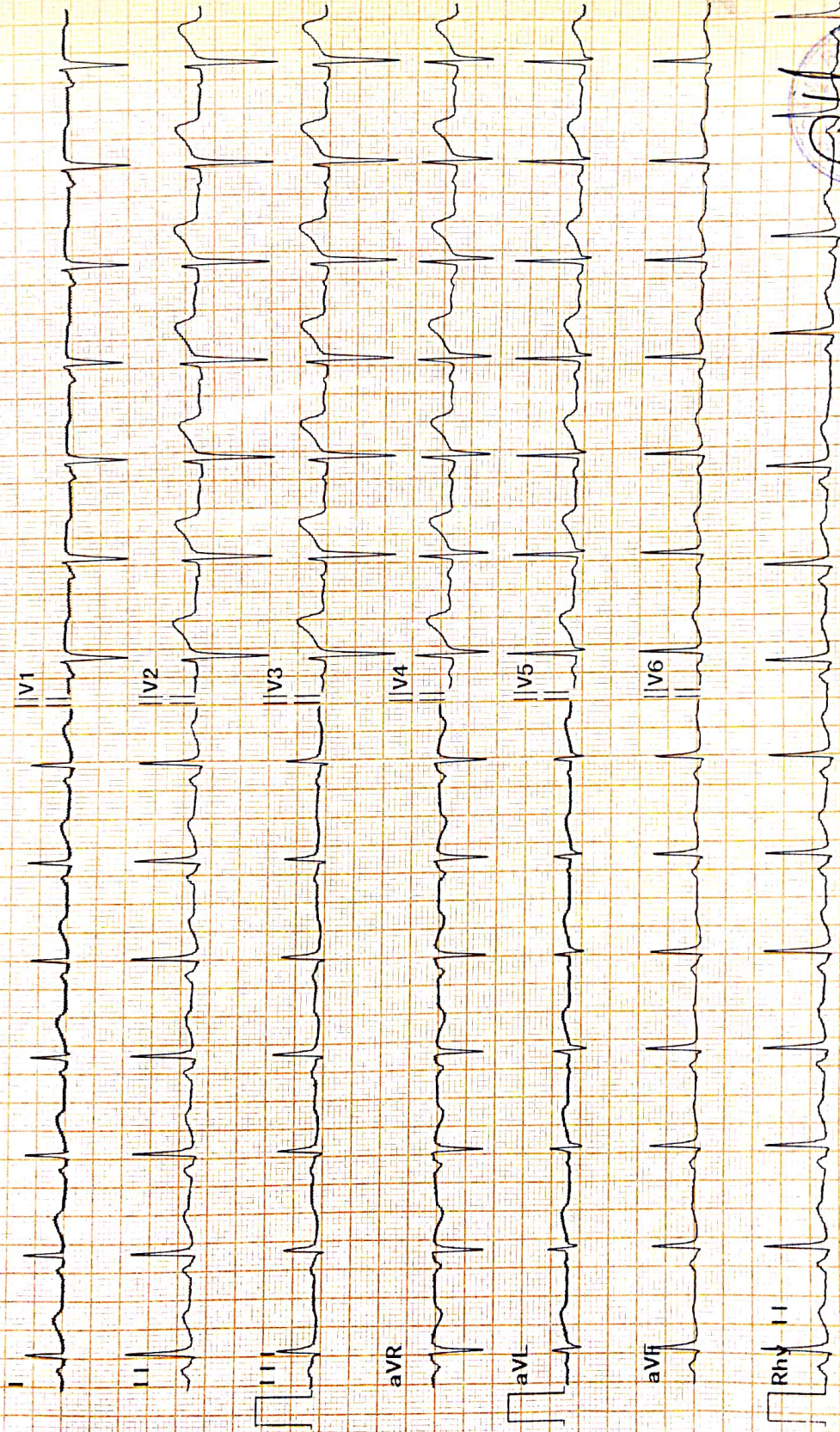

Diagnosis for reference: ask your doctor to confirm
AUTO PRINT 6X2+1R 87bpm 10 mm-mV 0.50Hz-35Hz AC 50Hz 25 mm/sec Confirmed By:

[Signature]
M.D. K. S. S. S. S. S.

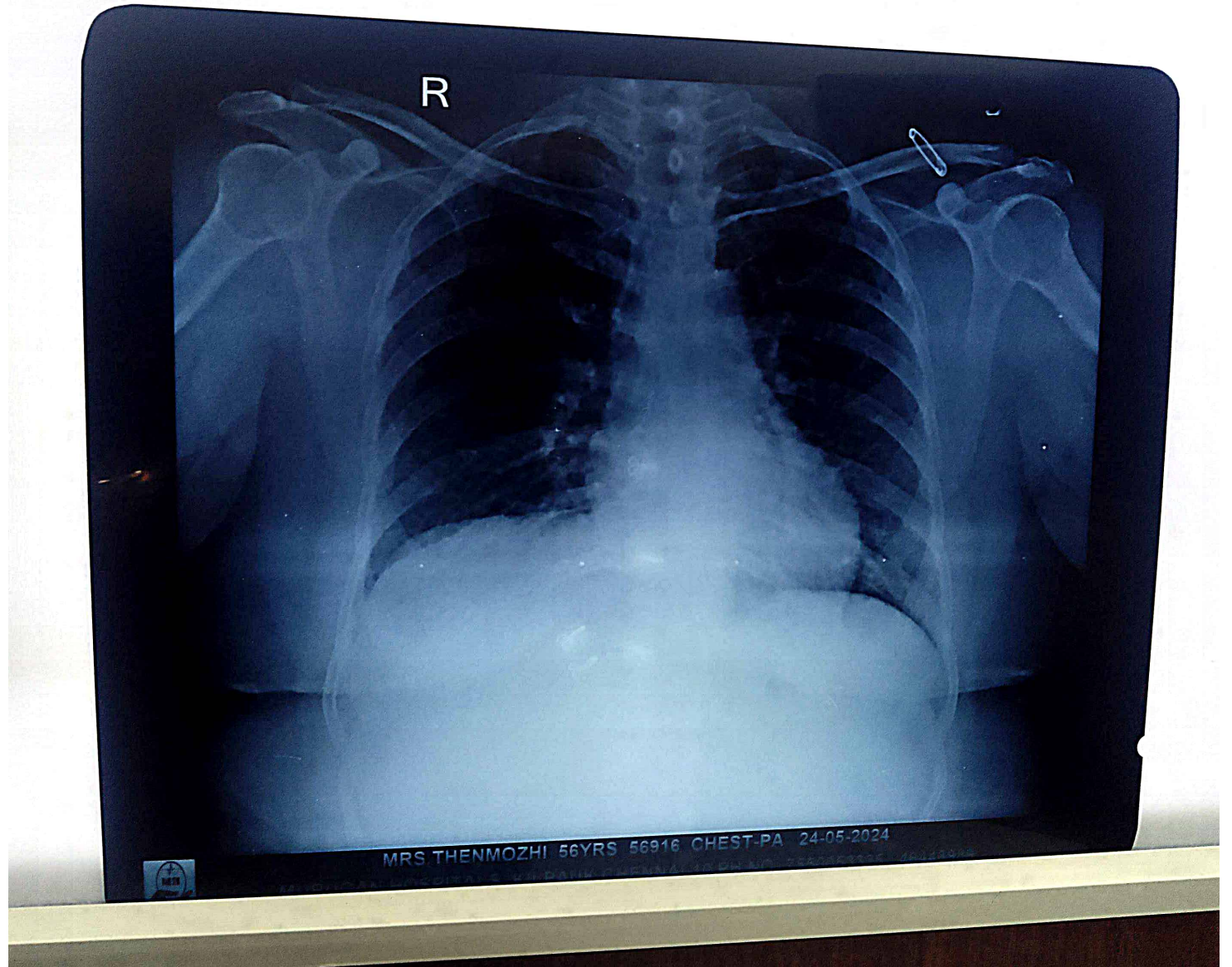

MRS THENMOZHI 56YRS 56916 CHEST-PA 24-05-2024



MURUGAN HOSPITALS

HEALING HANDS



ECHO CARDIOGRAM REPORT

NAME : MRS.THENMOZHI PATIENT ID : MH20240056916
 AGE/SEX : 56- Years / FEMALE IP / OP NO : OP21083831
 CONSULTANT : DR. ARUN PRAKASH DATE : 24/05/2024

2D PLAX (mm)

RV - 26 mm
 AO - 31 mm
 LA - 35 mm

COLOR DOPPLER

Normal

M-Mode (mm)

IVS - 13 mm
 PW - 13 mm
 LVD - 32 mm
 LVS - 21 mm
 EF - 62 %
 FS - 32 %

DOPPLER (m/sec)

MITRAL E - 0.8 m/s
 MITRAL A - 1.0 m/s
 PULMONARY - 1.1 m/s
 AORTIC - 0.8 m/s
 TRICUSPID - 0.5 m/s

IMPRESSION:

No RWMA
 Normal LV Systolic function
 Grade I left ventricular diastolic dysfunction
 Normal RV function
 No pulmonary hypertension
 No pericardial effusion
 No obvious clot/ Vegetation.


 DR.SIDHARTHAN MD.DM.,
 CONSULTANT CARDIOLOGIST

Healing Hearts and Lives

264/125, Kilpauk Garden Road, Kilpauk, Chennai - 600 010.
 Phone : +91 44 4644 8989 / 75500 53335 | Email : muruganhosp@gmail.com
 Website : www.muruganhospitals.in

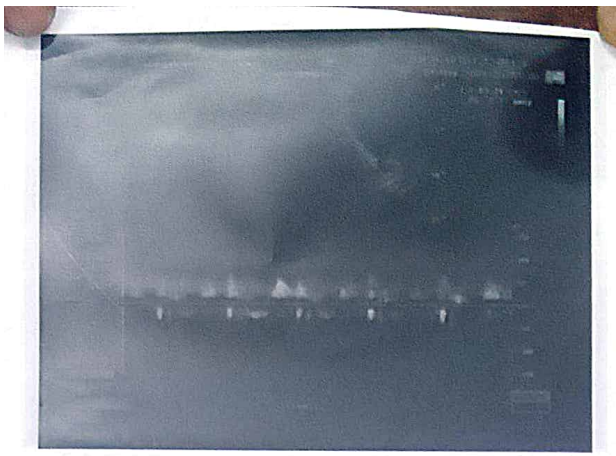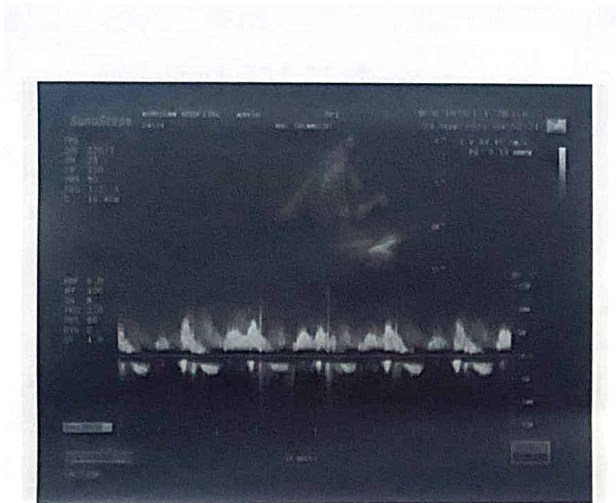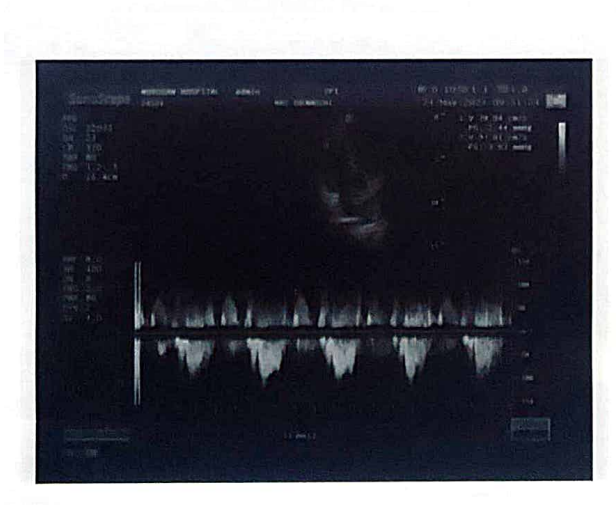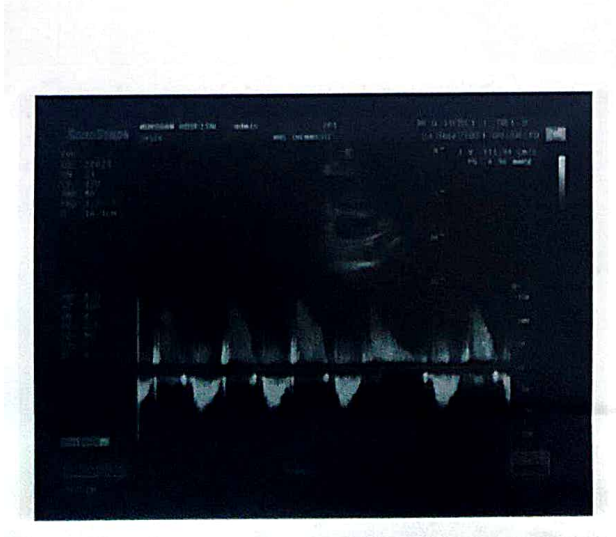

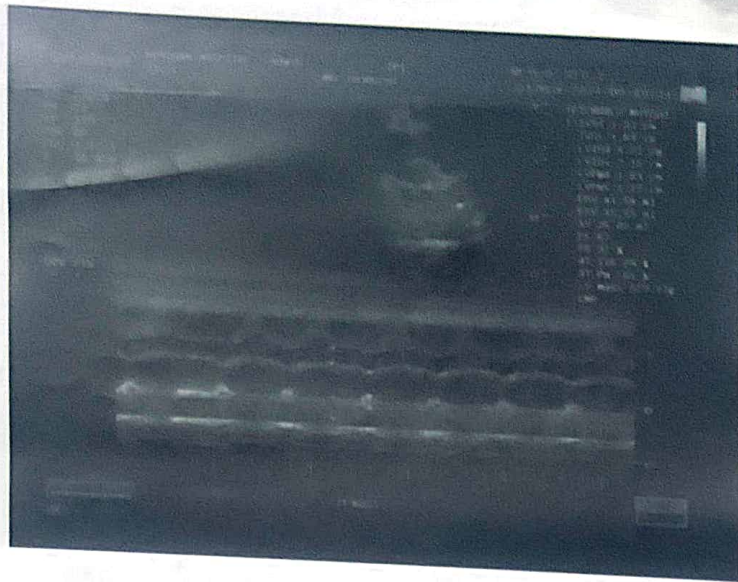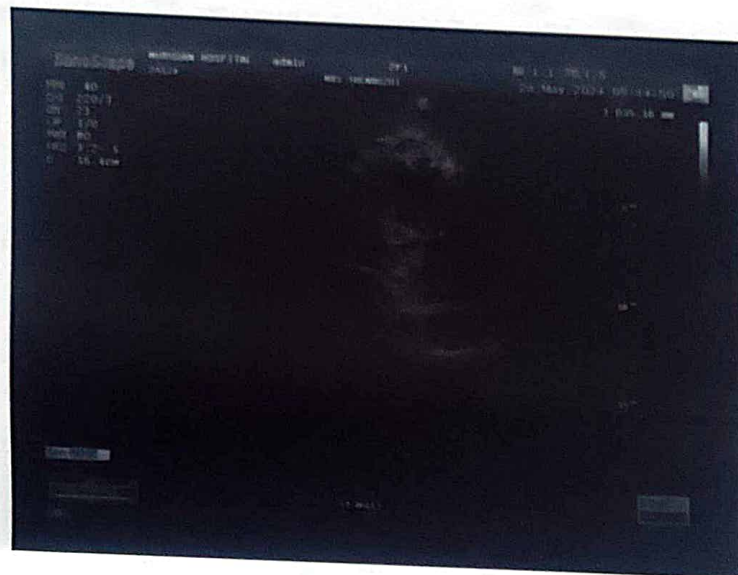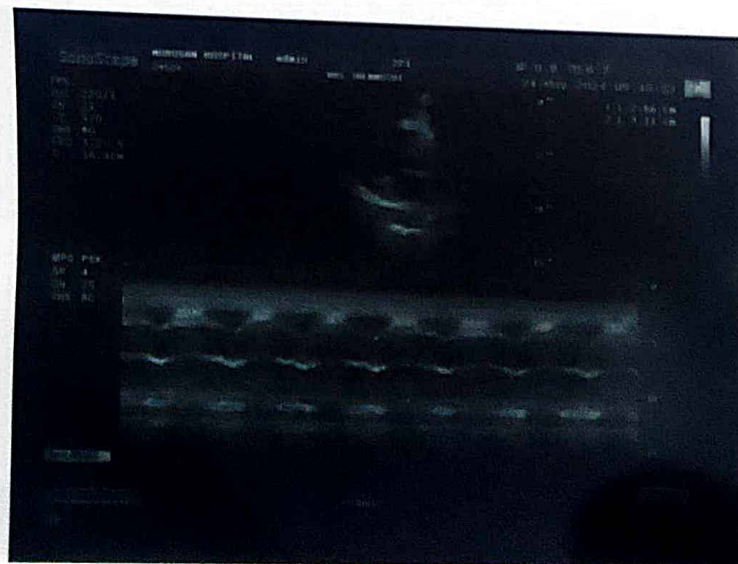



MURUGAN HOSPITALS

HEALING HANDS



SCAN REPORT

NAME	: MRS.THENMOZHI	PATIENT ID	: MH20240056916
AGE/SEX	: 56- Years / FEMALE	IP / OP NO	: OP21083831
CONSULTANT	: DR. ARUN PRAKASH	DATE	: 24/05/2024

ULTRA SOUND SCAN OF ABDOMEN

LIVER: Normal in size measures 14.0cm and **increased in echotexture**. No focal lesions are seen. No dilatation of intra-hepatic biliary radicals present. Hepatic veins and IVC appear normal. Portal vein is normal in caliber. Common bile duct is normal in caliber.

GALL BLADDER: Contracted.

PANCREAS: Normal in size and echotexture. No focal lesions are seen. No evidence of calculi or calcifications. No evidence of pancreatic duct dilation.

PARA AORTIC AREAS: Aorta and IVC appear normal. No evidence of para aortic lymphadenopathy.

SPLEEN: Normal in size and measures-10.9 cm. Normal in echotexture. No evidence of focal lesions.

RIGHT KIDNEY: Measures 9.2 X 4.3 cm and is normal in size and echotexture. Cortico medullary differentiation is well maintained. There is no hydronephrosis or mass.

LEFT KIDNEY: Measures 9.7 x 4.6 cm and is normal in size and echotexture. Cortico medullary differentiation is well maintained. There is no calculus or hydronephrosis or mass.

Healing Hearts and Lives

264/125, Kilpauk Garden Road, Kilpauk, Chennai - 600 010. Phone : +91 44 4644 8989 / 75500 53335
Email : muruganhosp@gmail.com | Website : www.muruganhospitals.in

URINARY BLADDER: Minimally Distended.

UTERUS & OVARIES: Not visualized, H/O Surgery.

No ascites present. No retroperitoneal lymphadenopathy present.

IMPRESSION:

Fatty Liver

No other significant abnormality detected in the visualized abdominal organs.


DR. SARAVANAN MDRD.,
CONSULTANT RADIOLOGIST,

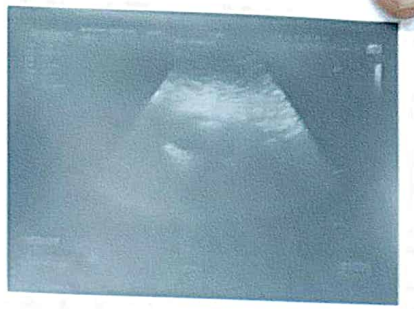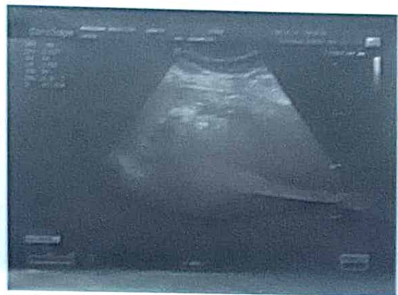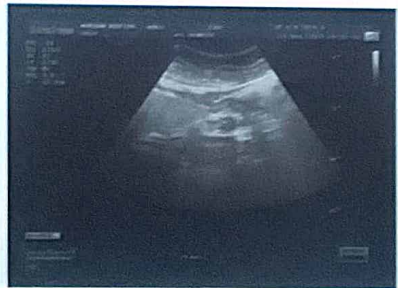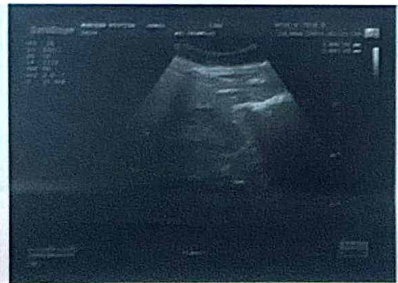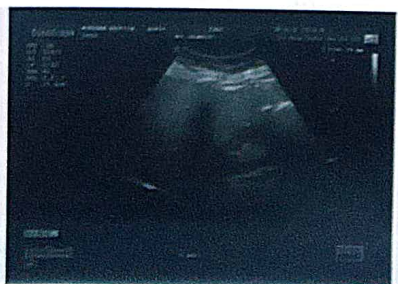



MURUGAN HOSPITALS

HEALING HANDS



LAB REPORT

Patient Name : Mrs. THENMOZHI
Age / Gender : 56-Years / Female
UHID ID : MH20240056916
Doctor Name : Dr. ARUN PRAKASH

OP Report No. : INVA2114645
Bill No. : INV2401873
Sample Date : 24/05/2024 - 09:50 AM
Report Date : 24/05/2024 - 08:43 PM

Test Name	Result	Units	Reference Interval
-----------	--------	-------	--------------------

ENDOCRINOLOGY

T3	0.715	ng/ml	0.52-1.85
T4	10.826	ug/dl	5.0 -13.0 ug/dl
TSH	1.885	uIU/ml	0.39 - 6.16 uiu/ml

Healing Hearts and Lives



MURUGAN HOSPITALS

HEALING HANDS



LAB REPORT

Patient Name : Mrs. THENMOZHI
Age / Gender : 56-Years / Female
UHID ID : MH20240056916
Doctor Name : Dr. ARUN PRAKASH

OP Report No. : INVA2114645
Bill No. : INV2401873
Sample Date : 24/05/2024 - 09:50 AM
Report Date : 24/05/2024 - 08:43 PM

Test Name	Result	Units	Reference Interval
-----------	--------	-------	--------------------

HAEMATOLOGY

COMPLETE BLOOD CELL COUNT(CBC)

HAEMOGLOBIN	<u>15.3</u>	gms/dl	male :13.0 - 17.0 female :12.0 - 15.0
PACKED CELL VOLUME	<u>48.6</u>	%	male : 40 - 50 female : 36 - 46
RBC COUNT	<u>5.14</u>	millions cells/cu.mm	female: 3.8 - 4.8 male : 4.5 - 5.5
TOTAL WBC	7,870	Cells/Cumm	4,000 - 11,000
Differential Count			
NEUTROPHILS	64.9	%	40 - 65
LYMPHOCYTES	<u>19.5</u>	%	30-50
EOSINOPHILS	<u>9.7</u>	%	01-06
MONOCYTES	5.9	%	1-10
BASOPHILS	00	%	0-2
ESR 60 MTS	05	mm	5 - 20
PLATELET COUNT	2.82	Lakhs/cumm	1.5 - 4.5
MCV	94.7	fL	76 - 96
MCH	29.8	pg	27 - 32
MCHC	31.5	gms/dl	30 - 36
BLOOD GROUPING & RH TYPING	" B " POSITIVE		

Page 2 of 5

Healing Hearts and Lives

264/125, Kilpauk Garden Road, Kilpauk, Chennai - 600 010.
Phone : +91 44 4644 8989 / 75500 53335 | Email : muruganhosp@gmail.com
Website : www.muruganhospitals.in



MURUGAN HOSPITALS

HEALING HANDS



LAB REPORT

Patient Name : Mrs. THENMOZHI
Age / Gender : 56-Years / Female
UHID ID : MH20240056916
Doctor Name : Dr. ARUN PRAKASH

OP Report No. : INVA2114645
Bill No. : INV2401873
Sample Date : 24/05/2024 - 09:50 AM
Report Date : 24/05/2024 - 08:43 PM

Test Name	Result	Units	Reference Interval
BIO CHEMISTRY			
BLOOD SUGAR FASTING	107	mgs/dl	70-110
BLOOD SUGAR POST PRANDIAL	<u>240</u>	mgs/dl	80- 160
SERUM CREATININE	0.8	mg/dl	0.6-1.4
SERUM URIC ACID	<u>6.5</u>	mg/dl	male 3.1-7.0 , female 2.5-5.6
LIPID PROFILE			
TOTALCHOLESTEROL	164	mg/dl	< 200
TRIGLYCERIDE	62	mg/dl	< 150
HDL	40	mg/dl	35 - 80
VLDL	12	mg/dl	2 to 30
LDL	112	mg/dl	<130
CHOLESTEROL/ HDL RATIO	4.1	mg/dl	



MURUGAN HOSPITALS

HEALING HANDS



LAB REPORT

Patient Name : Mrs. THENMOZHI
Age / Gender : 56-Years / Female
UHID ID : MH20240056916
Doctor Name : Dr. ARUN PRAKASH

OP Report No. : INVA2114645
Bill No. : INV2401873
Sample Date : 24/05/2024 - 09:50 AM
Report Date : 24/05/2024 - 08:43 PM

Test Name	Result	Units	Reference Interval
LIVER FUNCTION TEST			
BILLIRUBIN(TOTAL)	0.4	mg/dl	0.0 -1.0
BILLIRUBIN(DIRECT)	0.2	mg/dl	0.1- 0.30
BILLIRUBIN(INDIRECT)	0.2	mg/dl	0.2-0.8
SGOT	34	IU/L	0-38
SGPT	37	IU/L	0.0-40
ALKALINE PHOSPHATASE	126	IU/L	40-140 4-6Years 93-309 13-15Years 74-390
TOTAL PROTEIN	7.8	gm/dl	6.6-8.7
ALBUMIN	4.6	gm/dl	3.5 - 5.5
GLOBULIN	3.2	gm/dl	2.0-3.5
AG RATIO	1.4		
GAMMA G T	76	U/L	< 55 U/ L
HBA1C	7.9	%	normal: <6.0 good control: 6.1-7.0 fair control: 7.1- 8.0 poor control:8.1 -10.0 unsatisfactory: >10.0



MURUGAN HOSPITALS

HEALING HANDS



LAB REPORT

Patient Name : Mrs. THENMOZHI
Age / Gender : 56-Years / Female
UHID ID : MH20240056916
Doctor Name : Dr. ARUN PRAKASH

OP Report No. : INVA2114645
Bill No. : INV2401873
Sample Date : 24/05/2024 - 09:50 AM
Report Date : 24/05/2024 - 08:43 PM

Test Name	Result	Units	Reference Interval
-----------	--------	-------	--------------------

CLINICAL PATHOLOGY

URINE SUGAR (F)	NIL		
URINE SUGAR (PP)	++		
URINE ROUTINE			
COLOUR	PALE YELLOW		
APPEARANCE	CLEAR		
REACTION	ACIDIC		
SUGAR	NIL		
ALBUMIN	NIL		
DEPOSITES			
PUS CELLS	2 - 3	/ HPF	
EPI CELLS	1 - 2	/ HPF	
RBC COUNT	NIL	/ HPF	
CAST	NIL		
CRYSTALS	NIL		
OTHERS	NIL		

SHENBAGAVALLI

Verified by

*** End of Report ***



Page 5 of 5

Healing Hearts and Lives

264/125, Kilpauk Garden Road, Kilpauk, Chennai - 600 010.
Phone : +91 44 4644 8989 / 75500 53335 | Email : muruganhosp@gmail.com

Website : www.muruganhospitals.in



MURUGAN HOSPITALS

HEALING HANDS



LAB REPORT

NAME : MRS. THENMMOZHI
PIN : AND24380036822
AGE/GENDER : 56 Year(s)/Female
REFERRED BY : Dr.ARUN PRAKASH MS ORTHO., MCH ORTHO.,
CLIENT NAME : MURUGAN HOSPITAL

SAMPLE NO : 382429698
COLLECTED ON : 24/05/2024 03:37 PM
RECEIVED ON : 24/05/2024 03:37 PM
REPORTED ON : 24/05/2024 04:32 PM
REPRINT DATE : 24/05/2024 04:32 PM

Test	Obtained Value	Units	Bio.Ref.Intervals
CLINICAL PATHOLOGY			
Stool Routine			
General Examination (Stool)			
Colour	Brown		Yellow to Brown
Form & Consistency	Semi solid		Semi solid
Mucus	Absent		Absent
Blood	Absent		Absent
Chemical Examination (Stool)			
pH(pH strip test)	Acidic		Variable depending on food
Microscopy (Saline and Iodine mount) (Stool)			
Cyst	Not Present		Absent
Ova	Not Present		Absent
Trophozoites	Not Present		
Red Blood Cells	Not Present	/hpf	Absent
Pus Cells	2 - 3	/hpf	0-5
Epithelial Cells	Not Present	/hpf	0-4
OTHER	Not present		

-- End of Report --

G. Priyanka
Dr. G.PRIYANKA M.D.
CONSULTANT PATHOLOGIST
Reg. No. J 121238

Healing Hearts and Lives

264/125, Kilpauk Garden Road, Kilpauk, Chennai - 600 010.
Phone : +91 44 4644 8989 / 75500 53335 | Email : muruganhosp@gmail.com
Website : www.muruganhospitals.in