



**MEDICOVER  
HOSPITALS**

A UNIT OF SAHRUDAYA HEALTHCARE PVT LTD.

# Medicover Hospitals

VENKOJIPALAM VISAKHAPATNAM - 530017

ANDHRA PRADESH - INDIA

PHONE NO : 0891-6829999

**Dr. RAKESH P  
MD  
GENERAL PHYSICIAN**

NAME :

AGE

WT: 78.8 kgs

HT:

BP: 120/80 mmHg

PR: 87/min

**Medicover Unit - I**

# 18-1-3, KGH Down, Maharajpet, Jagadamba Junction, Visakhapatnam, Andhrapradesh - 530 002.  
Ph: +91 96526 69351

**Medicover Unit -III**

Sry. No.27, Plot No.05, BRTS Road, Health City, Arilova, Chinnagadhili Mandal, Visakhapatnam, Andhrapradesh - 530 040.  
Ph: +91 0891 6677888

**Medicover - MVP**

# 1-1-83, Sector-6, Venkojipalem, MVP Colony, Visakhapatnam, Andhrapradesh-530017.  
Ph: +91 8886655677



**Medicover Hospitals**  
VENKOJIPALAM VISAKHAPATNAM - 530017  
ANDHRA PRADESH - INDIA



### Lab Report

Patient Name : **Mr. ALLA VENKATA VASUDEVA RAO** /Gender : **47 Y(s)/Male**  
Bill No/ UMR No : **V4BC242014/V4U190274** Referred By : **Dr. CMO**  
Received Dt : **08-Jun-24 09:13 am** Report Date : **08-Jun-24 10:43 am**  
Lab No : **120000644888**

<u>Parameter</u>	<u>Result Values</u>	<u>Biological Reference</u>
<b>CBC(COMPLETE BLOOD COUNT)</b>		
<b>RBC</b>		
HAEMOGLOBIN	14.9	<b>13.0 - 17.0 g/dl</b>
R B C COUNT	4.7	<b>4.5 - 5.5 10<sup>6</sup>/μL</b>
PCV/HCT	42	<b>40 - 50 %</b>
MCV	91	<b>83 - 101 fl</b>
MCH	32	<b>27 - 32 pg</b>
<b>MCHC</b>	<b>• 35</b>	<b>31.5 - 34.5 g/dL</b>
<b>RDW(cv)</b>	<b>• 16.4</b>	<b>11.6 - 14.0 %</b>
<b>WBC</b>		
TC (TOTAL LEUCOCYTE COUNT)	9000	<b>4000 - 11000 cells/cumm</b>
<b>DIFFERENTIAL COUNT</b>		
NEUTROPHILS	58	<b>40 - 80 %</b>
LYMPHOCYTES	35	<b>20 - 40 %</b>
MONOCYTES	04	<b>02 - 10 %</b>
EOSINOPHILS	03	<b>00 - 06 %</b>
BASOPHILS	00	<b>00 - 01 %</b>
<b>PLATELET COUNT</b>		
PLATELET COUNT	2.32	<b>1.50 - 4.50 Lakhs/cumm</b>
ESR	10	<b>0 - 10 mm/1st hour</b>
<b>BLOOD GROUPING AND RH</b>		
BLOOD GROUP	" AB "	
RH TYPE	POSITIVE	

\*\*\* End Of Report \*\*\*

### Doctor Incharge

**Dr.MUDUGANTI SRINIVAS**  
MBBS, MD  
CONSULTANT PATHOLOGIST

**Dr.SRUJANA**  
MBBS, MD PATHOLOGY  
CONSULTANT PATHOLOGIST

**Dr.MOHAMMAD SIMI IQBAL**  
M.B.B.S, M.D  
CONSULTANT BIOCHEMIST

**Medicover Unit - I**  
# 18-1-3, KGH Down, Maharani-peta,  
Jagadamba Junction, Visakapatnam,  
Andhrapradesh - 530 002.  
Ph: +91 96526 69351

**Medicover Unit - III**  
Sry. No. 27, Plot No. 05, BRTS Road,  
Health City, Arilova, Chinnagadalu Mandal,  
Visakhapatnam, Andhrapradesh - 530 040.  
Ph: +91 08916677888

**Medicover - MVP**  
# 1-1-83, Sector -6, Venkojipalem,  
MVP Colony, Visakapatnam,  
Andhrapradesh-530017.  
Ph: +91 8886655677



# Medicover Hospitals

VENKOJIPALAM VISAKHAPATNAM - 530017  
ANDHRA PRADESH - INDIA



## Lab Report

Patient Name	: Mr. ALLA VENKATA VASUDEVA RAO	Gender	: 47 Y(s)/Male
Bill No/ UMR No	: V4BC242014/V4U190274	Referred By	: Dr. CMO
Received Dt	: 08-Jun-24 09:13 am	Report Date	: 08-Jun-24 10:42 am
Lab No	: 120000644889		

<u>Parameters</u>	<u>Result</u>	<u>Biological Reference Intervals</u>
<b>LIPID PROFILE</b>		
TOTAL CHOLESTEROL	138	No risk : < 200 mg/dL Moderate risk : 200 - 239 High risk : > 240
HDL CHOLESTEROL	26	<40 Low >60 High
LDL CHOLESTEROL	82	Border line : 100 - 130 mg/dL High : > 130 mg/dL Desirable : < 100 mg/dL 100 - 130 mg/dL
VLDL	30	
SERUM TRYGLYCERIDES	149	Very High : > 500 mg/dL High : >= 200 - 499 mg/dL Border line High : >= 150 - 199 mg/dL
CHO/HDL RATIO	5.31	Normal : < 150 mg/dL Normal : < 4.0 Low risk : 4.0 - 6.0 High risk : > 6.0
LDL/HDL RATIO	3.15	
<b>FBS (FASTING BLOOD GLUCOSE)</b>		
FASTING BLOOD GLUCOSE	128	Normal : 70-99 mg/dL Impaired : 100-125 mg/dL Diabetic : >= 126 mg/dL
CREATININE	1.0	0.9 - 1.3 mg/dL
<b>LFT(LIVER FUNCTION TEST)</b>		
TOTAL BILIRUBIN	1.2	< 1.2 mg/dL
DIRECT BILIRUBIN	0.4	<= 0.20 mg/dL
INDIRECT BILIRUBIN	0.8	<= 1.0 mg/dL
SGPT (ALT)	18	<= 41 U/L
SGOT (AST)	15	<= 40 U/L
ALKALINE PHOSPHATASE (ALP)	43	40 - 129 U/L
TOTAL PROTEINS	7.1	1-2 years : 5.6-7.5 g/dL > 3 years : 6.0-8.0 g/dL
SERUM ALBUMIN	4.9	Adults : 6.4-8.3 g/dL NewBorn: 0-4 days : 2.8 - 4.4 g/dL Children: 4 days - 14 years : 3.8 - 5.4 g/dL 14-18 years : 3.2 - 4.5 g/dL Adults : 3.5- 5.2 g/dL



**Medicover Hospitals**  
 VENKOJIPALAM VISAKHAPATNAM - 530017  
 ANDHRA PRADESH - INDIA



**Lab Report**

Patient Name : **Mr. ALLA VENKATA VASUDEVA RAO** /Gender : **47 Y(s)/Male**  
 Bill No/ UMR No : **V4BC242014/V4U190274** Referred By : **Dr. CMO**  
 Received Dt : **08-Jun-24 09:13 am** Report Date : **08-Jun-24 10:42 am**  
 Lab No : **120000644889**

<u>Parameters</u>	<u>Result</u>	<u>Biological Reference In Method</u>
<b>LOBULINS</b>		
A/G RATIO	<b>2.2</b>	2.5 - 3.5 g/dL
	2.2	1.2 - 2.5
<b>HBA1C (GLYCOSYLATED HAEMOGLOBIN)</b>		
HBA1C	<b>7.2</b>	Non -Diabetic : <= 5.6 % Pre Diabetic : 5.7 - 6.4 % Diabetic : >= 6.5 %
<b>T3,T4 AND TSH</b>		
T3	<b>1.24</b>	0.8 - 2.0 ng/mL
T4	<b>7.80</b>	5.1 - 14.1 ug/dL
TSH(THYROID STIMULATING HORMONE)	<b>1.92</b>	0.270 - 4.20 uIU/mL
<b>PSA (PROSTATE SPECIFIC ANTIGEN).</b>		
PROSTATE SPECIFIC ANTIGEN TOTAL (TPSA)	<b>0.480</b>	<b>0.21 - 6.77 ng/mL</b>
<b>GAMMA GT</b>		
GAMMA GLUTAMYL TRANSFERASE(GGT)	<b>39</b>	10 - 71 U/L
<b>PLBS (POST LUNCH BLOOD GLUCOSE )</b>		
PLBS (POST LUNCH BLOOD GLUCOSE)	<b>260</b>	Normal : 70- 139 mg/dL Impaired : 140 - 199 mg/dL Diabetic : >= 200 mg/dL
BUN(BLOOD UREA NITROGEN)	<b>12.2</b>	7.0 - 21.0 mg/dL
BUN(BLOOD UREA NITROGEN)	<b>11</b>	

\*\*\* End Of Report \*\*\*

Suggested Clinical Correlation \* If necessary, Please discuss

Verified By : : MC0954

Test results related only to the item tested.

No part of the report can be reproduced without written permission of the laboratory.

*Md. Simi Iqbal*

**Dr. MOHAMMAD SIMI IQBAL, M.B.B.S, M.D**

**Dr.MUDUGANTI SRINIVAS**  
 MBBS, MD  
 CONSULTANT PATHOLOGIST

**Dr.SRUJANA**  
 MBBS, MD PATHOLOGY  
 CONSULTANT PATHOLOGIST

**Dr.MOHAMMAD SIMI IQBAL**  
 M.B.B.S, M.D  
 CONSULTANT BIOCHEMIST

**Medicover Unit - I**  
 # 18-1-3, KGH Down, Maharani-peta,  
 Jagadamba Junction, Visakapatnam,  
 Andhrapradesh - 530 002.  
 Ph: +91 96526 69351

**Medicover Unit - III**  
 Sry. No. 27, Plot No. 04, BRTS Road,  
 Health City, Arilova, Chinnagadalu Mandal,  
 Visakhapatnam, Andhrapradesh - 530 040.  
 Ph: +91 08916677888

**Medicover - MVP**  
 # 1-1-83, Sector -6, Venkojipalem,  
 MVP Colony, Visakapatnam,  
 Andhrapradesh-530017.  
 Ph: +91 8886655677



**Lab Report**

Patient Name : **Mr. ALLA VENKATA VASUDEVA RAO** /Gender : **47 Y(s)/Male**  
Bill No/ UMR No : **V4BC242014/V4U190274** Referred By : **Dr. CMO**  
Received Dt : **08-Jun-24 09:13 am** Report Date : **08-Jun-24 11:39 am**  
Lab No : **240601060**

<u>Parameter</u>	<u>Result Values</u>	<u>Biological Reference</u>
<b>URINE ROUTINE</b>		
<u>CHEMICAL EXAMINATION</u>		
ALBUMIN	NIL	<b>Negative</b>
SUGAR	NIL	<b>Negative</b>
BLOOD	NIL	<b>Absent</b>
<u>MICROSCOPIC EXAMINATION</u>		
PUS CELLS		
RBC	2-4	<b>/HPF</b>
EPITHELIAL CELLS	NIL	<b>/HPF</b>
CRYSTALS	1-2	<b>/HPF</b>
CASTS	NIL	
OTHERS	NIL	

\*\*\* End Of Report \*\*\*

**Doctor Incharge**

**Dr.MUDUGANTI SRINIVAS**  
MBBS, MD  
CONSULTANT PATHOLOGIST

**Dr.SRUJANA**  
MBBS, MD PATHOLOGY  
CONSULTANT PATHOLOGIST

**Dr.MOHAMMAD SIMI IQBAL**  
M.B.B.S, M.D  
CONSULTANT BIOCHEMIST

**Medicover Unit - I**

# 18-1-3, KGH Down, Maharanieta,  
Jagadamba Junction, Visakapatnam,  
Andhrapradesh - 530 002.  
Ph: +91 96526 69351

**Medicover Unit - III**

Sry. No. 27, Plot No. 5, BRTS Road,  
Health City, Arilova, Chinnagadalu Mandal,  
Visakhapatnam, Andhrapradesh - 530 040.  
Ph: +91 08916677888

**Medicover - MVP**

# 1-1-83, Sector -6, Venkojipalem,  
MVP Colony, Visakapatnam,  
Andhrapradesh-530017.  
Ph: +91 8886655677



**Medicover Hospitals**  
VENKOJIPALAM VISAKHAPATNAM - 530017  
ANDHRA PRADESH - INDIA



**DEPARTMENT OF RADIOLOGY**

<b>Patient Name</b> : Mr. ALLA VENKATA VASUDEVA RAO	<b>Age / Gender</b> : 47 Y(s)/Male
<b>Bill No/ UMR No</b> : V4BC242014/V4U190274	<b>Referred By</b> : Dr. CMO
<b>Received Dt</b> : 08-Jun-24 08:51 am	<b>Report Date</b> : 08-Jun-24 12:29 pm

**USG ABDOMEN (MALE)**

**LIVER**

Measuring 12.8 cm. Normal in size with mildly increased echotexture.  
There is no evidence of IHBR/EHBR dilatation seen.  
The portal, hepatic vessels are normal. No S.O.L. noted.

**GALL BLADDER**

Normal in volume and wall thickness.  
No evidence of intraluminal calculi/ masses seen.  
C.B.D appears normal with no intraluminal mass/ calculi.

**PANCREAS**

Head, Body & Tail are identified with normal echopattern & smooth outlines. The pancreatic duct system appears normal. The peri pancreatic fat planes are well preserved.

**SPLEEN**

Measuring 10.6 cm in cranio caudal directions with normal homogenous echotexture.

**RIGHT KIDNEY**

Measuring 11.0 x 6.0 cm. Normal in location, size with echopattern  
Cortico Medullary differentiation is normal  
No evidence of mass / calculi / hydroureteronephrosis seen.

**LEFT KIDNEY**

Measuring 10.3 x 5.8 cm. Normal in location, size, echopattern.  
Cortico Medullary differentiation is normal  
No evidence of mass / calculi / hydroureteronephrosis seen.  
No evidence of suprarenal / retroperitoneal mass noted.

**URINARY BLADDER**

Normal in volume and wall thickness.  
No intraluminal mass / calculi noted.

**PROSTATE**

Measuring 20 cc. Normal in size and echopattern.

No evidence of ascites/ pleural effusion seen.  
No detectable bowel pathology seen.

**IMPRESSION**

\* Mild fatty liver.

\*\*\* End Of Report \*\*\*



## Medicover Hospitals

VENKOJIPALAM VISAKHAPATNAM - 530017  
ANDHRA PRADESH - INDIA



# MEDICOVER HOSPITALS

A UNIT OF SAHRUDAYA HEALTHCARE PVT LTD.

### DEPARTMENT OF RADIOLOGY

<b>Patient Name</b>	: Mr. ALLA VENKATA VASUDEVA RAO	<b>Age / Gender</b>	: 47 Y(s)/Male
<b>Bill No/ UMR No</b>	: V4BC242014/V4U190274	<b>Referred By</b>	: Dr. CMO
<b>Received Dt</b>	: 08-Jun-24 08:51 am	<b>Report Date</b>	: 08-Jun-24 12:29 pm

**Dr. VULAPU CHENNAKRISHNA RAO, .**  
**MBBS, DNB**  
CONSULTANT RADIOLOGIST

1. This report is not valid for medico-legal purpose.

2. In case of any discrepancy due to machine error or typing error, please get it rectified immediately.

Medicover Unit - I  
# 18-1-3, KGH Down, Maharani-peta,  
Jagadamba Junction, Visakapatnam,  
Andhrapradesh - 530 002.  
Ph: +91 96526 69351

Medicover Unit - III  
Sry. No. 27, Plot No. 25, BR 3rd,  
Health City, Arilova, Chinnagadalu Mandal,  
Visakhapatnam, Andhrapradesh - 530 040  
Ph: +91 08916677888

Medicover - MVP  
# 1-1-83, Sector -6, Venkojipalem,  
MVP Colony, Visakapatnam,  
Andhrapradesh - 530017  
Ph: +91 8886655677



## Medicover Hospitals

VENKOJIPALAM VISAKHAPATNAM - 530017  
ANDHRA PRADESH - INDIA



# MEDICOVER HOSPITALS

A UNIT OF SAHRUDAYA HEALTHCARE PVT LTD

### DEPARTMENT OF RADIOLOGY

<b>Patient Name</b>	: Mr. ALLA VENKATA VASUDEVA RAO	<b>Age / Gender</b>	: 47 Y(s)/Male
<b>Bill No/ UMR No</b>	: V4BC242014/V4U190274	<b>Referred By</b>	: Dr. CMO
<b>Received Dt</b>	: 08-Jun-24 08:51 am	<b>Report Date</b>	: 08-Jun-24 12:12 pm

### X-RAY CHEST PA VIEW

#### FINDINGS

The cardiac size & configuration appear normal.  
Prominence of aortic knuckle is seen.  
There is no evidence of mediastinal widening.  
Both the lungs and CP angles are clear.  
The soft tissues and the bones of the rib cage displayed no abnormality.

#### IMPRESSION

- \* Prominence of aortic knuckle.
- Kindly correlate clinically.

\*\*\* End Of Report \*\*\*

**Dr. VULAPU CHENNAKRISHNA RAO, .**  
**MBBS, DNB**  
**CONSULTANT RADIOLOGIST**

1. This report is not valid for medico-legal purpose.

2. In case of any discrepancy due to machine error or typing error, please get it rectified immediately.

Medicover Unit  
# 18-1-3, KGH Down, Maharani-peta,  
Jagadamba Junction, Visakapatnam,  
Andhrapradesh - 530 002.  
Ph: +91 96526 69351

Medicover Unit  
Sry. No. 27, Plot No.05, BRTS Road,  
Health City, Arilova, Chinnagadalu Mandal,  
Visakhapatnam, Andhrapradesh - 530 040.  
Ph: +91 08916677888

Medicover - MVP  
# 1-1-83, Sector -6, Venkojipalem,  
MVP Colony, Visakapatnam,  
Andhrapradesh-530017.  
Ph:+91 8886655677



A VENKATA VASUDEVA RAO  
Male

47 Years

WELLNESS

Rate 77 . SINUS RHYTHM.....NORMAL P axis, V-rate 50-99  
BORDERLINE LEFT AXIS DEVIATION.....QRS axis (-15,-29)

PR 168  
QRSB 88  
QT 360  
QTc 408

--AXIS--  
P 50  
QRS -26  
T 29

12 Lead: Standard Placement

- OTHERWISE NORMAL ECG -

Unconfirmed Diagnosis

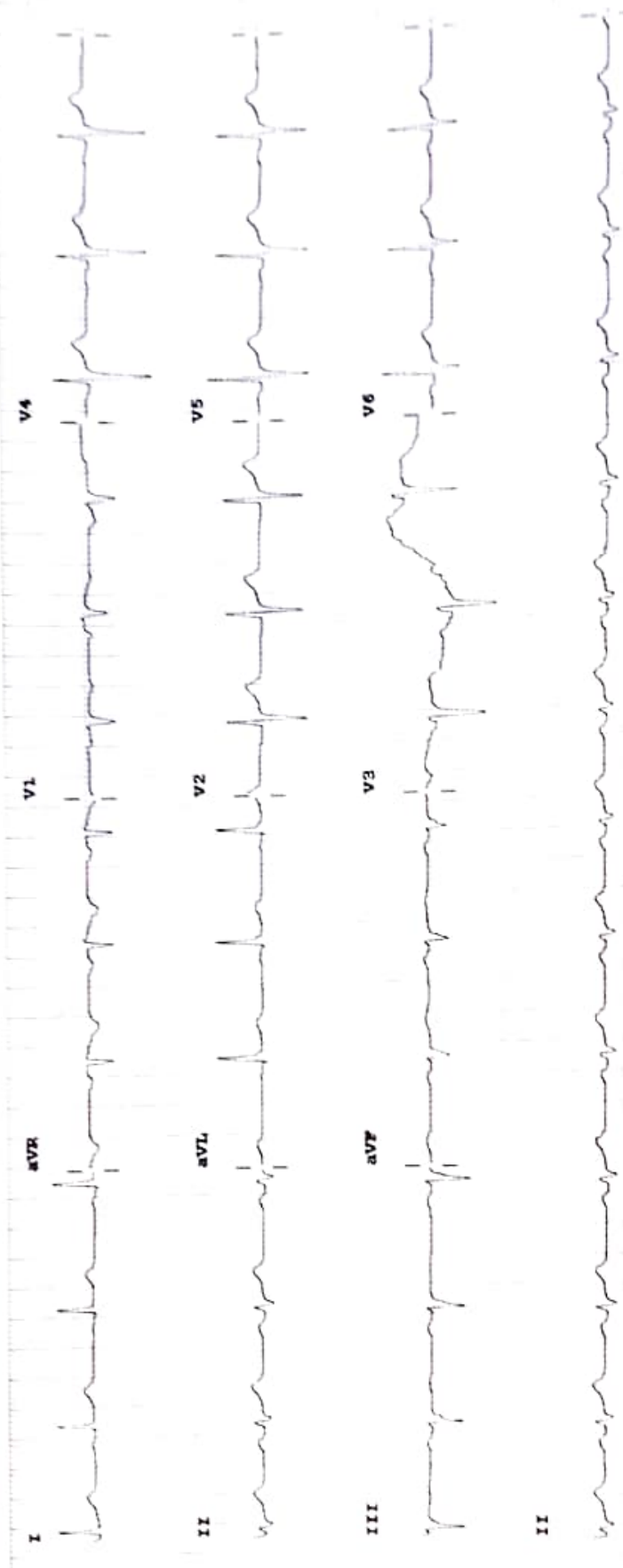

Device: Speed: 25 mm/sec Limb: 10 mm/mV Chest: 10.0 mm/mV

P 50~ 0.50- 40 Hz W PH090A CL?

Summary Report

PATIENT ID : 190274  
PATIENT NAME : MR ALLA VENKATA VASUDEVA RAO 47/M

Ref. By : Not Applicable  
( Not Applicable )

PROTOCOL : BRUCE  
PATIENT HEIGHT : 176 Cm  
PATIENT WEIGHT : 78.00 Kg  
PATIENT ADD :

OBJECT OF TEST : Routine check up  
RISK FACTOR :  
ACTIVITY :  
MEDICATION :  
BRIEF HISTORY :  
OTHER INVESTIGATION :  
REASON FOR TERMINATION : ACHIVED THR  
EXERCISE TOLERANCE :  
EXERCISE INDUCED ARRHYTHMIA :  
HAEMO RESPONSE :  
CHRONO RESPONSE :  
FINAL IMPRESSION : GOOD EXERCISE TOLERANCE  
TEST NEGATIVE FOR STRESS INDUCED ISCHEMIA

DR ASHWIN KUMAR PANDA  
MD(AIIMS DELHI ) DM(NIMS HYD)