

Patient Name : Mrs.S KIRANKUMARI	Collected : 16/Sep/2024 09:36AM
Age/Gender : 45 Y 4 M 9 D/F	Received : 16/Sep/2024 12:16PM
UHID/MR No : CVIS.0000127246	Reported : 16/Sep/2024 05:14PM
Visit ID : CVISOPV127869	Status : Final Report
Ref Doctor : Self	Sponsor Name : ARCOFEMI HEALTHCARE LIMITED
Emp/Auth/TPA ID : 585584	

DEPARTMENT OF HAEMATOLOGY

PERIPHERAL SMEAR , WHOLE BLOOD EDTA

Red cells showed Microcytic hypochromic morphology. Moderate anisocytosis poikilocytosis present, no fragmented red cells seen , no NRBC . No polychromatophilia, No target cells seen . No intracellular hemo-parasite seen.

TLC within normal limits , No toxic granules, no shift to the left in nuclear index. Lymphocytes normal in morphology. No atypical leukocytes seen.

Platelets are in adequate numbers

Microcytic hypochromic anemia.



DR. V. SNEHAL
M.D (PATH)
Consultant Pathologist

SIN No: VIS240900744

This test has been performed at Apollo Health and Lifestyle Ltd/Vizag Lab : Vizag-530017




Patient Name : Mrs.S KIRANKUMARI	Collected : 16/Sep/2024 09:36AM
Age/Gender : 45 Y 4 M 9 D/F	Received : 16/Sep/2024 12:16PM
UHID/MR No : CVIS.0000127246	Reported : 16/Sep/2024 05:14PM
Visit ID : CVISOPV127869	Status : Final Report
Ref Doctor : Self	Sponsor Name : ARCOFEMI HEALTHCARE LIMITED
Emp/Auth/TPA ID : 585584	

DEPARTMENT OF HAEMATOLOGY

ARCOFEMI - MEDIWHEEL - FULL BODY ANNUAL PLUS CHECK ADVANCED - FEMALE - 2D ECHO - PAN INDIA - FY232

Test Name	Result	Unit	Bio. Ref. Interval	Method
HEMOGRAM , WHOLE BLOOD EDTA				
HAEMOGLOBIN	10.5	g/dL	12-15	Spectrophotometer
PCV	33.40	%	36-46	Electronic pulse & Calculation
RBC COUNT	4.49	Million/cu.mm	3.8-4.8	Electrical Impedance
MCV	74	fL	83-101	Calculated
MCH	23.4	pg	27-32	Calculated
MCHC	31.5	g/dL	31.5-34.5	Calculated
R.D.W	17.4	%	11.6-14	Calculated
TOTAL LEUCOCYTE COUNT (TLC)	6,900	cells/cu.mm	4000-10000	Electrical Impedance
DIFFERENTIAL LEUCOCYTIC COUNT (DLC)				
NEUTROPHILS	56	%	40-80	Electrical Impedance
LYMPHOCYTES	36.3	%	20-40	Electrical Impedance
EOSINOPHILS	2.5	%	1-6	Electrical Impedance
MONOCYTES	5.1	%	2-10	Electrical Impedance
BASOPHILS	0.1	%	<1-2	Electrical Impedance
ABSOLUTE LEUCOCYTE COUNT				
NEUTROPHILS	3864	Cells/cu.mm	2000-7000	Calculated
LYMPHOCYTES	2504.7	Cells/cu.mm	1000-3000	Calculated
EOSINOPHILS	172.5	Cells/cu.mm	20-500	Calculated
MONOCYTES	351.9	Cells/cu.mm	200-1000	Calculated
BASOPHILS	6.9	Cells/cu.mm	0-100	Calculated
Neutrophil lymphocyte ratio (NLR)	1.54		0.78- 3.53	Calculated
PLATELET COUNT	282000	cells/cu.mm	150000-410000	Electrical impedance
ERYTHROCYTE SEDIMENTATION RATE (ESR)	35	mm at the end of 1 hour	0-20	Modified Westergren
PERIPHERAL SMEAR				



DR. V. SNEHAL
M.D (PATH)
Consultant Pathologist



SIN No: VIS240900744


This test has been performed at Apollo Health and Lifestyle Ltd/Vizag Lab : Vizag-530017

Patient Name : Mrs.S KIRANKUMARI	Collected : 16/Sep/2024 09:36AM
Age/Gender : 45 Y 4 M 9 D/F	Received : 16/Sep/2024 12:16PM
UHID/MR No : CVIS.0000127246	Reported : 16/Sep/2024 05:14PM
Visit ID : CVISOPV127869	Status : Final Report
Ref Doctor : Self	Sponsor Name : ARCOFEMI HEALTHCARE LIMITED
Emp/Auth/TPA ID : 585584	

DEPARTMENT OF HAEMATOLOGY

ARCOFEMI - MEDIWHEEL - FULL BODY ANNUAL PLUS CHECK ADVANCED - FEMALE - 2D ECHO - PAN INDIA - FY232

Test Name	Result	Unit	Bio. Ref. Interval	Method
BLOOD GROUP ABO AND RH FACTOR , WHOLE BLOOD EDTA				
BLOOD GROUP TYPE	AB			Forward & Reverse Grouping with Slide/Tube Aggluti
Rh TYPE	POSITIVE			Forward & Reverse Grouping with Slide/Tube Agglutination



DR. V. SNEHAL
M.D (PATH)
Consultant Pathologist



SIN No: VIS240900744

This test has been performed at Apollo Health and Lifestyle Ltd/Vizag Lab : Vizag-530017

Patient Name : Mrs.S KIRANKUMARI	Collected : 16/Sep/2024 09:36AM
Age/Gender : 45 Y 4 M 9 D/F	Received : 16/Sep/2024 12:16PM
UHID/MR No : CVIS.0000127246	Reported : 16/Sep/2024 03:33PM
Visit ID : CVISOPV127869	Status : Final Report
Ref Doctor : Self	Sponsor Name : ARCOFEMI HEALTHCARE LIMITED
Emp/Auth/TPA ID : 585584	

DEPARTMENT OF BIOCHEMISTRY

ARCOFEMI - MEDIWHEEL - FULL BODY ANNUAL PLUS CHECK ADVANCED - FEMALE - 2D ECHO - PAN INDIA - FY232

Test Name	Result	Unit	Bio. Ref. Interval	Method
GLUCOSE, FASTING , NAF PLASMA	108	mg/dL	70-100	GOD - POD

Comment:

As per American Diabetes Guidelines, 2023

Fasting Glucose Values in mg/dL	Interpretation
70-100 mg/dL	Normal
100-125 mg/dL	Prediabetes
≥126 mg/dL	Diabetes
<70 mg/dL	Hypoglycemia

Note:

- The diagnosis of Diabetes requires a fasting plasma glucose of > or = 126 mg/dL and/or a random / 2 hr post glucose value of > or = 200 mg/dL on at least 2 occasions.
- Very high glucose levels (>450 mg/dL in adults) may result in Diabetic Ketoacidosis & is considered critical.


Test Name	Result	Unit	Bio. Ref. Interval	Method
GLUCOSE, POST PRANDIAL (PP), 2 HOURS , SODIUM FLUORIDE PLASMA (2 HR)	175	mg/dL	70-140	GOD - POD

Comment:

It is recommended that FBS and PPBS should be interpreted with respect to their Biological reference ranges and not with each other. Conditions which may lead to lower postprandial glucose levels as compared to fasting glucose levels may be due to reactive hypoglycemia, dietary meal content, duration or timing of sampling after food digestion and absorption, medications such as insulin preparations, sulfonylureas, amylin analogues, or conditions such as overproduction of insulin.

Test Name	Result	Unit	Bio. Ref. Interval	Method
HBA1C (GLYCATED HEMOGLOBIN) , WHOLE BLOOD EDTA				
HBA1C, GLYCATED HEMOGLOBIN	6.3	%		HPLC

Page 4 of 14



DR. V. SNEHAL
M.D (PATH)
Consultant Pathologist



SIN No: VIS240900747

This test has been performed at Apollo Health and Lifestyle Ltd/Vizag Lab : Vizag-530017

Patient Name : Mrs.S KIRANKUMARI	Collected : 16/Sep/2024 09:36AM
Age/Gender : 45 Y 4 M 9 D/F	Received : 16/Sep/2024 12:16PM
UHID/MR No : CVIS.0000127246	Reported : 16/Sep/2024 03:33PM
Visit ID : CVISOPV127869	Status : Final Report
Ref Doctor : Self	Sponsor Name : ARCOFEMI HEALTHCARE LIMITED
Emp/Auth/TPA ID : 585584	

DEPARTMENT OF BIOCHEMISTRY

ARCOFEMI - MEDIWHEEL - FULL BODY ANNUAL PLUS CHECK ADVANCED - FEMALE - 2D ECHO - PAN INDIA - FY232

ESTIMATED AVERAGE GLUCOSE (eAG)	134	mg/dL	Calculated
---------------------------------	-----	-------	------------


Comment:

Reference Range as per American Diabetes Association (ADA) 2023 Guidelines:

REFERENCE GROUP	HbA1C %
NON DIABETIC	<5.7
PREDIABETES	5.7 – 6.4
DIABETES	≥ 6.5
DIABETICS	
EXCELLENT CONTROL	6 – 7
FAIR TO GOOD CONTROL	7 – 8
UNSATISFACTORY CONTROL	8 – 10
POOR CONTROL	>10

Note: Dietary preparation or fasting is not required.

- HbA1C is recommended by American Diabetes Association for Diagnosing Diabetes and monitoring Glycemic Control by American Diabetes Association guidelines 2023.
- Trends in HbA1C values is a better indicator of Glycemic control than a single test.
- Low HbA1C in Non-Diabetic patients are associated with Anemia (Iron Deficiency/Hemolytic), Liver Disorders, Chronic Kidney Disease. Clinical Correlation is advised in interpretation of low Values.
- Falsely low HbA1c (below 4%) may be observed in patients with clinical conditions that shorten erythrocyte life span or decrease mean erythrocyte age. HbA1c may not accurately reflect glycemic control when clinical conditions that affect erythrocyte survival are present.
- In cases of Interference of Hemoglobin variants in HbA1C, alternative methods (Fructosamine) estimation is recommended for Glycemic Control
 - A: HbF >25%
 - B: Homozygous Hemoglobinopathy.
 (Hb Electrophoresis is recommended method for detection of Hemoglobinopathy)



DR. V. SNEHAL
M.D (PATH)
Consultant Pathologist



SIN No: VIS240900747

This test has been performed at Apollo Health and Lifestyle Ltd/Vizag Lab : Vizag-530017

Patient Name : Mrs.S KIRANKUMARI	Collected : 16/Sep/2024 09:36AM
Age/Gender : 45 Y 4 M 9 D/F	Received : 16/Sep/2024 12:16PM
UHID/MR No : CVIS.0000127246	Reported : 16/Sep/2024 04:23PM
Visit ID : CVISOPV127869	Status : Final Report
Ref Doctor : Self	Sponsor Name : ARCOFEMI HEALTHCARE LIMITED
Emp/Auth/TPA ID : 585584	

DEPARTMENT OF BIOCHEMISTRY

ARCOFEMI - MEDIWHEEL - FULL BODY ANNUAL PLUS CHECK ADVANCED - FEMALE - 2D ECHO - PAN INDIA - FY232

Test Name	Result	Unit	Bio. Ref. Interval	Method
LIPID PROFILE , SERUM				
TOTAL CHOLESTEROL	200	mg/dL	0-200	CHOD-PAP
TRIGLYCERIDES	150	mg/dL	0-149	Enzymatic
HDL CHOLESTEROL	38	mg/dL	>40	CHE/CHO/POD
NON-HDL CHOLESTEROL	162	mg/dL	<130	Calculated
LDL CHOLESTEROL	132.28	mg/dL	<100	Calculated
VLDL CHOLESTEROL	29.92	mg/dL	<30	Calculated
CHOL / HDL RATIO	5.27		0-4.97	Calculated
ATHEROGENIC INDEX (AIP)	0.24		<0.11	Calculated


Comment:

Reference Interval as per National Cholesterol Education Program (NCEP) Adult Treatment Panel III Report.

	Desirable	Borderline High	High	Very High
TOTAL CHOLESTEROL	< 200	200 - 239	≥ 240	
TRIGLYCERIDES	<150	150 - 199	200 - 499	≥ 500
LDL	Optimal < 100 Near Optimal 100-129	130 - 159	160 - 189	≥ 190
HDL	≥ 60			
NON-HDL CHOLESTEROL	Optimal <130; Above Optimal 130-159	160-189	190-219	>220

Measurements in the same patient can show physiological and analytical variations.

NCEP ATP III identifies non-HDL cholesterol as a secondary target of therapy in persons with high triglycerides.



DR. V. SNEHAL
M.D (PATH)
Consultant Pathologist



SIN No: VIS240900743

This test has been performed at Apollo Health and Lifestyle Ltd/Vizag Lab : Vizag-530017

Patient Name : Mrs.S KIRANKUMARI	Collected : 16/Sep/2024 09:36AM
Age/Gender : 45 Y 4 M 9 D/F	Received : 16/Sep/2024 12:16PM
UHID/MR No : CVIS.0000127246	Reported : 16/Sep/2024 04:23PM
Visit ID : CVISOPV127869	Status : Final Report
Ref Doctor : Self	Sponsor Name : ARCOFEMI HEALTHCARE LIMITED
Emp/Auth/TPA ID : 585584	

DEPARTMENT OF BIOCHEMISTRY

ARCOFEMI - MEDIWHEEL - FULL BODY ANNUAL PLUS CHECK ADVANCED - FEMALE - 2D ECHO - PAN INDIA - FY232

Test Name	Result	Unit	Bio. Ref. Interval	Method
LIVER FUNCTION TEST (LFT) , SERUM				
BILIRUBIN, TOTAL	0.57	mg/dL	0.10-1.20	Diazotized 2,4? Dichloroaniline
BILIRUBIN CONJUGATED (DIRECT)	0.13	mg/dL	0.0-0.20	Diazotized 2,4? Dichloroaniline
BILIRUBIN (INDIRECT)	0.44	mg/dL	0.0-1.1	Dual Wavelength
ALANINE AMINOTRANSFERASE (ALT/SGPT)	28.5	U/L	0-34	IFCC Modified method without PLP
ASPARTATE AMINOTRANSFERASE (AST/SGOT)	25.6	U/L	0-34	IFCC
AST (SGOT) / ALT (SGPT) RATIO (DE RITIS)	0.9		<1.15	Calculated
ALKALINE PHOSPHATASE	96.00	U/L	38-126	p-nitrophenyl phosphate
PROTEIN, TOTAL	7.24	g/dL	6.4-8.3	Biuret METHOD
ALBUMIN	4.09	g/dL	3.5-5.2	Bromocresol Green
GLOBULIN	3.15	g/dL	2.0-3.5	Calculated
A/G RATIO	1.3		0.9-2.0	Calculated

Comment:

LFT results reflect different aspects of the health of the liver, i.e., hepatocyte integrity (AST & ALT), synthesis and secretion of bile (Bilirubin, ALP), cholestasis (ALP, GGT), protein synthesis (Albumin) Common patterns seen:

1. Hepatocellular Injury:

*AST – Elevated levels can be seen. However, it is not specific to liver and can be raised in cardiac and skeletal injuries. *ALT – Elevated levels indicate hepatocellular damage. It is considered to be most specific lab test for hepatocellular injury. Values also correlate well with increasing BMI. Disproportionate increase in AST, ALT compared with ALP. AST: ALT (ratio) – In case of hepatocellular injury AST: ALT > 1 In Alcoholic Liver Disease AST: ALT usually >2. This ratio is also seen to be increased in NAFLD, Wilson's diseases, Cirrhosis, but the increase is usually not >2.

2. Cholestatic Pattern:

*ALP – Disproportionate increase in ALP compared with AST, ALT. ALP elevation also seen in pregnancy, impacted by age and sex. *Bilirubin elevated- predominantly direct , To establish the hepatic origin correlation with elevated GGT helps.

3. Synthetic function impairment:

*Albumin- Liver disease reduces albumin levels, Correlation with PT (Prothrombin Time) helps.

Page 7 of 14



DR. V. SNEHAL
M.D (PATH)
Consultant Pathologist



SIN No: VIS240900743


This test has been performed at Apollo Health and Lifestyle Ltd/Vizag Lab : Vizag-530017

Patient Name : Mrs.S KIRANKUMARI	Collected : 16/Sep/2024 09:36AM
Age/Gender : 45 Y 4 M 9 D/F	Received : 16/Sep/2024 12:16PM
UHID/MR No : CVIS.0000127246	Reported : 16/Sep/2024 04:23PM
Visit ID : CVISOPV127869	Status : Final Report
Ref Doctor : Self	Sponsor Name : ARCOFEMI HEALTHCARE LIMITED
Emp/Auth/TPA ID : 585584	

DEPARTMENT OF BIOCHEMISTRY

ARCOFEMI - MEDIWHEEL - FULL BODY ANNUAL PLUS CHECK ADVANCED - FEMALE - 2D ECHO - PAN INDIA - FY232

4. Associated tests for assessment of liver fibrosis - Fibrosis-4 and APRI Index.



DR. V. SNEHAL
M.D (PATH)
Consultant Pathologist



SIN No: VIS240900743


This test has been performed at Apollo Health and Lifestyle Ltd/Vizag Lab : Vizag-530017

Patient Name : Mrs.S KIRANKUMARI	Collected : 16/Sep/2024 09:36AM
Age/Gender : 45 Y 4 M 9 D/F	Received : 16/Sep/2024 12:16PM
UHID/MR No : CVIS.0000127246	Reported : 16/Sep/2024 04:23PM
Visit ID : CVISOPV127869	Status : Final Report
Ref Doctor : Self	Sponsor Name : ARCOFEMI HEALTHCARE LIMITED
Emp/Auth/TPA ID : 585584	

DEPARTMENT OF BIOCHEMISTRY

ARCOFEMI - MEDIWHEEL - FULL BODY ANNUAL PLUS CHECK ADVANCED - FEMALE - 2D ECHO - PAN INDIA - FY232

Test Name	Result	Unit	Bio. Ref. Interval	Method
RENAL PROFILE/KIDNEY FUNCTION TEST (RFT/KFT) , SERUM				
CREATININE	0.53	mg/dL	0.7-1.2	Enzymatic
UREA	10.80	mg/dL	15-40	Urease with GLDH
BLOOD UREA NITROGEN	5.0	mg/dL	8.0 - 23.0	Calculated
URIC ACID	6.52	mg/dL	2.6-6	URICASE/PEROXIDASE
CALCIUM	9.25	mg/dL	8.6-10.3	Arsenazo-III
PHOSPHORUS, INORGANIC	4.00	mg/dL	2.5-4.5	PMA Phenol
SODIUM	139	mmol/L	135-145	Direct ISE
POTASSIUM	3.6	mmol/L	3.5-5.1	Direct ISE
CHLORIDE	100	mmol/L	98 - 107	Direct ISE
PROTEIN, TOTAL	7.24	g/dL	6.4-8.3	Biuret METHOD
ALBUMIN	4.09	g/dL	3.5-5.2	Bromocresol Green
GLOBULIN	3.15	g/dL	2.0-3.5	Calculated
A/G RATIO	1.3		0.9-2.0	Calculated



DR. V. SNEHAL
M.D (PATH)
Consultant Pathologist



SIN No: VIS240900743

This test has been performed at Apollo Health and Lifestyle Ltd/Vizag Lab : Vizag-530017

Patient Name : Mrs.S KIRANKUMARI	Collected : 16/Sep/2024 09:36AM
Age/Gender : 45 Y 4 M 9 D/F	Received : 16/Sep/2024 12:16PM
UHID/MR No : CVIS.0000127246	Reported : 16/Sep/2024 01:11PM
Visit ID : CVISOPV127869	Status : Final Report
Ref Doctor : Self	Sponsor Name : ARCOFEMI HEALTHCARE LIMITED
Emp/Auth/TPA ID : 585584	

DEPARTMENT OF BIOCHEMISTRY

ARCOFEMI - MEDIWHEEL - FULL BODY ANNUAL PLUS CHECK ADVANCED - FEMALE - 2D ECHO - PAN INDIA - FY232

Test Name	Result	Unit	Bio. Ref. Interval	Method
GAMMA GLUTAMYL TRANSPEPTIDASE (GGT) , SERUM	36.70	U/L	0-38	IFCC



DR. V. SNEHAL
M.D (PATH)
Consultant Pathologist

SIN No: VIS240900743

This test has been performed at Apollo Health and Lifestyle Ltd/Vizag Lab : Vizag-530017



Patient Name : Mrs.S KIRANKUMARI	Collected : 16/Sep/2024 09:36AM
Age/Gender : 45 Y 4 M 9 D/F	Received : 16/Sep/2024 12:16PM
UHID/MR No : CVIS.0000127246	Reported : 16/Sep/2024 07:16PM
Visit ID : CVISOPV127869	Status : Final Report
Ref Doctor : Self	Sponsor Name : ARCOFEMI HEALTHCARE LIMITED
Emp/Auth/TPA ID : 585584	

DEPARTMENT OF IMMUNOLOGY

ARCOFEMI - MEDIWHEEL - FULL BODY ANNUAL PLUS CHECK ADVANCED - FEMALE - 2D ECHO - PAN INDIA - FY232


Test Name	Result	Unit	Bio. Ref. Interval	Method
THYROID PROFILE TOTAL (T3, T4, TSH) , SERUM				
TRI-iodothyronine (T3, TOTAL)	1.42	ng/ml	0.69-2.15	CLIA
THYROXINE (T4, TOTAL)	6.76	µg/dl	5.20-12.70	CLIA
THYROID STIMULATING HORMONE (TSH)	3.430	µIU/mL	0.3-4.5	CLIA

Comment:

For pregnant females	Bio Ref Range for TSH in uIU/ml (As per American Thyroid Association)
First trimester	0.1 - 2.5
Second trimester	0.2 – 3.0
Third trimester	0.3 – 3.0

- TSH is a glycoprotein hormone secreted by the anterior pituitary. TSH activates production of T3 (Triiodothyronine) and its prohormone T4 (Thyroxine). Increased blood level of T3 and T4 inhibit production of TSH.
- TSH is elevated in primary hypothyroidism and will be low in primary hyperthyroidism. Elevated or low TSH in the context of normal free thyroxine is often referred to as sub-clinical hypo- or hyperthyroidism respectively.
- Both T4 & T3 provides limited clinical information as both are highly bound to proteins in circulation and reflects mostly inactive hormone. Only a very small fraction of circulating hormone is free and biologically active.
- Significant variations in TSH can occur with circadian rhythm, hormonal status, stress, sleep deprivation, medication & circulating antibodies.

TSH	T3	T4	FT4	Conditions
High	Low	Low	Low	Primary Hypothyroidism, Post Thyroidectomy, Chronic Autoimmune Thyroiditis
High	N	N	N	Subclinical Hypothyroidism, Autoimmune Thyroiditis, Insufficient Hormone Replacement Therapy.
N/Low	Low	Low	Low	Secondary and Tertiary Hypothyroidism
Low	High	High	High	Primary Hyperthyroidism, Goitre, Thyroiditis, Drug effects, Early Pregnancy
Low	N	N	N	Subclinical Hyperthyroidism
Low	Low	Low	Low	Central Hypothyroidism, Treatment with Hyperthyroidism
Low	N	High	High	Thyroiditis, Interfering Antibodies
N/Low	High	N	N	T3 Thyrotoxicosis, Non thyroidal causes



DR. V. SNEHAL
M.D (PATH)
Consultant Pathologist



SIN No: VIS240900749

This test has been performed at Apollo Health and Lifestyle Ltd/Vizag Lab : Vizag-530017

Patient Name	: Mrs.S KIRANKUMARI	Collected	: 16/Sep/2024 09:36AM
Age/Gender	: 45 Y 4 M 9 D/F	Received	: 16/Sep/2024 12:16PM
UHID/MR No	: CVIS.0000127246	Reported	: 16/Sep/2024 07:16PM
Visit ID	: CVISOPV127869	Status	: Final Report
Ref Doctor	: Self	Sponsor Name	: ARCOFEMI HEALTHCARE LIMITED
Emp/Auth/TPA ID	: 585584		

DEPARTMENT OF IMMUNOLOGY

ARCOFEMI - MEDIWHEEL - FULL BODY ANNUAL PLUS CHECK ADVANCED - FEMALE - 2D ECHO - PAN INDIA - FY232

High	High	High	High	Pituitary Adenoma; TSHoma/Thyrotropinoma
------	------	------	------	--



DR. V. SNEHAL
M.D (PATH)
Consultant Pathologist

SIN No: VIS240900749

This test has been performed at Apollo Health and Lifestyle Ltd/Vizag Lab : Vizag-530017

Patient Name : Mrs.S KIRANKUMARI	Collected : 16/Sep/2024 09:36AM
Age/Gender : 45 Y 4 M 9 D/F	Received : 16/Sep/2024 04:09PM
UHID/MR No : CVIS.0000127246	Reported : 16/Sep/2024 05:30PM
Visit ID : CVISOPV127869	Status : Final Report
Ref Doctor : Self	Sponsor Name : ARCOFEMI HEALTHCARE LIMITED
Emp/Auth/TPA ID : 585584	

DEPARTMENT OF CLINICAL PATHOLOGY


ARCOFEMI - MEDIWHEEL - FULL BODY ANNUAL PLUS CHECK ADVANCED - FEMALE - 2D ECHO - PAN INDIA - FY232

Test Name	Result	Unit	Bio. Ref. Interval	Method
COMPLETE URINE EXAMINATION (CUE) , URINE				
PHYSICAL EXAMINATION				
COLOUR	PALE YELLOW		PALE YELLOW	Visual
TRANSPARENCY	CLEAR		CLEAR	Physical Measurement
pH	6.0		5-7.5	Double Indicator
SP. GRAVITY	1.020		1.002-1.030	Bromothymol Blue
BIOCHEMICAL EXAMINATION				
URINE PROTEIN	NEGATIVE		NEGATIVE	Protein Error Of Indicator
GLUCOSE	NEGATIVE		NEGATIVE	Glucose Oxidase
URINE BILIRUBIN	NEGATIVE		NEGATIVE	Azo Coupling Reaction
URINE KETONES (RANDOM)	NEGATIVE		NEGATIVE	Sodium Nitro Prusside
UROBILINOGEN	NORMAL		NORMAL	Modified Ehrlich Reaction
NITRITE	NEGATIVE		NEGATIVE	Diazotization
LEUCOCYTE ESTERASE	NEGATIVE		NEGATIVE	Leucocyte Esterase
CENTRIFUGED SEDIMENT WET MOUNT AND MICROSCOPY				
PUS CELLS	3-5	/hpf	0-5	Microscopy
EPITHELIAL CELLS	2-4	/hpf	<10	Microscopy
RBC	0	/hpf	0-2	Microscopy
CASTS	NIL		0-2 Hyaline Cast	Microscopy
CRYSTALS	ABSENT		ABSENT	Microscopy

Comment:

All urine samples are checked for adequacy and suitability before examination. All abnormal chemical examination are rechecked and verified by manual methods.

Microscopy findings are reported as an average of 10 high power fields.



DR. V. SNEHAL
M.D (PATH)
Consultant Pathologist



SIN No: VIS240900748

This test has been performed at Apollo Health and Lifestyle Ltd/Vizag Lab : Vizag-530017

Patient Name : Mrs.S KIRANKUMARI	Collected : 16/Sep/2024 09:36AM
Age/Gender : 45 Y 4 M 9 D/F	Received : 16/Sep/2024 04:09PM
UHID/MR No : CVIS.0000127246	Reported : 16/Sep/2024 05:30PM
Visit ID : CVISOPV127869	Status : Final Report
Ref Doctor : Self	Sponsor Name : ARCOFEMI HEALTHCARE LIMITED
Emp/Auth/TPA ID : 585584	

DEPARTMENT OF CLINICAL PATHOLOGY


ARCOFEMI - MEDIWHEEL - FULL BODY ANNUAL PLUS CHECK ADVANCED - FEMALE - 2D ECHO - PAN INDIA - FY232

Test Name	Result	Unit	Bio. Ref. Interval	Method
URINE GLUCOSE(POST PRANDIAL)	NEGATIVE		NEGATIVE	Dipstick

Test Name	Result	Unit	Bio. Ref. Interval	Method
URINE GLUCOSE(FASTING)	NEGATIVE		NEGATIVE	Dipstick

***** End Of Report *****

Result/s to Follow:
LBC PAP SMEAR



DR. V. SNEHAL
M.D (PATH)
Consultant Pathologist



SIN No: VIS240900745

This test has been performed at Apollo Health and Lifestyle Ltd/Vizag Lab : Vizag-530017

Patient Name : Mrs.S KIRANKUMARI
Age/Gender : 45 Y 4 M 9 D/F
UHID/MR No : CVIS.0000127246
Visit ID : CVISOPV127869
Ref Doctor : Self
Emp/Auth/TPA ID : 585584

Collected : 16/Sep/2024 09:36AM
Received : 16/Sep/2024 04:09PM
Reported : 16/Sep/2024 05:30PM
Status : Final Report
Sponsor Name : ARCOFEMI HEALTHCARE LIMITED

TERMS AND CONDITIONS GOVERNING THIS REPORT

The reported results are for information and interpretation of the referring doctor or such other medical professionals, who understand reporting units, reference ranges and limitations of technologies.


Laboratories not be responsible for any interpretation whatsoever.

It is presumed that the tests performed are, on the specimen / sample being to the patient named or identified and the verifications of the particulars have been cleared out by the patient or his / her representative at the point of generation of said specimen.

The reported results are restricted to the given specimen only. Results may vary from lab to lab and from time to time for the same parameter for the same patient.

Assays are performed in accordance with standard procedures, The reported results are dependent on individual assay methods / equipment used and quality of specimen received.

This report is not valid for medico legal purposes.


DR. V. SNEHAL
M.D (PATH)
Consultant Pathologist



SIN No:VIS240900745

This test has been performed at Apollo Health and Lifestyle Ltd/Vizag Lab : Vizag-530017

Patient Name	: Mrs. s KIRANKUMARI	Age	: 45Yrs 4Mths 10Days
UHID	: CVIS.0000127246	OP Visit No.	: CVISOPV127869
Printed On	: 16-09-2024 11:24 AM	Advised/Pres Doctor	: --
Department	: Radiology	Qualification	: --
Referred By	: Self	Registration No.	: --
Employeer Id	: 585584		

DEPARTMENT OF RADIOLOGY

ULTRASOUND WHOLE ABDOMEN FEMALE

Liver 12.8 cm. appears normal in size and echotexture. No focal lesion is seen. PV and CBD normal. No dilatation of the intrahepatic biliary radicals.

Gall bladder is distended normal. No evidence of calculus. Wall thickness appears normal. No evidence of periGB collection. No evidence of focal lesion is seen.

Spleen appears normal. No focal lesion seen. Splenic vein appears normal.

Pancreas appears normal in echopattern. No focal/mass lesion/calcification. No evidence of peripancreatic free fluid or collection. Pancreatic duct appears normal.

Both the kidneys : appear normal in size, shape and echopattern. Cortical thickness and CM differentiation are maintained. No calculus / hydronephrosis seen on either side.

Right kidney : 9.6 x 4.0 cm.

Left Kidney : 9.8 x 5.1 cm.

Urinary Bladder is well distended and appears normal. No evidence of any wall thickening or abnormality. No evidence of any intrinsic or extrinsic bladder abnormality detected.

Uterus appears normal in size measures 7.8 x 4.6 x 4.4 cm. It shows normal shape & echo pattern. **Few nabothian cysts of size approximately 4 mm in uterine cervix.** Endometrial echo-complex appears normal and measures 7 mm.

Both ovaries appear normal in size, shape and echotexture.

Right ovary: 23 x 20 mm

Left ovary : 22 x 21 mm

*Minimal fluid in pouch of douglas.

IMPRESSION:-

*NABOTHIAN CYSTS IN UTERINE CERVIX.

*MINIMAL FLUID IN POUCH OF DOUGLAS.

Suggest – clinical correlation.

(The sonography findings should always be considered in correlation with the clinical and other investigation finding where applicable.) It is only a professional opinion, Not valid for medico legal purpose.

---End Of The Report---



DR. KARROTU SUDHA
MD RADIOLOGY
56009
Radiology

Patient Name	: Mrs. s KIRANKUMARI	Age	: 45Yrs 4Mths 10Days
UHID	: C VIS.0000127246	OP Visit No.	: C VISOPV127869
Printed On	: 16-09-2024 10:26 AM	Advised/Pres Doctor	: --
Department	: Radiology	Qualification	: --
Referred By	: Self	Registration No.	: --
Employer Id	: 585584		

DEPARTMENT OF RADIOLOGY

Real time B-Mode USG of both breasts:-

Sono mammography study reveals normal appearance and distribution of fibro glandular breast parenchyma.

No evidence of focal, solid or cystic lesion.

No obvious asymmetry or distortion is noted.

No abnormal axillary lymphadenopathy is detected.

CONCLUSION:-

No significant abnormality is seen in this study.

(The sonography findings should always be considered in correlation with the clinical and other investigation finding where applicable.) It is only a professional opinion, Not valid for medico legal purpose.)

---End Of The Report---



DR. KARROTU SUDHA
MD RADIOLOGY
56009



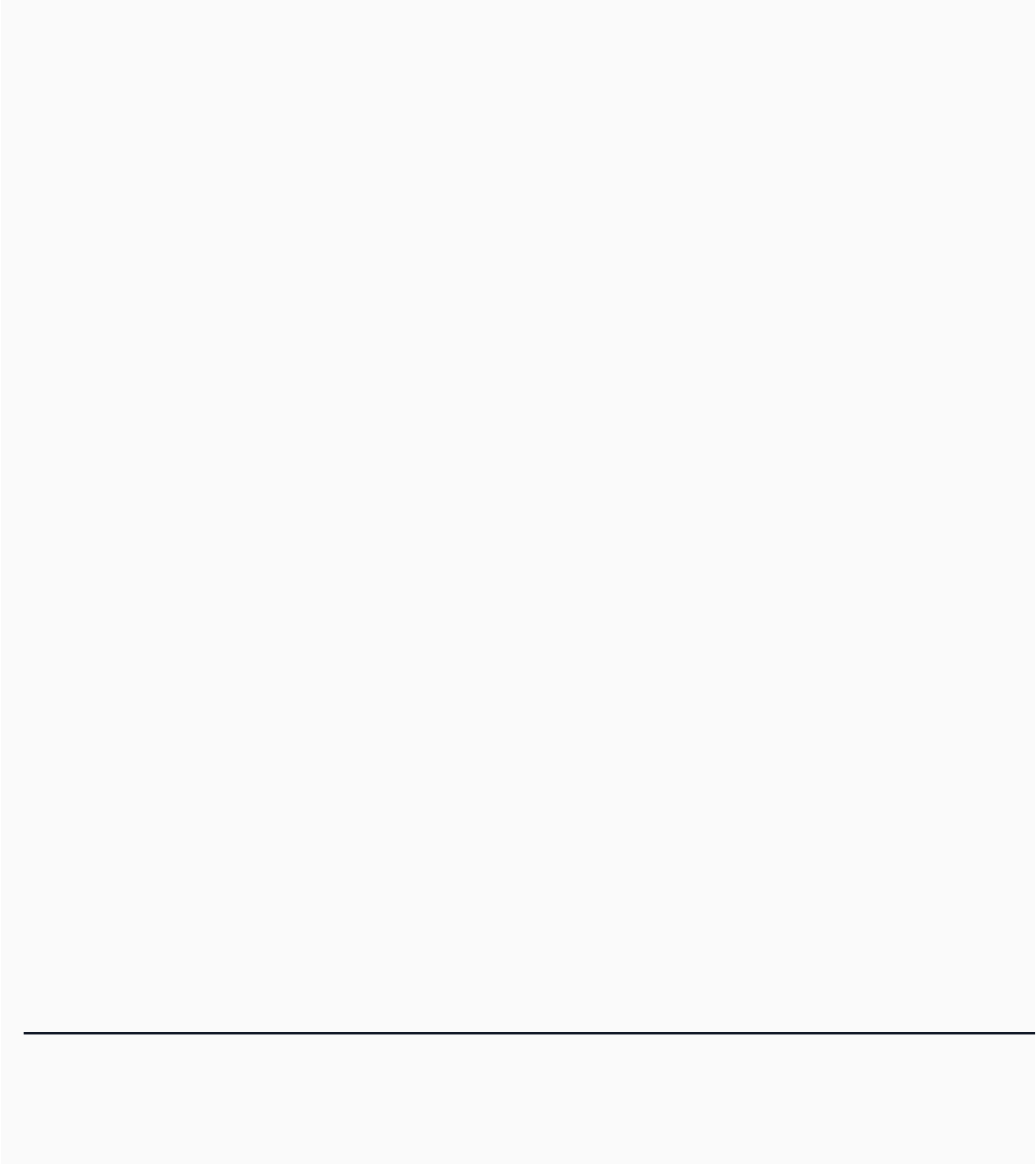

Patient Name	: Mrs. s KIRANKUMARI	Age	: 45Yrs 4Mths 10Days
UHID	: CVIS.0000127246	OP Visit No.	: CVISOPV127869
Printed On	: 16-09-2024 10:35 AM	Advised/Pres Doctor	: --
Department	: Radiology	Qualification	: --
Referred By	: Self	Registration No.	: --
Employer Id	: 585584		

DEPARTMENT OF RADIOLOGY

X-RAY CHEST PA VIEW

Both lung fields and hila are normal .

No obvious active pleuro-parenchymal lesion seen .

Both costophrenic and cardiophrenic angles are clear .

Both diaphragms are normal in position and contour .

Thoracic wall and soft tissues appear normal.

CONCLUSION :

No obvious abnormality seen

For clinical correlation.

---End Of The Report---



DR. KARROTU SUDHA
MD RADIOLOGY
56009
Radiology

Patient Name	: Mrs. s KIRANKUMARI	Age	: 45Yrs 4Mths 10Days
UHID	: CVIS.0000127246	OP Visit No.	: CVISOPV127869
Printed On	: 16-09-2024 10:56 AM	Advised/Pres Doctor	: --
Department	: Cardiology	Qualification	: --
Referred By	: Self	Registration No.	: --
Employer Id	: 585584		

DEPARTMENT OF CARDIOLOGY

Ao (ed)	2.5 CM
LA (es)	2.7 CM
LVID (ed)	4.5 CM
LVID (es)	3.1 CM
IVS (Ed)	1.2 CM
LVPW (Ed)	1.2 CM
EF	60.00%
%FD	31.00%
MITRAL VALVE :	NORMAL
AML	NORMAL
PML	NORMAL
AORTIC VALVE	NORMAL
TRICUSPID VALVE	NORMAL
RIGHT VENTRICLE	NORMAL
INTER ATRIAL SEPTUM	NORMAL
INTER VENTRICULAR SEPTUM	NORMAL
AORTA	NORMAL
RIGHT ATRIUM	NORMAL
LEFT ATRIUM	NORMAL
Pulmonary Valve	NORMAL
PERICARDIUM	NORMAL
LEFT VENTRICLE:	

NO REGIONAL WALL MOTION ABNORMALITY
MILD CONCENTRIC LEFT VENTRICULAR HYPERTROPHY+

COLOUR AND DOPPLER STUDIES:

PF:1.0 m/sec.

MF: E > A

AF:0.9 m/sec.

IMPRESSION :

NO RWMA.

MILD CONCENTRIC LEFT VENTRICULAR HYPERTROPHY+
NORMAL LV SYSTOLIC FUNCTION.

LVEF:60%

---End Of The Report---



DR. SHASHANKA CHUNDURI
DM Cardiology
005049
Cardiology

Patient Name	: Mrs. s KIRANKUMARI	Age	: 45Yrs 4Mths 10Days
UHID	: CVIS.0000127246	OP Visit No.	: CVISOPV127869
Printed On	: 16-09-2024 10:00 AM	Advised/Pres Doctor	: --
Department	: Cardiology	Qualification	: --
Referred By	: Self	Registration No.	: --
Employer Id	: 585584		

DEPARTMENT OF CARDIOLOGY

Observation :-

1. Sinus Rhythm.
2. Heart rate is 78 beats per minutes.
3. No pathological Q wave or ST-T changes seen.
4. Normal P,QRS,T waves and axis.
5. No evidence of chamber, hypertrophy or enlargement seen.

Impression:

NORMAL RESTING ECG.

---End Of The Report---



DR. APPALA NAIDU L S
MBBS, PGDCC
46929
Cardiology

CERTIFICATE OF MEDICAL FITNESS

This is to certify that I have conducted the clinical examination

of S. Kirankumari on 16/09/2020

After reviewing the medical history and on clinical examination it has been found that he/she is

	Tick
<ul style="list-style-type: none"> • Medically Fit 	<input type="checkbox"/>
<ul style="list-style-type: none"> • Fit with restrictions/recommendations <p>Though following restrictions have been revealed, in my opinion, these are not impediments to the job.</p> <p>1.</p> <p>2.</p> <p>3.</p> <p>However the employee should follow the advice/medication that has been communicated to him/her.</p> <p>Review after _____</p>	<input type="checkbox"/>
<ul style="list-style-type: none"> • Currently Unfit. Review after <u>Advise physiatrist consultation</u> recommended 	<input type="checkbox"/>
<ul style="list-style-type: none"> • Unfit 	<input type="checkbox"/>

Dr. _____
Medical Officer

Dr. G. INDIRA PRIYADARSHINI
MBBS

This certificate is not meant for medico-legal purposes

No. 63148
Apollo Family Physician
Apollo Clinic, Seethammampet, Vizag

Apollo Health and Lifestyle Limited

(CIN - U85110TG2000PLC046089) Regd. Office: 7-1-617/A, 7th Floor, Imperial Towers, Ameerpet, Hyderabad-500016, Telangana. Email ID: enquiry@apollohl.com

APOLLO CLINICS NETWORK TELANGANA & AP
Hyderabad (AS Rao Nagar | Chanda Nagar | Jubilee Hills | Kondapur | Manikonda | Nallakunta | Nizampet | Uppal)
Vizag (Seethamma Peta)

Online appointments: www.apolloclinic.com

TO BOOK AN APPOINTMENT

1860 500 7788

Patient Name	: Mrs. s KIRANKUMARI	Age	: 45Yrs 4Mths 9Days
UHID	: CVIS.0000127246	OP Visit No.	: CVISOPV127869
Printed On	: 16-09-2024 04:26 PM	Advised/Pres Doctor	: --
Department	: Cardiology	Qualification	: --
Referred By	: Self	Registration No.	: --
Employeer Id	: 585584		

DEPARTMENT OF CARDIOLOGY

Ao (ed)	2.5 CM
LA (es)	2.7 CM
LVID (ed)	4.5 CM
LVID (es)	3.1 CM
IVS (Ed)	1.2 CM
LVPW (Ed)	1.2 CM
EF	60.00%
%FD	31.00%
MITRAL VALVE :	NORMAL
AML	NORMAL
PML	NORMAL
AORTIC VALVE	NORMAL
TRICUSPID VALVE	NORMAL
RIGHT VENTRICLE	NORMAL
INTER ATRIAL SEPTUM	NORMAL
INTER VENTRICULAR SEPTUM	NORMAL
AORTA	NORMAL
RIGHT ATRIUM	NORMAL
LEFT ATRIUM	NORMAL
Pulmonary Valve	NORMAL
PERICARDIUM	NORMAL
LEFT VENTRICLE:	

NO REGIONAL WALL MOTION ABNORMALITY



MILD CONCENTRIC LEFT VENTRICULAR HYPERTROPHY+

COLOUR AND DOPPLER STUDIES:

PF:1.0 m/sec.

MF: E > A

AF:0.9 m/sec.

IMPRESSION :

NO RWMA.

MILD CONCENTRIC LEFT VENTRICULAR HYPERTROPHY+

NORMAL LV SYSTOLIC FUNCTION.

LVEF:60%

---End Of The Report---



DR. SHASHANKA CHUNDURI

DM Cardiology

005049

Cardiology



Patient Name : Mrs. s KIRANKUMARI Age : 45Yrs 4Mths 9Days
UHID : CVIS.0000127246 OP Visit No. : CVISOPVI27869
Printed On : 16-09-2024 04:05 PM Advised/Pres Doctor : --
Department : Radiology Qualification : --
Referred By : Self Registration No. : --
Employee Id : 585584

DEPARTMENT OF RADIOLOGY

X-RAY CHEST PA VIEW

Both lung fields and hila are normal .

No obvious active pleuro-parenchymal lesion seen .

Both costophrenic and cardiophrenic angles are clear .

Both diaphragms are normal in position and contour .

Thoracic wall and soft tissues appear normal.

CONCLUSION :

No obvious abnormality seen

For clinical correlation.

---End Of The Report---

K. Sudha

DR. KARROTU SUDHA
MD RADIOLOGY
56009
Radiology



Patient Name	: Mrs. s KIRANKUMARI	Age	: 45Yrs 4Mths 9Days
UHID	: CVIS.0000127246	OP Visit No.	: CVISOPV127869
Printed On	: 16-09-2024 03:56 PM	Advised/Pres Doctor	: --
Department	: Radiology	Qualification	: --
Referred By	: Self	Registration No.	: --
Employeer Id	: 585584		

DEPARTMENT OF RADIOLOGY

Real time B-Mode USG of both breasts:-

Sono mammography study reveals normal appearance and

distribution of fibro glandular breast parenchyma.

No evidence of focal, solid or cystic lesion.

No obvious asymmetry or distortion is noted.

No abnormal axillary lymphadenopathy is detected.

CONCLUSION:-

No significant abnormality is seen in this study.

(The sonography findings should always be considered in correlation with the clinical and other investigation finding where applicable.) It is only a professional opinion, Not valid for medico legal purpose.)

---End Of The Report---



f. Sudha
DR. KARROTU SUDHA
MD RADIOLOGY
56009

s kirankumari

Female 45Years

Req. No. :

Diagnosis Information:

Sinus rhythm

Normal ECG

HR	: 78	bpm
P	: 108	ms
PR	: 174	ms
QRS	: 82	ms
QT/QTcBz	: 360/410	ms
P/QRS/T	: 11/51/50	°
RV5/SV1	: 0.987/0.211	mV

Report Confirmed by:



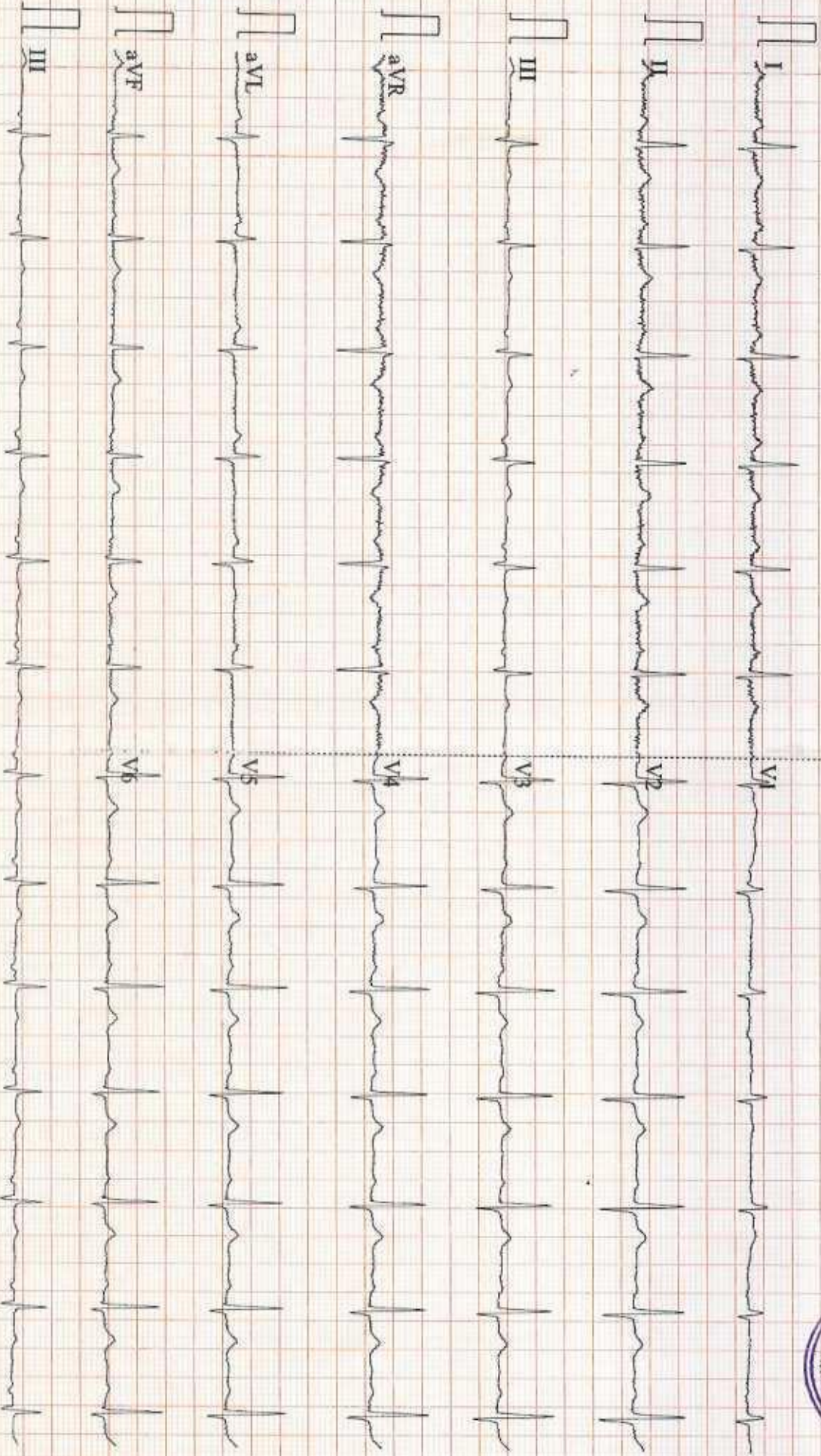

Patient Name	: Mrs. s KIRANKUMARI	Age	: 45Yrs 4Mths 9Days
UHID	: CVIS.0000127246	OP Visit No.	: CVISOPV127869
Printed On	: 16-09-2024 03:30 PM	Advised/Pres Doctor	: --
Department	: Cardiology	Qualification	: --
Referred By	: Self	Registration No.	: --
Employee Id	: 585584		

DEPARTMENT OF CARDIOLOGY

Observation :-

1. Sinus Rhythm.
2. Heart rate is 78 beats per minutes.
3. No pathological Q wave or ST-T changes seen.
4. Normal P,QRS,T waves and axis.
5. No evidence of chamber, hypertrophy or enlargement seen.

Impression:

NORMAL RESTING ECG.

---End Of The Report---



DR. APPALA NAIDU L S
MBBS, PGDCC
46929
Cardiology



Patient: Mrs. S KIRANKUMARI
Age Gender: 45Y | Female
UHID: CVIS.0000127246

Appt ID: CVISAPT873
Consult Date: 16 Sep 2024
Order Bill ID: CVIS-OCR-69405
Visit Display ID: CVISOPV127869

VITALS

Weight : 80Kgs
Pulse : 78 BPM
BP : 142 / 92 MmHg
Temperature : 98.6 °F

Height : 153Cms
Spo2 : 99%
Respiratory Rate : 18 BPM



Patient Name	: Mrs. s KIRANKUMARI	Age	: 45Yrs 4Mths 9Days
UHID	: CVIS.0000127246	OP Visit No.	: CVISOPV127869
Printed On	: 16-09-2024 04:54 PM	Advised/Pres Doctor	: --
Department	: Radiology	Qualification	: --
Referred By	: Self	Registration No.	: --
Employer Id	: 585584		

DEPARTMENT OF RADIOLOGY

ULTRASOUND WHOLE ABDOMEN FEMALE

Liver 12.8 cm. appears normal in size and echotexture. No focal lesion is seen. PV and CBD normal. No dilatation of the intrahepatic biliary radicals.

Gall bladder is distended normal. No evidence of calculus. Wall thickness appears normal. No evidence of periGB collection. No evidence of focal lesion is seen.

Spleen appears normal. No focal lesion seen. Splenic vein appears normal.

Pancreas appears normal in echopattern. No focal/mass lesion/calcification. No evidence of peripancreatic free fluid or collection. Pancreatic duct appears normal.

Both the kidneys : appear normal in size, shape and echopattern. Cortical thickness and CM differentiation are maintained. No calculus / hydronephrosis seen on either side.

Right kidney : 9.6 x 4.0 cm.

Left Kidney : 9.8 x 5.1 cm.

Urinary Bladder is well distended and appears normal. No evidence of any wall thickening or abnormality. No evidence of any intrinsic or extrinsic bladder abnormality detected.

Uterus appears normal in size measures 7.8 x 4.6 x 4.4 cm. It shows normal shape & echo pattern. **Few nabothian cysts of size approximately 4 mm in uterine cervix.** Endometrial echo-complex appears normal and measures 7 mm.

Both ovaries appear normal in size, shape and echotexture.



Right ovary: 23 x 20 mm

Left ovary : 22 x 21 mm

*Minimal fluid in pouch of douglas.

IMPRESSION:-

*NABOTHIAN CYSTS IN UTERINE CERVIX.

*MINIMAL FLUID IN POUCH OF DOUGLAS.

Suggest – clinical correlation.

(The sonography findings should always be considered in correlation with the clinical and other investigation finding where applicable.) It is only a professional opinion, Not valid for medico legal purpose.

---End Of The Report---

K. Sudha

DR. KARROTU SUDHA
MD RADIOLOGY
56009
Radiology



Patient Name	: Mrs.S KIRANKUMARI	Collected	: 16/Sep/2024 09:36AM
Age/Gender	: 45 Y 4 M 9 D/F	Received	: 16/Sep/2024 12:16PM
UHID/MR No	: CVIS.0000127246	Reported	: 16/Sep/2024 05:14PM
Visit ID	: CVISOPV127869	Status	: Final Report
Ref Doctor	: Self	Sponsor Name	: ARCOFEMI HEALTHCARE LIMITED
Emp/Auth/TPA ID	: 585584		

DEPARTMENT OF HAEMATOLOGY

PERIPHERAL SMEAR , WHOLE BLOOD EDTA

Red cells showed Microcytic hypochromic morphology. Moderate anisocytosis poikilocytosis present, no fragmented red cells seen , no NRBC . No polychromatophilia, No target cells seen . No intracellular hemo-parasite seen.

TLC within normal limits , No toxic granules, no shift to the left in nuclear index. Lymphocytes normal in morphology. No atypical leukocytes seen.

Platelets are in adequate numbers

Microcytic hypochromic anemia.



DR. V. SNEHAL
M.D (PATH)
Consultant Pathologist

SIN No:VIS240900744

This test has been performed at Apollo Health and Lifestyle Ltd/Vizag Lab : Vizag-S30017


Patient Name :	Mrs.S KIRANKUMARI	Collected :	16/Sep/2024 09:36AM
Age/Gender :	45 Y 4 M 9 D/F	Received :	16/Sep/2024 12:16PM
UHID/MR No :	CVIS.0000127246	Reported :	16/Sep/2024 05:14PM
Visit ID :	CVISOPV127869	Status :	Final Report
Ref Doctor :	Self	Sponsor Name :	ARCOFEMI HEALTHCARE LIMITED
Emp/Auth/TPA ID :	585584		

DEPARTMENT OF HAEMATOLOGY

ARCOFEMI - MEDIWHEEL - FULL BODY ANNUAL PLUS CHECK ADVANCED - FEMALE - 2D ECHO - PAN INDIA - FY232

Test Name	Result	Unit	Bio. Ref. Interval	Method
BLOOD GROUP ABO AND RH FACTOR , WHOLE BLOOD EDTA				
BLOOD GROUP TYPE	AB			Forward & Reverse Grouping with Slide/Tube Aggluti
Rh TYPE	POSITIVE			Forward & Reverse Grouping with Slide/Tube Agglutination



DR. V. SNEHAL
M.D (PATH)
Consultant Pathologist

SIN No:VIS240900744

This test has been performed at Apollo Health and Lifestyle Ltd/Vizag Lab : Vizag-S30017



Patient Name	: Mrs.S KIRANKUMARI	Collected	: 16/Sep/2024 09:36AM
Age/Gender	: 45.Y.4 M 9 D/F	Received	: 16/Sep/2024 12:16PM
UHID/MR No	: CVIS.0000127246	Reported	: 16/Sep/2024 03:33PM
Visit ID	: CVISOPV127869	Status	: Final Report
Ref Doctor	: Self	Sponsor Name	: ARCOFEMI HEALTHCARE LIMITED
Emp/Auth/TPA ID	: 585584		

DEPARTMENT OF BIOCHEMISTRY

ARCOFEMI - MEDIWHEEL - FULL BODY ANNUAL PLUS CHECK ADVANCED - FEMALE - 2D ECHO - PAN INDIA - FY232

Test Name	Result	Unit	Bio. Ref. Interval	Method
GLUCOSE, FASTING , NAF PLASMA	108	mg/dL	70-100	GOD - POD

Comment:

As per American Diabetes Guidelines, 2023

Fasting Glucose Values in mg/dL	Interpretation
70-100 mg/dL	Normal
100-125 mg/dL	Prediabetes
≥126 mg/dL	Diabetes
<70 mg/dL	Hypoglycemia

Note:

1. The diagnosis of Diabetes requires a fasting plasma glucose of > or = 126 mg/dL and/or a random / 2 hr post glucose value of > or = 200 mg/dL on at least 2 occasions.
2. Very high glucose levels (>450 mg/dL in adults) may result in Diabetic Ketoacidosis & is considered critical.

Test Name	Result	Unit	Bio. Ref. Interval	Method
HBA1C (GLYCATED HEMOGLOBIN) , WHOLE BLOOD EDTA				
HBA1C, GLYCATED HEMOGLOBIN	6.3	%		HPLC
ESTIMATED AVERAGE GLUCOSE (eAG)	134	mg/dL		Calculated

Comment:

Reference Range as per American Diabetes Association (ADA) 2023 Guidelines:

REFERENCE GROUP	HBA1C %
NON DIABETIC	<5.7
PREDIABETES	5.7 – 6.4
DIABETES	≥ 6.5
DIABETICS	
EXCELLENT CONTROL	6 – 7

DR. V. SNEHAL
M.D (PATH)
Consultant Pathologist



SIN No: VIS240900747

This test has been performed at Apollo Health and Lifestyle Ltd/Vizag Lab : Vizag-530017

Patient Name	: Mrs.S KIRANKUMARI	Collected	: 16/Sep/2024 09:36AM
Age/Gender	: 45 Y 4 M 9 D/F	Received	: 16/Sep/2024 12:16PM
UHID/MR No	: CVIS.0000127246	Reported	: 16/Sep/2024 03:33PM
Visit ID	: CVISOPV127869	Status	: Final Report
Ref Doctor	: Self	Sponsor Name	: ARCOFEMI HEALTHCARE LIMITED
Emp/Auth/TPA ID	: 585584		

DEPARTMENT OF BIOCHEMISTRY

ARCOFEMI - MEDIWHEEL - FULL BODY ANNUAL PLUS CHECK ADVANCED - FEMALE - 2D ECHO - PAN INDIA - FY232

FAIR TO GOOD CONTROL	7 – 8
UNSATISFACTORY CONTROL	8 – 10
POOR CONTROL	>10

Note: Dietary preparation or fasting is not required.

- HbA1C is recommended by American Diabetes Association for Diagnosing Diabetes and monitoring Glycemic Control by American Diabetes Association guidelines 2023.
- Trends in HbA1C values is a better indicator of Glycemic control than a single test.
- Low HbA1C in Non-Diabetic patients are associated with Anemia (Iron Deficiency/Hemolytic), Liver Disorders, Chronic Kidney Disease. Clinical Correlation is advised in interpretation of low Values.
- Falsely low HbA1c (below 4%) may be observed in patients with clinical conditions that shorten erythrocyte life span or decrease mean erythrocyte age. HbA1c may not accurately reflect glycemic control when clinical conditions that affect erythrocyte survival are present.
- In cases of Interference of Hemoglobin variants in HbA1C, alternative methods (Fructosamine) estimation is recommended for Glycemic Control
 - A: HbF >25%
 - B: Homozygous Hemoglobinopathy.
 (Hb Electrophoresis is recommended method for detection of Hemoglobinopathy)

V. Snehal
DR. V. SNEHAL
 M.D (PATH)
 Consultant Pathologist

SIN No:VIS240900747

This test has been performed at Apollo Health and Lifestyle Ltd/Vizag Lab : Vizag-530017


Patient Name	: Mrs.S KIRANKUMARI	Collected	: 16/Sep/2024 09:36AM
Age/Gender	: 45 Y 4 M 9 D/F	Received	: 16/Sep/2024 12:16PM
UHID/MR No	: CVIS.0000127246	Reported	: 16/Sep/2024 04:23PM
Visit ID	: CVISOPV127869	Status	: Final Report
Ref Doctor	: Self	Sponsor Name	: ARCOFEMI HEALTHCARE LIMITED
Emp/Auth/TPA ID	: 585584		

DEPARTMENT OF BIOCHEMISTRY

ARCOFEMI - MEDIWHEEL - FULL BODY ANNUAL PLUS CHECK ADVANCED - FEMALE - 2D ECHO - PAN INDIA - FY232

4. Associated tests for assessment of liver fibrosis - Fibrosis-4 and APRI Index.



DR. V. SNEHAL
M.D (PATH)
Consultant Pathologist



SIN No: VIS240900743

This test has been performed at Apollo Health and Lifestyle Ltd/Vizag Lab : Vizag-530017

Patient Name	: Mrs.S.KIRANKUMARI	Collected	: 16/Sep/2024 09:36AM
Age/Gender	: 45 Y 4 M 9 D/F	Received	: 16/Sep/2024 12:16PM
UHID/MR No	: CVIS.0000127246	Reported	: 16/Sep/2024 04:23PM
Visit ID	: CVISOPV127869	Status	: Final Report
Ref Doctor	: Self	Sponsor Name	: ARCOFEMI HEALTHCARE LIMITED
Emp/Auth/TPA ID	: 585584		

DEPARTMENT OF BIOCHEMISTRY

ARCOFEMI - MEDIWHEEL - FULL BODY ANNUAL PLUS CHECK ADVANCED - FEMALE - 2D ECHO - PAN INDIA - FY232

Test Name	Result	Unit	Bio. Ref. Interval	Method
RENAL PROFILE/KIDNEY FUNCTION TEST (RFT/KFT) , SERUM				
CREATININE	0.53	mg/dL	0.7-1.2	Enzymatic
UREA	10.80	mg/dL	15-40	Urease with GLDH
BLOOD UREA NITROGEN	5.0	mg/dL	8.0 - 23.0	Calculated
URIC ACID	6.52	mg/dL	2.6-6	URICASE/PEROXIDASE
CALCIUM	9.25	mg/dL	8.6-10.3	Arsenazo-III
PHOSPHORUS, INORGANIC	4.00	mg/dL	2.5-4.5	PMA Phenol
SODIUM	139	mmol/L	135-145	Direct ISE
POTASSIUM	3.6	mmol/L	3.5-5.1	Direct ISE
CHLORIDE	100	mmol/L	98 - 107	Direct ISE
PROTEIN, TOTAL	7.24	g/dL	6.4-8.3	Biuret METHOD
ALBUMIN	4.09	g/dL	3.5-5.2	Bromocresol Green
GLOBULIN	3.15	g/dL	2.0-3.5	Calculated
A/G RATIO	1.3		0.9-2.0	Calculated

V. Snehal
DR. V. SNEHAL
 M.D (PATH)
 Consultant Pathologist

SIN No: VIS240900743

This test has been performed at Apollo Health and Lifestyle Ltd/Vizag Lab : Vizag-530017


Patient Name	: Mrs.S KIRANKUMARI	Collected	: 16/Sep/2024 09:36AM
Age/Gender	: 45 Y 4 M 9 D/F	Received	: 16/Sep/2024 12:16PM
UHID/MR No	: CVIS.0000127246	Reported	: 16/Sep/2024 01:11PM
Visit ID	: CVISOPV127869	Status	: Final Report
Ref Doctor	: Self	Sponsor Name	: ARCOFEMI HEALTHCARE LIMITED
Emp/Auth/TPA ID	: 585584		

DEPARTMENT OF BIOCHEMISTRY

ARCOFEMI - MEDIWHEEL - FULL BODY ANNUAL PLUS CHECK ADVANCED - FEMALE - 2D ECHO - PAN INDIA - FY232

Test Name	Result	Unit	Bio. Ref. Interval	Method
GAMMA GLUTAMYL TRANSPEPTIDASE (GGT) , SERUM	36.70	U/L	0-38	IFCC



DR. V. SNEHAL
M.D (PATH)
Consultant Pathologist

SIN No: VIS240900743



This test has been performed at Apollo Health and Lifestyle Ltd/Vizag Lab : Vizag-530017

Regd. Office: 1-10-60/62, Ashoka Raghupathi Chambers, 2th Floor, Begumpet, Hyderabad, Telangana - 500 016 | www.apolloh.com | Email ID: enquiry@apolloh.com, Ph: No: 040-4904 7777, Fax No: 4904 7744

GSTIN: 37AADCA0733E1Z6
Address: 50-81-1/2, Plot no. 5, Seethammapeta, Visakhapatnam, Andhra Pradesh

1860 500 7788
www.apolloclinic.com

Patient Name	: Mrs.S KIRANKUMARI	Collected	: 16/Sep/2024 09:36AM
Age/Gender	: 45 Y 4 M 9 D/F	Received	: 16/Sep/2024 04:09PM
UHID/MR No	: CVIS.0000127246	Reported	: 16/Sep/2024 05:30PM
Visit ID	: CVISOPV127869	Status	: Final Report
Ref Doctor	: Self	Sponsor Name	: ARCOFEMI HEALTHCARE LIMITED
Emp/Auth/TPA ID	: 585584		

DEPARTMENT OF CLINICAL PATHOLOGY

ARCOFEMI - MEDIWHEEL - FULL BODY ANNUAL PLUS CHECK ADVANCED - FEMALE - 2D ECHO - PAN INDIA - FY232

Test Name	Result	Unit	Bio. Ref. Interval	Method
URINE GLUCOSE(FASTING)	NEGATIVE		NEGATIVE	Dipstick

***** End Of Report *****

Result/s to Follow:

GLUCOSE (POST PRANDIAL) - URINE, THYROID PROFILE TOTAL (T3, T4, TSH), LBC PAP SMEAR, GLUCOSE, POST PRANDIAL (PP), 2 HOURS (POST MEAL)



DR. V. SNEHAL
M.D (PATH)
Consultant Pathologist

SIN No:VIS240900745

This test has been performed at Apollo Health and Lifestyle Ltd/Vizag Lab : Vizag-530017



Patient Name : Mrs.S KIRANKUMARI
Age/Gender : 45 Y 4 M 9 D/F
UHID/MR No : CVIS.0000127246
Visit ID : CVISOPV127869
Ref Doctor : Self
Emp/Auth/TPA ID : 585584

Collected : 16/Sep/2024 09:36AM
Received : 16/Sep/2024 04:09PM
Reported : 16/Sep/2024 05:30PM
Status : Final Report
Sponsor Name : ARCOFEMI HEALTHCARE LIMITED

TERMS AND CONDITIONS GOVERNING THIS REPORT

The reported results are for information and interpretation of the referring doctor or such other medical professionals, who understand reporting units, reference ranges and limitations of technologies.

Laboratories not be responsible for any interpretation whatsoever.

It is presumed that the tests performed are, on the specimen / sample being to the patient named or identified and the verifications of the particulars have been cleared out by the patient or his / her representative at the point of generation of said specimen.

The reported results are restricted to the given specimen only. Results may vary from lab to lab and from time to time for the same parameter for the same patient.

Assays are performed in accordance with standard procedures, The reported results are dependent on individual assay methods / equipment used and quality of specimen received.

This report is not valid for medico legal purposes.

V. Snehal

DR. V. SNEHAL
M.D (PATH)
Consultant Pathologist

SIN No:VIS240900745

This test has been performed at Apollo Health and Lifestyle Ltd/Vizag Lab : Vizag-530017



భారత ప్రభుత్వం
Government of India

సరిశ్చెట్టి కిరణ్ కుమారి
Srisetty Kiran Kumari
పుట్టిన తేదీ/DOB: 07/05/1979
స్వ/ FEMALE

Download Date: 27/07/2021

Issue Date: 15/07/2021

4313 7543 8989
VID : 9123 8308 4301 2207

నా ఆధార్, నా సుర్తింపు



rediffmail

Mailbox of lakshneta

Subject: Your appointment is confirmed

From: noreply@apolloclinics.info on Sat, 14 Sep 2024 15:41:29

To: lakshneta@rediffmail.com

Cc: vizag@apolloclinic.com, ramakumar.v@apolloclinic.com, syamsunder.m@apollohl.com

Apollo Health and Lifestyle Limited - Invoice



Dear Surisetty kiran kumari,
Greetings from Apollo Clinics,
Your corporate health check appointment is confirmed at **VIZAG clinic** on **2024-09-16** at **08:15-08:30**.

Payment Mode	
Corporate Name	ARCOFEMI HEALTHCARE LIMITED
Agreement Name	[ARCOFEMI MEDIWHEEL FEMALE AHC CREDIT PAN INDIA OP AGREEMENT]
Package Name	[ARCOFEMI - MEDIWHEEL - FULL BODY ANNUAL PLUS CHECK ADVANCED - FEMALE - 2D ECHO - PAN INDIA - FY2324]

"Kindly carry with you relevant documents such as HR issued authorization letter and or appointment confirmation mail and or valid government ID proof and or company ID card and or voucher as per our agreement with your company or sponsor."

Note: Video recording or taking photos inside the clinic premises or during camps is not allowed and would attract legal consequences.

Note: Also once appointment is booked, based on availability of doctors at clinics tests will happen, any pending test will happen based on doctor availability and clinics will be updating the same to customers.

Instructions to be followed for a health check:

1. Please ensure you are on complete fasting for 10-To-12-Hours prior to check.
2. During fasting time do not take any kind of alcohol, cigarettes, tobacco or any other liquids (except Water) in the morning. If any medications taken, pls inform our staff before health check.
3. Please bring all your medical prescriptions and previous health medical records with you.
4. Kindly inform our staff, if you have a history of diabetes and cardiac problems.

For Women:

1. Pregnant women or those suspecting are advised not to undergo any X-Ray test.
2. It is advisable not to undergo any health check during menstrual cycle.

For further assistance, please call us on our Help Line #: 1860 500 7788.

Clinic Address: 50-81-1/2, PLOT 5, SHEETHAMMAPETA, VISAKHAPATNAM.

Contact No: (0891) 258 5511 - 2.

P.S: Health Check-Up may take 4 - 5hrs for completion on week days & 5 - 6hrs on Saturdays, kindly plan accordingly, Doctor Consultation will be completed after all the Reports are ready.



Patient Name : Mr.SURISSETTY GANESH LAKSHMANNETAJI	Collected : 16/Sep/2024 09:30AM
Age/Gender : 49 Y 7 M 5 D/M	Received : 16/Sep/2024 12:16PM
UHID/MR No : CVIS.0000118001	Reported : 16/Sep/2024 02:10PM
Visit ID : CVISOPV127868	Status : Final Report
Ref Doctor : Self	Sponsor Name : ARCOFEMI HEALTHCARE LIMITED
Emp/Auth/TPA ID : 585586	


DEPARTMENT OF HAEMATOLOGY

ARCOFEMI - MEDIWHEEL - FULL BODY ANNUAL PLUS ABOVE 50Y MALE - 2D ECHO - PAN INDIA - FY2324

Test Name	Result	Unit	Bio. Ref. Interval	Method
HEMOGRAM , WHOLE BLOOD EDTA				
HAEMOGLOBIN	14.5	g/dL	13-17	Spectrophotometer
PCV	42.10	%	40-50	Electronic pulse & Calculation
RBC COUNT	5.1	Million/cu.mm	4.5-5.5	Electrical Impedance
MCV	83	fL	83-101	Calculated
MCH	28.4	pg	27-32	Calculated
MCHC	34.4	g/dL	31.5-34.5	Calculated
R.D.W	12.9	%	11.6-14	Calculated
TOTAL LEUCOCYTE COUNT (TLC)	7,100	cells/cu.mm	4000-10000	Electrical Impedance
DIFFERENTIAL LEUCOCYTIC COUNT (DLC)				
NEUTROPHILS	56.2	%	40-80	Electrical Impedance
LYMPHOCYTES	31.9	%	20-40	Electrical Impedance
EOSINOPHILS	5.3	%	1-6	Electrical Impedance
MONOCYTES	6.6	%	2-10	Electrical Impedance
BASOPHILS	0	%	<1-2	Electrical Impedance
ABSOLUTE LEUCOCYTE COUNT				
NEUTROPHILS	3990.2	Cells/cu.mm	2000-7000	Calculated
LYMPHOCYTES	2264.9	Cells/cu.mm	1000-3000	Calculated
EOSINOPHILS	376.3	Cells/cu.mm	20-500	Calculated
MONOCYTES	468.6	Cells/cu.mm	200-1000	Calculated
Neutrophil lymphocyte ratio (NLR)	1.76		0.78- 3.53	Calculated
PLATELET COUNT	248000	cells/cu.mm	150000-410000	Electrical impedance
ERYTHROCYTE SEDIMENTATION RATE (ESR)	15	mm at the end of 1 hour	0-15	Modified Westergren
PERIPHERAL SMEAR				

RBCs ARE NORMOCYTIC NORMOCHROMIC.

TLC , DLC WITHIN NORMAL LIMIT. NO IMMATURE CELLS ARE SEEN.
 PLATELETS ARE ADEQUATE.
 NO HEMOPARASITES SEEN



DR. V. SNEHAL
 M.D (PATH)
 Consultant Pathologist




SIN No: VIS240900737

This test has been performed at Apollo Health and Lifestyle Ltd/Vizag Lab : Vizag-530017

Patient Name : Mr.SURISSETTY GANESH LAKSHMANNETAJI	Collected : 16/Sep/2024 09:30AM
Age/Gender : 49 Y 7 M 5 D/M	Received : 16/Sep/2024 12:16PM
UHID/MR No : CVIS.0000118001	Reported : 16/Sep/2024 02:10PM
Visit ID : CVISOPV127868	Status : Final Report
Ref Doctor : Self	Sponsor Name : ARCOFEMI HEALTHCARE LIMITED
Emp/Auth/TPA ID : 585586	

DEPARTMENT OF HAEMATOLOGY

ARCOFEMI - MEDIWHEEL - FULL BODY ANNUAL PLUS ABOVE 50Y MALE - 2D ECHO - PAN INDIA - FY2324



DR. V. SNEHAL
M.D (PATH)
Consultant Pathologist



SIN No: VIS240900737

This test has been performed at Apollo Health and Lifestyle Ltd/Vizag Lab : Vizag-530017

Apollo Health and Lifestyle Limited (CIN - U85110TG2000PLC115819)

Regd. Office: 1-10-60/62, Ashoka Raghupathi Chambers, 5th Floor, Begumpet, Hyderabad, Telangana - 500 016 |
www.apollohl.com | Email ID: enquiry@apollohl.com, Ph No: 040-4904 7777, Fax No: 4904 7744

GSTIN: 37AADCA0733E1Z6

Address: 50-81-1/2, Plot no. 5, Seethampapeta,
Visakhapatnam, Andhra Pradesh

 **1860 500 7788**
www.apolloclinic.com

APOLLO CLINICS NETWORK


Telangana: Hyderabad (AS Rao Nagar | Chanda Nagar | Kondapur | Nallakunta | Nizampet | Manikonda | Uppal) | Andhra Pradesh: Vizag (Seethamma Peta) | Karnataka: Bangalore (Basavanagudi | Bellandur | Electronics City | Fraser Town | HSR Layout | Indira Nagar | JP Nagar | Kundalahalli | Koramangala | Sarjapur Road) | Mysore (VV Mohalla) | Tamilnadu: Chennai (Annanagar | Kotturpuram | Mogappair | T Nagar | Valasaravakkam | Velachery) | Maharashtra: Pune (Aundh | Nigdi Pradhikaran | Viman Nagar | Wanowrie) | Uttar Pradesh: Ghaziabad (Indrapuram) | Gujarat: Ahmedabad (Satellite) | Punjab: Amritsar (Court Road) | Haryana: Faridabad (Railway Station Road)

Patient Name : Mr.SURISSETTY GANESH LAKSHMANNETAJI	Collected : 16/Sep/2024 09:30AM
Age/Gender : 49 Y 7 M 5 D/M	Received : 16/Sep/2024 12:16PM
UHID/MR No : CVIS.0000118001	Reported : 16/Sep/2024 04:55PM
Visit ID : CVISOPV127868	Status : Final Report
Ref Doctor : Self	Sponsor Name : ARCOFEMI HEALTHCARE LIMITED
Emp/Auth/TPA ID : 585586	

DEPARTMENT OF HAEMATOLOGY

ARCOFEMI - MEDIWHEEL - FULL BODY ANNUAL PLUS ABOVE 50Y MALE - 2D ECHO - PAN INDIA - FY2324

Test Name	Result	Unit	Bio. Ref. Interval	Method
BLOOD GROUP ABO AND RH FACTOR , WHOLE BLOOD EDTA				
BLOOD GROUP TYPE	O			Forward & Reverse Grouping with Slide/Tube Aggluti
Rh TYPE	POSITIVE			Forward & Reverse Grouping with Slide/Tube Agglutination



DR. V. SNEHAL
M.D (PATH)
Consultant Pathologist



SIN No: VIS240900737

This test has been performed at Apollo Health and Lifestyle Ltd/Vizag Lab : Vizag-530017

Patient Name : Mr.SURISSETTY GANESH LAKSHMANNETAJI	Collected : 16/Sep/2024 09:30AM
Age/Gender : 49 Y 7 M 5 D/M	Received : 16/Sep/2024 12:16PM
UHID/MR No : CVIS.0000118001	Reported : 16/Sep/2024 03:33PM
Visit ID : CVISOPV127868	Status : Final Report
Ref Doctor : Self	Sponsor Name : ARCOFEMI HEALTHCARE LIMITED
Emp/Auth/TPA ID : 585586	

DEPARTMENT OF BIOCHEMISTRY

ARCOFEMI - MEDIWHEEL - FULL BODY ANNUAL PLUS ABOVE 50Y MALE - 2D ECHO - PAN INDIA - FY2324

Test Name	Result	Unit	Bio. Ref. Interval	Method
GLUCOSE, FASTING , NAF PLASMA	146	mg/dL	70-100	GOD - POD

Comment:

As per American Diabetes Guidelines, 2023

Fasting Glucose Values in mg/dL	Interpretation
70-100 mg/dL	Normal
100-125 mg/dL	Prediabetes
≥126 mg/dL	Diabetes
<70 mg/dL	Hypoglycemia

Note:

- The diagnosis of Diabetes requires a fasting plasma glucose of > or = 126 mg/dL and/or a random / 2 hr post glucose value of > or = 200 mg/dL on at least 2 occasions.
- Very high glucose levels (>450 mg/dL in adults) may result in Diabetic Ketoacidosis & is considered critical.


Test Name	Result	Unit	Bio. Ref. Interval	Method
GLUCOSE, POST PRANDIAL (PP), 2 HOURS , SODIUM FLUORIDE PLASMA (2 HR)	322	mg/dL	70-140	GOD - POD

Comment:

It is recommended that FBS and PPBS should be interpreted with respect to their Biological reference ranges and not with each other. Conditions which may lead to lower postprandial glucose levels as compared to fasting glucose levels may be due to reactive hypoglycemia, dietary meal content, duration or timing of sampling after food digestion and absorption, medications such as insulin preparations, sulfonylureas, amylin analogues, or conditions such as overproduction of insulin.

Test Name	Result	Unit	Bio. Ref. Interval	Method
HBA1C (GLYCATED HEMOGLOBIN) , WHOLE BLOOD EDTA				
HBA1C, GLYCATED HEMOGLOBIN	8	%		HPLC

Page 4 of 15



DR. V. SNEHAL
M.D (PATH)
Consultant Pathologist



SIN No: VIS240900741

This test has been performed at Apollo Health and Lifestyle Ltd/Vizag Lab : Vizag-530017

Patient Name : Mr.SURISSETTY GANESH LAKSHMANNETAJI	Collected : 16/Sep/2024 09:30AM
Age/Gender : 49 Y 7 M 5 D/M	Received : 16/Sep/2024 12:16PM
UHID/MR No : CVIS.0000118001	Reported : 16/Sep/2024 03:33PM
Visit ID : CVISOPV127868	Status : Final Report
Ref Doctor : Self	Sponsor Name : ARCOFEMI HEALTHCARE LIMITED
Emp/Auth/TPA ID : 585586	

DEPARTMENT OF BIOCHEMISTRY

ARCOFEMI - MEDIWHEEL - FULL BODY ANNUAL PLUS ABOVE 50Y MALE - 2D ECHO - PAN INDIA - FY2324

ESTIMATED AVERAGE GLUCOSE (eAG)	183	mg/dL	Calculated
---------------------------------	-----	-------	------------


Comment:

Reference Range as per American Diabetes Association (ADA) 2023 Guidelines:

REFERENCE GROUP	HbA1C %
NON DIABETIC	<5.7
PREDIABETES	5.7 – 6.4
DIABETES	≥ 6.5
DIABETICS	
EXCELLENT CONTROL	6 – 7
FAIR TO GOOD CONTROL	7 – 8
UNSATISFACTORY CONTROL	8 – 10
POOR CONTROL	>10

Note: Dietary preparation or fasting is not required.

- HbA1C is recommended by American Diabetes Association for Diagnosing Diabetes and monitoring Glycemic Control by American Diabetes Association guidelines 2023.
- Trends in HbA1C values is a better indicator of Glycemic control than a single test.
- Low HbA1C in Non-Diabetic patients are associated with Anemia (Iron Deficiency/Hemolytic), Liver Disorders, Chronic Kidney Disease. Clinical Correlation is advised in interpretation of low Values.
- Falsely low HbA1c (below 4%) may be observed in patients with clinical conditions that shorten erythrocyte life span or decrease mean erythrocyte age. HbA1c may not accurately reflect glycemic control when clinical conditions that affect erythrocyte survival are present.
- In cases of Interference of Hemoglobin variants in HbA1C, alternative methods (Fructosamine) estimation is recommended for Glycemic Control
 - A: HbF >25%
 - B: Homozygous Hemoglobinopathy.
 (Hb Electrophoresis is recommended method for detection of Hemoglobinopathy)



DR. V. SNEHAL
M.D (PATH)
Consultant Pathologist



SIN No: VIS240900741

This test has been performed at Apollo Health and Lifestyle Ltd/Vizag Lab : Vizag-530017

Patient Name : Mr.SURISSETTY GANESH LAKSHMANNETAJI	Collected : 16/Sep/2024 09:30AM
Age/Gender : 49 Y 7 M 5 D/M	Received : 16/Sep/2024 12:16PM
UHID/MR No : CVIS.0000118001	Reported : 16/Sep/2024 04:22PM
Visit ID : CVISOPV127868	Status : Final Report
Ref Doctor : Self	Sponsor Name : ARCOFEMI HEALTHCARE LIMITED
Emp/Auth/TPA ID : 585586	

DEPARTMENT OF BIOCHEMISTRY

ARCOFEMI - MEDIWHEEL - FULL BODY ANNUAL PLUS ABOVE 50Y MALE - 2D ECHO - PAN INDIA - FY2324

Test Name	Result	Unit	Bio. Ref. Interval	Method
LIPID PROFILE , SERUM				
TOTAL CHOLESTEROL	139	mg/dL	0-200	CHOD-PAP
TRIGLYCERIDES	82	mg/dL	0-149	Enzymatic
HDL CHOLESTEROL	40	mg/dL	>40	CHE/CHO/POD
NON-HDL CHOLESTEROL	99	mg/dL	<130	Calculated
LDL CHOLESTEROL	82.22	mg/dL	<100	Calculated
VLDL CHOLESTEROL	16.48	mg/dL	<30	Calculated
CHOL / HDL RATIO	3.47		0-4.97	Calculated
ATHEROGENIC INDEX (AIP)	0.10		<0.11	Calculated


Comment:

Reference Interval as per National Cholesterol Education Program (NCEP) Adult Treatment Panel III Report.

	Desirable	Borderline High	High	Very High
TOTAL CHOLESTEROL	< 200	200 - 239	≥ 240	
TRIGLYCERIDES	<150	150 - 199	200 - 499	≥ 500
LDL	Optimal < 100 Near Optimal 100-129	130 - 159	160 - 189	≥ 190
HDL	≥ 60			
NON-HDL CHOLESTEROL	Optimal <130; Above Optimal 130-159	160-189	190-219	>220

Measurements in the same patient can show physiological and analytical variations.

NCEP ATP III identifies non-HDL cholesterol as a secondary target of therapy in persons with high triglycerides.



DR. V. SNEHAL
M.D (PATH)
Consultant Pathologist



SIN No: VIS240900739

This test has been performed at Apollo Health and Lifestyle Ltd/Vizag Lab : Vizag-530017

Patient Name : Mr.SURISSETTY GANESH LAKSHMANNETAJI	Collected : 16/Sep/2024 09:30AM
Age/Gender : 49 Y 7 M 5 D/M	Received : 16/Sep/2024 12:16PM
UHID/MR No : CVIS.0000118001	Reported : 16/Sep/2024 04:22PM
Visit ID : CVISOPV127868	Status : Final Report
Ref Doctor : Self	Sponsor Name : ARCOFEMI HEALTHCARE LIMITED
Emp/Auth/TPA ID : 585586	

DEPARTMENT OF BIOCHEMISTRY

ARCOFEMI - MEDIWHEEL - FULL BODY ANNUAL PLUS ABOVE 50Y MALE - 2D ECHO - PAN INDIA - FY2324

Test Name	Result	Unit	Bio. Ref. Interval	Method
LIVER FUNCTION TEST (LFT) , SERUM				
BILIRUBIN, TOTAL	0.65	mg/dL	0.10-1.20	Diazotized 2,4? Dichloroaniline
BILIRUBIN CONJUGATED (DIRECT)	0.21	mg/dL	0.0-0.20	Diazotized 2,4? Dichloroaniline
BILIRUBIN (INDIRECT)	0.44	mg/dL	0.0-1.1	Dual Wavelength
ALANINE AMINOTRANSFERASE (ALT/SGPT)	27	U/L	0-45	IFCC Modified method without PLP
ASPARTATE AMINOTRANSFERASE (AST/SGOT)	25.0	U/L	0-31	IFCC
AST (SGOT) / ALT (SGPT) RATIO (DE RITIS)	0.9		<1.15	Calculated
ALKALINE PHOSPHATASE	80.00	U/L	38-126	p-nitrophenyl phosphate
PROTEIN, TOTAL	7.29	g/dL	6.4-8.3	Biuret METHOD
ALBUMIN	4.41	g/dL	3.5-5.2	Bromocresol Green
GLOBULIN	2.88	g/dL	2.0-3.5	Calculated
A/G RATIO	1.53		0.9-2.0	Calculated

Comment:

LFT results reflect different aspects of the health of the liver, i.e., hepatocyte integrity (AST & ALT), synthesis and secretion of bile (Bilirubin, ALP), cholestasis (ALP, GGT), protein synthesis (Albumin) Common patterns seen:

1. Hepatocellular Injury:

*AST – Elevated levels can be seen. However, it is not specific to liver and can be raised in cardiac and skeletal injuries. *ALT – Elevated levels indicate hepatocellular damage. It is considered to be most specific lab test for hepatocellular injury. Values also correlate well with increasing BMI. Disproportionate increase in AST, ALT compared with ALP. AST: ALT (ratio) – In case of hepatocellular injury AST: ALT > 1 In Alcoholic Liver Disease AST: ALT usually >2. This ratio is also seen to be increased in NAFLD, Wilson's diseases, Cirrhosis, but the increase is usually not >2.


2. Cholestatic Pattern:

*ALP – Disproportionate increase in ALP compared with AST, ALT. ALP elevation also seen in pregnancy, impacted by age and sex. *Bilirubin elevated- predominantly direct, To establish the hepatic origin correlation with elevated GGT helps.

3. Synthetic function impairment:

*Albumin- Liver disease reduces albumin levels, Correlation with PT (Prothrombin Time) helps.

Page 7 of 15



DR. V. SNEHAL
M.D (PATH)
Consultant Pathologist



SIN No: VIS240900739

This test has been performed at Apollo Health and Lifestyle Ltd/Vizag Lab : Vizag-530017


Patient Name : Mr.SURISSETTY GANESH LAKSHMANNETAJI
Age/Gender : 49 Y 7 M 5 D/M
UHID/MR No : CVIS.0000118001
Visit ID : CVISOPV127868
Ref Doctor : Self
Emp/Auth/TPA ID : 585586

Collected : 16/Sep/2024 09:30AM
Received : 16/Sep/2024 12:16PM
Reported : 16/Sep/2024 04:22PM
Status : Final Report
Sponsor Name : ARCOFEMI HEALTHCARE LIMITED

DEPARTMENT OF BIOCHEMISTRY

ARCOFEMI - MEDIWHEEL - FULL BODY ANNUAL PLUS ABOVE 50Y MALE - 2D ECHO - PAN INDIA - FY2324

4. Associated tests for assessment of liver fibrosis - Fibrosis-4 and APRI Index.



DR. V. SNEHAL
M.D (PATH)
Consultant Pathologist



SIN No: VIS240900739


This test has been performed at Apollo Health and Lifestyle Ltd/Vizag Lab : Vizag-530017

Patient Name : Mr.SURISSETTY GANESH LAKSHMANNETAJI	Collected : 16/Sep/2024 09:30AM
Age/Gender : 49 Y 7 M 5 D/M	Received : 16/Sep/2024 12:16PM
UHID/MR No : CVIS.0000118001	Reported : 16/Sep/2024 04:22PM
Visit ID : CVISOPV127868	Status : Final Report
Ref Doctor : Self	Sponsor Name : ARCOFEMI HEALTHCARE LIMITED
Emp/Auth/TPA ID : 585586	

DEPARTMENT OF BIOCHEMISTRY

ARCOFEMI - MEDIWHEEL - FULL BODY ANNUAL PLUS ABOVE 50Y MALE - 2D ECHO - PAN INDIA - FY2324

Test Name	Result	Unit	Bio. Ref. Interval	Method
RENAL PROFILE/KIDNEY FUNCTION TEST (RFT/KFT) , SERUM				
CREATININE	0.87	mg/dL	0.7-1.2	Enzymatic
UREA	12.90	mg/dL	19-44	Urease with GLDH
BLOOD UREA NITROGEN	6.0	mg/dL	8.0 - 23.0	Calculated
URIC ACID	6.51	mg/dL	3.5-7.2	URICASE/PEROXIDASE
CALCIUM	9.23	mg/dL	8.6-10.3	Arsenazo-III
PHOSPHORUS, INORGANIC	4.60	mg/dL	2.5-4.5	PMA Phenol
SODIUM	136	mmol/L	135-145	Direct ISE
POTASSIUM	3.9	mmol/L	3.5-5.1	Direct ISE
CHLORIDE	100	mmol/L	98 - 107	Direct ISE
PROTEIN, TOTAL	7.29	g/dL	6.4-8.3	Biuret METHOD
ALBUMIN	4.41	g/dL	3.5-5.2	Bromocresol Green
GLOBULIN	2.88	g/dL	2.0-3.5	Calculated
A/G RATIO	1.53		0.9-2.0	Calculated



DR. V. SNEHAL
M.D (PATH)
Consultant Pathologist



SIN No: VIS240900739

This test has been performed at Apollo Health and Lifestyle Ltd/Vizag Lab : Vizag-530017

Apollo Health and Lifestyle Limited (CIN - U85110TG2000PLC115819)

Regd. Office: 1-10-60/62, Ashoka Raghupathi Chambers, 5th Floor, Begumpet, Hyderabad, Telangana - 500 016 | www.apollohl.com | Email ID: enquiry@apollohl.com, Ph No: 040-4904 7777, Fax No: 4904 7744

GSTIN: 37AADCA0733E1Z6

Address: 50-81-1/2, Plot no. 5, Seethammapeta, Visakhapatnam, Andhra Pradesh

 **1860 500 7788**
www.apolloclinic.com

APOLLO CLINICS NETWORK


Telangana: Hyderabad (AS Rao Nagar | Chanda Nagar | Kondapur | Nallakunta | Nizampet | Manikonda | Uppal) | Andhra Pradesh: Vizag (Seethamma Peta) | Karnataka: Bangalore (Basavanagudi | Bellandur | Electronics City | Fraser Town | HSR Layout | Indira Nagar | JP Nagar | Kundalahalli | Koramangala | Sarjapur Road) | Mysore (VV Mohalla) | Tamilnadu: Chennai (Annanagar | Kotturpuram | Mogappair | T Nagar | Valasaravakkam | Velachery) | Maharashtra: Pune (Aundh | Nigdi Pradhikaran | Viman Nagar | Wanowrie) | Uttar Pradesh: Ghaziabad (Indrapuram) | Gujarat: Ahmedabad (Satellite) | Punjab: Amritsar (Court Road) | Haryana: Faridabad (Railway Station Road)

Patient Name : Mr.SURISSETTY GANESH LAKSHMANNETAJI	Collected : 16/Sep/2024 09:30AM
Age/Gender : 49 Y 7 M 5 D/M	Received : 16/Sep/2024 12:16PM
UHID/MR No : CVIS.0000118001	Reported : 16/Sep/2024 04:22PM
Visit ID : CVISOPV127868	Status : Final Report
Ref Doctor : Self	Sponsor Name : ARCOFEMI HEALTHCARE LIMITED
Emp/Auth/TPA ID : 585586	

DEPARTMENT OF BIOCHEMISTRY

ARCOFEMI - MEDIWHEEL - FULL BODY ANNUAL PLUS ABOVE 50Y MALE - 2D ECHO - PAN INDIA - FY2324

Test Name	Result	Unit	Bio. Ref. Interval	Method
GAMMA GLUTAMYL TRANSPEPTIDASE (GGT) , SERUM	56.20	U/L	0-55	IFCC



DR. V. SNEHAL
M.D (PATH)
Consultant Pathologist



SIN No: VIS240900739

This test has been performed at Apollo Health and Lifestyle Ltd/Vizag Lab : Vizag-530017

Patient Name : Mr.SURISSETTY GANESH LAKSHMANNETAJI
 Age/Gender : 49 Y 7 M 5 D/M
 UHID/MR No : CVIS.0000118001
 Visit ID : CVISOPV127868
 Ref Doctor : Self
 Emp/Auth/TPA ID : 585586

Collected : 16/Sep/2024 09:30AM
 Received : 19/Sep/2024 08:38AM
 Reported : 19/Sep/2024 01:10PM
 Status : Final Report
 Sponsor Name : ARCOFEMI HEALTHCARE LIMITED

DEPARTMENT OF IMMUNOLOGY

ARCOFEMI - MEDIWHEEL - FULL BODY ANNUAL PLUS ABOVE 50Y MALE - 2D ECHO - PAN INDIA - FY2324

Test Name	Result	Unit	Bio. Ref. Interval	Method
THYROID PROFILE TOTAL (T3, T4, TSH) , SERUM				
TRI-iodothyronine (T3, TOTAL)	1.09	ng/mL	0.87-1.78	CLIA
THYROXINE (T4, TOTAL)	11.11	µg/dL	5.48-14.28	CLIA
THYROID STIMULATING HORMONE (TSH)	0.977	µIU/mL	0.38-5.33	CLIA

Comment:

For pregnant females	Bio Ref Range for TSH in uIU/ml (As per American Thyroid Association)
First trimester	0.1 - 2.5
Second trimester	0.2 – 3.0
Third trimester	0.3 – 3.0

- TSH is a glycoprotein hormone secreted by the anterior pituitary. TSH activates production of T3 (Triiodothyronine) and its prohormone T4 (Thyroxine). Increased blood level of T3 and T4 inhibit production of TSH.
- TSH is elevated in primary hypothyroidism and will be low in primary hyperthyroidism. Elevated or low TSH in the context of normal free thyroxine is often referred to as sub-clinical hypo- or hyperthyroidism respectively.
- Both T4 & T3 provides limited clinical information as both are highly bound to proteins in circulation and reflects mostly inactive hormone. Only a very small fraction of circulating hormone is free and biologically active.
- Significant variations in TSH can occur with circadian rhythm, hormonal status, stress, sleep deprivation, medication & circulating antibodies.

TSH	T3	T4	FT4	Conditions
High	Low	Low	Low	Primary Hypothyroidism, Post Thyroidectomy, Chronic Autoimmune Thyroiditis
High	N	N	N	Subclinical Hypothyroidism, Autoimmune Thyroiditis, Insufficient Hormone Replacement Therapy.
N/Low	Low	Low	Low	Secondary and Tertiary Hypothyroidism
Low	High	High	High	Primary Hyperthyroidism, Goitre, Thyroiditis, Drug effects, Early Pregnancy
Low	N	N	N	Subclinical Hyperthyroidism
Low	Low	Low	Low	Central Hypothyroidism, Treatment with Hyperthyroidism
Low	N	High	High	Thyroiditis, Interfering Antibodies
N/Low	High	N	N	T3 Thyrotoxicosis, Non thyroidal causes

Maruthi
 Dr.E.Maruthi Prasad
 PhD (Biochemistry)
 Apollo Consultant biochemist

Sujana
 Dr.Matta Sujana Reddy
 M.B.B.S.,M.D(Biochemistry)
 Consultant Biochemist



Patient Name : Mr.SURISSETTY GANESH LAKSHMANNETAJI
 Age/Gender : 49 Y 7 M 5 D/M
 UHID/MR No : CVIS.0000118001
 Visit ID : CVISOPV127868
 Ref Doctor : Self
 Emp/Auth/TPA ID : 585586

Collected : 16/Sep/2024 09:30AM
 Received : 19/Sep/2024 08:38AM
 Reported : 19/Sep/2024 01:10PM
 Status : Final Report
 Sponsor Name : ARCOFEMI HEALTHCARE LIMITED

DEPARTMENT OF IMMUNOLOGY

ARCOFEMI - MEDIWHEEL - FULL BODY ANNUAL PLUS ABOVE 50Y MALE - 2D ECHO - PAN INDIA - FY2324

High	High	High	High	Pituitary Adenoma; TSHoma/Thyrotropinoma
------	------	------	------	--

Maruthi...
Dr.E.Maruthi Prasad
 PhD (Biochemistry)

Sujana...
Dr.Matta Sujana Reddy
 M.B.B.S.,M.D(Biochemistry)
 Consultant Biochemist



Apo Consultant biochemist 110TG2000PLC115819
 Regd. Office: 1-10-60/62, Ashoka Raghupathi Chambers, 5th Floor, Begumpet, Hyderabad, Telangana - 500 016 |
 www.apolloclinic.com, Email: info@apollohl.com, Ph No: 040-4904 7777, Fax No: 4904 7744

GSTIN: 37AADCA0733E1Z6
 Address: 50-81-1/2, Plot no. 5, Seethammapeta,
 Visakhapatnam, Andhra Pradesh

 **1860 500 7788**
www.apolloclinic.com

This test has been performed at Apollo Health & Lifestyle Ltd, Global Reference Laboratory, Hyderabad
Telangana: Hyderabad (AS Rao Nagar | Chanda Nagar | Kondapur | Nallakunta | Nizampet | Manikonda | Uppal) **Andhra Pradesh:** Vizag (Seethamma Peta) **Karnataka:** Bangalore (Basavanagudi | Bellandur | Electronics City | Fraser Town | HSR Layout | Indira Nagar | JP Nagar | Kundalahalli | Koramangala | Sarjapur Road) **Mysore** (VV Mohalla) **Tamilnadu:** Chennai (Annanagar | Kotturpuram | Mogappair | T Nagar | Valasaravakkam | Velachery) **Maharashtra:** Pune (Aundh | Nigdi Pradhikaran | Viman Nagar | Wanowrie)
Uttar Pradesh: Ghaziabad (Indrapuram) **Gujarat:** Ahmedabad (Satellite) **Punjab:** Amritsar (Court Road) **Haryana:** Faridabad (Railway Station Road)

Patient Name : Mr.SURISSETTY GANESH LAKSHMANNETAJI
 Age/Gender : 49 Y 7 M 5 D/M
 UHID/MR No : CVIS.0000118001
 Visit ID : CVISOPV127868
 Ref Doctor : Self
 Emp/Auth/TPA ID : 585586

Collected : 16/Sep/2024 09:30AM
 Received : 19/Sep/2024 08:38AM
 Reported : 19/Sep/2024 09:47AM
 Status : Final Report
 Sponsor Name : ARCOFEMI HEALTHCARE LIMITED

DEPARTMENT OF IMMUNOLOGY

ARCOFEMI - MEDIWHEEL - FULL BODY ANNUAL PLUS ABOVE 50Y MALE - 2D ECHO - PAN INDIA - FY2324

Test Name	Result	Unit	Bio. Ref. Interval	Method
TOTAL PROSTATIC SPECIFIC ANTIGEN (tPSA) , SERUM	0.400	ng/mL	0-4	CLIA



Dr. Matta Sujana Reddy
M.B.B.S., M.D (Biochemistry)
 Consultant Biochemist



Patient Name : Mr.SURISSETTY GANESH LAKSHMANNETAJI	Collected : 16/Sep/2024 09:30AM
Age/Gender : 49 Y 7 M 5 D/M	Received : 16/Sep/2024 04:09PM
UHID/MR No : CVIS.0000118001	Reported : 16/Sep/2024 05:29PM
Visit ID : CVISOPV127868	Status : Final Report
Ref Doctor : Self	Sponsor Name : ARCOFEMI HEALTHCARE LIMITED
Emp/Auth/TPA ID : 585586	

DEPARTMENT OF CLINICAL PATHOLOGY


ARCOFEMI - MEDIWHEEL - FULL BODY ANNUAL PLUS ABOVE 50Y MALE - 2D ECHO - PAN INDIA - FY2324

Test Name	Result	Unit	Bio. Ref. Interval	Method
COMPLETE URINE EXAMINATION (CUE) , URINE				
PHYSICAL EXAMINATION				
COLOUR	PALE YELLOW		PALE YELLOW	Visual
TRANSPARENCY	CLEAR		CLEAR	Physical Measurement
pH	6.5		5-7.5	Double Indicator
SP. GRAVITY	1.020		1.002-1.030	Bromothymol Blue
BIOCHEMICAL EXAMINATION				
URINE PROTEIN	NEGATIVE		NEGATIVE	Protein Error Of Indicator
GLUCOSE	POSITIVE (+)		NEGATIVE	Glucose Oxidase
URINE BILIRUBIN	NEGATIVE		NEGATIVE	Azo Coupling Reaction
URINE KETONES (RANDOM)	NEGATIVE		NEGATIVE	Sodium Nitro Prusside
UROBILINOGEN	NORMAL		NORMAL	Modified Ehrlich Reaction
NITRITE	NEGATIVE		NEGATIVE	Diazotization
LEUCOCYTE ESTERASE	NEGATIVE		NEGATIVE	Leucocyte Esterase
CENTRIFUGED SEDIMENT WET MOUNT AND MICROSCOPY				
PUS CELLS	2-4	/hpf	0-5	Microscopy
EPITHELIAL CELLS	1-2	/hpf	<10	Microscopy
RBC	0	/hpf	0-2	Microscopy
CASTS	NIL		0-2 Hyaline Cast	Microscopy
CRYSTALS	ABSENT		ABSENT	Microscopy

Comment:

All urine samples are checked for adequacy and suitability before examination. All abnormal chemical examination are rechecked and verified by manual methods.

Microscopy findings are reported as an average of 10 high power fields.



DR. V. SNEHAL
M.D (PATH)
Consultant Pathologist



SIN No: VIS240900736

This test has been performed at Apollo Health and Lifestyle Ltd/Vizag Lab : Vizag-530017

Patient Name : Mr.SURISSETTY GANESH LAKSHMANNETAJI	Collected : 16/Sep/2024 09:30AM
Age/Gender : 49 Y 7 M 5 D/M	Received : 16/Sep/2024 04:09PM
UHID/MR No : CVIS.0000118001	Reported : 16/Sep/2024 05:30PM
Visit ID : CVISOPV127868	Status : Final Report
Ref Doctor : Self	Sponsor Name : ARCOFEMI HEALTHCARE LIMITED
Emp/Auth/TPA ID : 585586	


DEPARTMENT OF CLINICAL PATHOLOGY

ARCOFEMI - MEDIWHEEL - FULL BODY ANNUAL PLUS ABOVE 50Y MALE - 2D ECHO - PAN INDIA - FY2324

Test Name	Result	Unit	Bio. Ref. Interval	Method
URINE GLUCOSE(POST PRANDIAL)	POSITIVE (++)		NEGATIVE	Dipstick

Test Name	Result	Unit	Bio. Ref. Interval	Method
URINE GLUCOSE(FASTING)	POSITIVE (+)		NEGATIVE	Dipstick

*** End Of Report ***



DR. V. SNEHAL
M.D (PATH)
Consultant Pathologist



SIN No: VIS240900738

This test has been performed at Apollo Health and Lifestyle Ltd/Vizag Lab : Vizag-530017

Patient Name : Mr.SURISSETTY GANESH LAKSHMANNETAJI
Age/Gender : 49 Y 7 M 5 D/M
UHID/MR No : CVIS.0000118001
Visit ID : CVISOPV127868
Ref Doctor : Self
Emp/Auth/TPA ID : 585586

Collected : 16/Sep/2024 09:30AM
Received : 16/Sep/2024 04:09PM
Reported : 16/Sep/2024 05:30PM
Status : Final Report
Sponsor Name : ARCOFEMI HEALTHCARE LIMITED

TERMS AND CONDITIONS GOVERNING THIS REPORT

The reported results are for information and interpretation of the referring doctor or such other medical professionals, who understand reporting units, reference ranges and limitations of technologies.


Laboratories not be responsible for any interpretation whatsoever.

It is presumed that the tests performed are, on the specimen / sample being to the patient named or identified and the verifications of the particulars have been cleared out by the patient or his / her representative at the point of generation of said specimen.

The reported results are restricted to the given specimen only. Results may vary from lab to lab and from time to time for the same parameter for the same patient.

Assays are performed in accordance with standard procedures, The reported results are dependent on individual assay methods / equipment used and quality of specimen received.

This report is not valid for medico legal purposes.


DR. V. SNEHAL
M.D (PATH)
Consultant Pathologist



SIN No:VIS240900738

This test has been performed at Apollo Health and Lifestyle Ltd/Vizag Lab : Vizag-530017

Patient Name	: Mr. SURISSETTY GANESH LAKSHMANNETAJI	Age	: 49Yrs 7Mths 6Days
UHID	: CVIS.0000118001	OP Visit No.	: CVISOPV127868
Printed On	: 16-09-2024 10:21 AM	Advised/Pres Doctor	: --
Department	: Radiology	Qualification	: --
Referred By	: Self	Registration No.	: --
Employer Id	: 585586		

DEPARTMENT OF RADIOLOGY

ULTRASOUND WHOLE ABDOMEN

Liver 15 cm. appears normal in size and echotexture . No focal lesion is seen. PV and CBD normal. No dilatation of the intrahepatic biliary radicals.

Gall bladder is distended normal. **Few calculi noted in the lumen of gallbladder the largest measuring 1.8 cm.** Wall thickness appears normal.

Spleen 8 cm. appears normal. No focal lesion seen. Splenic vein is normal.

Pancreas appears normal in echo pattern. No focal/mass lesion/calcification.No evidence of per pancreatic free fluid or collection. Pancreatic duct appears normal.

Both the kidneys appear normal in size, shape and echo pattern. Cortical thickness and CM differentiation are maintained. No calculus / hydronephrosis seen on either side.
Right kidney measures : 9.6 x 4.1 cm , Left kidney measures : 9.7 x 4.6 cm .

Urinary Bladder is well distended and appears normal. No evidence of any wall thickening or abnormality. No evidence of any intrinsic or extrinsic bladder abnormality detected.

Prostate is normal in size and echo texture. No evidence of necrosis/calcification seen. Prostate Volume-18 cc.

IMPRESSION:-

***CHOLELITHIASIS.**

Suggest – clinical correlation.

(The sonography findings should always be considered in correlation with the clinical and other investigation finding where applicable.) It is only a professional opinion, Not valid for medico legal purpose.

---End Of The Report---



DR. RAYAVARAPU SUKUMAR
MBBS MD Radiology
61296
Radiology

Patient Name : Mr. SURISSETTY GANESH LAKSHMANNETAJI Age : 49Yrs 7Mths 6Days
UHID : CVIS.0000118001 OP Visit No. : CVISOPV127868
Printed On : 16-09-2024 10:56 AM Advised/Pres Doctor : --
Department : Cardiology Qualification : --
Referred By : Self Registration No. : --
Employer Id : 585586

DEPARTMENT OF CARDIOLOGY

Ao (ed) 4.0 CM
LA (es) 3.0 CM
LVID (ed) 4.2 CM
LVID (es) 2.8 CM
IVS (Ed) 1.1 CM
LVPW (Ed) 1.1CM
EF 60 .00%
%FD 31.00%
MITRAL VALVE : NORMAL
AML NORMAL
PML NORMAL
AORTIC VALVE NORMAL
TRICUSPID VALVE NORMAL
RIGHT VENTRICLE NORMAL
INTER ATRIAL SEPTUM INTACT
INTER VENTRICULAR SEPTUM INTACT
AORTA NORMAL
RIGHT ATRIUM NORMAL
LEFT ATRIUM NORMAL
Pulmonary Valve NORMAL
PERICARDIUM NORMAL

LEFT VENTRICLE:

NO REGIONAL WALL MOTION ABNORMALITY

NORMAL LEFT VENTRICULAR SYSTOLIC FUNCTION

COLOUR AND DOPPLER STUDIES:

PF:1.0 m/sec.

MF: E > A

AF:0.9 m/sec.

IMPRESSION :

NORMAL CARDIAC SIZE.

NO RWMA.

NORMAL LV SYSTOLIC FUNCTION.

NO PERICARDIAL EFFUSION.

LVEF:60%

---End Of The Report---



DR. SHASHANKA CHUNDURI

DM Cardiology

005049

Cardiology

Patient Name	: Mr. SURISSETTY GANESH LAKSHMANNETAJI	Age	: 49Yrs 7Mths 6Days
UHID	: CVIS.0000118001	OP Visit No.	: CVISOPV127868
Printed On	: 16-09-2024 10:35 AM	Advised/Pres Doctor	: --
Department	: Radiology	Qualification	: --
Referred By	: Self	Registration No.	: --
Employer Id	: 585586		

DEPARTMENT OF RADIOLOGY

X-RAY CHEST PA VIEW

Both lung fields and hila are normal .

No obvious active pleuro-parenchymal lesion seen .

Both costophrenic and cardiophrenic angles are clear .

Both diaphragms are normal in position and contour .

Thoracic wall and soft tissues appear normal.

CONCLUSION :

No obvious abnormality seen

For clinical correlation.

---End Of The Report---



DR. KARROTU SUDHA
MD RADIOLOGY
56009
Radiology

Patient Name	: Mr. SURISSETTY GANESH LAKSHMANNETAJI	Age	: 49Yrs 7Mths 6Days
UHID	: CVIS.0000118001	OP Visit No.	: CVISOPV127868
Printed On	: 16-09-2024 09:03 AM	Advised/Pres Doctor	: --
Department	: Cardiology	Qualification	: --
Referred By	: Self	Registration No.	: --
Employer Id	: 585586		

DEPARTMENT OF CARDIOLOGY

Observation :-

1. Sinus Rhythm.
2. Heart rate is 62 beats per minutes.
3. No pathological Q wave or ST-T changes seen.
4. Normal P,QRS,T waves and axis.
5. No evidence of chamber, hypertrophy or enlargement seen.

Impression:

NORMAL RESTING ECG.

---End Of The Report---



DR. APPALA NAIDU L S
MBBS, PGDCC
46929
Cardiology

CERTIFICATE OF MEDICAL FITNESS

This is to certify that I have conducted the clinical examination

of S. G. Lakshmanraj on 16/09/2024

After reviewing the medical history and on clinical examination it has been found that he/she is

	Tick
<ul style="list-style-type: none"> • Medically Fit 	<input type="checkbox"/>
<ul style="list-style-type: none"> • Fit with restrictions/recommendations <p>Though following restrictions have been revealed, in my opinion, these are not impediments to the job.</p> <p>1..... ✓</p> <p>2..... ✓</p> <p>3..... ✓</p> <p>However the employee should follow the advice/medication that has been communicated to him/her.</p> <p>Review after _____</p>	<input type="checkbox"/>
<ul style="list-style-type: none"> • Currently Unfit. Review after <u>1 week, FBBS, Vit D3, MRA</u> recommended • Unfit 	<input type="checkbox"/>

Dr. Dr. G. Indira Jayashree
 Medical Officer Reg. No. 63148
 Apollo Family Physician
 Apollo Clinic, Seethammampet, Vizag

This certificate is not meant for medico-legal purposes

AREOFEMI MEDIWHEEL MALE AHC

NAME : SGL NETATI
AGE : 49 years.

GENDER : male
DATE : 16/09/2024

OPHTHALMOLOGY SCREENING REPORT

VISION : 6/12 6/12

DISTANCE : SV $\left\langle \begin{array}{l} +1.00 \text{ D} \\ +1.00 \text{ D} \end{array} \right.$

NEAR VISION : Add $\langle +1.75 \text{ D}$

COLOUR VISION : Normal

ANT. SEGMENT :

CONJUNCTIVA : Normal

CORNEA : Normal

PUPIL : Normal

FUNDUS : Normal

IMPRESSION : Normal



Signature
SIGNATURE

Patient Name	: Mr. SURISSETTY GANESH LAKSHMANNETAJI	Age	: 49Yrs 7Mths 5Days
UHID	: CVIS.0000118001	OP Visit No.	: CVISOPVI27868
Printed On	: 16-09-2024 04:26 PM	Advised/Pres Doctor	: --
Department	: Cardiology	Qualification	: --
Referred By	: Self	Registration No.	: --
Employer Id	: 585586		

DEPARTMENT OF CARDIOLOGY

Ao (ed)	4.0 CM
LA (es)	3.0 CM
LVID (ed)	4.2 CM
LVID (es)	2.8 CM
IVS (Ed)	1.1 CM
LVPW (Ed)	1.1CM
EF	60.00%
%FD	31.00%
MITRAL VALVE :	NORMAL
AML	NORMAL
PML	NORMAL
AORTIC VALVE	NORMAL
TRICUSPID VALVE	NORMAL
RIGHT VENTRICLE	NORMAL
INTER ATRIAL SEPTUM	INTACT
INTER VENTRICULAR SEPTUM	INTACT
AORTA	NORMAL
RIGHT ATRIUM	NORMAL
LEFT ATRIUM	NORMAL
Pulmonary Valve	NORMAL
PERICARDIUM	NORMAL
LEFT VENTRICLE:	



NO REGIONAL WALL MOTION ABNORMALITY

NORMAL LEFT VENTRICULAR SYSTOLIC FUNCTION

COLOUR AND DOPPLER STUDIES:

PF:1.0 m/sec.
MF: E > A
AF:0.9 m/sec.

IMPRESSION :

NORMAL CARDIAC SIZE.

NO RWMA.

NORMAL LV SYSTOLIC FUNCTION.

NO PERICARDIAL EFFUSION.

LVEF:60%

---End Of The Report---



DR. SHASHANKA CHUNDURI

DM Cardiology

005049

Cardiology



Patient Name	: Mr. SURISETTY GANESH LAKSHMANNETAJI	Age	: 49Yrs 7Mths 5Days
UHID	: CVIS.0000118001	OP Visit No.	: CVISOPV127868
Printed On	: 16-09-2024 04:05 PM	Advised/Pres Doctor	: --
Department	: Radiology	Qualification	: --
Referred By	: Self	Registration No.	: --
Employee Id	: 585586		

DEPARTMENT OF RADIOLOGY

X-RAY CHEST PA VIEW

Both lung fields and hila are normal .

No obvious active pleuro-parenchymal lesion seen .

Both costophrenic and cardiophrenic angles are clear .

Both diaphragms are normal in position and contour .

Thoracic wall and soft tissues appear normal.

CONCLUSION :

No obvious abnormality seen

For clinical correlation.

---End Of The Report---



DR. KARROTU SUDHA
MD RADIOLOGY
56009
Radiology

Patient Name	: Mr. SURISSETTY GANESH LAKSHMANNETAJI	Age	: 49Yrs 7Mths 5Days
UHID	: CVIS.0000118001	OP Visit No.	: CVISOPV127868
Printed On	: 16-09-2024 03:51 PM	Advised/Pres Doctor	: --
Department	: Radiology	Qualification	: --
Referred By	: Self	Registration No.	: --
Employee Id	: 585586		

DEPARTMENT OF RADIOLOGY

ULTRASOUND WHOLE ABDOMEN

Liver 15 cm. appears normal in size and echotexture . No focal lesion is seen. PV and CBD normal. No dilatation of the intrahepatic biliary radicals.

Gall bladder is distended normal. Few calculi noted in the lumen of gallbladder the largest measuring 1.8 cm. Wall thickness appears normal.

Spleen 8 cm. appears normal. No focal lesion seen. Splenic vein is normal.

Pancreas appears normal in echo pattern. No focal/mass lesion/calcification.No evidence of per pancreatic free fluid or collection. Pancreatic duct appears normal.

Both the kidneys appear normal in size, shape and echo pattern. Cortical thickness and CM differentiation are maintained. No calculus / hydronephrosis seen on either side.

Right kidney measures : 9.6 x 4.1 cm , **Left kidney** measures : 9.7 x 4.6 cm .

Urinary Bladder is well distended and appears normal. No evidence of any wall thickening or abnormality. No evidence of any intrinsic or extrinsic bladder abnormality detected.

Prostate is normal in size and echo texture. No evidence of necrosis/calcification seen. Prostate Volume-18 cc.

IMPRESSION:-

***CHOLELITHIASIS.**

Suggest – clinical correlation.

(The sonography findings should always be considered in correlation with the clinical and other investigation finding where applicable.) It is only a professional opinion, Not valid for medico legal purpose.

---End Of The Report---



DR. RAYAVARAPU SUKUMAR
MBBS MD Radiology
61296
Radiology

Patient: Mr. SURISETTY GANESH
LAKSHMANNETAJI

Age/Gender: 49Y | Male

UHID: CVIS.0000118001

Appt ID: CVISAPT868

Consult Date: 16 Sep 2024

Order Bill ID: CVIS-OCR-69404

Visit Display ID: CVISOPV127868

VITALS

Weight : 85Kgs

Pulse : 62 BPM

BP : 124 / 64 MmHg

Temperature : 98.6 °F

Height : 165Cms

Spo2 : 99%

Respiratory Rate : 18 BPM

Patient Name	: Mr.SURISSETTY.GANESH LAKSHMANNETAJI	Collected	: 16/Sep/2024 09:30AM
Age/Gender	: 49 Y 7 M 5 D/M	Received	: 16/Sep/2024 12:16PM
UHID/MR No	: CVIS.0000118001	Reported	: 16/Sep/2024 02:10PM
Visit ID	: CVISOPV127868	Status	: Final Report
Ref Doctor	: Self	Sponsor Name	: ARCOFEMI HEALTHCARE LIMITED
Emp/Auth/TPA ID	: 585586		

DEPARTMENT OF HAEMATOLOGY

ARCOFEMI - MEDIWHEEL - FULL BODY ANNUAL PLUS ABOVE 50Y MALE - 2D ECHO - PAN INDIA - FY2324



DR. V. SNEHAL
M.D (PATH)
Consultant Pathologist

SIN No:VIS240900737



This test has been performed at Apollo Health and Lifestyle Ltd/Vizag Lab : Vizag-530017

GSTIN: 37AADCA0733E126

Address: 50-51-1/2, Plot no. 5, Southampugata,
Visakhapatnam, Andhra Pradesh

1860 500 7788
www.apolloclinic.com

Patient Name	: Mr.SURISSETTY GANESH LAKSHMANNETAJI	Collected	: 16/Sep/2024 09:30AM
Age/Gender	: 49 Y 7 M 5 D/M	Received	: 16/Sep/2024 12:16PM
UHID/MR No	: CVIS.0000118001	Reported	: 16/Sep/2024 04:55PM
Visit ID	: CVISOPV127868	Status	: Final Report
Ref Doctor	: Self	Sponsor Name	: ARCOFEMI HEALTHCARE LIMITED
Emp/Auth/TPA ID	: 585586		

DEPARTMENT OF HAEMATOLOGY

ARCOFEMI - MEDIWHEEL - FULL BODY ANNUAL PLUS ABOVE 50Y MALE - 2D ECHO - PAN INDIA - FY2324

Test Name	Result	Unit	Bio. Ref. Interval	Method
BLOOD GROUP ABO AND RH FACTOR , WHOLE BLOOD EDTA				
BLOOD GROUP TYPE	O			Forward & Reverse Grouping with Slide/Tube Aggluti
Rh TYPE	POSITIVE			Forward & Reverse Grouping with Slide/Tube Agglutination



DR. V. SNEHAL
M.D (PATH)
Consultant Pathologist

SIN No: VIS240900737

This test has been performed at Apollo Health and Lifestyle Ltd/Vizag Lab : Vizag-530017



Patient Name	: Mr.SURISSETTY GANESH LAKSHMANNETAJI	Collected	: 16/Sep/2024 09:30AM
Age/Gender	: 49 Y 7 M 5 D/M	Received	: 16/Sep/2024 12:16PM
UHID/MR No	: CVIS.0000118001	Reported	: 16/Sep/2024 03:33PM
Visit ID	: CVISOPV127868	Status	: Final Report
Ref Doctor	: Self	Sponsor Name	: ARCOFEMI HEALTHCARE LIMITED
Emp/Auth/TPA ID	: 585586		

DEPARTMENT OF BIOCHEMISTRY

ARCOFEMI - MEDIWHEEL - FULL BODY ANNUAL PLUS ABOVE 50Y MALE - 2D ECHO - PAN INDIA - FY2324

Test Name	Result	Unit	Bio. Ref. Interval	Method
GLUCOSE, FASTING , NAF PLASMA	146	mg/dL	70-100	GOD - POD

Comment:

As per American Diabetes Guidelines, 2023

Fasting Glucose Values in mg/dL	Interpretation
70-100 mg/dL	Normal
100-125 mg/dL	Prediabetes
≥126 mg/dL	Diabetes
<70 mg/dL	Hypoglycemia

Note:

1. The diagnosis of Diabetes requires a fasting plasma glucose of > or = 126 mg/dL and/or a random / 2 hr post glucose value of > or = 200 mg/dL on at least 2 occasions.
2. Very high glucose levels (>450 mg/dL in adults) may result in Diabetic Ketoacidosis & is considered critical.

Test Name	Result	Unit	Bio. Ref. Interval	Method
HBA1C (GLYCATED HEMOGLOBIN) , WHOLE BLOOD EDTA				
HBA1C, GLYCATED HEMOGLOBIN	8	%		HPLC
ESTIMATED AVERAGE GLUCOSE (eAG)	183	mg/dL		Calculated

Comment:

Reference Range as per American Diabetes Association (ADA) 2023 Guidelines:

REFERENCE GROUP	HBA1C %
NON DIABETIC	<5.7
PREDIABETES	5.7 – 6.4
DIABETES	≥ 6.5
DIABETICS	
EXCELLENT CONTROL	6 – 7



V. Snehal
DR. V. SNEHAL
 M.D (PATH)
 Consultant Pathologist

SIN No:VIS240900741

This test has been performed at Apollo Health and Lifestyle Ltd/Vizag Lab : Vizag-530017

Patient Name	: Mr.SURISSETTY GANESH LAKSHMANNETAJI	Collected	: 16/Sep/2024 09:30AM
Age/Gender	: 49 Y 7 M 5 D/M	Received	: 16/Sep/2024 12:16PM
UHID/MR No	: CVIS.0000118001	Reported	: 16/Sep/2024 03:33PM
Visit ID	: CVISOPV127868	Status	: Final Report
Ref Doctor	: Self	Sponsor Name	: ARCOFEMI HEALTHCARE LIMITED
Emp/Auth/TPA ID	: 585586		

DEPARTMENT OF BIOCHEMISTRY

ARCOFEMI - MEDIWHEEL - FULL BODY ANNUAL PLUS ABOVE 50Y MALE - 2D ECHO - PAN INDIA - FY2324

FAIR TO GOOD CONTROL	7 – 8
UNSATISFACTORY CONTROL	8 – 10
POOR CONTROL	>10

Note: Dietary preparation or fasting is not required.

- HbA1C is recommended by American Diabetes Association for Diagnosing Diabetes and monitoring Glycemic Control by American Diabetes Association guidelines 2023.
- Trends in HbA1C values is a better indicator of Glycemic control than a single test.
- Low HbA1C in Non-Diabetic patients are associated with Anemia (Iron Deficiency/Hemolytic), Liver Disorders, Chronic Kidney Disease. Clinical Correlation is advised in interpretation of low Values.
- Falsely low HbA1c (below 4%) may be observed in patients with clinical conditions that shorten erythrocyte life span or decrease mean erythrocyte age. HbA1c may not accurately reflect glycemic control when clinical conditions that affect erythrocyte survival are present.
- In cases of Interference of Hemoglobin variants in HbA1C, alternative methods (Fructosamine) estimation is recommended for Glycemic Control
 - A: HbF >25%
 - B: Homozygous Hemoglobinopathy.
 (Hb Electrophoresis is recommended method for detection of Hemoglobinopathy)

V. Sneh
 DR. V. SNEHAL
 M.D (PATH)
 Consultant Pathologist

SIN No: VIS240900741



This test has been performed at Apollo Health and Lifestyle Ltd/Vizag Lab ; Vizag-530017

GSTIN: 37AADCA0733E126

Address: 50-81/1/2, Plot no. 5, Seethammapeta, Vizakhapatnam, Andhra Pradesh

1860 500 7788
 www.apolloclinic.com

Patient Name	: Mr.SURISSETTY GANESH LAKSHMANNETAJI	Collected	: 16/Sep/2024 09:30AM
Age/Gender	: 49 Y 7 M 5 D/M	Received	: 16/Sep/2024 12:16PM
UHID/MR No	: CVIS.0000118001	Reported	: 16/Sep/2024 04:22PM
Visit ID	: CVISOPV127868	Status	: Final Report
Ref Doctor	: Self	Sponsor Name	: ARCOFEMI HEALTHCARE LIMITED
Emp/Auth/TPA ID	: 585586		

DEPARTMENT OF BIOCHEMISTRY

ARCOFEMI - MEDIWHEEL - FULL BODY ANNUAL PLUS ABOVE 50Y MALE - 2D ECHO - PAN INDIA - FY2324

Test Name	Result	Unit	Bio. Ref. Interval	Method
RENAL PROFILE/KIDNEY FUNCTION TEST (RFT/KFT) , SERUM				
CREATININE	0.87	mg/dL	0.7-1.2	Enzymatic
UREA	12.90	mg/dL	19-44	Urease with GLDH
BLOOD UREA NITROGEN	6.0	mg/dL	8.0 - 23.0	Calculated
URIC ACID	6.51	mg/dL	3.5-7.2	URICASE/PEROXIDASE
CALCIUM	9.23	mg/dL	8.6-10.3	Arsenazo-III
PHOSPHORUS, INORGANIC	4.60	mg/dL	2.5-4.5	PMA Phenol
SODIUM	136	mmol/L	135-145	Direct ISE
POTASSIUM	3.9	mmol/L	3.5-5.1	Direct ISE
CHLORIDE	100	mmol/L	98 - 107	Direct ISE
PROTEIN, TOTAL	7.29	g/dL	6.4-8.3	Biuret METHOD
ALBUMIN	4.41	g/dL	3.5-5.2	Bromocresol Green
GLOBULIN	2.88	g/dL	2.0-3.5	Calculated
A/G RATIO	1.53		0.9-2.0	Calculated

V. Snehal

DR. V. SNEHAL
M.D (PATH)
Consultant Pathologist

SIN No:VIS240900739

This test has been performed at Apollo Health and Lifestyle Ltd/Vizag Lab : Vizag-530017



Patient Name	: Mr.SURISSETTY GANESH LAKSHMANNETAJI	Collected	: 16/Sep/2024 09:30AM
Age/Gender	: 49 Y 7 M 5 D/M	Received	: 16/Sep/2024 04:09PM
UHID/MR No	: CVIS.0000118001	Reported	: 16/Sep/2024 05:29PM
Visit ID	: CVISOPV127868	Status	: Final Report
Ref Doctor	: Self	Sponsor Name	: ARCOFEMI HEALTHCARE LIMITED
Emp/Auth/TPA ID	: 585586		

DEPARTMENT OF CLINICAL PATHOLOGY

ARCOFEMI - MEDIWHEEL - FULL BODY ANNUAL PLUS ABOVE 50Y MALE - 2D ECHO - PAN INDIA - FY2324

Test Name	Result	Unit	Bio. Ref. Interval	Method
COMPLETE URINE EXAMINATION (CUE) , URINE				
PHYSICAL EXAMINATION				
COLOUR	PALE YELLOW		PALE YELLOW	Visual
TRANSPARENCY	CLEAR		CLEAR	Physical Measurement
pH	6.5		5-7.5	Double Indicator
SP. GRAVITY	1.020		1.002-1.030	Bromothymol Blue
BIOCHEMICAL EXAMINATION				
URINE PROTEIN	NEGATIVE		NEGATIVE	Protein Error Of Indicator
GLUCOSE	POSITIVE (+)		NEGATIVE	Glucose Oxidase
URINE BILIRUBIN	NEGATIVE		NEGATIVE	Azo Coupling Reaction
URINE KETONES (RANDOM)	NEGATIVE		NEGATIVE	Sodium Nitro Prusside
UROBILINOGEN	NORMAL		NORMAL	Modified Ehrlich Reaction
NITRITE	NEGATIVE		NEGATIVE	Diazotization
LEUCOCYTE ESTERASE	NEGATIVE		NEGATIVE	Leucocyte Esterase
CENTRIFUGED SEDIMENT WET MOUNT AND MICROSCOPY				
PUS CELLS	2-4	/hpf	0-5	Microscopy
EPITHELIAL CELLS	1-2	/hpf	<10	Microscopy
RBC	0	/hpf	0-2	Microscopy
CASTS	NIL		0-2 Hyaline Cast	Microscopy
CRYSTALS	ABSENT		ABSENT	Microscopy

Comment:

All urine samples are checked for adequacy and suitability before examination. All abnormal chemical examination are rechecked and verified by manual methods.
Microscopy findings are reported as an average of 10 high power fields.


DR. V. SNEHAL
M.D (PATH)
Consultant Pathologist

SIN No: VIS240900736

This test has been performed at Apollo Health and Lifestyle Ltd/Vizag Lab : Vizag-530017



Patient Name : Mr.SURISSETTY GANESH LAKSHMANNETAJI
Age/Gender : 49 Y 7 M 5 D/M
UHID/MR No : CVIS.0000118001
Visit ID : CVISOPV127868
Ref Doctor : Self
Emp/Auth/TPA ID : 585586

Collected : 16/Sep/2024 09:30AM
Received : 16/Sep/2024 04:09PM
Reported : 16/Sep/2024 05:30PM
Status : Final Report
Sponsor Name : ARCOFEMI HEALTHCARE LIMITED

TERMS AND CONDITIONS GOVERNING THIS REPORT

The reported results are for information and interpretation of the referring doctor or such other medical professionals, who understand reporting units, reference ranges and limitations of technologies.

Laboratories not be responsible for any interpretation whatsoever.

It is presumed that the tests performed are, on the specimen / sample being to the patient named or identified and the verifications of the particulars have been cleared out by the patient or his / her representative at the point of generation of said specimen.

The reported results are restricted to the given specimen only. Results may vary from lab to lab and from time to time for the same parameter for the same patient.

Assays are performed in accordance with standard procedures, The reported results are dependent on individual assay methods / equipment used and quality of specimen received.

This report is not valid for medico legal purposes.



DR. V. SNEHAL
M.D (PATH)
Consultant Pathologist

SIN No:VIS240900738

This test has been performed at Apollo Health and Lifestyle Ltd/Vizag Lab : Vizag-530017



ID: 118001

APL-12

16-09-2024 13:31:29

s g lakshmannetaji

Male 49Years

Req. No. :

Diagnosis Information:

Sinus rhythm

Normal ECG

HR	: 62	bpm
P	: 130	ms
PR	: 166	ms
QRS	: 100	ms
QT/QTcBz	: 408/415	ms
P/QRST	: 33/18/41	°
RV5/SVI	: 0.894/0.791	mV

Report Confirmed by:



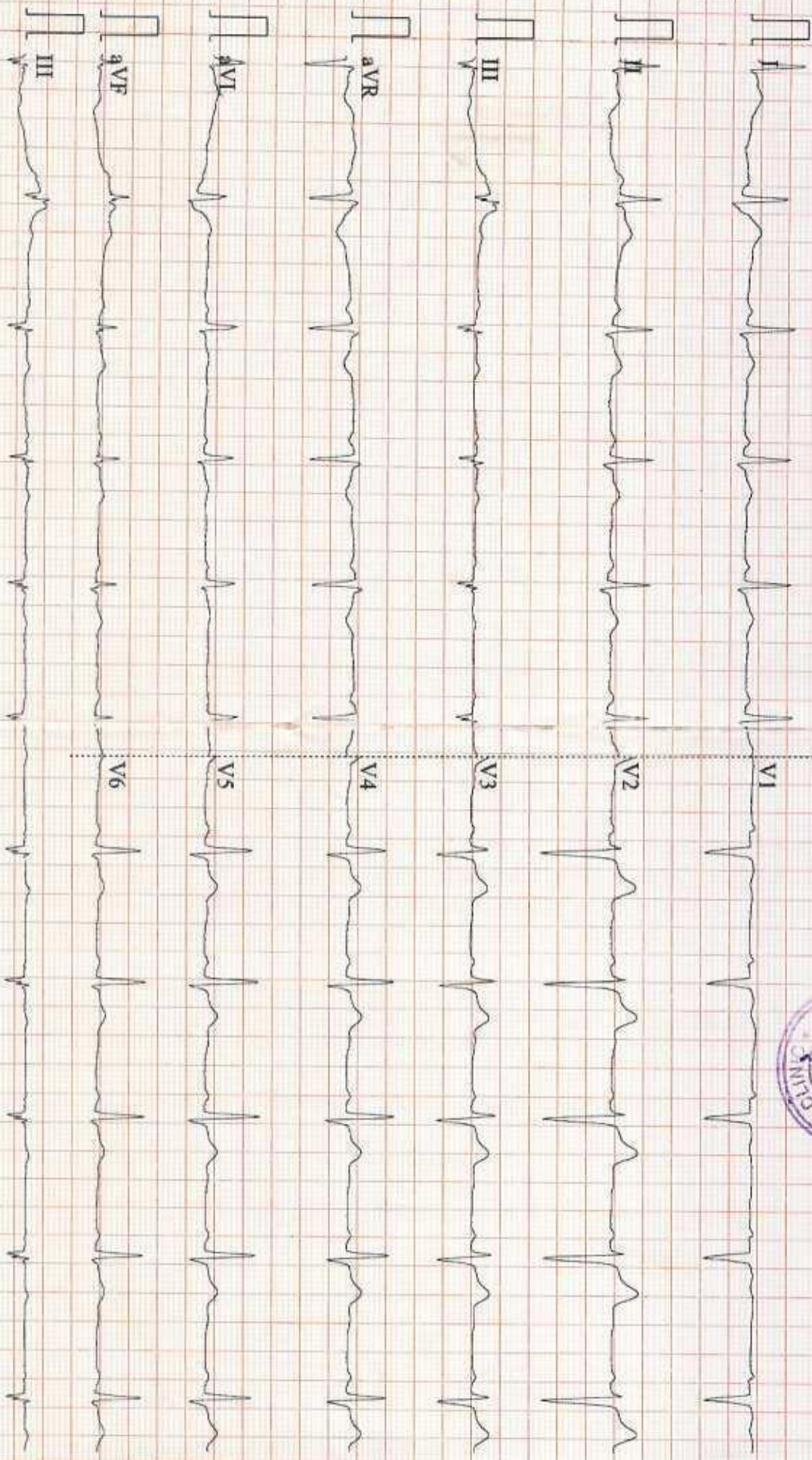

Patient Name	: Mr. SURISETTY GANESH LAKSHMANNETAJI	Age	: 49Yrs 7Mths 5Days
UHID	: CVIS.0000118001	OP Visit No.	: CVISOPV127868
Printed On	: 16-09-2024 02:33 PM	Advised/Pres Doctor	: --
Department	: Cardiology	Qualification	: --
Referred By	: Self	Registration No.	: --
Employee Id	: 585586		

DEPARTMENT OF CARDIOLOGY

Observation :-

1. Sinus Rhythm.
2. Heart rate is 62 beats per minutes.
3. No pathological Q wave or ST-T changes seen.
4. Normal P,QRS,T waves and axis.
5. No evidence of chamber, hypertrophy or enlargement seen.

Impression:

NORMAL RESTING ECG.

---End Of The Report---



DR. APPALA NAIDU L S
MBBS, PGDCC
46929
Cardiology



Health checkup at tie-up Ctr

HealthChkup Authorisatn letter



Union Bank of India

RO - VISHAKHAPATNAM
D. No. 47-7-30/2, Mohan Mansion, 2nd
Floor, 4th Lane, Dwarkanagar,
Visakhapatnam, A.P., Pin - 530 01

To,

The Chief Medical Officer

M/S Mediwheel
<https://mediwheel.in/signup011-41195959>(A brand name of
Arcofemi Healthcare Ltd),
Mumbai400021

Dear Sir,

Tie-up arrangement for Health Checkup under Health Checkup 40-50 Male

Shri/Smt./Kum. GANESH LAKSHMAN NETAJI,SURISSETTY

P.F. No. 677846

Designation :

Sr.CustomerService Assoc(CASH)

Checkup for Financial Year

2024-
2025

Approved Charges Rs.

3500.00

The above mentioned staff member of our Branch/Office desires to undergo Health Checkup at your Hospital/Centre/Clinic, under the tie-up arrangement entered into with you, by our bank.

Please send the receipt of the above payment and the relevant reports to our above address.

Thanking you,

(Signature of the Employee)

Yours Faithfully,

BRANCH MANAGER/SENIOR MANAGER



PS. : Status of the application- Sanctioned

rediffmail

Mailbox of lakshneta

Subject: Health Check up Booking Confirmed Request(35ES7587),Package Code-PKG10000361, Beneficiary Code-268657

From: Mediwheel <wellness@mediwheel.in> on Sat, 14 Sep 2024 15:45:13

To: lakshneta@rediffmail.com

Cc: customercare@mediwheel.in

Mediwheel



Mediwheel
...Your wellness partner



011-41195959

Dear **SURISSETTY GANESH LAKSHMAN NETAJI,**

We are pleased to confirm your health checkup booking request with the following details.

Hospital Package Name : Mediwheel Full Body Standard Plus

Name of Diagnostic/Hospital : Apollo Clinic - Visakhapatnam

Address of Diagnostic/Hospital- : Apollo Clinic, 50, Plot 5, Sheethammaapeta, Beside BVK college, Dwaraka Nagar, Vishakapatnam-530016

City : Visakhapatnam

State : Andhra Pradesh

Pincode : 530016

Appointment Date : 16-09-2024

Confirmation Status : Booking Confirmed

Preferred Time : 09:00 AM - 09:30 AM

Booking Status : Booking Confirmed

Member Information		
Booked Member Name	Age	Gender
SURISSETTY GANESH LAKSHMAN NETAJI	49 year	Male
Surisetty kiran kumari	45 year	Female

Note - Please note to not pay any amount at the center.

Instructions to undergo Health Check:

- Please ensure you are on complete fasting for 10-To-12-Hours prior to check.
- During fasting time do not take any kind of medication, alcohol, cigarettes, tobacco or any other liquids (except Water) in the morning.
- Bring urine sample in a container if possible (containers are available at the Health Check centre).
- Please bring all your medical prescriptions and previous health medical records with you.
- Kindly inform the health check reception in case if you have a history of diabetes and cardiac problems.

For Women:

- Pregnant Women or those suspecting are advised not to undergo any X-Ray test.
- It is advisable not to undergo any Health Check during menstrual cycle.

Request you to reach half an hour before the scheduled time.

In case of further assistance, Please reach out to Team Mediwheel.

rediffmail

Mailbox of lakshneta

Subject: Your appointment is confirmed

From: noreply@apolloclinics.info on Sat, 14 Sep 2024 15:41:36

To: lakshneta@rediffmail.com

Cc: vizag@apolloclinic.com, ramakumar.v@apolloclinic.com, syamsunder.m@apollohl.com

Apollo Health and Lifestyle Limited - Invoice



Dear SURISSETTY GANESH LAKSHMAN NETAJI,
Greetings from Apollo Clinics,

Your corporate health check appointment is confirmed at **VIZAG clinic** on **2024-09-16** at **08:15-08:30**.

Payment Mode	
Corporate Name	ARCOFEMI HEALTHCARE LIMITED
Agreement Name	[ARCOFEMI MEDIWHEEL MALE AHC CREDIT PAN INDIA OP AGREEMENT]
Package Name	[ARCOFEMI - MEDIWHEEL - FULL BODY ANNUAL PLUS ABOVE 50Y MALE - 2D ECHO - PAN INDIA - FY2324]

"Kindly carry with you relevant documents such as HR issued authorization letter and or appointment confirmation mail and or valid government ID proof and or company ID card and or voucher as per our agreement with your company or sponsor."

Note: Video recording or taking photos inside the clinic premises or during camps is not allowed and would attract legal consequences.

Note: Also once appointment is booked, based on availability of doctors at clinics tests will happen, any pending test will happen based on doctor availability and clinics will be updating the same to customers.

Instructions to be followed for a health check:

1. Please ensure you are on complete fasting for 10-To-12-Hours prior to check.
2. During fasting time do not take any kind of alcohol, cigarettes, tobacco or any other liquids (except Water) in the morning. If any medications taken, pls inform our staff before health check.
3. Please bring all your medical prescriptions and previous health medical records with you.
4. Kindly inform our staff, if you have a history of diabetes and cardiac problems.
For Women:
 1. Pregnant women or those suspecting are advised not to undergo any X-Ray test.
 2. It is advisable not to undergo any health check during menstrual cycle.

For further assistance, please call us on our Help Line #: 1860 500 7788.
Clinic Address: 50-81-1/2, PLOT 5, SHEETHAMMAPETA, VISAKHAPATNAM.
Contact No: (0891) 258 5511 - 2.

P.S: Health Check-Up may take 4 - 5hrs for completion on week days & 5 - 6hrs on Saturdays, kindly plan accordingly, Doctor Consultation will be completed after all the Reports are ready.

