

DEPARTMENT OF RADIOLOGY X-RAY REPORT OF CHEST (PA)

MR. NO- FSIN.0000000000

SEX-FEMALE

NAME-MRS.MADHULIKA SRIVASTAVA

EXAMINATION DATE-21/05/2021

AGE-38 YRS

REPORT DATE- 21/05/2021

REF.DR.-SELF

FINDINGS:

Bilateral lung fields are clear.

Tracheal shadow is in the midline.

Bilateral CP angle are clear.

Both hilar appear normal.

CTR is normal.

No definite bone fracture is noted.


DR.ARNAB MANDAL

MD, Physician, PGDUS (Delhi) CEBT-USG (WBUHS KOLKATA)
Fellow of Jefferson Ultrasound Radiology and Education Institute
Philadelphia Ex-Radiology Resident (S.E.Railway)
Regd.No:72022(WBMC)

APOLLO CLINIC @ OM TOWER
Opp. of Rabindra Bharati University

Licensee : Satyam Credit Pvt. Ltd.

36C, B.T. Road, Kolkata - 700 002

E-mail : sinthimor@theapolloclinic.com

satyamcreditpvtltd@gmail.com



033 2556 3333



033 2556 5555



+91 98521 66666



+91 74392 97827

Patient Name: Mrs. MADHULIKA SRIVASTAV 38/F

Resting ECG Report

May 21, 2021
Time: 14:12:04
QT / QTc : 0.272 / 0.344 Sec
P-RS-T Axis (-12)-(29)-(32) deg
PR Interval: 0.03 sec
QRS Duration: 0.064 Sec
RR Interval: 0.62 sec
HR : 96 bpm
BP : 100 / 60 mmHg



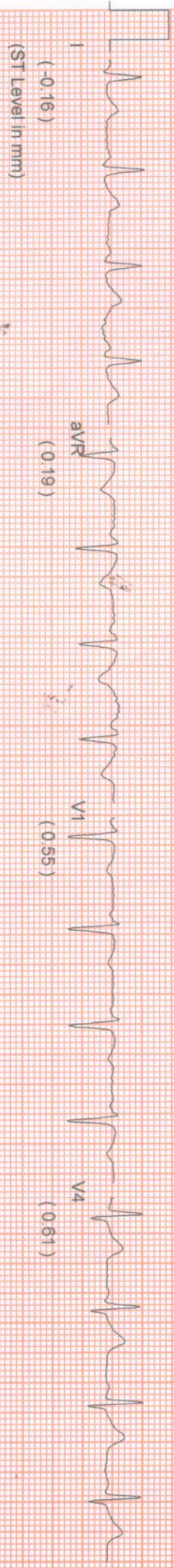

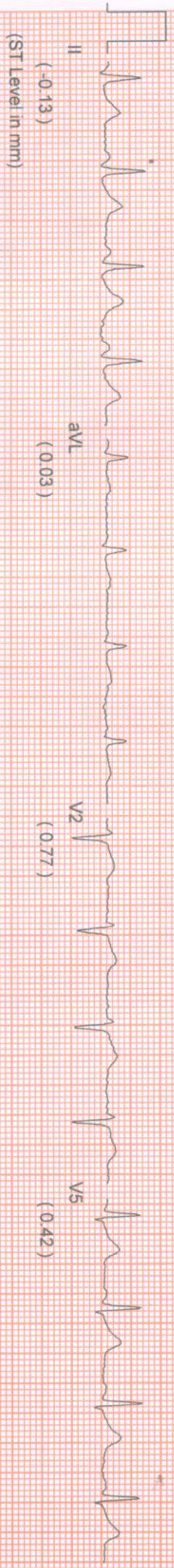

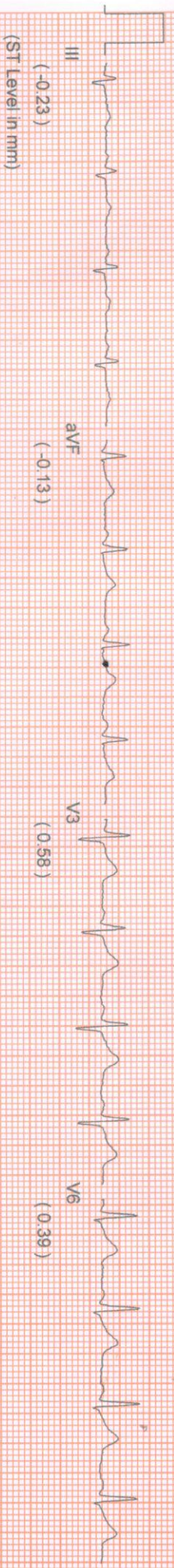

Comments :-

Madhulika Srivastava

NAME:MRS.MADHULIKA SRIVASTAVA	MR NO: FSIN-0000	DATE : 21.05.2021
AGE: 38YRS.	SEX:FEMALE	REF BY: CORPORATE

ECG REPORT

HR : 96b/min
AXIS : NORMAL
RHYTHM : SINUS
PR INTERVAL : 0.03 sec
QT INTERVAL : 0.344 sec
QRS DURATION : 0.064 sec
T-WAVE : NORMAL

IMPRESSION:

- RESTING ECG IS WITHIN NORMAL LIMITS.



Dr. SIDDHARTHA KUNDU
MBBS (Cal), PGDCC, CCEBDM
Clinical Cardiologist
Ex Sr Resident, Cardiology Dept
B.R Singh Hospital. Eastern Railway