



**MEDICAL CERTIFICATE**

I, Dr. Dr. Ahmed Khan .....do hereby certify that I have carefully  
examined .

Sri./Smt. SAMIR BANSODE ..... , son / daughter.

Of 07/10/24 ..... is physically fit / unfit to join Organization .

Signature of Doctor: [Signature] .....

Registration No : .....  
**Dr. Ahmed Khan**  
**MBBS MD (Internal Medicine)**  
**Consultant Physician & Diabetologist**  
**Reg: 2015/01/0236**

Place : Kharghar .....

Date : 07/10/24 .....

Seal :

hc 2387  
39 Years

samir bansode  
Male

9/26/2024 11:23:12 AM

Rate 71 . Sinus rhythm.....normal P axis, V-rate 50- 99  
. ST elev, probable normal early repol pattern.....ST elevation, age<55  
PR 158 . Baseline wander in lead(s) V5,V6  
QRS 87  
QT 372  
QTc 405

--AXIS--

P 19  
QRS 30  
T 21

12 Lead; Standard Placement

- NORMAL ECG -

*AS Sathe*

Dr. Anuj A. Sathe  
DM Cardiology, MD (Med), MBBS  
Consultant Interventional Cardiologist  
Reg No 2005/03/1862

Unconfirmed Diagnosis



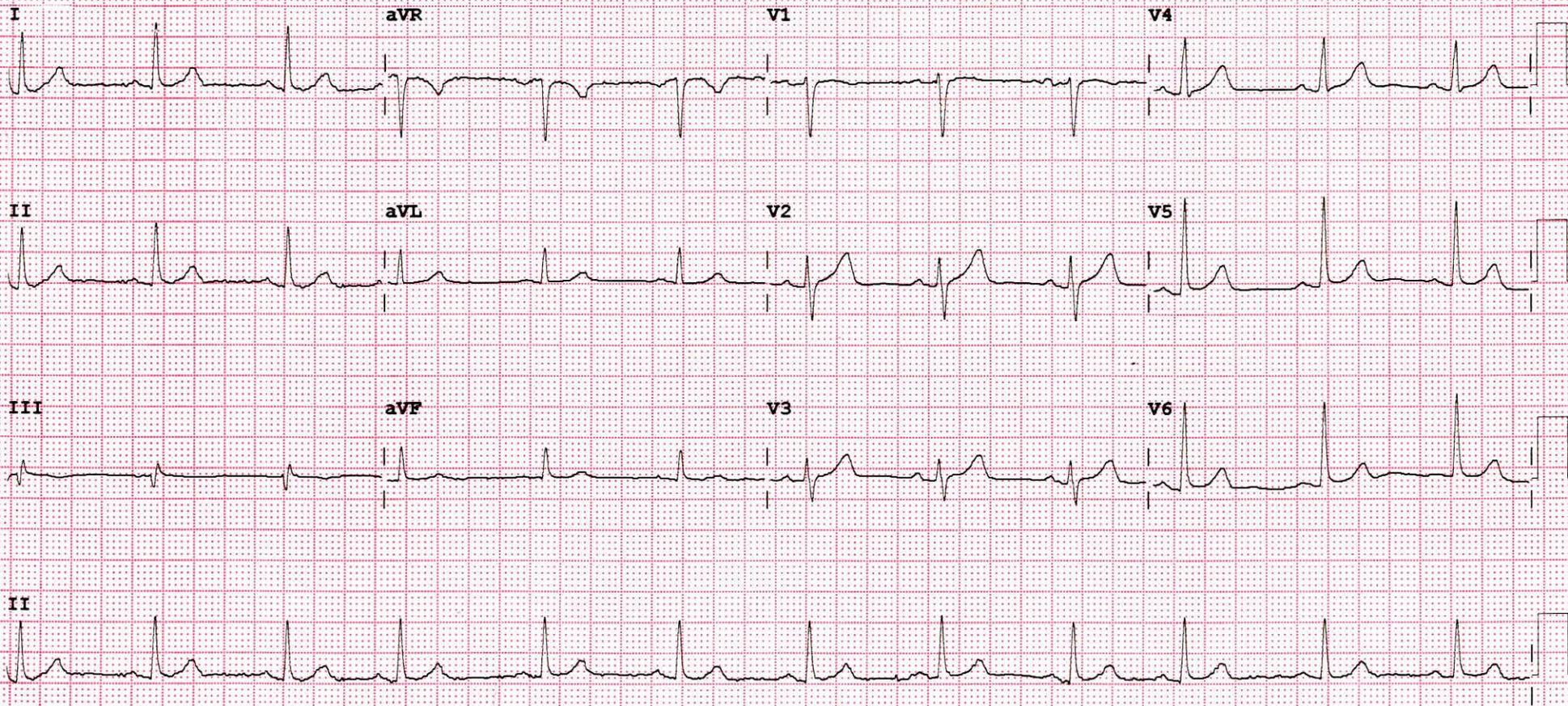

26/9/24

Mr. Sanjay Bansode

39/M.



**MEDICOVER**  
HOSPITALS

NAVI MUMBAI

- came for pre-employment health checkup.
- no known co-morbidities
- no known allergies.

labs

CBC - 15.2 | 6.49 | 267  
ESR - 05

Vitals

BP - 110/60 mmHg

PR - 65 bpm

SpO<sub>2</sub> - 100%

O/E  
conscious, oriented  
CVS: S<sub>1</sub>S<sub>2</sub> regular  
RS: ABBE  
P/A: soft, non tender.

Adv

Reports pending

ff

DR. SREERAS SURISHA





**MEDICOVER  
HOSPITALS**

A Unit of Sahrudaya health Care Private Limited

**LABORATORY REPORT : HAEMATOLOGY**

<b>Name</b>	: Mr. SAMIR ASHOK BANSODE	<b>Age /Sex</b>	: 39Y Y(s)/MALE
<b>Bill Date</b>	: 26-Sep-2024 11:00 AM	<b>UMR No.</b>	: 542409002387
<b>Rec. Dt</b>	: 26-Sep-2024 11:52 AM	<b>Bill No.</b>	: MCB54240906940
<b>Rept. Dt</b>	: 26-Sep-2024 01:02 PM	<b>Result No</b>	: RMI240922349
<b>Ref By</b>	: Dr. ER PHYSICIAN	<b>Sample ID</b>	: MCNMI6034688
<b>Sample Type</b>	: WHOLE BLOOD		

**Parameters**

**ESR**  
MODIFIED WESTERGREN'S  
METHOD

**Result**

05

**ESR**

**Reference Range**

0 - 10

**Units**

mm/1st hour

\*\*\* End Of Report \*\*\*

  
**DR. MEHROTRA VISHAL**  
MD PATHOLOGY

**MEDICAL HEALTH CHECK- UP ASSESMENT FORM**

NAME : Mr / Mrs Sumir Bansode

DATE: 26/9/24

AGE : 39yr

SEX: Male/ Female  
 Male

NMU: NMU000 542409006940

DOCTOR'S NAME:  
Health Package

<b>TEMP :</b>	<u>97</u> ° f	<b>BP :</b>	<u>110/60</u> mmHg
<b>PULSE :</b>	<u>65</u> b/m	<b>HEIGHT :</b>	<u>162</u> cm
<b>RR :</b>	<u>20</u> b/m	<b>WEIGHT :</b>	<u>78.3</u> kg
<b>SPO2 :</b>	<u>100 %</u> RIA	<b>HGT:</b>	<u>—</u>

**REMARK:**



**LABORATORY REPORT : HAEMATOLOGY**

<b>Name</b>	: Mr. SAMIR ASHOK BANSODE	<b>Age /Sex</b>	: 39Y Y(s)/MALE
<b>Bill Date</b>	: 26-Sep-2024 11:00 AM	<b>UMR No.</b>	: 542409002387
<b>Rec. Dt</b>	: 26-Sep-2024 11:52 AM	<b>Bill No.</b>	: MCB54240906940
<b>Rept. Dt</b>	: 26-Sep-2024 12:36 PM	<b>Result No</b>	: RMI240922348
<b>Ref By</b>	: Dr. ER PHYSICIAN	<b>Sample ID</b>	: MCNMI6034687
<b>Sample Type</b>	: WHOLE BLOOD		

**CBP(COMPLETE BLOOD PICTURE)**

<u>Parameters</u>	<u>Result</u>	<u>Reference Range</u>	<u>Units</u>
<b>R B C COUNT</b> <i>Electrical Impedance</i>	4.87	4.5 - 5.5 $10^{12}/L$	$10^{12}/L$
<b>HEMOGLOBIN</b> <i>Photometric</i>	15.2	13.0 - 17.0	gms/dL
<b>PCV/HCT</b> <i>Calculated</i>	46.4	40 - 50	%
<b>MCV</b> <i>Calculated</i>	95.3	83 - 101	fl
<b>MCH</b> <i>Calculated</i>	31.1	27 - 32	pg
<b>MCHC</b> <i>Calculated</i>	32.7	31 - 37	g/dL
<b>RDW(cv)</b>	<b>14.1 *</b>	11.6 - 14.0 %	%
<b>TLC (TOTAL LEUCOCYTE COUNT)</b> <i>Impedance</i>	6.49	4.0 - 10.0	$10^3/\mu l$
<b>DIFFERENTIAL COUNT</b>			
<b>NEUTROPHILS</b> <i>DHSS/Microscopy</i>	51	40 - 80 %	

**DR. MEHROTRA VISHAL**  
MD PATHOLOGY

**LABORATORY REPORT : HAEMATOLOGY**

<b>Name</b>	: Mr. SAMIR ASHOK BANSODE	<b>Age /Sex</b>	: 39Y Y(s)/MALE
<b>Bill Date</b>	: 26-Sep-2024 11:00 AM	<b>UMR No.</b>	: 542409002387
<b>Rec. Dt</b>	: 26-Sep-2024 11:52 AM	<b>Bill No.</b>	: MCB54240906940
<b>Rept. Dt</b>	: 26-Sep-2024 12:36 PM	<b>Result No</b>	: RMI240922348
<b>Ref By</b>	: Dr. ER PHYSICIAN	<b>Sample ID</b>	: MCNMI6034687
<b>Sample Type</b>	: WHOLE BLOOD		

<b>LYMPHOCYTES</b> <i>DHSS/Microscopy</i>	37	20 - 40 %	
<b>MONOCYTES</b> <i>DHSS/Microscopy</i>	07	02 - 10 %	
<b>EOSINOPHILS</b> <i>DHSS/Microscopy</i>	05	00 - 06 %	
<b>BASOPHILS</b> <i>DHSS/Microscopy</i>	00	00 - 01 %	
<b>PLATELET COUNT</b> <i>Electrical Impedance</i>	267	150 - 400 $10^3/\mu\text{L}$	$10^3/\mu\text{L}$

\*\*\* End Of Report \*\*\*

  
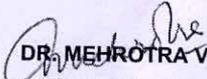

DR. MEHROTRA VISHAL  
MD PATHOLOGY



**DEPARTMENT OF OPHTHALMOLOGY**

DATE: 26/09/2024

PATIENT NAME: Mr Samir Bansode

AGE / SEX: 39/M

UMR NO: 542409002387

	RE	LE
VA (DISTANCE) <i>unaided</i>	6/6	6/6
VA (NEAR) <i>unaided</i>	N8	N8
COLOUR VISION	Normal	Normal

		SPHERE	CYLINDER	AXIS	VA
MRx	O D	_____	Plano	_____	6/6
	O S	_____	Plano	_____	6/6

Add (BE): +1.00DS

**HISTORY :**

- Pre-employment check-up.
- Clo eye for Near : 6 months
- No H/O spectacle use.

**OCULAR FINDINGS :** - No H/O Systemic illness.

- No H/O ocular trauma/ procedure.

Ant Seg

OU : MNL.

**ADVICE:**

- Near glasses.

Patient ID:	542409002387	Patient Name:	SAMIR ASHOK RAMSODE
Age:	39 Years	Sex:	M
Accession Number:		Modality:	DX
Referring Physician:	DR.DMO	Study:	Chest
Study Date:	26-Sep-2024		

### X RAY CHEST PA VIEW

Both lungs are clear.

The frontal cardiac dimensions are normal.

The pleural spaces are clear.

Both hilar shadows are normal in position and density.

No diaphragmatic abnormality is seen.

*Right first rib is hypoplastic.*

The soft tissues and rest of bony thorax are normal.

#### **IMPRESSION:**

**No significant abnormality.**



**Dr. Chetan S Ravi**  
MD, DM (Neuro-Radiology)  
Consultant Radiologist