

Patient : MR AMIT PAI

M/53 Y

20-Apr-24

Ref By : Dr ARCOFEMI HEALTHCARE LTD

No : 5

**COMPLETE BLOOD COUNT WITH ESR**

<u>Test</u>	<u>Value</u>	<u>Normal Range</u>	<u>Units</u>
HAEMOGLOBIN	13.6	13.5 - 18.0	gms/dl
R.B.C. COUNT	4.58	4.50 - 6.50	millions/cumm
PCV	40.7	40.0 - 54.0	%
MCV	88.9	76.0 - 96.0	u3
MCH	29.7	27.0 - 32.0	pg
MCHC	33.4	30.0 - 35.0	%
RDW	13.3	11.5 - 14.5	%
W.B.C. COUNT	5,230	4,000-11,000	cells/cmm
<b><u>Differential Count :</u></b>			
Neutrophils	56	45 - 70	%
Lymphocytes	37	20 - 45	%
Eosinophils	02	1 - 6	%
Monocytes	05	1 - 10	%
Basophils	00	0 - 1	%
PLATELET COUNT	249,000	150,000 - 450,000	cells/cmm
PLATELETS ON SMEAR	Adequate		
R.B.C. MORPHOLOGY	Normocytic Normochromic		
W.B.C. MORPHOLOGY	Normal		
E.S.R (Westergren)	11	0 - 20	mm / hr

CBC done on Fully Automated Erba H560 Cell Counter.

*Sangvikar*

Dr Ashwini Sangvikar

M.D. Pathology

Email Id : diagnosticradwave@gmail.com

Phone No.: +91 80974 21555 / +91 80974 21556 / +91 80974 21557 / +91 80974 21558 / +91 80974 21559

Shop No. 2 & 3, Naya Oriental Co-Op Hus. Society Ltd., Opp. Karnataka Bank, LIC Colony Road, Borivali (W), Mumbai- 400103.

<b>Patient : MR AMIT PAI</b>	<b>M/53 Y</b>	<b>20-Apr-24</b>
<b>Ref By : Dr ARCOFEMI HEALTHCARE LTD</b>		<b>No : 5</b>

**BLOOD SUGAR**

<u>Test</u>	<u>Value</u>	<u>Normal Range</u>	<u>Units</u>
FASTING BLOOD SUGAR	88	70-110	mg/dl
Urine Sugar	No Sample		
Urine Ketones	No Sample		
POST PRANDIAL BLOOD SUGAR	106	70-140	mg/dl
Urine Sugar (2 hrs)	Absent		
Urine Ketones (2 Hrs)	Absent		

METHOD : Glucose Oxidase Peroxidase ( GOD/POD )

American Diabetes Association (ADA 2013) Blood Glucose Level Criteria :

**FASTING GLUCOSE LEVEL**

Normal glucose tolerance : < 100 mg %  
Impaired Fasting Glucose : 100 - 125 mg %  
Provisional diagnosis for:  $\geq 126$  mg % (on two different occasions)  
diabetes mellitus

**POST LUNCH GLUCOSE LEVEL**

Normal glucose tolerance : <140 mg %  
Impaired Glucose Tolerance : 140 - 199 mg %  
Provisional diagnosis for:  $\geq 200$  mg % (on two different occasions)  
diabetes mellitus

**URINE SUGAR INTERPRETATION : (Approx.)**

Trace : 0.1 g/dl  
+ : 0.25 g/dl  
++ : 0.5 g/dl  
+++ : 1.0 g/dl  
++++ : >2.0 g/dl



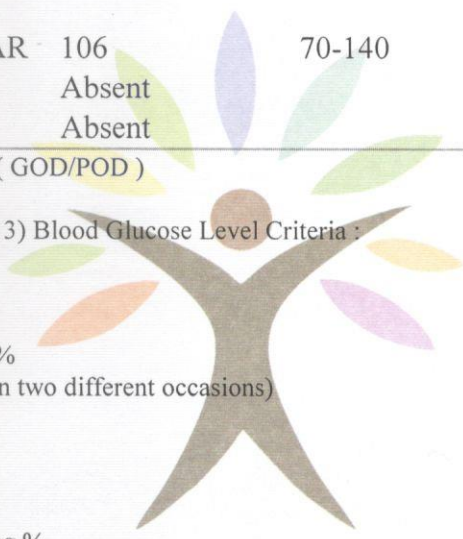

*Sangvikar*

Dr Ashwini Sangvikar

M.D. Pathology

Email Id : diagnosticradwave@gmail.com

Phone No.: +91 80974 21555 / +91 80974 21556 / +91 80974 21557 / +91 80974 21558 / +91 80974 21559

Shop No. 2 & 3, Naya Oriental Co-Op Hus. Society Ltd., Opp. Karnataka Bank, LIC Colony Road, Borivali (W), Mumbai- 400103.

Registration No : 200424168  
**Patient Name** : MR. AMIT PAI  
 Age/Gender : 53 Years / Male  
**Referral** : DR.APOLLO  
**Source** :  
**Center Name** : Radwave Diagnostics LLP

Registered On : 20-Apr-2024 04:11 PM  
 Sample Collected On : 20-Apr-2024 04:19 PM  
 Sample Reported On : 20-Apr-2024 05:51 PM  
 Sample ID



**Glycosylated Hemoglobin - GHb**

Parameter	Value(s)	Unit	Ref Range
<b>HbA1c</b>			
HbA1C- Glycated Haemoglobin	5.3	%	Non-diabetic: <6 Excellent control: 6-7 Indicates Persistent glycemia over previous 6-8 weeks : >7
Estimated Average Glucose (eAG)	105.41	mg/dL	
Method	HPLC		

**Limitations**

- HbA1c is used for monitoring diabetic control. It reflects the estimated average glucose (eAG).
  - HbA1c has been endorsed by clinical groups & ADA (American Diabetes Association) guidelines 2012, for diagnosis of diabetes using a cut-off point of 6.5%. ADA defined biological reference range for HbA1c is 4% to 5.7%. Patients with HbA1c value between 5.7% to 6.5% are considered Pre-diabetic.
  - Trends in HbA1c are a better indicator of diabetic control than a solitary test.
  - Low glycated haemoglobin (below 4%) in a non-diabetic individual are often associated with systemic inflammatory diseases, chronic anaemia (especially severe iron deficiency & haemolytic), chronic renal failure and liver diseases. Clinical correlation suggested.
  - To estimate the eAG from the HbA1C value, the following equation is used:  $eAG(mg/dl) = 28.7 * A1c - 46.7$
  - Interference of Haemoglobinopathies in HbA1c estimation.
    - For HbF > 25%, an alternate platform (Fructosamine) is recommended for testing of HbA1c.
    - Homozygous hemoglobinopathy is detected, fructosamine is recommended for monitoring diabetic status
    - Heterozygous state detected is corrected for HbS and HbC trait.
- Hemoglobin electrophoresis (HPLC method) is recommended for detecting hemoglobinopathy.



**Dr. Ashish Bhosle**  
M.D. Pathologist

Patient : MR AMIT PAI

M/53 Y

20-Apr-24

Ref By : Dr ARCOFEMI HEALTHCARE LTD

No : 5

**LIPID PROFILE**

<u>Test</u>	<u>Value</u>	<u>Normal Range</u>	<u>Units</u>
Total Cholesterol	185	130-200	mg/dl
Triglycerides	91	25-150	mg/dl
HDL Cholesterol	78	35-80	mg/dl
VLDL Cholesterol	18	5-30	mg/dl
LDL Cholesterol	89	80-100	mg/dl
TC/HDL Ratio	2.4	0.0-4.5	
LDL/HDL Ratio	1.1	0.0-3.5	

NOTE: Various cholesterol levels recommended for adults by NCEP ( National Cholesterol Education Programme ) May-2001.

**CHOLESTEROL:**

Desirable < 200 mg/dl  
Borderline High 200-239 mg/dl  
High >= 240 mg/dl

**TRIGLYCERIDES:**

Desirable < 150 mg/dl  
Borderline High 150-199 mg/dl  
High 200-499 mg/dl

**HDL CHOLESTEROL:**

Desirable >40 mg/dl  
Low(High risk) <40 mg/dl

**LDL CHOLESTEROL:**

Optimal < 100 mg/dl  
Near Optimal 100-129 mg/dl  
Borderline High 130-159 mg/dl  
High 160-189 mg/dl  
Very High > 189 mg/dl



*Ashwini Sangvikar*

Dr Ashwini Sangvikar

M.D. Pathology

Email Id : [diagnosticradwave@gmail.com](mailto:diagnosticradwave@gmail.com)

Phone No.: +91 80974 21555 / +91 80974 21556 / +91 80974 21557 / +91 80974 21558 / +91 80974 21559

Shop No. 2 & 3, Naya Oriental Co-Op Hus. Society Ltd., Opp. Karnataka Bank, LIC Colony Road, Borivali (W), Mumbai- 400103.

Patient : MR AMIT PAI

M/53 Y

20-Apr-24

Ref By : Dr ARCOFEMI HEALTHCARE LTD

No : 5

**BIOCHEMISTRY**

<u>Test</u>	<u>Value</u>	<u>Normal Range</u>	<u>Units</u>
GAMMA GT	18	5-55	U/L
S.G.O.T	20.5	0.0-40.0	IU/L
S.G.P.T	27.2	0.0-40.0	IU/L
Bilirubin (Total)	0.81	0.0-1.20	mg/dl
Bilirubin (Direct)	0.17	0.0-0.40	mg/dl
Bilirubin (Indirect)	0.6	0.1-1.0	mg/dl
Total Proteins	6.4	6.0-8.5	gm/dl
Albumin	4.0	3.2-5.3	gm/dl
Globulin	2.4	2.3-3.5	gm/dl
A/G Ratio	1.7	1.0-2.0	
Alkaline Phosphatase	109	50-306	U/L
GAMMA GT	18	5-55	U/L

*Sangvikar*

Dr Ashwini Sangvikar

M.D. Pathology

Patient : MR AMIT PAI

M/53 Y

20-Apr-24

Ref By : Dr ARCOFEMI HEALTHCARE LTD

No : 5

**RENAL FUNCTION TEST**

<u>Test</u>	<u>Value</u>	<u>Normal Range</u>	<u>Units</u>
BUN	11.9	5.0-23.0	mg/dl
Urea	25.5	13.0-43.0	mg/dl
Creatinine	0.8	0.5-1.3	mg/dl
Total Proteins	6.4	6.0-8.5	gm/dl
Albumin	4.0	3.2-5.3	gm/dl
Globulin	2.4	2.3-3.5	gm/dl
A/G Ratio	1.7	1.0-2.0	
Calcium	8.7	8.0-11.0	mg/dl
Phosphorus	3.5	2.5-4.5	mg/dl
Uric Acid	4.0	3.5-7.2	mg/dl
Sodium	141.9	133.0-148.0	mEq/L
Potassium	4.2	3.5-5.3	mEq/L
Chloride	105.2	96.0-107.0	mEq/L

*Ashwini Sangvikar*

Dr Ashwini Sangvikar

M.D. Pathology

Email Id : diagnosticradwave@gmail.com

Phone No.: +91 80974 21555 / +91 80974 21556 / +91 80974 21557 / +91 80974 21558 / +91 80974 21559

Shop No. 2 & 3, Naya Oriental Co-Op Hus. Society Ltd., Opp. Karnataka Bank, LIC Colony Road, Borivali (W), Mumbai- 400103.

Patient : MR AMIT PAI

M/53 Y

20-Apr-24

Ref By : Dr ARCOFEMI HEALTHCARE LTD

No : 5

**BLOOD GROUP**

**Test**

BLOOD GROUP

**Value**

"O" Positive.

Method: Slide & Tube Agglutination



*Ashwini Sangvikar*

Dr Ashwini Sangvikar

M.D. Pathology

Email Id : [diagnosticradwave@gmail.com](mailto:diagnosticradwave@gmail.com)

Phone No.: +91 80974 21555 / +91 80974 21556 / +91 80974 21557 / +91 80974 21558 / +91 80974 21559  
Shop No. 2 & 3, Naya Oriental Co-Op Hus. Society Ltd., Opp. Karnataka Bank, LIC Colony Road, Borivali (W), Mumbai- 400103.

Registration No : 200424168  
**Patient Name** : MR. AMIT PAI  
 Age/Gender : 53 Years / Male  
**Referral** : DR.APOLLO  
**Source** :  
**Center Name** : Radwave Diagnostics LLP

Registered On : 20-Apr-2024 04:11 PM  
 Sample Collected On : 20-Apr-2024 04:19 PM  
 Sample Reported On : 20-Apr-2024 07:18 PM  
 Sample ID



**25 - Hydroxy Vitamin D**

Parameter	Value(s)	Unit	Ref Range
25-Hydroxy Vitamin D	22.7	ng/ml	Deficiency : < 10 Insufficiency : 20 - <30 Sufficiency : 30 - 100 Toxicity : > 100

Method: CLIA

Interpretation :

- Vitamin D is a fat soluble vitamin and exists in two main forms as cholecalciferol(vitamin D3) which is synthesized in skin from 7-dehydrocholesterol in response to sunlight exposure & Ergocalciferol(vitamin D2) present mainly in dietary sources.Both cholecalciferol & Ergocalciferol are converted to 25(OH)vitamin D in liver.
- Testing for 25(OH)vitamin D is recommended as it is the best indicator of vitamin D nutritional status as obtained from sunlight exposure & dietary intake. For diagnosis of vitamin D deficiency it is recommended to have clinical correlation with serum 25(OH)vitamin D, serum calcium, serum PTH & serum alkaline phosphatase.
- During monitoring of oral vitamin D therapy- suggested testing of serum 25(OH)vitamin D is after 12 weeks or 3 months of treatment. However, the required dosage of vitamin D supplements & time to achieve sufficient vitamin D levels show significant seasonal(especially winter) & individual variability depending on age, body fat, sun exposure, physical activity ,genetic factors(especially variable vitamin D receptor responses), associated liver or renal disease, malabsorption syndromes and calcium or magnesium deficiency influencing the vitamin D metabolism Vitamin D toxicity is known but very rare.kindly correlate clinically, repeat with fresh sample if indicated.

Associated Test Profile :

- For diagnosis of vitamin D deficiency it is recommended to have clinical correlation with serum 25(OH)vitamin D and serum PTH.An inverse relationship exists between PTH and 25(OH)D levels, Parathyroid hormone levels start to rise at 25(OH)D levels below 31 ng/mL & usually decrease after the correction of vitamin D insufficiency.Thus, restoration of PTH and 25(OH) D levels to normalcy after adequate vitamin D replacement therapy is a useful monitoring strategy.
- As a holistic & scientific approach for diagnosis and optimal treatment for vitamin D deficiency, Vitamin D plus profile (25 Hydroxy(OH) Vit D and PTH) is suggested.





Registration No : 200424168  
**Patient Name** : MR. AMIT PAI  
 Age/Gender : 53 Years / Male  
**Referral** : DR.APOLLO  
**Source** :  
**Center Name** : Radwave Diagnostics LLP

Registered On : 20-Apr-2024 04:11 PM  
 Sample Collected On : 20-Apr-2024 04:19 PM  
 Sample Reported On : 20-Apr-2024 07:18 PM  
 Sample ID



**Thyroid Function Test - TFT**

Parameter	Value(s)	Unit	Ref Range
Triiodothyronine (T3)	113.07	ng/dl	80 - 190
Thyroxine (T4)	8.99	ug/dl	4.5-14.5
TSH (Thyroid Stimulating Hormone)	<b>0.04</b>	uIU/mL	03 Days :- 1.10 - 17.0 70 Days :- 0.60 - 10.0 14 Months :- 0.40 - 7.00 5 Years :- 0.40 - 6.00 14 Years :- 0.30 - 5.00 Adult :- 0.35 - 5.50

Method

CLIA

**Interpretation :**

TSH results between 5 to 15 show considerable physiologic & seasonal variation

**Interpretation**

For differential diagnosis of primary, secondary, and tertiary hypothyroidism. Also useful in screening for hyperthyroidism. This assay allows adjustment of exogenous thyroxine dosage in hypothyroid patients and in patients on suppressive thyroxine therapy for thyroid neoplasia

**Prostate Specific Antigen - Total**

Parameter	Value(s)	Unit	Ref Range
Total PSA	0.94	ng/ml	Normal : < 4.0 ng/ml Border Line:4.01-10.00 ng/ml

**Interpretation :**

Elevated levels of PSA are associated with prostate cancer, but may also be seen with prostatitis (inflammation of the prostate) and benign prostatic hyperplasia (BPH). PSA test done along with free PSA provides additional information. Studies have suggested that the percentage of free PSA in total PSA is lower in patients with prostate cancer than those with benign prostate hyperplasia.

**Note**

Comment : Please correlate with clinical condition

Method : Chemiluminescence immunoassay - CLIA

Notes : Clinical diagnosis should not be made on the findings of a single test result, but should integrate both clinical and laboratory data.

----- END OF REPORT -----

This sample is processed at THE LAB PLUS , Dignostics & Health Care,NABL Accredited



Dr.Ashish Bhosle  
M.D.Pathologist

Patient : MR AMIT PAI	M/53 Y	20-Apr-24
Ref By : Dr ARCOFEMI HEALTHCARE LTD		No : 5

**Urine Routine**

<u>Test</u>	<u>Value</u>
<b><u>Physical Examination:</u></b>	
Quantity	20 ml
Colour	Pale Yellow
Appearance	Slightly Hazy
Reaction (pH)	Acidic(6.0)
Specific Gravity	1.010

<b><u>Chemical Examination:</u></b>	
Proteins	Absent
Glucose	Absent
Ketone Bodies	Absent
Occult Blood	Absent
Bile Salts	Absent
Bile Pigments	Absent
Urobilinogen	Normal

<b><u>Microscopic Examination:</u></b>	
Pus Cells	2 - 3 / hpf
Red Blood Cells	Absent
Epithelial Cells	2 - 3 / hpf
Casts	Absent
Crystals	Absent
Bacteria	Absent
Yeast Cells	Absent
Amorphous Deposits	Absent
Mucus	Absent
Other	----



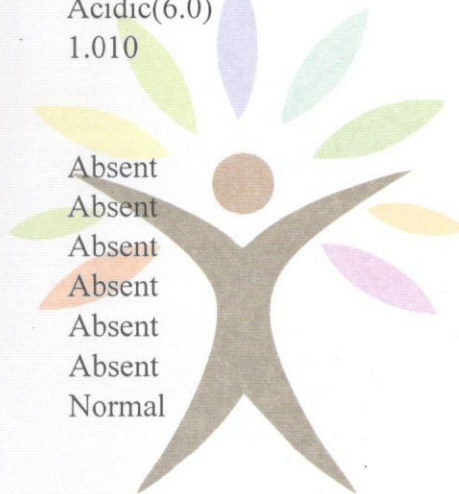

*Ashwini Sangvikar*

Dr Ashwini Sangvikar

M.D. Pathology

Pulse Diagnostic Centre (Radwaste Diagnostic Pvt. Ltd), Borivsi  
SONO15054 4521 MR. AMIL PAI 83 Y M APOLLO-ARCOFEMI HEALTHCARE LTD CHEST PA

R

X

PH 501-E 05/25 18200205 HT 07192 52



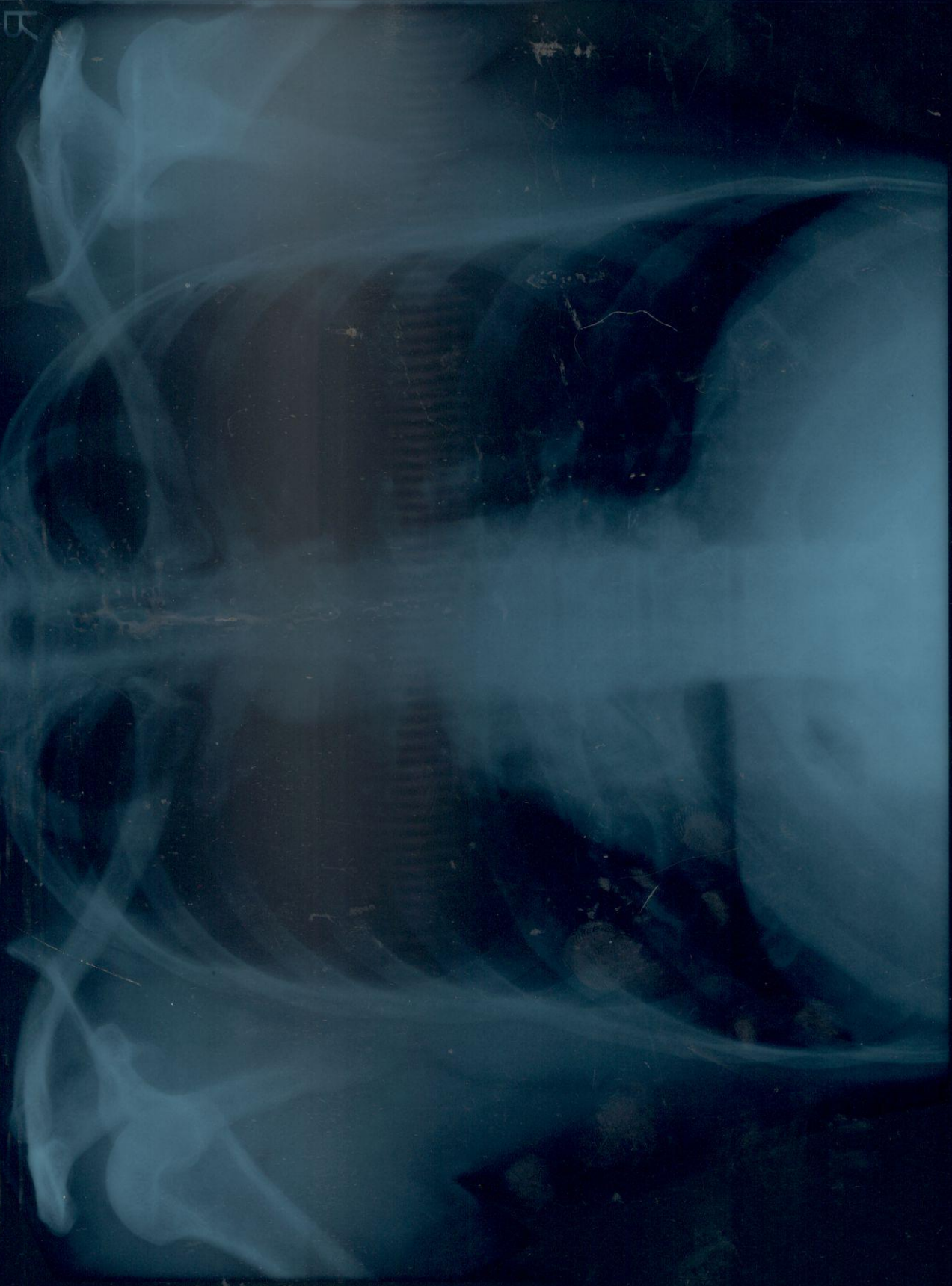

PATIENT NAME : MR AMIT PAI  
AGE/ SEX : 53 YRS / MALE  
REF.CLINICIAN : APOLLO-ARCOFEMI HEALTHCARE LTD  
DATE : 20/04/2024

**X-RAY CHEST (P A VIEW)**

- Both lung fields are clear.
- Both CP angle are normal.
- Cardiac and aortic shadows are normal.
- No obvious hilar or mediastinal lesion is seen.
- Bony thorax appears normal. No evidence of fracture seen.

**CONCLUSION: X-Ray findings show...**

- No significant abnormality of note.

Please correlate clinically.  
Thanks for the referral,



Dr. Tilak Manilal Dedhia  
M.B.B.S; M.D; D.N.B.(Radio-diagnosis)  
Consultant Radiologist.





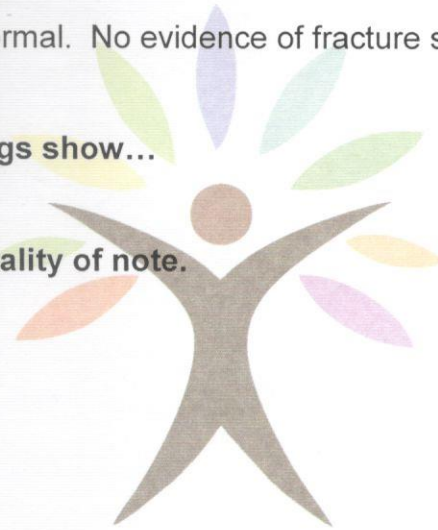

NAME:	MR. AMIT PAI	DATE:	20/04/2024
R-NO:	E - 01	AGE:	53 YRS
REF.BY DR:	APOLLO - ARCOFEMI HEALTHCARE LTD	SEX :	MALE

### 2D-ECHOCARDIOGRAPHY REPORT

No diastolic dysfunction by PWD at present.

No concentric left ventricular hypertrophy seen.

All cardiac valves show normal structure and physiological function.

No significant stenosis nor regurgitation seen.

No regional wall motion abnormality seen at rest at present.

All cardiac chambers are normal in size.

IAS / IVS : No defect visualized.

Visual LVEF = 60 perCent.

No e/o thrombus/ pericardial effusion.

Mild TR jet. PASP by TR jet measured to 22 mm Hg.



# PULSE RADWAVE

DIAGNOSTIC LLP  
UNIT OF RADWAVE DIAGNOSTIC LLP



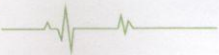

- ▶ Pathology ▶ Digital X - ray ▶ Sonography ▶ 3D - 4D Sonography
- ▶ Color Doppler ▶ ECG ▶ 2D Echo ▶ EEG ▶ EMG ▶ NCV
- ▶ PFT ▶ Mammography ▶ FNAC ▶ USG Guided Procedures
- ▶ MSK Procedures ▶ X-Ray Special investigations ▶ Holter Monitor
- ▶ Sleep Study & Others.      **LLP Identification Number : ACE - 2173**

<u>M-MODE STUDY</u>	Value	Unit	<u>COLOUR DOPPLER STUDY</u>	Value	Unit
IVSd	08	mm	Mitral Valve E velocity	0.6	m/s
IVSs	11	mm	Mitral Valve A velocity	0.5	m/s
LVIDd	43	mm	E/A Ratio		
LVIDs	29	mm	Mitral Regurgitation	Absent	
LVPWd	06	mm			
LVPWs	11	mm			
<u>2D STUDY</u>					
		mm	<u>AORTIC VALVE</u>		
Ao	37	mm	AVmax	0.9	m/s
		mm	Aortic Regurgitation	absent	
LA	29	mm			
RV		mm			
RA		mm	<u>PULMONARY VALVE</u>		
FS	30	%	PVmax	0.8	m/s
EF	60	%	Regurgitation	Absent	
Mitral annulus	normal	mm			
			TR jet ve		m/s
			PASP	22	

*Note: 2 D Echo has a poor sensitivity in cases of angina pectoris. Negative echo findings does not rule out coronary artery disease*

*Adv: Please correlate clinically. CAG/Further cardiac evaluation as indicated.*

*TDI for diastolic dysfunction*

  
Dr. Priyam Bhatjiwale  
M.D. Cert. in 2 D Echo &  
Doppler Studies

Email Id : [diagnosticradwave@gmail.com](mailto:diagnosticradwave@gmail.com)

Phone No.: +91 80974 21555 / +91 80974 21556 / +91 80974 21557 / +91 80974 21558 / +91 80974 21559

Shop No. 2 & 3, Naya Oriental Co-Op Hus. Society Ltd., Opp. Karnataka Bank, LIC Colony Road, Borivali (W), Mumbai- 400103.

**Patient Name:** Mr. Amit Pai

**M / 53yrs**

**Ref. by:** Apollo-Arcofemi Healthcare Ltd

**Date:** - 20/04/2024

## SONOGRAPHY OF ABDOMEN AND PELVIS

**TECHNIQUE:** Real time, B mode, gray scale sonography of the abdominal and pelvic organs was performed with convex transducer.

**LIVER:** The liver is normal in size (13.3 cm), shape and has smooth margins. The hepatic parenchyma shows bright echotexture without solid or cystic mass lesion or calcification. No evidence of intrahepatic biliary radical dilatation.

**PORTAL VEIN:** It measures 7.0 mm in transverse diameter.

**GALL BLADDER:** The gall bladder is well distended. There is no evidence of calculus, wall thickening or pericholecystic collection.

**COMMON BILE DUCT:** The visualized common bile duct is normal in caliber. No evidence of calculus is seen in the common bile duct. Terminal common bile duct is obscured due to bowel gas artifacts.

**PANCREAS:** The head and body of pancreas is normal in size, shape, contours and echo texture. Rest of the pancreas is obscured due to bowel gas artifacts.

**SPLEEN:** The spleen measures 10.4 cm and is normal in size and shape. Its echotexture is homogeneous.

**KIDNEYS:**

Right kidney	Left kidney
9.9 x 4.8 cm	9.8 x 4.6 cm

The kidneys are normal in size and have smooth renal margins. Cortical echotexture is normal. The central echo complex does not show evidence of hydronephrosis. No evidence of hydroureter or calculi, bilaterally.

**URINARY BLADDER:** The urinary bladder is well distended. It shows uniformly thin walls and sharp mucosa. No evidence of calculus is seen. No evidence of mass or diverticulum is noted.

.....Continue On Page 2

Email Id : [diagnosticradwave@gmail.com](mailto:diagnosticradwave@gmail.com)

Phone No.: +91 80974 21555 / +91 80974 21556 / +91 80974 21557 / +91 80974 21558 / +91 80974 21559

Shop No. 2 & 3, Naya Oriental Co-Op Hus. Society Ltd., Opp. Karnataka Bank, LIC Colony Road, Borivali (W), Mumbai- 400103.





# PULSE RADWAVE

DIAGNOSTIC LLP  
UNIT OF RADWAVE DIAGNOSTIC LLP

- ▶ Pathology ▶ Digital X - ray ▶ Sonography ▶ 3D - 4D Sonography
- ▶ Color Doppler ▶ ECG ▶ 2D Echo ▶ EEG ▶ EMG ▶ NCV
- ▶ PFT ▶ Mammography ▶ FNAC ▶ USG Guided Procedures
- ▶ MSK Procedures ▶ X-Ray Special investigations ▶ Holter Monitor
- ▶ Sleep Study & Others.      **LLP Identification Number : ACE - 2173**

**Patient Name:** Mr. Amit Pai

**M / 53yrs**

**Ref. by:** Apollo-Arcofemi Healthcare Ltd

**Date:** - 20/04/2024

**PROSTATE:** It measures about volume is approximately 27 c.c. The prostate gland shows well defined and smooth margins. The prostatic echotexture is normal and homogeneous.

There is no ascites. There is no obvious evidence of significant lymphadenopathy.

**IMPRESSION:**

- Grade I fatty liver.

Thanks for the reference.  
With regards,

**Dr. Raunak Singh**  
Consultant Radiologist





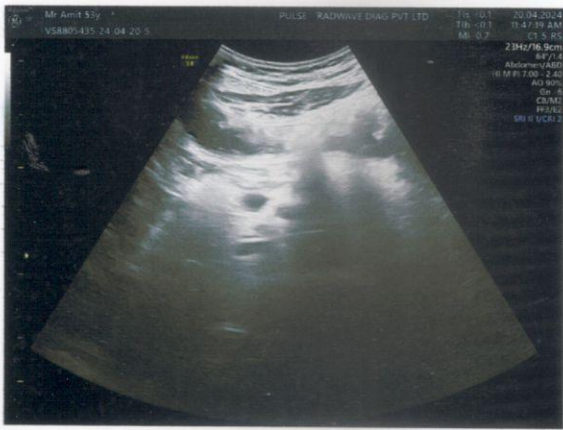

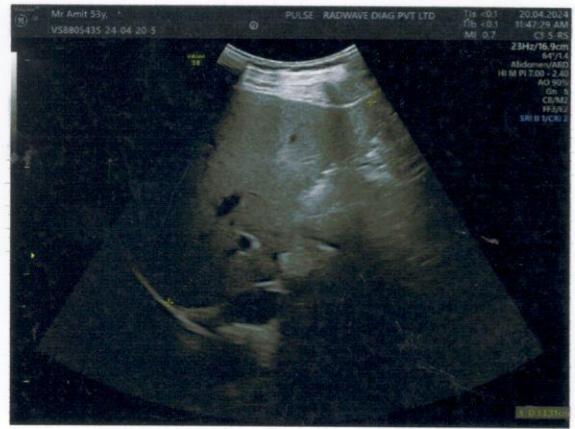

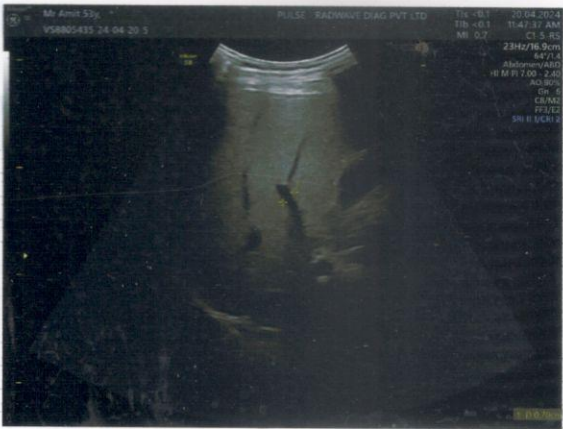

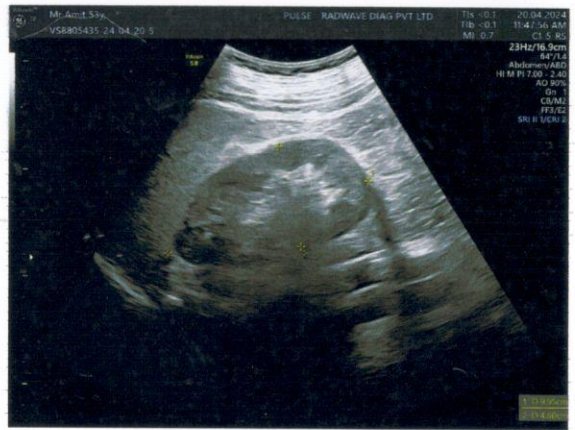

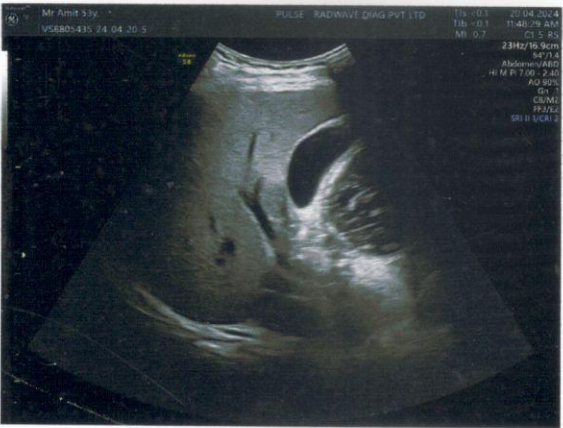

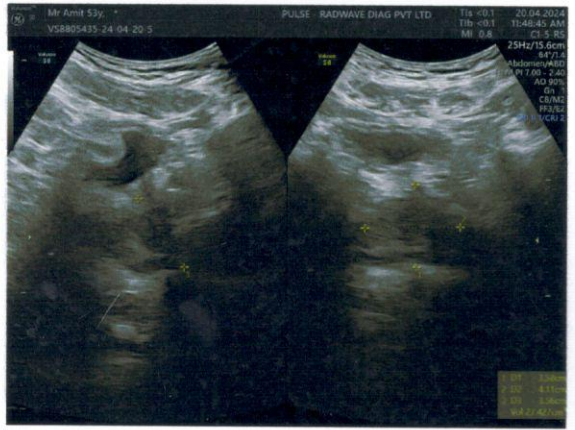

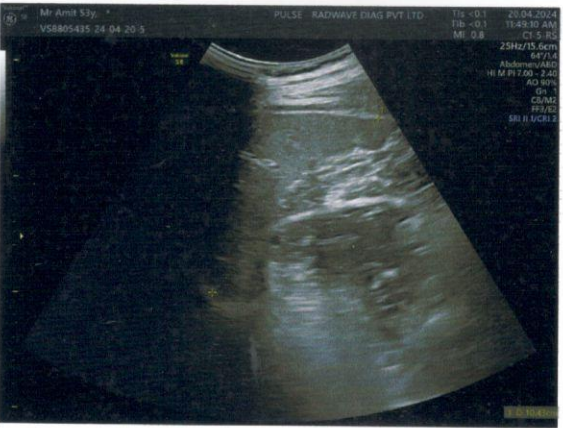

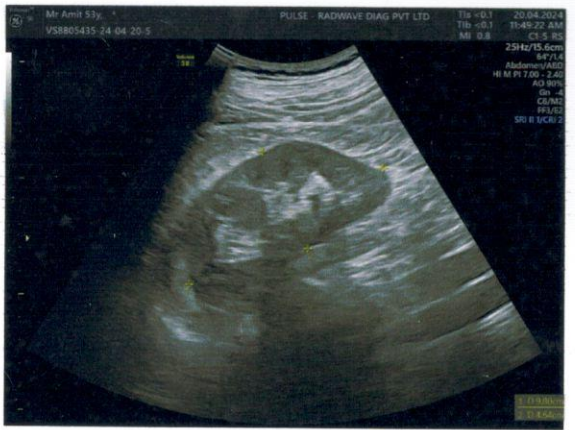

# 12 LEAD ECG REPORT



## Radwave Diagnostics Pvt. Ltd.

20/4/2024

Name: MR AMIT PAI 53/M APOLLO - ARCOFEMI HEALTH CARE Ltd

- ▶ Pathology ▶ Digital X - ray ▶ Sonography ▶ 3D - 4D Sonography ▶ Color Doppler ▶ ECG
- ▶ 2D Echo ▶ EEG ▶ EMG ▶ NCV ▶ PFT ▶ Mammography ▶ FNAC ▶ USG Guided Procedures
- ▶ X-Ray Special investigations ▶ Holter Monitor ▶ Sleep Study & Others.

Heart Rate: 69 bpm  
 PR/RR Int.: 180/870 ms  
 QRS Dur: 98 ms  
 QT/QTc: 382/404 ms  
 P-R-T axes: 42 6 16  
 SV1/RV5/R+S: 0.63/1.16/1.79mV

ID :  
 Name: AMIT  
 Age : 53 years  
 Sex : Male  
 H : 0 cm / W : 0 kg

\*\* Analysis Result \*\* (To be finally confirmed by physician)  
 Normal Sinus Rhythm  
 Normal Axis  
 [ Normal ECG ]

Prescribed by:



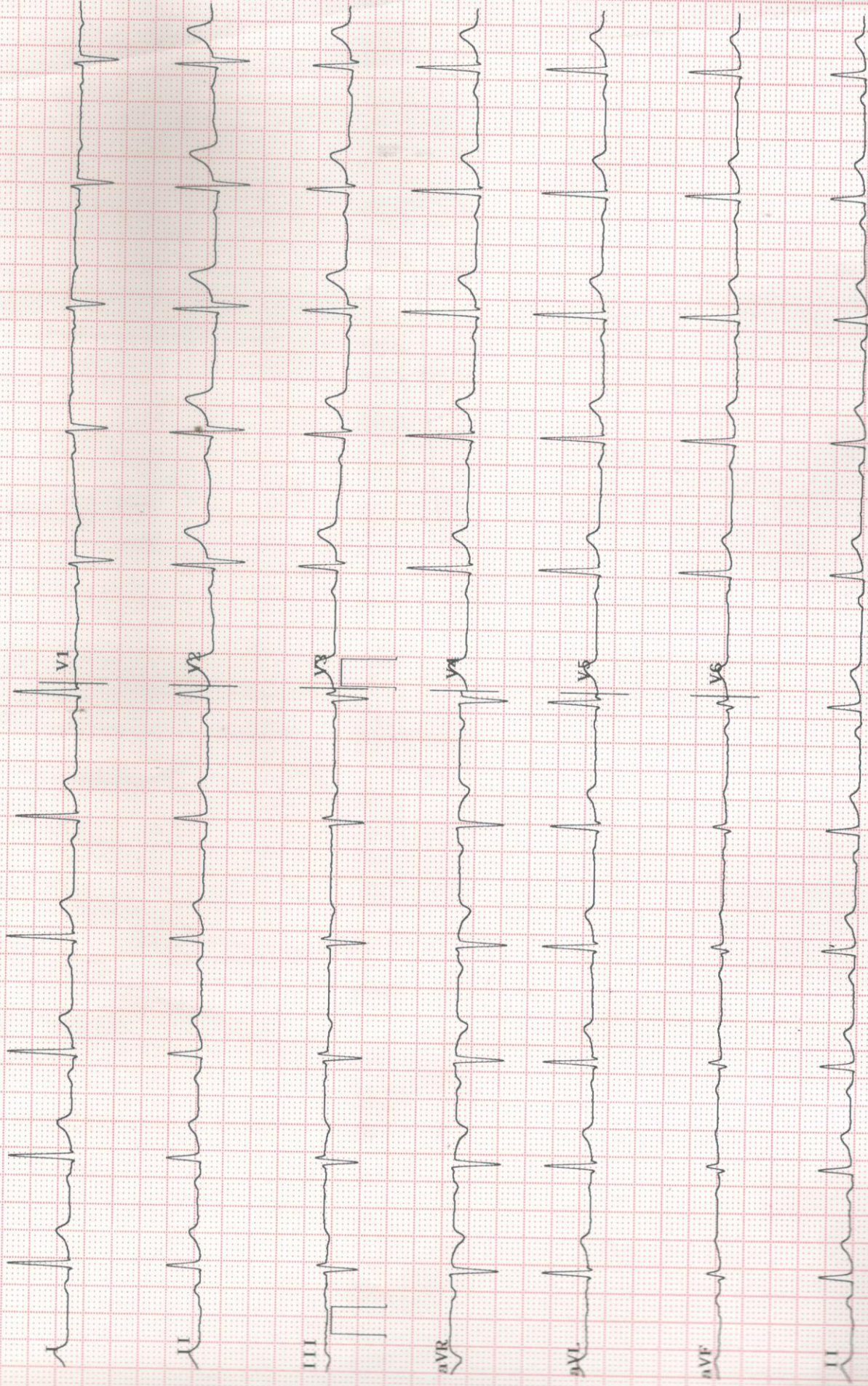

# ELECTROCARDIOGRAM

Please Photocopy ECG As Tracings Fades After Some Time

Name: Mr Amit Rai      Date: 20/4/24      Time: \_\_\_\_\_      Age / Sex: 53/male

Heart Rate: \_\_\_\_\_

Rhythm: \_\_\_\_\_

Axis: \_\_\_\_\_

Voltage: \_\_\_\_\_

P Wave: \_\_\_\_\_

PR Interval: \_\_\_\_\_

Qrs Interval & Complex: \_\_\_\_\_

ST Segment: \_\_\_\_\_

T Wave: \_\_\_\_\_

QT Interval: \_\_\_\_\_

QTC: \_\_\_\_\_

Impression: \_\_\_\_\_

Signature of Physician \_\_\_\_\_

*conc*

*[Signature]*

DR PRIYAM BHATJIWALE M.D  
REG. NO. 68857

Greetings from Apollo!

Respected Sir/Madam,

Please find corporate HC appointment details scheduled for **20-04-2024** at your **Pulse Radwave Diagnostics Private Limited** Center.

Points to note:-

Collect photocopy of employee ID proof if health check is through an employer.  
Collect photocopy of personal ID proof if health check is for insurance.  
Collect MER as per package details & that company's format (already shared).  
By 12 noon of appointment date, share Work order number & visit status (Show/No show).  
Upload reports in Abhutam portal as per specifications given earlier.

Corporate/TPA	Agreement Name	Package name	Package Inclusions	Customer Name
ARCOFEMI HEALTHCARE LIMITED	ARCOFEMI MEDIWHEEL MALE AHC CREDIT PAN INDIA OP AGREEMENT	ARCOFEMI - MEDIWHEEL - FULL BODY PLUS COMPREHENSIVE MALE - 2D ECHO - PAN INDIA - FY2324	Consultation - Dental,GGTP: Gamma Glutamyl Transpeptidase - Serum, Fitness by General Physician, 2 D ECHO, Vitamin D3, Renal Function Test, Ultrasound - Whole Abdomen, Ophal by General Physician, GLUCOSE - SERUM / PLASMA(FASTING AND POST PRANDIAL, THYROID PROFILE - (T3, T4 AND TSH), Glycosylated Hemoglobin (HbA1C) - Whole Blood, HEMOGRAM (CBC+ESR), LIVER FUNCTION TEST (PACKAGE), X-Ray Chest PA, URINE GLUCOSE(POST PRANDIAL), Urine Routine (CUE), Phosphorus, Inorganic - Serum, Prostatic Specific Antigen (PSA Total), Package Consultation - ENT, Dietician consultation, Blood Grouping And Typing (Abo And Rh), ECG, Audiometry, URINE GLUCOSE(FASTING), BMI, CALCIUM - SERUM, SERUM ELECTROLYTES, Lipid Profile (all Parameters), RENAL PROFILE/RENAL FUNCTION TEST (RFT/KFT), Doctor, GLUCOSE, POST PRANDIAL (PP), 2 HOURS (POST MEAL), HbA1c, GLYCATED HEMOGLOBIN, GAMMA GLUTAMYL TRANSFERASE (GGT), VITAMIN D - 25 HYDROXY (D2+D3), HFA SPEECH AUDIOMETRY, BLOOD GROUP ABO AND RH FACTOR, DIET CONSULTATION, BODY MASS INDEX (BMI), LIPID PROFILE, GLUCOSE, FASTING, CALCIUM, SERUM, PERIPHERAL SMEAR, ELECTROLYTES - SERUM, LIVER FUNCTION TEST (LFT), COMPLETE URINE EXAMINATION, HEMOGRAM + PERIPHERAL SMEAR, THYROID PROFILE (TOTAL T3, TOTAL T4, TSH)	Amit Ramaka Pai

  
**DR. TILAK DEDHIA**

M.B.B.S.

REG. No. 011/07/2287

**Amit Pai**

**From:** Mediwheel <wellness@mediwheel.in>  
**Sent:** 19 April 2024 13:25  
**To:** Amit Pai  
**Cc:** customercare@mediwheel.in  
**Subject:** Health Check up Booking Confirmed Request(36E1086),Package Code-PKG10000445, Beneficiary Code-313746



**Mediwheel**  
...Your wellness partner



011-41195959

Dear **Amit Ramakant Pai**,

We are pleased to confirm your health checkup booking request with the following details.

**Hospital Package Name** : Mediwheel Full Body Plus Comprehensive With Vitamin Male

**Patient Package Name** : Annual Health Checkup Male 45 Above

**Name of Diagnostic/Hospital** : Pulse Radwave Diagnostics

**Address of Diagnostic/Hospital** : Shop No. 2, Naya Oriental Chs Ltd, Opp. Karnataka Bank, Lic Colony, Borivali West - 400103

**City** : Mumbai

**State** : Maharashtra

**Pincode** : 400103

**Appointment Date** : 20-04-2024

**Confirmation Status** : Booking Confirmed

**Preferred Time** :

**Booking Status** : Booking Confirmed

**Member Information**

Booked Member Name	Age	Gender
Amit Ramakant Pai	53 year	Male

**Note - Please note to not pay any amount at the center.**

**Instructions to undergo Health Check:**

DR. TILAK DEDHIA  
M.B.B.S.  
REG. No. 2011/07/2287

*Tilak*  
**DR. TILAK DEDHIA**  
M.B.B.S.  
REG. No. 2011/07/2287

- Please ensure you are on complete fasting for 10-To-12-Hours prior to check.
- During fasting time do not take any kind of medication, alcohol, cigarettes, tobacco or any other liquids (except Water) in the morning.
- Bring urine sample in a container if possible (containers are available at the Health Check centre).
- Please bring all your medical prescriptions and previous health medical records with you.
- Kindly inform the health check reception in case if you have a history of diabetes and cardiac problems.

**For Women:**

- Pregnant Women or those suspecting are advised not to undergo any X-Ray test.
- It is advisable not to undergo any Health Check during menstrual cycle.

Request you to reach half an hour before the scheduled time.

In case of further assistance, Please reach out to Team Mediwheel.

Thanks,  
Mediwheel Team

Please Download Mediwheel App



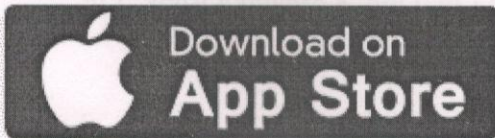

You have received this mail because your e-mail ID is registered with **Arcofemi Healthcare Limited** This is a system-generated e-mail please don't reply to this message.

Please visit to our **Terms & Conditions** for more informaion. [Click here](#) to unsubscribe.

@ 2024 - 25. Arcofemi Healthcare Pvt Limited.(Mediwheel)

DR. TILAK DEDHIA  
M.B.B.S.  
REG. No. 2011/07/2287

*Tilak*  
**DR. TILAK DEDHIA**  
M.B.B.S.  
**REG. No. 2011/07/2287**



भारतीय विशिष्ट ओळख प्राधिकरण  
 भारत सरकार  
 Unique Identification Authority of India  
 Government of India

नोंदविण्याचा क्रमांक / Enrollment No. 1081/63152/11610

To  
 अश्विण रामकान्त पै  
 Amit Ramakant Pai  
 B-75 VANASHRI, CENTRAL BANK EMPLOYEES CHS  
 L.T. ROAD  
 Borivali West S.O  
 Mumbai  
 Maharashtra 400092

Ref: 260 / 01C / 463067 / 463541 / P



UE117469759IN



आपला आधार क्रमांक / Your Aadhaar No. :

**4045 0158 3910**

आधार — सामान्य माणसाचा अधिकार



भारत सरकार  
 GOVERNMENT OF INDIA



अश्विण रामकान्त पै  
 Amit Ramakant Pai  
 जन्म वर्ष / Year of Birth: 1970  
 लिंग / Male



4045 0158 3910

आधार — सामान्य माणसाचा अधिकार


*Tilak*

**DR. TILAK DEDHIA**

M.B.B.S.

REG. No. 2011/07/2287

DR. TILAK DEDHIA  
 M.B.B.S.  
 REG. No. 2011/07/2287

 **JM FINANCIAL**



**Amit Pai**

Employee Code : 21864

Blood Group : O +



Authorised Signatory

1st Floor, B Wing, Suashish IT Park, Plot No. 68 E,  
Off. Dattapada Road, Opp. Tata Steel,  
Borivali (East), Mumbai 400 066.

Telephone No.: 91 22 4505 7000    Emergency No.: 8879775870

*Tilak*  
DR. TILAK DEDHIA  
M.B.B.S.  
REG. No. 2011/07/2287

*Tilak*  
**DR. TILAK DEDHIA**  
M.B.B.S.  
REG. No. 2011/07/2287

MER- MEDICAL EXAMINATION REPORT

Date of Examination	20/4/2024	
NAME	Mr. Amit Pai	
AGE	53	Gender Male
HEIGHT(cm)	170cm	WEIGHT (kg) 67.31kg
B.P.	110 / 70 mm/hg	
ECG	WNL	
X Ray	Normal	
Vision Checkup	Reading glasses Normal colour vision	
Present Ailments	NO	
Details of Past ailments (If Any)	NO	
Comments / Advice : She / He is Physically Fit	He is physically fit	

*Tilak*  
**DR. TILAK DEDHIA**  
 M.B.B.S.

Signature with Stamp of Medical Examiner  
 REG No. 11/07/2287



- ▶ Pathology ▶ Digital X - ray ▶ Sonography ▶ 3D - 4D Sonograph
- ▶ Color Doppler ▶ ECG ▶ 2D Echo ▶ EEG ▶ EMG ▶ NCV
- ▶ PFT ▶ Mammography ▶ FNAC ▶ USG Guided Procedures
- ▶ MSK Procedures ▶ X-Ray Special investigations ▶ Holter Monitor
- ▶ Sleep Study & Others. CIN No.-U85300MH2020PTC35279

## Audiological Evaluation

1. Name Mr. Amit. Pai Sex Male Age 53

2. Address \_\_\_\_\_

3. Referred By Apello - Arcofemi Healthcare Pvt. Ltd. Occupation \_\_\_\_\_  
Dt. Of Audiometry 20/4/24



		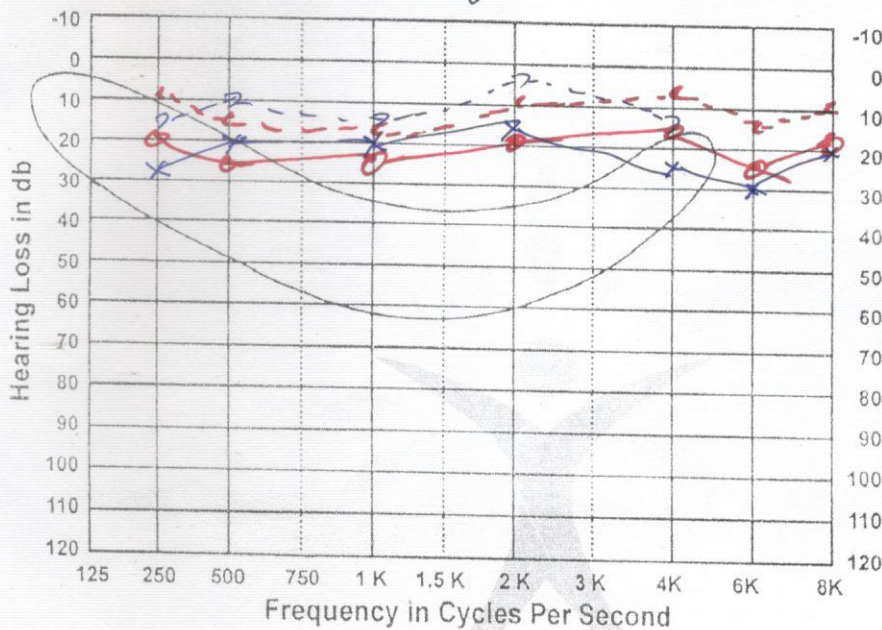 BC	AC
Unmasked L	>		X
Unmasked R	<		O
Masked L	]		□
Masked R	[		△
Unmasked No Resp. L	↘		⊗
Unmasked No Resp. R	↙		⊙
Masked No Resp. L	⌋		⊠
Masked No Resp. R	⌌		⊡

Diagnosis Bilateral hearing sensitivity within normal limits

Recomondation \_\_\_\_\_

Special Instructions \_\_\_\_\_

Audiometer Used \_\_\_\_\_

*Amol J. Rathod*  
Audiologist/Dispenser

WIDE RANGE OF DIGITAL BTE'S, ITC'S, AND CIC'S

**Amol J. Rathod**  
Audiologist  
Reg. No. B 41993

Email Id : radwavediagnostics@gmail.com

Phone No : +91 80974 21555 / +91 80974 21556 / +91 80974 21557 / +91 80974 21558 / +91 80974 21559