



# PARKLINE DIAGNOSTICS PVT. LTD.

L.G. 3, 4 & 5, Bhuvana Towers, S.D. Road, Secunderabad - 500 003.  
Tel : +91 40-2784 5852, 6649 1787, 7995421787, 7093445852, Fax : +91 40 2784 7864  
Email parklinediagnostics@gmail.com www.parklinediagnostics.com



NABL Accredited  
Certificate No.MC-2566

## MEDICAL EXAMINATION REPORT

Name	Mr. K. Vignesh		Date :	14/05/2021	
Company	clo: mediwheel		Reg. No. :	2021002	
Contact No.	8825577621		Sex	<input checked="" type="checkbox"/> M	Age : <input type="checkbox"/> 30
Type	Pre-Emp		Emp. No.:	122905	
	Overseas		Height	122 cm	
	Annual	<input checked="" type="checkbox"/>	Weight	97 kgp	
Remarks	<p>Colour vision defect for red &amp; green present 17/20 not identified</p> <p>T<sub>4</sub> elevated</p> <p>Advise follow up</p> <p style="text-align: right;">Dr. KATTA M.B.B.S., D.F.R.P. Regd. 896 (M.M.C)</p> <p style="text-align: right;">Dr. D. RAJA RAO MBBS Consultant Physician</p>				
Fitness Status	Medically Fit / Unfit		Physician's Signature		



**Distant Vision : Near Vision :**

Right Eye: 6/6

With glasses / Without glasses

left Eye : 6/6

with glasses / without glasses

Colour Vision : Colour vision perfect for red & green present

**Right Ear**

Hearing :

Rinne's Test ;

Weber Test :

Discharge :

(N)

+ve

Central

Absent

Right Eye: N6

With glasses / Without glasses

left Eye : N6

with glasses / without glasses

**Ophthalmologist's Signature**

DR. KATTA  
M.B.B. D.O., F.R.F.  
1981 (FMC)

**Left Ear**

(N)

+ve

Central

Absent

L

**SYSTEMIC EXAMINATION**

Pulse : 80 bpm

B.P. : 120/80 mmHg

Lungs : A. Shape of Chest B/c symmetrical  
B. Breath Sounds B/c clear  
C. Adventitious Sounds NO

Heart : A. Sounds S<sub>1</sub>, S<sub>2</sub> ⊕  
B. Murmurs No murmurs

Abdomen : A. Liver NAD  
B. Spleen NAD  
C. Piles NIL  
D. Any Lump NAD

General : A. Hernia }  
B. Hydrocele } NAD  
C. Varicocele }

Breast : Rt \_\_\_\_\_ Lt. \_\_\_\_\_

**Nervous System**

A. Higher Function :  
B. Cranial Nerves :  
C. Sensory System :  
D. Motor System :  
E. Jerks :  
] (N)

## CANDIDATE'S DECLARATION

I hereby solemnly declare that I am not suffering from Asthma, Hypertension, Diabetes, Occult Psychological disorders or any other ailment which can be suppressed without my voluntary declaration.

Date :

  
Signature

Place :

Note : General Physical Examination and Investigation included in the health check-up Have certain limitations and may not be able to detect all latent and asymptomatic diseases. Any new symptoms developing after the health check-up or persisting thereafter should be brought to the attention of the treating physician.



# PARKLINE DIAGNOSTICS PVT. LTD.

L.G. 3, 4 & 5, Bhuvana Towers, S.D. Road, Secunderabad - 500 003. Tel : +91 40-2784 5852, 6649 1787, 7995421787, 7093445852, Fax : +91 40 2784 7864 Email parklinediagnostics@gmail.com www.parklinediagnostics.com



NABL Accredited  
Certificate No.MC-2566

## ENT CONSULTATION

S.No. 2021402

Emp.No.

Date 14/5/22

Name Mr. K. Vignesh

Age 30 Yrs

Sex  M/F

### EARS :

### Right

### Left

EAC

: patent, no cerumen

-ob-

TM

: Intact, pearly white.

-ob-

TFT

: Cone of light (+)

Rinne's +ve

Rinne's +ve

Weber's - Centralized

### NOSE

: Septum (+). Bil. V's + meatus (+) pres. - (+) non-tender

### THROAT

: Oropharynx (+). Bil. v.c's & f.a. mucosa (+)

### NECK

: (+) A. & T. glands bil.

### IMPRESSION:

Ears clinically normal

*Dr. Hari Krishna Reddy*

Dr. D. Hari Krishna Reddy  
MS (ENT)  
Head & Neck Surgeon  
Reg. No: 88379

Name: Vignesh R ..... Sex: M ..... Age: 30 .....

Date: 14/5/22 .....

→ oral prophylaxis and oral hygiene instructions given.

OPD No: 628 .....

14/5/22. Scaling Done.

Dr. TSA

Rx CLOHEX - ADB - (D) - Mouthwash

\_\_\_\_\_ | use twice daily.




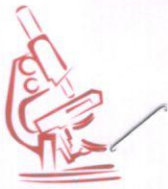

# PARKLINE DIAGNOSTICS PVT. LTD.

L.G. 3, 4 & 5, Bhuvana Towers, S.D. Road, Secunderabad - 500 003 Tel : 040-42038139, 27845852  
7995421787, 7093445852 Email : parklinediagnostics@gmail.com www.parklinediagnostics.com

## TEST REPORT

Name : Mr . K VIGNESH [177905]  
Age / Gender : 30 Years / Male  
Ref.By : Medi Wheel  
Req. No : BIL2021402

TID : UMR0788749  
Registered on : 14-May-2022 10:06 AM  
Reported On : 14-May-2022 12:54 PM

### DEPARTMENT OF ULTRASOUND Ultrasound Whole Abdomen

**LIVER** : Normal in size and increased echotexture. No focal lesions.  
No IHBD /CBD dilatation. Portal vein is normal in size.

**SPLEEN** : Normal in size and echotexture. No focal lesion seen.

**GALL BLADDER** : Well distended. No sludge / gall stones. 2 Polyps in anterior wall measuring 3 - 4 mm.  
Gall bladder -Wall thickness is normal.  
No pericholecystic oedema.

**PANCREAS** : Normal in size and echotexture.No calcification / sol.  
Pancreatic duct is normal. No peripancreatic fluid collection.

**RIGHT KIDNEY** : 10.84 x 4.99 cms.  
Normal in size and echotexture.  
Cortical thickness is normal.  
No evidence of calculi / sol.  
Pelvi calyceal system is normal.

**LEFT KIDNEY** : 10.89 x 4.72 cms.  
Normal in size and echotexture.  
Cortical thickness is normal.  
No evidence of calculi / sol.  
Pelvi calyceal system is normal.

**URINARY BLADDER** : Well distended. Normal ii contour.  
Wall thickness is normal. No calculus / sol.

**PROSTATE** : Normal in size and echotexture.  
No calcification / sol.  
No pre or para aortic adenopathy / ascites noted.

**IMPRESSION** : Grade I fatty liver.

Gall bladder polyps.

Clinical correlation

  
**Dr. PRAJAKTA SUKHADEVE**  
DNB RADIOLOGY  
Reg. No. 68493

The Test marked with\*are not accredited by NABL

**Lab Timings (Weekdays)** : 7.00 am to 8.30 pm  
**Sundays & Holidays** : 7.00 am to 1.00 pm

**Radiologists Timings (Weekdays)** : 7.30 am to 1.30 pm  
& 5.45 pm to 7.45 pm  
**Sundays & Holidays** : 7.30 am to 9.30 am

Page:1 of 1



# PARKLINE DIAGNOSTICS PVT. LTD.

L.G. 3, 4 & 5, Bhuvana Towers, S.D. Road, Secunderabad - 500 003 Tel : 040-42038139, 27845852  
7995421787, 7093445852 Email : parklinediagnostics@gmail.com www.parklinediagnostics.com

## TEST REPORT

Name : Mr . K VIGNESH [177905]  
Age / Gender : 30 Years / Male  
Ref.By : Medi Wheel  
Req. No : BIL2021402

TID : UMR0788749  
Registered on : 14-May-2022 10:06 AM  
Reported On : 14-May-2022 12:20 PM

### X-RAY CHEST PA VIEW

Lung fields are clear.

Cardia is normal.


Hila are normal.

C P angles are free.

Bony cage is normal.

Soft tissues are normal.

IMPRESSION : NORMAL CHEST X-RAY

  
Dr. PRAJAKTA SUKHADEVE  
DNB RADIOLOGY  
Reg. No. 68493

The Test marked with\*are not accredited by NABL

Lab Timings (Weekdays) : 7.00 am to 8.30 pm  
Sundays & Holidays : 7.00 am to 1.00 pm

Radiologists Timings (Weekdays) : 7.30 am to 1.30 pm  
& 5.45 pm to 7.45 pm  
Sundays & Holidays : 7.30 am to 9.30 am

Page:1 of 1



ID: 2021402  
MR.K.VIGNESH  
Male 30Years

14-05-2022 10:27:51 AM

CARDIART

HR : 72 bpm  
P : 121 ms  
PR : 152 ms  
QRS : 104 ms  
QT/QTc : 375/411 ms  
P/QRS/T : 58/-1/50 °  
RV5/SV1 : 1.357/0.355 mV

Diagnosis Information:

Sinus Rhythm  
\*\*\*Normal ECG\*\*\*

Dr. SAMEER G. VANKAR  
MD., D.M.  
Consultant Interventional Cardiologist  
Reg. No. 8245



Report Confirmed by:

REAL TIME ECG REPORT  
PATIENT SUMMARY REPORT

NE DIAGNOSTICS PVT.LTD

: 2121402  
: MR K VIGNESH  
EX : 30 / MALE

HEIGHT (cm) : 177  
WEIGHT (kg) : 97  
PROTOCOL : BRUCE

REF. BY : MEDIWHEEL  
DONE BY : DR SAMEER G VANAKAR  
TECHNICIAN : G.M.SURESH

5-2022, 10:44:  
C

ISTORY :

ATION :

OF TEST : Routine Check Up.

CTOR : None.

Y : Very Active.

INVESTIGATION : E C G

N FOR TERMINATION : Dyspnea.

SE TOLERANCE : Moderate ( < 10 METS ).

SE INDUCED ARRHYTHMIAS : No.

RESPONSE : Normal.

IO RESPONSE : Normal.

IMPRESSION :

OMMENTS : *TMT negative*

*[Signature]*  
**DR. SAMEER G. VANAKAR**  
D.M.  
Consultant Interventional Cardiologist  
Reg.No.8245

Confirmed By : \_\_\_\_\_

Signature

