

 

 **இந்திய அரசாங்கம்**
Government of India

காடல்சுவரி
Katteswari

கந்தை பன்னீர்செல்வம்
முனுசாமி
Father PANEERSELVAM
MUNUSAMY

பிறந்த நாள் / DOB 15/06/1992
பெண்பால் / Female



7498 7940 0073

எனது ஆதார், எனது அடையாளம்

J. K. K. I.

 
 **ஆதார்**

உத்தியோகத்திற்கான அனைத்து அமைப்புகளின்
Unique Identification Authority of India

முகவரி D/O பன்னீர்செல்வம்
எண் 240, ரோடு தெரு,
கிழமட்டை, அனுகவுர்,
திருவண்ணாமலை செய்யார்
தமிழ் நாடு. 604401

Address: D/O PanneerSelvam, No
240, Road Sireet, Kizhmittai,
Anukkavoor, Tiruvannamalai,
Cheyyar, Tamil Nadu, 604401

7498 7940 0073

 help@uidai.gov.in

 www.uidai.gov.in



MURUGAN HOSPITALS

HEALING HANDS



LAB REPORT

Patient Name : Mrs. KOTTEESWARI
Age / Gender : 29-Years / Female
UHID ID : MH20210029949
Doctor Name : Dr. ARUN PRAKASH

OP Report No. : INVA2101802
Bill No. : INV2102842
Sample Date : 04/08/2021 - 09:30 AM
Report Date : 04/08/2021 - 08:38 PM

Test Name	Result	Units	Reference Interval
<u>HAEMATOLOGY</u>			
Complete Blood Cell Count(CBC)			
HAEMOGLOBIN	14.6	gms/dl	male :13.0 - 17.0 female :12.0 - 15.0
PACKED CELL VOLUME	44.6	%	male : 40 - 50 female : 36 - 46
RBC COUNT	<u>5.07</u>	millions cells/cu.mm	female: 3.8 - 4.8 male : 4.5 - 5.5
TOTAL WBC	8,500	Cells/Cumm	4,000 - 11,000
Differential Count			
NEUTROPHILS	62	%	40 - 65
LYMPHOCYTES	32	%	30-50
EOSINOPHILS	04	%	01-06
MONOCYTES	02	%	1-10
BASOPHILS	00	%	0-2
ESR 60 MTS	07	mm	5 - 20
PLATELET COUNT	2.16	Lakhs/cumm	1.5 - 4.5
MCV	87.6	fL	76 - 96
MCH	28.7	pg	27 - 32
MCHC	32.8	gms/dl	30 - 36

INTERPRETATION: Test done on automated three part cell counter, all abnormal results are reviewed and confirmed microscopically.

BLOOD GROUPING & RH TYPING " O " POSITIVE



MURUGAN HOSPITALS

HEALING HANDS



LAB REPORT

Patient Name : Mrs. KOTTEESWARI
 Age / Gender : 29-Years / Female
 UHID ID : MH20210029949
 Doctor Name : Dr. ARUN PRAKASH

OP Report No. : INVA2101802
 Bill No. : INV2102842
 Sample Date : 04/08/2021 - 09:30 AM
 Report Date : 04/08/2021 - 08:38 PM

Test Name	Result	Units	Reference Interval
BIO CHEMISTRY			
BLOOD SUGAR FASTING	60	mgs/dl	70-110
BLOOD SUGAR POST PRANDIAL	<u>73</u>	mgs/dl	80- 160
SERUM URIC ACID	5.3	mg/dl	male 3.1-7.0 , female 2.5-5.6
LIPID PROFILE			
TOTALCHOLESTEROL	105	mg/dl	< 200
TRIGLYCERIDE	87	mg/dl	< 150
HDL	40	mg/dl	35 - 80
VLDL	17	mg/dl	2 to 30
LDL	48	mg/dl	<130
CHOLESTEROL/ HDL RATIO	2.6	mg/dl	

Healing Hearts and Lives

264/125, Kilpauk Garden Road, Kilpauk, Chennai - 600 010.
 Phone : +91 44 4644 8989 / 75500 53335 | Email : muruganhosp@gmail.com
 Website : www.muruganhospitals.in



MURUGAN HOSPITALS

HEALING HANDS



LAB REPORT

Patient Name : Mrs. KOTTEESWARI
 Age / Gender : 29-Years / Female
 UHID ID : MH20210029949
 Doctor Name : Dr. ARUN PRAKASH

OP Report No. : INVA2101802
 Bill No. : INV2102842
 Sample Date : 04/08/2021 - 09:30 AM
 Report Date : 04/08/2021 - 08:38 PM

Test Name	Result	Units	Reference Interval
-----------	--------	-------	--------------------

LIVER FUNCTION TEST

BILLIRUBIN(TOTAL)	1.0	mg/dl	0.0 -1.0
BILLIRUBIN(DIRECT)	0.3	mg/dl	0.1- 0.30
BILLIRUBIN(INDIRECT)	0.7	mg/dl	0.2-0.8
SGOT	30	IU/L	0-38
SGPT	16	IU/L	0.0-40
ALKALINE PHOSPHATASE	49	IU/L	40-140
TOTAL PROTEIN	7.9	gm/dl	6.6-8.7
ALBUMIN	4.6	gm/dl	3.5 - 5.5
GLOBULIN	3.3	gm/dl	2.0-3.5
A/G RATIO	1.3		
HBA1C	4.7	%	normal: <6.0 good control: 6.1-7.0 fair control: 7.1- 8.0 poor control:8.1 -10.0 unsatisfactory: >10.0

Healing Hearts and Lives

264/125, Kilpauk Garden Road, Kilpauk, Chennai - 600 010.
 Phone : +91 44 4644 8989 / 75500 53335 | Email : muruganhosp@gmail.com
 Website : www.muruganhospitals.in



MURUGAN HOSPITALS

HEALING HANDS



LAB REPORT

Patient Name : Mrs. KOTTEESWARI
 Age / Gender : 29-Years / Female
 UHID ID : MH20210029949
 Doctor Name : Dr. ARUN PRAKASH

OP Report No. : INVA2101802
 Bill No. : INV2102842
 Sample Date : 04/08/2021 - 09:30 AM
 Report Date : 04/08/2021 - 08:38 PM

Test Name	Result	Units	Reference Interval
<u>CLINICAL PATHOLOGY</u>			
URINE SUGAR (F)	NIL		
URINE ROUTINE			
COLOUR	PALE YELLOW		
APPEARANCE	CLEAR		
REACTION	ACIDIC		
SUGAR	NIL		
ALBUMIN	NIL		
DEPOSITES			
PUS CELLS	2 - 3	/ HPF	
EPI CELLS	1 - 2	/ HPF	
RBC COUNT	NIL	/ HPF	
CAST	NIL		
CRYSTALS	NIL		
OTHERS	NIL		
<u>ENDOCRINOLOGY</u>			
T3	1.020	ng/ml	0.52-1.85
T4	9.806	ug/dl	5.0 -13.0 ug/dl
TSH	2.500	uIU/ml	0.39 - 6.16 uiu/ml

MALATHI

Verified by

*** End of Report ***



Authorized Signature

Healing Hearts and Lives

264/125, Kilpauk Garden Road, Kilpauk, Chennai - 600 010.
 Phone : +91 44 4644 8989 / 75500 53335 | Email : muruganhosp@gmail.com
 Website : www.muruganhospitals.in

MURUGAN HOSPITALS

HEALING HANDS



LAB REPORT

Reg.ID : I - 26776
Patient Name : MRS. KOTTESHWARI J
Contact No : -
Age : 29 (Female)
Referral : DR. ARUN PRAKASH S.
Source : MURUGAN HOSPITALS
Report ID : 34653

Reg. Date : Aug 04, 2021, 05:23 p.m.
Sample Date : Aug 04, 2021, 05:28 p.m.
Report Date : Aug 04, 2021, 06:25 p.m.
Print Date : Aug 04, 2021, 08:40 p.m.
Sample ID : 
1921080146

Test Description	Value(s)	Reference Range
------------------	----------	-----------------

TEST REPORT

CLINICAL PATHOLOGY

STOOL ANALYSIS

MACROSCOPIC EXAMINATION

Colour : Brownish
Consistency : Semisolid
Reaction (pH) : Alkaline
Mucus : Absent
Blood : Absent

MICROSCOPIC EXAMINATION

Pus cells : 1-2/hpf
Epithelial cells : Nil
Rbc : Nil
Ova : Nil
Cyst : Nil
Trophozoites : Nil
Others : Bacteria present

END OF REPORT

Dr. PAVITHRA, MD.
Pathologist
Reg. No. 28996
Dr. Hema Vaneeswari. C., MD
CONSULTANT PATHOLOGIST

Note: All Lab test values are subjective and may have variation in context to age, gender and clinical status. The reference values given are a guidance, all variations in test values are to be interpreted with clinical correlation.
Healing Hearts and Lives

264/125, Kilpauk Garden Road, Kilpauk, Chennai - 600 010.
Phone : +91 44 4644 8989 / 75500 53335 | Email : muruganhosp@gmail.com
Website : www.muruganhospitals.in



MURUGAN HOSPITALS

HEALING HANDS



SCAN REPORT

NAME: MRS.KOTTEESHWARI
AGE / SEX : 29Y/FEMALE
CONSULTAN: DR. ARUN PRAKASH

UHID : 29949/2021/MH
OP NO : OUTPATIANT
DATE : 04.08.2021

CHEST XRAY PA VIEW

- Increased bronchovascular markings
- Cardio – costophrenic angle normal

IMPRESSION :

- Increased bronchovascular markings

BHUVANAIDMRD
BHUVA Reem No: 81201
Fci Radiologist
MURUGAN HOSPITALS
No: 264/125, Kilpauk Garden Road,
Chennai - 600 010.
600 010
CONSULTANT RADIOLOGIST

Healing Hearts and Lives

264/125, Kilpauk Garden Road, Kilpauk, Chennai - 600 010. Phone : +91 44 2644 8989 / 26440519
Email : admin@muruganhospitals.in | Website : www.muruganhospitals.in

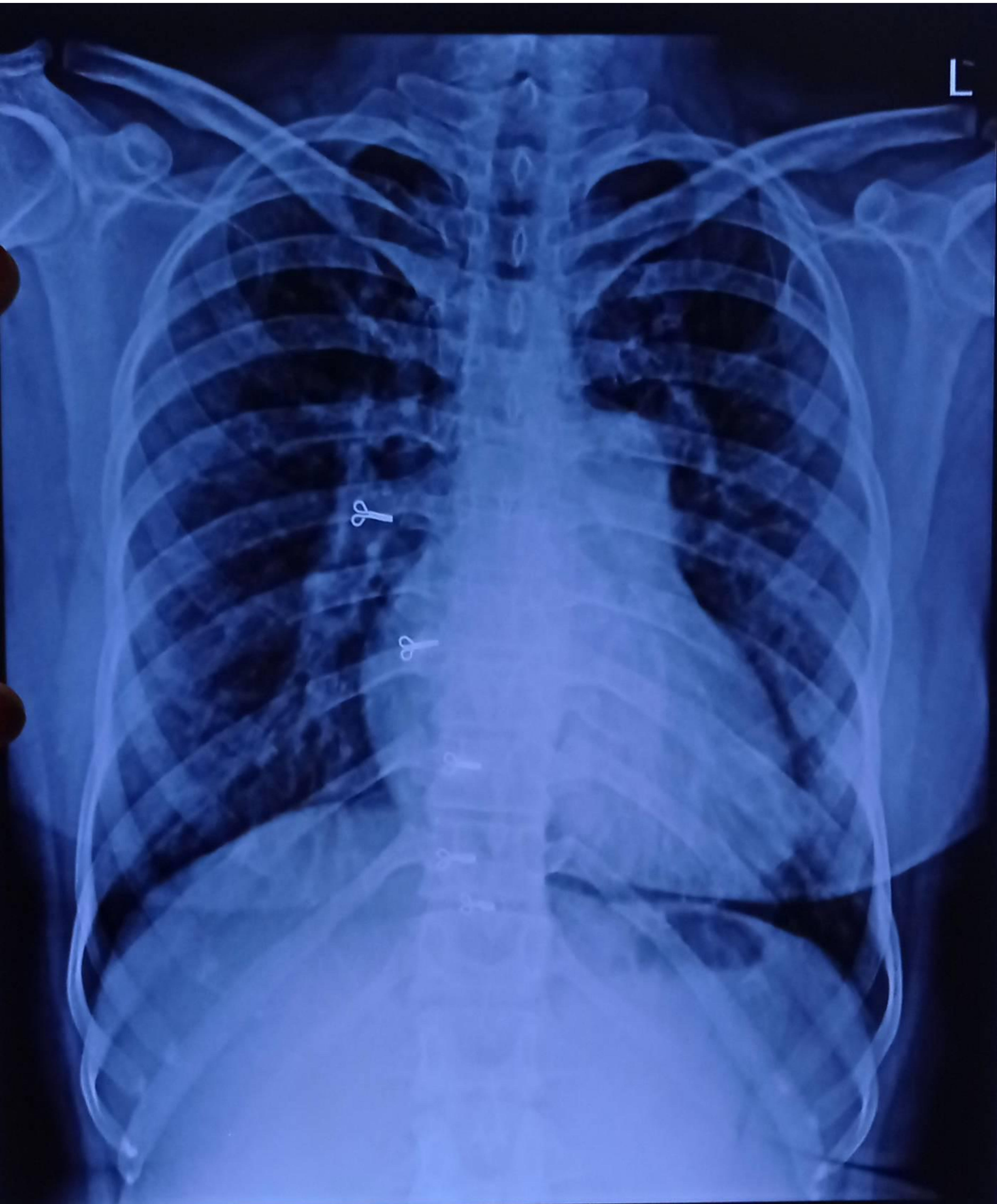

MRS.KOTTESWARI 29YRS 29949 CHEST-PA 04-08-2021

MURUGAN HOSPITALS, KILPAUK,CHENNAI-10 PH NO:+91 44 2644 8989 / 2644 0519



ID : 2108040007
 Name : MR KOTEEESWARI
 Sex : Female
 Divisions :

Data Time : 2021-08-04 09:39
 Age : 29
 BP : 110/70 mmHg
 Bed No. :

Hospital : MURUGAN HOSPITALS
 Height : 152 cm
 Weight : 53 kg
 Hospital No. :

Minnesota Code
 7-2-0
 4-1-0 (V3)
 4-2-0 (V5)
 4-5-0 (I1)
 5-2-1 (V5)

Diagnosis Info
 800: Sinus Rhythm
 504: CRBBB (Complete Right Bundle Branch B)
 633: ST-T Abnormality (V5)
 306: Right Ventricular Hypertrophy

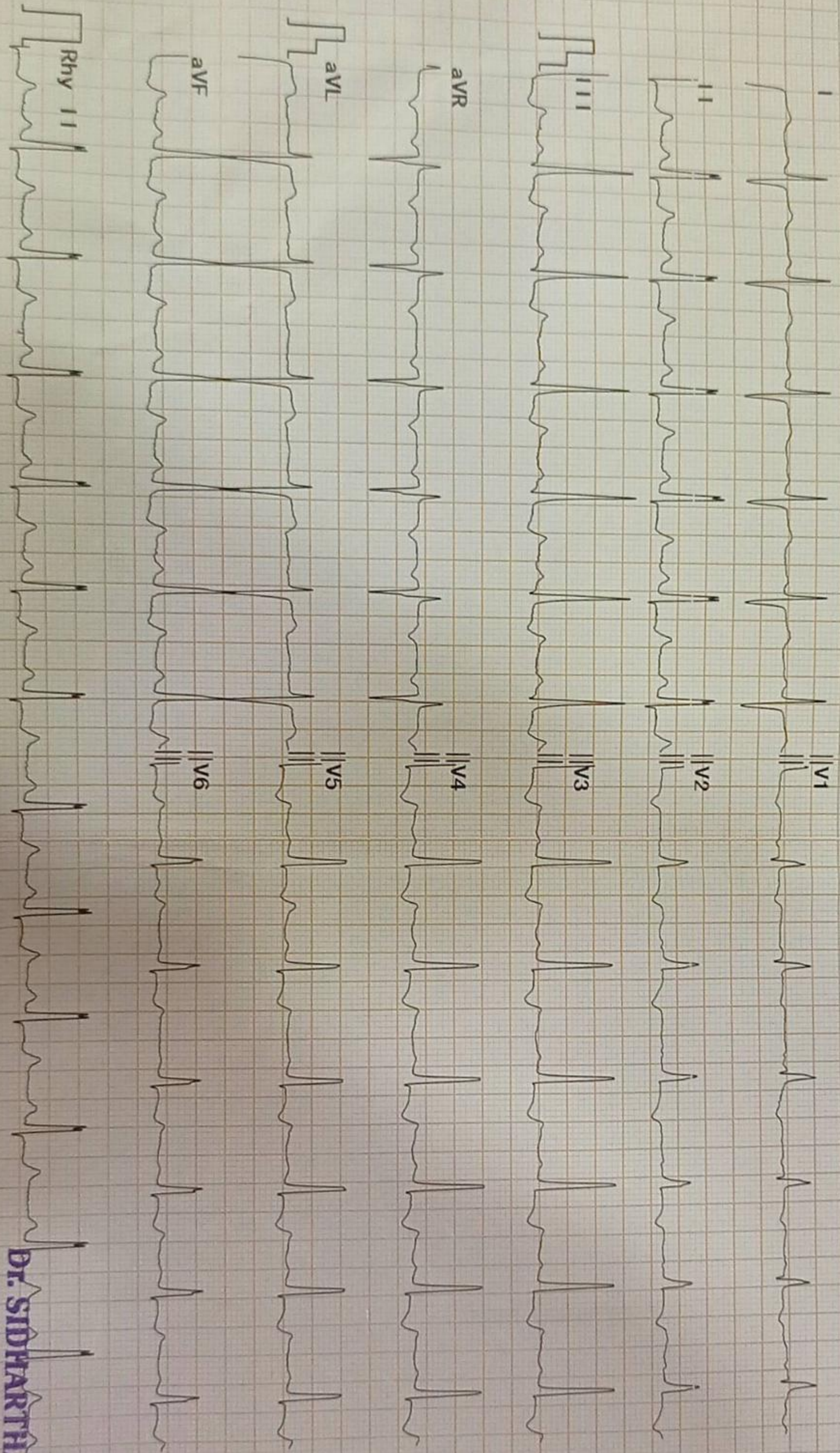

Diagnosis for reference, ask your doctor to confirm
 AUTO PRINT 6X2+1R 80bpm 10/5mm/mV 0.50Hz-25Hz AC 50Hz 25 mm/sec Confirmed By:

DR. SIDHARTHAN, MD, DM.
 Consultant Cardiologist

Req. No.: 62979

J. Vaid



MURUGAN HOSPITALS

HEALING HANDS



SCAN REPORT

NAME : MRS. J. KOTTEESHWARI
AGE / SEX : 29Y / FEMALE
CONSULTANT: DR. ARUN PRAKASH

UHID NO : MH20210029949
OP/ NO : OP
DATE : 04.08.2021

ULTRASOUND SCAN OF ABDOMEN

LIVER: Normal in size and measures - 12.5 cm and normal in echotexture. No focal lesions are seen. No dilatation of intra-hepatic biliary radicals present. Hepatic veins and IVC appear normal. Portal vein is normal in caliber. Common bile duct is normal in caliber.

GALL BLADDER: Partially distended.

PANCREAS: Normal in size and echotexture. No focal lesions are seen. No evidence of calculi or calcifications. No evidence of pancreatic duct dilation.

PARA AORTIC AREAS: Aorta and IVC appear normal. No evidence of para aortic lymphadenopathy.

SPLEEN: Normal in size and measures - 9.6 cm. Normal in echotexture. No evidence of focal lesions.

RIGHT KIDNEY : Measures 9.2 x 3.4 cm and is normal in size and echotexture. Cortico medullary differentiation is well maintained. There is no hydronephrosis or mass.

LEFT KIDNEY: Measures 9.0 x 2.9 cm and is normal in size and echotexture. Cortico medullary differentiation is well maintained. There is no hydronephrosis or mass.

Healing Hearts and Lives

264/125, Kilpauk Garden Road, Kilpauk, Chennai - 600 010. Phone : +91 44 2644 8989 / 26440519
Email : admin@muruganhospitals.in | Website : www.muruganhospitals.in



MURUGAN HOSPITALS

HEALING HANDS



ECHO CARDIOGRAM REPORT

NAME: MRS.KOTTEESHWARI

UHID NO: MH20210029949

AGE&SEX : 29/FEMALE

OP/PATIENT: OP

CONSULTANT: DR.ARUN PRAKESH

DATE : 04-08-2021

2D PLAX (mm)

RV - 30mm
AO - 28mm
LA - 31mm

COLOR DOPPLER

Normal

M-Mode (mm)

IVSD - 08mm
PWD - 06mm
LVD - 39mm
LVS - 23 mm
EF - 72 %
FS - 41%

DOPPLER (m/sec)

MITRAL E - 0.6 m/s
MITRAL A - 0.6 m/s
PULMONARY - 1.2m/s
AORTIC - 1.3 m/s
TRICUSPID - 0.6 m/s
TRPG - 53 m/s

IMPRESSION:

OS ASD (15mm) left to Right shunt.

Normal Biventricular function.

RA/RV dilated

Sever pulmonary hypertension

No pericardial effusion

No clot/vegetation.

Dr. SIDHARTHAN, MD.,DM.,
Consultant Cardiologist

DR.SIDHARTHAN MD.,DM.,

Healing Hearts and Lives

264/125, Kilpauk Garden Road, Kilpauk, Chennai - 600 010.

Phone : +91 44 2644 8989 / 4644 8989 | Mob. : 7550053335 | Email : muruganhosp@gmail.com

Website : www.muruganhospitals.in



MURUGAN HOSPITALS

HEALING HANDS

Mrs. Kateshwari 29/F

patient came for general dental
check up. There is no deformities in her teeth.
Everything is normal.



V. J. [Signature]
MURUGAN HOSPITALS



MURUGAN HOSPITALS
HEALING HANDS

Date : 04/08/2021

NAME OF PATIENT : MRS.J.KOTTEESHWARI

AGE : 29/ Y/FEMALE

Nil visual complaints

O/E

V/A

OD : 6/6 N6

OS : 6/6 N6

Within normal limits in both eyes.

IMPRESSION :

- Nil ophthalmic problem



Medical Officer

264/125, Kilpauk Garden Road, Kilpauk, Chennai - 600 010.

☎: +91 44 2644 8989 / 26440519 / 75500 53335 email : admin@muruganhospitals.in

Website : www.muruganhospitals.in



PK SKIN CITY

PK SKIN CITY

DR. M. PREM KUMAR. M.D(DVL).TDS.,
Consultant Dermatologist | Celebrity Cosmetologist
Trained Dermatologist (Stanley Medical College)
☐ 9787891988

160

04/08/2021

PROCEDURES OFFERED

- Skin Whitening / Rejuvenation (Glowing Skin)
- Chemical Peels (Kollywood, Hollywood, Party - Instant Glow)
- Lasers - Acne Scar Removal
Tattoo Removal
Hair Removal
- Platelet Rich Plasma (PRP)
Hair Growth
Skin Rejuvenation
- Skin Tightening / Anti-Ageing.
- Wrinkle Removal
- Sagging Breast / Thighs
- Cool Sculpting (Permanent Weight Reduction)
- Pigmentation Removal
- Growth Factors For Skin, Hair
- Fillers
- Botox

SURGERIES :

- Skin Tag Removal
- Wart Removal
- Mole Removal
- Hair Transplant
- Vitiligo Surgery
- Lipoma Removal

Mrs. Kondeewari

29.yr/F

Came for general examination of skin

O/E Skin - Xerosed @

Hair - @ - Normal

Nails - Normal

Genitals - Normal

- H/o mild whitish discharge

H/o atopy in family
H/o DM @
H/o use of scrub @

Skin of anterior aspect of arm & back
↓
Hyperpigmentation @

Δ:- Xerosis & Cutaneous
amyloidosis.

Adv:-
① Dermadew Aloe lotion q/A
✓-✓-✓-✓
② Dermadew Baby soap q/A
✓-0-0-

MURUGAN HOSPITAL, KILPAUK.

SHIVAMANI PHARMACY



SHIVAMANI

No : 15th Block Shop, Ground Floor, Bollineni Hillside, Pallikuda Salai, Chennai - 600 126.
Phone : 9789944739 / 90878 78724. Email : bollineni.shivamani Pharmacy@gmail.com

DERMADREW ALOE LOTION

✓ - ✓

DERMADREW BABY SOAP

✓ - ✓

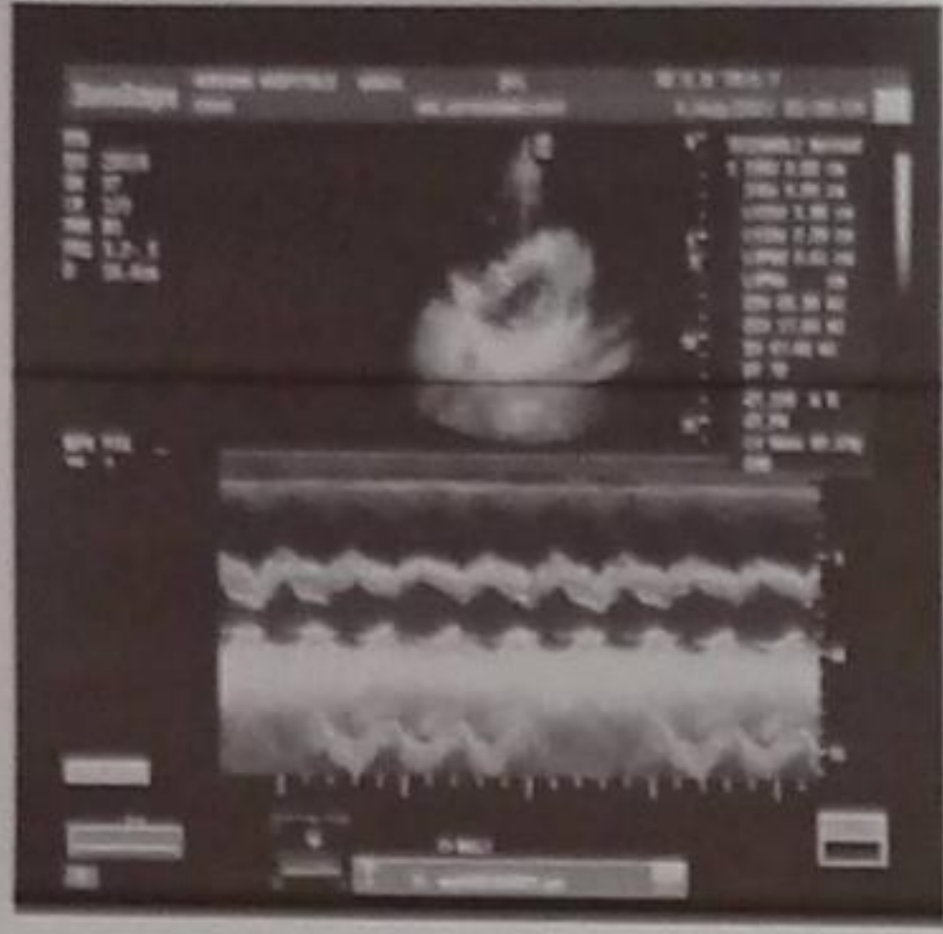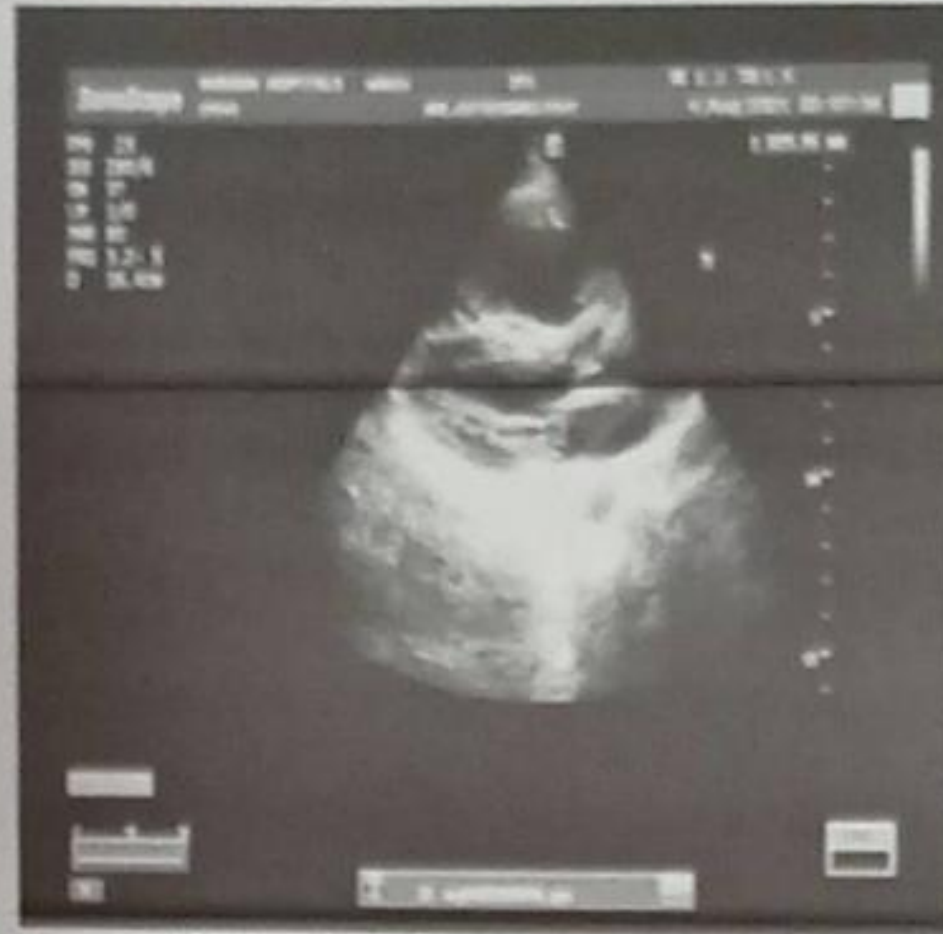

Mrs - Kotreeswari USG-Abdomen

