

Patient Name: ROY SUSHOVAN

Date and Time: 31st Jul 21 9:53 AM

Patient ID: 2121234659

Age **30 10 28**  
 years months days

Gender **Male**

Heart Rate **81 bpm**

**Patient Vitals**

BP: NA

Weight: NA

Height: NA

Pulse: NA

Spo2: NA

Resp: NA

Others: \_\_\_\_\_

**Measurements**

QSRD: 76 ms

QT: 348 ms

QTc: 404 ms

PR: 152 ms

P-R-T: 46° 49° 23°



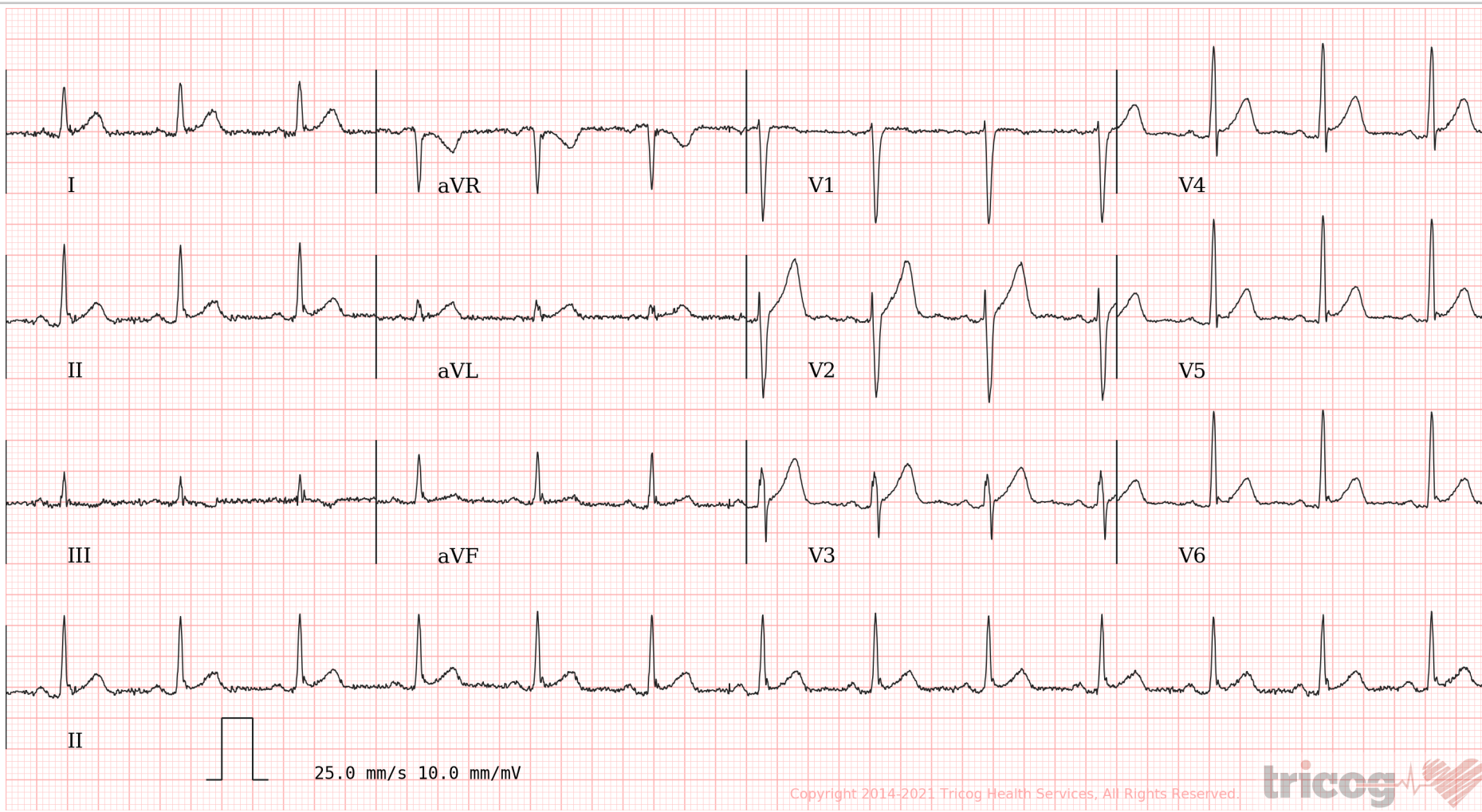

Copyright 2014-2021 Tricog Health Services, All Rights Reserved.



**ECG Within Normal Limits: Sinus Rhythm, Normal Axis. Please correlate clinically.**

REPORTED BY

*Adrita Banerjee*

Dr. Adrita Banerjee  
 MBBS,MD (Medicine)

Reg.G-54078