 **सर्वोच्च न्यायालय**
GOVERNMENT OF INDIA

Saharsh Satish Agrawal
Date of Birth/DOB: 12/12/1993
Male/ MALE




Issue Date: 05/03/2012

6764 2846 3706
VID: 9126 2924 5567 6760

मेरा आधार, मेरी पहचान


6764 2846 3706
VID: 9126 2924 5567 6760
मेरा आधार, मेरी पहचान

6764 2846 3706
VID: 9126 2924 5567 6760
मेरा आधार, मेरी पहचान

1947 |  help@uidai.gov.in | www.uidai.gov.in

6764 2846 3706


VID : 9126 2924 5567 6760

Unique Identification Authority of India

UIDAI

Download Date: 02/02/2022

 Address: Of Satish Agrawal, G- 302 - SHREE
C/O: SONI RESIDENCY, WAGHODIA ROAD, OPP
AKSHAR RESIDENCY, WAGHODIA ROAD, OPP
GAYATRI SHAKTIPITH TEMPLE, PAVLEPUR,
Anhol, Vadodra,
Gujarat - 390019



Saharsh Agrawal <saharshagrawal121293@gmail.com>

Health Check up Booking Confirmed Request(bobE9177), Package Code-PKG10000227, Beneficiary Code-78090

1 message

Mediwheel <customercare@policywheel.com>

Wed, Mar 23, 2022 at 4:08 PM

To: "saharshagrawal121293@gmail.com" <saharshagrawal121293@gmail.com>

Cc: Mediwheel CC <customercare@mediwheel.in>, Mediwheel CC <mediwheelwellness@gmail.com>



Mediwheel
...Your wellness partner



011-41195959

Email:wellness@mediwheel.in

Dear **MR. AGRAWAL SAHARSH SATISH**,

Please find the confirmation for following request.

Booking Date : 04-03-2022

Package Name : Medi-wheel Full Body Health Checkup Male Below 40

Name of Diagnostic/Hospital : Savita Superspeciality Hospital

Address of Diagnostic/Hospital : Parivar Char Rasta, Dabhoi - Waghodia Ring Rd, Sarthi Nagar 2, Kendranagar,

Contact Details : 7574078561

City : Vadodara

State : Gujarat

Pincode : 390019

Appointment Date : 26-03-2022

Confirmation Status : Confirmed

Preferred Time : 9:00am-11:00am

Comment : Appointment time - 9:30 am

Instructions to undergo Health Check:

1. Please ensure you are on complete fasting for 10-To-12-Hours prior to check.
2. During fasting time do not take any kind of medication, alcohol, cigarettes, tobacco or any other liquids (except Water) in the morning.
3. Bring urine sample in a container if possible (containers are available at the Health Check centre).
4. Please bring all your medical prescriptions and previous health medical records with you.
5. Kindly inform the health check reception in case if you have a history of diabetes and cardiac problems.

For Women:

1. Pregnant Women or those suspecting are advised not to undergo any X-Ray test.
2. It is advisable not to undergo any Health Check during menstrual cycle.

Request you to reach half an hour before the scheduled time.

In case of further assistance, Please reach out to Team Mediwheel.



Examination By Physician

Name: SAHARSH S AGRAWAL

Age: 28/M

Reg.No:20220311284

Do: 26/03/2022

Physical Examination:

Height: 161/CM

Weight :60/KG

PULSE: 75/MIN

Temperature: NORMAL

BP:142/104mmHg

BMI: 23.147

Chif Complaint: C/O WEIGHT LOSS

Past Histiry: P/HO - HAEMORRIDECTOMY (APRIL 2021)

General Examination:NAD

Systemic Examination: NAD

Investigation: NAD

Others: NAD

Advice: REGULAR EXERCISE

HIGH PROTEIN DIET

DR ABHISHEK SHARMA





Examination By Ophthalmologist

Name: SAHARSH S AGRAWAL

Age/Sex: 28/M

Reg No: 20220311284

DOE: 26/03/2022

Present Complaints: NILL

Medical History: NILL

Examination Of Eye: Right LEFT

External Examination : WNL WNL

ANTI SEG EXAMINATION:- DRY EYE +

Applanation :

Fundus:

Without Glass Distant Vision: WNL WNL

Near Vision: WNL WNL

With Glass Distant Vision: 6/6 WITH -1.25DSPH 6/6 WITH -1.25DSPH

Near Vision: N6 N6

Colour Vision (With Ishihara Chart): WNL

Impression : NILL

Advice: EYE TEARS GEL EDS 1 DROPS TDS

LACRIGEL EYE OINT 1HS

DR CHETAN CHAUHAN






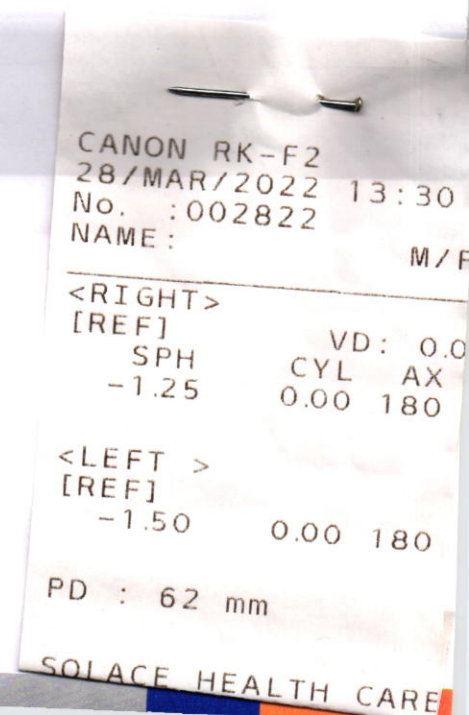

Patient Name : SAHARSH SATISH AGRAWAL	Sample No. : 20220320452
Patient ID : 20220311284	Visit No. : OPD20220324304
Age/Sex : 28y/Male	Call. Date : 26-Mar-2022 09:40
Consultant : DR ABHISHEK G SHARMA	S. Coll. Date : 26-Mar-2022 12:46
Ward : -	Report Date : 26-Mar-2022 13:50

CBC, ESR

Investigation	Result	Normal Value
Hemoglobin :	13.2 gm/dl [L]	13.5 to 18.0 gm/dl
P.C.V. :	43.4 %	42.0 to 52.0 %
M.C.V. :	62.4 fL [L]	78 to 100 fL
M.C.H. :	19.0 pg [L]	27 to 31 pg
M.C.H.C. :	30.4 g/dl [L]	32 to 36 g/dl
RDW :	12.2 %	11.5 to 14.0 %
RBC Count :	6.96 X 10 ⁶ / cumm [H]	4.7 to 6.0 X 10 ⁶ / cumm
Polymorphs :	69 %	38 to 70 %
Lymphocytes :	27 %	15 to 48 %
Eosinophils :	02 %	0 to 6 %
Monocytes :	02 % [L]	3 to 11 %
Basophils :	00 %	0.0 to 1.0 %
Total :	100	< 100 > 100
WBC Count :	8400 /cmm	4000 to 10000 /cmm
Platelets Count :	233000 /cmm	1,50,000 to 4,50,000 /cmm
ESR - After One Hour :	08 mm/hr	1 to 13 mm/hr
P/S :		



Patient Name :	SAHARSH SATISH AGRAWAL	Sample No. :	20220320452 
Patient ID :	20220311284	Visit No. :	OPD20220324304
Age/Sex :	28y/Male	Call. Date :	26-Mar-2022 09:40
Consultant :	DR ABHISHEK G SHARMA	S. Coll. Date :	26-Mar-2022 12:46
Ward :	-	Report Date :	26-Mar-2022 13:50

Blood Group

Investigation	Result	Normal Value
BLOOD GROUP :		
ABO	B	
Rh	Positive	

TFT (Thyroid Function Test)

Investigation	Result	Normal Value
TSH :	1.1 uIU/ml	0.25 - 5

HBA1C

Investigation	Result	Normal Value
Glycosylated Hb :	5.6 %	Near Normal Glycemia : 6 to 7 Excellent Control : 7 to 8 Good Control : 8 to 9 Fair Control : 9 to 10 Poor Control : > 10

Average Plasma Glucose of Last 3 Months : 114.02





TEST REPORT

Name	: SAHARSH AGRAWAL	Acc. ID	: 221006134
Age/Sex	: 28 Years / Male	Birthdate	: 26-Mar-2022 02:07 PM
Refd. By	: SAVITA SUPERSPECIALITY HOSPITAL	Status	: Final
Sample	: Serum	PassportNo:	: 26-Mar-2022 02:00 PM
Client Details	: SAVITA SUPERSPECIALITY HOSPITAL	Mobile	: 26-Mar-2022 02:07 PM
		Report Dt. Tm.	: 26-Mar-2022 03:06 PM

IMMUNOLOGY

Test Name	Result	Unit	Biological Ref. Interval
-----------	--------	------	--------------------------

T3 (Triiodothyronine) 1.42 ng/mL 0.97 - 1.69

CHEMILUMINESCENT MICROPARTICLE IMMUNOASSAY

- Thyroid function test is imperative to diagnose level of defect in thyroid dysfunction; primary/secondary or tertiary hypo or hyperthyroidism can be categorized leading to medical or surgical management accordingly.
- Mild elevation of TSH may be found in patients with subclinical hypothyroidism or non thyroidal illness.
- Significant elevation in TSH suggests inadequate thyroid hormone replacement if the dose has not been changed for at least six weeks and the patient has been taking medicines regularly.
- Thyroid antibody testing can be useful in subclinical hypothyroidism.

T4 (Thyroxine) 9.18 µg/dL 5.5 - 11.0

CHEMILUMINESCENT MICROPARTICLE IMMUNOASSAY

- Thyroid function test is imperative to diagnose level of defect in thyroid dysfunction; primary/secondary or tertiary hypo or hyperthyroidism can be categorized leading to medical or surgical management accordingly.
- Mild elevation of TSH may be found in patients with subclinical hypothyroidism or non thyroidal illness.
- Significant elevation in TSH suggests inadequate thyroid hormone replacement if the dose has not been changed for at least six weeks and the patient has been taking medicines regularly.
- Thyroid antibody testing can be useful in subclinical hypothyroidism.

----- End Of Report -----

This is an Electronically Authenticated Report.


Kinjal

Dr. Kinjal Patel
M. D. PATHOLOGY
GMC No. G-33123

Verified By
Auto

Dr. VIRAL A. PATEL
M. D. PATHOLOGY
GMC No. G-22658



Patient Name :	SAHARSH SATISH AGRAWAL	Sample No. :	20220320452 
Patient ID :	20220311284	Visit No. :	OPD20220324304
Age/Sex :	28y/Male	Call. Date :	26-Mar-2022 09:40
Consultant :	DR ABHISHEK G SHARMA	S. Coll. Date :	26-Mar-2022 12:46
Ward :	-	Report Date :	26-Mar-2022 13:50

RENAL FUNCTION TEST

Investigation	Result	Normal Value
Creatinine :	0.8 mg/dl	0.6 - 1.4 mg/dl
Urea :	11 mg/ dl	13 - 45 mg/dl
Uric Acid :	4.9 mg/dl	3.5 - 7.2 mg/dl
Calcium :	8.6 mg/dl	8.5 - 10.5
Phosphorus :	4.5 mg/dl	1.5 - 6.8





Patient Name : SAHARSH SATISH AGRAWAL

Sample No. : 20220320452



Patient ID : 20220311284

Visit No. : OPD20220324304

Age/Sex : 28y/Male

Call. Date : 26-Mar-2022 09:40

Consultant : DR ABHISHEK G SHARMA

S. Coll. Date : 26-Mar-2022 12:46

Ward : -

Report Date : 26-Mar-2022 13:50

LFT (Liver Function Test)

Investigation	Result	Normal Value
Total Bilirubin :	0.7 mg/dl	0.2 to 1.0 mg/dl
Direct Bilirubin :	0.3 mg/dl	0.0 to 0.2 mg/dl
Indirect Bilirubin :	0.4 mg/dl	0.0 to 0.8 mg/dl
AST (SGOT) :	36 U/L [H]	5 to 34 U/L
ALT (SGPT) :	48 U/L	0 to 55 U/L
Total Protein (TP) :	6.2 g/dL [L]	6.4 to 8.3, g/dl
Albumin (ALB) :	4.1 g/dl	3.5 to 5.2 g/dl
Globulin :	2.1 g/dl	2.3 to 3.5 g/dl
A/G Ratio :	1.95	
Alkaline Phosphatase (ALP) :	78 U/L	40 to 150 U/L
GAMMA GT. :	25 U/L	7 to 35 U/L



Patient Name : SAHARSH SATISH AGRAWAL

Sample No. : 20220320452



Patient ID : 20220311284

Visit No. : OPD20220324304

Age/Sex : 28y/Male

Call. Date : 26-Mar-2022 09:40

Consultant : DR ABHISHEK G SHARMA

S. Coll. Date : 26-Mar-2022 12:46


Ward : -

Report Date : 26-Mar-2022 13:50

Lipid Profile

Investigation	Result	Normal Value
Cholesterol (Chol) :	154 mg/dl	Low risk : < 200 Moderate risk : 200 - 239 High risk : > or = 240
Triglyceride :	86 mg/dl	Normal : < 150.0 Borderline high : 150 - 199 High : 200 - 499 Very High : > or = 500
HDL Cholesterol :	36 mg/dl [L]	Negative risk : >or = 60 High risk : < 40
LDL :	100.8 mg/dl [L]	131.0 to 159.0(N) < 130.0(L) > 159.0(H)
VLDL :	17.2 mg/dl	Up to 0 to 34 mg/dl
LDL/HDL Ratio :	2.8	Low risk : 0.5 to 3.0 Moderate risk : 3.0 to 6.0 Elevted level high > 6.0
Total Chol / HDL Ratio :	4.28	Low Risk : 3.3 to 4.4 Average Risk : 4.4 to 7.1 Moderate Risk : 7.1 to 11.0 High Risk : > 11.0
Total Lipids :	576 mg/dl	400 to 700 mg/dl




Patient Name :	SAHARSH SATISH AGRAWAL	Sample No. :	20220320452 
Patient ID :	20220311284	Visit No. :	OPD20220324304
Age/Sex :	28y/Male	Call. Date :	26-Mar-2022 09:40
Consultant :	DR ABHISHEK G SHARMA	S. Coll. Date :	26-Mar-2022 12:46
Ward :	-	Report Date :	26-Mar-2022 13:50

STOOL EXAMINATION

Investigation	Result	Normal Value
Quantity :	5 gm	
Colour :	Brown	
Consistency :	Semi Solid	
Mucus :	Absent	
Blood :	Absent	
Occult Blood :	Negative	
Pus Cells :	Occasional /hpf	
RBCs Cells :	Absent /hpf	
Epithelial Cells :	Absent /hpf	
Vegetable Cells :	Present	




Patient Name :	SAHARSH SATISH AGRAWAL	Sample No. :	20220320452 
Patient ID :	20220311284	Visit No. :	OPD20220324304
Age/Sex :	28y/Male	Call. Date :	26-Mar-2022 09:40
Consultant :	DR ABHISHEK G SHARMA	S. Coll. Date :	26-Mar-2022 12:46
Ward :	-	Report Date :	26-Mar-2022 13:50

Urine R/M

Investigation	Result	Normal Value
Quantity - :	10 ml	
Colour - :	Pale Yellow	
Reaction (pH) :	7.0	4.6-8.0
Turbidity :	Clear	
Deposit :	Absent	Absent
Sp.Gravity :	1.015	1.005-1.010
Protein :	Absent	Absent
Glucose :	Absent	Absent
Bile Salts :	Absent	Absent
Bile pigments :	Absent	Absent
Ketones :	Absent	Absent
Urobilinogen :	Absent	
Blood :	Absent	Absent
Pus Cells :	1-2 /hpf	0-5/hpf
Red Blood Cells :	Absent /hpf	Absent
Epithelial Cells :	1-2 /hpf	

Rate 78
PR 116
QRSD 84
QT 356
QTc 406

--AXIS--

P 51
QRS 46
T 39

12 Lead; Standard Placement





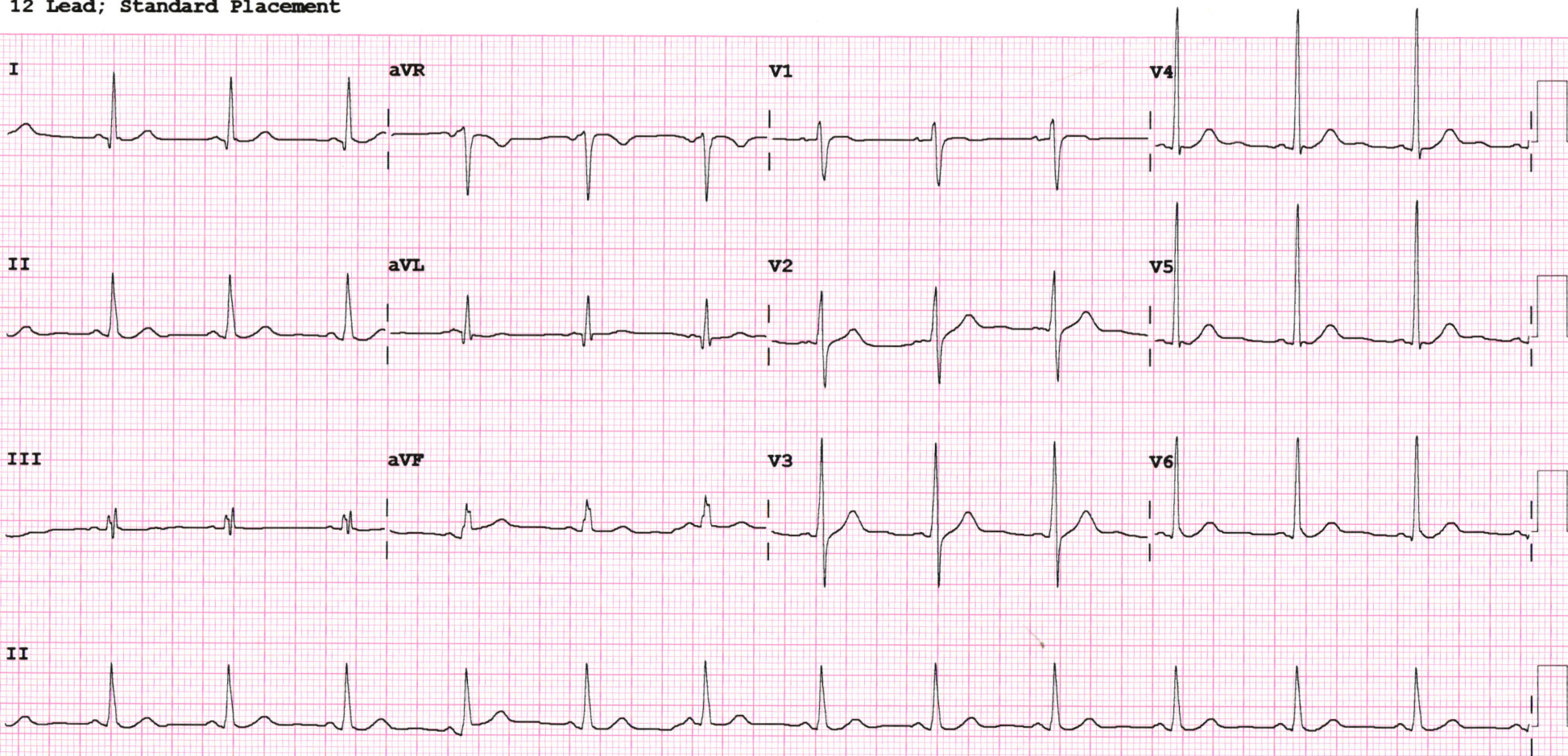

26/03/2022

SAHARSH AGRAWAL

28 YEARS/MALE

ULTRASONOGRAPHY OF ABDOMEN AND PELVIS

Liver shows normal size and echogenicity. No mass lesion detected.
PV, CBD and intrahepatic biliary radicals shows no dilatation.

The gall bladder is distended and show normal gall bladder wall thickness. There is no evidence of gallstones.

Pancreas appears normal in size and echotexture. No focal lesion.
Spleen appears normal in size and echo texture. SNo focal lesion.

Both kidneys show normal size, position and cortical echogenicity.
Corticomedullary differentiation is preserved on right side.
No calculus or hydronephrosis on either side.

The urinary bladder is distended and appears normal.
Prostate appears normal in size. No focal lesion.
No evidence of Lymphadenopathy or ascites seen.
No e/o dilated bowel loops seen.

CONCLUSION:

NO SONOGRAPHIC ABNORMALTY IS DETECTED.

DR SARJAN VASAVA,DMRD



26/03/2022

SAHARSH AGRAWAL

28 YEARS/MALE

CHEST X RAY PA VIEW

Both the lung fields appear normal.

Both costophrenic angles appear clear.

Cardiac silhouette appear normal.

Both hila appears normal.

Mediastinum and aorta appear normal.

Bony thorax appears normal.

No evidence of free gas seen under dome of diaphragm.

COMMENTS:

- **NORMAL BOTH LUNG FIELDS.**
- **NORMAL CARDIAC SIZE.**

Dr. Sarjan Vasava
DMRD