



(Medall Healthcare Pvt Ltd)

# SASH SELF REFERRAL FORM

Stick the Barcode here

78393137

## Customer Information

I, give consent to Medall Healthcare Pvt Ltd to perform the SASH Package investigation requested by me. I declare that **my age is 18 years or above 18 years** and I don't have any metal implants inside my body and don't have a pacemaker or stents. I am also aware that the blood tests are done in non-fasting (Random) Sample

Name: Mr/Ms/Mrs P. Sowmya

Company Name \_\_\_\_\_ Occupation \_\_\_\_\_

For Corporate customers only Employee id: \_\_\_\_\_ Department: \_\_\_\_\_

Date of Birth : 18/11/1992 or Age: 25 Gender:  Male  Female  
D D / M M / Y Y Y Y

Contact Number : \_\_\_\_\_ Pin Code \_\_\_\_\_

Email ID : \_\_\_\_\_

## Vitals Observations (to be filled by Medall team)

Place of service :  In store  Camp – (mention Location) \_\_\_\_\_

Height 155 Cms \_\_\_\_\_ feet \_\_\_\_\_ Inches

Waist 34 ~~25~~ Inches

Hip 42 Inches

Weight 72.3 Kgs

Fat 39.4 %

Visceral Fat 10.5 %

RM 1418 Cal

BMI 30.3

Body Age 48 Yrs

Systolic BP 106 mm/Hg

Diastolic BP 75 mm/Hg

(Always Ensure that the customer is relaxed and in sitting position while doing BP check)



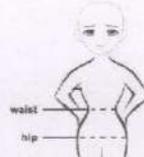

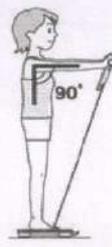

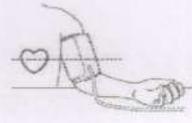

## Clinical History / Medicines Taken

Blank area for clinical history and medicines taken.

	Use Tobacco Products	Drink Alcohol
Never	<input type="checkbox"/>	<input type="checkbox"/>
Some days	<input type="checkbox"/>	<input type="checkbox"/>
Daily	<input type="checkbox"/>	<input type="checkbox"/>
Check in the appropriate box		

Date \_\_\_\_\_ Medall Employee Name & Id: \_\_\_\_\_

Report Language option (English is default)  Hindi  Kannada  Malayalam  Odiya  Tamil  Telugu

How did you come to know about SASH  Store Communication  Social Media  Friends /Family  Theatres  Radio  Posters  Others

I have verified and agree with all the data in this sheet. Customer Signature



# SPECTS WORLD™

"A Complete Multi Branded Optical Store for All Interests & Age Groups"

D.No. 26-6-5/1, Ganjamvari Street, Main Raod, Big Masjid Backside Road, KAKINADA - 533 001.

www.spectsworld.com

Date : 12.3.22

Contact Us : 90633 34444  
0884 - 6696669

Name : P. ~~Sowmya~~ Sowmya. Somanthi ..... Age: 25 ..... Gender : M/F

## PRESCRIPTION

RIGHT EYE			
	Sph.	Cyl.	Axis
Distant Vision		0.50	180°
ADD			

LEFT EYE			
	Sph.	Cyl.	Axis
Distant Vision		0.50	180°
ADD			

IPD

- Lens Advise**
- Type :  Single Vision
  - Material :  Resilens
  - Coating :  Hard coat
  - Tint :  White
  - Spl Lens :  High refractive index
  - Kryptok
  - Polycarbonate
  - Anti reflection coat
  - Sp2
  - Asperic
  - D-Bifocal/Executive
  - Glass
  - Blue cut
  - Photo grey
  - Digital
  - Progressive
  - Polarized
  - UV Protection
  - Special Tint
  - Contact Lens

Special Instructions : For Constant use / Near work only

Optician

HR	: 95	bpm
P	: 94	ms
PR	: 124	ms
QRS	: 71	ms
QT/QTc	: 350/440	ms
P/QRS/T	: 42/30/25	°
RV5/SV1	: 0.806/0.601	mV

Diagnosis Information:  
Sinus Rhythm  
Low Voltage (Chest Leads)

Report Confirmed by:

**DR. NEX SUMALATHA**  
M.B.B.S., D.C., (Cardi)  
Clinical Cardiologist  
Regd. 69460  
Cell: 8500009897



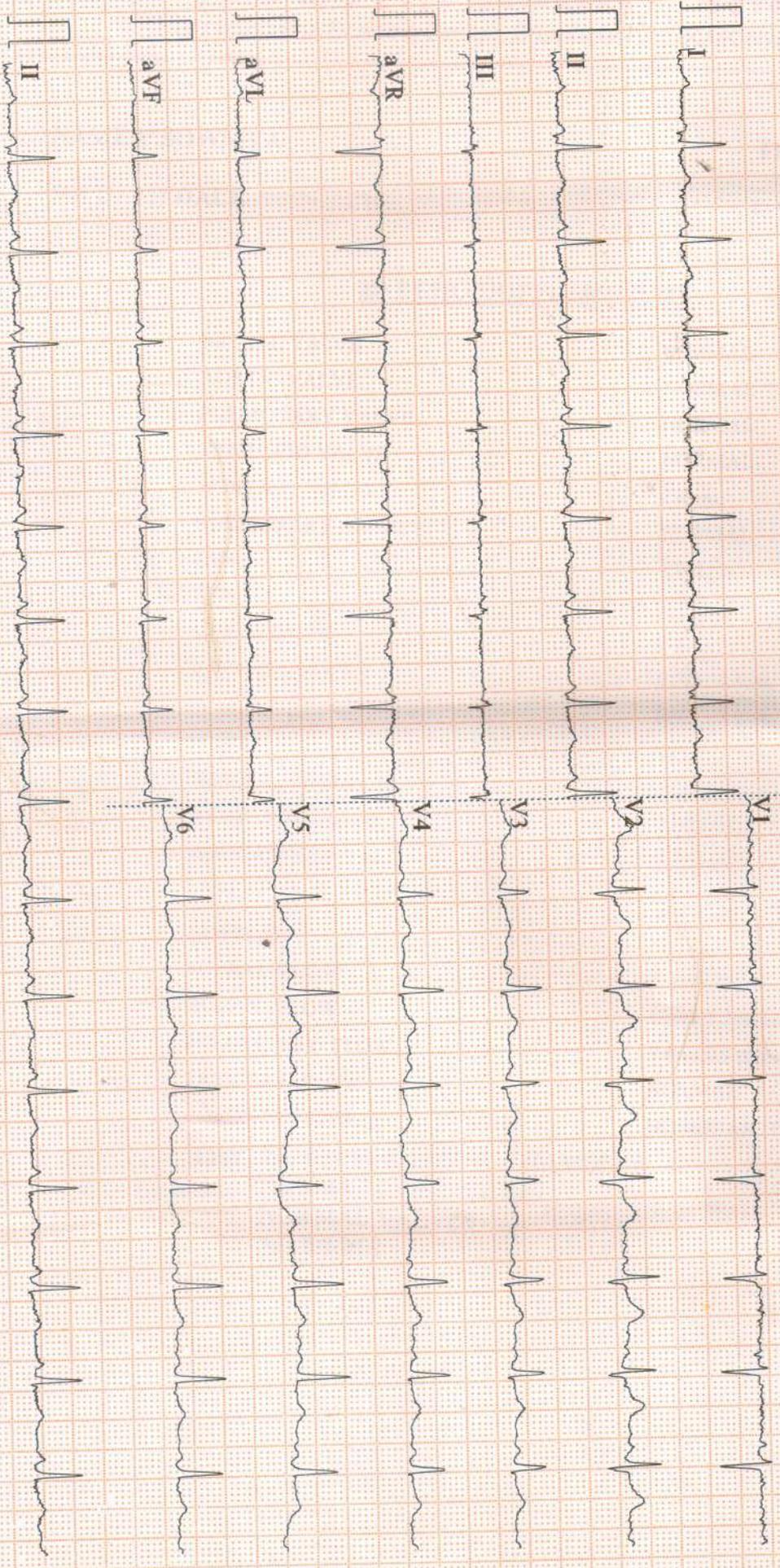

# HRUDEYAA HEART CARE

Near Mamatha Scanning Center, Bhanugudi Jn., KAKINADA

NAME:P.SOWMYA

Ref Dr:MEDALL

FEMALE /25YEARS

DATE-12-03-2022

## 2D ECHO/DOPPLER STUDY

MITRAL VALVE	NORMAL
AORTIC VALVE	NORMAL
PULMONARY VALVE	NORMAL
TRICUSPID VALVE	NORMAL
AORTA:	2.0 cm,
PULMONARY ARTERY:	NORMAL
IAS:	INTACT
IVS:	1.2cm,
LEFT ATRIUM	2.8cm,
LEFT VENTRICLE	EDD : 4.4cm, EF :65%
	ESD : 2.8cm
RWMA:	NIL
RIGHT ATRIUM	NORMAL
RIGHT VENTRICLE	NORMAL
PERICARDIUM	NORMAL
<b>DOPPLER *</b>	
MITRAL FLOW	E > A
AORTIC FLOW	Vmax 1.2m/sec.,
PULMONARY FLOW	Vmax 0.9 m/sec.,
TRICUSPID FLOW	NORMAL
COLOR DOPPLER :	NO MR/ AR /TR
<b>IMP</b>	<b>NORMAL CARDIAC CHAMBERS</b>
	<b>NORMAL LV FUNCTION</b>
	<b>NORMAL VALVES</b>
	<b>NO RWMA</b>

Dr. SUMALATHA  
M.B.B.S.,D.C. (Card)  
(CELL- 7075575437)

ADIVISION OF 4D ULTRASOUND & COLOUR DOPPLER

P.SOWMYA

Date: 12-03-2022

Age / Sex: 25 Y / F

Ref: MEDALL DIAGNOSTICS

**ULTRA SONOGRAPHY – ABDOMEN & PELVIS**

- LIVER:** Normal in size (11.7 cm) with diffuse increase in echogenicity. No focal diffuse mass lesions. No Intrahepatic / extrahepatic biliary radicle dilatation.
- PV :** Normal in calibre.
- GALL BLADDER:** Normally distended. No calculi / wall thickening.
- CBD:** Normal in calibre
- PANCREAS:** Normal in size & echotexture. No dilatation of Main pancreatic duct. No parenchymal / ductal calcifications.
- SPLEEN:** Normal in size & echotexture.
- KIDNEYS:** Right kidney: 11.3 X 4.5 cm, Left kidney: 11.1 X 4.6 cm  
Normal in size & echotexture.  
Normal cortico-medullary differentiation maintained.  
No calculi / dilatation of collecting system.
- RETROPERITONEUM:** Normal.
- URINARY BLADDER:** Well distended. Normal wall thickness. No calculi / no focal masses.
- UTERUS:** 8.5 X 3.8 X 5.5 cm; Anteverted.  
Normal myometrial echotexture. No focal lesion.  
Endometrial thickness is normal (11 mm). Cervix is normal.
- OVARIES:** Right ovary: 2.8 X 1.8 X 2.5 cm (6.6 cc), Follicles – 6  
Left ovary: 2.5 X 1.9 X 2.4 cm (6.3 cc). Follicles – 6  
Normal in size & echotexture. No obvious adnexal pathology.
- BOWEL:** Bowel appears grossly normal. No bowel wall edema noted.  
No free fluid in peritoneal cavity. No Pleural effusions.
- IMPRESSION:** **Grade I fatty changes in liver.**

*For clinical correlation & further evaluation*

  
**Dr.S.BHASKARA RAO, MD**  
Consultant Radiologist  
Regd. No:72607

**Dr.A.CHENNA RAYUDU, DMRD**  
Consultant Radiologist  
Regd. No: 97975

*This is a professional opinion only for the interpretation of referring doctors. This report is not valid for medico- legal purpose*

# Shri Sai Bhargava Scan Centre

2-26-19, Mythili Street,  
Behind Janmabhumi Park,  
Srinagar, Kakinada - 533003  
Ph: 0884 - 2354989, 9618737866

## ADIVISION OF COMPUTED RADIOGRAPHY

SOWMYA.P

Date: 12-03-2022

Age / Sex: 25 Y / F

Ref: MEDALL DIAGNOSTICS

### X - RAY CHEST – (PA View)

- \* Trachea midline position.
- \* Cardiac silhouette appears normal in size and density.
- \* Mediastinum and bilateral hila appear normal.
- \* Bilateral lung fields appear normal.
- \* Bilateral hemi diaphragms and costo-phrenic angles appear normal.
- \* Rib cage is normal.

**IMPRESSION: No obvious abnormality.**

Note: These are COVID-19 pandemic days and no place is secure as also the diagnostic Centre.  
For clinical correlation & further evaluation

Dr.S.BHASKARA RAO, MD  
Consultant Radiologist  
Regd. No:72607

  
Dr.A.CHENNA RAYUDU, DMRD  
Consultant Radiologist  
Regd. No: 97975

*This is a professional opinion only for the interpretation of referring doctors. This report is not valid for medico- legal purpose*