

आयकर विभाग

INCOME TAX DEPARTMENT

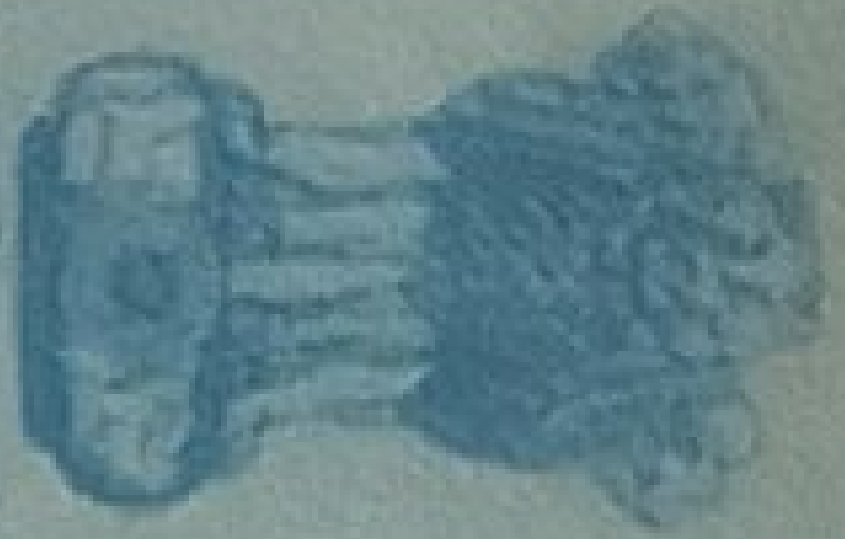

भारत सरकार
GOVT. OF INDIA



स्थायी लेखा संख्या कार्ड

Permanent Account Number Card

DWQPP4700K

नाम / Name

PULIPATI LAXMANRAO

पिता का नाम / Father's Name

MURTHAIAN PULIPATI

जन्म की तारीख / Date of Birth

08/09/1986

P. Laxman Rao

हस्ताक्षर / Signature



19072017



MURUGAN HOSPITALS

HEALING HANDS



LAB REPORT

Patient Name : Mr. P.LAXMANRAO
 Age / Gender : 36-Years / Male
 UHID ID : MH20230045882
 Doctor Name : Dr. ARUN PRAKASH

OP Report No. : INVA2109717
 Bill No. : INV2300429
 Sample Date : 14/04/2023 - 09:21 AM
 Report Date : 14/04/2023 - 05:50 PM

Test Name	Result	Units	Reference Interval
HAEMATOLOGY			
Complete Blood Cell Count(CBC)			
HAEMOGLOBIN	15.4	gms/dl	male :13.0 - 17.0 female :12.0 - 15.0
PACKED CELL VOLUME	45.9	%	male : 40 - 50 female : 36 - 46
RBC COUNT	<u>5.51</u>	millions cells/cu.mm	female: 3.8 - 4.8 male : 4.5 - 5.5
TOTAL WBC	7,670	Cells/Cumm	4,000 - 11,000
Differential Count			
NEUTROPHILS	52.2	%	40 - 65
LYMPHOCYTES	39.9	%	30-50
EOSINOPHILS	1.4	%	01-06
MONOCYTES	6.4	%	1-10
BASOPHILS	00	%	0-2
ESR 60 MTS	<u>02</u>	mm	5 - 20
PLATELET COUNT	1.64	Lakhs/cumm	1.5 - 4.5
MCV	83.2	fL	76 - 96
MCH	28.0	pg	27 - 32
MCHC	33.6	gms/dl	30 - 36
<i>INTERPRETATION: Test done on automated three part cell counter ,all abnormal results are reviewed and confirmed microscopically.</i>			
BLOOD GROUPING & RH TYPING	" B " Positive		

Healing Hearts and Lives

264/125, Kilpauk Garden Road, Kilpauk, Chennai - 600 010.
 Phone : +91 44 4644 8989 / 75500 53335 | Email : muruganhosp@gmail.com
 Website : www.muruganhospitals.in



MURUGAN HOSPITALS

HEALING HANDS



LAB REPORT

Patient Name : Mr. P.LAXMANRAO
 Age / Gender : 36-Years / Male
 UHID ID : MH20230045882
 Doctor Name : Dr. ARUN PRAKASH

OP Report No. : INVA2109717
 Bill No. : INV2300429
 Sample Date : 14/04/2023 - 09:21 AM
 Report Date : 14/04/2023 - 05:50 PM

Test Name	Result	Units	Reference Interval
BIO CHEMISTRY			
BLOOD SUGAR FASTING	94	mgs/dl	70-110
BLOOD SUGAR POST PRANDIAL	135	mgs/dl	80- 160
SERUM URIC ACID	6.6	mg/dl	male 3.1-7.0 , female 2.5-5.6
SERUM CREATININE	0.9	mg/dl	0.6-1.4
LIPID PROFILE			
TOTALCHOLESTEROL	108	mg/dl	< 200
TRIGLYCERIDE	200	mg/dl	< 150
HDL	40	mg/dl	35 - 80
VLDL	40	mg/dl	2 to 30
LDL	28	mg/dl	<130
CHOLESTEROL/ HDL RATIO	2.7	mg/dl	

Healing Hearts and Lives

264/125, Kilpauk Garden Road, Kilpauk, Chennai - 600 010.
 Phone : +91 44 4644 8989 / 75500 53335 | Email : muruganhosp@gmail.com
 Website : www.muruganhospitals.in



MURUGAN HOSPITALS

HEALING HANDS



LAB REPORT

Patient Name : Mr. P.LAXMANRAO

Age / Gender : 36-Years / Male

UHID ID : MH20230045882

Doctor Name : Dr. ARUN PRAKASH

OP Report No. : INVA2109717

Bill No. : INV2300429

Sample Date : 14/04/2023 - 09:21 AM

Report Date : 14/04/2023 - 05:50 PM

Test Name	Result	Units	Reference Interval
LIVER FUNCTION TEST			
BILLIRUBIN(TOTAL)	<u>1.3</u>	mg/dl	0.0 -1.0
BILLIRUBIN(DIRECT)	0.3	mg/dl	0.1- 0.30
BILLIRUBIN(INDIRECT)	<u>1.0</u>	mg/dl	0.2-0.8
SGOT	29	IU/L	0-38
SGPT	30	IU/L	0.0-40
ALKALINE PHOSPHATASE	61	IU/L	40-140 4-6Years 93-309 13-15Years 74-390
TOTAL PROTEIN	7.9	gm/dl	6.6-8.7
ALBUMIN	5.0	gm/dl	3.5 - 5.5
GLOBULIN	2.9	gm/dl	2.0-3.5
AG RATIO	1.7		
GAMMA G T	18.5	U/L	male<49 female<32
BLOOD UREA NITROGEN	13.7	mg/dl	7-21
HBA1C	4.3	%	normal: <6.0 good control: 6.1-7.0 fair control: 7.1- 8.0 poor control:8.1 -10.0 unsatisfactory: >10.0

Healing Hearts and Lives

264/125, Kilpauk Garden Road, Kilpauk, Chennai - 600 010.

Phone : +91 44 4644 8989 / 75500 53335 | Email : muruganhosp@gmail.com

Website : www.muruganhospitals.in



MURUGAN HOSPITALS

HEALING HANDS



LAB REPORT

Patient Name : Mr. P.LAXMANRAO

Age / Gender : 36-Years / Male

UHID ID : MH20230045882

Doctor Name : Dr. ARUN PRAKASH

OP Report No. : INVA2109717

Bill No. : INV2300429

Sample Date : 14/04/2023 - 09:21 AM

Report Date : 14/04/2023 - 05:50 PM

Test Name	Result	Units	Reference Interval
CLINICAL PATHOLOGY			
URINE SUGAR (F)	Nil		
URINE SUGAR (PP)	Nil		
URINE ROUTINE			
COLOUR	Yellow		
APPEARANCE	Turbid		
REACTION	Acidic		
ALBUMIN	Nil		
DEPOSITES			
PUS CELLS	4 - 5	/ HPF	
EPI CELLS	2 - 3	/ HPF	
RBC COUNT	Nil	/ HPF	
CAST	Nil		
CRYSTALS	Nil		
OTHERS	Nil		

NITHYALAB

Verified by

*** End of Report ***



PAVITHRA
Pathologist
Reg. No. 78258

Healing Hearts and Lives

264/125, Kilpauk Garden Road, Kilpauk, Chennai - 600 010.
Phone : +91 44 4644 8989 / 75500 53335 | Email : muruganhosp@gmail.com
Website : www.muruganhospitals.in



MURUGAN HOSPITALS

HEALING HANDS




LAB REPORT

NAME : MR. LAXMAN RAO
PIN : AND23380011598
AGE/GENDER : 36 Year(s)/Male
REFERRED BY : Dr. ARUNPRAKASH MBBS.,MS(ORTHO).,MCH (ORTHO.,
CLIENT NAME : MURUGAN HOSPITAL

SAMPLE NO : 382307130
COLLECTED ON : 14/04/2023 03:22 PM
RECEIVED ON : 14/04/2023 03:22 PM
REPORTED ON : 14/04/2023 04:51 PM
REPRINT DATE : 14/04/2023 04:52 PM

Test	Obtained Value	Units	Bio.Ref.Intervals
IMMUNOASSAY			
PSA(Prostate Specific Antigen) - Total, Serum (SERUM,ECLIA)	0.912	ng/mL	<= 1.4

-- End of Report --


Dr. T. Uma MD, DCP
Consultant Biochemist

Page 1 / 1

Healing Hearts and Lives

264/125, Kilpauk Garden Road, Kilpauk, Chennai - 600 010.
Phone : +91 44 4644 8989 / 75500 53335 | Email : muruganhosp@gmail.com
Website : www.muruganhospitals.in

ID : 2304130008
Name : MR. P. LAXMANRAO
Sex : Male
Divisions :

Date/Time : 2023-04-13 22:36
Age : 35
BP : 120/80 mmHg
Bed No. :

Patient ID : 45882
Height : 184 cm
Weight : 93 kg
Hospital No. :

Hospital : MURUGAN HOSPITAL

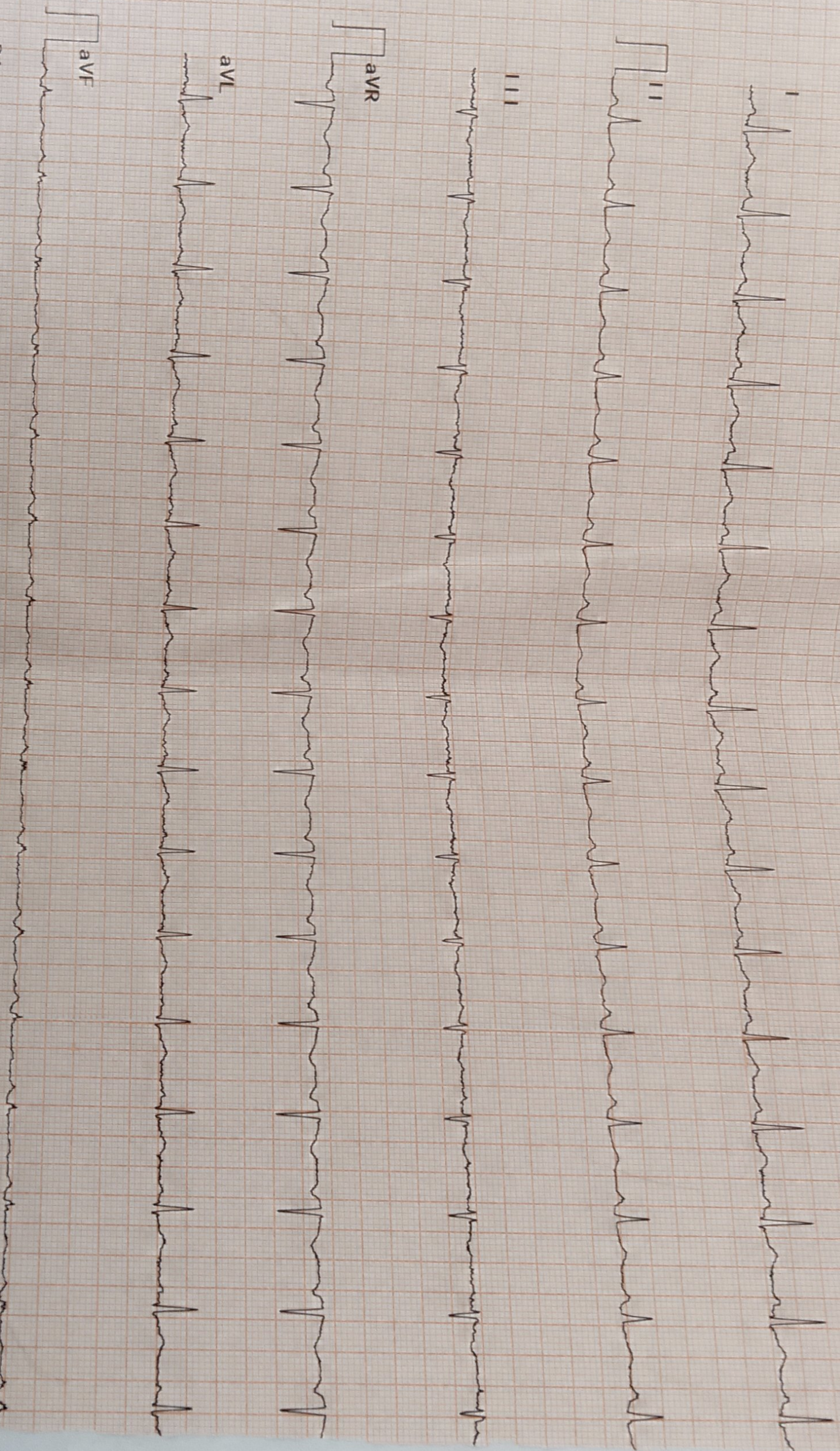

Diagnosis for reference, ask your doctor to confirm
REALTIME PRINT 6L 96bpm 10 mm/mV 0.50Hz-45Hz AC 60Hz

Confirmed By :

SIDHARTHAN MD, DM
Consultant Cardiologist
Reg. No.: 62979



MURUGAN HOSPITALS

HEALING HANDS



SCAN REPORT

NAME	: MR. P.LAXMANRAO	PATIENT ID	: MH20230045882
AGE/SEX	: 36 Years /MALE	IP / OP NO	: OP21046767
CONSULTANT	: DR.ARUN PRAKASH	DATE	: 14/04/2023

ULTRA SOUND SCAN OF ABDOMEN

LIVER: Normal in size and normal in echotexture. No focal lesions are seen. No dilatation of intra-hepatic biliary radicals present. Hepatic veins and IVC appear normal. Portal vein is normal in caliber. Common bile duct is normal in caliber.

GALL BLADDER: Normal in size and wall thickness. No evidence of any calculus or mass present. No evidence of pericholecystic collections.

PANCREAS: Normal in size and echotexture. No focal lesions are seen. No evidence of calculi or calcifications. No evidence of pancreatic duct dilation.

PARA AORTIC AREAS: Aorta and IVC appear normal. No evidence of para aortic lymphadenopathy.

SPLEEN: Normal in size and measures-10.0 cm. Normal in echotexture. No evidence of focal lesions.

RIGHT KIDNEY: Measures 9.3 X 9.4 cm and is normal in size and echotexture. Cortico medullary differentiation is well maintained. There is no hydronephrosis or mass.

LEFT KIDNEY: Measures 10.0 X 9.2 cm and is normal in size and echotexture. Cortico medullary differentiation is well maintained. There is no calculus or hydronephrosis or mass.

URINARY BLADDER: Normal in size, contour and wall thickness. There is no evidence of calculus or mass. No vesical diverticulum present.

PROSTATE: Normal in size and measures- 2.4 x 3.1 x 2.6 cm echotexture. Volume- 10.8 cc.
Seminal vesicles appear normal

No ascites present. No retroperitoneal lymphadenopathy present.

IMPRESSION:

No significant abnormality detected in the visualized abdominal organs.


DR. SAKSHI MBRD
CONSULTANT RADIOLOGIST,

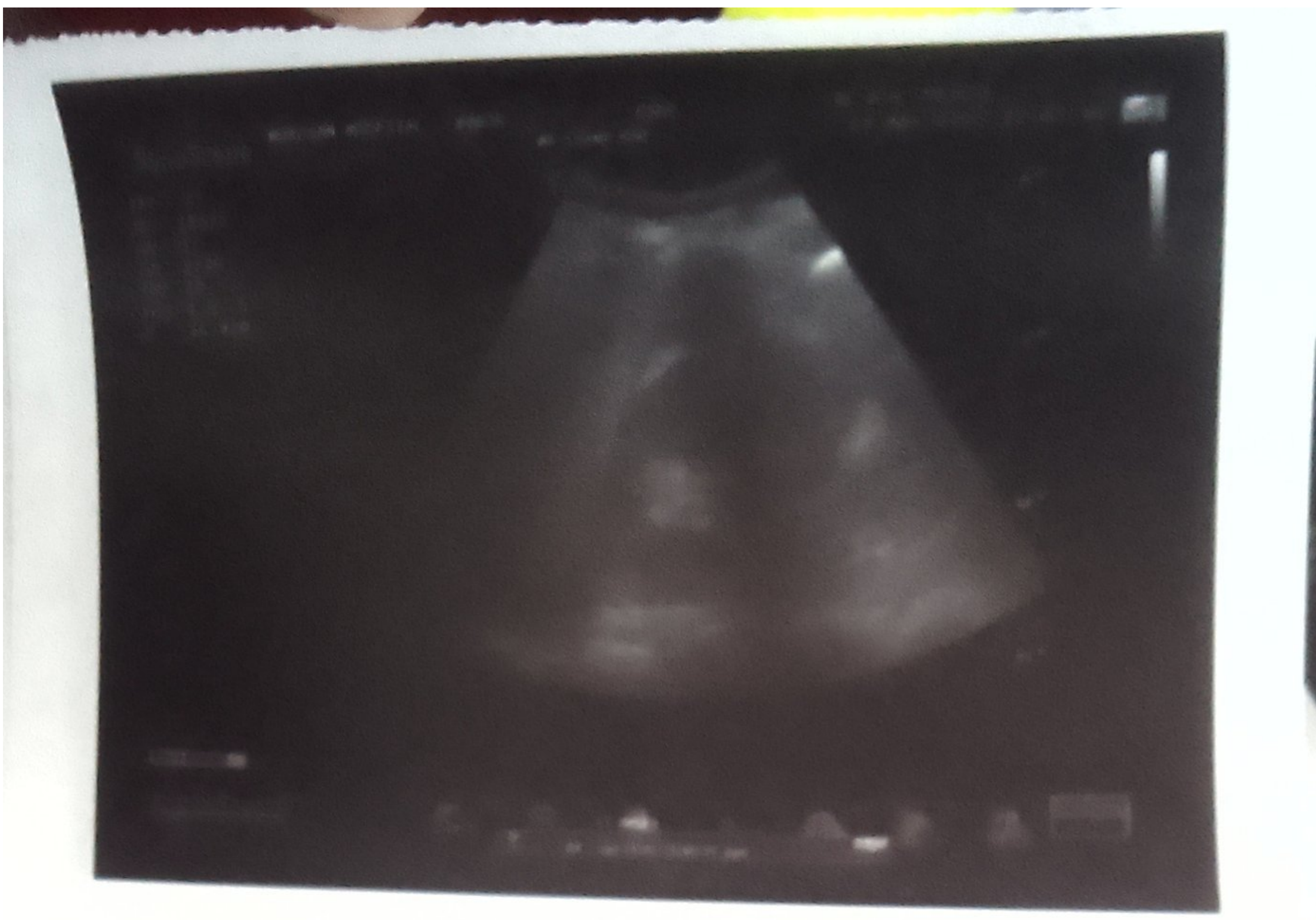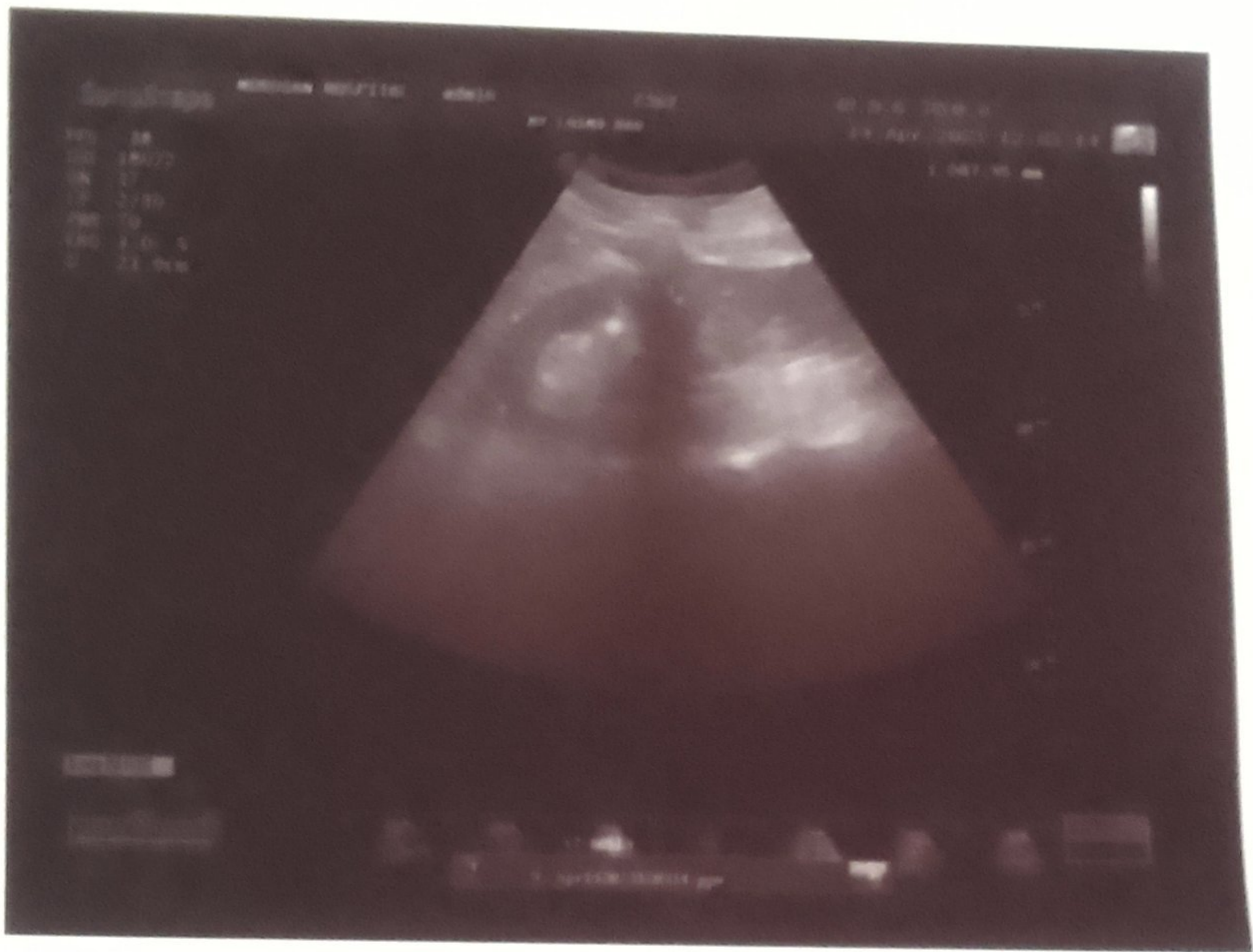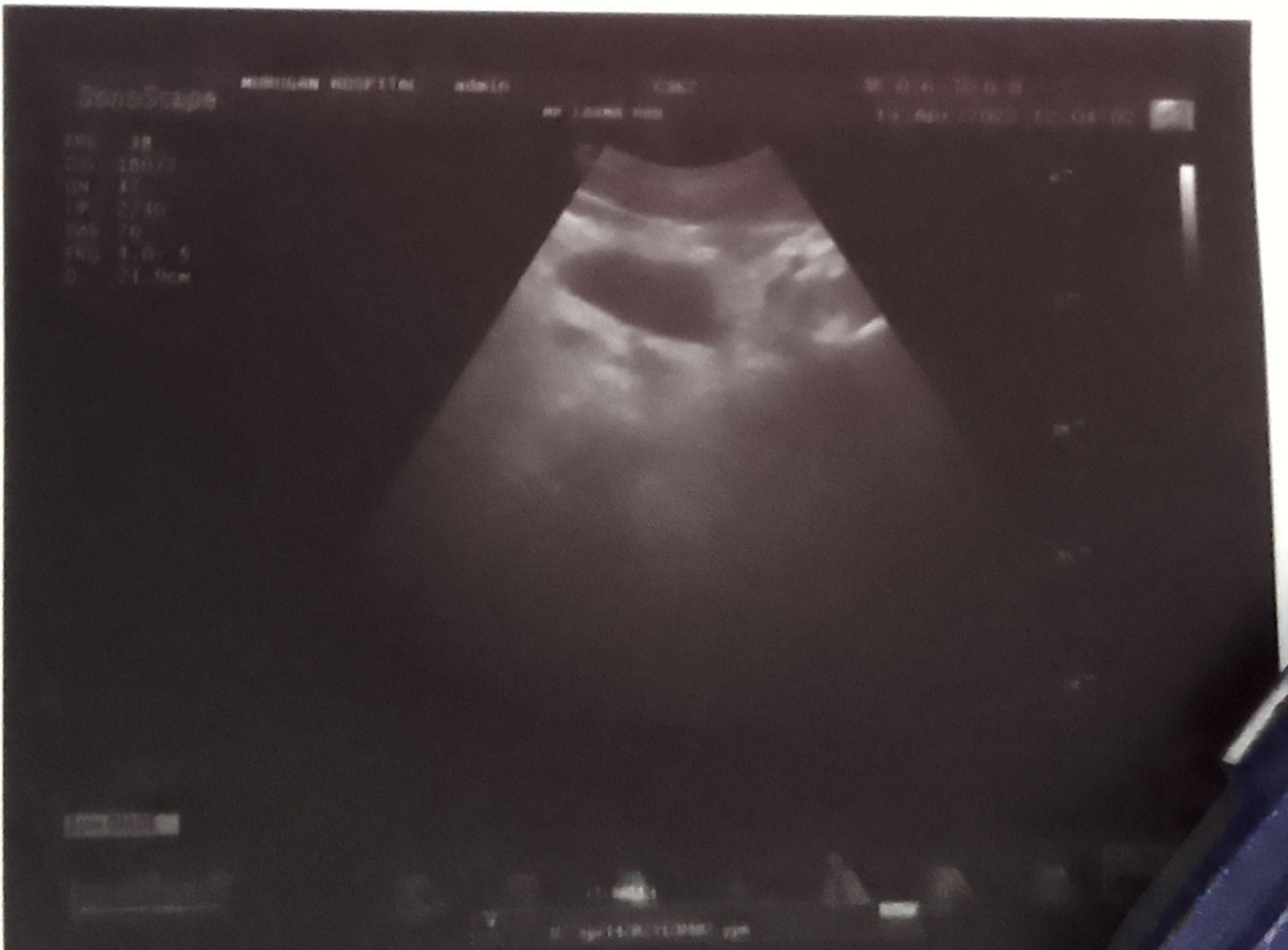



MURUGAN HOSPITALS

HEALING HANDS



ECHO CARDIOGRAM REPORT

NAME : MR. P.LAXMAN RAO

UHIDNO: MH20230045882

AGE&SEX : 36Y /MALE

IP/OP :OP

CONSULTANT: DR. ARUN PRAKASH

DATE : 14-04-2023

2D PLAX (mm)

RV - 23 mm
AO - 27 mm
LA - 21 mm

COLOR DOPPLER

Normal

M-Mode (mm)

IVS - 13 mm
PW - 11 mm
LVD - 39 mm
LVS - 27 mm
EF - 69 %
FS - 39 %

DOPPLER (m/sec)

MITRAL E - 0.5 m/s
MITRAL A - 0.5 m/s
PULMONARY - 0.8 m/s
AORTIC - 1.0 m/s
TRICUSPID - 0.3 m/s

IMPRESSION:

No RWMA
Normal LV Systolic function
Grade I left ventricular diastolic dysfunction
Normal RV function
No pulmonary hypertension
No pericardial effusion
No clot/ Vegetation.


Dr. SIDHARTHAN, MD.,DM.,
Consultant Cardiologist

Healing Hearts and Lives

264/125, Kilpauk Garden Road, Kilpauk, Chennai - 600 010.
Phone : +91 44 4644 8989 / 75500 53335 | Email : muruganhosp@gmail.com
Website : www.muruganhospitals.in

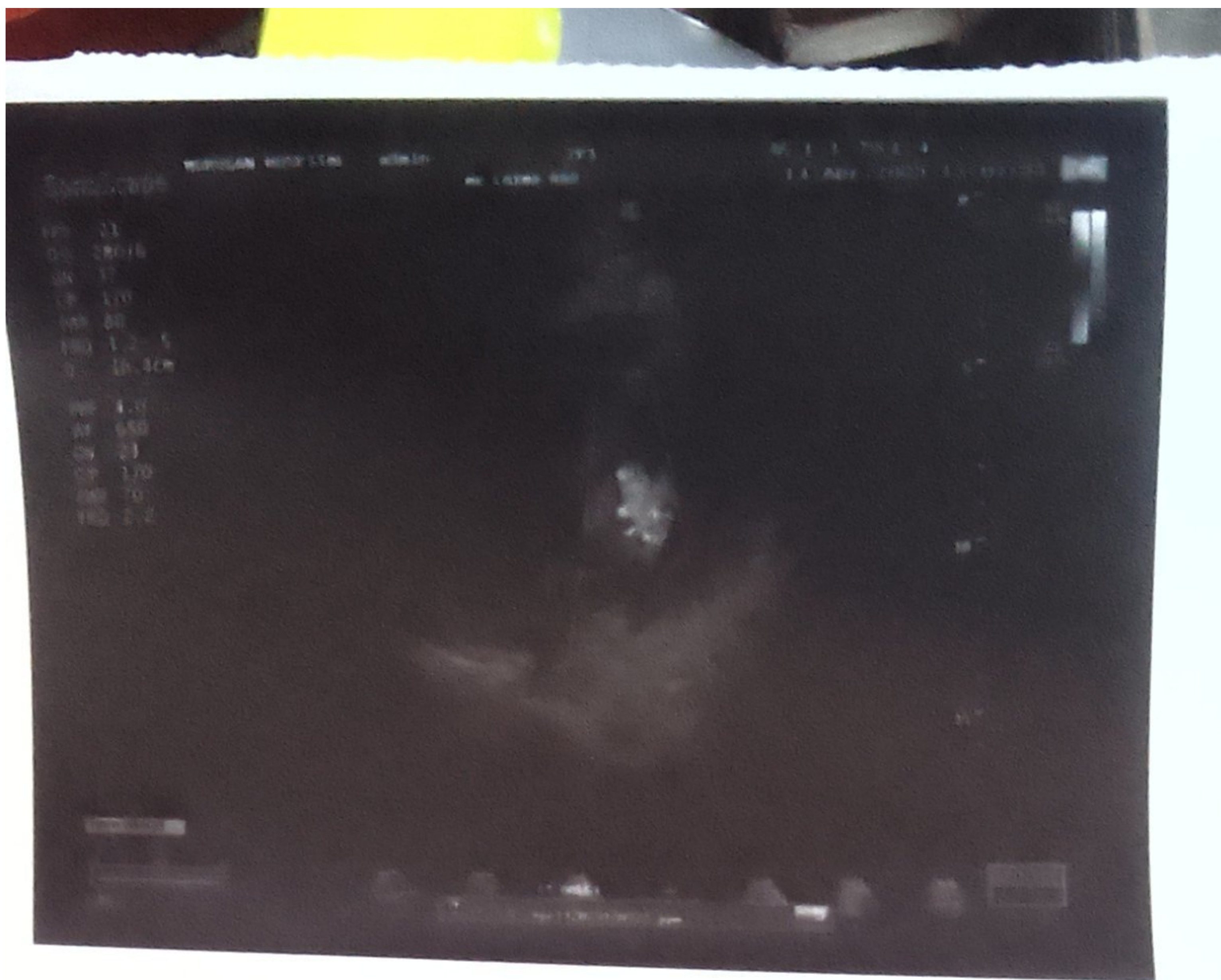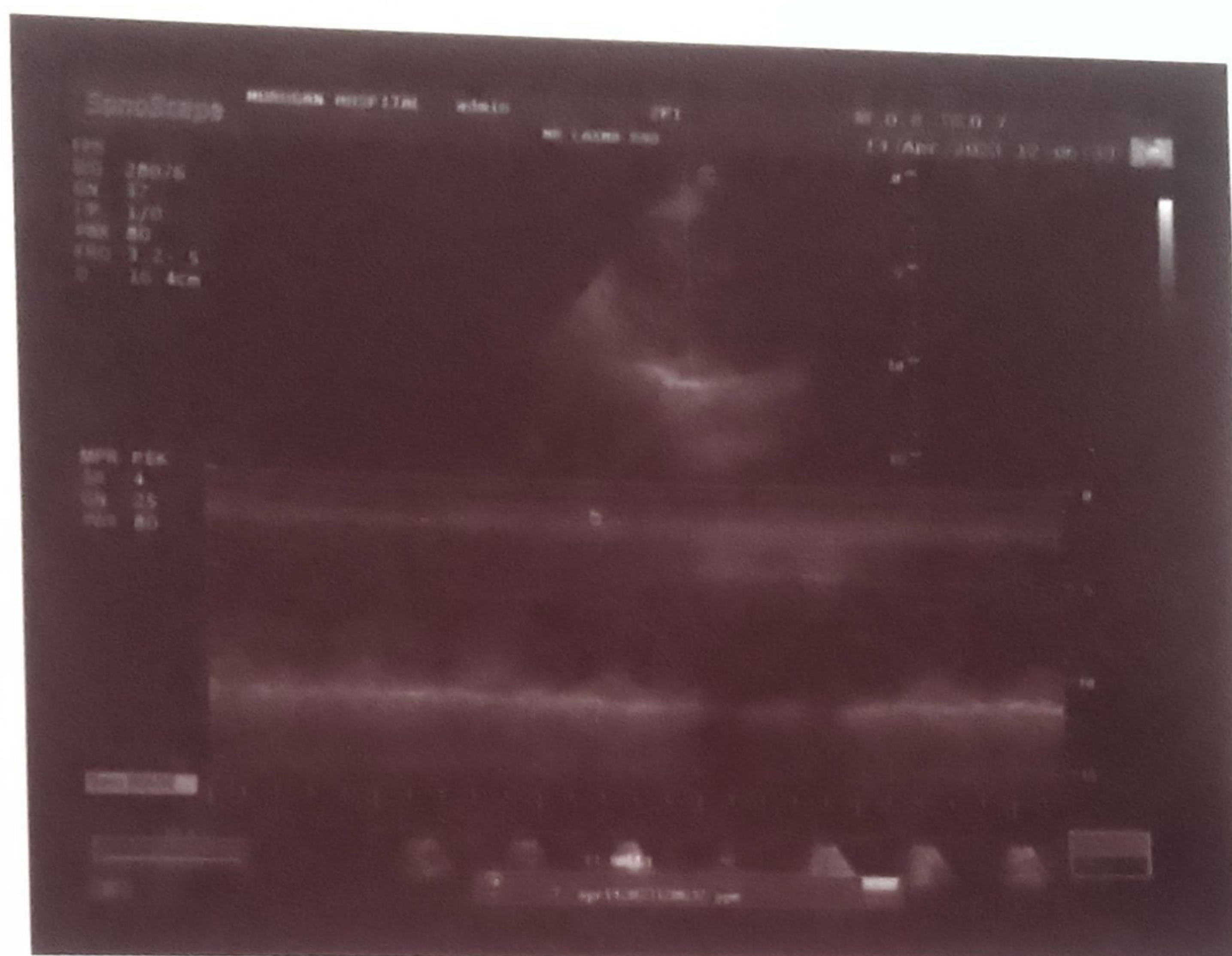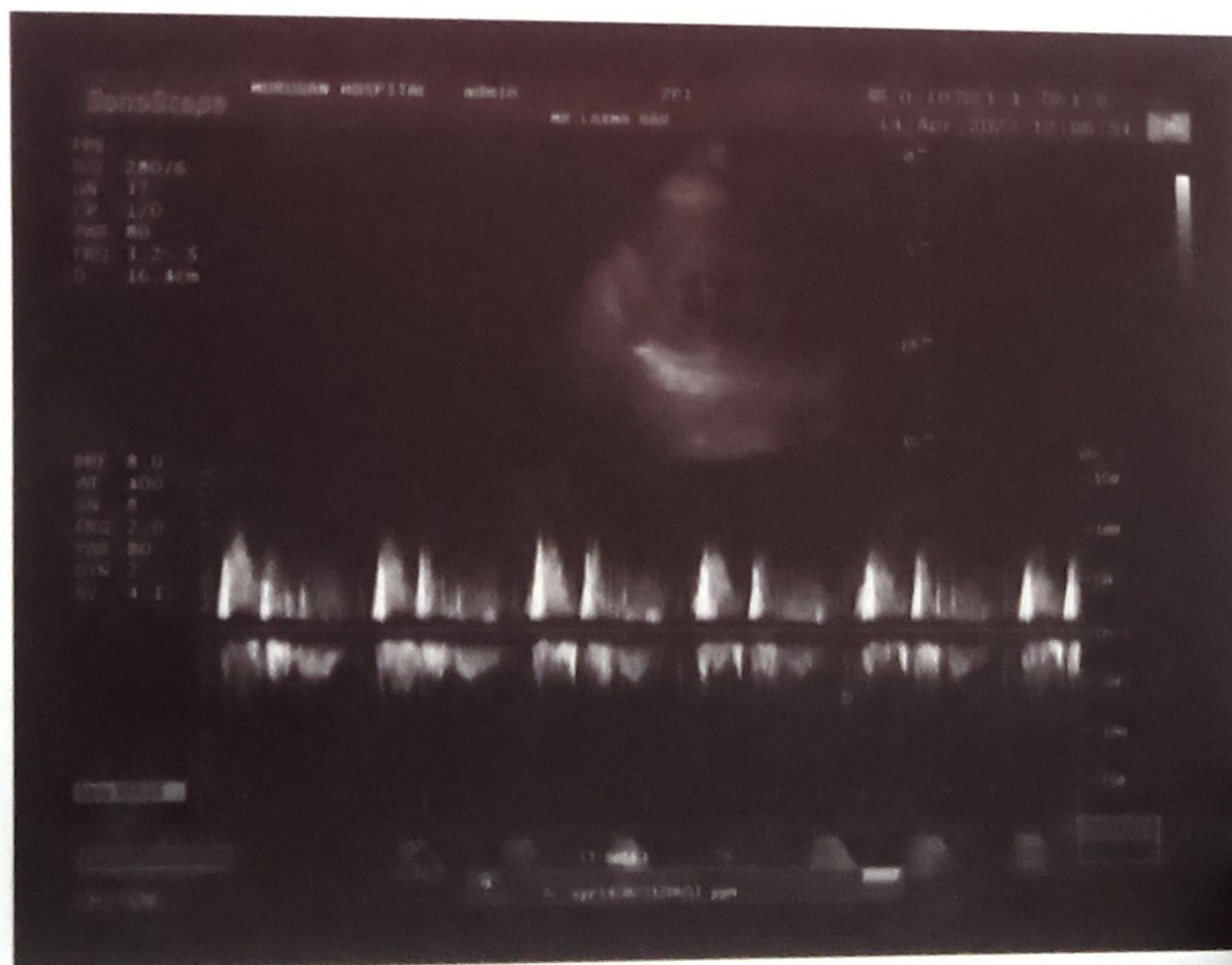



MURUGAN HOSPITALS

HEALING HANDS

NAME : MR. P. LAXMANRAO UHID : MH20230045882
AGE & SEX : 36Y/MALE DATE : 14.04.2023
REF. BY : DR. ARUN PRAKASH OP/IP NO : OP

X-RAY CHEST (PA VIEW)

- The cardio thoracic ratio is normal
- The heart size and configuration are within normal limits
- The aortic arch is normal
- The lung fields show normal broncho-vascular markings
- Both the pulmonary hila are normal in size
- The costophrenic and cardiophrenic recesses and the domes of diaphragm are normal
- The bones and soft tissues of the chest wall show no abnormality

IMPRESSION:

Normal Study



264/125, Kilpauk Garden Road, Kilpauk, Chennai - 600 010.
© : +91 44 4644 8989 / 75500 53335 email : muruganhosp@gmail.com
Website : www.muruganhospitals.in

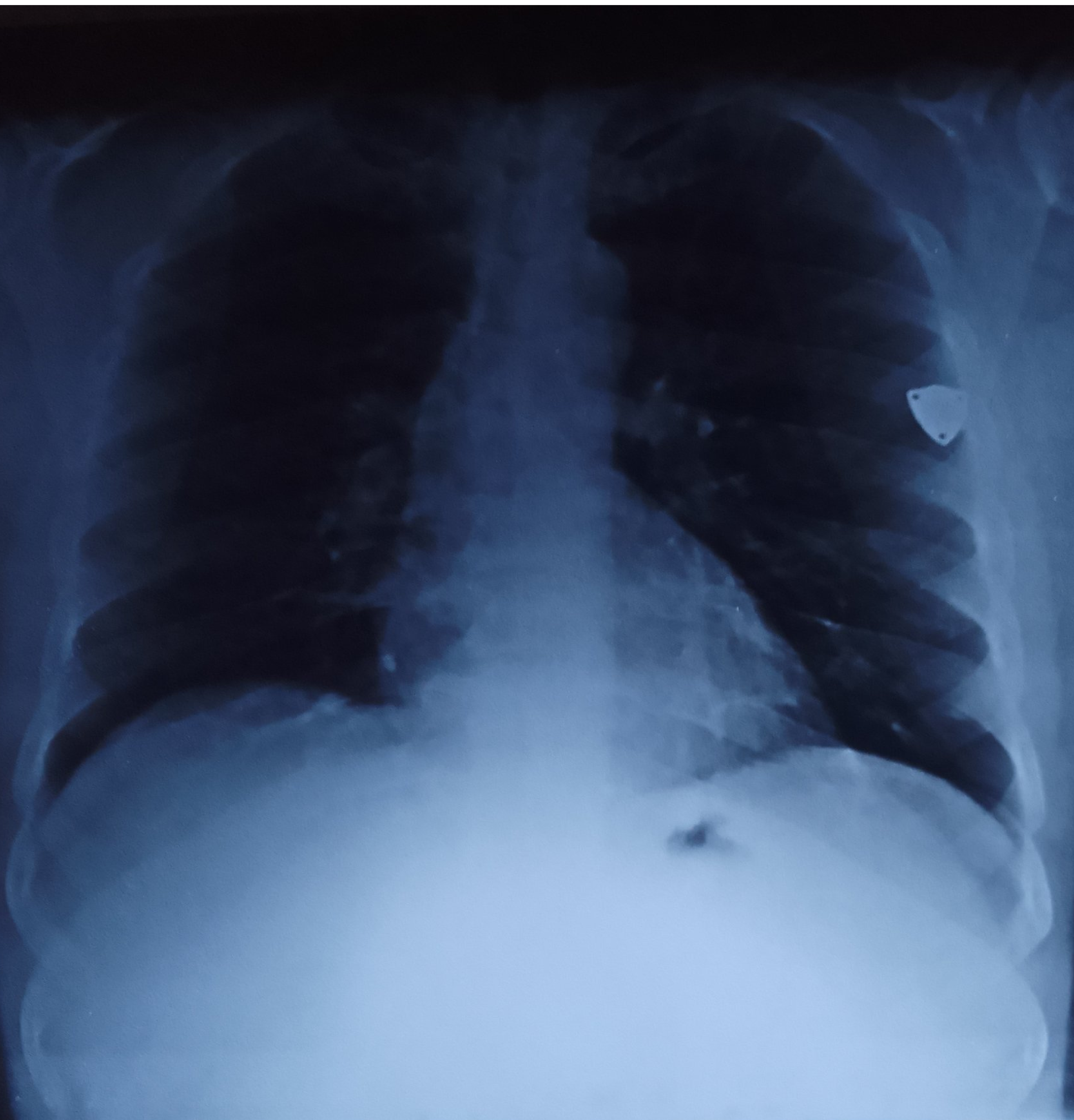

MR.P.LAXMANRAO 36YRS 45882 CHEST-PA 14-04-2023
MURUGAN HOSPITALS, KILPAUK,CHENNAI-10 PH NO: 7550053335 / 46448989



MURUGAN HOSPITALS

HEALING HANDS



LAB REPORT

Patient Name : Mr. P.LAXMANRAO
Age / Gender : 36-Years / Male
UHID ID : MH20230045882
Doctor Name : Dr. ARUN PRAKASH

OP Report No. : INVA2109717
Bill No. : INV2300429
Sample Date : 14/04/2023 - 09:21 AM
Report Date : 15/04/2023 - 12:44 PM

Test Name	Result	Units	Reference Interval
-----------	--------	-------	--------------------

ENDOCRINOLOGY

T3	0.946	ng/ml	0.52-1.85
T4	11.635	ug/dl	5.0 -13.0 ug/dl
TSH	3.021	uIU/ml	0.39 - 6.16 uIU/ml

NITHYALAB

Verified by

*** End of Report ***

Authorized Signature



Healing Hearts and Lives

264/125, Kilpauk Garden Road, Kilpauk, Chennai - 600 010.
Phone : +91 44 4644 8989 / 75500 53335 | Email : muruganhosp@gmail.com
Website : www.muruganhospitals.in