## SUBURBAN DIAGNOSTICS PRECISE TESTING - HEALTHIER LIVING

## **SUBURBAN DIAGNOSTICS - VASHI**

Patient Name: VISHAL VILAS PACHARNE

Patient ID: 2122801184

Date and Time: 16th Aug 21 10:33 AM

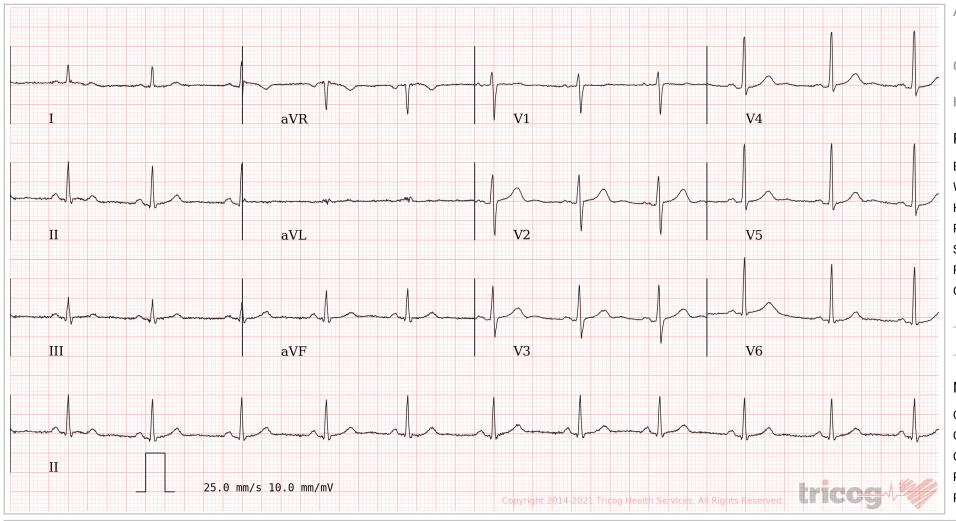

Age 33 NA 3 years months days

Gender Male

Heart Rate 69 bpm

## **Patient Vitals**

BP: NA
Weight: NA
Height: NA
Pulse: NA
Spo2: NA
Resp: NA
Others:

## Measurements

QSRD: 80 ms
QT: 380 ms
QTc: 407 ms
PR: 144 ms
P-R-T: 70° 55° 61°

ECG Within Normal Limits: Sinus Rhythm, Normal Axis. Please correlate clinically.

REPORTED BY

ALIMAN

Dr.Anand N Motwani M.D (General Medicine) Reg No 39329 M.M.C

Disclaimer: 1) Analysis in this report is based on ECG alone and should be used as an adjunct to clinical history, symptoms, and results of other invasive and non-invasive tests and must be interpreted by a qualified physician. 2) Patient vitals are as entered by the clinician and not derived from the ECG.