Dr. ROOPA GOYAL (M.B.B.S., M.D.)
Consultant Radiologist & Sonologist
RMC
00450715600



- ECG
- Chest X-ray
- Blood Glucose
- Blood Group
- TMT OR 2D ECHO
- General Physician Consultation
- Blood Glucose (Fasting)
- SR
- Iyroid Profile
- Test
- rography

Also you mail us for confirmation
Health Checkup Female Above 40
Complex Aimer



Code-15967
New Delhi - O

GOYAL DIAGNOSTICS

Patient Name: Ms KAMLA AJIT

February 24, 2024

Time: 12:20:01

5 Seconds ECG Report

P-QRS-T Axis (61)-(55)-(90) deg

PR Interval: 0.14 sec
QRS Duration: 0.060 Sec

RR Interval: 0.77 sec

HR: 77 bpm
BP: 0/0 mmHg



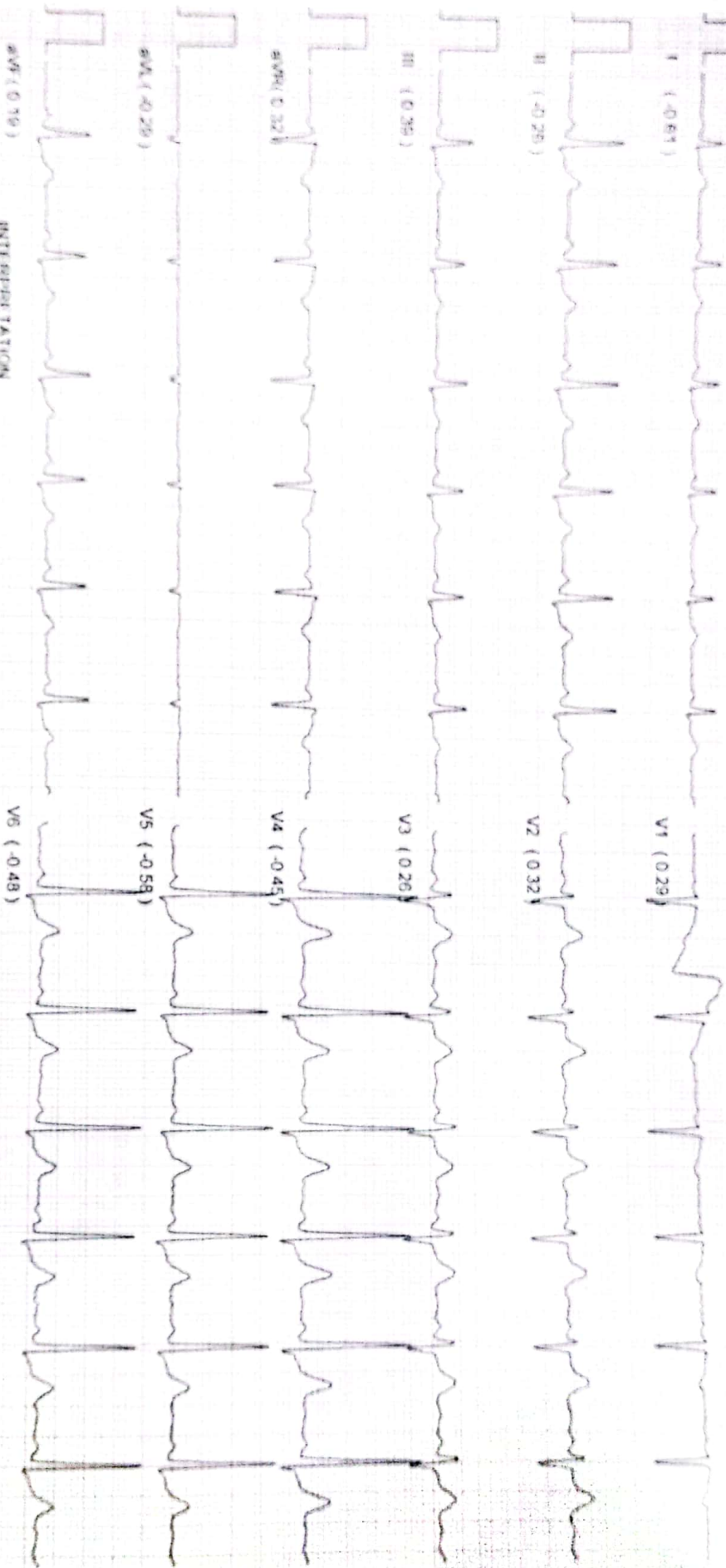

INTERPRETATION

PRP is normal. Normal QRS Width. Normal QT interval. QRS Axis is normal.
Junctional/Idioventricular rhythm suspected. T wave inversion in Lead aVL, V1.
ECG read normal.

Unconfirmed Reporting Refer to Clinician

DR

N Serial Q RL U 4 6/1 13

Radiologist & Sonologist

Roopa Goyal

(Radio-Diagnosis)

GOYAL
DIAGNOSTICS

4-D ULTRASONND * COLOUR DOPPLER

10, 16-17, 1ST FLOOR SHOPPING CENTRE, OPP. JLN HOSPITAL, AJMER / 345 501 PHONE : 2422548

NAME - KAMLA AGE- 43 YRS DATE - 24-02-24

REF BY-

SKIAGRAM CHEST PA VIEW

BOTH CP ANGLES ARE CLEAR

CARDIAC SIZE IS WITHIN NORMAL LIMITS

LUNG FIELDS ARE CLEAR

NAD IN HEART AND LUNGS

DR. ROOPA GOYAL - MBBS, MD
RADIOLOGIST
10, 16-17, 1ST FLOOR SHOPPING CENTRE,
OPP. JLN HOSPITAL, AJMER

धूम तिरा परिक्षण करवाना जघन्य अपराध है। इसकी शिकायत 104 टोल फ्री सेवा पर की जा सकती है।

ULTRASOUND ECHOCARDIOGRAPHY SPIROMETRY DIGITAL X-RAY BMD OPG MAMMOGRAPHY CLINICAL LAB PAP SMEAR FNAC
THE DIAGNOSTIC FINDING SHOULD ALWAYS BE CORRELATED WITH THE CLINICAL AND OTHER INVESTIGATION FINDING WHERE APPLICABLE THE REPORT IS NOT MEANT FOR MEDICO-LEGAL PURPOSE.

Radiologist
Roopa
di-Diagn

O. 16-17, 1ST FLOOR SHOPPING CENTRE, OPP. JLN HOSPITAL, AJMER -305 001 PHONE : 2428948

NAME : KAMLA
AGE : 43 YRS
SEX : FEMALE

DATE : 24-02-24

REF BY :

INTERPRETATION SUMMARY

NORMAL CHAMBER DIMENSIONS
CONTACT IAS/ IVS
ALL VALVES ARE NORMAL.
MILD TR
RVSP 30 MM HG
NO RWMA : LVEF 65 %
NO CLOT, VEGITATION.
NO PERICARDIAL EFFUSION
NORMAL PERICARDIUM .
SIZE OF MAIN PULMONARY ARTERY 18 MM

MODE/2D MEASUREMENTS (MM) & CALCULATIONS (ML)

| | | | |
|---------------------|------|-------------------|-----|
| LVID d | 44.0 | LVEDV | |
| LVID s | 28.2 | LVESV | |
| RVID(d) | --- | SV | - |
| IVS d | 9.9 | F.S | 35% |
| IVS S | 14.0 | EF | 65% |
| LVPW d | 10.2 | C.O | - |
| LVPWS | 14.3 | MITRAL VALVE | - |
| AORTIC ROOT | 28.6 | EF SLOPE | - |
| LEFT ATRIUM | 32.7 | OPENING AMPLITUDE | - |
| AORTIC CUSP OPENING | - | E.P.S.S | - |

DOPPLER MEASUREMENTS & CALCULATIONS:

| STRUCTURE | MORPHOLOGY | VELOCITY(cm/sec.) | GRADIENT P/M | REGURGITATION |
|-----------------|------------|-------------------|--------------|---------------|
| MITRAL VALVE | NORMAL | E- 113 A- 98 | - | NIL |
| TRICUSPID VALVE | NORMAL | 225 | - | MILD |
| PUL VALVE | NORMAL | 132 | - | NIL |
| AORTIC VALVE | NORMAL | 143 | - | NIL |

| | |
|----------------------------|--------------------------------|
| PULMONARY ARTERY | MITRAL VALVE AREA (BY P 1/2 T) |
| PEAK ACCELERATION TIME | PRESSURE HALF TIME |
| SYSTOLIC PRESSURE 30 MM HG | MVA |

Dr. ROOPA GOYAL (M.B.B.S., M.D.)
Consultant Radiologist & Sonologist
RMC No. 04507/15600

diologist & Sonologist

Roopa Goyal

o-Diagnosis)

GOYAL
DIAGNOSTICS

4-D ULTRASOUND • COLOUR DOPPLER

16-17, 1ST FLOOR SHOPPING CENTRE, OPP. JLN HOSPITAL, AJMER -305 001 PHONE : 2428948

NAME – Kamla

AGE – 43 Yrs

Date– 24-02-24

REF BY --

USG ABDOMEN-PELVIS

LIVER : is Normal in size 12.6 cm and shows homogeneous echotexture.
No evidence of intrahepatic biliary radicles dilatation / focal space occupying lesion.
The portal vein and common bile duct show normal caliber.

GALL BLADDER : distended and shows smooth walls. No evidence of sludge/ calculus .
No evidence of pericholecystic collection.

SPLEEN: Normal in size and shows normal echopattern.

PANCREAS: Normal in size , shape and position. Parenchyma is homogeneous.

RT.KIDNEY- Normal in size, shape and position . Measures :-- 9.5 x 4.3 cm
Cortex is homogeneous. Corticomedullary differentiation is maintained.
pelvicalyceal system is not dilated.
No evidence of any calculus is Seen .

LT. KIDNEY- Normal in size, shape and position. Measures :-- 10.0 x 4.2 cm
Cortex is homogeneous. Corticomedullary differentiation is maintained.
pelvicalyceal system is not dilated.
No evidence of any calculus is Seen .

URINARY BLADDER : is distended with Smooth walls.
No evidence of diverticulum or calculus is Seen .

UTERUS: Enlarged and bulky 6.9 x 7.0 x 6.0 cm
Myometrium shows Multiple Small rounded to oval Hypochoic areas on Posterior wall
of uterus Largest is of size 3.1 x 1.0 mm S/O intramural Fibroids .
Endometrium Is Normal .

OVARY:- both ovaries are normal in size and appear normal.

IMPRESSION :--

- ENLARGED AND BULKY UTERUS MULTIPLE INTRAMURAL FIBROIDS
- Rest of the abdominal organs are within normal limits.

(Adv- clinical correlation , further evaluation)


Dr. ROOPA GOYAL (M.B.B.S., M.D.)
Consultant Radiologist & Sonologist
RMC No. 004507/15600

Please note :-- This is professional opinion only and not the final diagnosis as science of radiology is based on interpretation of various shadows produced by both normal and abnormal structures . Dissimilar diverse diseases may produce similar shadows and vice versa , hence no usg finding is pathogenomic . All findings are only S/O , hence advice These findings are observations at the time of study. Findings can change any time. In case of any disparity between clinical and sonography, X ray findings. Please send patient again for review Free of Cost This report is not valid for medico-legal purpose subject to Ajmer and jurisdiction only .

ध्रूण लिंग परिक्षण करवाना जघन्य अपराध है । इसकी शिकायत 104 टोल फ्री सेवा पर की जा सव

HOLTER TMT ECHOCARDIOGRAPHY SPIROMETRY DIGITAL X-RAY BMD OPG MAMMOGRAPHY CLINICAL LAB. PAP SI
THE DIAGNOSIS, FINDING SHOULD ALWAYS BE CO-RELATED WITH THE CLINICAL AND OTHER INVESTIGATION FINDING WHERE APPLICABLE THIS REPORT IN NOT MEANT FOR MEDICO



  **GPS Map Camera**



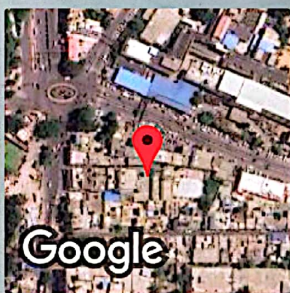

Ajmer, Rajasthan, India
FJ9M+XHX, Jln Hospital Rd, Kala Bagh, Ajmer, Rajasthan
305001, India
Lat 26.469899°
Long 74.633998°
24/02/24 12:48 PM GMT +05:30

Patient Name : KAMLA

Age / Gender : 43 years / Female

Endo ID : 173339

Organization : Goyal Diagnostics Profile

Referral : MEDIWHEEL

Collected Date & Time : Feb 24, 2024, 01:21 p.m.

Reported Date & Time : Feb 24, 2024, 03:01 p.m.

Sample ID :



240550083

| Test Description | Value(s) | Unit(s) | Reference Range |
|-----------------------------------|-------------|---------------------|-----------------|
| HAEMATOLOGY | | | |
| Hemoglobin (HB) | 12.2 | gm/dl | 12.0 - 16.0 |
| Erythrocyte (RBC) Count | 4.53 | mil/cu.mm | 4.7 - 6.0 |
| Packed Cell Volume (PCV) | 38.7 | % | 42 - 52 |
| Mean Cell Volume (MCV) | 85.5 | FL | 78 - 100 |
| Mean Cell Haemoglobin (MCH) | 26.9 | Pg | 27 - 31 |
| Mean Corpuscular Hb Conc. (MCHC) | 31.4 | g/dl | 32 - 36 |
| Red Cell Distribution Width (RDW) | 12.9 | % | 11.5 - 14.0 |
| Total Leucocytes Count (WBC) | 4810 | Cell/cu.mm | 4000 - 10000 |
| Neutrophils | 50 | % | 40 - 80 |
| Lymphocytes | 45 | % | 20 - 40 |
| Monocytes | 03 | % | 2 - 10 |
| Eosinophils | 02 | % | 1-6 |
| Basophils | 00 | % | 0-1 |
| Mean Platelet Volume (MPV) | 9.2 | fL | 7.2 - 11.7 |
| PCT | 0.29 | % | 0.2 - 0.5 |
| Platelet Count | 321 | 10 ³ /ul | 150 - 450 |

END OF REPORT

Dr. Kusum Heda
M.D.(Patho.)

Dr. Nishi Prasad
M.D.(Patho.)

Consultant Radiologist & Sonologist

Dr. Roopa Goyal

MD (Radio-Diagnosis)

GOYAL
DIAGNOSTICS
4-D ULTRASOUND • COLOUR DOPPLER

SHOP NO. 16-17, 1ST FLOOR SHOPPING CENTRE, OPP. JLN HOSPITAL, AJMER -305 001 PHONE : 2428948

Patient Name : KAMLA

Age / Gender : 43 years / Female

Endo ID : 173339

Organization : Goyal Diagnostics Profile

Referral : MEDIWHEEL

Collected Date & Time : Feb 24, 2024, 01:21 p.m.

Reported Date & Time : Feb 24, 2024, 03:22 p.m.

Sample ID :



240550083



| Test Description | Value(s) | Unit(s) | Reference Range |
|------------------|----------|---------|-----------------|
|------------------|----------|---------|-----------------|

HAEMATOLOGY

| | | | |
|-----|----|----|--------|
| ESR | 25 | mm | 0 - 20 |
|-----|----|----|--------|

END OF REPORT

Dr. Kusum Heda
M.D.(Patho.)

Dr. Nishi Prasad
M.D.(Patho.)

Patient Name : KAMLA

Age / Gender : 43 years / Female

Endo ID : 173339

Organization : Goyal Diagnostics Profile

Referral : MEDIWHEEL

Collected Date & Time : Feb 24, 2024, 01:21 p.m.

Reported Date & Time : Feb 24, 2024, 03:37 p.m.

Sample ID :





240550083

| Test Description | Value(s) | Unit(s) | Reference Range |
|------------------|----------|---------|-----------------|
|------------------|----------|---------|-----------------|

CLINICAL PATHOLOGY

General Examination

| | | | |
|---------------------------|-------------|--|-------------------|
| Colour | Pale yellow | | Pale Yellow |
| Transparency (Appearance) | Clear | | Clear |
| Reaction (pH) | Acidic | | Acidic / Alkaline |
| Specific gravity | 1.010 | | 1.005-1.030 |

Chemical Examination

| | | | |
|-------------------------|-------|--|-----|
| Urine Protein (Albumin) | Trace | | NIL |
| Urine Glucose (Sugar) | NIL | | NIL |

Microscopic Examination

| | | | |
|--------------------|---------|------|--------|
| Pus cells (WBCs) | 5-7 | /hpf | 0-4 |
| Epithelial cells | 20-25 | /hpf | 0-5 |
| Red blood cells | 1-2 | /hpf | NIL |
| Crystals | Absent | | Absent |
| Cast | Absent | | Absent |
| Amorphous deposits | Absent | | Absent |
| Bacteria | Present | | Absent |
| Yeast cells | Absent | | Absent |
| Other | Absent | | Absent |

END OF REPORT

Dr. Kusum Heda
M.D.(Patho.)

Dr. Nishi Prasad
M.D.(Patho.)

Consultant Radiologist & Sonologist

Dr. Roopa Goyal

MD (Radio-Diagnosis)

GOYAL
DIAGNOSTICS
4-D ULTRASOUND • COLOUR DOPPLER

SHOP NO. 16-17, 1ST FLOOR SHOPPING CENTRE, OPP. JLN HOSPITAL, AJMER -305 001 PHONE : 2428948

Patient Name : KAMLA

Age / Gender : 43 years / Female

Endo ID : 173339

Organization : Goyal Diagnostics Profile

Referral : MEDIWHEEL



Collected Date & Time : Feb 24, 2024, 01:21 p.m.

Reported Date & Time : Feb 24, 2024, 04:17 p.m.

Sample ID :



240550083

| Test Description | Value(s) | Unit(s) | Reference Range |
|------------------|----------|---------|-----------------|
|------------------|----------|---------|-----------------|

HAEMATOLOGY

BLOOD GROUP ABO AND RHTYPE

'A' POSITIVE

Method : Gel Technique & Tube Agglutination

Medical Remark :

The blood group done is forward blood group only. In case of any discrepancy kindly contact the lab

END OF REPORT

Dr. Kusum Heda
M.D.(Patho.)

Dr. Nishi Prasad
M.D.(Patho.)

Patient Name : KAMLA

Age / Gender : 43 years / Female

Endo ID : 173339

Organization : Goyal Diagnostics Profile

Referral : MEDIWHEEL

Collected Date & Time : Feb 24, 2024, 01:21 p.m.

Reported Date & Time : Feb 24, 2024, 03:00 p.m.

Sample ID :







240550083

| Test Description | Value(s) | Unit(s) | Reference Range |
|------------------|----------|---------|-----------------|
|------------------|----------|---------|-----------------|

BIOCHEMISTRY

LIPID PROFILE

| | | | |
|--|-------------|-------|---|
| Cholesterol Total Method : ENZYMETIC COLORIMETRIC METHOD CHOD - POD | 237.0 | mg/dL | 130 -250 |
| Triglycerides Method : ENZYMETIC COLORIMETRIC | 124.3 | mg/dL | 60 -170 |
| HDL Cholesterol Method : PHOSPHOTUNGSTIC ACID | 45.3 | mg/dL | Normal: 40-60 Major Risk for Heart: > 60 |
| VLDL Cholesterol Method : Calculated | 24.86 | mg/dL | 6 - 38 |
| LDL Cholesterol Method : Calculated | 166.84 | mg/dL | Optimal < 100 Near / Above Optimal 100-129 Borderline High 130-159 High 160-189 Very High >or = 190 |
| CHOL/HDL Ratio Method : Calculated | 5.23 | | 2.6-4.9 |
| LDL/HDL Ratio Method : Calculated | 3.68 | | 0.5-3.4 |

END OF REPORT

Dr. Kusum Heda
M.D.(Patho.)

Dr. Nishi Prasad
M.D.(Patho.)

Patient Name : KAMLA

Age / Gender : 43 years / Female

Endo ID : 173339

Organization : Goyal Diagnostics Profile

Referral : MEDIWHEEL

Collected Date & Time : Feb 24, 2024, 01:21 p.m.

Reported Date & Time : Feb 24, 2024, 03:01 p.m.

Sample ID :



240550083

| Test Description | Value(s) | Unit(s) | Reference Range |
|------------------|----------|---------|-----------------|
|------------------|----------|---------|-----------------|

BIOCHEMISTRY

LIVER FUNCTION TEST

| | | | |
|--|-------------|-------|--|
| Bilirubin - Total | 0.50 | gm/dl | 0.0 - 1.20 |
| Bilirubin - Direct | 0.15 | mg/dL | 0.0 - 0.30 |
| Bilirubin - Indirect | 0.35 | mg/dL | 0.1 - 1.0 |
| Method : Calculated | | | |
| ASPARTATE AMINO TRANSFERASE (SGOT-AST) | 33.0 | U/L | 5.0 - 40.0 |
| Method : IFCC with Serum | | | |
| ALANINE AMINO TRANSFERASE (SGPT-ALT) | 58.5 | U/L | 5.0 - 40.0 |
| Method : IFCC with POD Serum | | | |
| Alkaline Phosphatase | 75.3 | U/L | MALE & FEMALE 4-19 YEAR: 54-369 U/L 20-59 YEAR: 42-98 U/L >60 YEAR: 53-141 U/L |
| Method : IFCC with Serum | | | |
| Total Protein | 6.52 | g/dL | 6.00 - 8.00 |
| Method : Biuret, with Serum | | | |
| Albumin | 3.65 | g/dL | 3.40 - 5.50 |
| Method : Tech; BCG with Serum | | | |
| Globulin | 2.87 | g/dL | 1.5 - 3.5 |
| Method : Calculated | | | |
| A/G Ratio | 1.27 | | 1.5 - 2.5 |
| Method : Calculated | | | |

END OF REPORT

Dr. Kusum Heda
M.D.(Patho.)

Dr. Nishi Prasad
M.D.(Patho.)

Patient Name : KAMLA

Age / Gender : 43 years / Female

Endo ID : 173339

Organization : Goyal Diagnostics Profile

Referral : MEDIWHEEL



Collected Date & Time : Feb 24, 2024, 01:21 p.m.

Reported Date & Time : Feb 24, 2024, 03:22 p.m.

Sample ID :



240550083

| Test Description | Value(s) | Unit(s) | Reference Range |
|------------------|----------|---------|-----------------|
|------------------|----------|---------|-----------------|

HAEMATOLOGY

HbA1c (GLYCOSYLATED HEMOGLOBIN)

5.4

%

> 8% Action Suggested

BLOOD

7 - 8 % Good Control

Method : Nephelometry Methodology

6 - 7 % Near Normal Glycemia

< 6% Normal level

Instrument: Mispa i2

Clinical Information:

Glycated hemoglobin measurement is not appropriate where there has been a change in diet or treatment within 6 weeks. Hence, people with recent blood loss, hemolytic anemia, or genetic differences in the hemoglobin molecule (hemoglobinopathy and Hb variants viz: HbS, HbC, HbE, HbD, elevated HbF, as well as those that have donated blood recently, are not suitable for this test. Conditions associated with false increased HbA1C values: HbF, Uremia, Lead Poisoning, Hypertriglyceridemia, Alcoholism, Opiate addiction, Iron deficiency state, Postsplenectomy, Hyperbilirubinemia, Chronic aspirin therapy. Conditions associated with false low HbA1C values: HbS, HbC, Hemolytic anemia, Pregnancy, Acute or chronic blood loss

AVERAGE BLOOD GLUCOSE

108.28

90 - 120 Very Good Control

121 - 150 Adequate Control

151 - 180 Sub-optimal Control

181 - 210 Poor Control

> 211 Very Poor Control

END OF REPORT

Dr. Kusum Heda
M.D.(Patho.)

Dr. Nishi Prasad
M.D.(Patho.)

Patient Name : KAMLA

Age / Gender : 43 years / Female

Endo ID : 173339

Organization : Goyal Diagnostics Profile

Referral : MEDIWHEEL

Collected Date & Time : Feb 24, 2024, 01:21 p.m.

Reported Date & Time : Feb 24, 2024, 03:01 p.m.

Sample ID :







240550083

| Test Description | Value(s) | Unit(s) | Reference Range |
|--|----------|---------|-----------------|
| IMMUNOLOGY | | | |
| T3-Triiodothyronine Method : CHEMILUMINESCENCE | 1.08 | ng/mL | 0.60-1.81 |
| T4-Thyroxine Method : CHEMILUMINESCENCE | 8.6 | ug/dL | 4.5 -10.9 |
| TSH -ULTRA SENSITIVE Method : CHEMILUMINESCENCE | 4.02 | uIU/mL | 0.35-5.50 |

Interpretation:

TSH measurement is useful in screening and diagnosis for euthyroidism, hyperthyroidism and hypothyroidism. TSH levels may be affected by acute illness and drugs like doapmine and glucocorticoids. Low or undetectable TSH is suggestive of graves disease TSH between 5.5 to 15.0 with normal T3 T4 indicates impaired thyroid hormone or subclinical hypothyroidism or normal T3 T4 with slightly low TSH suggests subclinical Hyperthyroidism. TSH suppression does not reflect severity of hyperthyroidism therefore , measurement of FT3 FT4 is important. FreeT3 is first hormone to increase in early Hyperthyroidism. Only TSH level can prove to be misleading in patients on treatment. Therefore FreeT3 , FreeT4 along with TSH should be checked.

****END OF REPORT****

Dr. Kusum Heda
M.D.(Patho.)

Dr. Nishi Prasad
M.D.(Patho.)

Consultant Radiologist & Sonologist

Dr. Roopa Goyal

MD (Radio-Diagnosis)

GOYAL
DIAGNOSTICS
4-D ULTRASOUND • COLOUR DOPPLER

SHOP NO. 16-17, 1ST FLOOR SHOPPING CENTRE, OPP. JLN HOSPITAL, AJMER -305 001 PHONE : 2428948

Patient Name : KAMLA

Age / Gender : 43 years / Female

Endo ID : 173339

Organization : Goyal Diagnostics Profile

Referral : MEDIWHEEL



Collected Date & Time : Feb 24, 2024, 01:21 p.m.

Reported Date & Time : Feb 24, 2024, 03:01 p.m.

Sample ID :



240550083

| Test Description | Value(s) | Unit(s) | Reference Range |
|------------------|----------|---------|-----------------|
|------------------|----------|---------|-----------------|

BIOCHEMISTRY

| | | | |
|--|------|-------|-------------|
| Urea Method : Uricase | 22.8 | mg/dL | 10.0 - 40.0 |
| CREATININE Method : Serum, Jaffe | 0.63 | mg/dL | 0.60 - 1.40 |

END OF REPORT

Dr. Kusum Heda
M.D.(Patho.)

Dr. Nishi Prasad
M.D.(Patho.)

Consultant Radiologist & Sonologist

Dr. Roopa Goyal

MD (Radio-Diagnosis)

GOYAL
DIAGNOSTICS
4-D ULTRASOUND • COLOUR DOPPLER

SHOP NO. 16-17, 1ST FLOOR SHOPPING CENTRE, OPP. JLN HOSPITAL, AJMER -305 001 PHONE : 2428948

Patient Name : KAMLA

Age / Gender : 43 years / Female

Endo ID : 173339

Organization : Goyal Diagnostics Profile

Referral : MEDIWHEEL





Collected Date & Time : Feb 24, 2024, 01:21 p.m.

Reported Date & Time : Feb 24, 2024, 03:01 p.m.

Sample ID :





240550083

| Test Description | Value(s) | Unit(s) | Reference Range |
|------------------|----------|---------|-----------------|
|------------------|----------|---------|-----------------|

BIOCHEMISTRY

| | | | |
|--------------------------------|------------|-------|---------|
| Uric Acid | 3.2 | mg/dL | 3.5-7.0 |
| Method : Uricase, Colorimetric | | | |

END OF REPORT

Dr. Kusum Heda
M.D.(Patho.)

Dr. Nishi Prasad
M.D.(Patho.)

Consultant Radiologist & Sonologist

Dr. Roopa Goyal

MD (Radio-Diagnosis)

GOYAL
DIAGNOSTICS
4-D ULTRASOUND • COLOUR DOPPLER

SHOP NO. 16-17, 1ST FLOOR SHOPPING CENTRE, OPP. JLN HOSPITAL, AJMER -305 001 PHONE : 2428948

Patient Name : KAMLA

Age / Gender : 43 years / Female

Endo ID : 173339

Organization : Goyal Diagnostics Profile

Referral : MEDIWHEEL



Collected Date & Time : Feb 24, 2024, 01:21 p.m.

Reported Date & Time : Feb 24, 2024, 03:21 p.m.

Sample ID :



240550083

| Test Description | Value(s) | Unit(s) | Reference Range |
|------------------|----------|---------|-----------------|
|------------------|----------|---------|-----------------|

BIOCHEMISTRY

| | | | |
|-----------------------|-----|-------|--------------|
| Calcium | 9.2 | mg/dL | 8.50 - 10.20 |
| Method : Arsenazo III | | | |

END OF REPORT

Dr. Kusum Heda
M.D.(Patho.)

Dr. Nishi Prasad
M.D.(Patho.)

Consultant Radiologist & Sonologist

Dr. Roopa Goyal

MD (Radio-Diagnosis)

GOYAL
DIAGNOSTICS
4-D ULTRASOUND • COLOUR DOPPLER

SHOP NO. 16-17, 1ST FLOOR SHOPPING CENTRE, OPP. JLN HOSPITAL, AJMER -305 001 PHONE : 2428948

Patient Name : KAMLA

Age / Gender : 43 years / Female

Endo ID : 173339

Organization : Goyal Diagnostics Profile

Referral : MEDIWHEEL





Collected Date & Time : Feb 24, 2024, 01:21 p.m.

Reported Date & Time : Feb 24, 2024, 03:28 p.m.

Sample ID :





240550083

| Test Description | Value(s) | Unit(s) | Reference Range |
|------------------|----------|---------|-----------------|
|------------------|----------|---------|-----------------|

BIOCHEMISTRY

| | | | |
|---|--------------|-------|------------|
| Glucose fasting Method : Fluoride Plasma-F, Hexokinase | 113.0 | mg/dL | 70.0-110.0 |
|---|--------------|-------|------------|

END OF REPORT

Dr. Kusum Heda
M.D.(Patho.)

Dr. Nishi Prasad
M.D.(Patho.)

Consultant Radiologist & Sonologist

Dr. Roopa Goyal

MD (Radio-Diagnosis)

GOYAL
DIAGNOSTICS
4-D ULTRASOUND • COLOUR DOPPLER

SHOP NO. 16-17, 1ST FLOOR SHOPPING CENTRE, OPP. JLN HOSPITAL, AJMER -305 001 PHONE : 2428948

Patient Name : KAMLA

Age / Gender : 43 years / Female

Endo ID : 173339

Organization : Goyal Diagnostics Profile

Referral : MEDIWHEEL





Collected Date & Time : Feb 24, 2024, 04:48 p.m.

Reported Date & Time : Feb 24, 2024, 05:32 p.m.

Sample ID :



240550176

| Test Description | Value(s) | Unit(s) | Reference Range |
|------------------|----------|---------|-----------------|
|------------------|----------|---------|-----------------|

BIOCHEMISTRY

| | | | |
|--|-------|-------|----------|
| Blood Glucose-Post Prandial Method : Hexokinase | 125.3 | mg/dL | 70 - 140 |
|--|-------|-------|----------|

END OF REPORT

Dr. Kusum Heda
M.D.(Patho.)

Dr. Nishi Prasad
M.D.(Patho.)