

Patient Name:	MR. BASANT VERMA	MR NO:	FABR0000008482
VISIT NO. :	FABROPV10088	Age / Gender :	31/M
Conducted by :	DR. MUKESH DAMOR	Conducting Date :	13/09/2024

### ECG REPORT

- The Normal Sinus Rhythm.
- Heart Rate is 70 beats per minute.
- Normal PRI – 118 ms, QRS- 94 ms, QT- 382 ms, QTC-412 ms duration.

  
**DR. ABHISHEK GURJAR**  
MS GENERAL SURGERY & ENDOSCOPY SURGERY  
Reg No. M.P. 1186


Licensee: Gurjar Hospital & Endoscopy Centre Pvt. Ltd.

1, Scheme No. 44-B, Siddarth Nagar, BhanwarKuan Square,

A. B. Road, Indore (M.P.) 452 001

E-mail : [ab.road@apolloclinic.com](mailto:ab.road@apolloclinic.com), Visit us at : [www.apolloclinic.com](http://www.apolloclinic.com)

TO BOOK AN APPOINTMENT

 **0731 4870 738**

FOR SAMPLE COLLECTION

 **9893 110 657**

Age / Gender: 31/Male

Date and Time: 13th Sep 24 10:21 AM

Patient ID: 000008481

Patient Name: MR. BASANT



 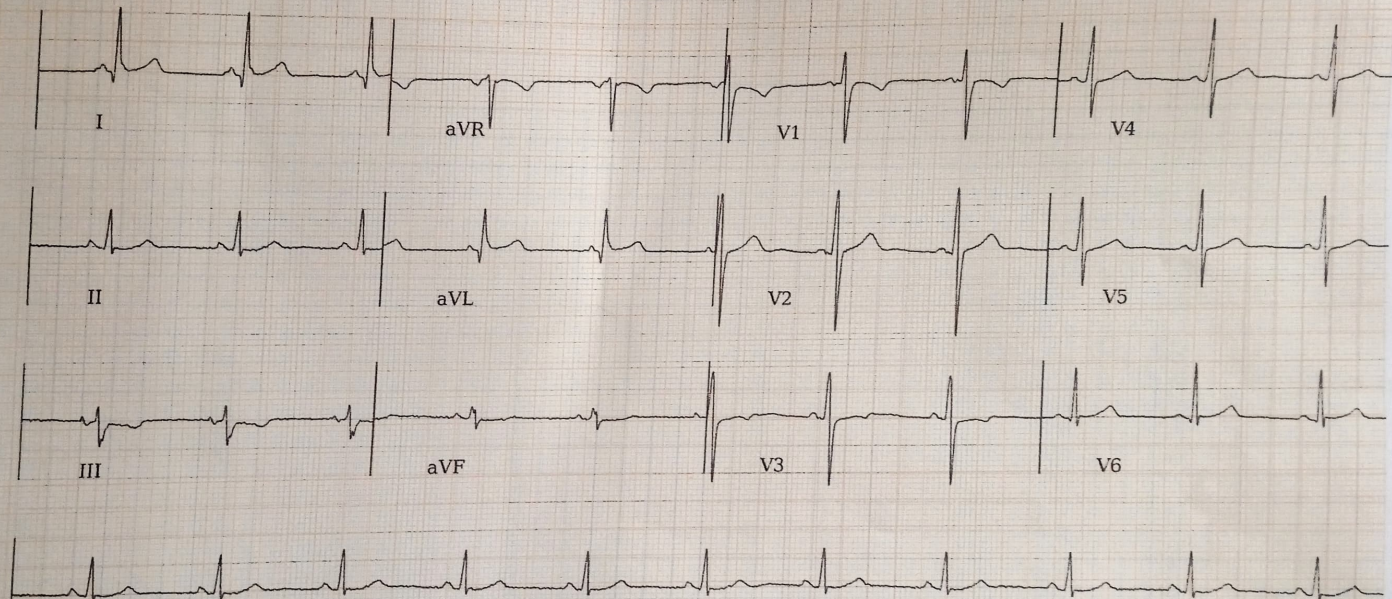 25.0 mm/s 10.0 mm/mV 0-20Hz, 50Hz

AR: 70bpm VR: 70bpm QRSD: 94ms QT: 382ms QTcB: 412ms PRI: 118ms P-R-T: 25° 13° 2°



Date - 13/9/24  
Name - MR. Basant Verma  
Age - 31/M  
BP - 120/80 mm of Hg  
P - 86 B/m  
SPO<sub>2</sub> - 98%  
Height - 176 cm  
Weight - 77 kg  
BMI - 24.9 kg/m<sup>2</sup>

eye test @

fit

**DR. ABHISHEK GURJAR**  
MS GENERAL SURGERY & GASTRO SURGERY  
Reg. No. MP-16104

GURJAR  
MSUR

<b>Patient Name</b>	: Mr. Basant Verma	<b>Age / Gender</b>	: 31Y/Male
<b>UHID/MR No.</b>	: FABR.0000008482	<b>OP Visit No</b>	: FABROPV10088
<b>Visit Date</b>	: 13-09-2024 09:31	<b>Reported on</b>	: 13-09-2024 11:52
<b>Sample Collected on</b>	: 13-09-2024 11:02	<b>Specimen</b>	: Whole Blood (Edta)
<b>Sample No</b>	: WHB1559474		
<b>Ref Doctor</b>	: SELF	<b>Pres Doctor:</b>	:
<b>Emp/Auth/TPA ID</b>	: REEMA BHATNAGAR		
<b>Sponsor Name</b>	: ARCOFEMI HEALTHCARE LIMITED		


**DEPARTMENT OF LABORATORY MEDICINE**

<b>TEST NAME</b>	<b>RESULT</b>	<b>BIOLOGICAL REFERENCE INTERVALS</b>	<b>UNITS</b>
<b>HAEMOGRAM</b>			
HAEMOGLOBIN Method: Non Cyanide,SIs Based	14.7	13-17 gm/dl	gm/dl
TOTAL WBC COUNT: Method: Electrical Impedence	7,000	4000 - 10000	thousand/cumm
RBC COUNT Method: Electrical Impedence	<b>5.72*</b>	4.5 - 5.5	Million/Cumm.
HEMATOCRIT(PCV) Method: Cumulative Pulse	45.8	40 - 50	%
MCV Method: Calculated	<b>80.2*</b>	83 - 101	fl
MCH Method: Calculated	<b>25.7*</b>	27 - 32	pg
MCHC Method: Calculated	32.1	31.5 - 34.5	gm/dl
PLATELET COUNT Method: Electrical Impedence	2.99	1.5 - 4.0	Lakhs/c.mm
NEUTROPHIL Method: Microscopy	50	40 - 80	%
LYMPHOCYTE Method: Microscopy	<b>42*</b>	20 - 40	%
MONOCYTE Method: Microscopy	06	2 - 10	%
EOSINOPHIL Method: Microscopy	02	1 - 6	%
BASOPHIL Method: Microscopy	00	< 1 - 2	%
ESR Method: Westergren's Method	08	M 10 F 12	mm/hr

**End of the report**

*Results are to be correlated clinically*

Lab Technician / Technologist  
GHI0029

  
**DR. S.K SHARMA (V)**  
 MBBS MD  
 MD PATHOLOGY

**Patient Name** : Mr. Basant Verma  
**UHID/MR No.** : FABR.0000008482  
**Visit Date** : 13-09-2024 09:31  
**Sample Collected on** : 13-09-2024 11:02  
**Sample No** : WHB1559474  
**Ref Doctor** : SELF  
**Emp/Auth/TPA ID** : REEMA BHATNAGAR  
**Sponsor Name** : ARCOFEMI HEALTHCARE LIMITED

**Age / Gender** : 31Y/Male  
**OP Visit No** : FABROPV10088  
**Reported on** : 13-09-2024 11:52  
**Specimen** : Whole Blood (Edta)  
**Pres Doctor:** :



**Patient Name** : Mr. Basant Verma  
**UHID/MR No.** : FABR.0000008482  
**Visit Date** : 13-09-2024 09:31  
**Sample Collected on** : 13-09-2024 11:02  
**Sample No** : SR02140171  
**Ref Doctor** : SELF  
**Emp/Auth/TPA ID** : REEMA BHATNAGAR  
**Sponsor Name** : ARCOFEMI HEALTHCARE LIMITED

**Age / Gender** : 31Y/Male  
**OP Visit No** : FABROPV10088  
**Reported on** : 13-09-2024 11:52  
**Specimen** : Serum  
**Pres Doctor:** :

**DEPARTMENT OF LABORATORY MEDICINE**

<u>TEST NAME</u>	<u>RESULT</u>	<u>BIOLOGICAL REFERENCE INTERVALS</u>	<u>UNITS</u>
<b>ALT ( SGPT )</b>			
ALT (SGPT) Method: IFCC WITHOUT P5P	<b>54.0*</b>	Up to 45	U/L
<b>BILIRUBIN - TOTAL</b>			
TOTAL BILIRUBIN .. Method: Diazo.	0.76	Adults: 0-2.0 Cord: < 2 Newborns, premature 0-1 days: 1.0-8.0 1-2 days: 6.0-12.0 3-5 days: 10.0-14.0 Newborns, full term: 0-1 days: 2.0-6.0 1-2 days: 6.0-10.0 3-5 days: 4.0-8.0	mg/dl
<b>GLUCOSE - ( FASTING )</b>			
GLUCOSE FASTING,, Method: (GOD-POD)	81.0	CHILD Child: 60-100 Cord Blood: 45-96 Newborn(1day) : 40-60 Newborn>1day : 50-80 ADULT Normal: <100 Pre-diabetes: 100-125 Diabetes: 126	mg/dl
<b>CREATININE</b>			
CREATININE .. Method: Enzymatic	1.21	ADULT MALE: 0.7-1.3 Female: 0.6-1.1 (0-2) Months Newborn: 0.3-1.0 (1-10) Years Child: 0.3-0.7 2 Months- 1 Years Infant: 0.2-0.4 (10-19) Years Adolescent: 0.5-1.0	mg/dl


**End of the report**

**Patient Name** : Mr. Basant Verma  
**UHID/MR No.** : FABR.0000008482  
**Visit Date** : 13-09-2024 09:31  
**Sample Collected on** : 13-09-2024 11:02  
**Sample No** : SR02140171  
**Ref Doctor** : SELF  
**Emp/Auth/TPA ID** : REEMA BHATNAGAR  
**Sponsor Name** : ARCOFEMI HEALTHCARE LIMITED

**Age / Gender** : 31Y/Male  
**OP Visit No** : FABROPV10088  
**Reported on** : 13-09-2024 11:52  
**Specimen** : Serum  
**Pres Doctor:** :

*Results are to be correlated clinically*

Lab Technician / Technologist  
GHI0029



DR. S.K SHARMA (V)  
MBBS MD  
MD PATHOLOGY



<b>Patient Name</b>	: Mr. Basant Verma	<b>Age / Gender</b>	: 31Y/Male
<b>UHID/MR No.</b>	: FABR.0000008482	<b>OP Visit No</b>	: FABROPV10088
<b>Visit Date</b>	: 13-09-2024 09:31	<b>Reported on</b>	: 13-09-2024 11:52
<b>Sample Collected on</b>	: 13-09-2024 11:02	<b>Specimen</b>	: Urine
<b>Sample No</b>	: UR1125205	<b>Pres Doctor:</b>	:
<b>Ref Doctor</b>	: SELF		
<b>Emp/Auth/TPA ID</b>	: REEMA BHATNAGAR		
<b>Sponsor Name</b>	: ARCOFEMI HEALTHCARE LIMITED		

**DEPARTMENT OF LABORATORY MEDICINE**


**URINE ROUTINE EXAMINATION**

Tests	CLINICAL PATHOLOGY			
	Result	Units	Biological Ref Range	Test Method
<b>URINE EXAMINATION</b>				
<u>Physical Examination</u>				
Colour	: Pale Yellow			
Quantity	:30	ML		
Appearance	: Clear			
Specific Gravity	:1.010		1.010 - 1.030	
Reaction (pH)	: Acidic			
<u>Chemical Examination</u>				
Proteins	: Absent			
Glucose	: Absent			
Occult Blood	: Absent			
Ketones	: Absent			
Urobilinogen	: Normal			
Bile Pigments	: Absent			
<u>Microscopic Examination</u>				
Red Blood Cells	:NIL	/hpf	00 - 03	
Pus Cells	:2-3	/hpf	00 - 05	
Epithelial Cells	:1-2	/hpf		
Casts	: Absent			
Crystals	: Absent			
Amorphous Deposits	: Absent			

**End of the report**

*Results are to be correlated clinically*

Lab Technician / Technologist  
GHI0029

  
 DR. S.K SHARMA (V)  
 MBBS MD



**Patient Name** : Mr. Basant Verma  
**UHID/MR No.** : FABR.0000008482  
**Visit Date** : 13-09-2024 09:31  
**Sample Collected on** : 13-09-2024 11:02  
**Sample No** : UR1125205  
**Ref Doctor** : SELF  
**Emp/Auth/TPA ID** : REEMA BHATNAGAR  
**Sponsor Name** : ARCOFEMI HEALTHCARE LIMITED

**Age / Gender** : 31Y/Male  
**OP Visit No** : FABROPV10088  
**Reported on** : 13-09-2024 11:52  
**Specimen** : Urine  
**Pres Doctor:** :

---

MD PATHOLOGY



<b>Patient Name</b>	: Mr. Basant Verma	<b>Age / Gender</b>	: 31Y/Male
<b>UHID/MR No.</b>	: FABR.0000008482	<b>OP Visit No</b>	: FABROPV10088
<b>Visit Date</b>	: 13-09-2024 09:31	<b>Reported on</b>	: 13-09-2024 13:56
<b>Sample Collected on</b>	: 13-09-2024 11:02	<b>Specimen</b>	: Plasma(PP)
<b>Sample No</b>	: PLP791749		
<b>Ref Doctor</b>	: SELF	<b>Pres Doctor:</b>	:
<b>Package Name</b>	: ARCOFEMI - MEDIWHEEL - PMC PACK H - PAN INDIA - FY2324		
<b>Emp/Auth/TPA ID</b>	: REEMA BHATNAGAR		
<b>Sponsor Name</b>	: ARCOFEMI HEALTHCARE LIMITED		


**DEPARTMENT OF LABORATORY MEDICINE**

<u>TEST NAME</u>	<u>RESULT</u>	<u>BIOLOGICAL REFERENCE INTERVALS</u>	<u>UNITS</u>
<b>GLUCOSE - ( POST PRANDIAL)</b>			
GLUCOSE POST PRANDIAL, Method: GOD-PAP	102.0	Normal: <140	mg/dl

**End of the report**

*Results are to be correlated clinically*

Lab Technician / Technologist  
GHI0029

  
 DR. S.K SHARMA (V)  
 MBBS MD  
 MD PATHOLOGY



Patient ID:	13092403	Patient Name:	MR.BASANT VERMA 31YRS
Age:	31Y/M	Sex:	M
Study Date:	13/9/2024 10:40:18 AM	Ref. By:	DR.SELF

### X-RAY CHEST PA VIEW

Both lung fields are clear.

Both costophrenic angles appear normal.

The hila, mediastinal and diaphragmatic outlines appear normal.

Cardiac silhouette appears normal.

The bony thoracic cage and soft tissues are normal.

### IMPRESSION

\* No significant abnormality is seen.



Dr. Shardul Gund  
MD RADIOLOGY  
MMC 2018030488





**Patient Name** : Mr. Basant Verma  
**UHID/MR No.** : FABR.0000008482  
**Visit Date** : 13-09-2024 11:06  
**Sample Collected on** : 13-09-2024 11:44  
**Sample No** : ED906704  
**Ref Doctor** : SELF

**Age / Gender** : 31Y/Male  
**OP Visit No** : FABROPV10090  
**Reported on** : 13-09-2024 11:52  
**Specimen** : EDTA Blood  
**Pres Doctor:** :

---

**DEPARTMENT OF LABORATORY MEDICINE**


---

<u>TEST NAME</u>	<u>RESULT</u>	<u>BIOLOGICAL REFERENCE INTERVALS</u>	<u>UNITS</u>
<b>BLOOD GROUP AND RH TYPE</b>			
BLOOD GROUP AND RH TYPE	"B" Rh POSITIVE		

**End of the report**

*Results are to be correlated clinically*

Lab Technician / Technologist  
GHI0029



DR. S.K SHARMA (V)  
MBBS MD  
MD PATHOLOGY



## CERTIFICATE OF MEDICAL FITNESS

This is to certify that I have conducted the clinical examination

of MR Basant VERMA on 13/09/2024

After reviewing the medical history and on clinical examination it has been found that he/she is

	Tick
<ul style="list-style-type: none"> <li>• Medically Fit</li> </ul>	<input checked="" type="checkbox"/>
<ul style="list-style-type: none"> <li>• Fit with restrictions/recommendations</li> </ul> <p>Though following restrictions have been revealed, in my opinion, these are not impediments to the job.</p> <p>1.....</p> <p>2.....</p> <p>3.....</p> <p>However, the employee should follow the advice/medication that has been communicated to him/her.</p> <p>Review after _____</p>	
<ul style="list-style-type: none"> <li>• Currently Unfit. Review after _____ recommended</li> </ul>	
<ul style="list-style-type: none"> <li>• Unfit</li> </ul>	

Dr. 


  
**DR. ASHISH**  
 Medical Surgeon  
 The Apollo Clinic,  
 MS GENERAL SURGERY  
 Reg. No.