



PARKLINE DIAGNOSTICS PVT. LTD.

L.G. 3, 4 & 5, Bhuvana Towers, S.D. Road, Secunderabad - 500 003.
Tel : +91 40-2784 5852, 6649 1787, 7995421787, 7093445852, Fax : +91 40 2784 7864
Email parklinediagnostics@gmail.com www.parklinediagnostics.com



NABL Accredited
Certificate No.MC-2564

MEDICAL EXAMINATION REPORT

Name	MS. Neduri Bhavya		Date :	13/11/2021		
Company	Olo: mediawheel		Reg. No. :	1495184		
Contact No.	8142203000		Sex	<input checked="" type="checkbox"/> M	Age :	<input type="checkbox"/> 30
Type	Pre-Emp		Emp. No.:	116439		
	Overseas		Height	163 cm		
	Annual	<input checked="" type="checkbox"/>	Weight	67 kg		
Remarks	Lab of Physical parameters with in (N) limits. - Hypercholesterolemia Advice follow up.					
Fitness Status	Medically Fit / Unfit		Physician's Signature DR. PRIYANKA SANNIDHI MBBS			

Regn. No : 11351

COMPREHENSIVE MEDICAL EXAMINATION REPORT

NAME Mr: Neduri Shanya

AGE 30 yrs / F

MARITAL STATUS Married CHILDREN: M F

IDENTIFICATION (IF ANY) A mole on (L) side of Neck.



PAST HISTORY

Any family H/o : High Blood Pressure, Heart Disease, Tuberculosis, Diabetes, Asthma, Cancer

Mother : 7 yrs

Any personal H/o Major illness like : Typhoid..... No Jaundice..... No Etc.

Any H/o STD..... No Skin infection..... No

H/o Blood Transfusion..... No Recent Vaccination..... COVAXIN 2 Doses ✓

H/o Epilepsy..... No Giddiness..... No

H/o Surgery..... No Fracture in the past..... No

Any Personal H/O.

High Blood Pressure, Heart Disease Tuberculosis, Diabetes, Asthma, Cancer

Drug Abuse, Drug Allergy, Micturition, Bowels, Alcohol, Smoking, Sleep, MC, Wt. Loss/Wt. Gain

Present illness / Medication

GENERAL EXAMINATION

Conjunctiva : (N)
 Skin : (N)
 Ears : (N)
 Nose : (N)
 Throat & Oral Cavity : (N)

Bone, Joints : No
 Nutritional Status : Healthy
 Lymph Nodes : No
 Edema Feet : No
 Varicose Veins : No

Distant Vision : Near Vision :

Right Eye: 6/6

With glasses / Without glasses

left Eye : 6/6

with glasses / without glasses

Colour Vision : BE normal

Right Eye: N6

With glasses / Without glasses

left Eye : N6

with glasses / without glasses

Ophthalmologist's Signature

DR. KATTA
M.B.B.S. D.O.
ENT (AMCI)

Right Ear

Hearing :

(N)

Rinee's Test ;

+ve

Weber Test :

Centralised

Discharge :

No discharge

Left Ear

(N)

+ve

No discharge

Dr. Hari Krishna Reddy

Dr. D. Hari Krishna Reddy
MS (ENT)
Head & Neck Surgeon
Reg. No: 88379

SYSTEMIC EXAMINATION

Pulse : 80 bpm

B.P. : 130/90 mmHg

Lungs : A. Shape of Chest B/L symmetrical.
B. Breath Sounds (N)
C. Adventitious Sounds

Heart : A. Sounds S₁ S₂ ⊕
B. Murmurs No murmur

Abdomen : A. Liver (N)
B. Spleen (N)
C. Piles No piles.
D. Any Lump No

Nervous System

A. Higher Function : (N)
B. Cranial Nerves : (N)
C. Sensory System : (N)
D. Motor System : (N)
E. Jerks : (N)

General : A. Hernia NO
B. Hydrocele NO
C. Varicocele NO

Breast : Rt _____ Lt. _____

CANDIDATE'S DECLARATION

I hereby solemnly declare that I am not suffering from Asthma, Hypertension, Diabetes, Occult Psychological disorders or any other ailment which can be suppressed without my voluntary declaration.

Date :



Signature

Place :

Note : General Physical Examination and Investigation included in the health check-up Have certain limitations and may not be able to detect all latent and asymptomatic diseases. Any new symptoms developing after the health check-up or persisting thereafter should be brought to the attention of the treating physician.



PARKLINE DIAGNOSTICS PVT. LTD.

L.G. 3, 4 & 5, Bhuvana Towers, S.D. Road, Secunderabad - 500 003. Tel : +91 40-2784 5852, 6649 1787, 7995421787, 7093445852, Fax : +91 40 2784 7864 Email parklinediagnostics@gmail.com www.parklinediagnostics.com



NABL Accredited
Certificate No.MC-2566

ENT CONSULTATION

S.No. 1495184

Emp.No.

Date 13/11

Name Neduri Bhanya.

Age 30 Yrs

Sex M/F

EARS :

Right

Left

EAC

: patent, no cerumen

-ob-

TM

: Intact, pearly white.
Cone of light

-ob-

TFT

: Rinne's +ve

Rinne's +ve.

Weber's - central line

NOSE

: Septum Deviated to (R). Bil. Turbinate (N). Polyps (N) not seen

THROAT

: Oropharynx (N). Bil. vocal cords (N) moving freely
Arytenoids, Bil. - Adenoids

NECK

: (N)

IMPRESSION:

ENT. Devs to (R).

Dr. B. Hari Krishna Reddy

Dr. B. Hari Krishna Reddy
MS (ENT)
Head & Neck Surgeon

Reg. No: 88379

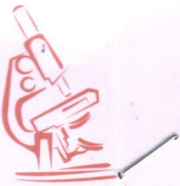

PARKLINE DIAGNOSTICS PVT. LTD.

L.G. 3, 4 & 5, Bhuvana Towers, Sarojini Devi Road, Secunderabad - 500 003 Tel. +91 40-2784 5852
6649 1787 Fax :+91 40 2784 7864 Email : parklinediagnostics@gmail.com www.parklinediagnostics.com



NABL Accredited
Certificate No. MC-2566

TEST REPORT

Name : Ms . NEDURI BHAVYA [116439]
Age / Gender : 30 Years / Female
Ref.By : Medi Wheel
Req. No : BIL1495184

TID : UMR0584305
Registered on : 13-Nov-2021 10:24 AM
Reported On : 13-Nov-2021 02:19 PM

DEPARTMENT OF ULTRASOUND Ultrasound Whole Abdomen

LIVER : Normal in size and echotexture. No focal lesions.
No IHBD /CBD dilatation. Portal vein is normal.

SPLEEN: Normal in size and echotexture. No focal lesion seen.

GALL BLADDER: Well distended. No sludge / gall stones / sol.
Gall bladder - Wall thickness is normal.
No pericholecystic oedema.

PANCREAS : Normal in size and echotexture.No calcification / sol.
Pancreatic duct is normal. No peripancreatic fluid collection.

RIGHT KIDNEY : 10.12 x 4.92 cms.
Normal in size and echotexture.
Cortical thickness is normal.
No evidence of calculi / sol.
Pelvi calyceal system is normal.

LEFT KIDNEY : 10.87 x 4.86 cms.
Normal in size and echotexture.
Cortical thickness is normal.
No evidence of calculi / sol.
Pelvi calyceal system is normal.

URINARY BLADDER : Well distended.Normal in contour.
Wall thickness is normal. No calculus / sol.

UTERUS : Anteverted measuring 7.84 x 4.92 x 3.82 cms - Normal in size and echotexture.
No space occupying lesion is seen.
Cervix is normal in size and echopattern.

ENDOMETRIUM : 8 mm -Normal.

OVARIES : Right ovary : 2.31 x 1.92 cms and Left ovary : 2.84 x 1.86 cms.
Both ovaries normal in size and echotexture.
No adnexal mass seen.
No fluid in POD.

IMPRESSION : No significant sonographic abnormality detected.
Clinical correlation.

The Test marked with*are not accredited by NABL

Dr. Prajakta Sukhadeve
Dr. PRAJAKTA SUKHADEVE
DNB RADIOLOGY
Reg. No. 68493

Lab Timings (Weekdays) : 7.00 am to 8.30 pm

Sundays & Holidays : 7.00 am to 1.00 pm

Radiologists Timings (Weekdays) : 7.30 am to 1.30 pm
& 5.30 pm to 7.45 pm

Sundays & Holidays : 7.30 am to 9.30 am



PARKLINE DIAGNOSTICS PVT. LTD.

L.G. 3, 4 & 5, Bhuvana Towers, Sarojini Devi Road, Secunderabad - 500 003 Tel. +91 40-2784 5852
6649 1787 Fax :+91 40 2784 7864 Email : parklinediagnostics@gmail.com www.parklinediagnostics.com



NABL Accredited
Certificate No. MC-2566

TEST REPORT

Name : Ms . NEDURI BHAVYA [116439]
Age / Gender : 30 Years / Female
Ref.By : Medi Wheel
Req. No : BIL1495184

TID : UMR0584305
Registered on : 13-Nov-2021 10:24 AM
Reported On : 13-Nov-2021 12:20 PM

DEPARTMENT OF X-RAY X-Ray Chest PA View

Lung fields are clear.

Cardia is normal.


Hila are normal.

C P angles are free.

Bony cage is normal.

Soft tissues are normal.

IMPRESSION : NORMAL CHEST XRAY.


Dr. PRAJANTA SUKHADEVI
DNB RADIOLOGY
Reg. No. 68493

The Test marked with*are not accredited by NABL

Lab Timings (Weekdays) : 7.00 am to 8.30 pm

Sundays & Holidays : 7.00 am to 1.00 pm

Radiologists Timings (Weekdays) : 7.30 am to 1.30 pm
& 5.30 pm to 7.45 pm

Sundays & Holidays : 7.30 am to 9.30 am

MS.NEDURI BHAVYA
Female 30Years

HR : 79 bpm
P : 114 ms
PR : 174 ms
QRS : 78 ms
QT/QTc : 358/411 ms
P/QRS/T : 63/70/40 °
RV5/SV1 : 1.611/0.665 mV

hnm

W

Dr. M. SUDHIR
MBBS, MD, DNB (Med), D (Pulmonology), FICP
PHYSICIAN & GASTROENTEROLOGIST
Regd. No. 3373
3-2-239, Somasudaram Street,
Secunderabad - 500 003.

Diagnosis Information:
Sinus Arrhythmia
Poor R Wave Progression(V3)

Report Confirmed by:

PATIENT SUMMARY REPORT

PARKLINE DIAGNOSTICS PVT.LTD

ID : 1495184
NAME : MS.NEDURI BHAVYA
AGE / SEX : 30 / FEMALE

EL

HEIGHT (cm) : 163
WEIGHT (kg) : 67
PROTOCOL : BRUCE

AT

REF. BY : MEDIWHEEL
DONE BY : DR.PANDURANGA
TECHNICIAN : G.M.SURESH

CASE HISTORY :

MEDICATION :

OBJECT OF TEST : Routine Check Up.

RISK FACTOR : None.

ACTIVITY : Very Active.

OTHER INVESTIGATION : ECG

REASON FOR TERMINATION : Dyspnea.

EXERCISE TOLERANCE : Moderate (< 10 METS).

EXERCISE INDUCED ARRHYTHMIAS : No.

HAEMO RESPONSE : Normal.

CHRONO RESPONSE : Normal.

FINAL IMPRESSION :

EXTRA COMMENTS :

*Test negative for
Inducible
arrhythmias*

DR PANDURANGA
M.D., DM
Consultant Interventional Cardiologist
Reg No TSMC/FMR/09054

Confirmed By : _____

Signature