

Patient Name: ROBIN KUMAR GOSWAMI

Date and Time: 28th May 22 8:36 AM

Patient ID: 2214821250

Age **44** **11** **24**
years months days

Gender **Male**

Heart Rate **78bpm**

Patient Vitals

BP: NA

Weight: NA

Height: NA

Pulse: NA

Spo2: NA

Resp: NA

Others: _____

Measurements

QSRD: 78ms

QT: 352ms

QTc: 401ms

PR: 162ms

P-R-T: 51° 39' 16°

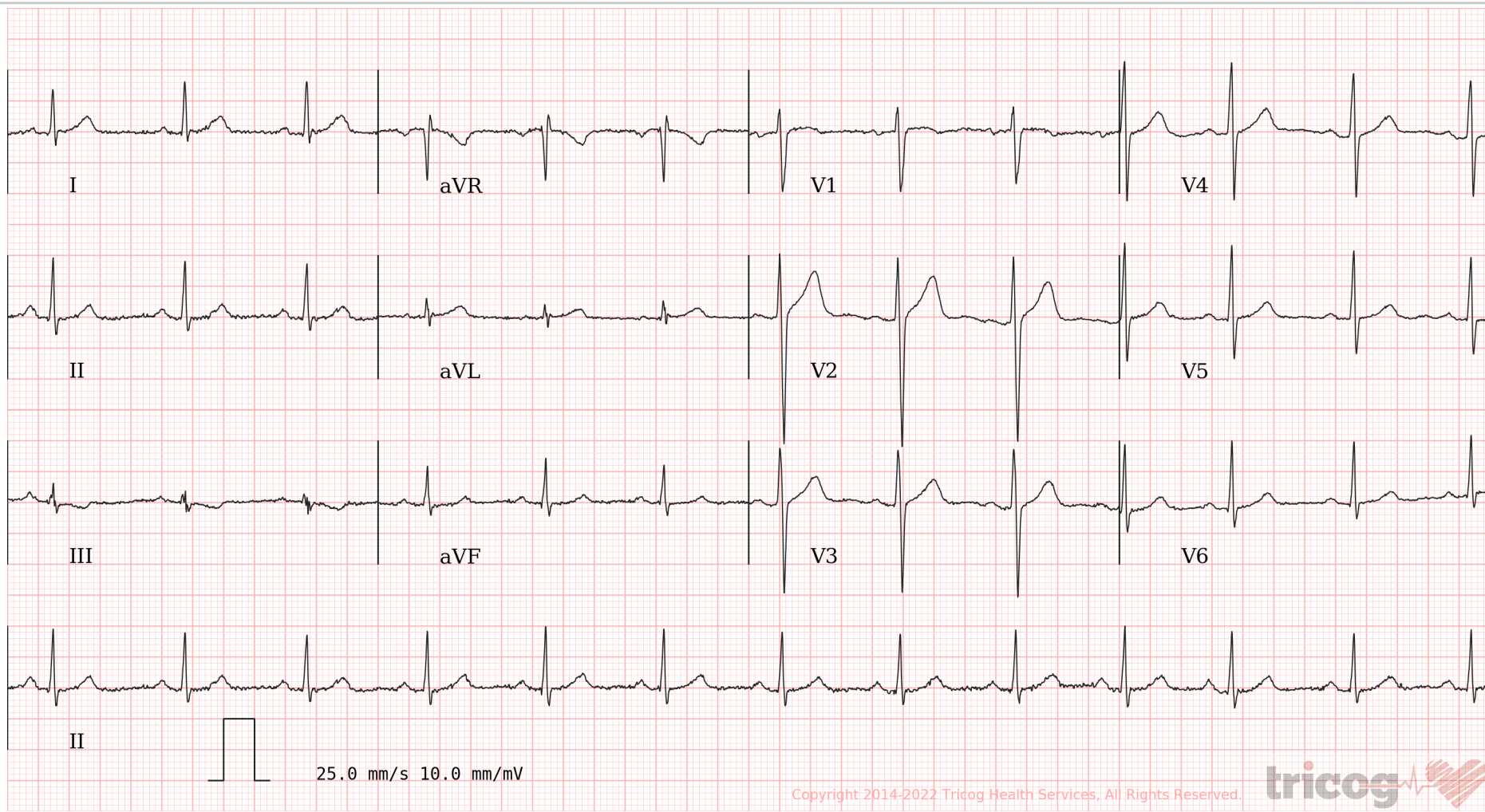

Copyright 2014-2022 Tricog Health Services, All Rights Reserved.



ECG Within Normal Limits: Sinus Rhythm, Normal Axis with Sinus Arrhythmia. Please correlate clinically.

REPORTED BY

Dr. Ajita Bhosale
M.B.B.S./P.G.D.C.C (DIP. Cardiology)
2013062200