

AP0116.



भारत सरकार

Government of India



मासूमा अकबर हुसैन
Masuma Akbar Hussain

जन्म तिथि / DOB : 19/01/1978
महिला / Female



8310 4254 7188

मेरा आधार, मेरी पहचान

46/F

Masuma Akbar

DR. PLUS HEALTHCARE
NATHANI HEIGHTS', B-WING,
42, MUMBAI CENTRAL (EAST)

Dr. Hari Chhablani
DR. HARI CHHABLANI
M.B.B.S.F.C.C.P. (RESP MEDICINE) PGDIPLOMA PGDMLS
FELLOW INTENSIVE CARE
MMC REG. NO. - 91702

MER- MEDICAL EXAMINATION REPORT

Date of Examination	14/09/24	
NAME	MASUMA HUSSAIN.	
AGE	46	Gender Female
HEIGHT(cm)	157	WEIGHT (kg) 62 - BMI-25
B.P.	114/70	
ECG	Inferolat- ST-T changes	
X Ray	NEAD	
Vision Checkup	Color Vision : 	
	Far Vision Ratio : BC - 6/36	
	Near Vision Ratio : RT- N-24 , LT- N-36	
Present Ailments	NIL	
Details of Past ailments (If Any)	Not Significant	
Comments / Advice : <u>She /He is Physically Fit</u>	Fit	
-		


DR. HARI CHHABLANI
 M.B.B.S., F.C.C.P. (RESPIRATORY MEDICINE) PGDHHM
 FELLOW INTENSIVE CARE
 MMC REG. NO. - 91702
 Signature with Stamp of Medical Examiner

CERTIFICATE OF MEDICAL FITNESS

This is to certify that I have conducted the clinical examination

of _____ on _____

After reviewing the medical history and on clinical examination it has been found that he/she is

	Tick
<ul style="list-style-type: none"> • Medically Fit 	<input type="checkbox"/>
<ul style="list-style-type: none"> • Fit with restrictions/recommendations <p>Though following restrictions have been revealed, in my opinion, these are not impediments to the job.</p> <p>1.....</p> <p>2.....</p> <p>3.....</p> <p>However the employee should follow the advice/medication that has been communicated to him/her.</p> <p>Review after _____</p>	<input type="checkbox"/>
<ul style="list-style-type: none"> • Currently Unfit. Review after _____ recommended 	<input type="checkbox"/>
<ul style="list-style-type: none"> • Unfit 	<input type="checkbox"/>

Dr. _____
Medical Officer
The Apollo Clinic, (Location)

This certificate is not meant for medico-legal purposes

78963336 / MASUMA HUSSAIN / 46 Yrs / F
Heart Rate : 91 bpm / Tested On : 14-Sep-24 09:55:10 / HF 0.05 Hz - LF 100 Hz / Notch 50 Hz / Sn 1.00 Cm/mV / Sw 25 mm/s
/ Reid By: DR. HARI CHHABLANI

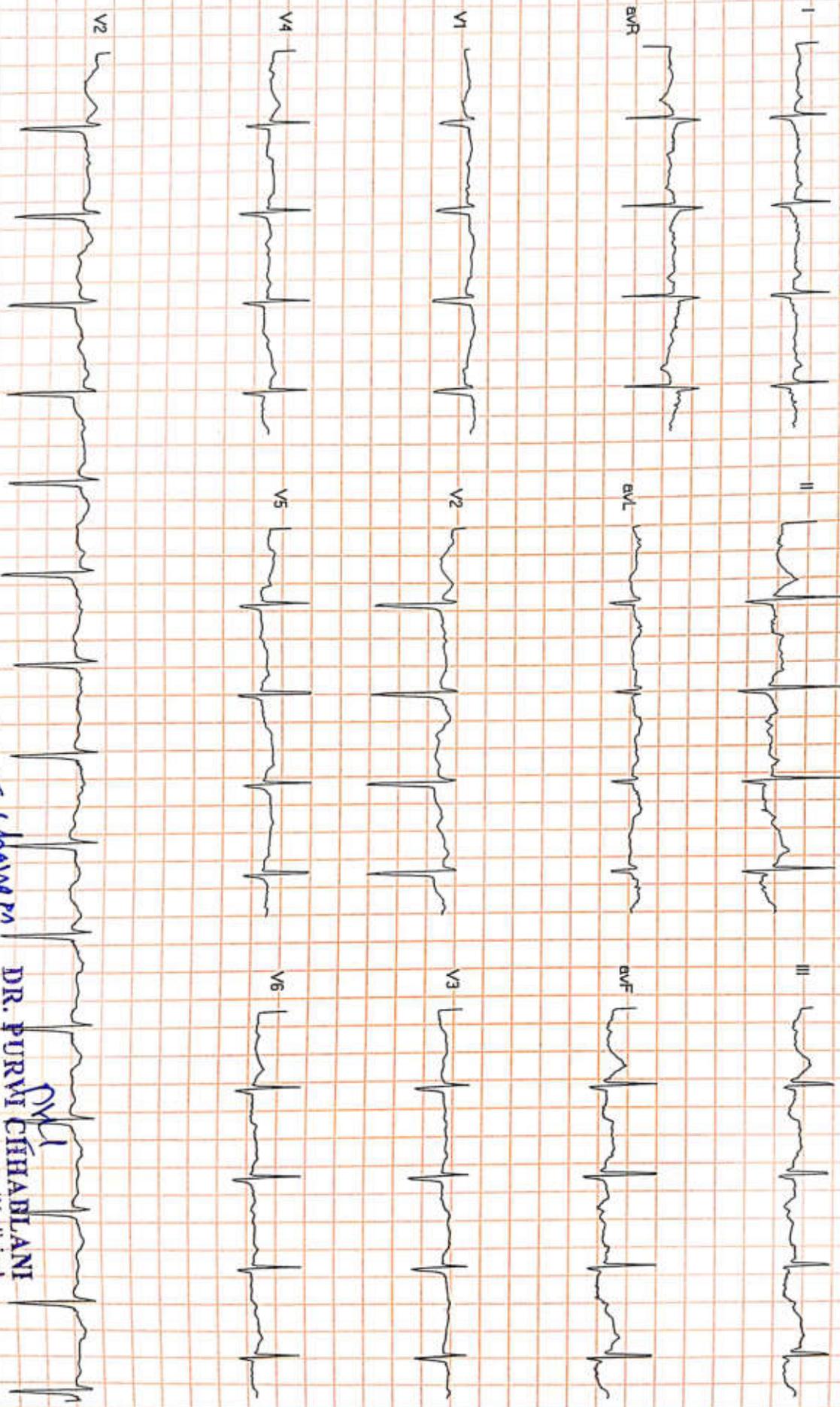

Interlat. ST-T changes correlate

DR. PURVI CHHABLANI
M.B.B.S. DNB, (Medical)
Consultant Physician And Intensivist
Reg. No. 76996

Patient Consent Form: Omitting Tests from Health Check Package

Patient Information:

Full Name: MASUMA HUSSAIN.

Date of Birth: 19/01/1978.

Address:

Reference-

Contact Number:

Email Address:

I, Masuma Hussain, hereby give my consent to (Hospital Name) Dr-plus to omit certain tests from the health check package that I have selected. I understand that this decision may have implications for the completeness of the health assessment and the information provided to me.

Name of Health Check Package: [Health Check Package Name] _____

Date of Scheduled Health Check: [Scheduled Health Check Date] _____

Omitted Tests: [List of Tests to be Omitted] Pap smear, mammography, 2-D echo.

I have been given the opportunity to ask questions and have received satisfactory answers regarding the tests being omitted from the health check package. I understand that I have the right to request a complete health assessment and include all recommended tests. However, I voluntarily choose to omit the specified tests and accept any potential consequences that may arise as a result of this decision.

I acknowledge that [Your Organization] and its healthcare professionals have explained the purpose, benefits, risks, and alternatives of the omitted tests to me. I understand that the decision to omit tests has been made based on my specific circumstances and preferences.

By signing this consent form, I confirm that I have read and understood the contents of this form, and I willingly provide my consent to omit the specified tests from the selected health check package.

Patient Signature: x Masuma Hussain

Date: 14/09/2024.

DR PLUS HEALTHCARE CENTRE
NATHANI HEIGHTS', B-WING,
42, MUMBAI CENTRAL (EAST)

Note: A copy of this signed consent form should be provided to the patient and retained in their medical records.



Dr-Plus Healthcare Centre

NATHANI HEIGHTS, B-Wing, Shop No. 51, Ground Floor, Opp. Mumbai Central Station (East), Mumbai - 400 008.

Patient Name	:	MASUMA HUSSAIN	Sex:	FEMALE
Doctor's Name	:	DR.HARI. CHHABLANI	Age:	46/ YRS
Date	:	14/09/2024		

ULTRASONOGRAPHY OF THE ABDOMEN AND THE PELVIS:

The relevant sonographic findings include the following:

HEPATOBIILIARY APPARATUS

Liver is normal in size and shape and reveals mildly bright echotexture suggestive of grade I fatty liver. No obvious focal parenchymal lesion is seen. Intrahepatic biliary radicals are not dilated. The portal vein and the common bile duct are normal.

GALL BLADDER

The gall bladder is adequately distended. The wall thickness is normal. No echogenic contents are noted in its lumen. There is no pericholecystic collection noted.

PANCREAS

The pancreas shows normal echogenicity and size. No focal or diffuse lesions are noted. No evidence of calcification is noted.

SPLEEN

The spleen appears normal in size and echogenicity. No focal or diffuse lesions are noted. No evidence of calcification is noted.

KIDNEYS

Right kidney measures : 10.13 x 3.87 cm , Left kidney measures : 9.7 x 4.6 cm. Both the kidneys appear normal in size, shape and echogenicity. Both the pelvicalyceal system is normal and both corticomedullary differentiations are well maintained. There is no obvious focal or diffuse lesion noted.

No evidence of any calculus seen in either kidney.

URINARY BLADDER

The urinary bladder shows anechoic contents. Its wall thickness appears normal.

UTERUS

Uterus is atrophic measures = 5.66 x 4.21 x 2.78 cms. There are no focal or diffuse lesions noted. The endometrium is thin.

OVARIES

Both the ovaries appear normal in size. Right ovary measures : 2.29 x 2.48 x 3.16 cm , Left ovary measures : 3.12 x 2.14 x 2.87 cm. No other obvious pelvic mass is seen. No probe-tenderness is noted.

IMPRESSION: Fatty liver grade I.


DR . R. PARMAR
M.B.B.S.,D.M.R.E

Disclaimer: Sonography is an observer dependant investigation. Minor variations in the report are possible when done by two different examiners or even by same examiner on two different occasions. These variations may not necessarily indicate a change in the underlying condition.

In the event of previous reports being available, these must be provided to improve clinical correlation

Name **MASUMA HUSSAIN**

Sex **Female**

Age **46**

Date **14/09/2024**

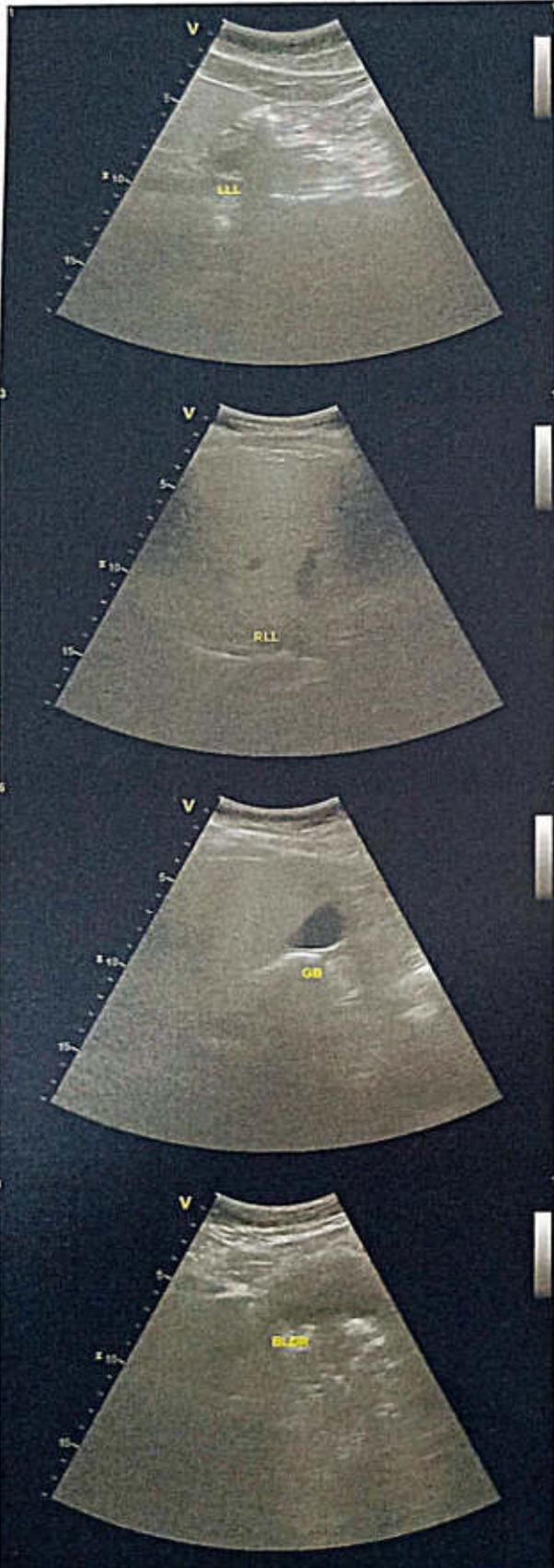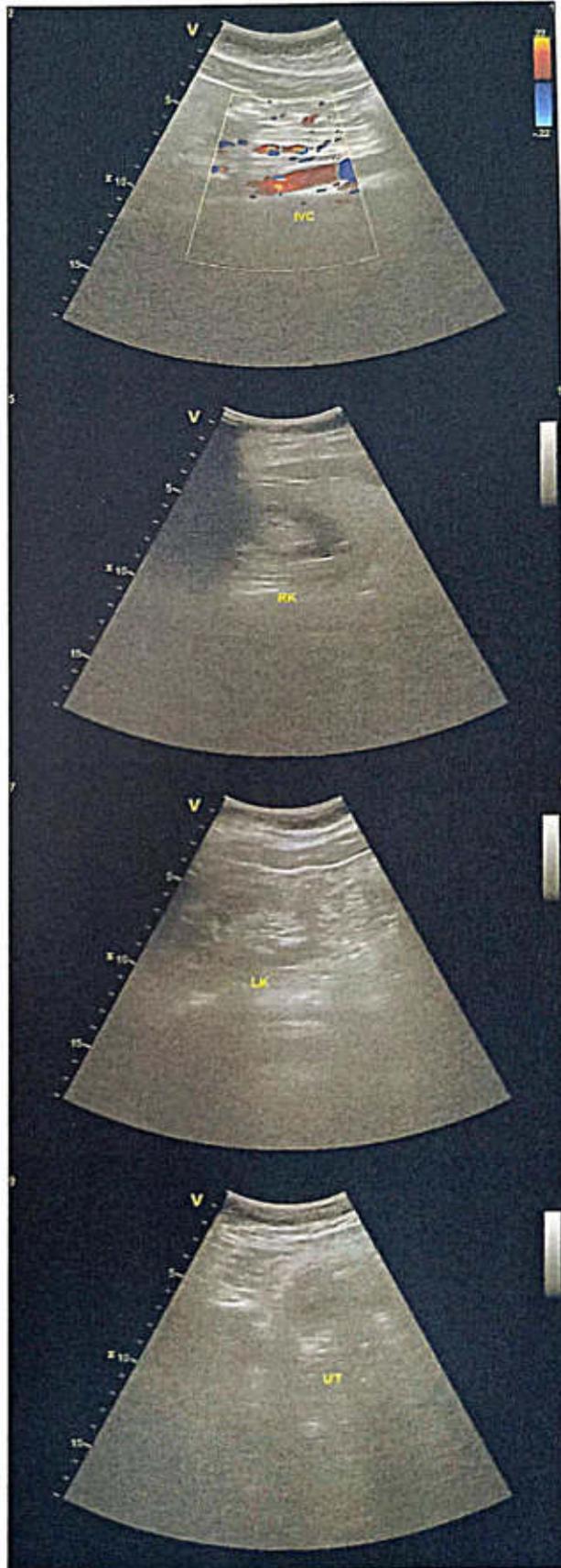



Name : MASUMA HUSSAIN

Date : 14/09/2024

Referred By: SELF

Age : 46/F

X- RAY CHEST

BOTH THE LUNG FIELD ARE CLEAR .

THE HILAR SHADOWS APPEAR NORMAL.

THE COSTO -PHRENIC AND CARDIO PHRENIC ANGLES ARE CLEAR.

THE CARDIAC SHADOWS APPEAR NORMAL.

THE TRACHEAL IS CENTRAL IN POSITION.

THE BONY CAGE APPEARS NORMAL.

BOTH DIAPHRAGMS ARE NORMAL IN POSITION AND CONTOUR.

IMPRESSION : THE ABOVE EXAMINATION IS WITHIN NORMAL LIMITS.

Radiologist
DR. R. PARMAR
M.B.B.S., D.M.R.E

Name :MASUMA HUSSAIN

Date : 14/09/2024

Referred By: SELF

Age : 46/F

X- RAY CHEST

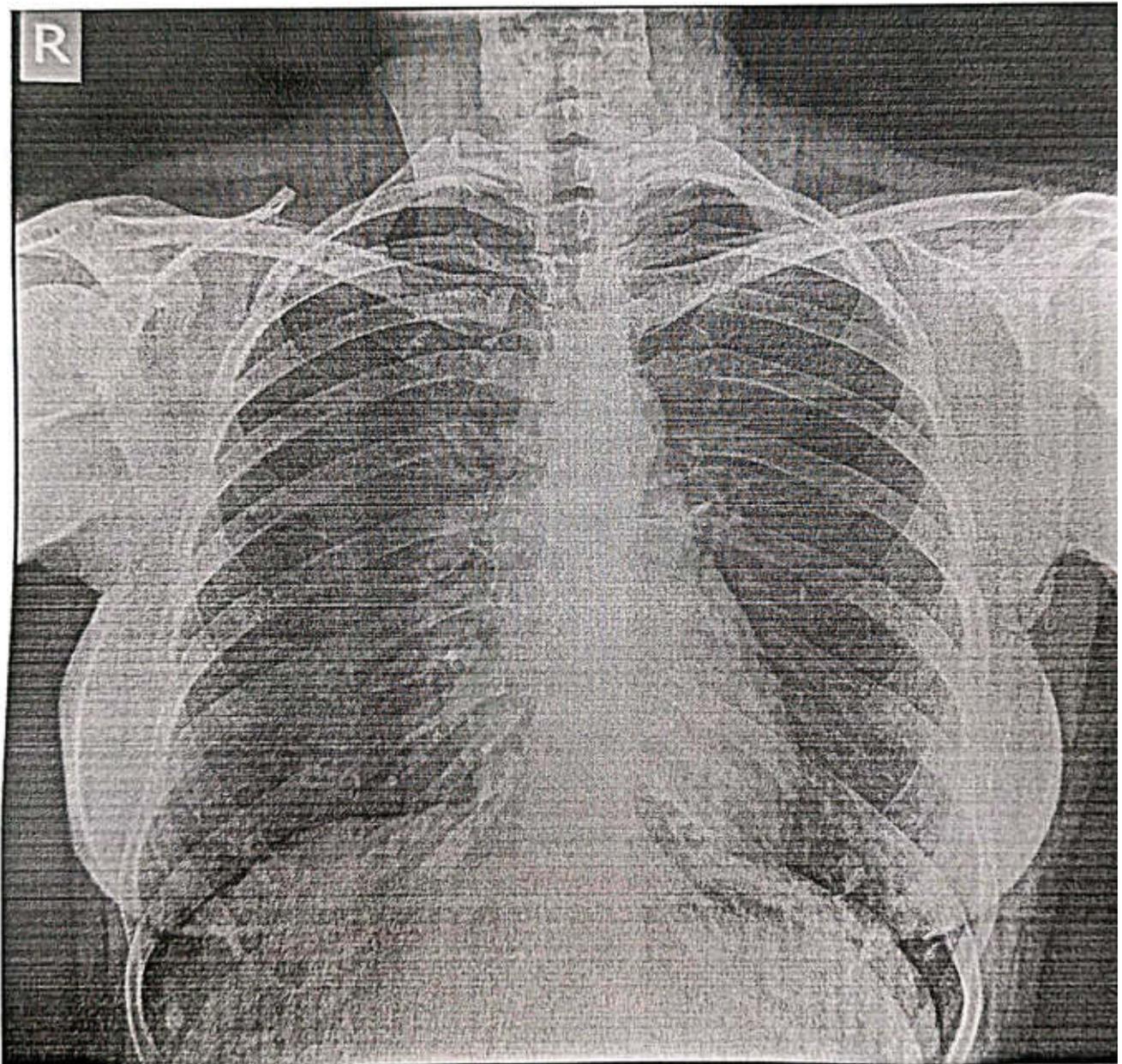



Dr-Plus Healthcare Centre

NATHANI HEIGHTS, B-Wing, Shop No. 51, Ground Floor, Opp. Mumbai Central Station (East), Mumbai - 400 008.

NAME : MASUMA HUSSAIN

46/F

DATE : 14/09/2024

PERIPHERAL SMEARS

PERIPHERAL BLOOD SMEARS SHOWS NORMOCHROMIC, NORMOCYTIC RBCS WITH
A FEW MICROSPHEROCYTES.

- NORMAL NUMBERS AND MORPHOLOGY OF LEUKOCYTES.

- NORMAL NUMBERS AND MORPHOLOGY OF THROMBOCYTES.

IMPRESSION: NORMAL STUDY


Dr. Rakesh Patkar
MBBS (Gold Medalist), MD
(Seth G.S. Medical College), DNB,
DipRCpath UK, FSSO, MNAMS, MIAC



Dr-Plus Healthcare Centre

NATHANI HEIGHTS, B-Wing, Shop No. 51, Ground Floor, Opp. Mumbai Central Station (East), Mumbai - 400 008.

NAME : MASUMA HUSSAIN	Centre Details : MICROCRAFT LAB
AGE : 46 Yrs SEX : female	Referred By : SELF
Collection Date : 14/09/2024.	Report Date : 14/09/2024.

HAEMOGRAM		Normal Range	
1.	Red Blood Cell Count	4.2	[M : 4.5 - 5.6 / F : 3.5 - 5.5/cu.mm]
2.	Hb%	12.9	[M: 13-16 / F : 11-16%]
3.	Hematocrit	33.4	[M : 40-53 / F : 30-47 %]
4.	Indices:		
(a)	MCV(Mean Corpuscular Volume)	81.8	[79-101 cu.mi.]
(b)	MCH(Mean Corpuscular Hb)	27.0	[27-32 pg]
(c)	MCHC(Mean Corpuscular Hb Concentration)	30.3	[32-38%]

5.	Morphology				
	Macrocytes :	--	Microcytes:	--	Hypochromia: --
	Poikilocytosis:	--	Anisocytosis:	--	
6.	Target cells:	--			
	Spherocytes:	--	Elliptocytes:	--	
7.	TOTALW.B.C.Count	4,428	{4000-11000/cu.mm}		

Differential Count					
a)	Neutrophils :	47	[45 - 70%]	c)	Eosinophils: 06 [01 - 06%]
b)	Lymphocytes :	39	[20 - 45%]	d)	Monocytes: 07 [00 - 08%]
e)	Basophils :	01	[00 - 01%]		

8.	Platelets :3.78	1.5-4.5 Lacks/cu.mm
9.	Erythrocyte Sedimentation Rate: 27	20 mm at end of 1 hour Method : Westergrens

ROUTINE URINE EXAMINATION (RUA)

1. Physical Examination

(i)	Colour:	PALE YELLOW	(ii)	Sediment:	CLEAR
(iii)	Transparency:	CLEAR	(iv)	Reaction:	ACIDIC
(v)	Specific gravity	1.124			

2. Chemical Examination:

(i)	Protein :	ABSENT	(ii)	Sugar:	ABSENT
(iii)	Bile salt:	ABSENT	(iv)	Bile pigment:	ABSENT

3. Microscopic Examination:

(i)	Red Blood Cells:	ABSENT	(ii)	Epithelial Cells:	ABSENT
(iii)	Crystals:	ABSENT	(iv)	Pus Cells:	08 TO 10 /HPF
(v)	Casts:	ABSENT	(vi)	Deposits:	ABSENT
(vii)	Bacteria's :	+			

URINE SUGAR (PP)	ABSENT
-------------------------	---------------

Dr. Rakesh Patkar
MBBS (Gold Medalist), MD
{Seth G.S. Medical College}, DNB,
DipRCPATHUK, FSSO, MNAMS, MIAAC



Dr-Plus Healthcare Centre

NATHANI HEIGHTS, B-Wing, Shop No. 51, Ground Floor, Opp. Mumbai Central Station (East), Mumbai - 400 008.

NAME : MASUMA HUSSAIN
AGE : 46 Yrs SEX : female
Collection Date : 14/09/2024.

Centre Details : MICROCRAFT LAB
Referred By : SELF
Report Date : 14/09/2024.

DEPARTMENT OF BIOCHEMISTRY AND IMMUNOASSAY

Type of Test	Actual Reading	Normal Range
Fasting Blood Sugar	76.5	70-100 mg%
PPBS	117.1	110 TO 140 mg%
Total Cholesterol	169.2	120-200 mg%
High Density Lipid (HDL)	44.6	40-60 mg%
Low Density Lipid (LDL)	101.9	<u>Upto 150</u>
Very low density lipid (VLDL)	22.7	10-30 mg/dl
S. Triglycerides	103.5	50-150 mg %
S. Creatinine	0.82	0.5-1.2 mg%
Blood Urea Nitrogen (BUN)	13.4	7-21 mg%
UREA	29	10-40mg/dl
URIC ACID	2.8	2.5-7.2mg/dl
S. Proteins	6.5	6.0-7.9 mg%
(a) Albumin	4.2	3.5-5.5 mg%
(b) Globulin	2.3	2.0-3.5 mg%
S. Bilirubin	0.63	0.3-1.3mg%
(a) Direct	0.34	0.0-0.8 mg%
(b) Indirect	0.29	0.0-0.5 mg%
SGOT (AST)	21	05-34 IU
SGPT (ALT)	44	05-40 IU
GGTP (GGT)	59	05-50 IU
S. Alkaline Phosphatase	109	30-115 IU
BLOOD GROUP	"B"POSITIVE"	
T3	101	80-200 ng/dl
T4	6.7	5.1-14.1 ug/dl
TSH	3.4	0.27-4.20 uIU/mL
HBA1C	5.1	NORMAL BELOW 5.7 PREDIABETIC 5-7 - 6.4% DIABETIC 6.5 OR ABOVE


Dr. Rakesh Patkar
MBBS (Gold Medalist), MD
(Seth G.S. Medical College), DNB,
DipNCPathUK, FSSO, FNAAMS, MIAC

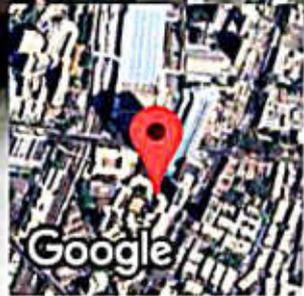

Mumbai, Maharashtra, India
Stall No 4, Nathani Height, Marzban Parsi Colony, Dalal Estate, Mumbai Central, Mumbai,
Maharashtra 400008, India
Lat 18.968831°
Long 72.819699°
14/09/24 10:00 AM GMT +05:30