

OUT PATIENT BILL

Visit No. :	OP3.0049621	Bill Date & Time :	13/01/2024 09:26 AM
UHID :	WHN2.0000329864	Bill No. :	OCR3/24/0005365
Patient Name :	Mr. LOKHENDRA MAHOBIA	Bill Type :	Credit
Age/Gender :	34 Yrs/Male	Hospital GSTIN :	27AAACW3342G1ZH
Consultant :	Dr. WOCKHARDT DOCTOR	Department :	Health Check Up
Hospital PAN No. :	AAACW3342G	Name of Company :	MEDIWHEEL
Mobile No. :	6264965206	Name of TPA/insurance :	CORPORATE
Doctor Code :	1127	Ref. Doctor :	

Sr. No.	Service Name	Qty.	Amount
1	MEDIWHEEL FULL BODY HCU MALE AND FEMALE BELOW 40	1	2200.00
Total Amount (Rs.) :			2200.00
Net Amount (Rs.) :			2200.00

Amount In Words : Rs. TWO THOUSAND TWO HUNDRED ONLY

Received with thanks from -

Remark :

Payer/Patient	Bill Amt.	GST At Bill	Disc.	Deposit	Receipt	Refund	TDS	Credit Note	Debit Note	Balance
MEDIWHEEL	2200.00	0.00	0.00	0.00	0.00	0.00	0.00	0.00	0.00	2200.00
Patient	0.00	0.00	0.00	0.00	0.00	0.00	0.00	0.00	0.00	0.00
Total	2200.00	0.00	0.00	0.00	0.00	0.00	0.00	0.00	0.00	2200.00

Total : 2200.00

Cashier : VINAY ZADE

Print Date & Time : 13/01/2024 03:24 PM

I have perused the above mentioned bill and acquiesce to the same. I undertake to make the payment immediately and this undertaking will be binding upon me and/or my legal heirs for any non-payment of the bill. This undertaking shall be enforceable till the full and final amount is realized.



User : VINAY ZADE

Prepared By



VINAY ZADE

Printed By

Authorised By

Patient / Attendant Sign



WOCKHARDT HOSPITALS, NAGPUR

1643, North Ambazari Road, Nagpur - 440 010. Tel : (0712) 6624444, 6624100

Website : www.wockhardthospitals.com

Registered Office : A/501, 5th Floor, Kanakia Zillion, Next to Kuria Bus Depot, Kuria, Mumbai - 400070, India. Tel: +91-22-2653 6917

CIN : U85100MH1991PLC063096

Rate 76 . Age not entered, assumed to be 50 years old for purpose of ECG interpretation
 . Sinus rhythm.....normal P axis, V-rate 50- 99
 PR 111 . Borderline short PR interval.....PR int <120ms
 QRS 94 . Consider left ventricular hypertrophy.....(S V1/V2+R V5/V6) >3.50mv
 QT 357 . Baseline wander in lead(s) V3
 QTc 402

--AXIS--
 P 18
 QRS 30
 T 27
 -- ABNORMAL ECG --

12 Lead; Standard Placement

Unconfirmed Diagnosis



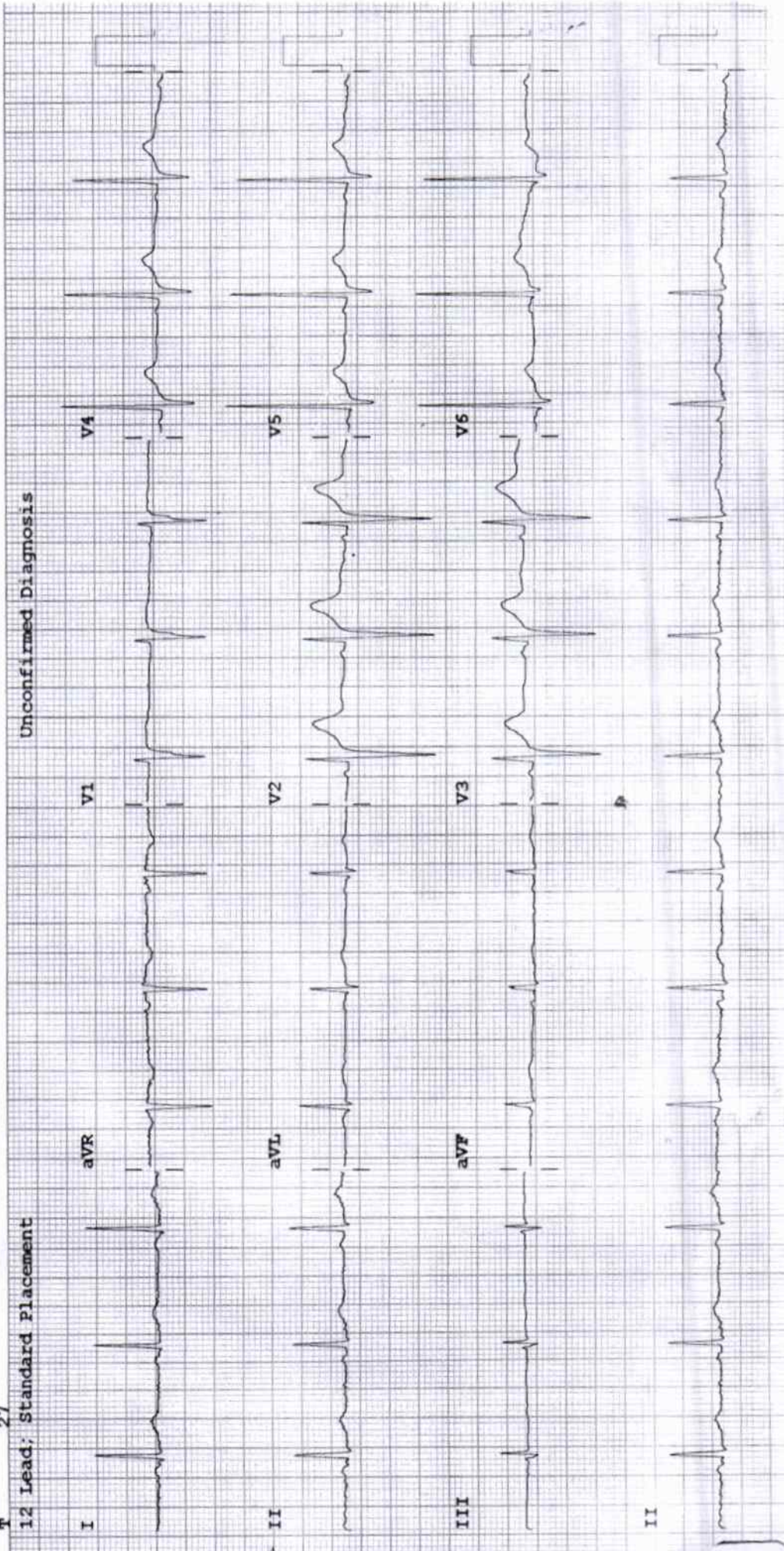

2D ECHOCARDIOGRAPHY & DOPPLER REPORT

Name : Mr. Lokendra Mohobia Age / Sex : 34 yrs / Female
 Done by : Dr. Amey Beedkar Date : January 13, 2024
 UHID NO : 329864 OPD

M-Mode Measurements

AO : 20 mm	LVID (d) : 41 mm	IVS (d) : 09 mm
AV cusp : 16 mm	LVID (s) : 18 mm	LVPW (d) : 09 mm
LA : 34 mm	LVEF : 60 %	RVID (d) : 20 mm

Comments :
 Valves : MV, AV, TV, PV are normal
 Chambers : RA, RV, LA, LV are normal
 RWMA : No regional wall motion abnormality of LV at rest
 IVS/IAS : Intact.
 Clot / vegetation : No
 IVC : Normal & collapsing
 Pericardium : Normal, no pericardial effusion

Dopper Study :

	PG	MG	Grade of regurgitation
MV	N	N	Nil
AV	N	N	Nil
TV	N	N	Nil
PV/RVOT	N	N	Nil

Estimated PASP by TR jet 18 mm of Hg
 LV diastolic dysfunction (E / A < 1) – Grade I

Conclusion :

Normal 2D Echo, M mode echo doppler study
 Good biventricular function, LVEF – 60 %
 Grade I LV diastolic dysfunction
 No clot or effusion, no coarctation of aorta
 No pulmonary hypertension.

Amey Beedkar

Dr. Amey Beedkar
 MBBS, MD (General Medicine), DM (Cardiology)
 Consultant – Interventional Cardiologist



DEPARTMENT OF LABORATORY MEDICINE

BIOCHEMISTRY

Final Report

Patient Name : Mr. LOKHENDRA MAHOBIA	Order Date : 13/01/2024 09:26 AM
Age / Sex : 34 Years / Male	Sample Collection : 13/01/2024 09:30 AM
UHID : WHN2.0000329864	Report Date : 13/01/2024 10:18 AM
Primary Consultant : DR. WOCKHARDT DOCTOR	Specimen : Serum
Order No. : 43369	
Bill No. : OCR3/24/0005365	

PARAMETER	METHOD	RESULT	UNIT	B.R.I
MEDIWHEEL FULL BODY HCU MALE AND FEMALE BELOW 40				
Serum Urea	Urease-GLDH	19.8	mg/dL	1-50
Blood Urea Nitrogen	Calculated	9.25	mg/dL	6-20
Creatinine- Serum				
Creatinine	Enzymatic colorimetric	0.77	mg/dL	0.67-1.17
Plasma Glucose				
Plasma Glucose - Fasting.	Enzymatic Hexokinase	101.01	mg/dL	74-109
Urine Sugar Fasting	Double Sequential Enzyme Reaction - GOD/ POD	Absent		
Uric Acid- Serum				
Uric Acid	Enzymatic colorimetric	5.9	mg/dL	3.4-7
Lipid Profile				
Cholesterol	Colorimetric - Cholesterol Oxidase	161.78	mg/dL	0-200
Triglycerides	Enzymatic colorimetric	81	mg/dL	0-150
				1. No Risk: >65 2. Moderate Risk: 45-65 3. High Risk: <45
HDL Cholesterol - Direct	Direct Homogenous Enzymatic Colorimetric	38.5		
LDL-Cholesterol -Direct	Direct Homogenous Enzymatic Colorimetric	107.08	mg/dL	0-100
VLDL Cholesterol	Calculated	16.2	mg/dL	10-35
				1.Low Risk: 3.3-4.4 2.Average Risk: 4.4-7.1 3.Moderate Risk: 7.1-11.0 4.High Risk: >11.0
Chol/HDL Ratio		4.20		
Liver Function Test (L.F.T.)				
Alkaline Phosphatase	Colorimetric IFCC	73.8	U/L	40-129
S.G.O.T (AST)	IFCC Without Pyridoxal 5 Phosphate	22.4	U/L	0-40
S.G.P.T (ALT)	IFCC Without Pyridoxal 5 Phosphate	40.6	U/L	0-50
Total Protein (Serum)	Colorimetric - Biuret Method	7.02	g/dL	6.4-8.3
Albumin, BCG	Colorimetric - Bromo-Cresol Green	4.94	g/dL	3.5-5.2
Globulin	Calculated	2.08	g/dL	1.9-3.5
Albumin/Globulin Ratio	Calculated	2.37		0.9-2
Serum Total Bilirubin	Colorimetric Diazo	0.64	mg/dL	0-1.2
Serum Direct Bilirubin	Colorimetric Diazo	0.3	mg/dL	0-0.4
Serum Indirect Bilirubin	Calculated	0.34	mg/dL	0-1

--- END OF REPORT ---

PRADIP TAMBE
Verified By


Dr. LAXMI LOKESH
 Consultant Pathologist
 MDPATH

DEPARTMENT OF LABORATORY MEDICINE

HEMATOLOGY

Final Report

Patient Name	: Mr. LOKHENDRA MAHOBIA	Order Date	: 13/01/2024 09:26 AM
Age / Sex	: 34 Years / Male	Sample Collection	: 13/01/2024 09:30 AM
UHID	: WHN2.0000329864	Report Date	: 13/01/2024 10:10 AM
Primary Consultant	: DR. WOCKHARDT DOCTOR	Specimen	: EDTA Blood
Order No.	: 43369		
Bill No.	: OCR3/24/0005365		

PARAMETER	METHOD	RESULT	UNIT	B.R.I
MEDIWHEEL FULL BODY HCU MALE AND FEMALE BELOW 40				
Complete Blood Count (With ESR)- EDTA Blood				
Haemoglobin	SLS Method	15.4	g%	11-15
Haematocrit	RBC Pulse Height Detection	47.5	%	40 - 50
MCV	Calculated	86.4	fl	83-101
MCH	Calculated	28.0	pg	27-32
MCHC	Calculated	32.4	g/dl	32-35
RBC Count	DC Detection	5.50	Million/ul	4.5-5.5
RDW-CV	Calculated	13.2	%	12-14
WBC Total Count (TLC)	Electrical Impedance	7340	Cells/cumm	4000 - 10000
Neutrophils	Hydrodynamic Focussing And Microscopy	62	%	40-80
Lymphocytes	Hydrodynamic Focussing And Microscopy	28	%	20-40
Monocytes	Hydrodynamic Focussing And Microscopy	08	%	2-10
Eosinophils	Hydrodynamic Focussing And Microscopy	02	%	0-6
Basophils	Hydrodynamic Focussing And Microscopy	00	%	0-2
Platelet Count	Hydrodynamic Focussing DC	285	Thou/Cumm	150-450
PDW	Calculated	11.2	fl	9.0-17
MPV	Calculated	9.7	fl	9.4-12.3
P-LCR	Calculated	23.3	%	13.0-43.0
PCT	Calculated	0.28	%	0.17-0.35
Blood ESR	Westergren Method	02	mm/hr	0-15

--- END OF REPORT ---

PRADIP TAMBE
Verified By


Dr. LAXMI LOKESH
 Consultant Pathologist
 MDPATH

Partial Reproduction of Report not permitted. This Report Relates to Sample received by Laboratory
 * B.R.I - BIOLOGICAL REFERENCE INTERVAL ** Test not in Scope of Accreditation

DEPARTMENT OF LABORATORY MEDICINE

BIOCHEMISTRY

Final Report

Patient Name	: Mr. LOKHENDRA MAHOBIA	Order Date	: 13/01/2024 09:26 AM
Age / Sex	: 34 Years / Male	Sample Collection	: 13/01/2024 09:30 AM
UHID	: WHN2.0000329864	Report Date	: 13/01/2024 10:49 AM
Primary Consultant	: DR. WOCKHARDT DOCTOR	Specimen	: EDTA Blood
Order No.	: 43369		
Bill No.	: OCR3/24/0005365		

PARAMETER	METHOD	RESULT	UNIT	B.R.I
MEDIWHEEL FULL BODY HCU MALE AND FEMALE BELOW 40				
Glycosylated Haemoglobin- EDTA Blood				
Glycosylated Haemoglobin	HPLC	5.5	%	Action required: 7.0-8.0% Good control: 6.5-7.0% Normal control: 4.8-6.4% Poor control: >8.0%
Estimated Mean glucose	Calculated	118.50	mg/dL	

--- END OF REPORT ---

JAMILUDDIN SIDDIQUI
Verified By


Dr. LAXMI LOKESH
 Consultant Pathologist
 MDPATH

Partial Reproduction of Report not permitted This Report Relates to Sample received by Laboratory
 * B.R.I : BIOLOGICAL REFERENCE INTERVAL ** Test not in Scope of Accreditation

DEPARTMENT OF LABORATORY MEDICINE

BIOCHEMISTRY

Final Report

Patient Name	: Mr. LOKHENDRA MAHOBIA	Order Date	: 13/01/2024 09:26 AM
Age / Sex	: 34 Years / Male	Sample Collection	: 13/01/2024 01:57 PM
UHID	: WHN2.0000329864	Report Date	: 13/01/2024 02:39 PM
Primary Consultant	: DR. WOCKHARDT DOCTOR	Specimen	: Plasma
Order No.	: 43369		
Bill No.	: OCR3/24/0005365		

PARAMETER	METHOD	RESULT	UNIT	B.R.I
MEDIWHEEL FULL BODY HCU MALE AND FEMALE BELOW 40				
Plasma Glucose Post Prandial	Enzymatic Hexokinase	115.21	mg/dl	70-140
Urine Sugar Post Prandial	Double Sequential Enzyme Reaction - GOD/ POD	NA		

--- END OF REPORT ---

KISHOR DARNE
Verified By


Dr. LAXMI LOKESH
 Consultant Pathologist
 MDPATH

Partial Reproduction of Report not permitted. This Report Relates to Sample received by Laboratory
 * B.R.I : BIOLOGICAL REFERENCE INTERVAL ** Test not in Scope of Accreditation

DEPARTMENT OF LABORATORY MEDICINE

IMMUNOLOGY

Final Report

Patient Name	: Mr. LOKHENDRA MAHOBIA	Order Date	: 13/01/2024 09:26 AM
Age / Sex	: 34 Years / Male	Sample Collection	: 13/01/2024 09:30 AM
UHID	: WHN2.0000329864	Report Date	: 13/01/2024 10:19 AM
Primary Consultant	: DR. WOCKHARDT DOCTOR	Specimen	: Serum
Order No.	: 43369		
Bill No.	: OCR3/24/0005365		

<u>PARAMETER</u>	<u>METHOD</u>	<u>RESULT</u>	<u>UNIT</u>	<u>B.R.I</u>
MEDIWHEEL FULL BODY HCU MALE AND FEMALE BELOW 40				
TOTAL T3	ECLIA	170.0	ng/dl	80-200
TOTAL T4	ECLIA	9.88	ug/dl	4.5-11.7
TSH	ECLIA	3.97	μIU/mL	0.27-4.2

--- END OF REPORT ---

PRADIP TAMBE
Verified By


Dr. LAXMI LOKESH
 Consultant Pathologist
 MDPATH

Partial Reproduction of Report not permitted This Report Relates to Sample received by Laboratory
 * B.R.I : BIOLOGICAL REFERENCE INTERVAL ** Test not in Scope of Accreditation

DEPARTMENT OF LABORATORY MEDICINE

CLINICAL PATHOLOGY

Final Report

Patient Name	: Mr. LOKHENDRA MAHOBIA	Order Date	: 13/01/2024 09:26 AM
Age / Sex	: 34 Years / Male	Sample Collection	: 13/01/2024 09:30 AM
UHID	: WHN2.0000329864	Report Date	: 13/01/2024 10:10 AM
Primary Consultant	: DR. WOCKHARDT DOCTOR	Specimen	: Urine
Order No.	: 43369		
Bill No.	: OCR3/24/0005365		

PARAMETER	METHOD	RESULT	UNIT	B.R.I
MEDIWHEEL FULL BODY HCU MALE AND FEMALE BELOW 40				
Urine Routine				
Physical Examination				
Colour		Pale Yellow		
Appearance		Clear		
Urinalyser (Roche UriSys 1100)				
Specific Gravity		1.015		1.003 - 1.035
Reaction (pH)		6		
Leukocytes, microscopy		neg	/hpf	
Erythrocytes, microscopy		neg	/hpf	
Nitrite, urinalyser		neg		
Protein, urinalyser		neg		
Glucose, urinalyzer		neg		
Ketone, urinalyser		neg		
Urobilinogen urinalyser		neg		
Billirubin uirnalyser		neg		

--- END OF REPORT ---

PRADIP TAMBE
Verified By


Dr. LAXMI LOKESH
 Consultant Pathologist
 MDPATH

Partial Reproduction of Report not permitted This Report Relates to Sample received by Laboratory
 * B.R.I - BIOLOGICAL REFERENCE INTERVAL ** Test not in Scope of Accreditation

DEPARTMENT OF RADIODIAGNOSTICS

Patient Name	: Mr. LOKHENDRA MAHOBIA	Order Date	: 13/01/2024 09:26 AM
Age/Sex	: 34 Yrs / Male	Referred by	:
UHID	: WHN2.0000329864	Order No.	: 16725
Reporting Date	: 13/01/2024 10:50 AM		
Bill No.	: OCR3/24/0005365		

CHEST X-RAY PA VIEW :

Both lung fields are clear.

The costophrenic angles and domes of diaphragm appear normal.

No hilar or mediastinal lesion seen.

Cardiac silhouette is within normal limits.

Visualised bony thorax and soft tissues appear normal.

Impression:

Normal Chest X-Ray.



DR. VISHAL GAJBHIYE
M.B.B.S., M.D.
CONSULTANT - RADIOLOGIST

DEPARTMENT OF RADIO DIAGNOSTICS

Patient Name	: Mr. LOKHENDRA MAHOBIA	Order Date	: 13/01/2024 09:26 AM
Age/Sex	: 34 Yrs / Male	Referred by	:
UHID	: WHN2.0000329864	Order No.	: 16725
Reporting Date	: 13/01/2024 11:10 AM		
Bill No.	: OCR3/24/0005365		

USG ABDOMEN WITH PELVIS :

Real time sonography of the abdomen and pelvis was performed using the 3.5 MHz transducer.

The liver is normal in size and shows moderate increased echogenicity suggesting fatty infiltration. No focal parenchymal lesion noted.

Intrahepatic biliary tree and venous radicles are normal.

The portal vein and CBD appear normal in course and calibre.

The gall bladder is normal in size with a normal wall thickness and there are no calculi noted within.

The pancreas is normal in size and echotexture. No evidence of focal lesion or calcification or duct dilatation seen.

The spleen is normal in size and echotexture.

Both kidneys are normal in size, position and echogenicity.

Cortical thickness and corticomedullary differentiation are normal.

No hydronephrosis or calculi noted.

The bladder is normal in contour, capacity and wall thickness. No vesical calculi noted.

The prostate is normal in size and homogenous in echotexture.

There is no evidence of ascites.

Impression :

Grade II fatty infiltration of liver.



DR. VISHAL GAJBHIYE
M.B.B.S., M.D.
CONSULTANT - RADIOLOGIST