

aibhav

16-Mar-24 9:49:06 AM  
wockhardt hospitals

- 80 . Age not entered, assumed to be 50 years old for purpose of ECG interpretation
- 137 . Sinus rhythm.....normal P axis, V-rate 50- 99
- 85 . Borderline T abnormalities, diffuse leads.....T flat/neg
- 351 . Baseline wander in lead(s) V3
- 405

S--  
61  
55  
-52

- BORDERLINE ECG -



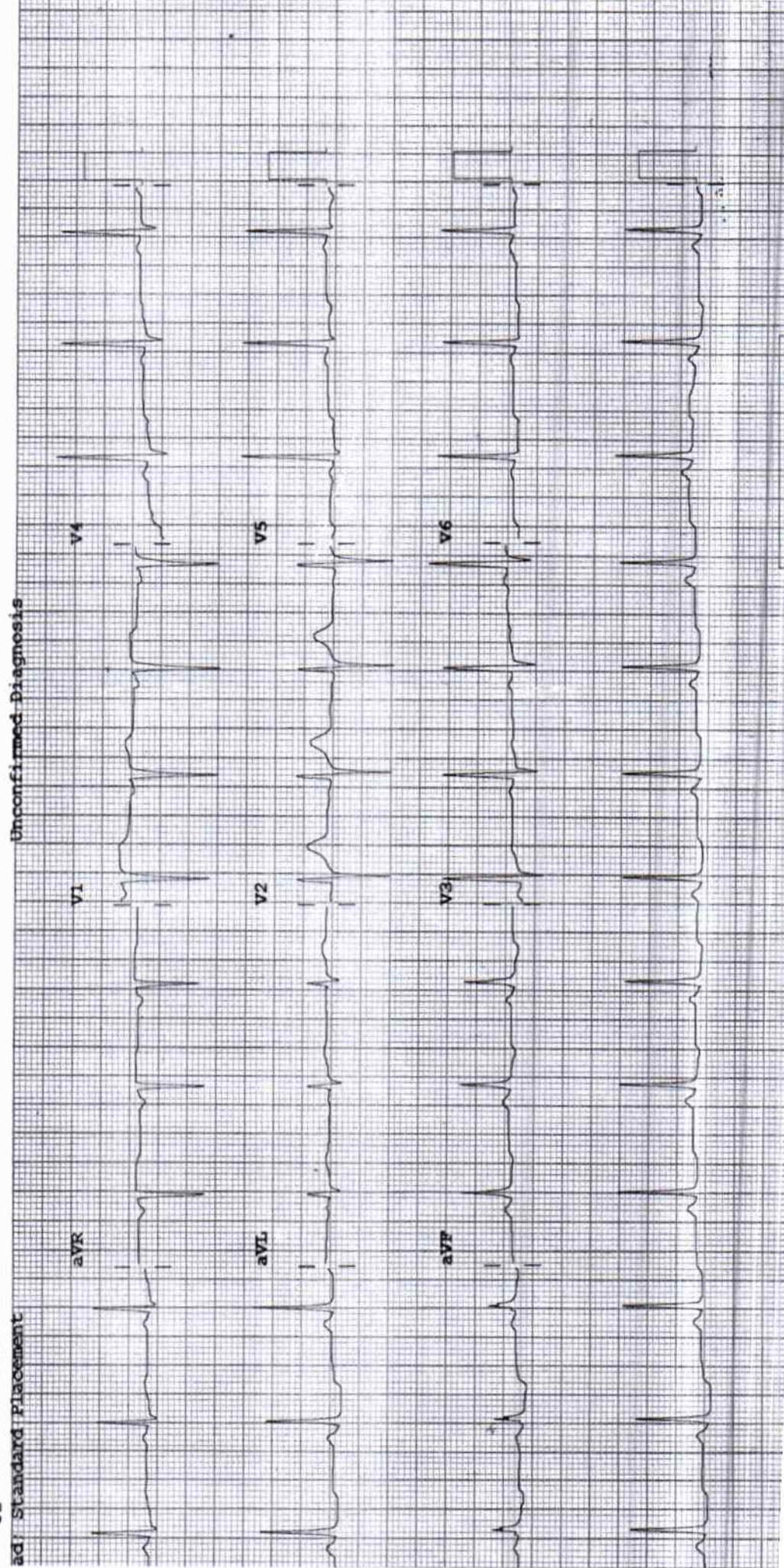

**2D ECHOCARDIOGRAPHY & DOPPLER REPORT**

<b>Name</b>	<b>: Mr. Vaibhao Pimpale</b>	<b>Age / Sex</b>	<b>: 39 yrs / Male</b>
<b>Done by</b>	<b>: Dr. Dinesh Padole</b>	<b>Date</b>	<b>: March 16, 2024</b>
<b>UHID NO</b>	<b>: 353276</b>	<b>OPD</b>	

**2D Echo :**


**CHAMBERS** → Normal in size. Mild concentric left ventricular hypertrophy.  
**RWMA** → No RWMA  
**LVEF** → 60 %  
**VALVES** → Valves are normal structurally  
**SEPTAE** → Intact  
**PERICARDIUM** → No pericardial effusion  
**CLOTS/VEGETATIONS** → Absent  
**IVC** → Normal

**DOPPLER**

**E > A**  
**Flow across valves** → Normal

**CONCLUSION :**

Hypertensive heart disease  
Mild concentric left ventricular hypertrophy.  
Good LV systolic function, LVEF – 60 %  
No regional wall motion abnormality is present  
Normal LV diastolic function  
No pulmonary hypertension

 **Dr. Dinesh Padole**  
**MBBS, MD (Gen. Med.), DNB (Cardiology)**  
**Consultant – Interventional Cardiologist**



**DEPARTMENT OF LABORATORY MEDICINE**

**BIOCHEMISTRY**

**Final Report**

<b>Patient Name</b>	: MR. VAIBHAO BHUMESH PIMPALE	<b>Order Date</b>	: 16/03/2024 08:36 AM
<b>Age / Sex</b>	: 39 Years / Male	<b>Sample Collection</b>	: 16/03/2024 08:52 AM
<b>UHID</b>	: WHP 2.0000353276	<b>Receiving Date Time</b>	: 16/03/2024 09:09 AM
<b>Approval Date Time</b>	: 16/03/2024 09:53 AM	<b>Report Date</b>	: 16/03/2024 09:47 AM
<b>Primary Consultant</b>	: DR. WOCKHARDT DOCTOR	<b>Specimen</b>	: Serum
<b>Order No.</b>	: 153756		
<b>Bill No.</b>	: OCR3/24/0007001		

<u>PARAMETER</u>	<u>METHOD</u>	<u>RESULT</u>	<u>UNIT</u>	<u>B.R.I</u>
Serum Urea	Urease-GLDH	15.6	mg/dL	1-50
Blood Urea Nitrogen	Calculated	7.28	mg/dL	6-20
<b>Creatinine- Serum</b>				
Creatinine	Enzymatic colorimetric	0.94	mg/dL	0.67-1.17
<b>Plasma Glucose</b>				
Plasma Glucose - Fasting	Enzymatic Hexokinase	92.54	mg/dL	74-109
Urine Sugar Fasting	Double Sequential Enzyme Reaction - GOD/ POD	Absent		
<b>Uric Acid- Serum</b>				
Uric Acid	Enzymatic colorimetric	7.6	mg/dL	3.4-7
<b>Lipid Profile</b>				
Cholesterol	Colorimetric - Cholesterol Oxidase	157.88	mg/dL	0-200
Triglycerides	Enzymatic colorimetric	142.8	mg/dL	0-150
HDL Cholesterol - Direct	Direct Homogenous Enzymatic Colorimetric	36.2		1. No Risk: >65 2. Moderate Risk: 45-65 3. High Risk: <45
LDL-Cholesterol - Direct	Direct Homogenous Enzymatic Colorimetric	93.12	mg/dL	0-100
VLDL Cholesterol	Calculated	28.56	mg/dL	10-35
Chol/HDL Ratio		4.36		1.Low Risk: 3.3-4.4 2.Average Risk: 4.4-7.1 3.Moderate Risk: 7.1-11.0 4.High Risk: >11.0
<b>Liver Function Test (L.F.T.)</b>				
Alkaline Phosphatase	Colorimetric IFCC	59.5	U/L	40-129
S.G.O.T (AST)	IFCC Without Pyridoxal 5 Phosphate	22.8	U/L	0-40
S.G.P.T (ALT)	IFCC Without Pyridoxal 5 Phosphate	26.8	U/L	0-50
Total Protein (Serum)	Colorimetric - Biuret Method	6.97	g/dL	6.4-8.3
Albumin, BCG	Colorimetric - Bromo-Cresol Green	4.7	g/dL	3.5-5.2
Globulin	Calculated	2.26	g/dL	1.9-3.5
Albumin/Globulin Ratio	Calculated	2.07		0.9-2
Serum Total Bilirubin	Colorimetric Diazo	1.13	mg/dL	0-1.2
Serum Direct Bilirubin	Colorimetric Diazo	0.42	mg/dL	0-0.4
Serum Indirect Bilirubin	Calculated	0.71	mg/dL	0-1

--- END OF REPORT ---

VAISHALI CHALSE  
Verified By

  
**Dr. LAXMI LOKESH**  
 Consultant Pathologist

**DEPARTMENT OF LABORATORY MEDICINE**

**BIOCHEMISTRY**

**Final Report**

<b>Patient Name</b>	MR. WAIBHAO BHUMESH PIMPALE	<b>Order Date</b>	: 16/03/2024 08:36 AM
<b>Age / Sex</b>	39 Years / Male	<b>Sample Collection</b>	: 16/03/2024 08:52 AM
<b>UHID</b>	WHIN20000353276	<b>Receiving Date Time</b>	: 16/03/2024 09:09 AM
<b>Approval Date Time</b>	16/03/2024 10:57 AM	<b>Report Date</b>	: 16/03/2024 10:44 AM
<b>Primary Consultant</b>	DR. WÖCKHARDT DOCTOR	<b>Specimen</b>	: EDTA Blood
<b>Order No.</b>	53756		
<b>Bill No.</b>	QCR3/24/0007001		

PARAMETER	METHOD	RESULT	UNIT	B.R.I
<b>Glycosylated Haemoglobin- EDTA Blood</b>				
Glycosylated Haemoglobin	HPLC	4.8	%	Action required: 7.0-8.0% Good control: 6.5-7.0% Normal control: 4.8-6.4% Poor control: >8.0%
Estimated Mean glucose	Calculated	93.58	mg/dL	
Remark:	The presence of an Hb variant may falsely lower GHb measurements. Anaemia is also a source of negative interference. The haematological status should be considered for the correct interpretation of GHb results. Alternative tests to assess glyceimic control. Example- Fructosamine may be done if indicated.			

--- END OF REPORT ---

JAMILUDDIN SIDDIQUI  
Verified By

  
**Dr. LAXMI LOKESH**  
 Consultant Pathologist  
 MDPATH

Partial Reproduction of Report is permitted. This report Relates to Sample received by Laboratory  
 \* B.R.I - BIOLOGICAL REFERENCE INTERVAL      \*\* Test not in Scope of Accreditation

**DEPARTMENT OF LABORATORY MEDICINE**

**IMMUNOLOGY**

**Final Report**

Patient Name	MR. VAIBHAO BHUMESH PIMPALE	Order Date	: 16/03/2024 08:36 AM
Age / Sex	39 Years / Male	Sample Collection	: 16/03/2024 08:52 AM
UHID	W4N10000353276	Receiving Date Time	: 16/03/2024 09:09 AM
Approval Date Time	16/03/2024 09:53 AM	Report Date	: 16/03/2024 09:48 AM
Primary Consultant	DR. W. GICKHARDT DOCTOR	Specimen	: Serum
Order No.	55750		
Bill No.	GCRB24/0007001		

<u>PARAMETER</u>	<u>METHOD</u>	<u>RESULT</u>	<u>UNIT</u>	<u>B.R.I</u>
<b>T3 T4 TSH- Serum</b>				
TOTAL T3	ECLIA	141.5	ng/dl	80-200
TOTAL T4	ECLIA	8.66	ug/dl	4.5-11.7
TSH	ECLIA	1.75	μIU/mL	0.27-4.2

--- END OF REPORT ---

JAMILUDDIN SIDDIQUI  
Verified By

  
**Dr. LAXMI LOKESH**  
 Consultant Pathologist  
 MDPATH

Partial Reproduction of Report for Clinical Use Only. It Relates to Sample received by Laboratory  
 \* B.R. = BIOLOGICAL REFERENCE INTERVAL \*\* Test not in Scope of Accreditation

**DEPARTMENT OF LABORATORY MEDICINE**

**CLINICAL PATHOLOGY**

**Final Report**

Patient Name	MR. VAIBHAO BHUMESH PIMPALE	Order Date	: 16/03/2024 08:36 AM
Age / Sex	39 Years / Male	Sample Collection	: 16/03/2024 08:52 AM
UHID	WHN2.0000353276	Receiving Date Time	: 16/03/2024 09:09 AM
Approval Date Time	16/03/2024 09:53 AM	Report Date	: 16/03/2024 09:32 AM
Primary Consultant	DR. V. COCKHARDT DOCTOR	Specimen	: Urine
Order No.	83758		
Bill No.	000324/0007001		

<u>PARAMETER</u>	<u>METHOD</u>	<u>RESULT</u>	<u>UNIT</u>	<u>B.R.I</u>
<b>Urine Routine</b>				
Physical Examination				
Colour		Pale Yellow		
Appearance		Clear		
Urinalyser (Roche UriSys 1100)				
Specific Gravity		1.015		1.003 - 1.035
Reaction ( pH )		6		
Leukocytes, microscopy		NIL	/hpf	
Erythrocytes, microscopy		neg	/hpf	
Nitrite, urinalyser		Negative		
Protein, urinalyser		Negative		
Glucose, urinalyser		neg		
Ketone, urinalyser		neg		
Urobilinogen urinalyser		neg		
Billirubin urinalyser		neg		

--- END OF REPORT ---

VAISHALI CHALSE  
Verified By

  
**Dr. LAXMI LOKESH**  
 Consultant Pathologist  
 MDPATH

Partial Reproduction of Reports of this test. The Report Relates to Sample received by Laboratory.  
 \* B.R.I. BIOLOGICAL REFERENCE INTERVAL \*\* Test not in Scope of Accreditation

**DEPARTMENT OF LABORATORY MEDICINE**

**HEMATOLOGY**

**Final Report**

Patient Name	MR. VAIBHAO BHUMESH PIMPALÉ	Order Date	: 16/03/2024 08:36 AM
Age / Sex	39 Years / Male	Sample Collection	: 16/03/2024 08:52 AM
UHID	WHN20000353276	Receiving Date Time	: 16/03/2024 09:09 AM
Approval Date Time	16/03/2024 09:53 AM	Report Date	: 16/03/2024 09:32 AM
Primary Consultant	DR. V. LOCKHARDT DOCTOR	Specimen	: EDTA Blood
Order No.	53756		
Bill No.	OCRE/24/0007001		

<u>PARAMETER</u>	<u>METHOD</u>	<u>RESULT</u>	<u>UNIT</u>	<u>B.R.I</u>
<b>Complete Blood Count (With ESR)- EDTA Blood</b>				
Haemoglobin	SLS Method	15.6	g%	11-15
Haematocrit	RBC Pulse Height Detection	46.4	%	40 - 50
MCV	Calculated	101.8	fl	83-101
MCH	Calculated	34.2	pg	27-32
MCHC	Calculated	33.6	g/dl	32-35
RBC Count	DC Detection	4.56	Million/ul	4.5-5.5
RDW-CV	Calculated	14.8	%	12-14
WBC Total Count (T.C)	Electrical Impedance	6320	Cells/cumm	4000 - 10000
Neutrophils	Hydrodynamic Focussing And Microscopy	59	%	40-80
Lymphocytes	Hydrodynamic Focussing And Microscopy	33	%	20-40
Monocytes	Hydrodynamic Focussing And Microscopy	7	%	2-10
Eosinophils	Hydrodynamic Focussing And Microscopy	1	%	0-6
Basophils	Hydrodynamic Focussing And Microscopy	0	%	0-2
Platelet Count	Hydrodynamic Focussing DC	226	Thou/Cumm	150-450
PDW	Calculated	9.3	fl	9.0-17
MPV	Calculated	8.9	fl	9.4-12.3
P-LCR	Calculated	17.2	%	13.0-43.0
PCT	Calculated	0.20	%	0.17-0.35
Blood ESR	Westergren Method	02	mm/hr	0-15

--- END OF REPORT ---

VAISHALI CHALSE  
Verified By

  
**Dr. LAXMI LOKESH**  
 Consultant Pathologist  
 MDPATH

Partial Reproduction of Report is Permitted. This Report Relates to Sample received by Laboratory  
 \* B.R.I: BIOLOGICAL REFERENCE INTERVAL \*\* Test not in Scope of Accreditation

**DEPARTMENT OF LABORATORY MEDICINE**

**BIOCHEMISTRY**

**Final Report**

<b>Patient Name</b>	MR. V. BHAO BHUMESH PIMPALE	<b>Order Date</b>	: 16/03/2024 08:36 AM
<b>Age / Sex</b>	39 Years / Male	<b>Sample Collection</b>	: 16/03/2024 11:26 AM
<b>UHID</b>	V. HX2 0000353276	<b>Receiving Date Time</b>	: 16/03/2024 11:28 AM
<b>Approval Date Time</b>	: 16/03/2024 01:15 PM	<b>Report Date</b>	: 16/03/2024 01:14 PM
<b>Primary Consultant</b>	DR. WOCKHARDT DOCTOR	<b>Specimen</b>	: Plasma
<b>Order No.</b>	58750		
<b>Bill No.</b>	OCRB 24/0007001		

<u>PARAMETER</u>	<u>METHOD</u>	<u>RESULT</u>	<u>UNIT</u>	<u>B.R.I</u>
Plasma Glucose Post Prandial	Enzymatic Hexokinase	119.11	mg/dl	70-140
Urine Sugar Post Prandial	Double Sequential Enzyme Reaction - GOD/ POD	NA		

--- END OF REPORT ---

VAISHALI CHALSE  
Verified By

  
**Dr. LAXMI LOKESH**  
 Consultant Pathologist  
 MDPATH

Partial reproduction of Report with this text relates to Sample received by Laboratory  
 \* B R I : BIOLOGICAL REFERENCE INTERVAL \*\* Test not in Scope of Accreditation



**DEPARTMENT OF RADIODIAGNOSTICS**

**Patient Name** : MR. VAIBHAO BHUMESH PIMPALE  
**Age/Sex** : 39 Yrs / Male  
**UHID** : WHN2.0000353276  
**Reporting Date** : 16/03/2024 11:20 AM  
**Bill No.** : OCR3/24/0007001  
**Order Date** : 16/03/2024 08:36 AM  
**Referred by** :  
**Order No.** : 20711

**USG ABDOMEN WITH PELVIS :**

Real time sonography of the abdomen and pelvis was performed using the 3.5 MHz transducer.

The liver is normal in size and echotexture. No focal parenchymal lesion noted.  
Intrahepatic biliary tree and venous radicles are normal.  
The portal vein and CBD appear normal in course and calibre.  
The gall bladder is normal in size with a normal wall thickness and there are no calculi noted within.  
The pancreas is normal in size and echotexture. No evidence of focal lesion or calcification or duct dilatation seen.  
The spleen is normal in size and echotexture.  
Both kidneys are normal in size, position and echogenicity.  
Cortical thickness and corticomedullary differentiation are normal.  
No hydronephrosis or calculi noted.  
The urinary bladder is normal in contour, capacity and wall thickness. No vesical calculi noted.  
The prostate measures 28 cc in volume. It is mildly enlarged in size and homogenous in echotexture.

There is no evidence of ascites.

**Impression :**  
Mild prostatomegaly.

**DR. VISHAL GAJBHIYE**  
M.B.B.S., M.D.  
CONSULTANT - RADIOLOGIST



**DEPARTMENT OF RADIODIAGNOSTICS**

**Patient Name** : MR. VAIBHAO BHUMESH PIMPALE  
**Age/Sex** : 39 Yrs / Male  
**UHID** : WHN2.0000353276  
**Reporting Date** : 16/03/2024 11:34 AM  
**Bill No.** : OCR3/24/0007001

**Order Date** : 16/03/2024 08:36 AM  
**Referred by** :  
**Order No.** : 20711

**CHEST X-RAY PA VIEW :**

Both lung fields are clear.

The costophrenic angles and domes of diaphragm appear normal.

No hilar or mediastinal lesion seen.

Cardiac silhouette is within normal limits.

Visualised bony thorax and soft tissues appear normal.

Impression:

Normal Chest X-Ray.



**DR. VISHAL GAJBHIYE**  
M.B.B.S., M.D.  
CONSULTANT - RADIOLOGIST