

Patient's name : NITAL NARENDRA PARMAR	Age/Sex : 38 Years/Female
Referred by : Self	Reg. No : 7484
Date : 28/02/2022	Mobile : 9537308327
Patient's Id : NP419	Ref ID. :

Fitness Certificate

GENERAL EXAMINATION

Height (cms) : 150

Weight (kgs) : 49.9

Blood Pressure : 108/68 mmHg

Pulse : 64/Min

No Clubbing/Cynosis/Pallor/Pedel Oedem

Systemic Examination:

Cardio vascular System - S1,S2 Normal, No Murmur

Respiratory system - AEBE

Central Nervous System - No FND

Abdomen - Soft, Non Tender, No Organomegaly




Dr Jinen M Shah
DNB (Medicine) FCCS (USA)

This is an electronically authenticated report.
Note: ((LL-Very Low; L-Low; HH-Very High))

Approved On : 28/02/2022 3:55:00 PM
Generated On : 28/02/2022 16:03

ભારત સરકાર
Government of India
રિતેશ નરેન્દ્ર પરમાર
Nital Narendra Parmar
જન્મ તારીખ / DOB : 07/11/1983
સ્રી / Female



2878 5296 6746
આધાર - સામાન્ય માણસનો અધિકાર

38/F

9537308327

Jinendra

Dr. Jinendra M. Shah
DNB (Medicine) FCCS (USA)
Reg. No.: G-20693



Patient's name : NITAL NARENDRA PARMAR	Age/Sex : 38 Years/Female
Referred by : Self	Reg. No : 7484
Date : 28/02/2022	Mobile : 9537308327
Patient's Id : NP419	Ref ID. :

HEMOGRAM REPORT

Performed on 5-Part Fully Auto Hematology Analyzer SIEMENS ADVIA 2120i)

Test	Result	Unit	Biological Reference Interval
Sample Type:	EDTA		
Haemoglobin:	10.5	gm/dL	12.5 - 16.0
Total WBC Count:	5800	/microlitre	4000 - 10500
Platelets Count:	357000	/microlitre	1,50,000 - 4,50,000
Differential Count:			
Neutrophils:	54	%	40-80
Lymphocytes:	42	%	20-40
Eosinophils:	02	%	Upto 6
Monocytes:	02	%	2-10
Basophils:	00	%	<1-2
RBC indices:			
RBC Count:	4.39	*10 ⁶ /microL	3.8 - 4.8
HCT:	33.1	%	36 - 46
MCV:	75.4	fL	83 - 101
MCH:	23.9	pg	27-32
MCHC:	31.7	%	31.5-34.5
RDW:	13.8	%	11.6 - 14.0
Erythrocytes Sedimentation Rate(ESR): (By AUTO ESR-10, USA)			
ESR 1st Hr:	09	mm	2 - 20 mm in 1Hr.
Thick Smear Preparation:			
Haemoparasite:	Malarial parasites are not seen.		
Peripheral Smear Examination:			
RBCs:	Mild Microcytic & Hypochromic.		
Platelet:	Platelet adequate & normal on smear.		

This is an electronically authenticated report.
Note:((LL-Very Low, L-Low, HH-Very High)

J. Panchal
Dr. Jaimin Panchal
MBBS, MD(Pathology)

Patient's name : NITAL NARENDRA PARMAR
Referred by : Self
Date : 28/02/2022
Patient's Id : NP419

Age/Sex : 38 Years/Female
Reg. No : 7484
Mobile : 9537308327
Ref ID. :

Approved On : 28/02/2022 5:43:00 PM
Generated On : 28/02/2022 18:09



Patient's name : NITAL NARENDRA PARMAR Age/Sex : 38 Years/Female
Referred by : Self Reg. No : 7484
Date : 28/02/2022 Mobile : 9537308327
Patient's Id : NP419 Ref ID. :

GLYCOSYLATED HAEMOGLOBIN (HbA1C) ESTIMATION

Test	Result	Unit	Biological Reference Interval
Sample Type: EDTA			
Glycosylated Haemoglobin (HbA1C)	5.70	%	Pre-Diabetic (Adult): 5.7 - 6.4 Diabetic (Adult): >6.5 Therapeutic goal for glycemic control: <7.0
Mean Blood Glucose Level (An average of 2 -3 Months)	116.89		

Method : HPLC on D-10, Bio-Rad,USA

INTERPRETATION:

- * Blood sample can be drawn at any time. Fasting is not required.
- * Reflects average blood sugar levels for the 2 to 3 months period before the test.
- * Provides information for evaluating diabetic treatment modalities and tracks control of blood glucose of particular value in diabetic children, diabetics in whom the renal threshold for glucose is abnormal, unstable insulin dependent diabetics where blood sugars vary markedly from day to day.
- * High value in poorly controlled DM and moves towards normal in patients with optimal control.



J. Panchal
Dr. Jaimin Panchal
MBBS,MD(Pathology)

This is an electronically authenticated report.
Note:((LL-Very Low, L-Low, HH-Very High)

Approved On : 28/02/2022 5:43:00 PM
Generated On : 28/02/2022 18:10

Patient's name : NITAL NARENDRA PARMAR
Referred by : Self
Date : 28/02/2022
Patient's Id : NP419

Age/Sex : 38 Years/Female
Reg. No : 7484
Mobile : 9537308327
Ref ID. :

SERUM LDH LEVEL

Test	Result	Unit	Biological Reference Interval
Sample Type:	Serum		
LDH Activity (Lactate Dehydrogenase):	152.69	U/L	120 - 246
Pyruvate to lactate Kinetic Method			

#Tests Performed on Fully Auto DRY Chemistry Analyzer VITROS-250

THYROID FUNCTION TEST
(by CLIA on SIEMENS ADVIA Centaur XP)

Test	Result	Unit	Biological Reference Interval
Sample Type: Serum			
S.T3 (Total Triiodothyronine by CLIA)	1.10	ng/mL	1 - 23 Months: 1.17 - 2.39 2 - 12 Years: 1.05 - 2.07 13 - 20 Years: 0.86 - 1.92 Adult: 0.6 - 1.81
S.T4 (Total Thyroxine by CLIA)	6.50	mcg/dL	3.2 - 12.6
S.TSH (Thyroid Stimulating Hormone by CLIA)	6.634	microU/mL	0 - 12 Yrs: 0.77 - 5.64 12 - 19 Yrs: 0.75 - 3.69 19 - 100 Yrs: 0.35 - 5.50



(Signature)

Dr. Jaimin Panchal
MBBS,MD(Pathology)

This is an electronically authenticated report.
Note:((LL-Very Low, L-Low, HH-Very High)

Approved On : 28/02/2022 5:43:00 PM
Generated On : 28/02/2022 18:10

Patient's name : NITAL NARENDRA PARMAR
Referred by : Self
Date : 28/02/2022
Patient's Id : NP419

Age/Sex : 38 Years/Female
Reg. No : 7484
Mobile : 9537308327
Ref ID. :

BLOOD GLUCOSE LEVEL

Test	Result	Unit	Biological Reference Interval
Sample Type:	Flouride		
Fasting Blood Glucose (Hexokinase)	95.1	mg/dl	70-110
Collection Time:			
Collection Time:			
Post Prandial Blood Glucose (2 Hrs) (Hexokinase)	81.8	mg/dl	80-140

Tests Performed on Fully Auto DRY Chemistry Analyzer VITROS-250

RENAL FUNCTION TEST

(Performed on Fully Auto DRY Chemistry Analyzer VITROS-250)

Test	Result	Unit	Biological Reference Interval
Sample Type: Serum			
S.Urea (Urease with indicator dye)	22.3	mg/dl	Male: 19.6-43.6 Female: 15.2-37.0
S.Creatinine (Enzymatic)	0.48	mg/dL	0.55 - 1.30
S.Uric Acid (Uricase)	2.76	mg/dL	Male: 3.5-8.5 Female: 2.5-6.2



(Signature)

Dr. Jaimin Panchal

MBBS,MD(Pathology)

This is an electronically authenticated report.

Note:((LL-Very Low, L-Low, HH-Very High)

Approved On : 28/02/2022 5:43:00 PM

Generated On : 28/02/2022 18:10

Patient's name : NITAL NARENDRA PARMAR
Referred by : Self
Date : 28/02/2022
Patient's Id : NP419

Age/Sex : 38 Years/Female
Reg. No : 7484
Mobile : 9537308327
Ref ID. :

LIVER FUNCTION TEST

(Performed on Fully Auto DRY Chemistry Analyzer VITROS-250)

Test	Result	Unit	Biological Reference Interval
Sample Type: Serum			
S.Bilirubin			
Total Bilirubin (Azobilirubin)	0.49	mg/dl	0 - 1.2
Conjugated Bilirubin (Dual Wavelength spectrophotometric)	0.13	mg/dl	0 - 0.4
Unconjugated Bilirubin (Dual Wavelength spectrophotometric)	0.36	mg/dl	0.0 - 1.1
S.G.P.T. (ALT) (Kinetic with Pyridoxal 5-Phosphate)	12.3	IU/L	0 - 49
S.G.O.T. (AST) (Kinetic with Pyridoxal 5-Phosphate)	15.0	IU/L	Up to 46
S.ALP (Alkaline Phosphatase) (4-Nitrophenyl phosphate)	115.6	U/L	64 - 306
S.Protein			
Total Protein (Biuret)	6.52	gm/dl	6.3 - 8.2
Albumin (BCG)	4.52	gm/dl	3.5 - 5.2
Globulin (Calculated)	2	gm/dl	1.9 - 3.5
Albumin Globulin Ratio	2.26		
S.GammaGT (L-Gamma Glutamyl-4-Nitroanalide)	37.0	IU/L	12-43



Dr. Jaimin Panchal

Dr. Jaimin Panchal
MBBS, MD(Pathology)

This is an electronically authenticated report.
Note:((LL-Very Low, L-Low, HH-Very High)

Approved On : 28/02/2022 5:43:00 PM
Generated On : 28/02/2022 18:10

Patient's name : NITAL NARENDRA PARMAR Age/Sex : 38 Years/Female
Referred by : Self Reg. No : 7484
Date : 28/02/2022 Mobile : 9537308327
Patient's Id : NP419 Ref ID. :

LIPID PROFILE

(Performed on Semi Auto Chemistry Analyzer BeneSphera)

Test	Result	Unit	Biological Reference Interval
Sample Type: Fasting Serum			
S.Cholesterol (Oxidase Peroxidase)	156	mg/dL	< 200 Desirable 200-239 Boderline High > 240 High
S.HDLC (Direct) (Phosphotungstic Acid)	49.8	mg/dL	< 40 Low > 60 High
S.Triglyceride (GPO-POD)	18.8	mg/dL	< 150 mg/dl Normal 150-199 Boderline High 200-499 High > 500 Very High
S.VLDL (Calculated)	3.76	mg/dL	10-40 Normal
S.LDLC (Calculated)	102.44	mg/dL	< 100 Optimal 100-129 Near to above optimal 130-159 Boderline high 160-189 High >190 Very High
S.Cholesterol / HDLC Ratio (Calculated)	3.13		< 4 Normal 4-6 Borderline 6-8 Risklevel > 8 High Risk
S.LDLC / HDLC Ratio (Calculated)	2.06		< 3 Normal 3-4 Borderline 4-6 Risk Level > 6 High Risk
Cholesterol / HDLC Ratio (Calculated)	3.13		< 3.5 Normal
Triglyceride / HDLC Ratio (Calculated)	0.38		< 2 Normal > 4 Risk Level > 6 High Risk
Non HDLC (Calculated)	106.2		< 130 Normal 130 - 159 Near Normal 160 - 189 Borderline 190 - 219 Risklevel > 220 High Risk



J.Panchal

Dr. Jainmin Panchal

MBBS,MD(Pathology)

This is an electronically authenticated report.
Note:((LL-Very Low, L-Low, HH-Very High))

Approved On : 28/02/2022 5:43:00 PM
Generated On : 28/02/2022 18:10

Patient's name : NITAL NARENDRA PARMAR
Referred by : Self
Date : 28/02/2022
Patient's Id : NP419

Age/Sex : 38 Years/Female
Reg. No : 7484
Mobile : 9537308327
Ref ID. :

BLOOD GROUP

Sample Type: EDTA
ABO Group : "A"
Rh Type : Positive



Dr. Jaimin Panchal

MBBS,MD(Pathology)

----- End of Report -----

This is an electronically authenticated report.
Note:((LL-Very Low, L-Low, HH-Very High)

Approved On : 28/02/2022 5:43:00 PM
Generated On : 28/02/2022 18:10



Patient's name : NITAL NARENDRA PARMAR
Referred by : Self
Date : 28/02/2022
Patient's Id : NP419

Age/Sex : 38 Years/Female
Reg. No : 7484
Mobile : 9537308327
Ref ID. :

URINE ROUTINE ANALYSIS

Sample Type: Fresh Urine

Physical Examination
(Naked Eye Observation)

Physical Examination	Result	Biological Ref. Value
Amount	20 ml	>10 ml
Colour	Pale Yellow	Pale Yellow
Appearance	Clear	Clear

Chemical Examination

pH (Dip stick)	5.0	4.5-8.0
Specific Gravity (Bromothymol Blue)	1.030	1.002-1.030
Albumin (Tetrabromophenol)	Absent	Absent
Glucose (Specific Glucose Oxidase/Peroxidase)	Present (Trace)	Absent
Bilirubin (Azo-coupling reaction)	Absent	Absent
Acetone (Sodium Nitroprusside Reaction)	Absent	Absent
Urobilinogen (Modified Ehrlich Reaction)	Absent	Absent
Nitrites (Diazolization Reaction)	Absent	Absent

Microscopic Examination

(After centrifugation at 1500 RPM for 10min./hpf)

Pus Cells(WBCs)	1-2	Absent
Red Blood Cells(RBCs)	1-2	Absent
Epithelial cells	Occasional	
T.Vaginals	Absent	Absent
Spermatozoa	Absent	Absent
Casts	Absent	Absent
Crystals	Absent	Absent
Amorphous Material	Absent	Absent



Jaimin Panchal

Dr. Jaimin Panchal

M.B.B.S,MD(Pathology)

This is an electronically authenticated report.
Note:((LL-Very Low, L-Low, HH-Very High)

Approved On : 28/02/2022 5:43:00 PM
Generated On : 28/02/2022 18:10

Patient's name : NITAL NARENDRA PARMAR	Age/Sex : 38 Years/Female
Referred by : Self	Reg. No : 7484
Date : 28/02/2022	Mobile : 9537308327
Patient's Id : NP419	Ref ID. :

Electrocardiogram

Findings

Normal Sinus Rhythm.

Within Normal Limit.

----- End of Report -----

This is an electronically authenticated report.
Note:((LL-Very Low, L-Low, HH-Very High))


Dr Jinen M Shah
DNB (Medicine)FCCS (USA)

Approved On : 28/02/2022 3:55:00 PM
Generated On : 28/02/2022 16:03

Nital
 Parmar
 22
 Female
 38 years / 50 kg
 168 cm

HR 64/min
 RR 94/min
 P 184 ms
 PR 172 ms
 QR5 82 ms
 QT 484 ms
 QTc 499 ms
 (Bazett)
 10 mm/mV

Axis:
 P 90°
 QR5 73°
 T 45°

P (II) 0.15 mV
 S (VI) -0.70 mV
 R (V5) 1.21 mV
 Sokol. 2.33 mV



10 mm/mV
 0-05-25 Hz F50 55F 5R5 98-02-2022 11:24:15
 CURROVIS HEALTHCARE
 RT-102plus 1.24 C

Patient's name : NITAL NARENDRA PARMAR	Age/Sex : 38 Years/Female
Referred by : Self	Reg. No : 7484
Date : 28/02/2022	Mobile : 9537308327
Patient's Id : NP419	Ref ID. :

X RAY CHEST PA

Both lung fields appear clear.

No evidence of any active infiltrations or consolidation.

Cardiac size appears within normal limits.

Both costo-phrenic angles appear free of fluid.

Both domes of diaphragm appear normal.

COMMENT: No significant abnormality is detected.

----- End of Report -----

atulpatel

Dr. Atul Patel

MD Radio-Dignosis

This is an electronically authenticated report.

Note:((LL-Very Low, L-Low, HH-Very High)

Approved On : 28/02/2022 3:35:00 PM

Generated On : 28/02/2022 15:35



Patient's name : NITAL NARENDRA PARMAR
Referred by : Self
Date : 28/02/2022
Patient's Id : NP419

Age/Sex : 38 Years/Female
Reg. No : 7484
Mobile : 9537308327
Ref ID. :

USG ABDOMEN

Liver appears normal in size , show homogenous parenchymal echo. No evidence of focal solid or cystic lesion seen. No evidence of dilatation of intra-hepatic biliary or portal radicals. PV is normal in caliber.

Gall bladder is normally distended. No evidence of calculus or mass seen. Gall bladder wall thickness appears normal.

Pancreas Visualized portion appears normal in size and echopattern. No evidence of focal lesions.

Spleen appears normal in size & echopattern. No evidence of focal lesions.

Both kidney are normal in size, shape and position. C.M. differentiation on both sides is maintained. No evidence of hydronephrosis, or solid mass seen. Both kidney show 2 mm calyceal claculus.

Urinary bladder contour is normal, no calculus or wall thickening seen.

Uterus appears normal. No adnexal mass is seen.

No evidence of free fluid in peritoneal cavity.
No evidence of para-aortic lymph adenopathy.
No evidence of dilated small bowel loops,

COMMENTS :

Bil.renal calculus.

----- End of Report -----

Atul Patel

Dr. Atul Patel

MD Radio-Dignosis

This is an electronically authenticated report.
Note:((LL-Very Low, L-Low, HH-Very High)

Approved On : 28/02/2022 3:36:00 PM
Generated On : 28/02/2022 15:36





LABORATORY REPORT

Name :	Ms. Nital Narendra Parmar	Reg. No :	202100894
Sex/Age :	Female/38 Years	Reg. Date :	28-Feb-2022 11:35 AM
Ref. By :		Collected On :	
Client Name :		Report Date :	28-Feb-2022 06:38 PM

BILATERAL MAMMOGRAM :-

Dedicated lowdose digital mammography with Craniocaudal and media lateral oblique view was performed.

Normal dense and fibroglandular breast parenchyma is noted in breast on either side.
No evidence of mass or architectural distortion is seen.
No evidence of skin thickening or nipple retraction is seen.
No vascular calcification seen .
No axillary lymphnodes seen.

COMMENT :

- No significant abnormality detected. (BIRADS - I).
- No direct or indirect sign of malignancy seen.

BIRADS Categories :

- 0 Need imaging evaluation.
- I **Negative**
- II Benign finding
- III probably benign finding.
- IV Suspicious abnormality.
- V Highly suggestive of malignancy.

The false negative mammography is approximately 10%. Management of a palpable abnormality must be based upon clinical grounds.

----- End Of Report -----

This is an electronically authenticated report

DR. ATUL PATEL
M.D Radio-diagnosis

Page 1 of 1

'B' Block, Mondeal Business Park, Near Gurudwara, Bodakdev, S.G. Highway, Ahmedabad-380054, Gujarat.

Patient's name : NITAL NARENDRA PARMAR
Referred by : Self
Date : 28/02/2022
Patient's Id : NP419

Age/Sex : 38 Years/Female
Reg. No : 7484
Mobile : 9537308327
Ref ID. :

Eye Check - Up

RIGHT EYE

SP: -1.25
CY: +0.00
AX: 00

LEFT EYE

SP: -0.75
CY: -0.25
AX: 135

	Without Glasses	With Glasses
Right Eye	6/5	N.A
Left Eye	6/5	N.A

Near Vision: Right Eye -N/6, Left Eye - N/6

Fundus Examination: Within Normal Limits.

Colour Vision: Normal

Comments: Normal

Dr.Kejal Patel
MB,DO(Ophth)

Approved On : 28/02/2022 2:32:00 PM
Generated On : 28/02/2022 16:03

CLIENT NAME: -NITAL PARMAR.

AGE:- 38Y/ F

DATE:- 28/02/2022.

AUDIOGRAM



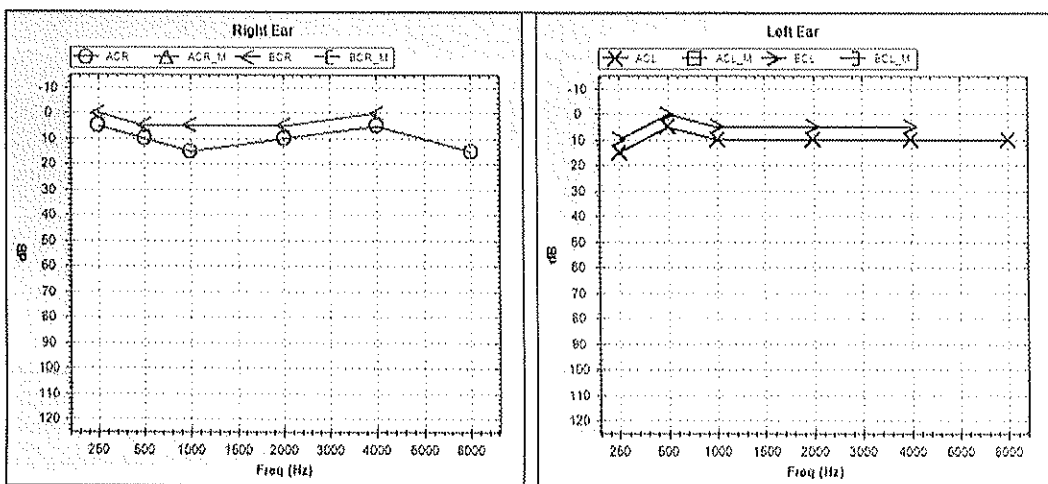

EAR	MODE	Air Conduction		Bone Conduction		Colour Code	Threshold In dB	RIGHT	LEFT
		Masked	UnMasked	Masked	UnMasked				
LEFT		□	×	□	>	Blue	AIR CONDUCTION	11	11.5
RIGHT		△	○	□	<	Red	BONE CONDUCTION		
NO RESPONSE : Add ↓ below the respective symbols							SPEECH		

Comments:-

Bilateral Hearing Sensitivity Within Normal Limits.

