

Patient's name	: TAKHIBEN R RABARI	Age/Sex	: 52 Years/Female
Referred by	: Self	Reg. No	: 3679
Date	: 20/08/2021	Mobile	: 7874336915
Patient's Id	: TR10	Ref ID.	:

Fitness Certificate

GENERAL EXAMINATION

Height (cms) : 159

Weight (kgs) : 79.0

Blood Pressure : 150/100 mmHg

Pulse : 92/Min

No Clubbing/Cynosis/Pallor/Pedel Oedem

Systemic Examination:

Cardio vascular System - S1,S2 Normal, No Murmur

Respiratory system - AEBE

Central Nervous System - No FND

Abdomen - Soft, Non Tender, No Organomegaly

This is an electronically authenticated report.
Note:((LL-Very Low, L-Low, HH-Very High)

Approved On : 20/08/2021 15:05:00
Generated On : 20/08/2021 15:16




Dr Jinen M Shah
DNB (Medicine)FCCS (USA)



To,

The Coordinator,
Mediwheel (Arcofemi Healthcare Limited)
Helpline number: 011- 41195959

Dear Sir / Madam,

Sub: Annual Health Checkup for the employees of Bank of Baroda

This is to inform you that the following spouse of our employee wishes to avail the facility of Cashless Annual Health Checkup provided by you in terms of our agreement.

PARTICULARS OF HEALTH CHECK UP BENEFICIARY	
NAME	TAKHIBEN JIVRAJBHAI RABARI
DATE OF BIRTH	01-07-1969
PROPOSED DATE OF HEALTH CHECKUP FOR EMPLOYEE SPOUSE	20-08-2021
BOOKING REFERENCE NO.	21S162112100002636S
SPOUSE DETAILS	
EMPLOYEE NAME	MR. RABARI JIVRAJBHAI R
EMPLOYEE EC NO.	162112
EMPLOYEE DESIGNATION	SINGLE WINDOW OPERATOR B
EMPLOYEE PLACE OF WORK	NANI KADI
EMPLOYEE BIRTHDATE	01-06-1966

This letter of approval / recommendation is valid if submitted along with copy of the Bank of Baroda employee id card. This approval is valid from **19-08-2021** till **31-03-2022**. The list of medical tests to be conducted is provided in the annexure to this letter. Please note that the said health checkup is a **cashless facility** as per our tie up arrangement. We request you to attend to the health checkup requirement of our employee's spouse and accord your top priority and best resources in this regard. The EC Number and the booking reference number as given in the above table shall be mentioned in the invoice, invariably.

We solicit your co-operation in this regard.

Yours faithfully,

Sd/-

Chief General Manager
HRM Department
Bank of Baroda

(Note: This is a computer generated letter. No Signature required. For any clarification, please contact Mediwheel (Arcofemi Healthcare Limited))





ભારત સરકાર

Government of India

તખીબેન રબારી

Takhiben Rabari

જન્મેજ વર્ષ / Year of Birth : 1969

સ્ત્રી / Female



7755 2703 3785

આધાર - સામાન્ય માણસનો અધિકાર



Dr. Jined M. Shah
DNB (Medicine) FCCS (USA)
Reg. No. A. & S-20693

TAKHI

Patient's name	: TAKHIBEN R RABARI	Age/Sex	: 52 Years/Female
Referred by	: Self	Reg. No	: 3679
Date	: 20/08/2021	Mobile	: 7874336915
Patient's Id	: TR10	Ref ID.	:

HEMOGRAM REPORT

Performed on 5-Part Fully Auto Hematology Analyzer SIEMENS ADVIA 2120i)

Test	Result	Unit	Biological Reference Interval
Sample Type:	EDTA		
Haemoglobin:	14.6	gm/dL	12.5 - 16.0
Total WBC Count:	4700	/microlitre	4000 - 10500
Platelets Count:	268000	/microlitre	1,50,000 - 4,50,000
Differential Count:			
Neutrophils:	54	%	40-80
Lymphocytes:	41	%	20-40
Eosinophils:	02	%	Upto 6
Monocytes:	03	%	2-10
Basophils:	00	%	<1-2
RBC indices:			
RBC Count:	5.47	*10 ⁶ /microL	3.8 - 4.8
HCT:	45.3	%	36 - 46
MCV:	82.8	fL	83 - 101
MCH:	26.7	pg	27-32
MCHC:	32.2	%	31.5-34.5
RDW:	12.7	%	11.6 - 14.0
Erythrocytes Sedimentation Rate(ESR): (By AUTO ESR-10, USA)			
ESR 1st Hr:	04	mm	2 - 20 mm in 1Hr.
Thick Smear Preparation:			
Haemoparasite:	Malarial parasites are not seen.		
Peripheral Smear Examination:			
RBCs:	Normocytic & Normochromic.		
Platelet:	Platelet adequate & normal on smear.		

End of Report

Dr. KEYUR Patel
M.B.DCP

This is an electronically authenticated report.
Note:((LL-Very Low, L-Low, HH-Very High)

Approved On : 20/08/2021 16:42:00
Generated On : 21/08/2021 13:35



Patient's name : TAKHIBEN R RABARI Age/Sex : 52 Years/Female
Referred by : Self Reg. No : 3679
Date : 20/08/2021 Mobile : 7874336915
Patient's Id : TR10 Ref ID. :

BLOOD GROUP

Sample Type: EDTA
ABO Group : "O"
Rh Type : Positive

BLOOD GLUCOSE LEVEL

Test	Result	Unit	Biological Reference Interval
Sample Type:	Flouride		
Fasting Blood Glucose (Hexokinase) Collection Time:	99.7	mg/dl	70-110
Collection Time: Post Prandial Blood Glucose (2 Hrs) (Hexokinase)	114.4	mg/dl	80-140

Tests Performed on Fully Auto **DRY Chemistry Analyzer VITROS-250**

-----End of Report-----

Dr. KEYUR Patel
M.B.DCP

This is an electronically authenticated report.
Note:(LL-Very Low, L-Low, HH-Very High)

Approved On : 20/08/2021 16:41:00
Generated On : 21/08/2021 13:35



Patient's name : TAKHIBEN R RABARI Age/Sex : 52 Years/Female
Referred by : Self Reg. No : 3679
Date : 20/08/2021 Mobile : 7874336915
Patient's Id : TR10 Ref ID. :

GLYCOSYLATED HAEMOGLOBIN (HbA1C) ESTIMATION

Test	Result	Unit	Biological Reference Interval
Sample Type: EDTA			
Glycosylated Haemoglobin (HbA1C)	5.30	%	Pre-Diabetic (Adult): 5.7 - 6.4 Diabetic (Adult): >6.5 Therapeutic goal for glycemic control: <7.0
Mean Blood Glucose Level (An average of 2 -3 Months)	105		

Method : HPLC on D-10, Bio-Rad,USA

INTERPRETATION:

- * Blood sample can be drawn at any time. Fasting is not required.
- * Reflects average blood sugar levels for the 2 to 3 months period before the test.
- * Provides information for evaluating diabetic treatment modalities and tracks control of blood glucose of particular value in diabetic children, diabetics in whom the renal threshold for glucose is abnormal, unstable insulin dependent diabetics where blood sugars vary markedly from day to day.
- * High value in poorly controlled DM and moves towards normal in patients with optimal control.

----- End of Report -----


Dr. KEYUR Patel
M.B.DCP

This is an electronically authenticated report.
Note:((LL-Very Low, L-Low, HH-Very High)

Approved On : 20/08/2021 16:42:00
Generated On : 21/08/2021 13:35



Patient's name : TAKHIBEN R RABARI	Age/Sex : 52 Years/Female
Referred by : Self	Reg. No : 3679
Date : 20/08/2021	Mobile : 7874336915
Patient's Id : TR10	Ref ID. :

LIPID PROFILE

(Performed on Semi Auto Chemistry Analyzer BeneSphera)

Test	Result	Unit	Biological Reference Interval
Sample Type: Fasting Serum			
S.Cholesterol (Oxidase Peroxidase)	249	mg/dL	< 200 Desirable 200-239 Boderline High > 240 High
S.HDLC (Direct) (Phosphotungsstic Acid)	65.2	mg/dL	< 40 Low > 60 High
S.Triglyceride (GPO-POD)	108.1	mg/dL	< 150 mg/dl Normal 150-199 Boderline High 200-499 High > 500 Very High
S.VLDL (Calculated)	21.62	mg/dL	10-40 Normal
S.LDLC (Calculated)	162.18	mg/dL	< 100 Optimal 100-129 Near to above optimal 130-159 Boderline high 160-189 High >190 Very High
S.Cholesterol / HDLC Ratio (Calculated)	3.82		< 4 Normal 4-6 Borderline 6-8 Risklevel > 8 High Risk
S.LDLC / HDLC Ratio (Calculated)	2.49		< 3 Normal 3-4 Borderline 4-6 Risk Level > 6 High Risk
Cholesterol / HDLC Ratio (Calculated)	3.82		< 3.5 Normal
Triglyceride / HDLC Ratio (Calculated)	1.66		< 2 Normal > 4 Risk Level > 6 High Risk
Non HDLC (Calculated)	183.8		< 130 Normal 130 - 159 Near Normal 160 - 189 Borderline 190 - 219 Risklevel > 220 High Risk

Dr. KEYUR Patel
M.B.DCP

----- End of Report -----

This is an electronically authenticated report.
Note:((LL-Very Low, L-Low, HH-Very High)

Approved On : 20/08/2021 16:41:00
Generated On : 21/08/2021 13:35



Patient's name : TAKHIBEN R RABARI Age/Sex : 52 Years/Female
 Referred by : Self Reg. No : 3679
 Date : 20/08/2021 Mobile : 7874336915
 Patient's Id : TR10 Ref ID. :

LIVER FUNCTION TEST

(Performed on Fully Auto DRY Chemistry Analyzer VITROS-250)

Test	Result	Unit	Biological Reference Interval
Sample Type: Serum			
S.Bilirubin			
Total Bilirubin	0.48	mg/dl	0 - 1.2
(Azobilirubin)			
Conjugated Bilirubin	0.16	mg/dl	0 - 0.4
(Dual Wavelength spectrophotometric)			
Unconjugated Bilirubin	0.32	mg/dl	0.0 - 1.1
(Dual Wavelength spectrophotometric)			
S.G.P.T. (ALT)	20.8	IU/L	0 - 49
(Kinetic with Pyridoxal 5-Phosphate)			
S.G.O.T. (AST)	35.7	IU/L	Up to 46
(Kinetic with Pyridoxal 5-Phosphate)			
S.ALP (Alkaline Phosphatase)	184.4	U/L	64 - 306
(4-Nitrophenyl phosphate)			
S.Protein			
Total Protein	7.50	gm/dl	6.3 - 8.2
(Biuret)			
Albumin	5.48	gm/dl	3.5 - 5.2
(BCG)			
Globulin	2.02	gm/dl	1.9 - 3.5
(Calculated)			
Albumin Globulin Ratio	2.71		
S.GammaGT	28.4	IU/L	12-43
(L-Gamma Glutamyl-4-Nitroanilide)			

SERUM LDH LEVEL

Test	Result	Unit	Biological Reference Interval
Sample Type: Serum			
LDH Activity(Lactate Dehydrogenase):	220.98	U/L	120 - 246
Pyruvate to lactate Kinetic Method			

#Tests Performed on Fully Auto DRY Chemistry Analyzer VITROS-250

----- End of Report -----

Dr. KEYUR Patel
M.B.DCP

This is an electronically authenticated report.
 Note:((LL-Very Low, L-Low, HH-Very High)

Approved On : 20/08/2021 16:41:00
 Generated On : 21/08/2021 13:31



Patient's name : TAKHIBEN R RABARI Age/Sex : 52 Years/Female
Referred by : Self Reg. No : 3679
Date : 20/08/2021 Mobile : 7874336915
Patient's Id : TR10 Ref ID. :

THYROID FUNCTION TEST
(by CLIA on SIEMENS ADVIA Centaur XP)

Test	Result	Unit	Biological Reference Interval
Sample Type: Serum			
S.T3 (Total Triiodothyronine by CLIA)	1.32	ng/mL	1 - 23 Months: 1.17 - 2.39 2 - 12 Years: 1.05 - 2.07 13 - 20 Years: 0.86 - 1.92 Adult: 0.6 - 1.81
S.T4 (Total Thyroxine by CLIA)	10.90	mcg/dL	3.2 - 12.6
S.TSH (Thyroid Stimulating Hormone by CLIA)	5.729	microU/mL	0 - 12 Yrs: 0.77 - 5.64 12-19 Yrs: 0.75-3.69 19-100 Yrs: 0.35 -5.50

----- End of Report -----


Dr. KEYUR Patel
M.B.DCP

This is an electronically authenticated report.
Note:(LL-Very Low, L-Low, HH-Very High)

Approved On : 20/08/2021 16:41:00
Generated On : 21/08/2021 13:36



Patient's name : TAKHIBEN R RABARI Age/Sex : 52 Years/Female
Referred by : Self Reg. No : 3679
Date : 20/08/2021 Mobile : 7874336915
Patient's Id : TR10 Ref ID. :

RENAL FUNCTION TEST

(Performed on Fully Auto DRY Chemistry Analyzer VITROS-250)

Test	Result	Unit	Biological Reference Interval
Sample Type: Serum			
S.Urea (Urease with indicator dye)	19.0	mg/dl	Male: 19.6-43.6 Female: 15.2-37.0
S.Creatinine (Enzymatic)	0.77	mg/dL	0.55 - 1.30
S.Uric Acid (Uricase)	4.11	mg/dL	Male: 3.5-8.5 Female: 2.5-6.2

----- End of Report -----


Dr. KEYUR Patel
M.B.DCP

This is an electronically authenticated report.
Note:((LL-Very Low, L-Low, HH-Very High)

Approved On : 20/08/2021 16:41:00
Generated On : 21/08/2021 13:36



Patient's name : TAKHIBEN R RABARI
 Referred by : Self
 Date : 20/08/2021
 Patient's Id : TR10
 Age/Sex : 52 Years/Female
 Reg. No : 3679
 Mobile : 7874336915
 Ref ID. :

URINE ROUTINE ANALYSIS

Sample Type: Fresh Urine

Physical Examination

(Naked Eye Observation)

	Result	Biological Ref. Value
Amount	30 ml	>10 ml
Colour	Pale Yellow	Pale Yellow
Appearance	Clear	Clear

Chemical Examination

pH (Dip stick)	7.5	4.5-8.0
Specific Gravity (Bromothymol Blue)	1.015	1.002-1.030
Albumin (Tetrabromophenol)	Absent	Absent
Glucose (Specific Glucose Oxidase/Peroxidase)	Absent	Absent
Bilirubin (Azo-coupling reaction)	Absent	Absent
Acetone (Sodium Nitroprusside Reaction)	Absent	Absent
Urobilinogen (Modified Ehrlich Reaction)	Absent	Absent
Nitrites (Diazotization Reaction)	Absent	Absent

Microscopic Examination

(After centrifugation at 1500 RPM for 10min./hpf)

Pus Cells(WBCs)	Absent	Absent
Red Blood Cells(RBCs)	Absent	Absent
Epithelial cells	Absent	
T.Vaginals	Absent	Absent
Spermatozoa	Absent	Absent
Casts	Absent	Absent
Crystals	Absent	Absent
Amorphous Material	Absent	Absent

End of Report

Dr. KEYUR Patel
M.B.DCP

This is an electronically authenticated report.
 Note: (LL-Very Low, L-Low, HH-Very High)

Approved On : 20/08/2021 16:41:00
 Generated On : 21/08/2021 13:35



Patient's name	: TAKHIBEN R RABARI	Age/Sex	: 52 Years/Female
Referred by	: Self	Reg. No	: 3679
Date	: 20/08/2021	Mobile	: 7874336915
Patient's Id	: TR10	Ref ID.	:

Electrocardiogram


Findings

Normal Sinus Rhythm.

Within Normal Limit.

----- End of Report -----

This is an electronically authenticated report.
Note:(LL-Very Low, L-Low, HH-Very High)

Dr Jinen M Shah
DNB (Medicine)FCCS (USA)

Approved On : 20/08/2021 3:05:00 PM
Generated On : 21/08/2021 08:15



Takhiben
 Rabari
 7
 52 years
 159 cm / 79 kg
 Male

HR 92/min
 Bxis: P 42°
 QRS 42°
 T 41°
 Intervals:
 RR 655 ms
 P 104 ms
 PR 146 ms
 QRS 84 ms
 QT 334 ms
 QTc 418 ms
 (Bazett)
 10 mm/mV



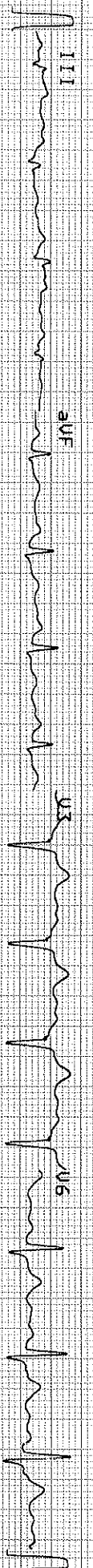

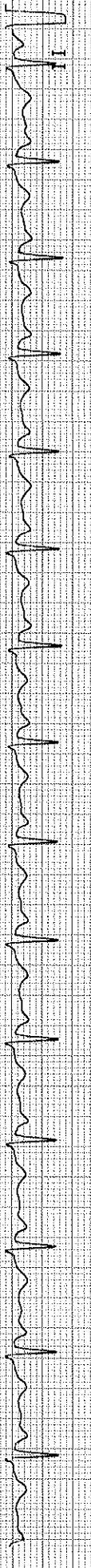

25 mm/s
 10 mm/mV

0.05-25 Hz
 F50
 SSF 585
 20.06.2021 08:56:58

CURIOUS HEALTHCARE

TAKHIBEN

PT-102P-US 1.24 C

Patient's name	: TAKHIBEN R RABARI	Age/Sex	: 52 Years/Female
Referred by	: Self	Reg. No	: 3679
Date	: 20/08/2021	Mobile	: 7874336915
Patient's Id	: TR10	Ref ID.	:

X RAY CHEST PA

Both lung fields appear clear.

No evidence of any active infiltrations or consolidation.

Cardiac size appears within normal limits.

Both costo-phrenic angles appear free of fluid.

Both domes of diaphragm appear normal.

Bony thorax appears normal.

COMMENT: No significant abnormality is detected.

----- End of Report -----

This is an electronically authenticated report.
Note:((LL-Very Low, L-Low, HH-Very High)

Jms
Dr. Jaimin Shah
DMRD
Consultant Radiologist

Approved On : 20/08/2021 4:24:00 PM
Generated On : 20/08/2021 16:24



Patient's name	: TAKHIBEN R RABARI	Age/Sex	: 52 Years/Female
Referred by	: Self	Reg. No	: 3679
Date	: 20/08/2021	Mobile	: 7874336915
Patient's Id	: TR10	Ref ID.	:

USG ABDOMEN

Liver appears normal in size , show homogenous parenchymal echoy. No evidence of focal solid or cystic lesion seen. No evidence of dilatation of intra-hepatic billiary or portal radicals. PV is normal in caliber.

Gall bladder is normally distended. No evidence of calculus or mass seen. Gall bladder wall thickness appears normal.

Pancreas Visualized portion appears normal in size and echopattern. No evidence of focal lesions.

Spleen appears normal in size & echopattern. No evidence of focal lesions.

Both kidney are normal in size, shape and position. C.M. differentiation on both sides is maintained. No evidence of hydronephrosis, calculus or solid mass seen.

Urinary bladder is partially distended. No evidence of calculus or mass.

Uterus appears normal. No adnexal mass is seen.

No evidence of free fluid in peritoneal cavity.
No evidence of para-aortic lymph adenopathy.
No evidence of dilated small bowel loops.

COMMENTS :

Normal study.

----- End of Report -----

This is an electronically authenticated report.
Note:((LL-Very Low, L-Low, HH-Very High)


Dr. Jaimin Shah
DMRD
Cunsallant Radiologist

Approved On : 20/08/2021 4:24:00 PM
Generated On : 20/08/2021 16:24



Patient's name	: TAKHIBEN R RABARI	Age/Sex	: 52 Years/Female
Referred by	: Self	Reg. No	: 3679
Date	: 20/08/2021	Mobile	: 7874336915
Patient's Id	: TR10	Ref ID.	:

BILATERAL MAMMOGRAM :-

Dedicated lowdose digital mammography with Craniocaudal and media lateral oblique view was performed.

Normal dense and fibroglandular breast parenchyma is noted in breast on either side.
No evidence of clustered microcalcification .
No evidence of mass or architectural distortion is seen.
No evidence of skin thickening or nipple retraction is seen.
No evidence of axillary lymphadenopathy.

COMMENT :

- No significant abnormality detected. (BIRADS - I).
- No direct or indirect sign of malignancy seen.

BIRADS Categories :

- 0 Need imaging evaluation.
I **Negative**
II Benign finding
III probably benign finding.
IV Suspicious abnormality.
V Highly suggestive of malignancy.

The false negative mammography is approximately 10%. Management of a palpable abnormality must be based upon clinical grounds.

----- End of Report -----

This is an electronically authenticated report.
Note:((LL-Very Low, L-Low, HH-Very High)


Dr. Jaimin Shah
DMRD
Consultant Radiologist

Approved On : 20/08/2021 4:25:00 PM
Generated On : 20/08/2021 16:25



Patient's name : TAKHIBEN R RABARI Age/Sex : 52 Years/Female
Referred by : Self Reg. No : 3679
Date : 20/08/2021 Mobile : 7874336915
Patient's Id : TR10 Ref ID. :

Eye Check - Up

RIGHT EYE

SP: +1.25
CY: -1.00
AX: 05

LEFT EYE

SP: +0.50
CY: -0.25
AX: 168

	Without Glasses	With Glasses
Right Eye	6/6	N.A
Left Eye	6/6	N.A

Near Vision: Right Eye -N/6, Left Eye - N/6

Fundus Examination: Within Normal Limits.

Colour Vision: Normal

Comments: Normal

Dr.Kejal Patel
MB,DO(Ophth)

Approved On : 20/08/2021 15:03:00
Generated On : 20/08/2021 15:20

CLIENT NAME: TAKHIBEN J RABARI.

AGE:- 52Y / F

DATE:- 20/08/2021

AUDIOGRAM



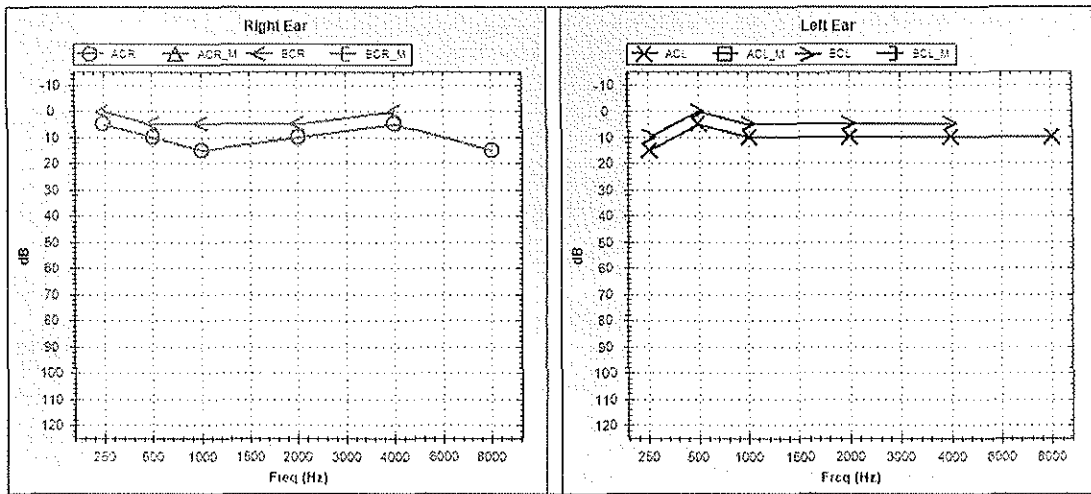

EAR	MODE	Air Conduction		Bone Conduction		Colour Code	Threshold In dB	RIGHT	LEFT
		Masked	UnMasked	Masked	UnMasked				
LEFT		<input type="checkbox"/>	<input checked="" type="checkbox"/>	<input type="checkbox"/>	<input checked="" type="checkbox"/>	Blue	AIR CONDUCTION	10.5	10.5
RIGHT		<input checked="" type="checkbox"/>	<input type="checkbox"/>	<input type="checkbox"/>	<input checked="" type="checkbox"/>	Red	BONE CONDUCTION		
NO RESPONSE : Add ↓ below the respective symbols							SPEECH		

Comments:-

Bilateral Hearing Sensitivity Within Normal Limits.

