



भारतीय विशिष्ट पहचान प्राधिकरण
भारत सरकार
Unique Identification Authority of India
Government of India



नामांकन क्रमांक/Enrolment No.: 1211/67047/04837

Date: 13/09/2016 Pravir Kumar (प्रवीर कुमार)

S/O: Parshuram Singh, 29, VILLAGE-DHANAURA,
BLOCK-KAHALGAON, Dhanaura, Bhagalpur,
Bihar - 813204

आपका आधार क्रमांक/Your Aadhaar No.:

9477 7395 5878



मूचना

- आधार पहचान का प्रमाण है, नागरिकता का नहीं।
- पहचान का प्रमाण ऑनलाइन ऑथेंटिकेशन द्वारा प्राप्त करें।
- यह एक इलेक्ट्रॉनिक प्रक्रिया द्वारा बना हुआ पत्र है।

INFORMATION

- Aadhaar is a proof of identity, not of citizenship.
- To establish identity, authenticate online.
- This is electronically generated letter.

Validity unknown
Digitally signed by DPT, TRUE
IDENTIFICATION AUTHORITY OF INDIA 01
Date: 2016.09.13 15:23:15T

मेरा आधार, मेरी पहचान



1547



help@uidai.gov.in



www.uidai.gov.in

- आधार देश भर में मान्य है.
- आधार के लिए आपको एक ही बार नामांकन दर्ज करवाने की आवश्यकता है.
- कृपया अपना नवीनतम मोबाइल नंबर तथा ई-मेल पता दर्ज कराएं. इससे आपको विभिन्न सुविधाएं प्राप्त करने में सहायता होगी.
- Aadhaar is valid throughout the country.
- You need to enrol only once for Aadhaar.
- Please update your mobile number and e-mail address. This will help you to avail various services in future.



भारत सरकार
GOVERNMENT OF INDIA



भारतीय विशिष्ट पहचान प्राधिकरण
UNIQUE IDENTIFICATION AUTHORITY OF INDIA



प्रवीर कुमार
Pravir Kumar
जन्म तिथि/DOB: 05/10/1984
पुरुष / MALE



पता:

S/O: परशुराम सिंह, 29,
विलेज-धनौरा, ब्लॉक-
कहनगाँव, धनौरा,
भागलपुर,
बिहार - 813204

Address:

S/O: Parshuram Singh, 29,
VILLAGE-DHANAURA, BLOCK-
KAHALGAON, Dhanaura,
Bhagalpur,
Bihar - 813204

9477 7395 5878

मेरा आधार, मेरी पहचान

9477 7395 5878

MEERA AADHAAR, MERI PEHACHAN

24-07-2021 12:12:51 PM LFL

ID: 402
pravir kumar
Male
Years

Diagnosis Information:

Sinus Rhythm
Normal ECG

HR : 76 bpm
P : 95 ms
PR : 127 ms
QRS : 74 ms
QT/QTc : 340/384 ms
PQRS/T : 53/8/36 °
RV5/SV1 : 2.342/0.836 mV

Report Confirmed by:

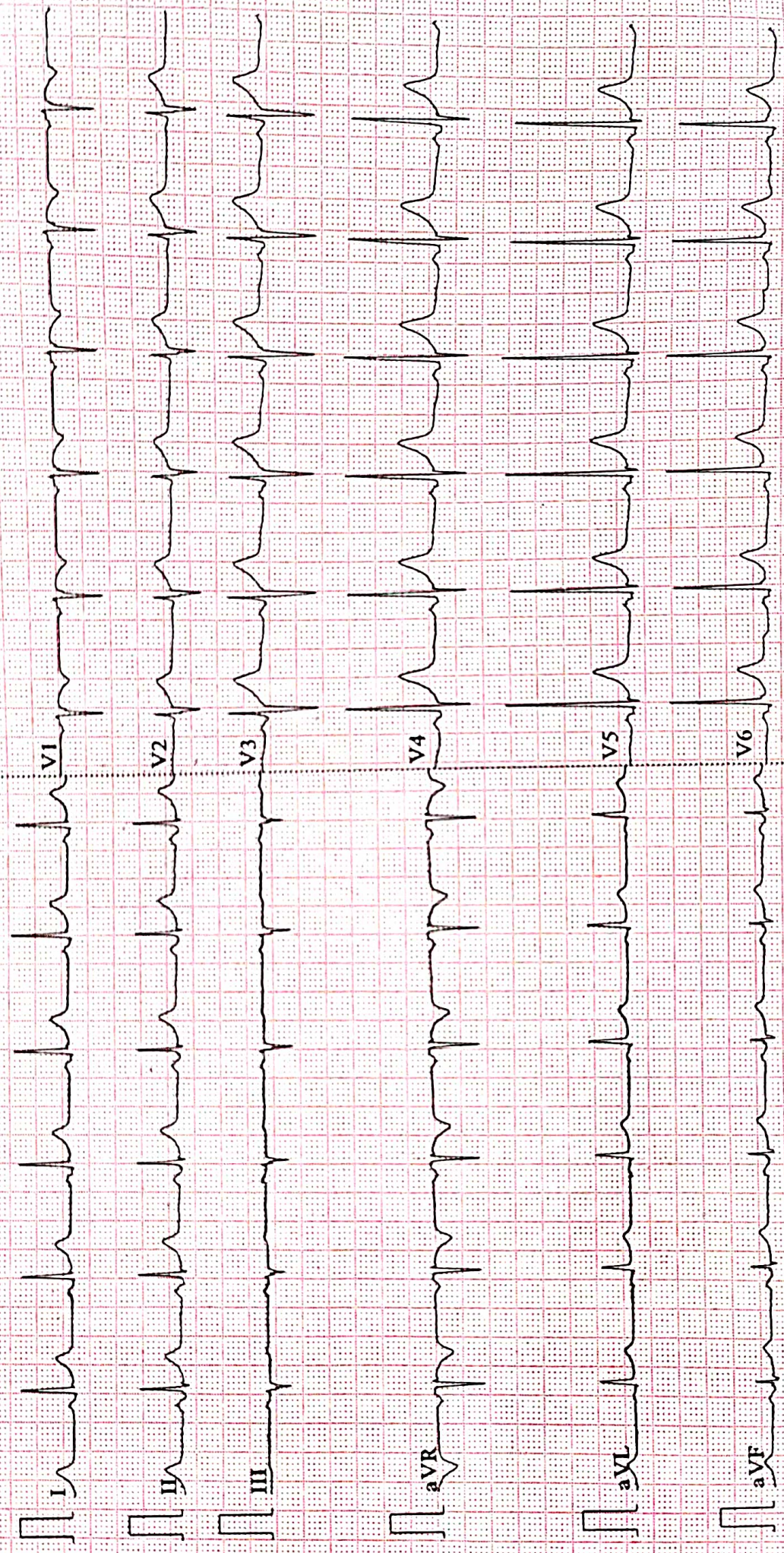



SUBHAM IMAGING & A.L.C. DIAGNOSTICS CENTRE

H.O. : Ajay Market, Dena Bank Building, East Ashok Nagar, Kankarbagh, Patna - 20

B.O. : Khanpura Road (Below Gyan Sharowar School), Paliganj, Patna.

e-mail : shubham.pat.usg@gmail.com # website : www.alchealthcheckup.in

OPINION MUST BE CORRELATES WITH CLINICAL & OTHER INVESTIGATION FOR DIAGNOSIS. NOT FOR MEDICO LEGAL PURPOSE

Pt. Name :- PRAVIR KUMAR

Ref. By :- DR / B OB

Date:- 24-Jul-21

Age / Sex -37 Yrs. M.

REAL TIME U.S.G. OF WHOLE ABDOMEN

Thanks for your kind referral

(Report.)

- LIVER :- Measures 13.82 cm. Normal in shape, size and echo texture. I.H.B.R. are not dilated. Hepatic veins are normal. No SOL seen.
- G.BL. :- Lumen is echo free. Wall thickness appears normal.
- C.B.D. :- Measures 3.3 mm in diameter with echo free lumen. No calculi or mass seen.
- P.V. :- Measures 7.7 mm in diameter. Appears normal. No thrombus seen.
- PANCREAS :- Normal in shape, size and echo texture. No calcification mass seen.
- SPLEEN :- Measures 10.40 cm. Normal in shape, size and echo texture. No SOL seen.
- KIDNEY :- Both kidney shows normal shape, size & echotexture. C.M.D.intact. P.C.S.is not dilated. No calculi, cyst or hydronephrosis seen on either side.
Right Kidney :- Measures 10.47 X 4.1 cm.
Left Kidney :- Measures 10.51 X 4.2 cm.
- URETER :- Not dilated. No apparent calculi seen.
- U.BLADDER:- Shows normal in outline with echo free lumen. No calculi or mass seen.
Pre void - 280 ml. Post void - is in significant
- PROSTATE :- Measures 15 gms.(approx). Appears Normal in size, shape, and echo texture. No calcification, mass, growth seen. capsule is intact.
- R.I.F. :- Son graphically no appendicular mass or collection seen.
- OTHERS :- No Ascites. no Lymph Adenopathy. No pleural effusion seen on either side.

IMPRESSION

➤ *Son graphically normal scan no detectable lesion seen*

27/7/21
Consultant Radiologist

ESTB BY:-

Dr. P. K. Tiwari

MD, BRIT (Radio Imaging)

Consultant Imaginationologist & Sonologist

A.L.C. Diagnostics & Research Centre, Patna

Dr. S. Kumar

MD. (Pat)

Consultant Pathologist

Dr. A. K. Singh

MBBS, PGDMCH

Consultant Radiologist & Sonologist

PRINTING MISTAKE SHOULD BE REPORTED BACK IMMEDIATELY/ यहाँ जन्म से पहले भ्रुण का लिंग जाँच नहीं होता है ।