



Indian Union Driving Licence  
Issued by GOVERNMENT OF WEST BENGAL



WB89 20230001655



Issue Date Validity(NT) Validity (TR)\*  
15-03-2023 14-03-2033



Holder's Signature

Name: TANMOY GANGULY  
Date of Birth: 28-11-1991 Blood Group: B+ Organ Donor: N  
Son/ Daughter/Wife of: TAPAN GANGULY  
Address:  
Netaji Park Chakdah Nadia West Bengal 741222

Date of first issue 15-03-2023

32/m

Tanmoy Ganguly

DR. PLUS HEALTHCARE CENTRE  
NATHANI HEIGHTS, D-WING,  
42, MUMBAI CENTRAL (EAST)

DR. HAFIZ CHISTABLANI  
M.B.B.S. (C.C.P. RESP) MEMBERSHIP PUNJAB, PUNJAB  
FELLOW INTENSIVE CARE  
MMC REG. NO. - 91702

**MER- MEDICAL EXAMINATION REPORT**

Date of Examination	12/11/24	
NAME	TANMOY GHOSH	
AGE	39	Gender: Male
HEIGHT(cm)	187	WEIGHT (kg) 72
B.P.	110/70	
ECG	WNL	
X Ray	WNL	
Vision Checkup	Color Vision : (10) Far Vision Ratio : BE 6/6 Near Vision Ratio : BE H6	
Present Ailments	Haemorrhoids	
Details of Past ailments (If Any)	Not Significant	
Comments / Advice : She /He is Physically Fit	"Fit"	
Refer to Anaesthetist Surgeon for haemorrhoids		

  
 Signature with Stamp of Medical Examiner  
**DR. HARI CHHABLANI**  
 M.B.B.S., F.C.C.P. (RSP), MEDICINE, PGDIPM, PGDMLS  
 FELLOW INTENSIVE CARE  
 MIND REG. NO. - 91702

# DR. PLUS HEALTHCARE CENTRE - MUMBAI CENTRAL

107 / TANMOY GANGLY / 32 Yrs / M

Heart Rate : 83 bpm / Tested On : 12-Nov-24 08:53:10 / P-F 0.05 Hz - L-F 85 Hz / North 50 Hz / Sn 1.00 Cm/mV / SW 25 mm/s

/ Referred By : DR. HARI CHAABLANI

## ECG

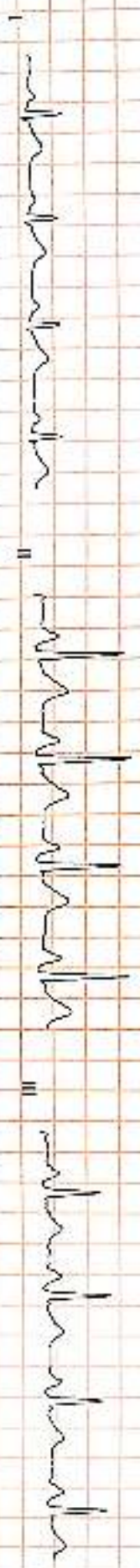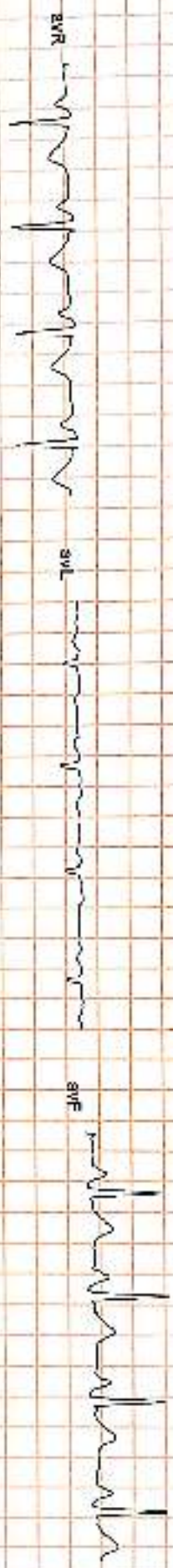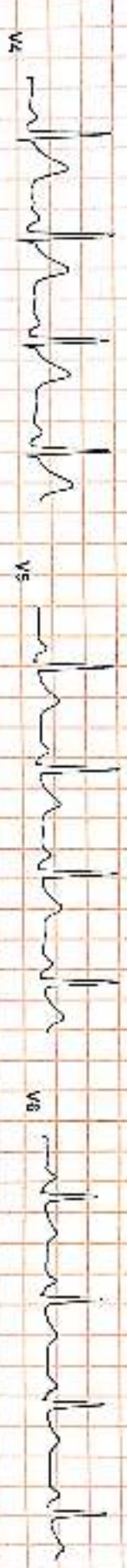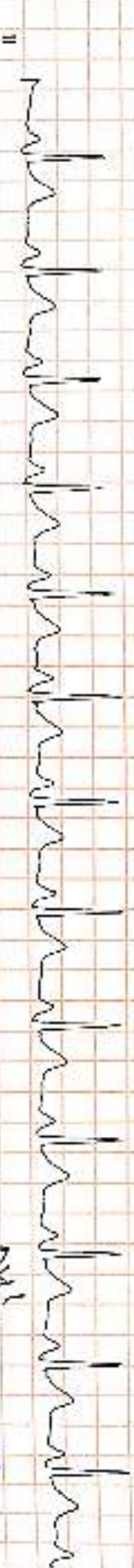

NSR

PM

**DR. PURVI CHHABLANI**

M.B.B.S., D.M.D. (Medicine)

Consultant Physician and Internist

Hospital: By: Dr. Purvi Chhablani



# Dr-Plus Healthcare Centre

NATHANI HEIGHTS, B-Wing, Shop No. 51, Ground Floor, Opp. Mumbai Central Station (East), Mumbai - 400 005.

NAME : TANMOY GANGULLY  
AGE : 32 Yrs SEX : MALE  
Collection Date : 12/11/2024.

Centre Details : DR-PLUS HEALTH CARE CENTRE  
Referred By : SELF  
Report Date : 12/11/2024.

DEPARTMENT OF BIOCHEMISTRY AND IMMUNOASSY.

S. Creatinine	0.80	0.5-1.2 mg%
Blood Urea Nitrogen (BUN)	14.3	7-21 mg%
BUN/CREAT RATIO	17.8	
Fasting Blood Sugar	79.8	70-100 mg%
PPBS	114.4	110 TO 140 mg%

Dr. Rakesh Pulkar  
MDS (Gold Medalist), MD  
(Seth G.S. Medical College), DNB,  
DIPRCPTIUK, FSO, MNAMS, MAC



# Dr-Plus Healthcare Centre

NATHANI HEIGHTS, B-Wing, Shop No. 51, Ground Floor, Opp. Mumbai Central Station (East), Mumbai - 400 008.

NAME : TANMOY GANGULLY  
AGE : 32 Yrs SEX : MALE  
Collection Date : 12/11/2024.

Centre Details : DR-PLUS HEALTH CARE CENTRE  
Referred By : SELF  
Report Date : 12/11/2024.

## DEPARTMENT OF BIOCHEMISTRY AND IMMUNOASSAY.

S. Bilirubin	0.71	0.3-1.3mg%
(a) Direct	0.47	0.0-0.8 mg%
(b) Indirect	0.24	0.0-0.5 mg%
SGPT (ALT)	22.9	05-40 IU
BLOOD GROUP	"B"POSITIVE"	

  
Dr. Rakesh Palkar  
MDS (Gold Medalist), MD  
(Seth G.S. Medical College), DNB,  
DipAC PathUK, FSSO, MRAMS, MAC



# Dr-Plus Healthcare Centre

NATHANI HEIGHTS, B-Wing, Shop No. 51, Ground Floor, Opp. Mumbai Central Station (East), Mumbai - 400 008.

NAME : TANMOY GANGULLY  
AGE : 32 Yrs SEX : MALE  
Collection Date : 12/11/2024.

Centre Details : DR-PLUS HEALTH CARE CENTRE  
Referred By : SELF  
Report Date : 12/11/2024.

Investigation	Observed Value	Reference Range Unit
<b><u>Urine Complete</u></b>		
1 -Specific Gravity	1.024	1.000 - 1.035
2 -pH-value	6.6	
3- Color	Clear	
4 -Clarity	Clear	
<b>Bio-Chemical Examination</b>		
5- Leukocytes	Negative	Negative
6- Nitrite	Negative	Negative
7- Protein	Negative	Negative
8- Urine Glucose	Negative	Negative
9- Ketones	Negative	Negative
10-Urobilinogen	Negative	Normal
11 -Bilirubin	Negative	Negative
12 -Blood	Negative	Negative
<b><u>Microscopic Examination</u></b>		
13 -Erythrocytes	NIL	< 4 Cells/hpf
14 -Epithelial Cells	4-5	Cells/hpf
15 -Casts	Absent	Absent
16 -Crystals	Absent	Absent
17- Pus Cells	1-2	< 5 Cells/hpf
18 -Others	Absent	

  
Dr. Rajesh Pathak  
MBBS (Gold Medalist), MD  
(Sree G.S. Medical College), DNB  
Urology (Pathok), 1550, PANDRA, MUM



# Dr-Plus Healthcare Centre

NATHANI HEIGHTS, B-Wing, Shop No. 51, Ground Floor, Opp. Mumbai Central Station (East), Mumbai - 400 008.

NAME : TANMOY GANGULLY      Centre Details : DR-PLUS HEALTH CARE CENTRE  
AGE : 32 Yrs    SEX : MALE      Referred By : SELF  
Collection Date : 12/11/2024.      Report Date : 12/11/2024.

## DEPARTMENT OF HEMATOLOGY

Test Name	Result	Units	Bio-Ref-Range
<b>CBC (Complete Blood Count)</b>			
Haemoglobin (Hb)	13.4	gm/dl	13.0-16.0
RBC Count	4.6	millions/cu.mm	3.5-4.50
HCT/PCV	41.5	%	36-46
MCV	88.1	fL	80-100
Platelet Count	242	$\times 10^3/\mu\text{L}$	150-410
MCH	28.1	pg	27-32
MCHC	32.1	gm/dL	32-35
RDW-	13.4	%	11.5 - 14.5
Total Leukocyte Count,	7.12	$\times 10^3/\mu\text{L}$	4-10
Neutrophils	61	%	38-69
Lymphocytes	29	%	20-40
Monocytes	6.0	%	2-10
Eosinophils	4.0	%	1-6
Basophils	00	%	0-2

1	Erythrocyte Sedimentation Rate: 14	20 mm at end of 1 hour	Method : Westergrens
---	------------------------------------	------------------------	----------------------

  
Dr. Rakulika Pankar  
MBBS (Gold Medalist), MD  
(Seth G. S. Medical College), DNB,  
Diplomopathology, FISO, MRAMS, MRC

Name : TANMOY GANGULLY

Date : 12/11/2024

Referred By: SELF

Age : 32/M

## X- RAY CHEST

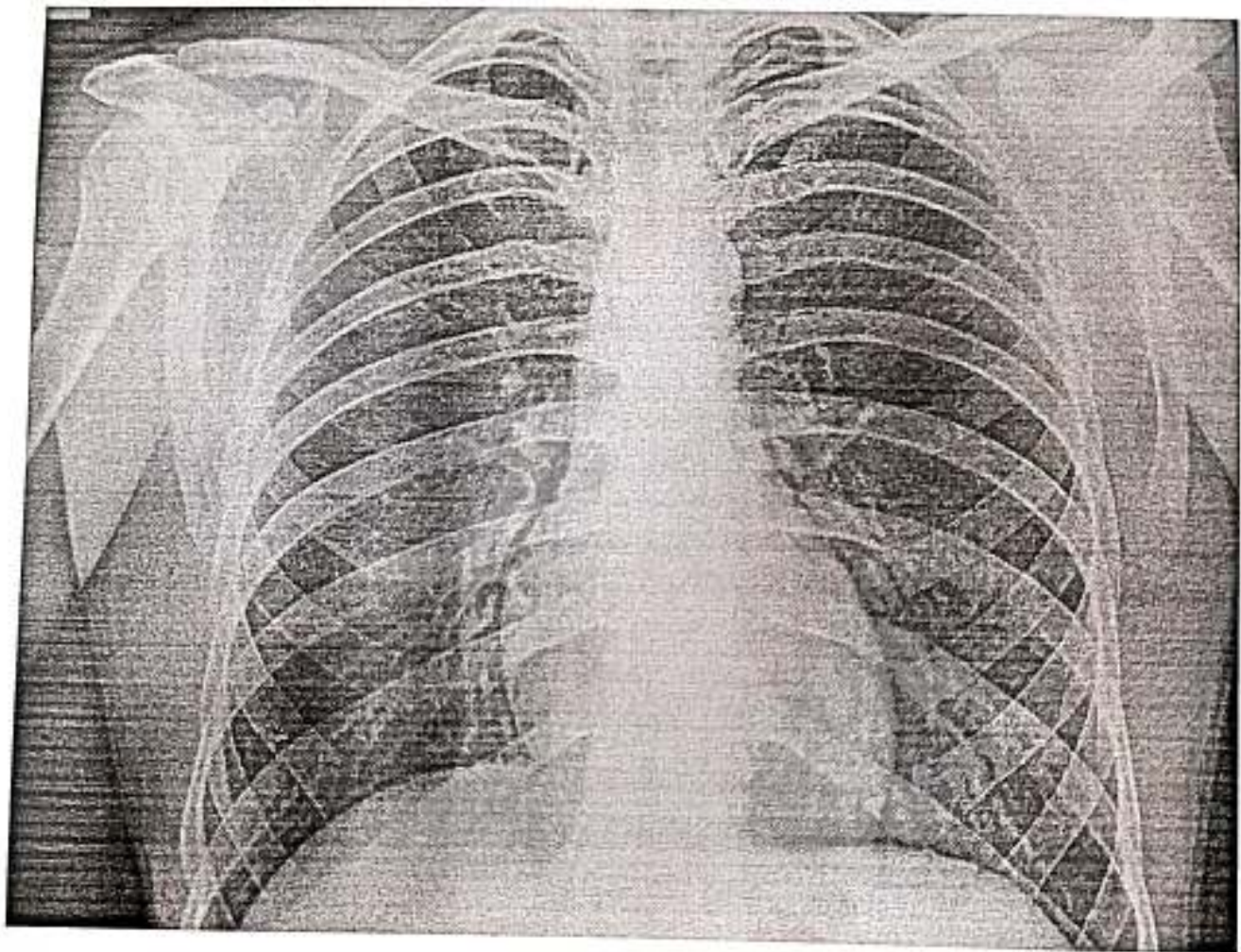





Name : TANMOY GANGULLY

Date : 12/11/2024

Referred By: SELF

Age : 32/M

## X- RAY CHEST

BOTH THE LUNG FIELD ARE CLEAR .

THE HILAR SHADOWS APPEAR NORMAL.

THE COSTO -PHRENIC AND CARDIO PHRENIC ANGLES ARE CLEAR.

THE CARDIAC SHADOWS APPEAR NORMAL.

THE TRACHEAL IS CENTRAL IN POSITION.

THE BONY CAGE APPEARS NORMAL.

BOTH DIAPHRAGMS ARE NORMAL IN POSITION AND CONTOUR.

**IMPRESSION : THE ABOVE EXAMINATION IS WITHIN NORMAL LIMITS.**

  
Radiologist  
DR. R. PARMAR  
M.B.B.S., D.M.R.E



 GPS Map Camera



**Mumbai, Maharashtra, India**

Mumbai Central, Nathani Heights Commercial, b'wing, shop No 57  
Ground Floor, Mumbai Central, Mumbai, Maharashtra 400008, India  
Lat 18.968806° Long 72.81959°  
12/11/24 09:32 AM GMT +05:30