

# DR. NETRAVALKAR'S ASHWINI PATHOLOGY LABORATORY

(For all Investigation in Histopathology, Cytopathology, Haematology, Clinical Pathology, Microbiology & Hormonal Chemistry)

Consultant Pathologist : **Dr. Prasad Netravalkar** MBBS, MD. (Path) BOM.

(HOME COLLECTION FACILITY AVAILABLE)

**Panaji** : 1st, Floor, Rizvi Sadan, Above Saroj Emporium, Near Inox Theatre, Opp. Municipal Market, Panaji.

Ph.: 2229142, 8407912840, 8390242524

E-mail: ashwinilabpanaji@gmail.com, drprasadnetravalkar@gmail.com

**Mapusa** : F8, Ramchandra Chambers, 1st Floor, Mapusa Clinic Road, Mapusa - Bardez, Goa. Ph.: 2252320, 2250709

**Sanquelim** : 1st floor, Shanta Commercial Complex, Sanquelim - Goa. Ph.: 2364524, 9119574524

Pt.No. : 107 170224

Pt.Name : Mr. Francisco Fernando Diniz

Age : 60 Yrs. Sex : M

Ref. By : -

Date : 17-02-2024

Normal Range

## COMPLETE HEMOGRAM

Haemoglobin	: 15.1	g/dl	13.5 - 18 g/dl
W.B.C Count	: 7100	cells/ cu-mm	4000 - 11000 cells/ cu-mm
R.B.C Count	: 4.51	millions / cu-mm	4.5 - 6.5 millions / cu-mm
MCV	: 91.9	fl	80 - 96 fl
MCH	: 33.5	Pg	27 - 33 Pg
MCHC	: 36.5	%	32 - 37 %
PCV	: 41.4	%	40 - 54 %
Platelet Count	: 2.36	lakhs /cu mm	1.5 - 4.5 lakhs /cu mm
E.S.R (Westergren)	: 12	mm/hr	0 - 20 mm/hr

## DIFFERENTIAL COUNT

Stab Cells	: 03	%	1-5 %
Neutrophils	: 55	%	40 - 60 %
Lymphocytes	: 30	%	20 - 45 %
Eosinophils	: 04	%	1 - 6 %
Monocytes	: 08	%	0 - 10 %
Basophils	: 00	%	0 - 1 %
Abnormal Cells	: Nil		

## SMEAR EXAMINATION

RBC Morphology	: Normocytic , Normochromic
W.B.C Morphology	: Within Normal Limits
Platelets on Smear	: Adequate
Parasites	: Absent
Blood Group	: 'B' Rh Positive



Pathologist

**Dr. Prasad Netravalkar**  
MBBS, MD (Bom)  
GMC Reg. No. 1294

*We Care*

*All Diagnostic facilities under one roof in Panaji centre - Lab. ultrasound, X ray, ECG, TMT, ECHO*

# DR. NETRAVALKAR'S ASHWINI PATHOLOGY LABORATORY

(For all Investigation in Histopathology, Cytopathology, Haematology, Clinical Pathology, Microbiology & Hormonal Chemistry)

Consultant Pathologist : **Dr. Prasad Netravalkar** MBBS, MD. (Path) BOM.

(HOME COLLECTION FACILITY AVAILABLE)

**Panaji** : 1st, Floor, Rizvi Sadan, Above Saroj Emporium, Near Inox Theatre, Opp. Municipal Market, Panaji.  
Ph.: 2229142, 8407912840, 8390242524

E-mail: ashwinilabpanaji@gmail.com, drprasadnetravalkar@gmail.com

**Mapusa** : F8, Ramchandra Chambers, 1st Floor, Mapusa Clinic Road, Mapusa - Bardez, Goa. Ph.: 2252320, 2250709

**Sanquelim** : 1st floor, Shanta Commercial Complex, Sanquelim - Goa. Ph.: 2364524, 9119574524

Pt.No. : 107 170224

Pt.Name : Mr. Francisco Fernando Diniz

Age : 60 Yrs. Sex : M

Ref. By : -

Date : 17-02-2024

Normal Range

Fasting Blood Sugar : 112.0 mg/dl

70 - 110 mg/dl

## GLYCOSYLATED HAEMOGLOBIN IN BLOOD ( HPLC METHOD )

HbA1C : 5.30 %

Mean Blood Glucose : 106 mg %

INTERPRETATION:

HbA1c %

NORMAL

Below 6.5 %

GOOD DIABETIC CONTROL

6.5 % - 7.5 %

FAIR CONTROL

7.5 % - 8.0 %

UNSATISFACTORY CONTROL

8.0 % - 10.0 %

POOR CONTROL

Above 10.0 %



*[Signature]*  
Pathologist

**Dr. Prasad Netravalkar**  
MBBS, MD (Bom)  
GMC Reg. No. 1294

*We Care*

*All Diagnostic facilities under one roof in Panaji centre - Lab, ultrasound, X ray, ECG, TMT, ECHO*

# DR. NETRAVALKAR'S ASHWINI PATHOLOGY LABORATORY

(For all Investigation in Histopathology, Cytopathology, Haematology, Clinical Pathology, Microbiology & Hormonal Chemistry)

Consultant Pathologist : **Dr. Prasad Netravalkar** MBBS, MD. (Path) BOM.

(HOME COLLECTION FACILITY AVAILABLE)

**Panaji** : 1st, Floor, Rizvi Sadan, Above Saroj Emporium, Near Inox Theatre, Opp. Municipal Market, Panaji.  
Ph.: 2229142, 8407912840, 8390242524

E-mail: ashwinilabpanaji@gmail.com, drprasadnetravalkar@gmail.com

**Mapusa** : F8, Ramchandra Chambers, 1st Floor, Mapusa Clinic Road, Mapusa - Bardez, Goa. Ph.: 2252320, 2250709

**Sanquelim** : 1st floor, Shanta Commercial Complex, Sanquelim - Goa. Ph.: 2364524, 9119574524

Pt.No. : 107 170224

Pt.Name : Mr. Francisco Fernando Diniz

Age : 60 Yrs. Sex : M

Ref. By : -

Date : 17-02-2024

Normal Range

## LIPID PROFILE

Total Cholesterol	: 152.0 mg/dl	130 - 220 mg/dl
S. Triglycerides	: 106.0 mg/dl	35 - 170 mg/dl
HDL Cholesterol	: 40.0 mg/dl	> 35 mg/dl
LDL Cholesterol	: 91 mg/dl	< 130 mg/dl
VLDL Cholesterol	: 21 mg/dl	Upto 35 mg/dl
TC/HDLC Ratio	: 3.8	< 4.5
LDLC/HDLC Ratio	: 2.3	2.5 - 3.5



Pathologist

**Dr. Prasad Netravalkar**  
MBBS, MD (Bom)  
GMC Reg. No. 1294

*We Care*

*All Diagnostic facilities under one roof in Panaji centre - Lab, ultrasound, X ray, ECG, TMT, ECHO*

# DR. NETRAVALKAR'S ASHWINI PATHOLOGY LABORATORY

(For all Investigation in Histopathology, Cytopathology, Haematology, Clinical Pathology, Microbiology & Hormonal Chemistry)

Consultant Pathologist : **Dr. Prasad Netravalkar** MBBS, MD. (Path) BOM.

(HOME COLLECTION FACILITY AVAILABLE)

**Panaji** : 1st, Floor, Rizvi Sadan, Above Saroj Emporium, Near Inox Theatre, Opp. Municipal Market, Panaji.  
Ph.: 2229142, 8407912840, 8390242524

E-mail: ashwinilabpanaji@gmail.com, drprasadnetravalkar@gmail.com

**Mapusa** : F8, Ramchandra Chambers, 1st Floor, Mapusa Clinic Road, Mapusa - Bardez, Goa. Ph.: 2252320, 2250709

**Sanquelim** : 1st floor, Shanta Commercial Complex, Sanquelim - Goa. Ph.: 2364524, 9119574524

Pt.No. : 107 170224

Pt.Name : Mr. Francisco Fernando Diniz

Age : 60 Yrs. Sex : M

Ref. By : -

Date : 17-02-2024

Normal Range

## LIVER FUNCTION TEST

S. Bilirubin (Total)	: 1.13	mg/dl	0 - 1 mg/dl
S. Bilirubin (Direct)	: 0.46	mg/dl	0 - 0.25 mg/dl
S. Bilirubin (Indirect)	: 0.67	mg/dl	0 - 0.75 mg/dl
S.G.O.T	: 26.0	U/L	0 - 42 U/L
S.G.P.T	: 54.0	U/L	0 - 42 U/L
S. Alkaline Phosphatase	: 59.0	IU/L	15 - 112 IU/L
GGTP	: 26.0	U/L	11-43 U/L
Total Proteins	: 6.74	g/dl	6.0 - 10.0 g/dl
S. Albumin	: 3.89	gm%	3.2 - 5.5 gm%
S. Globulin	: 2.8	g/dl	2.3 - 3.5 g/dl
A/G Ratio	: 1.4 : 1		

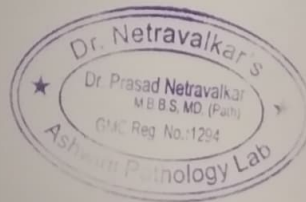

*[Signature]*  
Pathologist

**Dr. Prasad Netravalkar**  
MBBS, MD (Bom)  
GMC Reg. No. 1294

*We Care*

*All Diagnostic facilities under one roof in Panaji centre - Lab. ultrasound, X ray, ECG, TMT, ECHO*



# DR. NETRAVALKAR'S ASHWINI PATHOLOGY LABORATORY

(For all Investigation in Histopathology, Cytopathology, Haematology, Clinical Pathology, Microbiology & Hormonal Chemistry)

Consultant Pathologist : **Dr. Prasad Netravalkar** MBBS, MD. (Path) BOM.

(HOME COLLECTION FACILITY AVAILABLE)

Panaji : 1st, Floor, Rizvi Sadan, Above Saroj Emporium, Near Inox Theatre, Opp. Municipal Market, Panaji.  
Ph.: 2229142, 8407912840, 8390242524

E-mail: ashwinilabpanaji@gmail.com, drprasadnetravalkar@gmail.com

Mapusa : F8, Ramchandra Chambers, 1st Floor, Mapusa Clinic Road, Mapusa - Bardez, Goa. Ph.: 2252320, 2250709

Sanquelim : 1st floor, Shanta Commercial Complex, Sanquelim - Goa. Ph.: 2364524, 9119574524

Pt.No. : 107 170224

Pt.Name : Mr. Francisco Fernando Diniz

Age : 60 Yrs. Sex : M

Ref. By : -

Date : 17-02-2024

Normal Range

## KIDNEY FUNCTION TESTS

Blood Urea	: 30.0 mg/dl	15 - 40 mg/dl
S. Creatinine	: 1.02 mg/dl	0.7 - 1.4 mg/dl
S. Uric Acid.	: 5.50 mg/dl	2.5-7.5 mg/dl
S. Sodium	: 140.6 mEq/L	135 - 155 mEq/L
S. Potassium	: 4.01 mEq/L	3.5 - 5.5 mEq/L
S. Chlorides	: 100.8 mEq/L	99 - 108 mEq/L



Pathologist

**Dr. Prasad Netravalkar**  
MBBS, MD (Bom)  
GMC Reg. No. 1294

*We Care*

*All Diagnostic facilities under one roof in Panaji centre - Lab. ultrasound, X ray, ECG, TMT, ECHO*

# DR. NETRAVALKAR'S ASHWINI PATHOLOGY LABORATORY

(For all Investigation in Histopathology, Cytopathology, Haematology, Clinical Pathology, Microbiology & Hormonal Chemistry)

Consultant Pathologist : **Dr. Prasad Netravalkar** MBBS, MD. (Path) BOM.

(HOME COLLECTION FACILITY AVAILABLE)

**Panaji** : 1st, Floor, Rizvi Sadan, Above Saroj Emporium, Near Inox Theatre, Opp. Municipal Market, Panaji.  
Ph.: 2229142, 8407912840, 8390242524

E-mail: ashwinilabpanaji@gmail.com, drprasadnetravalkar@gmail.com

**Mapusa** : F8, Ramchandra Chambers, 1st Floor, Mapusa Clinic Road, Mapusa - Bardez, Goa. Ph.: 2252320, 2250709

**Sanquelim** : 1st floor, Shanta Commercial Complex, Sanquelim - Goa. Ph.: 2364524, 9119574524

Pt.No. : 107 170224

Pt.Name : Mr. Francisco Fernando Diniz

Age : 60 Yrs. Sex : M

Ref. By : -

Date : 17-02-2024

## EXAMINATION OF URINE

### PHYSICAL EXAMINATION

Quantity : 20 ml  
Colour : Pale Yellow  
Appearance : Slightly Hazy  
pH : 6.5  
Specific Gravity : 1.010

### CHEMICAL EXAMINATION

Proteins : Absent  
Glucose : Absent  
Ketone Bodies : Absent  
Bile Salts : Absent  
Bile Pigments : Absent  
Occult Blood : Negative  
Urobilinogen : Normal

### MICROSCOPIC EXAMINATION [As per hpf]

Epithelial Cells : 3 - 4 /hpf  
Pus Cells : 2 - 3 /hpf  
Red Blood Cells : Absent  
Casts : Absent  
Crystals : Absent



*[Signature]*  
Pathologist


**Dr. Prasad Netravalkar**  
MBBS, MD (Bom)  
GMC Reg. No. 1294

*We Care*

*All Diagnostic facilities under one roof in Panaji centre - Lab. ultrasound, X ray, ECG, TMT, ECHO*

MER- MEDICAL EXAMINATION REPORT

Date of Examination	17/2/24	
NAME	Francisco Fernando Diniz	
AGE	60	Gender m
HEIGHT(cm)	170	WEIGHT (kg) 81kg
B.P.	132/88 mg.Hg	
ECG	Normal	
X Ray	normal	
Vision Checkup	Color Vision : normal	
	Far Vision Ratio : 6/6	
	Near Vision Ratio : 6/6	
Present Ailments	-NO-	
Details of Past ailments (If Any)	-NO-	
Comments / Advice : She /He is Physically Fit	He is Physically Fit	

  
Signature with Stamp of Medical Exam



# CERTIFICATE OF MEDICAL FITNESS

This is to certify that I have conducted the clinical examination

of Francisco Fernando Ruiz on 17/2/24

After reviewing the medical history and on clinical examination it has been found that he/she is

<ul style="list-style-type: none"><li>• Medically Fit</li></ul>	Tick
<ul style="list-style-type: none"><li>• Fit with restrictions/recommendations</li></ul> <p>Though following restrictions have been revealed, in my opinion, these are not impediments to the job.</p> <p>1.....</p> <p>2.....</p> <p>3.....</p> <p>However the employee should follow the advice/medication that has been communicated to him/her.</p> <p>Review after _____</p>	<input checked="" type="checkbox"/>
<ul style="list-style-type: none"><li>• Currently Unfit.</li></ul> <p>Review after _____ recommended</p>	<input type="checkbox"/>
<ul style="list-style-type: none"><li>• Unfit</li></ul>	<input type="checkbox"/>

Dr. \_\_\_\_\_  
Medical Officer  
The Apollo Clinic, (Location)

*This certificate is not meant for medico-legal purposes*

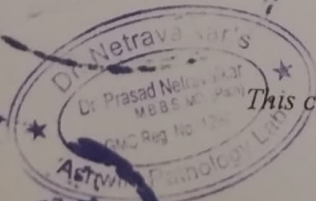



भारत सरकार  
GOVERNMENT OF INDIA




Download Date: 09/04/2021



Issue Date: 08/12/2020

Francisco Fernando De Lemos Diniz  
Francisco Fernando De Lemos Diniz  
जन्म तिथि/DOB: 05/09/1963  
पुरुष/ MALE

**4746 5791 1509**

VID : 9121 4177 1140 6985


मेरा आधार, मेरी पहचान

भारत सरकार  
GOVERNMENT OF INDIA




**पता:**  
S/O: Joaquim Santana Diniz, H No 841/4,  
Near Sangath, Opp Monte Verde, Porvorim,  
Bardez, North Goa,  
Goa - 403521

**Address:**  
S/O: Joaquim Santana Diniz, H No 841/4,  
Near Sangath, Opp Monte Verde, Porvorim,  
Bardez, North Goa,  
Goa - 403521



**4746 5791 1509**

VID : 9121 4177 1140 6985

1947 | help@uidai.gov.in | www.uidai.gov.in

Dr. Netravalkar's  
Dr. Prasad Netravalkar  
M.B.B.S. (P.W.)  
GMC Reg. No. 1244  
Ashwini Patil's Lab



GPS Map Camera



**Panaji, Goa, India**  
**B 165, New Municipal Market, Panaji, Goa 403001, India**  
**Lat 15.498492°**  
**Long 73.822399°**  
**17/02/24 08:59 AM GMT +05:30**

# Dr. Netravalkar's Imaging Centre

**Dr. Ashadevi Netravalkar**

MBBS., MD, AFIH

Consultant Radiologist & Sonologist

Name : Francisco Diniz  
Age : 60 M/F M Date : 17.02.24  
Investigation : EKG  
Ref. by Dr. : \_\_\_\_\_

201,202,203, Rizvi Sadan, 2nd Floor, Near Municipal Market,  
Next to Vaidya Hospital, Panaji - Goa.

Tel.: 0832 2238122 | Email : drashanetravalkar@gmail.com

Timing : 8.00 am to 1.00 pm | 4.00 pm to 7.00 pm

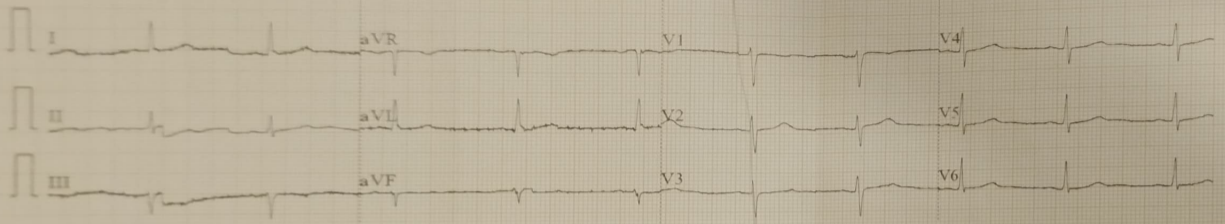

0.5-100Hz 25mm/s 10mm/mV ♥252 V1.0 SEMIP V1.7

ID: 4174

● male mmHg  
 60Years  
 cm kg

HR	61	bpm
P	102	ms
PR	148	ms
QRS	72	ms
QT/QTc	419/423	ms
QRST	24-159	ms
RV5SV1	0.818/0.829	mV

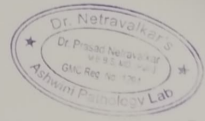

*Handwritten signature and notes in blue ink.*

DR. SIGN.



201,202,203, Rizvi Sadan, 2nd Floor, Near Municipal Market, Next to Vaidya Hospital, Panaji - Goa.  
Tel.: 0832 2238122 | Email : drashanetravalkar@gmail.com

NAME: MR. FRANCISCO DINIZ  
AGE: 60/YRS  
REF BY: DR.SELF

DATE: 17/02/2024  
SEX: M

**ULTRASONOGRAPHY OF ABDOMEN AND PELVIS**

**LIVER** – It shows increased echotexture and normal size. No focal lesions are seen.

Intrahepatic biliary and portal radicals appear normal. Length of liver is 12.2cm.PV -9mm.

**PANCREAS**— It shows normal echotexture and size. No focal lesions are seen.

**GALL BLADDER**---It is moderately distended. No calculus is seen. Pericholecystic space is normal.CBD is normal.

**SPLEEN**----- It shows normal echotexture and size. Length of spleen is 8.3cm.

**BOTH KIDNEYS** Both kidneys show normal echotexture and size. Perirenal space is normal. Corticomedullary differentiation is seen well .No calculus or hydronephrosis is seen in both kidney.

Right kidney--measures 9.7cm x5.3cms .

Left kidney—measures 10.2cm x 5.3cms ..

**Urinary Bladder** is moderately distended . No calculus or mass is seen .Perivesical space is normal.PVR-22ml.


**Prostate** measures 4.6cms x4cmsx 2.6cms Weight is 26gms.

No calcification or mass is seen.

No free fluid is seen in pelvis.

**Impression** : FATTY LIVER-GRADE 1-2.  
MILD PROSTATOMEGALY.

With regards,



DR.ASHADEVI NETRAVALKAR,MD  
RADIOLOGIST

DR. ASHADEVI NETRAVALKAR  
MBBS, MD, AFIH  
Consultant Radiologist  
2nd Floor, Rizvi Sadan Panaji  
Tel: 0832-2238122 / 9822125224

201,202,203, Rizvi Sadan, 2nd Floor, Near Municipal Market, Next to Vaidya Hospital, Panaji - Goa.  
Tel.: 0832 2238122 | Email : drashanetravalkar@gmail.com

NAME: MR.FRANCISCO DINIZ  
AGE: 60/YRS  
REF BY: DR.SELF

DATE: 17/02/2024  
SEX: M

X-RAY CHEST--- PA VIEW

Lung fields are clear.

Both costophrenic angles are clear.


Cardiac size is normal

Both domes of diaphragm are normal.

Rib cage is normal.

**IMPRESSION :** Normal study

With regards,



RADIOLOGIST  
DR.ASHADEVI NETRAVALKAR,MD  
DR. ASHADEVI NETRAVALKAR  
MBBS, MD, AFIH  
Consultant Radiologist  
2nd Floor, Rizvi Sadan Panaji  
0832 2238122 / 0832 425224