



बैंक ऑफ बड़ोदा
Bank of Baroda



ROBHAVO152



नाम

Name **MR. AYUSH GUPTA**

कर्मचारी कूट क्र.

EC.NO. **176717**

[Handwritten signature]

जारीकर्ता प्राधिकारी
Issuing Authority



[Handwritten signature]

[Handwritten signature]

होल्डर के हस्ताक्षर
Signature of Holder

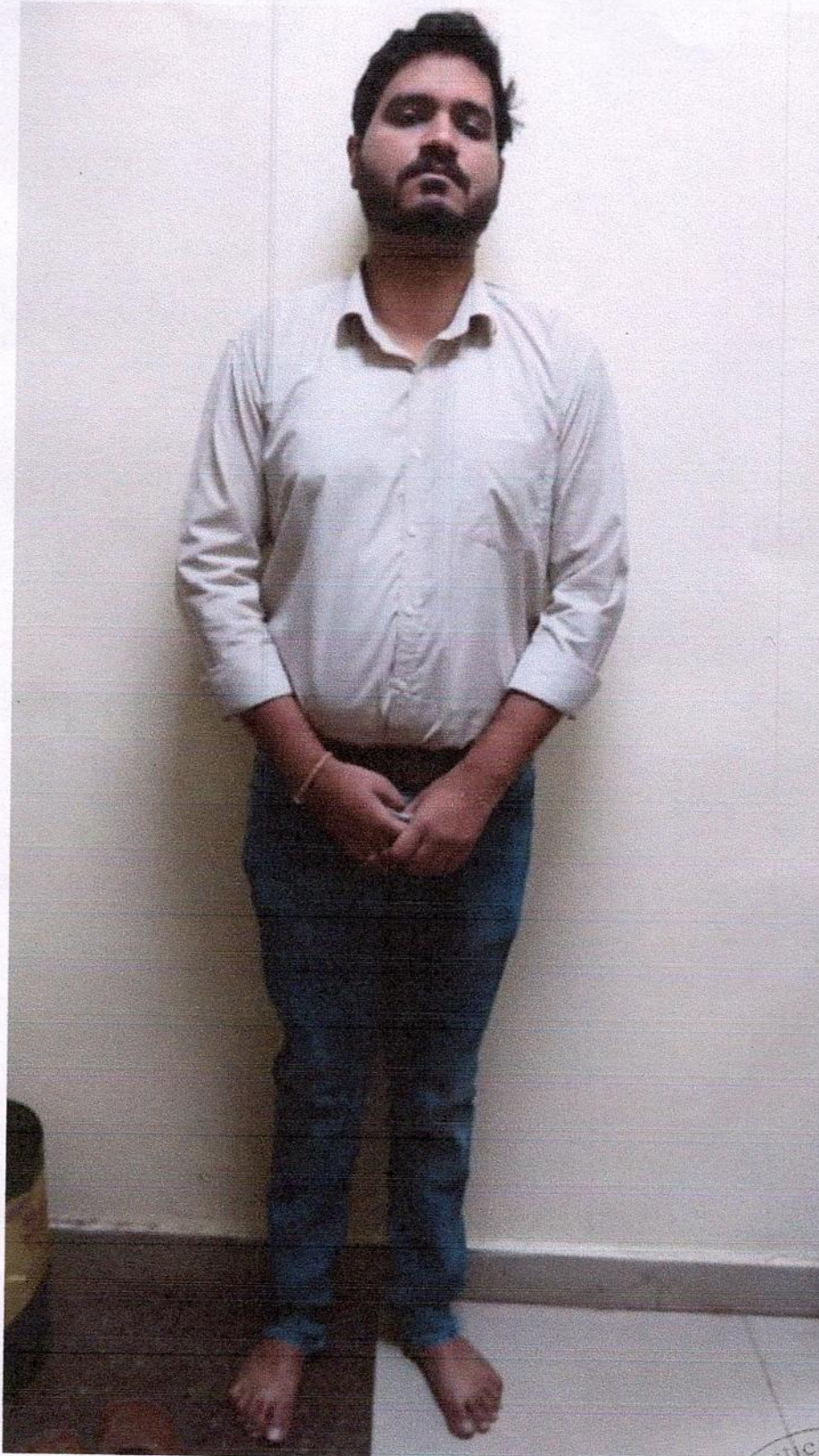



Age / Gender: 26/Male
 Patient ID: CDCA0225742122
 Patient Name: Mr. AYUSH GUPTA

Date and Time: 23rd Nov 21 9:53 AM

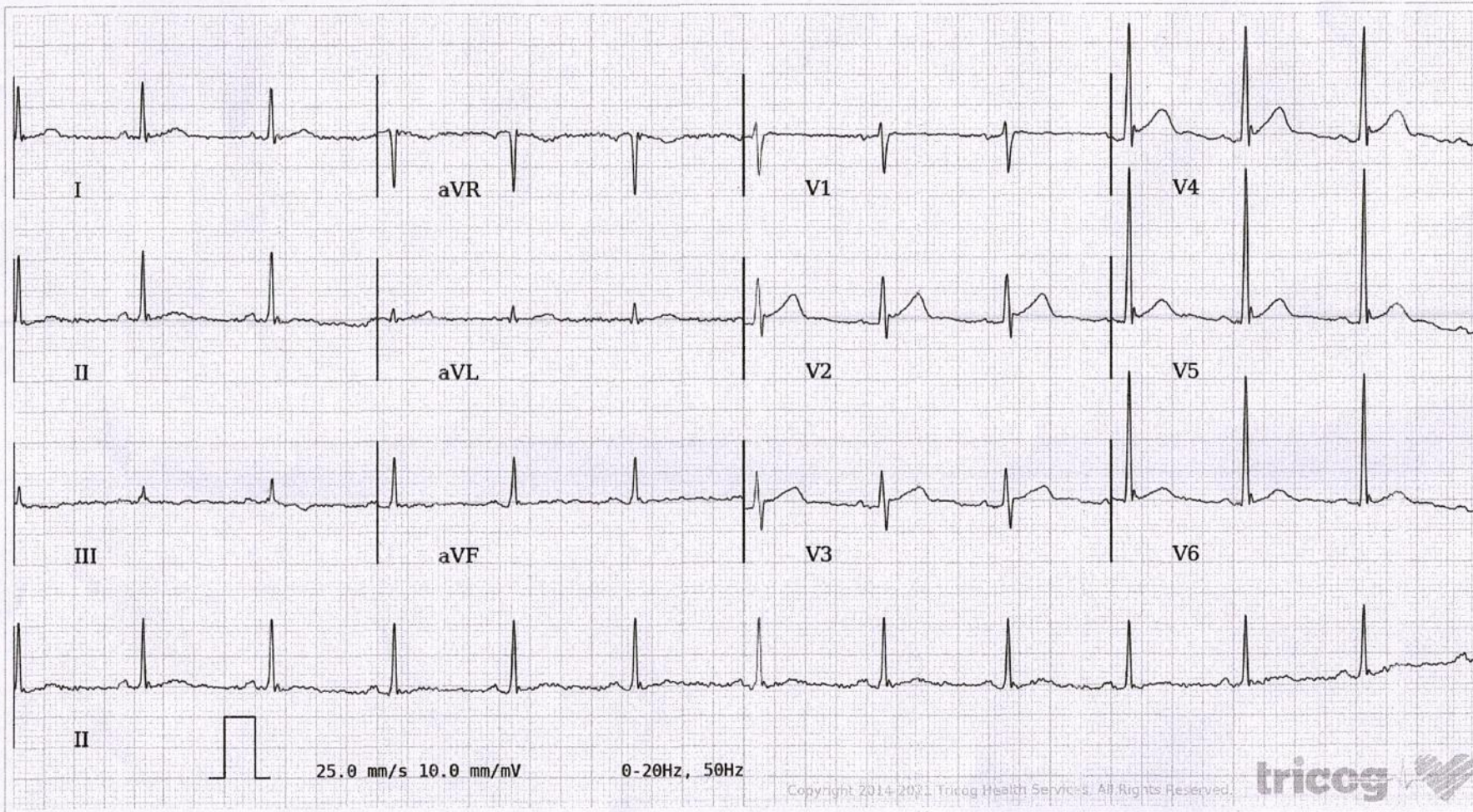

AR: 75 bpm VR: 75 bpm QRSD: 84 ms QT: 366 ms QTc: 408 ms PRI: 142 ms P-R-T: 62° 52° 17°

ECG Within Normal Limits: Sinus Rhythm, Normal Axis, with Sinus Arrhythmia, Early Repolarization Pattern. This is a normal variant for Healthy Individuals. Please correlate clinically.

AUTHORIZED BY

Dr. Charit
 MD, DM: Cardiology

REPORTED BY

Dr. Vishwanath. A