

DR. NETRAVALKAR'S ASHWINI PATHOLOGY LABORATORY

(For all Investigation in Histopathology, Cytopathology, Haematology, Clinical Pathology, Microbiology & Hormonal Chemistry)

Consultant Pathologist : **Dr. Prasad Netravalkar** MBBS, MD. (Path) BOM.

(HOME COLLECTION FACILITY AVAILABLE)

Panaji : 1st, Floor, Rizvi Sadan, Above Saroj Emporium, Near Inox Theatre, Opp. Municipal Market, Panaji.

Ph.: 2229142, 8407912840, 8390242524

E-mail: ashwinilabpanaji@gmail.com, drprasadnetravalkar@gmail.com

Mapusa : F8, Ramchandra Chambers, 1st Floor, Mapusa Clinic Road, Mapusa - Bardez, Goa. Ph.: 2252320, 2250709

Sanquelim : 1st floor, Shanta Commercial Complex, Sanquelim - Goa. Ph.: 2364524, 9119574524

Pt.No. : 52 301223

Pt.Name : Mr. Himanshu Rusia

Age : 39 Yrs. Sex : M

Ref. By : -

Date : 30-12-2023

Normal Range

COMPLETE HEMOGRAM

Haemoglobin	: 15.2	g/dl	13.5 - 18 g/dl
W.B.C Count	: 13400	cells/ cu-mm	4000 - 11000 cells/ cu-mm
R.B.C Count	: 5.07	millions / cu-mm	4.5 - 6.5 millions / cu-mm
MCV	: 75.5	fl	80 - 96 fl
MCH	: 29.9	Pg	27 - 33 Pg
MCHC	: 39.6	%	32 - 37 %
PCV	: 38.3	%	40 - 54 %
Platelet Count	: 2.67	lakhs /cu mm	1.5 - 4.5 lakhs /cu mm
E.S.R (Westergren)	: 17	mm/hr	0 - 20 mm/hr

DIFFERENTIAL COUNT

Stab Cells	: 02	%	1-5 %
Neutrophils	: 56	%	40 - 60 %
Lymphocytes	: 32	%	20 - 45 %
Eosinophils	: 03	%	1 - 6 %
Monocytes	: 07	%	0 - 10 %
Basophils	: 00	%	0 - 1 %
Abnormal Cells	: Nil		

SMEAR EXAMINATION

RBC Morphology	: Normocytic , Normochromic
W.B.C Morphology	: Within Normal Limits
Platelets on Smear	: Adequate
Parasites	: Absent
Blood Group	: 'O' Rh Positive



Pathologist

Dr. Prasad Netravalkar
MBBS, MD (Bom)
GMC Reg. No. 1294

We Care

All Diagnostic facilities under one roof in Panaji centre - Lab. ultrasound, X ray, ECG, TMT, ECHO

DR. NETRAVALKAR'S ASHWINI PATHOLOGY LABORATORY

(For all Investigation in Histopathology, Cytopathology, Haematology, Clinical Pathology, Microbiology & Hormonal Chemistry)

Consultant Pathologist : **Dr. Prasad Netravalkar** MBBS, MD. (Path) BOM.

(HOME COLLECTION FACILITY AVAILABLE)

Panaji : 1st, Floor, Rizvi Sadan, Above Saroj Emporium, Near Inox Theatre, Opp. Municipal Market, Panaji.
Ph.: 2229142, 8407912840, 8390242524

E-mail: ashwinilabpanaji@gmail.com, drprasadnetravalkar@gmail.com

Mapusa : F8, Ramchandra Chambers, 1st Floor, Mapusa Clinic Road, Mapusa - Bardez, Goa. Ph.: 2252320, 2250709

Sanquelim : 1st floor, Shanta Commercial Complex, Sanquelim - Goa. Ph.: 2364524, 9119574524

Pt.No. : 52 301223

Pt.Name : Mr. Himanshu Rusia

Age : 39 Yrs. Sex : M

Ref. By : -

Date : 30-12-2023

Normal Range

Fasting Blood Sugar : 141.0 mg/dl

70 - 110 mg/dl

GLYCOSYLATED HAEMOGLOBIN IN BLOOD (HPLC METHOD)

HbA1C : 8.40 %

Mean Blood Glucose : 193 mg %

INTERPRETATION:

HbA1c %

NORMAL

Below 6.5 %

GOOD DIABETIC CONTROL

6.5 % - 7.5 %

FAIR CONTROL


7.5 % - 8.0 %

UNSATISFACTORY CONTROL

8.0 % - 10.0 %

POOR CONTROL

Above 10.0 %


Pathologist



Dr. Prasad Netravalkar
MBBS, MD (Bom)
GMC Reg. No. 1294

We Care

All Diagnostic facilities under one roof in Panaji centre - Lab, ultrasound, X ray, ECG, TMT, ECHO

DR. NETRAVALKAR'S ASHWINI PATHOLOGY LABORATORY

(For all investigation in Histopathology, Cytopathology, Haematology, Clinical Pathology, Microbiology & Hormonal Chemistry)

Consultant Pathologist : **Dr. Prasad Netravalkar** MBBS, MD. (Path) BOM.

(HOME COLLECTION FACILITY AVAILABLE)

Panaji : 1st, Floor, Rizvi Sadan, Above Saroj Emporium, Near Inox Theatre, Opp. Municipal Market, Panaji.
Ph.: 2229142, 8407912840, 8390242524

E-mail: ashwinilabpanaji@gmail.com, drprasadnetravalkar@gmail.com

Mapusa : F8, Ramchandra Chambers, 1st Floor, Mapusa Clinic Road, Mapusa - Bardez, Goa. Ph.: 2252320, 2250709

Sanquelim : 1st floor, Shanta Commercial Complex, Sanquelim - Goa. Ph.: 2364524, 9119574524

Pt.No. : 52 301223

Pt.Name : Mr. Himanshu Rusia

Age : 39 Yrs. Sex : M

Ref. By : -

Date : 30-12-2023

Normal Range

LIPID PROFILE

Total Cholesterol	: 153.0 mg/dl	130 - 220 mg/dl
S. Triglycerides	: 109.0 mg/dl	35 - 170 mg/dl
HDL Cholesterol	: 36.0 mg/dl	> 35 mg/dl
LDL Cholesterol	: 95 mg/dl	< 130 mg/dl
VLDL Cholesterol	: 22 mg/dl	Upto 35 mg/dl
TC/HDLC Ratio	: 4.2	< 4.5
LDLC/HDLC Ratio	: 2.6	2.5 - 3.5

Pathologist



Dr. Prasad Netravalkar
MBBS, MD (Bom)
GMC Reg. No. 1294

We Care

All Diagnostic facilities under one roof in Panaji centre - Lab, ultrasound, X ray, ECG, TMT, ECHO

DR. NETRAVALKAR'S ASHWINI PATHOLOGY LABORATORY

(For all investigation in Histopathology, Cytopathology, Haematology, Clinical Pathology, Microbiology & Hormonal Chemistry)

Consultant Pathologist : **Dr. Prasad Netravalkar** MBBS, MD. (Path) BOM.

(HOME COLLECTION FACILITY AVAILABLE)

Panaji : 1st, Floor, Rizvi Sadan, Above Saroj Emporium, Near Inox Theatre, Opp. Municipal Market, Panaji.
Ph.: 2229142, 8407912840, 8390242524

E-mail: ashwinilabpanaji@gmail.com, drprasadnetravalkar@gmail.com

Mapusa : F8, Ramchandra Chambers, 1st Floor, Mapusa Clinic Road, Mapusa - Bardez, Goa. Ph.: 2252320, 2250709

Sanquelim : 1st floor, Shanta Commercial Complex, Sanquelim - Goa. Ph.: 2364524, 9119574524

Pt.No. : 52 301223

Pt.Name : Mr. Himanshu Rusia

Age : 39 Yrs. Sex : M

Ref. By : -

Date : 30-12-2023

Normal Range

LIVER FUNCTION TEST

S. Bilirubin (Total)	: 0.47	mg/dl	0 - 1 mg/dl
S. Bilirubin (Direct)	: 0.20	mg/dl	0 - 0.25 mg/dl
S. Bilirubin (Indirect)	: 0.27	mg/dl	0 - 0.75 mg/dl
S.G.O.T	: 18.0	U/L	0 - 42 U/L
S.G.P.T	: 21.0	U/L	0 - 42 U/L
S. Alkaline Phosphatase	: 116.0	IU/L	15 - 112 IU/L
GGTP	: 23.0	U/L	11-43 U/L
Total Proteins	: 6.81	g/dl	6.0 - 10.0 g/dl
S. Albumin	: 3.72	gm%	3.2 - 5.5 gm%
S. Globulin	: 3.1	g/dl	2.3 - 3.5 g/dl
A/G Ratio	: 1.2 : 1		



Pathologist

Dr. Prasad Netravalkar
MBBS, MD (Bom)
GMC Reg. No. 1294

We Care

All Diagnostic facilities under one roof in Panaji centre - Lab, ultrasound, X ray, ECG, TMT, ECHO

DR. NETRAVALKAR'S ASHWINI PATHOLOGY LABORATORY

(For all Investigation in Histopathology, Cytopathology, Haematology, Clinical Pathology, Microbiology & Hormonal Chemistry)
Consultant Pathologist : **Dr. Prasad Netravalkar** MBBS, MD, (Path) BOM.

(HOME COLLECTION FACILITY AVAILABLE)

Panaji : 1st, Floor, Rizvi Sadan, Above Saroj Emporium, Near Inox Theatre, Opp. Municipal Market, Panaji.
Panaji : 2229142, 8407912840, 8390242524

E-mail: ashwinilabpanaji@gmail.com, drprasadnetravalkar@gmail.com

Mapusa : F8, Ramchandra Chambers, 1st Floor, Mapusa Clinic Road, Mapusa - Bardez, Goa. Ph.: 2252320, 2250709
Saquelim : 1st floor, Shanta Commercial Complex, Saquelim - Goa. Ph.: 2364524, 9119574524

Pt.No. : 52 301223

Pt.Name : Mr. Himanshu Rusia

Age : 39 Yrs. Sex : M

Ref. By : -


Date : 30-12-2023

Normal Range

KIDNEY FUNCTION TESTS

Blood Urea	: 18.0	mg/dl	15 - 40	mg/dl
S. Creatinine	: 0.81	mg/dl	0.7 - 1.4	mg/dl
S. Uric Acid.	: 5.70	mg/dl	2.5-7.5	mg/dl
S. Sodium	: 139.6	mEq/L	135 - 155	mEq/L
S. Potassium	: 3.50	mEq/L	3.5 - 5.5	mEq/L
S. Chlorides	: 99.3	mEq/L	99 - 108	mEq/L

Pathologist



Dr. Prasad Netravalkar
MBBS, MD (Bom)
GMC Reg. No. 1294

The Care

All Diagnostic facilities under one roof in Panaji centre - Lab, ultrasound, X ray, ECG, TMT, ECHO

DR. NETRAVALKAR'S ASHWINI PATHOLOGY LABORATORY

(For all investigation in Histopathology, Cytopathology, Haematology, Clinical Pathology, Microbiology & Hormonal Chemistry)

Consultant Pathologist : **Dr. Prasad Netravalkar** MBBS, MD (Path) BOM

(HOME COLLECTION FACILITY AVAILABLE)

Panel : 1st, Floor, Rizvi Sadan, Above Saroj Emporium, Near Inox Theatre, Opp. Municipal Market, Panaji.

Ph: 2229142, 8407912840, 8390242524

E-mail: ashwinipathology@gmail.com, drprasadnetravalkar@gmail.com

Mapusa : FR, Ramchandra Chambers, 1st Floor, Mapusa Clinic Road, Mapusa - Bardez, Goa. Ph.: 2252320, 2250709

Sangnelim : 1st floor, Shanta Commercial Complex, Sangnelim - Goa. Ph.: 2364524, 9119574524

Pl.No. : 52 301223

Pl.Name : Mr. Himanshu Rusia

Age : 39 Yrs. Sex : M

Ref. By : -

Date : 30-12-2023

EXAMINATION OF URINE

PHYSICAL EXAMINATION

Quantity : 20 ml
Colour : Pale Yellow
Appearance : Slightly Hazy
pH : 6.5
Specific Gravity : 1.010


CHEMICAL EXAMINATION

Proteins : Present (+)
Glucose : Absent
Ketone Bodies : Absent
Bile Salts : Absent
Bile Pigments : Absent
Occult Blood : Present (+)
Urobilinogen : Normal

MICROSCOPIC EXAMINATION [as per hpf]

Epithelial Cells : 4 - 5 /hpf
Pus Cells : 3 - 4 /hpf
Red Blood Cells : Absent
Casts : Absent
Crystals : Absent

Pathologist



Dr. Prasad Netravalkar
MBBS, MD (Bom)
GMC Reg. No. 1294

Wile Care

All Diagnostic facilities under one roof in Panaji centre - Lab. ultrasound, X ray, ECG, TMT, EEG

DR. NETRAVALKAR'S ASHWINI PATHOLOGY LABORATORY

(For all investigation in Histopathology, Cytopathology, Haematology, Clinical Pathology, Microbiology & Hormonal Chemistry)

Consultant Pathologist : **Dr. Prasad Netravalkar** MBBS, MD (Path) BOM

(HOME COLLECTION FACILITY AVAILABLE)

Panel 1 : 1st Floor, Rizvi Sadan, Above Saroj Emporium, Near Inox Theatre, Opp. Municipal Market, Panaji.

Ph: 2229142, 8407912840, 8390242524

E-mail: ashwinilabpanaji@gmail.com, drprasadnetravalkar@gmail.com

Mapusa : F8, Ramchandra Chambers, 1st Floor, Mapusa Clinic Road, Mapusa - Bardéz, Goa. Ph: 2252320, 2250709

Sanquelim : 1st floor, Shanta Commercial Complex, Sanquelim - Goa. Ph: 2364524, 9119574524

Sanquelim : 1st floor, Shanta Commercial Complex, Sanquelim - Goa. Ph: 2364524, 9119574524

Referral : SELF

Patient Name : MR HIMANSHU RUSIA

Reporting Time : Dec 30, 2023, 01:57 p.m.

Age / Gender : 39 / Male

Sample ID :



233640007

Patient ID : 29733

Source : DIRECT

Test Description

Test Description	Value(s)	Reference Range	Unit
------------------	----------	-----------------	------

Thyroid Profile

T3 (Total)

T3 (Total)	2.73	1.30 - 3.10	nmol/l
Method : Serum ECL			
T4 (Total)*	161.0	66.0 - 181.0	nmol/l
Method : Serum ECL			
TSH(Ultraseensitive)*	2.38	0.270 - 4.20	uIU/ml
Method : Serum ECL			

Method : Serum ECL

Method : Serum ECL

Method : Serum ECL

Method : Serum ECL

END OF REPORT

Pathologist

Dr. Netra alkar's

Dr. Prasad Netravalkar

MBBS, MD (Bom)

ASHWINI Pathology & Diagnostics
GMC Reg. No. 1294

We Care

पुणेचा बँक
Pune Bank

Union Bank



नाम: हिमांशु कार्जने

Name : HIMANSHU RUSIA

पदनाम / Designation: सहायक/Manager

कार्यवाही क्र./Employee No. 709518

जन्म तिथि/ Birth Date: 10/07/1984

रक्त ग्रुप/ Blood Group: O+

प्रमुख/Signatures

जारी करणारे का रक्षार - शहीद नारायण गौडा

Place of Issue - REGIONAL OFFICE - GUDA

जारी करणारी तारीख / Date of Issue - 01/05/2023

जारीकरण अधिकारी / Issuing Authority

Dr. Netra alkar's
Pathology Lab
GMC Reg. No. 1-34
Kasturba Pathology Lab

MER-MEDICAL EXAMINATION REPORT

Date of Examination	30/12/23	
NAME	Himanshu Kumar	
AGE	39	Gender male
HEIGHT(cm)	172	WEIGHT (kg) 102
B.P.	158 / 102	
ECG	Normal	
XRay	Normal Study	
Vision Checkup	Color Vision : <u>all normal</u>	
	Far Vision Ratio : <u>6/6</u>	
	Near Vision Ratio : <u>6/6</u>	
Present Ailments	-NB-	
Details of Past ailments (If Any)	-NA-	
Comments / Advice : She /He is Physically Fit	He is Physically Fit	

[Handwritten Signature]

Signature with Stamp of Medical Examinee



CERTIFICATE OF MEDICAL FITNESS

This is to certify that I have conducted the clinical examination

of Hiranekha Kuaai on 30/12/23

After reviewing the medical history and on clinical examination it has been found that he/she is

<ul style="list-style-type: none">• Medically Fit	Tick
<ul style="list-style-type: none">• Fit with restrictions/recommendations <p>Though following restrictions have been revealed, in my opinion, these are not impediments to the job.</p> <p>1.....</p> <p>2.....</p> <p>3.....</p> <p>However the employee should follow the advice/medication that has been communicated to him/her.</p> <p>Review after _____</p>	
<ul style="list-style-type: none">• Currently Unfit. <p>Review after _____ recommended</p>	
<ul style="list-style-type: none">• Unfit	

Dr. _____
Medical Officer
The Apollo Clinic, (Location)



This certificate is not meant for medical legal purposes



Handwritten signature



GPS Map Camera

Panaji, Goa, India
B 165, New Municipal Market, Panaji, Goa 403001, India

Lat 15.498456°

Long 73.822349°

30/12/23 09:25 AM GMT +05:30



Google

Dr. Netravalkar's Imaging Centre

Dr. Ashadevi Netravalkar

MBBS, MD, AFIH
Consultant Radiologist & Sonologist

201, 202, 203, Rizvi Sadan, 2nd Floor, Near Municipal Market, Next to Vaidya Hospital, Panaji - Goa.
Tel: 0832 2238122 | Email: drashadenetravalkar@gmail.com

NAME: MR. HIMANSHU RUSIA
AGE: 39/YRS
REF BY: DR.SELF

DATE: 30/12/2023
SEX: M

X-RAY CHEST--- PA VIEW

Lung fields are clear.

Both costophrenic angles are clear.


Cardiac size is normal

Both domes of diaphragm are normal.

Rib cage is normal.

IMPRESSION : Normal study

With regards,



RADIOLOGIST

DR.ASHADEVI NETRAVALKAR,MD

DR. ASHADEVI NETRAVALKAR

Consultant Radiologist

MBBS, MD, AFIH
2nd Floor, Rizvi Sadan Panaji
Tel: 0832-2238122 / 9822125224

Dr. Netravalkar's Imaging Centre

Dr. Ashadevi Netravalkar

MBBS., MD, AFIH

Consultant Radiologist & Sonologist

Name : Himanshu Rusia
Age : 39 M/F M Date : 30.12.23
Investigation : ECG
Ref. by Dr. : _____

201,202,203, Rizvi Sadan, 2nd Floor, Near Municipal Market,
Next to Vaidya Hospital, Panaji - Goa.

Tel.: 0832 2238122 | Email : drashanetravalkar@gmail.com

Timing : 8.00 am to 1.00 pm | 4.00 pm to 7.00 pm

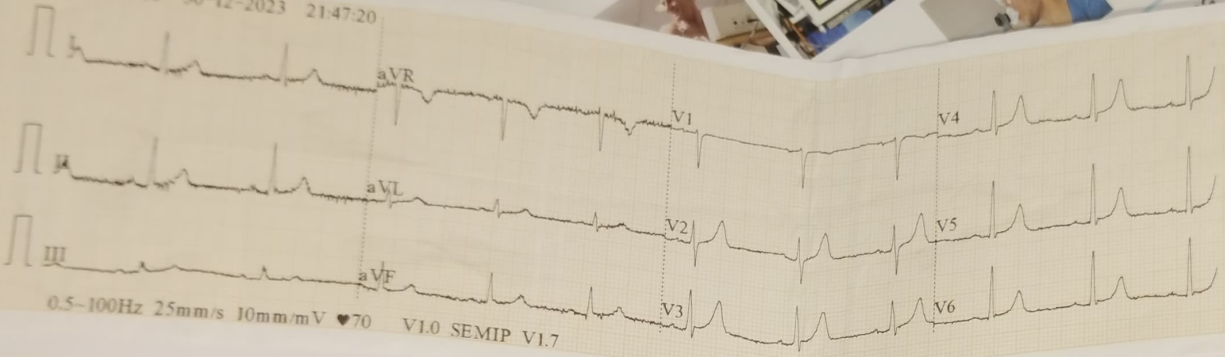

0.5-100Hz 25mm/s 10mm/mV ♥70 V1.0 SEMIP V1.7

CARDIART

ID: 3959

Male / mmHg
 39Years /
 cm / kg

Handwritten initials

HR : 66 bpm
 P : 100 ms
 PR : 158 ms
 QRS : 79 ms
 QT/QTc : 359/377 ms
 P/QRS/T : 46/37/36 °
 RV5/SV1 : 1.400/0.853 mV

Handwritten signature
 ELG, Nepal
Handwritten signature



DR. SIGN.