SUBURBAN DIAGNOSTICS PRECISE TESTING - HEALTHIER LIVING

SUBURBAN DIAGNOSTICS - BORIVALI WEST

Patient Name: SANDHYA RANI CHOWHAN Date and Time: 28th May 22 11:40 AM

Patient ID: 2214822227



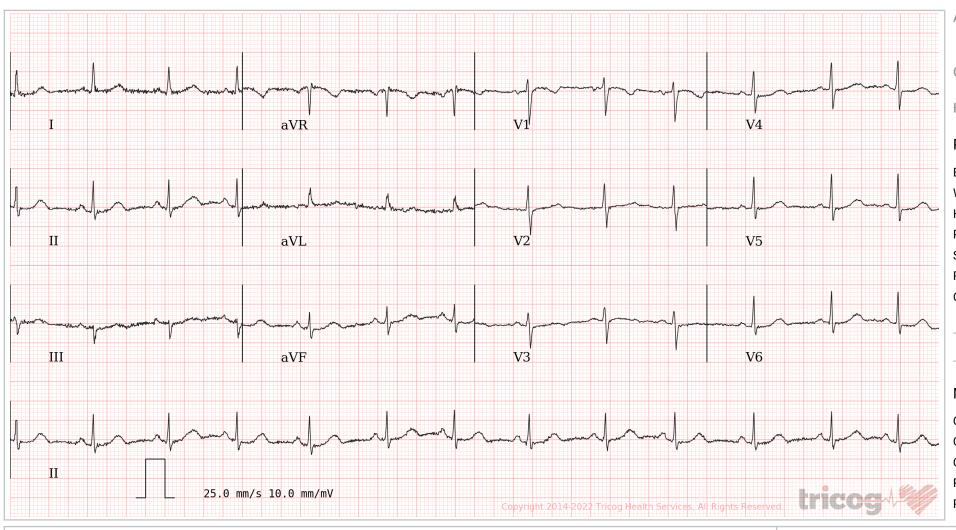

Age 28 4 27 years months days

Gender Female

Heart Rate 80bpm

Patient Vitals

BP: NA
Weight: NA
Height: NA
Pulse: NA
Spo2: NA
Resp: NA
Others:

Measurements

QSRD: 80ms
QT: 394ms
QTc: 454ms
PR: 130ms
P-R-T: 62° 8° 41°

ECG Within Normal Limits: Sinus Rhythm, Normal Axis. Please correlate clinically.

REPORTED BY

The

Dr Nitin Sonavane M.B.B.S.AFLH, D.DIAB,D.CARD Consultant Cardiologist 87714

Disclaimer: 1) Analysis in this report is based on ECG alone and should be used as an adjunct to clinical history, symptoms, and results of other invasive and non-invasive tests and must be interpreted by a qualified physician. 2) Patient vitals are as entered by the clinician and not derived from the ECG.