

PR **PF** **PR**

2 2 2 2 2 2

4 3 3 3 1

131 R
Reman Singh

Dr. Krishna Prasad
MD, PGCC
Associate Consultant Cardiology
Reg. No. 370510

Sinus Rhythm
 Normal ECG

Unconfirmed report Verified by:

IIR : 77
 R-R : 773
 P-R : 169
 QRS : 80
 QT/QTc : 352/400
 P/RS/T : 81/74/65
 RV5/SV1 : 1.080/0.660 mV
 RV5/SV1 : 1.740 mV

Type ID : 0231
 Name :
 Sex :
 Age :

11-08641062:11-010: 2011-01-15 23:55

30/13/25
 Power Supply



Heart & General Clinic

Icure Heart & Diet Clinic, 402, Epsilon tower, opp Pasha bhai park, Race course, Vadodara

:: PERSONAL HEALTH REPORT ::

Renu singh		*DATE 30/3/23
		SR. NO. SEX. Female AGE 43 year HEIGHT 153 cm WEIGHT 43 k.g.

HISTORY

Present History : Thyromom for thyroid since last 9 yrs
 Past Illness History : NO Diabetes/Hypertension/Tuberculosis/Asthma/Epilepsy
 Past Occupational History : NO
 Family History : NO
 Personal History : NO
 Addiction : NO Tobacco/Gutkha/Smoking/Alcohol

GENERAL EXAMINATION

T.P.R. : 73/min B.P. : 122/80 mm Hg
 Pallor/Icterus/Cyanosis/Varicosity/Lymph Nodes/Thyroid/Oedema/NVE/Other :

SYSTEMIC EXAMINATION

R.S. : NAD
 C.V.S : NAD
 C.N.S : NAD
 A.S. : NAD
 Musculo-skelet System : NAD



E.N.T. Ex. NAD Dental Ex. NAD Skin Ex. NAD Psychic Ex. NAD	ACUITY OF VISION		RT EYE -1.25	LT EYE -1
	Without Glass	DISTANT	6/	6/
		Near	6/	6/
	With Glass	DISTANT	6/ 6	6/ 6
Near		6/ 6	6/ 6	
COLOUR BLINDNESS		NAD		

REMARK

ADVICE

The Worker is FIT / UNFIT for the assigned job.

Dr. Krish P. Vaidya
 MD, PGDCC
 Associate Consultant-Cardiology
 Reg. No. G-50510

DR. KRISH VAIDYA

MD G-50510, CIH

भारत सरकार
Government of India



रेनु सिंग
Renu Singh
जन्म तारीख/DOB: 23/06/1979
लिंग/ FEMALE



5077 6311 7905

माही आधार. माही ओज्ज्ज



Renu Singh



BARODA DIAGNOSTIC LABORATORY



* 2 8 5 8 9 *

Patient's name : Renu Singh
Age/Sex : 43 Years/Female
Referred by : C/o. I Cure Heart & Diet Clinic
Sample From : Received from I cure Heart & Diet Clinic
UHID :

Reg. ID : icure-954-19
Accession : 28589
Reg. Date : 30/03/2023
Collection Time : 30/03/2023 13:58

COMPLETE BLOOD COUNT

Sample Type: EDTA

Test Name	Result	Units	Biological Reference Interval
Blood Counts			
Haemoglobin :	13.2	Gms%	12.5 - 16.0
Total R.B.C. :	4.44	mill/c.mm	4.2 - 5.4
Total W. B. C. :	8000	/cu mm	4000 - 10500
Platelet Count :	295000	/cu.mm	1,50,000 - 4,50,000
Differential Count			
Neutrophils :	65	%	40 - 70
Lymphocytes :	32	%	20 - 40
Eosinophils :	02	%	1 - 4
Monocytes :	<u>01</u>	%	2 - 6
Basophils :	00	%	0 - 01
Blood Indices			
P. C. V :	37.1	%	37 - 47
M. C. V. :	83.6	fl	78 - 100
M.C.H :	29.7	pg	27 - 31
M. C. H. C :	35.6	%	32 - 36
R.D.W :	12.5	%	11.5 - 14.0

E.S.R.(Westergren Method)

After one hour : 8 mm 3 - 12



Dr Harsh Pandya
(MD)
Consultant Pathologist
Reg. No.: G-32582

Dr. Priya Kriplani
(MD)
Consultant Pathologist
Reg. No.: G-46004

302, Trivia Complex, Natubhai Circle, Race Course, Vadodara. ☎: +91 88660 09950 / 74050 09950 ✉: bd195950@gmail.com

Laboratory results serve as an aid to diagnosis & should be interpreted in relation to clinical findings. Please refer back to laboratory in case of any discrepancy.



Scanned with OKEN Scanner



BARODA DIAGNOSTIC LABORATORY



* 2 8 5 8 9 *

Patient's name : Renu Singh
Age/Sex : 43 Years/Female
Referred by : C/o. I Cure Heart & Diet Clinic
Sample From : Received from I cure Heart & Diet Clinic
UHID :
Reg. ID : icure-954-19
Accession : 28589
Reg. Date : 30/03/2023
Collection Time : 30/03/2023 13:58

RENAL FUNCTION TEST

Test Name	Result	Units	Biological Reference Interval
Urea :	10	mg/dl	10 - 50
Bun (Calculated) :	4.7	mg/dl	0 - 18
Creatinine :	0.96	mg/dl	0.4 - 1.5
Uricacid :	5.01	mg/dl	3.4 - 7.0
BUN CREAT RATIO :			10:1 - 20:1

Done on Fully automated biochemistry analyser - COBAS C 111

P. Kriplani

Received from I cure Heart & Diet Clinic
LAB USE ONLY (Entered by :OP1 Enter Date/Time:30/03/2023 3:21:00 PM) (Verify by :OP1 Verify Date/Time:30/03/2023 3:21:00 PM)



Dr Harsh Pandya
(MD)
Consultant Pathologist
Reg. No.: G-32582

Dr. Priya Kriplani
(MD)
Consultant Pathologist
Reg. No.: G-46004

302, Trivia Complex, Natubhai Circle, Race Course, Vadodara. ☎: +91 88660 09950 / 74050 09950 ✉: bdl95950@gmail.com

Laboratory results serve as an aid to diagnosis & should be interpreted in relation to clinical findings. Please refer back to laboratory in case of any discrepancy.



Scanned with OKEN Scanner



BARODA DIAGNOSTIC LABORATORY



Patient's name : Renu Singh
Age/Sex : 43 Years/Female
Referred by : C/o. I Cure Heart & Diet Clinic
Sample From : Received from I cure Heart & Diet Clinic
UHID :
Reg. ID : icure-954-19
Accession : 28589
Reg. Date : 30/03/2023
Collection Time : 30/03/2023 13:58

LIVER FUNCTION TEST

Sample Type: Serum

Test Name	Result	Units	Biological Reference Interval
S.G.P.T (ALT) :	11	U/L	0 - 40
S.G.O.T (AST) :	18	U/L	0 - 37
ALK.PHOSPHATASE :	46	U/L	35 - 105
G.G.T :	11.9	U/L	8 - 78
<u>Bilirubin</u>			
Total :	0.36	mg/dl	0.2 - 1.0
Direct :	0.15	mg/dl	0 - 0.6
Indirect :	0.21	mg/dl	0 - 0.5
<u>Serum Proteins</u>			
Total Protein :	6.99	gms/dl	6.4 - 8.3
Albumin :	3.90	gms/dl	3.8 - 4.4
Globulins :	3.09	gms/dl	2.3 - 3.5
A/G Ratio :	1.26		0.9 - 2.9

Done on Fully automated biochemistry analyser - COBAS C 111

Dr. Priya Kriplani

Received from I cure Heart & Diet Clinic
LAB USE ONLY (Entered by :OP1 Enter Date/Time:30/03/2023 3:21:00'PM) (Verify by :OP1 Verify Date/Time:30/03/2023 3:22:00 PM)



Dr Harsh Pandya
(MD)
Consultant Pathologist
Reg. No.: G-32582

Dr. Priya Kriplani
(MD)
Consultant Pathologist
Reg. No.: G-46004

302, Trivia Complex, Natubhai Circle, Race Course, Vadodara. ☎ : +91 88660 09950 / 74050 09950 ✉ : bdi95950@gmail.com

Laboratory results serve as an aid to diagnosis & should be interpreted in relation to clinical findings. Please refer back to laboratory in case of any discrepancy.



Scanned with OKEN Scanner



BARODA DIAGNOSTIC LABORATORY



* 2 8 5 8 9 *

Patient's name : Renu Singh
Age/Sex : 43 Years/Female
Referred by : C/o. I Cure Heart & Diet Clinic
Sample From : Received from I cure Heart & Diet Clinic
UHID :
Reg. ID : icure-954-19
Accession : 28589
Reg. Date : 30/03/2023
Collection Time : 30/03/2023 13:58

LIPID PROFILE

Sample Type: Serum

Test Name	Result	Units	Biological Reference Interval
Cholesterol :	135	mg/dl	0 - 200
Triglyceride :	110	mg/dL	0 - 150
HDL - Cholesterol :	42	mg/dL	35 - 65
LDL - Cholesterol :	71	mg/dL	0 - 130
VLDL - Cholesterol :	22.0	mg/dL	0 - 30
Total Cholesterol/HDL Ratio :	3.21		1 - 6
LDL / HDL Cholesterol Ratio :	1.69		0 - 3.5

Done on Fully automated biochemistry analyser - COBAS C 111

Priya Kriplani

Received from I cure Heart & Diet Clinic
LAB USE ONLY (Entered by :OP1 Enter Date/Time:30/03/2023 3:22:00 PM) (Verify by :OP1 Verify Date/Time:30/03/2023 3:22:00 PM)



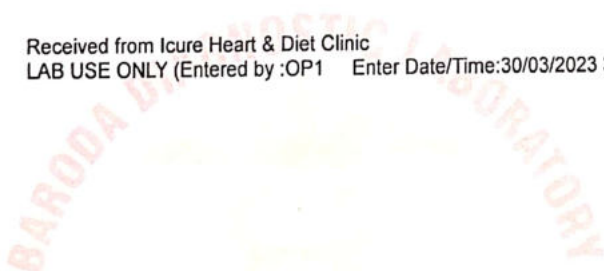

Dr Harsh Pandya
(MD)
Consultant Pathologist
Reg. No.: G-32582

Dr. Priya Kriplani
(MD)
Consultant Pathologist
Reg. No.: G-46004

302, Trivia Complex, Natubhai Circle, Race Course, Vadodara. ☎: +91 88660 09950 / 74050 09950 ✉: bdl95950@gmail.com

Laboratory results serve as an aid to diagnosis & should be interpreted in relation to clinical findings. Please refer back to laboratory in case of any discrepancy.



Scanned with OKEN Scanner



BARODA DIAGNOSTIC LABORATORY



* 2 8 5 8 9 *

Patient's name : Renu Singh
Age/Sex : 43 Years/Female
Referred by : C/o. I Cure Heart & Diet Clinic
Sample From : Received from I cure Heart & Diet Clinic
UHID :
Reg. ID : icure-954-19
Accession : 28589
Reg. Date : 30/03/2023
Collection Time : 30/03/2023 13:58

HbA1C REPORT

Sample Type: EDTA

Test Name	Result	Units	Biological Reference Interval
HbA1C :	4.90	%	Excellent control: 4.2-6.2 Good Control : 6.3-7.2 Fair Control : 7.3-8.2 Poor Control : >8.3
Mean Blood Glucose levels : of last 03months	94.0	mg/dl	

NOTE

*As per the new 2009 update of American Diabetes Association regarding HbA1C & Mean Blood Glucose relationship.

This test is used to monitor diabetic patients compliance with the therapeutic regimen and long term blood glucose control. It's level is proportional to both the average blood glucose concentration and the life span of the red blood cells (RBC) in circulation. HbA1c values are free of day to day glucose fluctuations and are unaffected by exercise or recent food intake.

Dr. Priya Kriplani

Received from I cure Heart & Diet Clinic
LAB USE ONLY (Entered by :OP1 Enter Date/Time:30/03/2023 3:22:00 PM) (Verify by :OP1 Verify Date/Time:30/03/2023 3:22:00 PM)

BARODA DIAGNOSTIC LABORATORY



Dr Harsh Pandya
(MD)
Consultant Pathologist
Reg. No.: G-32582

Dr. Priya Kriplani
(MD)
Consultant Pathologist
Reg. No.: G-46004

302, Trivia Complex, Natubhai Circle, Race Course, Vadodara. ☎: +91 88660 09950 / 74050 09950 ✉: bdl95950@gmail.com

Laboratory results serve as an aid to diagnosis & should be interpreted in relation to clinical findings. Please refer back to laboratory in case of any discrepancy.



Scanned with OKEN Scanner



BARODA DIAGNOSTIC LABORATORY



Patient's name : Renu Singh
Age/Sex : 43 Years/Female
Referred by : C/o. I Cure Heart & Diet Clinic
Sample From : Received from I cure Heart & Diet Clinic
UHID :

Reg. ID : icure-955-19
Accession : 28590
Reg. Date : 30/03/2023
Collection Time : 30/03/2023 14:00

THYROID FUNCTION

Sample Type: Serum

Test Name	Result	Units	Biological Reference Interval
TOTAL T3 :	1.291	ng/ml	0.84 - 2.0
TOTAL T4 :	6.100	ug/dl	5.1 - 14.0
TSH :	<u>5.169</u>	mIU/L	0.25 - 5.0

Method : CLIA

P. Kriplani

Received from I cure Heart & Diet Clinic

LAB USE ONLY (Entered by :OP1 Enter Date/Time:30/03/2023 4:38:00 PM) (Verify by :OP1 Verify Date/Time:30/03/2023 4:38:00 PM)



Dr Harsh Pandya
(MD)
Consultant Pathologist
Reg. No.: G-32582

Dr. Priya Kriplani
(MD)
Consultant Pathologist
Reg. No.: G-46004

302, Trivia Complex, Natubhai Circle, Race Course, Vadodara. ☎: +91 88660 09950 / 74050 09950 ✉: bdl95950@gmail.com

Laboratory results serve as an aid to diagnosis & should be interpreted in relation to clinical findings. Please refer back to laboratory in case of any discrepancy.



Scanned with OKEN Scanner

 **icure™**
Heart & General Clinic

iCure Heart& Diet Clinic, 402, Epsil on tower, opp Pasha bhai park, Race course, Vadodara

Name : RENU SINGH
Ref By : ICURE HEART & DIET CLINIC

Age/Sex : 43 Yrs./F
Date : 30/03/2023
Report ID. : 3

HAEMOGRAM PROFILE

<u>TEST</u>	<u>RESULT</u>
Blood Group	: * O *
Rh Factor (Anti D.)	: * POSITIVE *

BIOCHEMISTRY

<u>FASTING (FBS)</u>			
Blood Glucose	: 100.0	mg/dL	70.00 - 110.00 mg/dL
<u>POST-PRANDIAL</u>			
Blood Glucose	: 120.0	mg/dL	80 - 140 mg/dL

Done By Fully Auto Analyzer MIURA, A-1004



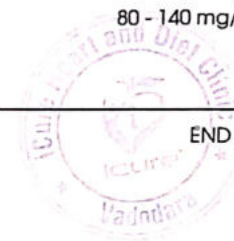

END OF REPORT


Heart & General Clinic

iCure Heart& Diet Clinic, 402, Epsil on tower, opp Pasha bhai park, Race course, Vadodara

Name : RENU SINGH
Ref By : ICURE HEART & DIET CLINIC

Age/Sex : 43 Yrs./F
Date : 30/03/2023
Report ID. : 3

EXAMINATION OF URINE

<u>TEST</u>	<u>RESULT</u>	<u>UNIT</u>
Sample	: FASTING	
<u>PHYSICAL EXAMINATION</u>		
Quantity	: 20	ml
Colour	: COLOURLESS	
Transperancy	: CLEAR	
Specific Gravity	: 1.003	
Reaction	: ACIDIC	
Deposits	: ABSENT	
<u>CHEMICAL EXAMINATION</u>		
Albumin	: NIL	
Sugar	: NIL	
Acetone	: ABSENT	
Bile Salts	: ABSENT	
Bile Pigments	: ABSENT	
Urobilinogen	: NORMAL ; - < 1.0 mg/dL	
Occult Blood	: ABSENT	
Nitrate	: ABSENT	
<u>MICROSCOPIC EXAMINATION</u>		
Pus Cells	: 0-1 / hpf	
RBC	: NIL	
Epithelial Cells	: NIL	
Crystals	: NIL	
Amorphous Phosphate	: NIL	
Cast	: NIL	



END OF REPORT



  **iCure™**
Heart & General Clinic

iCure Heart& Diet Clinic, 402, Epsil on tower, opp Pasha bhai park, Race course, Vadodara



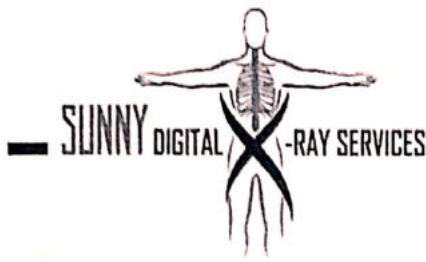

Sunny K. Machhi
+91 87585 30074
+91 83205 61551
sunnydigitalxray@yahoo.com

NAME	RENU SINGH	AGE/SEX	43/FEMALE
REF BY	ICURE HEART & DIET CLINIC	DATE	30-03-2023

X-RAY CHEST PA VIEW

BOTH LUNG FIELDS ARE NORMAL.

BOTH COSTOPHRENIC RECESS ARE CLEAR.

CARDIAC CONFIGURATION IS NORMAL.

MEDIASTINUM AND BONY THORACIC CAGE REVEAL NO ABNORMALITY.

IMPRESSION : NORMAL LUNGS HEART AND MEDIASTINUM

DR. HIMANI VIRAPARA
Regn. No: G.28771
M.D. [Radiodiagnosis]
(CONSULTANT RADIOLOGIST)




Heart & General Clinic

2D Echocardiography & Color Doppler Report

iCure Hear care, 402, Epsilon tower, opp Pasha bhai park, Race course, Vadodara

Patient Name: Mrs Renu Singh

Dates: 30 / 03 / 2023

Age Gender: female - 43 Years

M. Mode Study:

LA	35	IVS	12	PWD	11
AO	24	LVDs	28	LVdD	45

Doppler Study:

Mitral Valve	E: 0.85 A: 0.62
Aortic Valve	Normal
Tricuspid Valve	Normal
Pulmonary Valve	Normal



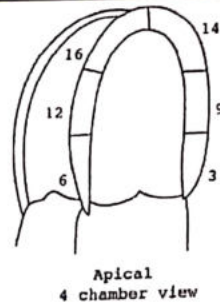

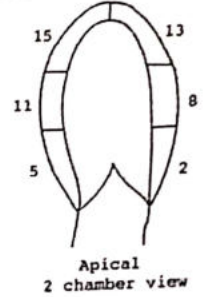

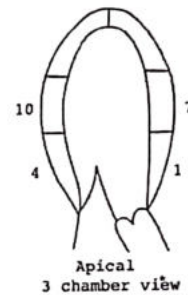

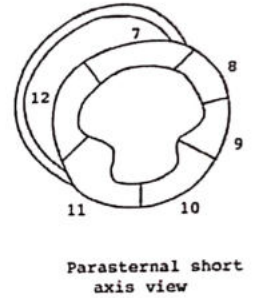

Conclusion:

- **Normal LV Systolic function**
- **LVEF: 56 % ,No RWMA**
- **Cardiac Chambers: Normal**
- **Diastolic function: Normal**
- **TR: No PAH: No RVSP: 18mmhg**
- **No Ms , No MR**
- **No AR , No AS**
- **ASD/VSD/PDA/Co-A : No**
- **No Clots or vegetations found**
- **IVC: 09mm size with Normally collapsive**



Krish P.Vaidya
MD, PQCC
Associate Consultant-Cardiology
Reg.No.G-50510

Note:

Normal 2D echo report does not rule out cardiac diseases
this report shall not be used for Medico legal purposes,
Clinical Correlation advisable.

Dr. Krish P Vaidya
Consultant Cardiologist, Diabetologist
& General Physician


Heart & General Clinic

NAME : Mrs Renu Singh	AGE : 43 Y/F	DATE : 30/03/2023
-----------------------	--------------	-------------------

ULTRASONOGRAPHY OF WHOLE ABDOMEN
(Screening Only)

Liver is normal in size and echotexture and shows normal parenchymal reflectivity. No focal lesion is seen. Hepatic veins appear normal. There is no evidence of any dilated intra hepatic biliary radicals.

Portal Vein appears normal in diameter.

Common Bile Duct is of normal diameter.

Gallbladder is physiologically distended with normal wall thickness. There is no evidence of gallstones. No evidence of peri-cholecystic fluid or probe tenderness.

Pancreas is normal in size and shows homogenous reflectivity. There is no evidence of any calcification or ductal dilatation.

Spleen is normal size and shows a homogenous echotexture. There is no evidence of any focal lesion.

Both Kidneys are normal in position and size. They show normal cortical reflectivity and cortico-medullary distinction. Right kidney measures 94 x36mm. Left kidney measures 89x40mm. There is no evidence of renal calculi, hydronephrosis or mass seen.

Bladder is well distended and shows normal wall thickness. No evidence of intra-luminal mass or calculi.

Uterus appears normal in size. Uterine myometrial echotexture is homogeneous. No focal lesion is seen. CET measures 5mm.

Both Ovaries appears normal in size & reflectivity. No evidence of any adnexal mass.

There is no evidence of ascites.

No evidence of any gross bowel mass seen.

No evidence of any aorto-caval or mesenteric root lymphadenopathy.

No mass or collection in right iliac fossa.

CONCLUSION: No sonographic abnormality is seen.



Mehul Prajapati

DR. MEHUL PRAJAPATI
CONSULTANT RADIOLOGIST