



# दिवाकर डायग्नोस्टिक सेंटर

E-7/636, पंजाब नेशनल बैंक के पास, मेन रोड, अरेरा कॉलोनी, भोपाल ( म.प्र. ) मो.: 9826340190

Pt Name :- Mr. Neeraj Kumar

Age :- 49/M

Lab. No. :- 01

Date :- 02/03/2024 EXAMINATION OF BLOOD

TEST	RESULT	NORMAL VALUE
Haemoglobin	15.4gms%	Female 12-16gms%, Male 14-18gms%
Red Cell count	5.18	4.5-5.6 million /cumm
Platelet Count	2.15	1.5-5.6 Lac/cumm
Leucocytes per.cu.mm	8000/cumm	5000-11000/cumm
Neutrophils	55%	50-70%
Lymphocytes	30%	20-40%
Eosinophils	07%	0-7%
Monocytes	08%	2-8%
PCV	44.6	37-47
MCV	87.9	76-96
MCH	26.7	27-32
MCHC	30.4	31-35
ESR	08	Male 0-9, Female 0-20mm/FHR
Blood Group	"A" Positive	By slide method
Total Serum Cholesterol	185.0	100-250 mg%
Serum Triglyceride	165.0	Up to 150 mg%
Serum Cholesterol HDL	47.0	Up to 65 mg%
Serum Cholesterol LDL	105.0	Up to 125 mg%
VLDL	33.0	Up to 30 mg%
S.Bilirubin(Total)	0.91	0.2-1.0mg/dl
Direct	0.51	0.0-0.25mg/dl
Indirect	0.40	
SGOT	25.0	5-35U/L
SGPT	29.0	8-40U/L
Alk Phosphatase	9.9	3-13 KA units
S. Protein(Total)	6.0	6.0-8.0mg%
Albumin	4.0	3.7-5.3mg%
Globulin	2.0	1.5 to 3.5 mg%
Blood Urea	20.0	Up to 40 mg%
S.Creatine	0.98	0.5-1.4mg/dl
S. Uric Acid	6.0	3.5-7.5mg%
GGTP	24.0	5-35 UL/dl
Fasting Blood Sugar	87.2	Up to 110 mg%
PP Blood Sugar	124.0	Up to 125 mg%
Glycosylated Hemoglobin HBA1c	5.8	Below - 6.0 % -Non Diabetic control 6-7 % -Excellent control Above- 8 % -Poor control
Thyrod Stimulating Hormone(TSH)	3.1	0.27-4.2

Dr. Deepika Agrawal  
MBBS, MD.  
Consultant Pathologist



All test have technical limitation. Collaborative clinic pathological interpretation is mandatory. In case of disparity test may be repeated immediately. Typographical mistakes should be get correct instantly. This report is not valid for medico legal purpose



# दिवाकर डायग्नोस्टिक सेंटर

E-7/636, पंजाब नेशनल बैंक के पास, मेन रोड, अरेरा कॉलोनी, भोपाल ( म.प्र. ) मो.: 9826340190

Pt Name :- Mr. Neeraj Kumar  
Age :- 49/M  
Lab. No. :- 01  
Date :- 02/03/2024

## URINE ANALYSIS

<u>A. PHYSICAL EXAMINATION</u>	
1. Colour	Pale Yellow
2. Appearance	Clear
3. Specific Gravity	Q.N.S.
<u>B. CHEMICAL EXAMINATION</u>	
1. Reaction	Acidic
2. Albumin	Nil
3. Sugar	Nil
4. Bile Salts	Absent
<u>C. MICROSCOPI EXAMINATION</u>	
Pus Cells	2-3/HPF
R.B.C.	Nil
Epithelial Cell	2-3/HPF
Cast	Nil
Crystals (Cal. Oxa)	Nil
Bacteria	Nil
Amorphous	Nil
T. Vaginatis	Nil

Dr. Deepika Agrawal  
MBBS, MD.  
Consultant Pathologist  
Pathologist





# दिवाकर डायग्नोस्टिक सेंटर

E-7/636, पंजाब नेशनल बैंक के पास, मेन रोड, अरेरा कॉलोनी, भोपाल ( म.प्र. ) मो.: 9826340190

Pt Name :	Mr. Neeraj Kumar
Age :	49/M
Lab. No. :	01
Date :	02/03/2024
Skigram	X Ray Chest PA View
Radiologist	Dr. B.M. Agarwal MD (Radiology)

## REPORT

Tricia Central  
Thoracic cage normal  
Both Lungs Field Clear.  
Both hialers normal  
Cardiac border normal  
Both cp angles clear  
Both domes and diaphragm normal

## IMPRESSION

\*\*\*\*\*  
-NO CARDIO PULMONARY PATHOLOGY  
-COORELATE WITH CLINICAL FINDINGS.

Dr. B. M. Agarwal  
MD, Radiology  
Consultant Radiologist  
Radiologist





भारत सरकार  
GOVERNMENT OF INDIA

नीरज कुमार

Niraj Kumar

जन्म तिथि/ DOB: 05/10/1974

पुरुष / MALE

2430 7333 4694



आधार-मेरा आधार, मेरी पहचान

*Handwritten signature*



M. Neeraj kumar. Age - 49/m.  
02/03/24.

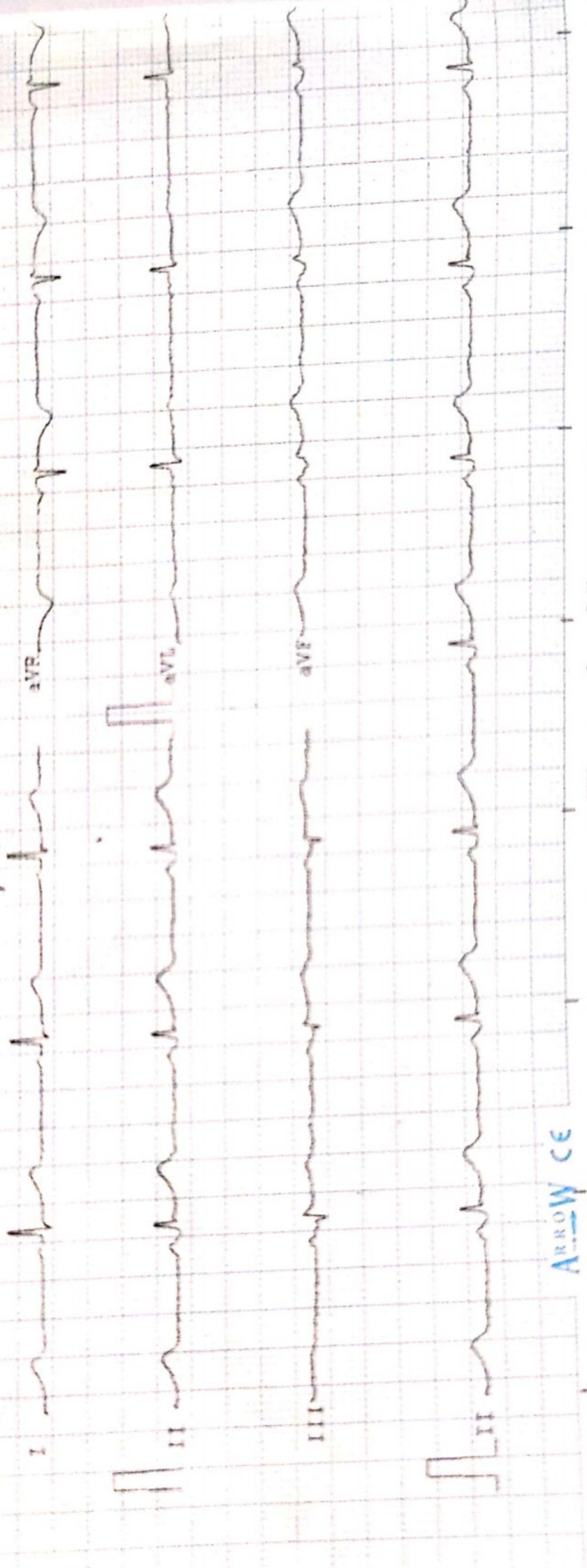

ARROW CE



MR NEERAJ KUMAR 49Y 1812 CHEST.FRN P->A 02-Mar-24  
DIWAKAR DIAGNOSTIC realme Shot by mayu ❤️ CENTRAL, ANERA COLONY, BHOPAL