20:27



Confirmed request (bobE39401), Package Code-PKG10000227, Beneficiary Code-75377

Inbox



Mediwheel 16:50

to me, customercare



011-41195959

Email:wellness@mediwheel.in

Dear MR. SOLANKI AVINASH VAJESING,
Please find the confirmation for following request.

Booking Date : 18-05-2023

Package Name : Medi-wheel Full Body Health Checkup Male
Below 40

Name of Diagnostic/Hospital : Savita Superspeciality Hospital

Address of Diagnostic/Hospital : Parivar Char Rasta, Dabhoi - Waghodia Ring
Rd, Sarthi Nagar 2, Kendranagar - 390019

Contact Details : 7574078561

City : Vadodara

State : Gujarat

Pincode : 390019

Appointment Date : 19-05-2023

Confirmation Status : Confirmed

Preferred Time : 8:00am-8:30am

Comment : APPOINTMENT TIME 8:30AM



99+





ભારત સરકાર
Government of India



સોલંકી અવિનાશ વજેસિંગ
Solanki Avinash Vajesing
જન્મ તારીખ/DOB: 21/03/1991
પુરુષ/ MALE



9646 6415 6622

આધાર-સામાન્ય માણસનો અધિકાર



સામાન્ય માણસનો અધિકાર
Unique Identification Authority of India

સરનામું :
S/O: સોલંકી વજેસિંગ, સી/60, વલ્લભ વાટિકા
સોસાયટી, મહેશનગર સામે, ડભોઈ વાઘોડીયા રીંગ
રોડ, વડોદરા, વડોદરા,
ગુજરાત - 390025

Address:
S/O: Solanki Vajesing, c/60, vallabh vatika
society, opp maheshnagar, dabhoi waghodiya
ring road, Vadodara, Vadodara,
Gujarat - 390025



9646 6415 6622

1947
1800 180 1947

help@uidai.gov.in

www.uidai.gov.in

P.O. Box No 1947,
Bengaluru-560 001


बैंक ऑफ बड़ोदा
Bank of Baroda



नाम
Name अविनाश वजेसिंग सोलंकी
AVINASH VAJESING SOLANKI
कर्मचारी कूट क्र.
E.C. No. 177419


जारीकर्ता प्राधिकारी
Issuing Authority


धारक के हस्ताक्षर
Signature of Holder



Savita

Superspeciality Hospital

(A Unit of Solace Healthcare Pvt. Ltd.)

Parivar Char Rasta, Waghodia-Dabhoi Ring Road, Vadodara-390019

0265-2578844 / 2578849 ✉ mh@savitahospital.com savitahospital.com

Bill of Supply (Interim Bill)



Patient ID : 20230501094

Age / Sex : 32y / M

Patient Name : AVINASH VAJESING SOLANKI

Dr. Name : DR SAURABH JAIN

Referred By : self

City/Village : Vadodara

Class : Contract

PAN Card : AAQCS5566G

Visit No. : OPD20230503702(OPD)

Bill No. : OPD20230503702

Bill Date : N/A

Speciality : Internal Medicine

Company Name : Mediwheel Health Check Up

GSTIN : 24AAQCS5566G2ZW

Mobile No. : 8200973088

Expense Details	Qty	Rate	Gross Amount	Waive	Net Amount
Visit Charge					
19/05/2023 Physician First Consultation OPD	1.0	0.0	0.00	0.0	0.00
Ophthalmologist First Consultation OPD	1.0	0.0	0.00	0.0	0.00
Visit Charge (Subtotal)			0.0	0.0	0.00
PATHOLOGY					
19/05/2023 CBC, ESR	1.0			0.0	
Urine R/M	1.0			0.0	
STOOL EXAMINATION	1.0			0.0	
Blood Group	1.0			0.0	
TFT (Thyroid Function Test)	1.0			0.0	
Lipid Profile	1.0			0.0	
RENAL FUNCTION TEST	1.0			0.0	
LFT (Liver Function Test)	1.0			0.0	
FBS & PPBS	1.0			0.0	
HBA1C	1.0			0.0	
MediWheel Full Body Health Check-Up(Male Below 40)	1.0	2000.0	2000.00	0.0	2000.00
PATHOLOGY (Subtotal)			2000.0	0.0	2000.00
Radiology					
19/05/2023 X-RAY CHEST PA	1.0			0.0	
USG WHOLE ABDOMEN SCREENING	1.0			0.0	
X-RAY CHEST PA	1.0	0.0	0.00	0.0	0.00
USG WHOLE ABDOMEN SCREENING	1.0	0.0	0.00	0.0	0.00
Radiology (Subtotal)			0.0	0.0	0.00
Non Invasive Cardiology					
19/05/2023 ECG Charge(OPD Base)	1.0	0.0	0.00	0.0	0.00
ECHO COLOUR DOPPLER SCREENING	1.0	0.0	0.00	0.0	0.00
Non Invasive Cardiology (Subtotal)			0.0	0.0	0.00

Total Bill Amount 2000.00
Net payable amount 2000.00
Bill Outstanding 2000.00

Received With Thanks From AVINASH VAJESING SOLANKI of Rs 0.0 /-
(Rs Zero Only)

Printed (AVINASH VAJESING SOLANKI)
For Savita Hospital Live





PHYSICIAN EXAMINATION

Name :	AVINASH V SOLANKI	Age :	32/MALE
Reg.No :	20230501094	DOE :	19/05/2023

Physical Examination:

Height:	161CM	Weight:	65	PULSE	99	Temperature:	NORMAL
		KG	:				
BMI :	25.07	BP :		124/84	SPO2	99%	
Chief-Complaint :	NO COMPLAINTS						
Past History :	NOT SIGNIFICANT						
General Examination :	NAD						
Systemic Examination :	NAD						
INVESTIGATION :	OTHER: DYSLIPIDEMIA DAILY EXERCISE						
ADVICE :	TAB: ATORVAS (10) 0--0--1 (HS) (3MONTH) REPEAT LIPID PROFILE AFTER 3 MONTHS						


DR. SAURABH JAIN



Savita

Superspeciality Hospital

(A Unit of Solace Healthcare Pvt. Ltd.)

Parivar Char Rasta, Waghodia-Dabhoi Ring Road, V

0265-2578844 / 2578849 mh@savitahosp

CANON RK-F2
19/MAY/2023 12:56
No. : 003585
NAME : M/F

Examination By Ophthalmologis

Name :	AVINASH V SOLANKI	Age :	32/MALE
Reg.No :	20230501094	DOE :	1

<RIGHT>
[REF] VD:13.5
SPH CYL AX
-4.50 -0.75 9

<LEFT >
[REF]
-3.50 -0.50 172

PD : 64 mm

Present Complaints :	NO FRESH C/O
Medical History :	NAD
Examination Of Eye :	NAD

SOLACE HEALTH CARE
WAGHODIA ROAD,
VADODARA.

External Examination :	NAD
Ati Seg Examination :	A/S:WNL
Schiotz Tonometry IOP :	P:RRRL
Fundus :	NILL

Without Glass	Distant Vision :	
	Near Vision :	
With Glass	Distant Vision : 6/6 WITH - 4.50DSPH	6/6WITH-3.50DSPH
	Near Vision :N6	N6
Colour Vision (With Ishihara Chart) :	WNL	
Advice :	NIL	



DR CHETAN CHAUHAN



Patient Name : Avinash Vajesing Solanki

Sample No. : 20230501932

Patient ID : 20230501094

Visit No. : OPD20230503702

Age / Sex : 32y/Male

Call. Date : 19/05/2023 08:21

Consultant : DR SAURABH JAIN

S. Coll. Date : 19/05/2023 09:45

Ward : -

Report Date : 19/05/2023 13:51



CBC, ESR

Investigation	Result	Normal Value
Hemoglobin :	13.6 gm/dl	13.5 to 18.0 gm/dl
P.C.V. :	43 %	42.0 to 52.0 %
M.C.V. :	71.8 fL [L]	78 to 100 fL
M.C.H. :	22.6 pg [L]	27 to 31 pg
M.C.H.C. :	31.6 g/dl [L]	32 to 36 g/dl
RDW :	11.7 %	11.5 to 14.0 %
RBC Count :	6.01 X 10 ⁶ / cumm [H]	4.7 to 6.0 X 10 ⁶ / cumm
Polymorphs :	68 %	38 to 70 %
Lymphocytes :	29 %	15 to 48 %
Eosinophils :	1 %	0 to 6 %
Monocytes :	2 % [L]	3 to 11 %
Basophils :	0 %	0.0 to 1.0 %
Total :	100	< 100 > 100
WBC Count :	7800 /cmm	4000 to 10000 /cmm
Platelets Count :	188000 / cmm	1,50,000 to 4,50,000 /cmm
ESR - After One Hour :	40 mm/hr [H]	1 to 13 mm/hr

Dr.Mehul Desai
M.B.D.C.P
Reg.No.G-9521



Patient Name : Avinash Vajesing Solanki

Sample No. : 20230501932

Patient ID : 20230501094

Visit No. : OPD20230503702

Age / Sex : 32y/Male

Call. Date : 19/05/2023 08:21

Consultant : DR SAURABH JAIN

S. Coll. Date : 19/05/2023 09:45

Ward : -

Report Date : 19/05/2023 13:51



Blood Group

Investigation	Result	Normal Value
BLOOD GROUP :		
ABO	B	
Rh	Positive	

FBS & PPBS

Investigation	Result	Normal Value
Blood Sugar (FBS) :	99 mg/dl	74 - 100 mg/dl
Urine Sugar (FUS) :	Nil	
Blood Sugar (PP2BS) :	148 mg/dl [H]	70 to 120 mg/dl
Urine Sugar (PP2US) :	Nil	

HBA1C

Investigation	Result	Normal Value
Glycosylated Hb :	5.2 %	Near Normal Glycemia : 6 to 7 Excellent Control : 7 to 8 Good Control : 8 to 9 Fair Control : 9 to 10 Poor Control : > 10
Average Plasma Glucose of Last 3 Months :	102.54	

Dr.Mehul Desai
M.B.D.C.P
Reg.No.G-9521



Patient Name : Avinash Vajesing Solanki	Sample No. : 20230501932
Patient ID : 20230501094	
Age / Sex : 32y/Male	Visit No. : OPD20230503702
Consultant : DR SAURABH JAIN	Call. Date : 19/05/2023 08:21
Ward : -	S. Coll. Date : 19/05/2023 09:45
	Report Date : 19/05/2023 13:51

Lipid Profile

Investigation	Result	Normal Value
Sample :	Fasting	
Sample Type :	Normal	
Cholesterol (Chol) :	233 mg/dl [H]	Low risk : < 200 Moderate risk : 200 - 239 High risk : > or = 240
Triglyceride :	96 mg/dl	Normal : < 200.0 High : 200 - 499 Very High : > or = 500
HDL Cholesterol :	65 mg/dl	Low risk: >or = 60 mg/dL High risk : Up to 35 mg/dL
LDL :	148.8 mg/dl [N]	131.0 to 159.0(N) < 130.0(L) > 159.0(H)
VLDL :	19.2 mg/dl	Up to 0 to 34 mg/dl
LDL/HDL Ratio :	2.29	Low risk : 0.5 to 3.0 Moderate risk : 3.0 to 6.0 Elevted level high > 6.0
Total Chol / HDL Ratio :	3.58	Low Risk : 3.3 to 4.4 Average Risk : 4.4 to 7.1 Moderate Risk : 7.1 to 11.0 High Risk : > 11.0
Total Lipids :	694 mg/dl	400 to 700 mg/dl

Note :- Lipemic samples give high triglyceride value and falsely low LDL value.

Dr. Mehul Desai
M.B.D.C.P
Reg.No.G-9521



Patient Name : Avinash Vajesing Solanki

Sample No. : 20230501932

Patient ID : 20230501094

Visit No. : OPD20230503702

Age / Sex : 32y/Male

Call. Date : 19/05/2023 08:21

Consultant : DR SAURABH JAIN

S. Coll. Date : 19/05/2023 09:45

Ward : -


Report Date : 19/05/2023 13:51

RENAL FUNCTION TEST

Investigation	Result	Normal Value
Creatinine :	0.9 mg/dl	0.6 - 1.4 mg/dl
Urea :	27 mg/ dl	13 - 45 mg/dl
Uric Acid :	5.9 mg/dl	3.5 - 7.2 mg/dl
Calcium :	9.9 mg/dl	8.5 - 10.5
Phosphorus :	3.8 mg/dl	1.5 - 6.8

Dr. Mehul Desai
M.B.D.C.P
Reg.No.G-9521



Patient Name :	Avinash Vajesing Solanki	Sample No. :	20230501932 
Patient ID :	20230501094	Visit No. :	OPD20230503702
Age / Sex :	32y/Male	Call. Date :	19/05/2023 08:21
Consultant :	DR SAURABH JAIN	S. Coll. Date :	19/05/2023 09:45
Ward :	-	Report Date :	19/05/2023 13:51

LFT (Liver Function Test)

Investigation	Result	Normal Value
Total Bilirubin :	0.4 mg/dl	0.2 to 1.0 mg/dl
Direct Bilirubin :	0.2 mg/dl	0.0 to 0.2 mg/dl
Indirect Bilirubin :	0.2 mg/dl	0.0 to 0.8 mg/dl
AST (SGOT) :	31 U/L	5 to 34 U/L
ALT (SGPT) :	76 U/L [H]	0 to 55 U/L
Total Protein (TP) :	8 g/dL	6.4 to 8.3, g/dl
Albumin (ALB) :	4.1 g/dl	3.5 to 5.2 g/dl
Globulin :	3.9 g/dl [H]	2.3 to 3.5 g/dl
A/G Ratio :	1.05	
Alkaline Phosphatase (ALP) :	86 U/L	40 to 150 U/L
GAMMA GT. :	18 U/L	7 to 35 U/L



Dr. Mehul Desai
M.B.D.C.P
Reg.No.G-9521



Unipath Specialty Laboratory (Baroda) LLP - Platinum Complex, Opp. HDFC Bank, Nr. Radha Krishna char rasta, Akota, Vadodara - 390020
 Unipath Specialty Laboratory (Baroda) LLP - Platinum Complex, Opp. HDFC Bank, Nr. Radha Krishna char rasta, Akota, Vadodara - 390020
 Phone: 0265-2354435 / 2326260 | Mobile: 7228800500 / 8155028222 | Email: info.baroda@unipathlp.in



TEST REPORT

Reg. No. : 30501009683 Reg. Date : 19-May-2023 14:30 Collected On : 19-May-2023 14:30
 Name : Mr. AVINASH SOLANKI Approved On : 19-May-2023 15:48
 Age : 32 Years Gender : Male Ref. No. : Dispatch At :
 Ref. By : Tele No. :
 Location : SAVITA SUPERSPECIALTY HOSPITAL @ WAGHODIYA ROAD

Test Name	Results	Units	Bio. Ref. Interval
THYROID FUNCTION TEST			
T3 (triiodothyronine) <i>Method:CLIA</i>	1.26	ng/mL	0.6 - 1.81
T4 (Thyroxine) <i>Method:CLIA</i>	11.20	µg/dL	4.5 - 12.6
TSH (ultra sensitive) <i>Method:CLIA</i>	2.475	µIU/mL	0.55 - 4.78
Sample Type:Serum			

Comments:

Thyroid stimulating hormone (TSH) is synthesized and secreted by the anterior pituitary in response to a negative feedback mechanism involving concentrations of FT3 (free T3) and FT4 (free T4). Additionally, the hypothalamic tripeptide, thyrotropin-releasing hormone (TRH), directly stimulates TSH production. TSH stimulates thyroid cell production and hypertrophy, also stimulate the thyroid gland to synthesize and secrete T3 and T4. Quantification of TSH is significant to differentiate primary (thyroid) from secondary (pituitary) and tertiary (hypothalamus) hypothyroidism. In primary hypothyroidism, TSH levels are significantly elevated, while in secondary and tertiary hypothyroidism, TSH levels are low.

TSH levels During Pregnancy :

- First Trimester : 0.1 to 2.5 µIU/mL
- Second Trimester : 0.2 to 3.0 µIU/mL
- Third trimester : 0.3 to 3.0 µIU/mL

Reference : Carl A.Burtis,Edward R.Ashwood,David E.Bruns. Tietz Textbook of Clinical Chemistry and Molecular Diagnostics. 5th Eddition. Philadelphia: WB Saunders,2012:2170

----- End Of Report -----

This is an electronically authenticated report.

Test done from collected sample.

Dr. Vishal Jhaveri



Patient Name : Avinash Vajesing Solanki

Sample No. : 20230501932

Patient ID : 20230501094

Visit No. : OPD20230503702

Age / Sex : 32y/Male

Call. Date : 19/05/2023 08:21

Consultant : DR SAURABH JAIN

S. Coll. Date : 19/05/2023 09:45

Ward : -

Report Date : 19/05/2023 13:51



Urine R/M

Investigation	Result	Normal Value
Quantity - :	20 ml	
Colour - :	Pale Yellow	
Reaction (pH) :	6.0	4.6-8.0
Turbidity :	Clear	
Deposit :	Absent	Absent
Sp.Gravity :	1.020	1.005-1.010
Protein :	Absent	Absent
Glucose :	Absent	Absent
Bile Salts :	Absent	Absent
Bile pigments :	Absent	Absent
Ketones :	Absent	Absent
Urobilinogen :	Absent	
Blood :	Absent	Absent
Pus Cells :	0-2 /hpf	0-5/hpf
Red Blood Cells :	1-2 /hpf	Absent
Epithelial Cells :	1-2 /hpf	

Dr.Mehul Desai
M.B.D.C.P
Reg.No.G-9521



2D-ECHOCARDIOGRAPHY AND COLOR DOPPLER REPORT

NAME: AVINASH SOLANKI

AGE/SEX: 32YRS/MALE

DATE: 19 /05/2023

REF BY: DIRECT

OBSERVATION:

- NORMAL LV SIZE AND NORMAL LV SYSTOLIC FUNCTION. LVEF = 60% (VISUAL).
- NO RWMA AT REST.
- NO LV DIASTOLIC DYSFUNCTION.
- TRIVIAL MR. NO MS.
- NO AR. NO AS.
- TRIVIAL TR. NO PAH.
- NORMAL SIZED LA, RA & RV WITH NORMAL RV SYSTOLIC FUNCTION.
- NORMAL SIZED MPA, RPA & LPA.
- INTACT IAS & IVS.
- NO E/O INTRACARDIAC CLOT/VEGETATION/PE.
- NORMAL IVC.
- NORMAL PERICARDIUM.

LA: 30MM

AO: 25MM

IVS: 10/12MM

LVPW: 10/11MM

LVID: 41/22MM

CONCLUSION:

- NORMAL LV/RV SIZE AND SYSTOLIC FUNCTION.
- NO RWMA AT REST.
- LVEF = 60 % (VISUAL).

DR.NIRAV BHALANI
[CARDIOLOGIST]

DR.ARVIND SHARMA
[CARDIOLOGIST]

DR. DARSHAN THAKKAR
[CARDIOLOGIST]



32 Years

Male

Rate 78

PR 152

QRSD 82

QT 360

QTc 411

--AXIS--

P 4

QRS 5

T 17

12 Lead; Standard Placement



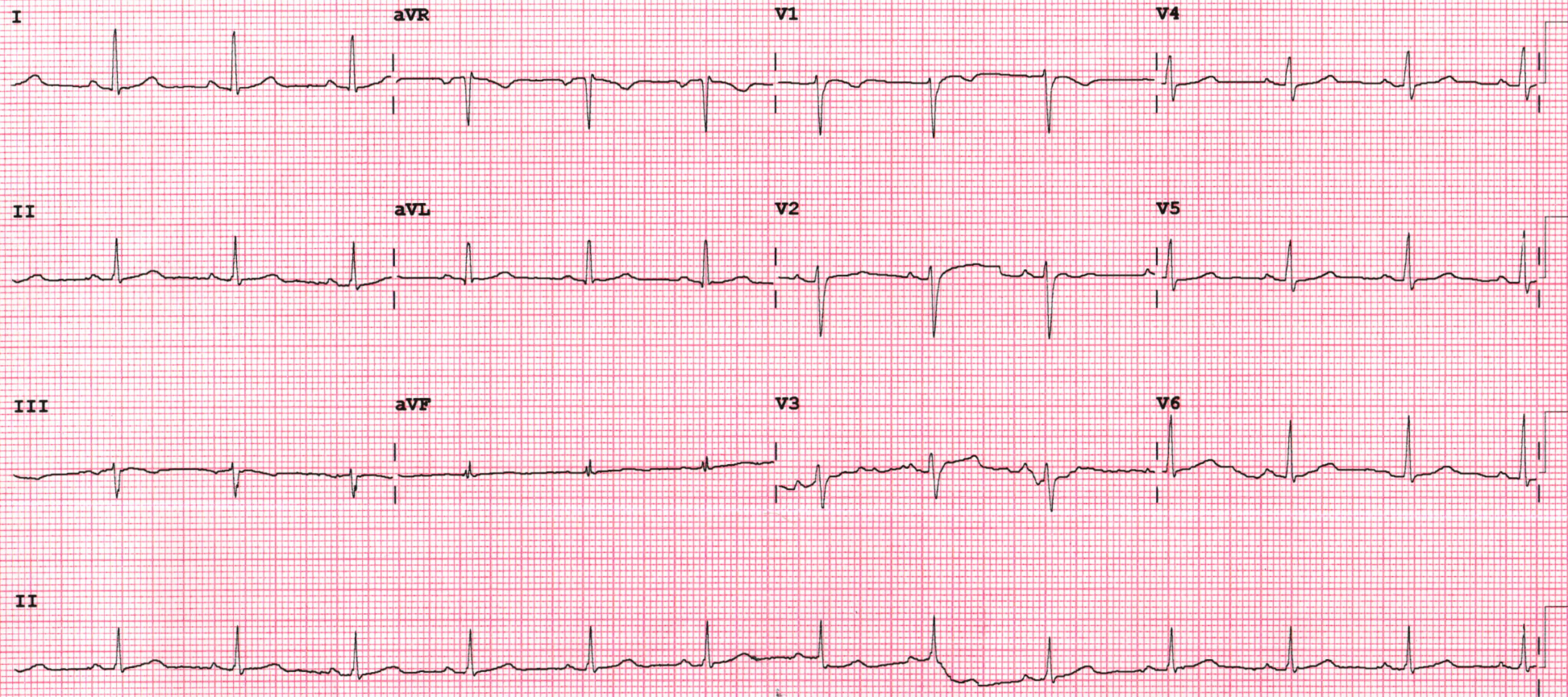

Device: Speed: 25 mm/sec Limb: 10 mm/mV Chest: 10.0 mm/mV F 50~ 0.50-150 Hz W PH09 P?



Patient name	AVINASH SOLANKI
Age / Sex	32 Y/M
Date	Friday, 19 May 2023

ULTRASOUND OF ABDOMEN

LIVER appears normal in size (10.7 cm) and shows normal parenchymal echogenicity. No evidence of focal lesion. No evidence of dilated IHBR or portal vein. CBD appears normal.

GALL BLADDER is distended. No e/o wall thickening or calculus within.

VISUALIZED PART OF PANCREAS appears normal. MPD is WNL

SPLEEN appears normal in size (9.0 cm) and shows normal parenchymal echogenicity. No evidence of focal lesion.

BOTH KIDNEYS appear normal in size (RK: 10.0 cm & LK: 10.1 cm) and position. Show normal cortical echogenicity. Corticomedullary differentiation is maintained. No calculus or hydronephrosis on either side.

URINARY BLADDER is full. No e/o wall thickening or calculus within.

PROSTATE appears normal in size. No evidence of focal lesion noted.

BOWEL LOOPS appear normal and show normal peristalsis
No evidence of LYMPHADENOPATHY noted.
No evidence of ASCITES or PLEURAL EFFUSION noted.

IMPRESSION:

- **NO SIGNIFICANT ABNORMALITY NOTED AT PRESENT SCAN.**

DR SHARAD RUNGTA
MD RADIOLOGY

Not all pathologies can be detected on radiograph. Further radiographic evaluation is suggested if required.





NAME: AVINASH SOLANKI	AGE/SEX: 32 YRS/M
DATE: Friday, May 19, 2023	

CHEST XRAY (PA)

Both lung fields appear normal.

Both hila appear normal

Bilateral costo-phrenic angles appear grossly clear

Mediastinum and cardiac shadow appear normal

Bony thorax appears unremarkable

No evidence of free gas under domes of diaphragm

IMPRESSION:

- NO SIGNIFICANT ABNORMALITY NOTED IN LUNG FIELDS
- NORMAL CARDIAC SHADOW



DR SHARAD RUNGTA
MD RADIOLOGY

Not all pathologies can be detected on radiograph. Further radiographic evaluation is suggested if required.