



ISO Certified (9001-2008)
Late R. T. Bhoite Smruti Arogya Pratisthan's
GIRIRAJ HOSPITAL
(State Govt. Recognised Hospital)



PADMASHREE DR. APPASAHEB PAWAR HEART CARE CENTRE

DR. RAMESH R. BHOITE M.D.
Chairman

Reg.No.Mah.Soc.Act 1860/9888/95 Pune
Bombay Public Trust Act. 1950/F/10595 Pune
I.T.ded. U/S 80 G/PN 165 Rule 218/95/99
F.C.R.A. 083930350

Only for Clinical Use

CARDIAC COLOR DOPPLER

Patients Name: Mr Swapnil Jagtap

Age/Sex 28 Yr /Male

Ref.: - Dr Ramesh Bhoite

Date : 09th Dec, 2023

Findings: -

MV – MVA adequate, No MR

AV – No AS (14 mmHg)/ No AR

TV – No TR, No PH (RVSP/TR: 26 mmHg)

PV – Normal

No Clot / Vegetation/ Pericardial Effusion


No RWMA ,

Grade I DD ,

Measurements (mm); -AO-21, LA-34, IVS-10, LVPW-10, LVIDd-42, LVIDs-32 LVEF – 60%

Impression:

- **No RWMA**
- **Good LV systolic function LVEF 60%**


Dr. Sunny Shinde
MD (MED) (BJMC, Pune),
DM (CARD) (KEMH, Mumbai)

Jagtap, Swapnil

09.12.2023 10:14:27
GIRIRAJ HOSPITAL
NEAR BUS STAND, INDAPUR ROAD
BARAMATI-413102

75 bpm
- / - mmHg

30 Years

Male

Ramesh R.

DR. RAMESH R. RAMCHANDRAN
Giriraj Hospital & Diagnostic Centre Ltd
Indapur Rd. Baramati-413102

QRS	66 ms	Normal sinus rhythm
QT / QTc Baz	350 / 390 ms	Normal ECG
PR	172 ms	
P	90 ms	
RR / PP	802 / 800 ms	
P / QRS / T	70 / 65 / 46 degrees	



*Diagnose
WNL*





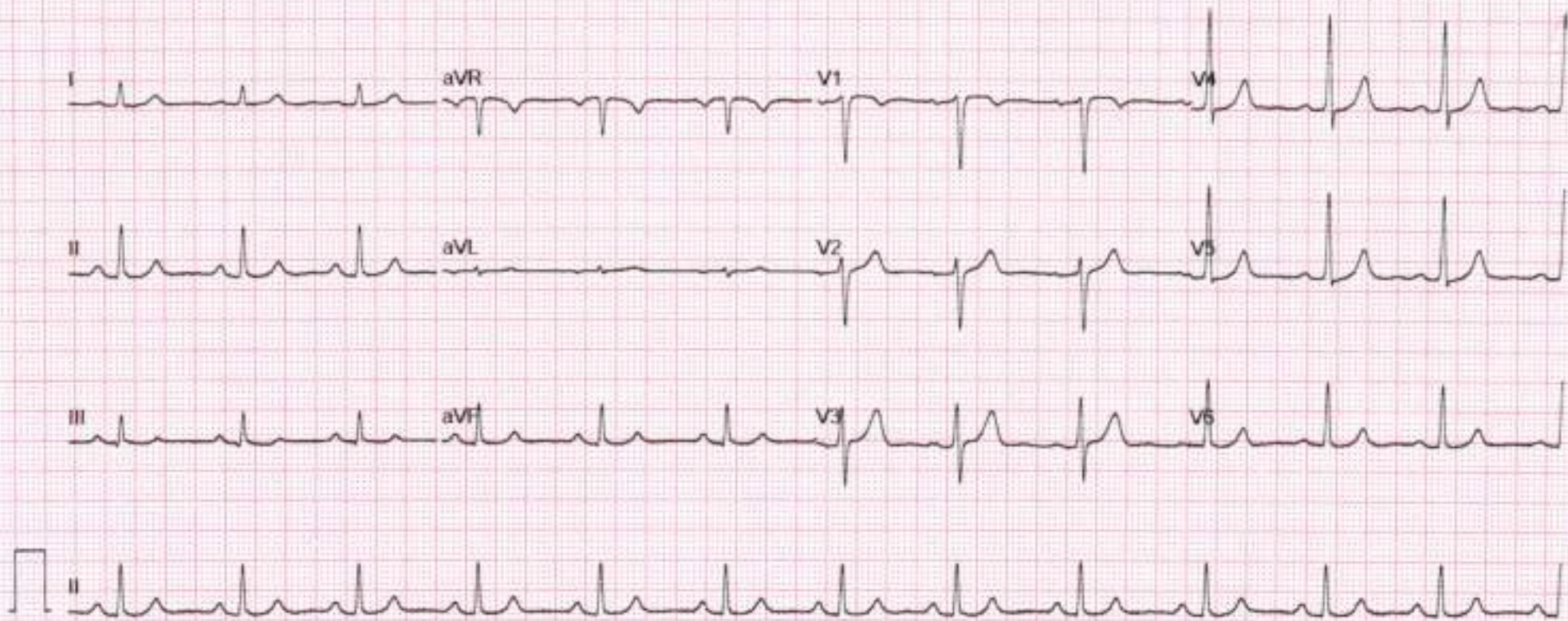

GIRIJA PATHOLOGY LABORATORY

Giriraj Hospital Campus, Indapur Road, Near S. T. Stand, Baramati, Dist. Pune - 413102.
Phone : (Lab) : 02112 - 223121 (Hospital) : 222739, Email : girijalab@gmail.com

Reg No/PermNo	: 231200681 /OPD /1002779	Reg. Date	: 09/12/2023 09:54AM
Name	: Mr. SWAPNIL MARUTI JAGTAP	Age / Sex	: 30 Years / Male
Referred By	: Medi-Wheel Full Body Health Checkup	Report Date	: 09/12/2023 11:39AM
Referred By	: DR.R.R BHOITE MD, (MED)	Print Date	: 09/12/2023 2:03 PM

HAEMATOLOGY

Test Advised BLOOD GROUP

Result

Sample Tested :	:	EDTA Sample
Blood Group <i>(Method: Slide haemagglutination; Tube haemagglutination, (Forward typing))</i>	:	"AB" Rh POSITIVE
KIT USED :	:	Tulip Diagnostic (P) LTD.

Note :

This is for your information only. No transfusion / therapeutic intervention is done without confirmation of blood group by concerned authorities of Blood Bank / Blood storage.

Test Advised ESR

Result

Unit

Reference Range

Sample Tested :	:	EDTA Sample		
ESR (Erythrocyte sedimentation Rate) <i>(Method: Westergren Method)</i>	:	3	mm at end of 1hr	0 - 9

TEST DONE ON : Aspen ESR20Plus

Interpretation :


- 1) A normal ESR does not exclude active disease.
- 2) The ESR increases with age, and is raised in pregnancy and in anaemia; mild to moderate elevations should be interpreted with caution in these situations. It is increased in acute and chronic inflammatory disease and in neoplastic disease. The ESR may be very high (>100 mm in 1 hour) in multiple myeloma, tuberculosis and temporal arteritis. A low ESR (1 mm in 1 hour) may be seen in polycythaemia rubra vera and sickle cell disease.

Note :

The erythrocyte sedimentation rate is the rate at which red blood cells sediment in a period of one hour.

It is a common hematology test, and is a non-specific measure of inflammation.

.....END OF REPORT.....


Dr. Mrs. Snehalata A. Pawar
M.B.B.S:DCP (Regd.No. 2000/07/2454)



GIRIJA PATHOLOGY LABORATORY

Giriraj Hospital Campus, Indapur Road, Near S. T. Stand, Baramati, Dist. Pune - 413102.
Phone : (Lab) : 02112 - 223121 (Hospital) : 222739, Email : girijalab@gmail.com

Reg No/PermNo : 231200681 /OPD /1002779
Name : Mr. SWAPNIL MARUTI JAGTAP
Referred By : Medi-Wheel Full Body Health Checkup
Referred By : DR.R.R BHOITE MD, (MED)


Reg. Date : 09/12/2023 09:54AM
Age / Sex : 30 Years / Male
Report Date : 09/12/2023 1:57PM
Print Date : 09/12/2023 2:03 PM

HAEMATOLOGY

<u>Test Advised</u>	<u>Result</u>	<u>Unit</u>	<u>Reference Range</u>
HAEMOGRAM			
Sample Tested : EDTA (Whole Blood)			
Method	: WBC Impedance, Flow Cytometry and Hydrodynamic Focusing		
Haemoglobin (Method : Spectrophotometry)	: 14.9	gm/dl	13 - 18
R.B.C. Count	: 4.80	mill/cmm	4.5 - 6.5
HCT	: 44.10	%	36 - 52
MCV	: 91.88	fL	76 - 95
MCH	: 31.04	pg	27 - 34
MCHC	: 33.79	%	31.5 - 34.5
RDW	: 12.90	%	11.5 - 16.5
Platelet Count	: 209000	/cmm	150000 - 500000
WBC Count	: 5370	cells/cmm	4000 - 11000
DIFFERENTIAL COUNT			
Neutrophils	: 60	%	40 - 75
Lymphocytes	: 40	%	20 - 45
Eosinophils	: 00	%	0 - 6
Monocytes	: 00	%	0 - 10
Basophils	: 00	%	0 - 1

TEST DONE ON : HORIBA YUMIZEN H550

.....END OF REPORT.....


Dr. Mrs. Snehalata A. Pawar
M.B.B.S;DCP (Regd.No. 2000/07/2454)



GIRIJA PATHOLOGY LABORATORY

Giriraj Hospital Campus, Indapur Road, Near S. T. Stand, Baramati, Dist. Pune - 413102.
Phone : (Lab) : 02112 - 223121 (Hospital) : 222739, Email : girijalab@gmail.com


Reg No/PermNo : 231200681 /OPD /1002779
Name : Mr. SWAPNIL MARUTI JAGTAP
Referred By : Medi-Wheel Full Body Health Checkup
Referred By : DR.R.R BHOITE MD, (MED)

Reg. Date : 09/12/2023 09:54AM
Age / Sex : 30 Years / Male
Report Date : 09/12/2023 11:34AM
Print Date : 09/12/2023 2:03 PM

CLINICAL PATHOLOGY

<u>Test Advised</u>	<u>Result</u>	<u>Unit</u>	<u>Reference Range</u>
URINE EXAMINATION			
PHYSICAL EXAMINATION			
Quantity	: 10	ml	
Colour	: Pale Yellow		
Appearance	: Slightly Turbid		
pH	: 5.5		
CHEMICAL EXAMINATION			
Specific gravity	: 1.010		1.005 - 1.030
Reaction	: Acidic		
Proteins	: Absent		
Glucose	: Absent		
Ketones	: Absent		
Occult blood	: Absent		
Bile salts	: Absent		
Bile pigments	: Absent		
Urobilinogen	: Normal		
MICROSCOPIC EXAMINATION			
Pus cells	: Absent	/hpf	
RBC	: Absent	/hpf	
Epithelial cells	: Absent	/hpf	
Crystals	: Absent		
Amorphous material	: Absent		
Yeast cells	: Absent		
Other Findings	: Absent		

.....END OF REPORT.....


Dr. Mrs. Snehalata A. Pawar
M.B.B.S;DCP (Regd.No. 2000/07/2454)



GIRIJA PATHOLOGY LABORATORY

Giriraj Hospital Campus, Indapur Road, Near S. T. Stand, Baramati, Dist. Pune - 413102.
Phone : (Lab) : 02112 - 223121 (Hospital) : 222739, Email : girijalab@gmail.com

Reg No/PermNo	: 231200681 /OPD /1002779	Reg. Date	: 09/12/2023 09:54AM
Name	: Mr. SWAPNIL MARUTI JAGTAP	Age / Sex	: 30 Years / Male
Referred By	: Medi-Wheel Full Body Health Checkup	Report Date	: 09/12/2023 1:57PM
Referred By	: DR.R.R BHOITE MD, (MED)	Print Date	: 09/12/2023 2:03 PM

BIOCHEMISTRY


<u>Test Advised</u>	<u>Result</u>	<u>Unit</u>	<u>Reference Range</u>
<u>BLOOD SUGAR FASTING</u>			
Sample Tested :	: Fluoride Plasma		
Blood Sugar Fasting (Method :GOD - POD)	: 104	mg/dl	70 - 110
Urine Sugar Fasting	: Absent		
TEST DONE ON : EM - 200			

<u>Test Advised</u>	<u>Result</u>	<u>Unit</u>	<u>Reference Range</u>
<u>Bio-Chemistry Test</u>			
Sample Tested :	: Serum		
Blood Urea (Method : Urease-GLDH)	: <u>17.0</u>	mg/dl	19 - 45
Blood Urea Nitrogen	: <u>8.0</u>	mg/dl	8.4 - 25.7
Serum Creatinine (Method : ENZYMATIC COLORIMETRIC)	: 0.8	mg/dl	0.7 - 1.3
BUN/Creatinine Ratio	: <u>9.9</u>		10.1 - 20.1
KIT USED :	: ERBA		
TEST DONE ON : EM - 200			

NOTE : The ratio of BUN to creatinine is usually between 10:1 and 20:1. An increased ratio may be due to a condition that causes a decrease in the flow of blood to the kidneys, such as congestive heart failure or dehydration.

<u>Test Advised</u>	<u>Result</u>	<u>Unit</u>	<u>Reference Range</u>
<u>BLOOD SUGAR P.P.</u>			
Sample Tested :	: Fluoride Plasma		
Blood Glucose P. P. (Method :GOD POD)	: 114	mg/dl	90 - 140
Urine Sugar P.P.	: Absent	mg/dl	
TEST DONE ON : EM - 200			

<u>Test Advised</u>	<u>Result</u>	<u>Unit</u>	<u>Reference Range</u>
<u>Glycylated Hb(HbA1C)</u>			


Dr. Mrs. Snehalata A. Pawar
M.B.B.S;DCP (Regd.No. 2000/07/2454)



GIRIJA PATHOLOGY LABORATORY

Giriraj Hospital Campus, Indapur Road, Near S. T. Stand, Baramati, Dist. Pune - 413102.
Phone : (Lab) : 02112 - 223121 (Hospital) : 222739, Email : girijalab@gmail.com

Reg No/PermNo	: 231200681 /OPD /1002779	Reg. Date	: 09/12/2023 09:54AM
Name	: Mr. SWAPNIL MARUTI JAGTAP	Age / Sex	: 30 Years / Male
Referred By	: Medi-Wheel Full Body Health Checkup	Report Date	: 09/12/2023 11:33AM
Referred By	: DR.R.R BHOITE MD, (MED)	Print Date	: 09/12/2023 2:03 PM

BIOCHEMISTRY

Sample Tested :	:	EDTA Sample	
Glycosylated Hb (HbA1c)	:	5.0	%
<i>(Method :Sandwich immunodetection)</i>			
			Within Normal Limit 4.0 - 6.5 Good Control 6.5 - 7.5 Moderate Control 7.5 - 9.0 Poor Control 9.0 and Above
Mean Blood Glucose	:	80.50	mg%
Interpretation	:	Within Normal Limit.	
KIT USED :	:	FINECARE	

TEST DONE ON : FINECARE .

Note :

Glycosylated Haemoglobin is an accurate and true index of the " Mean Blood Glucose Level " in the body for the previous 2-3 months.
HbA1c is an indicator of glycemic control. HbA1c represent average glycemia over the past six to eight weeks.
Recent glycemia has the largest influence on the HbA1c value.
Clinical studies suggest that a patient in stable control will have 50% of their HbA1c formed in the month before sampling, 25% in the month before that, and the remaining 25% in months 2-4.
Glycosylated Hb is useful in monitoring diabetic patients compliance with therapeutic regimen & long term blood glucose level control. Glycosylated Hb predicts risk of progression of diabetic complications.
When mean annual Glycosylated Hb is $1.1 \times$ ULN (upper limit of normal), renal & retinal complications are rare, but complications occur in $>70\%$ of cases when Glycosylated Hb is >1.7 .

<u>Test Advised</u>	<u>Result</u>	<u>Unit</u>	<u>Reference Range</u>
---------------------	---------------	-------------	------------------------

GGT(GAMA GLUTAMYL TRANSFERASE)

Sample Tested :	:	Serum	
Gama Glutamyl Transfarase	:	26.2	U/L
<i>(Method :IFCC)</i>			
			9 - 52


TEST DONE ON : EM - 200

<u>Test Advised</u>	<u>Result</u>	<u>Unit</u>	<u>Reference Range</u>
---------------------	---------------	-------------	------------------------

URIC ACID

Sample Tested :	:	Serum	
Uric Acid	:	5.0	mg/dl
<i>(Method :Enzymatic/ Uricase Colorimetric)</i>			
			3.5 - 8.5
KIT USED :	:	ERBA	

TEST DONE ON : EM - 200


Dr. Mrs. Snehalata A. Pawar
M.B.B.S;DCP (Regd.No. 2000/07/2454)



GIRIJA PATHOLOGY LABORATORY

Giriraj Hospital Campus, Indapur Road, Near S. T. Stand, Baramati, Dist. Pune - 413102.
Phone : (Lab) : 02112 - 223121 (Hospital) : 222739, Email : girijalab@gmail.com


Reg No/PermNo : 231200681 /OPD /1002779	Reg. Date : 09/12/2023 09:54AM
Name : Mr. SWAPNIL MARUTI JAGTAP	Age / Sex : 30 Years / Male
Referred By : Medi-Wheel Full Body Health Checkup	Report Date : 09/12/2023 11:34AM
Referred By : DR.R.R BHOITE MD, (MED)	Print Date : 09/12/2023 2:03 PM

BIOCHEMISTRY

Note:

- 1) Increased levels are found in Gout, arthritis, impaired renal function, and starvation.
- 2) Decreased levels are found in Wilson~s disease, Fanconi~s syndrome and yellow atrophy of the liver.

.....END OF REPORT.....


Dr. Mrs. Snehalata A. Pawar
M.B.B.S;DCP (Regd.No. 2000/07/2454)



GIRIJA PATHOLOGY LABORATORY

Giriraj Hospital Campus, Indapur Road, Near S. T. Stand, Baramati, Dist. Pune - 413102.
Phone : (Lab) : 02112 - 223121 (Hospital) : 222739, Email : girijalab@gmail.com

Reg No/PermNo	: 231200681 /OPD /1002779	Reg. Date	: 09/12/2023 09:54AM
Name	: Mr. SWAPNIL MARUTI JAGTAP	Age / Sex	: 30 Years / Male
Referred By	: Medi-Wheel Full Body Health Checkup	Report Date	: 09/12/2023 11:33AM
Referred By	: DR.R.R BHOITE MD, (MED)	Print Date	: 09/12/2023 2:03 PM

BIOCHEMISTRY

<u>Test Advised</u>	<u>Result</u>	<u>Unit</u>	<u>Reference Range</u>
<u>LIPID PROFILE</u>			
Sample Tested :	: Serum		
Total Cholesterol <i>(Method : CHOD-PAP)</i>	: 133.0	mg/dl	130 - 250 Desirable
Triglycerides <i>(Method :GPO-PAP/ Enzymatic Colorimetric/ End Point)</i>	: <u>58.0</u>	mg/dl	< 150 Desirable 150-199 Borderline 200-499 High > 500 Very high
HDL Cholesterol <i>(Method :Direct Method/ Enzymatic colorimetric)</i>	: 42.0	mg/dL	40-60 Desirable > 60 Best
LDL Cholesterol	: 79.4	mg/dl	60 - 130
VLDL Cholesterol	: 11.6	mg/dl	5 - 51
Cholesterol / HDL Ratio	: 3.2		2 - 5
LDL / HDL Ratio	: 1.9		0 - 3.5
KIT USED :	: ERBA		

TEST DONE ON : EM - 200

Note:


CHOLESTEROL :

- A) Increased levels are found in hypercholesterolaemia, hyperlipidaemia, hypothyroidism, uncontrolled diabetes, nephritic syndrome and cirrhosis.
B) Decreased levels are found in malabsorption, malnutrition, hyperthyroidism, anaemia and liver diseases.

TGL :

- A) Increased levels are found in hyperlipidemias, diabetes, nephrotic syndrome and hypothyroidism.
B) Decreased levels are found in malnutrition and hyperthyroidism.

.....END OF REPORT.....


Dr. Mrs. Snehalata A. Pawar
M.B.B.S;DCP (Regd.No. 2000/07/2454)







GIRIJA PATHOLOGY LABORATORY

Giriraj Hospital Campus, Indapur Road, Near S. T. Stand, Baramati, Dist. Pune - 413102.
Phone : (Lab) : 02112 - 223121 (Hospital) : 222739, Email : girijalab@gmail.com

Reg No/PermNo : 231200681 /OPD /1002779
Name : Mr. SWAPNIL MARUTI JAGTAP
Referred By : Medi-Wheel Full Body Health Checkup
Referred By : DR.R.R BHOITE MD, (MED)


Reg. Date : 09/12/2023 09:54AM
Age / Sex : 30 Years / Male
Report Date : 09/12/2023 11:34AM
Print Date : 09/12/2023 2:03 PM

BIOCHEMISTRY

<u>Test Advised</u>	<u>Result</u>	<u>Unit</u>	<u>Reference Range</u>
<u>LIVER FUNCTION TEST</u>			
Sample Tested :	: Serum		
Total Bilirubin (Method :DIAZONIUM SALT(Colorimetric)/JENDRASSIK)	: 1.3	mg/dl	0.0 - 2.0
Direct Bilirubin (Method :DIAZONIUM SALT(Colorimetric)/JENDRASSIK)	: <u>0.7</u>	mg/dl	0 - 0.4
Indirect Bilirubin	: 0.6	mg/dl	0.1 - 1.6
SGPT (ALT) (Method :UV - Kinetic with PLP (P-5-P))	: 32.0	U/L	0 - 45
SGOT (AST) (Method :UV-Kinetic with PLP (P-5-P))	: 24.0	U/L	0 - 35
Alkaline Phosphatase (Method : PNP AMP KINETIC)	: 76.0	U/l	53 - 128
Total Protein (Method : BIURET - Colorimetric)	: <u>5.5</u>	gm/dl	6.4 - 8.3
Albumin (Method : BCG - colorimetric)	: 4.3	gm/dl	3.5 - 5.2
Globulin	: <u>1.2</u>	gm/dl	2.3 - 3.5
A/G Ratio	: <u>3.6</u>		1.2 - 2.5

TEST DONE ON : EM - 200

.....END OF REPORT.....


Dr. Mrs. Snehalata A. Pawar
M.B.B.S;DCP (Regd.No. 2000/07/2454)







GIRIJA PATHOLOGY LABORATORY

Giriraj Hospital Campus, Indapur Road, Near S. T. Stand, Baramati, Dist. Pune - 413102.
Phone : (Lab) : 02112 - 223121 (Hospital) : 222739, Email : girijalab@gmail.com

Reg No/PermNo : 231200681 /OPD /1002779
Name : Mr. SWAPNIL MARUTI JAGTAP
Referred By : Medi-Wheel Full Body Health Checkup
Referred By : DR.R.R BHOITE MD, (MED)
Reg. Date : 09/12/2023 09:54AM
Age / Sex : 30 Years / Male
Report Date : 09/12/2023 12:48PM
Print Date : 09/12/2023 2:03 PM

ENDOCRINOLOGY


<u>Test Advised</u>	<u>Result</u>	<u>Unit</u>	<u>Reference Range</u>
<u>FREE THYROID FUNCTION TEST</u>			
Sample Tested :	: Fasting Sample		
Free T3(Free Triiodothyronine) (Method :ELFA)	: 5.65	pmol/L	4.0 - 8.3
Free T4 (Free Thyroxine) (Method :ELFA)	: 14.20	pmol/L	10.6 - 19.4
hTSH (Ultra sensitive) (Method :ELFA)	: 1.12	μIU/ml	0.25 - 6
Method :	: ELFA		

TEST DONE ON : VIDAS,fully automated ELFA analyzer from Bio-Merieux-France

Note :

- 1) Decreased T3 (normal T4 & TSH) have minimal clinical significance and are not recommended for diagnosis of hypothyroidism.
- 2) Total T3 may be decreased by 25% in healthy older individuals.
- 3) A High TSH level and low T3/T4 level indicate hypothyroidism.
- 4) Raised T3/T4 levels and low TSH levels indicate hyperthyroidism.
- 5) T4 levels are high at birth due to increased TBG concentration.
- 6) Quantitative T3 can give an indication of the severity and recovery from hyperthyroidism.

.....END OF REPORT.....


Dr. Mrs. Snehalata A. Pawar
M.B.B.S;DCP (Regd.No. 2000/07/2454)

आयकर विभाग

INCOME TAX DEPARTMENT



भारत सरकार

GOVT. OF INDIA

SWAPNIL MARUTI JAGTAP

MARUTI DYANESHWAR JAGTAP

26/06/1992

Permanent Account Number

AURPJ1570B

Signature

570
76805517





GIRIJA DIAGNOSTIC CENTRE

Girij Hospital Campus, Near S.T. Stand, Indapur Road, Baramali - 413102, Dist. Pune

02112-222739, 221335, 9225583371 / 9422516931 | www.girijahospital.in | girijahospital@gmail.com



24 HOURS | 128 : CT SCAN | 3T M.R.I | U.S.G. | COLOUR DOPPLER | 2D ECHO | SUNDAY OPEN

NAME : MR. SWAPNIL JAGTAP **AGE/SEX** : 30 YEARS/M
REF BY : MEDIWHEEL INSURANCE **DATE** : 09-12-2023

USG STUDY OF ABDOMEN & PELVIS

LIVER:- appears normal in size shape & shows normal parenchymal reflectivity. No e/o focal mass lesion or any neoplasm seen in liver. Portal vein & CBD are normal.

GALL BLADDER: collapsed.

PANCREAS: normal in size and shape. No focal lesion or calcifications are seen within it. The pancreatic duct is normal.

SPLEEN: in size & shows normal echotexture. No focal lesion is seen.

BOTH KIDNEYS: - **RIGHT KIDNEY** - 9.6 x 4.2 cm , **LEFT KIDNEY** - 10.5 x 5.7 cm

appear normal size, shape, position & echotexture.

No mass lesion seen in both kidneys. Cortical echogenicity and thickness appears normal in both kidneys. Cortico-medullary differentiation is well maintained in both kidneys.

Bilateral echo reflective tiny concretions.

Non obstructive calculus of size 3.5mm at lower pole of left kidney.

Non obstructive e calculi of size 3.9mm and 2.8mm at lower pole of right kidney.

URINARY BLADDER - is well distended. The wall thickness is normal. No vesicle calculus is seen

PROSTATE - appears normal in shape, size and echotexture.

Visualized small bowel loops appear non dilated. Gaseous distension of large bowel loops.

No free fluid is seen in abdomen and pelvis.

No significant abdominal lymphadenopathy.

CONCLUSION :-

- **Bilateral non obstructive renal calculi with tiny concretions.**

DR. MUGDHA SURAJ BHAGAT
CONSULTANT RADIOLOGIST





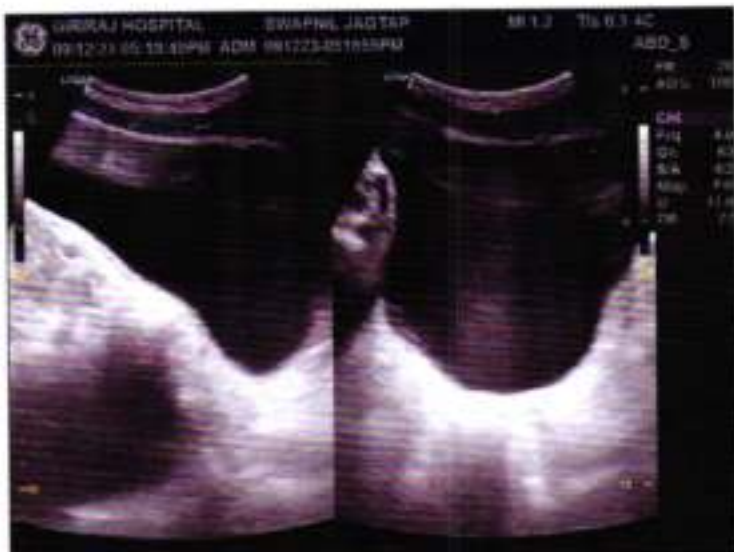

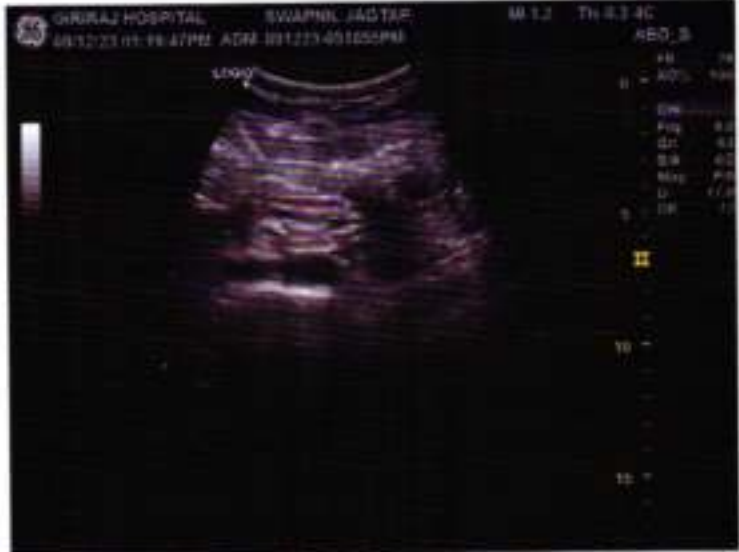

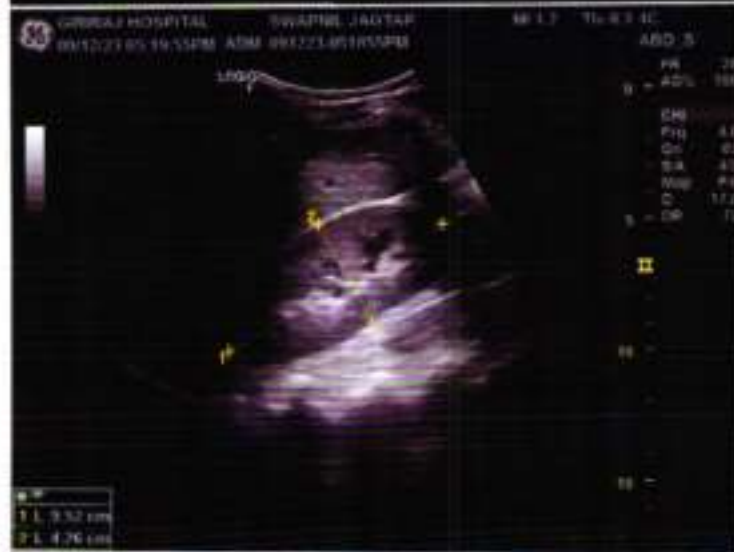

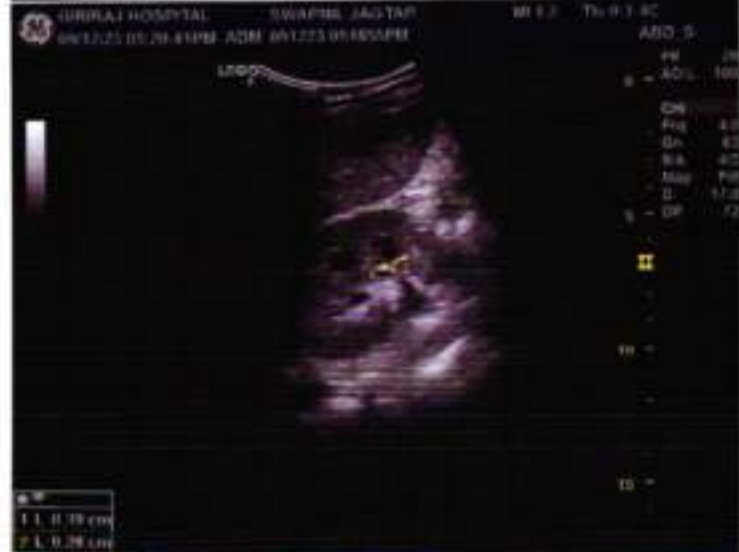

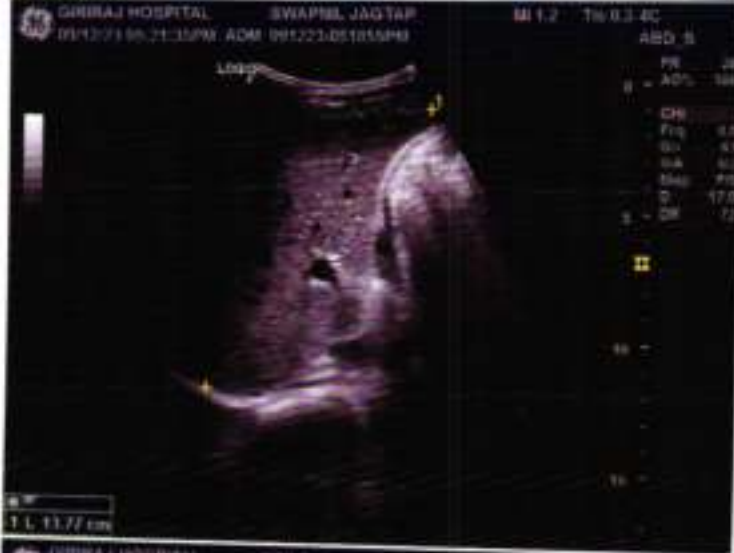

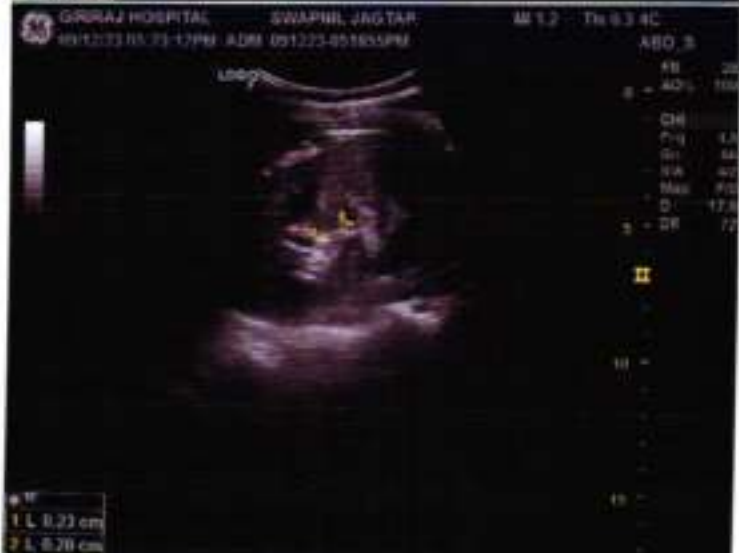

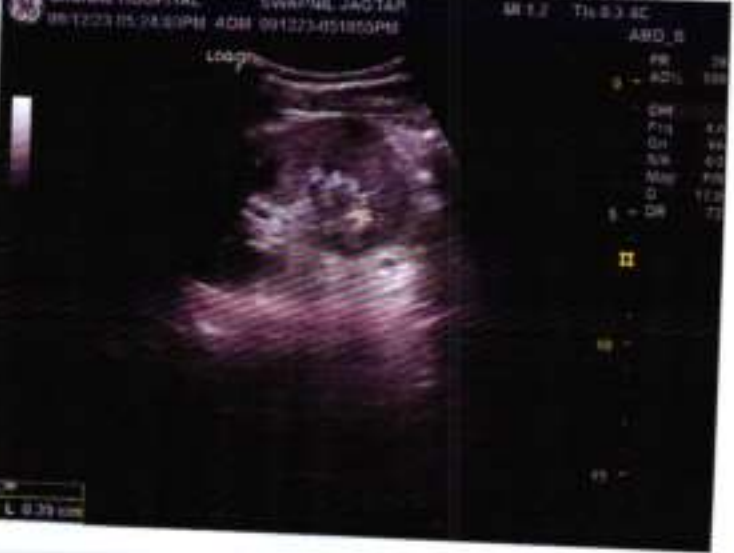

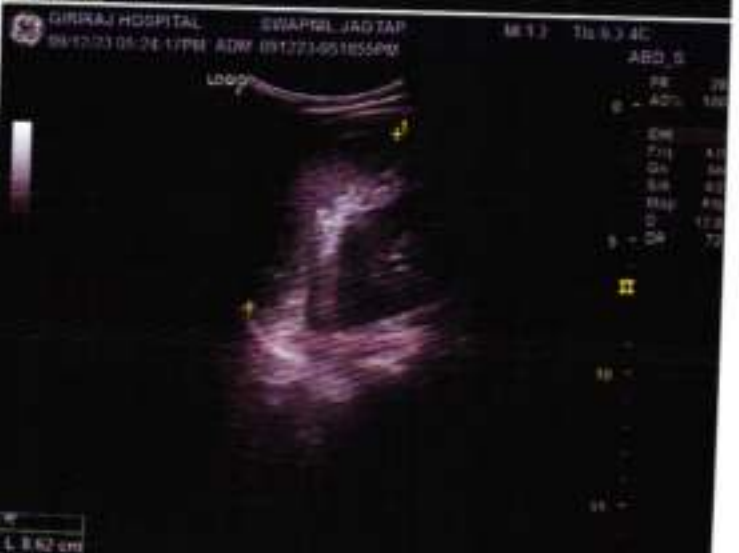

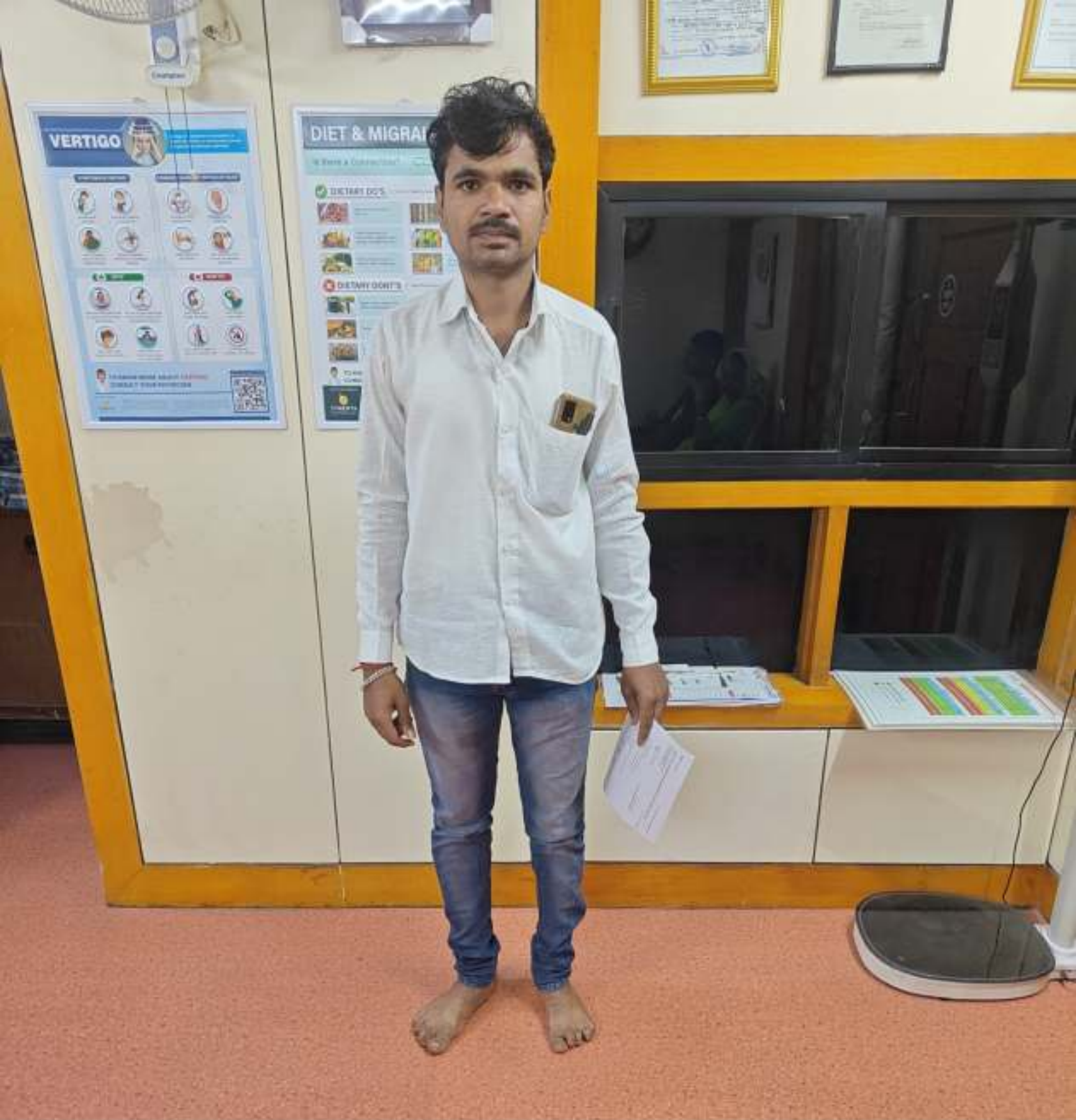

Baramati, Maharashtra, India

4HWG+GWV, Indapur Rd, Samarth Nagar, Baramati,
Maharashtra 413102, India

Lat 18.1463188 / Long 74.5772283

Saturday 09 December 2023 10:13:02





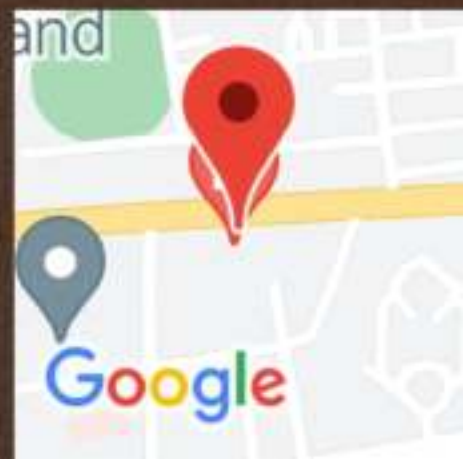

GIRIJA DIAGNOSTIC CENTRE

Girij Hospital Campus, Near S.T. Stand, Indapur Road, Baramali - 413102. Dist. Pune

02112-222739, 221335, 9225583371 / 9422516931 | www.girijahospital.in | girijahospital@gmail.com



24 HOURS

128 : CT SCAN

3T M.R.I

U.S.G.

COLOUR DOPPLER

2D ECHO

SUNDAY OPEN

PATIENT NAME :	SWAPNIL JAGTAP	AGE / GENDER :	028Y / MALE
PATIENT ID :	PAT010898	DATE & TIME :	09-12-2023 12:20 PM
REFD BY :	MEDIWHEEL	MODALITY :	XR

X-RAY CHEST PA VIEW

FINDINGS :-

Healing fracture noted at mid shaft of left clavicle with internal fixation.

Old fracture noted at left side multiple ribs.

The lungs on the either side show equal translucency.

The peripheral pulmonary vasculature is normal.

No focal lung lesion is seen.

Bilateral CP angles are normal.

Both hila are normal in size, have equal density and bear normal relationship.

The heart and trachea are central in position and no mediastinal abnormality is visible.

The cardiac size is normal.

IMPRESSION :-

Healing fracture noted at mid shaft of left clavicle with internal fixation.

Old fracture noted at left side multiple ribs.

ADVICE :- Clinical correlation and follow up.

Dr. Santoh Rathod
MBBS DNB (Radiology)
Consultant Radiologist



GIRIJA DAIGNOSTIC CENTER BARAMATI

SWAPNIL JAGTAP/PAT010898/28 years/M/09-Dec-2023



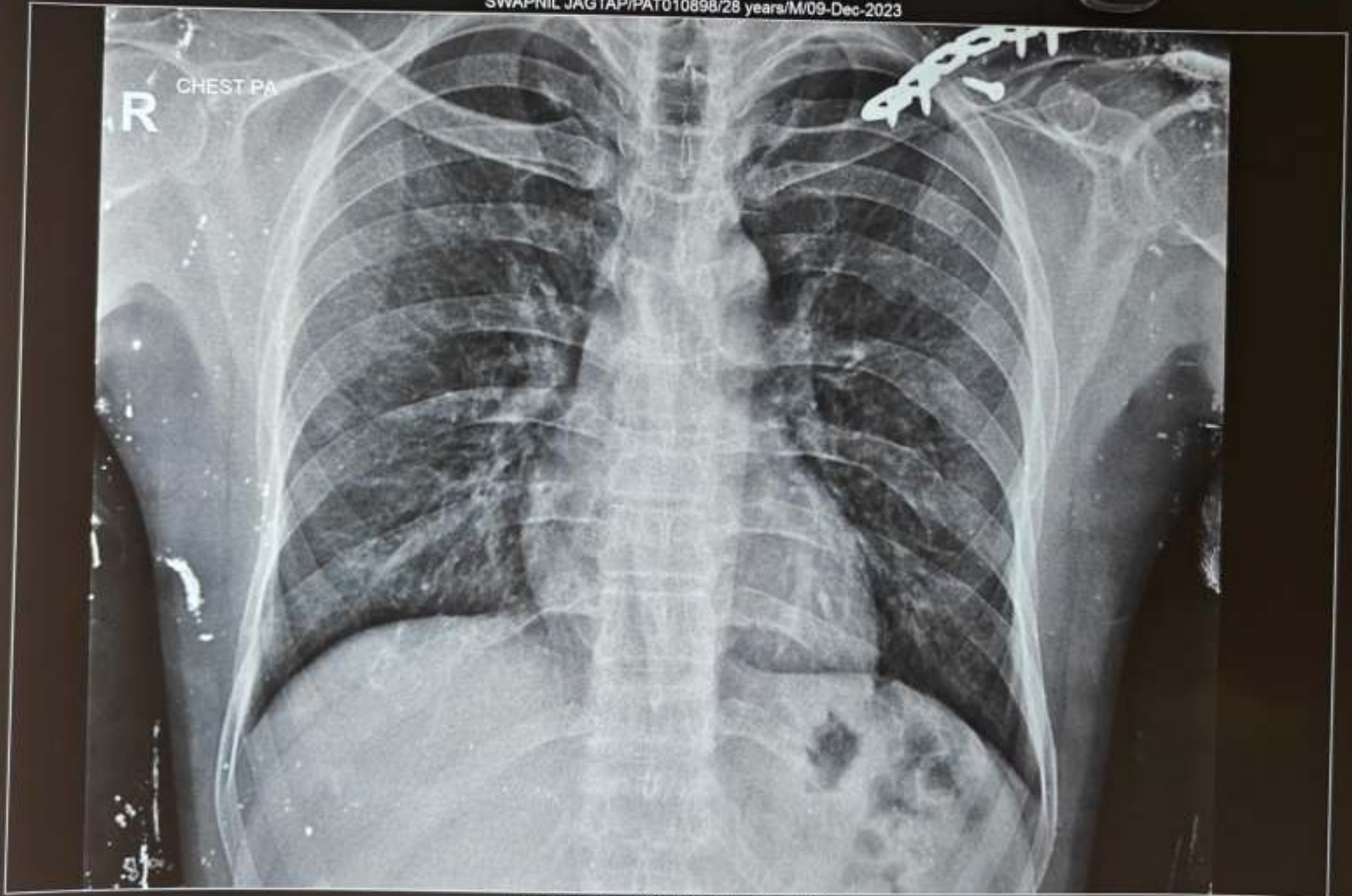

GIRIRAJ DIAGNOSTIC CENTER BARAMATI

GIRIRAJ HOSPITAL CAMPUS INDAPUR ROAD BARAMATI PH NO 02112 220777 9422516931